

KAPLAN
MEDICAL

USMLE^{TM*} Step 1

Anatomy

Lecture Notes





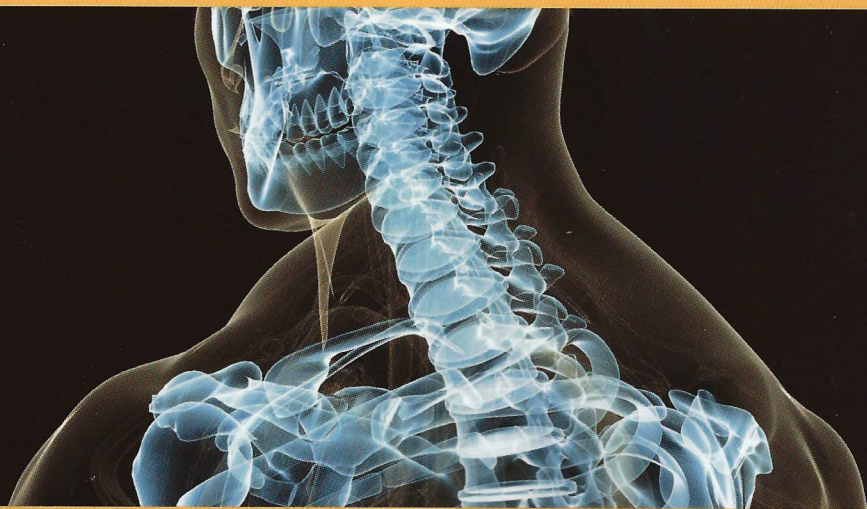

USMLE^{TM*} Step 1

Anatomy

Lecture Notes

©2013 Kaplan, Inc.

All rights reserved. No part of this book may be reproduced in any form, by photostat, microfilm, xerography or any other means, or incorporated into any information retrieval system, electronic or mechanical, without the written permission of Kaplan, Inc.

Not for resale.

Authors

James White, Ph.D.

Assistant Professor of Cell Biology

School of Osteopathic Medicine

University of Medicine and Dentistry of New Jersey

Stratford, NJ

Adjunct Assistant Professor of Cell and Developmental Biology

University of Pennsylvania School of Medicine

Philadelphia, PA

David Seiden, Ph.D.

Professor of Neuroscience and Cell Biology

Senior Academic Advisor to the Dean

Rutgers-Robert Wood Johnson Medical School

Piscataway, NJ

Contents

Preface	vii
---------------	-----

Section I: Histology and Cell Biology

Chapter 1: Cell Biology and Epithelia	3
Chapter 2: Connective Tissue	27
Chapter 3: Cartilage and Bone	35
Chapter 4: Muscle Tissue	45
Chapter 5: Nervous Tissue	55
Chapter 6: Immune Tissues	65
Chapter 7: Respiratory System	77
Chapter 8: Gastrointestinal System	87
Chapter 9: Urinary System	115
Chapter 10: Male Reproductive System	125
Chapter 11: Female Reproductive System	139
Chapter 12: Integument	149

Section II: Early Embryology

Chapter 1: Gonad Development	155
Chapter 2: Week 1: Beginning of Development	161
Chapter 3: Week 2: Formation of the Bilaminar Embryo	163
Chapter 4: Embryonic Period (Weeks 3–8)	165

Section III: Gross Anatomy

Chapter 1: Back and Autonomic Nervous System	171
Chapter 2: Thorax	185
Chapter 3: Abdomen, Pelvis, and Perineum	231
Chapter 4: Upper Limb	285
Chapter 5: Lower Limb	301
Chapter 6: Head and Neck	313

Section IV: Neuroscience

Chapter 1: Nervous System	333
Chapter 2: Central Nervous System	345
Chapter 3: Ventricular System	351
Chapter 4: The Spinal Cord	357
Chapter 5: The Brain Stem	383
Chapter 6: The Cerebellum	421
Chapter 7: Basal Ganglia	429
Chapter 8: Visual Pathways	437
Chapter 9: Diencephalon	447
Chapter 10: Cerebral Cortex	455
Chapter 11: Limbic System	475
Index	481

Preface

These 7 volumes of Lecture Notes represent the most-likely-to-be-tested material on the current USMLE Step 1 exam. Please note that these are Lecture Notes, not review books. The Notes were designed to be accompanied by faculty lectures—live, on video, or on the web. Reading them without accessing the accompanying lectures is not an effective way to review for the USMLE.

To maximize the effectiveness of these Notes, annotate them as you listen to lectures. To facilitate this process, we've created wide, blank margins. While these margins are occasionally punctuated by faculty high-yield "margin notes," they are, for the most part, left blank for your notations.

Many students find that previewing the Notes prior to the lecture is a very effective way to prepare for class. This allows you to anticipate the areas where you'll need to pay particular attention. It also affords you the opportunity to map out how the information is going to be presented and what sort of study aids (charts, diagrams, etc.) you might want to add. This strategy works regardless of whether you're attending a live lecture or watching one on video or the web.

Finally, we want to hear what you think. What do you like about the Notes? What could be improved? Please share your feedback by e-mailing us at medfeedback@kaplan.com.

Thank you for joining Kaplan Medical, and best of luck on your Step 1 exam!

Kaplan Medical

SECTION



Histology and Cell Biology

NUCLEUS

The nucleus (Figure I-1-1) is the site of deoxyribonucleic acid (DNA) replication and transcription of DNA into precursor ribonucleic acid (RNA) molecules. It contains all of the enzymes required for replication and repair of newly synthesized DNA, as well as for transcription and processing of precursor RNA molecules. It is enclosed by the nuclear envelope and contains the nuclear lamina, nucleolus, and chromatin.

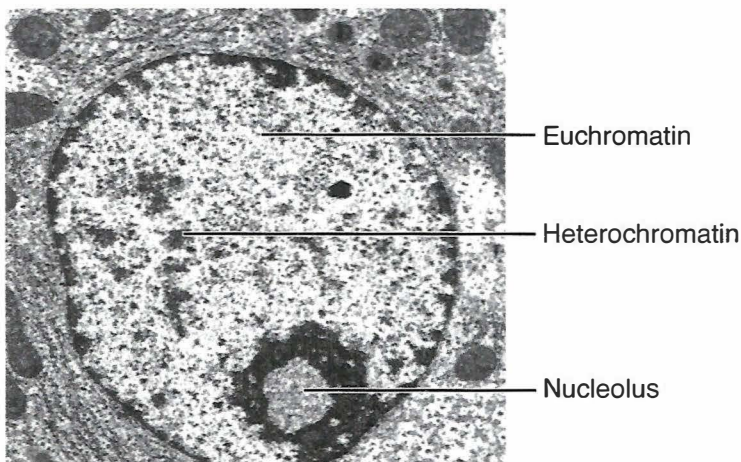

Figure I-1-1. Nucleus

Nuclear Envelope

The nuclear envelope is a double membrane containing pores that are approximately 90 nm in diameter. The outer nuclear membrane is continuous with the endoplasmic reticulum.

Nuclear Lamina

The nuclear lamina is a latticelike network of proteins that include lamins. Lamins attach chromatin to the inner membrane of the nuclear envelope and participate in the breakdown and reformation of the nuclear envelope during the cell cycle. **Phosphorylation of the lamina (by lamin kinase) during prophase of mitosis initiates nuclear disassembly into small vesicles.**

Nucleolus

The nucleolus is responsible for ribosomal RNA (rRNA) synthesis and ribosome assembly. It contains 3 morphologically distinct zones:

- **Granular zone**—found at the periphery; contains ribosomal precursor particles in various stages of assembly.
- **Fibrillar zone**—centrally located; contains ribonuclear protein fibrils.
- **Fibrillar center**—contains DNA that is not being transcribed.

Chromatin

Chromatin is a complex of DNA, histone proteins, and nonhistone proteins.

- **DNA**—a double-stranded helical molecule that carries the genetic information of the cell. It exists in 3 conformations: B DNA, Z DNA, and A DNA.
- **Histone proteins**—positively charged proteins enriched with lysine and arginine residues. They are important in forming 2 types of structures in chromatin: nucleosomes and solenoid fibers. **The nucleosomes are the basic repeating units of the chromatin fiber, having a diameter of approximately 10 nm.**
- **Nonhistone proteins**—include enzymes involved in nuclear functions such as replication, transcription, DNA repair, and regulation of chromatin function. They are acidic or neutral proteins.

Forms of chromatin

- **Heterochromatin**—highly condensed (30-nm solenoid fibers or higher states of condensation) and **transcriptionally inactive**. In a typical eukaryotic cell, approximately 10% of the chromatin is heterochromatin. Almost the entire inactive X chromosome (Barr body) in each somatic cell in a woman is condensed into heterochromatin.
- **Euchromatin**—a more extended form of DNA, which is potentially **transcriptionally active**. In a typical cell, euchromatin accounts for approximately 90% of the total chromatin, although only about 10% is being actively transcribed in the 10-nm fiber of nucleosomes.

CYTOPLASM

Ribosomes

Ribosomes are composed of rRNA and protein. They consist of large (60S) and small (40S) subunits. Ribosomes are assembled in the nucleus and transported to the cytoplasm through the nuclear pores. The large ribosomal subunits are synthesized in the nucleolus, whereas the small subunits are synthesized in the nucleus.

- **Polysomes**—Ribosomes often form polysomes, which consist of a single messenger RNA (mRNA) that is being translated by several ribosomes at the same time. **The ribosomes move on the mRNA from the 5' end toward the 3' end. The 2 ribosomal subunits associate on the mRNA, with the small subunit binding first.**

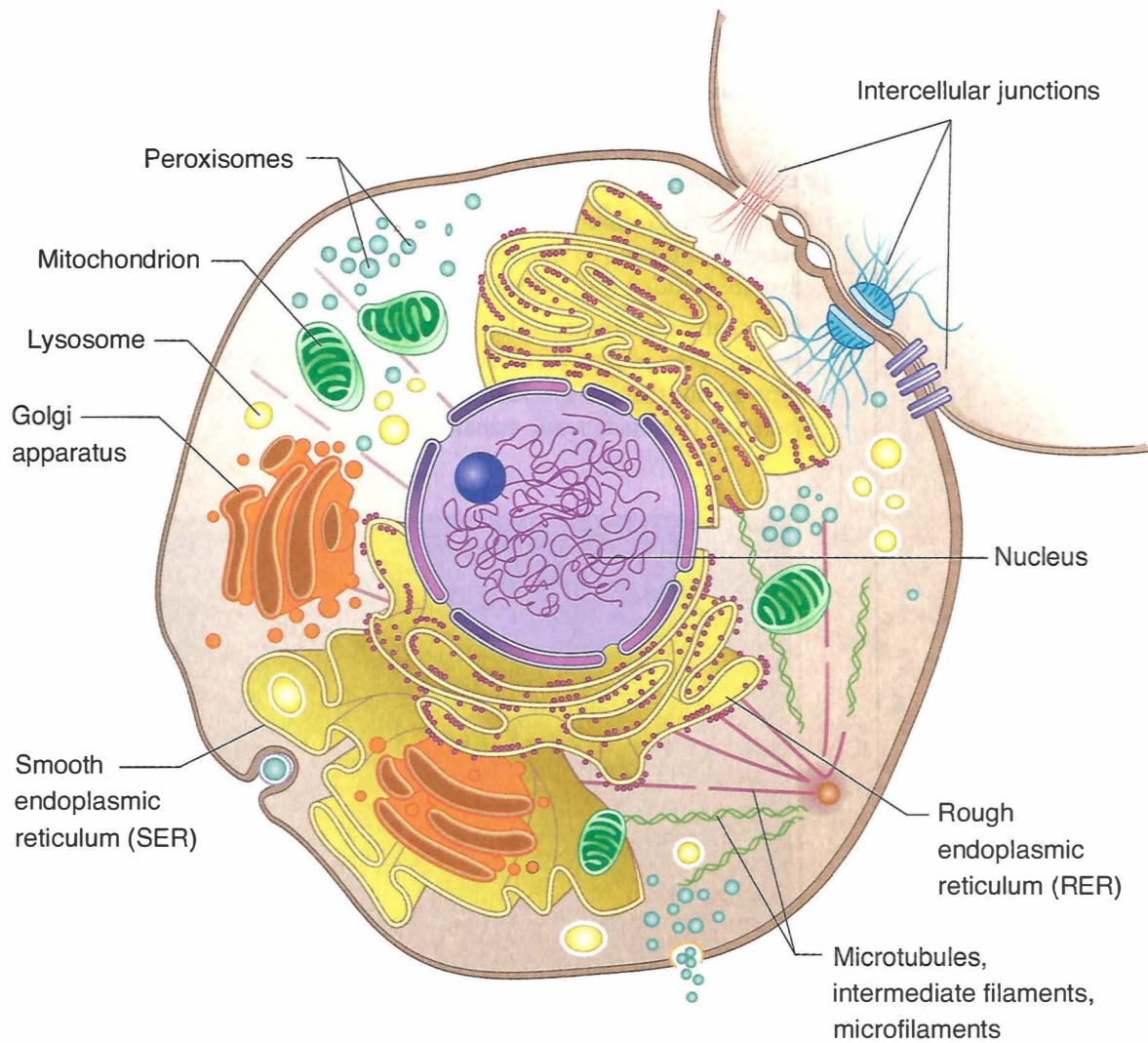

Figure I-1-2. Cellular organelles

Forms of ribosomes

Ribosomes exist in 2 forms:

- **Free polysomes** are the site of synthesis for proteins destined for the nucleus, peroxisomes, or mitochondria.
- **Membrane-associated polysomes** are the site of synthesis of secretory proteins, membrane proteins, and lysosomal enzymes.

Endoplasmic Reticulum

The endoplasmic reticulum exists in 2 forms, **rough endoplasmic reticulum** (RER) and **smooth endoplasmic reticulum** (SER).

Rough endoplasmic reticulum

- RER is a single, lipid bilayer continuous with the outer nuclear membrane. It is organized into stacks of large flattened sacs called cisternae that are studded with ribosomes on the cytoplasmic side (Figure I-1-3).
- RER synthesizes proteins that are destined for the **Golgi apparatus**, secretion, the plasma membrane, and lysosomes. RER is very prominent in cells that are specialized in the synthesis of proteins destined for secretion (e.g., pancreatic acinar cells).

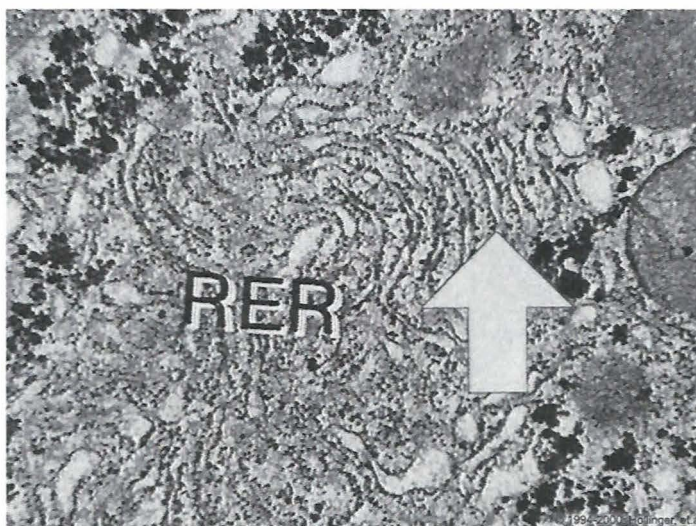

From the IMC, © 2010 DxR Development Group, Inc. All rights reserved.

Figure I-1-3. Rough endoplasmic reticulum

Smooth endoplasmic reticulum

- SER is a network of membranous sacs, vesicles, and tubules continuous with the RER, but lacking ribosomes (Figure I-1-4).
- SER contains enzymes involved in the biosynthesis of phospholipids, triglycerides, and sterols.



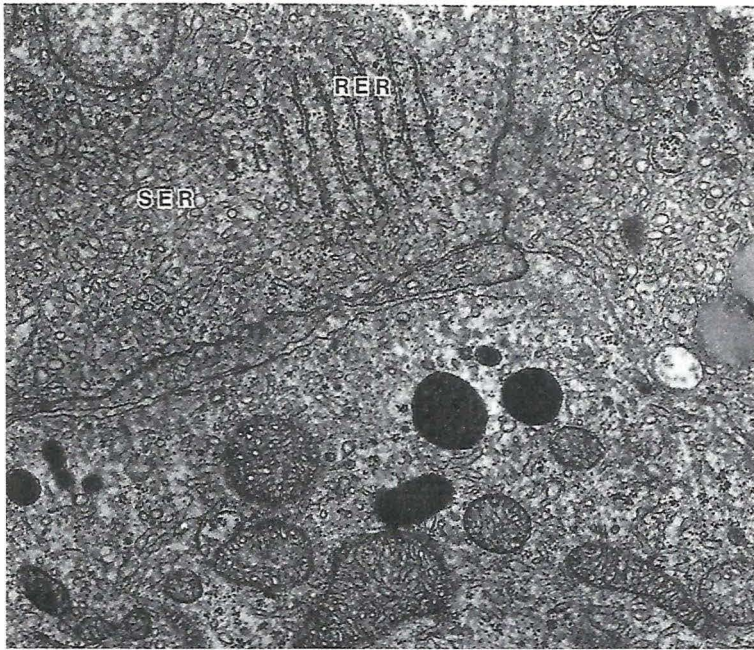

Copyright Lippincott Williams & Wilkins. Used with permission.

Figure I-1-4. Human corpus luteum of pregnancy

Functions of SER

Detoxification Reactions

These are reactions that make compounds water-soluble so that they can be excreted. Two types of reactions that increase solubility are:

- **Hydroxylation** reactions—by way of hydroxylase complexes containing **cytochrome P450**, a flavoprotein, and a nonheme iron protein
- **Conjugation** reactions—the transfer of polar groups (i.e., glucuronic acid) from the active carrier UDP-glucuronic acid to the toxic water-insoluble molecule

Steroid Synthesis

Glycogen Degradation and Gluconeogenesis

Removal of the phosphate group from glucose-6-phosphate by the enzyme glucose-6 phosphatase, an integral membrane protein of the SER. This controls the formation of free glucose from glycogen and via gluconeogenesis.

Reactions in Lipid Metabolism

Lipolysis begins in the SER with the release of a fatty acid from triglyceride. The SER is also the site where lipoprotein particles are assembled.

Sequestration and Release of Calcium Ions

In striated muscle the SER is known as the **sarcoplasmic reticulum** (SR). The sequestration and release of calcium ions takes place in the SR.

Note

- Do not confuse the Golgi apparatus with the Golgi tendon organs of the cell or any other factor bearing this name.
- Dr. Camillo Golgi was a prolific Italian histologist. Other structures or processes bearing his name include:
 - Golgi's silver stain for nerve cells
 - Cycle of Golgi for the development of the malaria parasite
 - Inhibitory Golgi cells of the cerebellum
 - Acroblast, a part of the Golgi material of the spermatid known as the Golgi remnant

Golgi Apparatus

The Golgi apparatus consists of disc-shaped smooth cisternae that are assembled in stacks (dictyosomes), having a diameter of approximately 1 μm and associated with numerous small membrane-bound vesicles (Figure I-1-5).

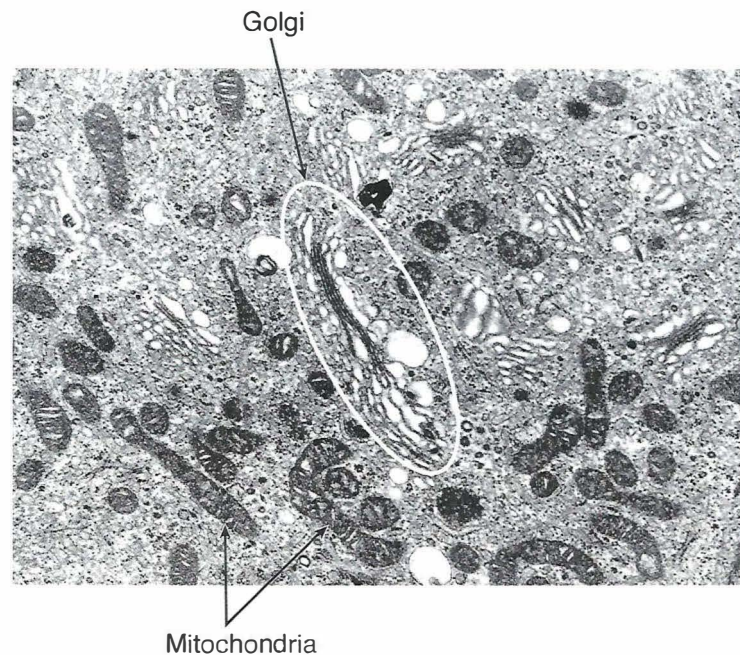

Figure I-1-5. Cytoplasm

The Golgi apparatus has 2 distinct faces:

- The **cis (forming) face** is associated with the RER.
- The **trans (maturing) face** is often oriented toward the plasma membrane. The *trans*-most region is a network of tubular structures known as the *trans*-Golgi network (TGN) (Figure I-1-6).

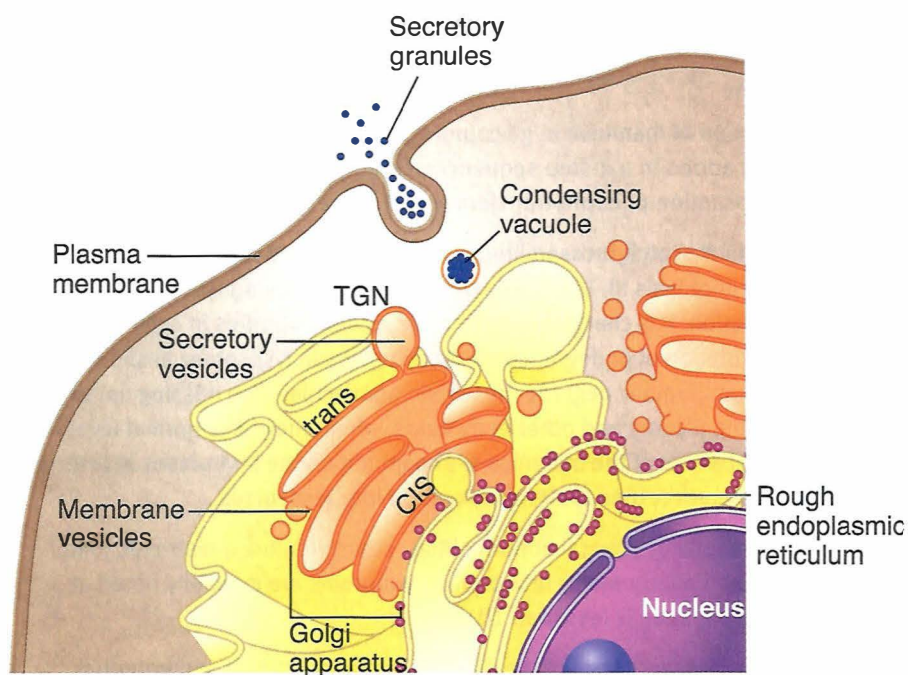

Figure I-1-6. Golgi apparatus

Functions of the Golgi apparatus

Proteins and Lipids

The Golgi apparatus is the site of post-translational modification and sorting of newly synthesized proteins and lipids.

Glycoproteins

Further modification of the carbohydrate moiety of glycoproteins produces complex and hybrid oligosaccharide chains. This determines which proteins remain in the Golgi apparatus or leave the Golgi apparatus to become secretory proteins, lysosomal proteins, or part of the plasma membrane. Two diseases are caused by a breakdown in this process, I-cell disease and hyperproinsulinemia (see Clinical Correlate).

Note

Cis-Golgi:

Entry site of proteins from RER

Medial Golgi:

Glycosylation *trans*-Golgi sorting/distribution

Clinical Correlate

Hyperproinsulinemia is characterized by elevated levels of proinsulin in the serum resulting from the failure of a peptidase to cleave proinsulin to insulin and C-peptide in the Golgi apparatus. The clinical manifestations are similar to those seen in patients with noninsulin-dependent diabetes.

Note

Lysosomal enzymes break down sphingolipids and glycoproteins into soluble products.

Clinical Correlate

Deficient breakdown of sphingolipids is cause of Gaucher, Niemann-Pick, and Tay-Sachs disease.

Clinical Correlate

I-Cell Disease

Phosphorylation of mannose in glycoproteins targets proteins to lysosomes. Phosphate is added in a 2-step sequence of reactions that are catalyzed by *N*-acetylglucosamine-phosphotransferase and *N*-acetylglucosaminidases.

A deficiency in *N*-acetylglucosamine-phosphotransferase results in I-cell disease (mucopolipidosis II), in which a whole family of enzymes is sent to the wrong destination. It is characterized by huge inclusion bodies in cells caused by the accumulation of undegraded glycoconjugates in lysosomes missing the hydrolases that normally degrade these macromolecules. The missing enzymes are found in the plasma and other body fluids, where they have normal levels of activity. **The absence of the mannose-6-phosphate on the hydrolases results in their secretion rather than their incorporation into lysosomes.**

The disease results in skeletal abnormalities, coarse features, restricted joint movements, and psychomotor retardation. Symptoms are generally noted at birth, and the life span is less than 10 years.

A somewhat less severe form of the disease with a later onset and potential survival into adulthood is called pseudo-Hurler polydystrophy.

There is no treatment for either disease, but prenatal diagnosis is available.

Lysosomes

Lysosomes are spherical membrane-enclosed organelles that are approximately 0.5 μm in diameter and contain enzymes required for intracellular digestion (Figure I-1-7).

Lysosomes consist of 2 forms:

- **Primary lysosomes** have not yet acquired the materials to be digested. They are formed by budding from the *trans* side of the Golgi apparatus.
- **Secondary lysosomes** are formed by the fusion of the primary lysosome with the substrate to be degraded and have contents that are in various stages of degradation.

Lysosomes contain approximately 60 hydrolytic enzymes. These include nucleases for degrading DNA and RNA, lipases for degrading lipids, glycosidases for degrading glycoconjugates (glycoproteins, proteoglycans, and glycolipids), proteases and peptidases for degrading proteins, and a variety of phosphatases.

- All lysosomal enzymes are acid hydrolases, with optimal activity at a pH of approximately 5.0.
- The synthesis of the lysosomal hydrolases occurs in the RER; the hydrolases are transferred to the Golgi apparatus, where they are modified and packaged into lysosomes.

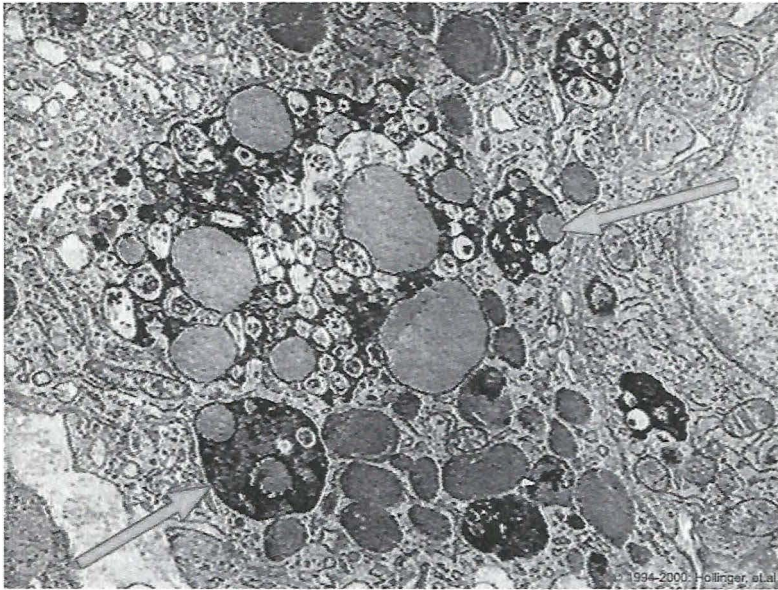

Figure I-1-7. Lysosomes

Peroxisomes

Peroxisomes are a heterogeneous group of small, spherical organelles with a single membrane and a diameter that ranges from approximately 0.15 to 0.5 μm (Figure I-1-8).

Peroxisomes contain a number of enzymes that transfer hydrogen atoms from organic substrates (urate, D-amino acids, and very long chain fatty acids) to molecular oxygen with the formation of hydrogen peroxide. Catalase, the major peroxisomal protein, degrades the hydrogen peroxide to water and oxygen.

Peroxisomal enzymes are synthesized on free polysomes. After translation, the enzymes are incorporated directly into peroxisomes.

Peroxisomes have several functions:

- Synthesis and degradation of hydrogen peroxide
- β -oxidation of very long chain fatty acids ($>\text{C}_{24}$) starts in the peroxisome and proceeds until the carbon chain has been reduced to a length of approximately 10 carbons. Oxidation of the residual 10 carbons is completed in the mitochondria.
- Phospholipid exchange—peroxisomes contain enzymes that convert phosphatidylserine and phosphatidylethanolamine.
- Bile acid synthesis

Clinical Correlate

Peroxisome Deficiency

Several genetic diseases are associated with the impairment or absence of peroxisomes. These patients fail to oxidize very long chain fatty acids and accumulate bile acid precursors. The 4 most common disorders are:

- Zellweger (cerebrohepato renal) syndrome
- Neonatal adrenoleukodystrophy
- Infantile Refsum disease
- Hyperpipecolatemia

Clinical Correlate

Three maternally inherited mitochondrial diseases that affect males more than females:

1. Leber's optic neuropathy
2. Pearson Marrow-Pancreas syndrome
3. Male infertility



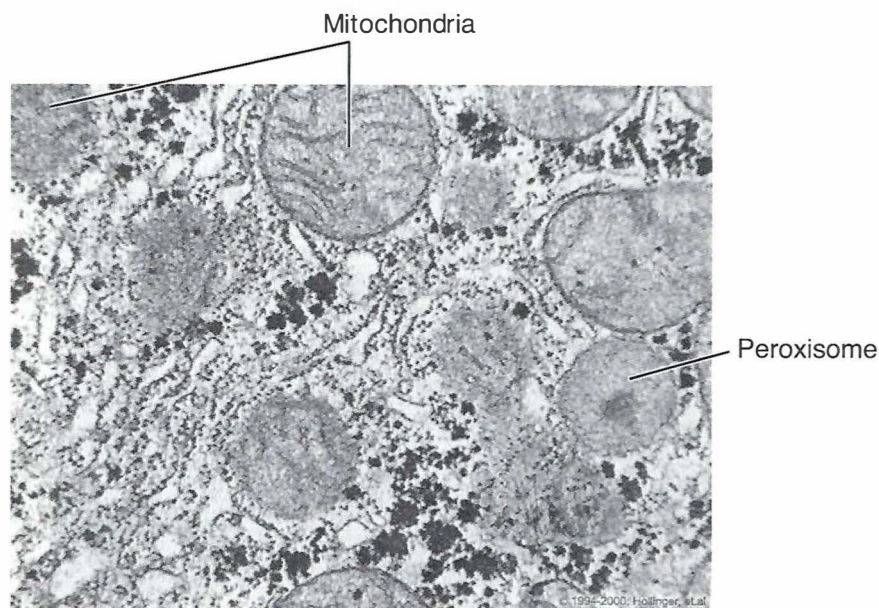

From the IMC, © 2010 DxR Development Group, Inc. All rights reserved.

Figure I-1-8. The Peroxisome

Mitochondria

Mitochondria have 2 membranes. They are about 0.5 μm in width and vary in length from 1 to 10 μm (Figure I-1-9). They synthesize adenosine triphosphate (ATP), contain their own double-stranded circular DNA, and make some of their own proteins. Mitochondria have several compartments.

Outer membrane

The outer membrane is smooth, continuous, and highly permeable. It contains an abundance of porin, an integral membrane protein that forms channels in the outer membrane through which molecules of less than 10 kD can pass.

Inner membrane

The inner membrane is impermeable to most small ions (Na^+ , K^+ , H^+) and small molecules (ATP, adenosine diphosphate, pyruvate). The impermeability is likely related to the high content of the lipid cardiolipin.

- The inner membrane has numerous infoldings, called **cristae**. The cristae greatly increase the total surface area. They **contain the enzymes for electron transport and oxidative phosphorylation**.
- The number of mitochondria and the number of cristae per mitochondrion are proportional to the metabolic activity of the cells in which they reside.

Intermembrane compartment

The intermembrane compartment is the space between the inner and outer membranes. It contains enzymes that use ATP to phosphorylate other nucleotides (creatine phosphokinase and adenylate kinase).

Matrix

The matrix is enclosed by the inner membrane and contains:

- **Dehydrogenases**—oxidize many of the substrates in the cell (pyruvate, amino acids, fatty acids), generating reduced nicotinamide adenine dinucleotide (NADH) and reduced flavin adenine dinucleotide (FADH_2) for use by the electron transport chain and energy generation.
- A **double-stranded circular DNA genome**—encodes a few of the mitochondrial proteins. **Mitochondrial DNA is always inherited from the mother, resulting in the maternal transmission of diseases of energy metabolism.**
- **RNA, proteins, and ribosomes**—although there is some protein synthesis, **most mitochondrial proteins are synthesized in the cytoplasm and are transferred into the mitochondria.**
- **Intramitochondrial granules**—contain calcium and magnesium. Their function is not known, but it is believed that they may represent a storage site for calcium.



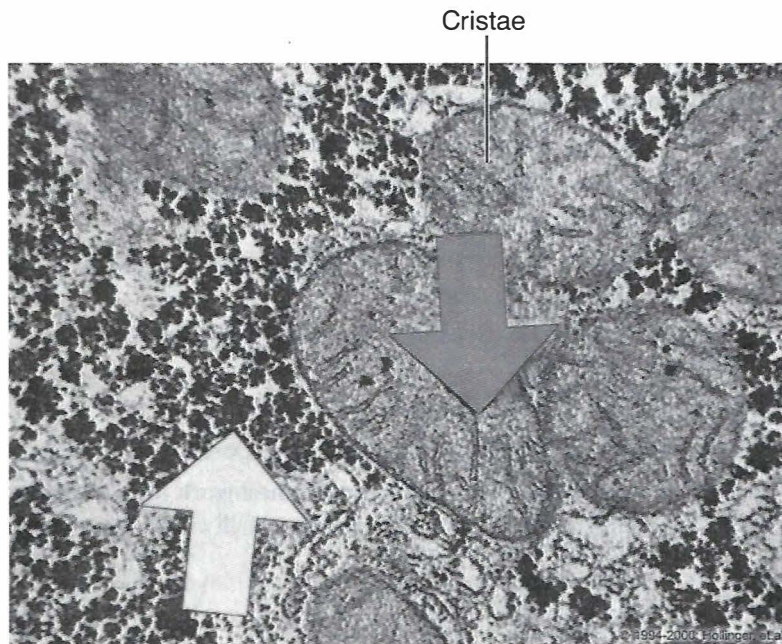

From the IMC, © 2010 DxR Development Group, Inc. All rights reserved.

Figure I-1-9. Mitochondria

CYTOSKELETAL ELEMENTS

Microfilaments

Microfilaments are actin proteins. They are composed of globular monomers of G-actin that polymerize to form helical filaments of F-actin. Actin polymerization is ATP dependent. The F-actin filaments are 7-nm-diameter filaments that are constantly ongoing assembly and disassembly. F-actin has a distinct polarity. The barbed end (the plus end) is the site of polymerization and the pointed end is the site of depolymerization. Tread milling is the balance in the activity at the 2 ends.

In conjunction with myosin, actin microfilaments provide contractile and motile forces of cells including the formation of a contractile ring that provides a basis for cytokinesis during mitosis and meiosis. Actin filaments are linked to cell membranes at tight junctions and at the zonula adherens, and form the core of microvilli.

Intermediate Filaments

Intermediate filaments are 10-nm-diameter filaments that are usually stable once formed. These filaments provide structural stability to cells. There are 4 groups of intermediate filaments:

- **Type I** is keratins. Keratins are found in all epithelial cells.
- **Type II** is intermediate filaments comprising a diverse group.
 - Desmin is found in skeletal, cardiac, and gastrointestinal (GI) tract smooth muscle cells.
 - Vimentin is found in most fibroblasts, fibrocytes, endothelial cells, and vascular smooth muscle.
 - Glial fibrillary acidic protein is found in astrocytes and some Schwann cells.
 - Peripherin is found in peripheral nerve axons.
- **Type III** is intermediate filaments forming neurofilaments in neurons.
- **Type IV** is 3 types of lamins which form a meshwork rather than individual filaments inside the nuclear envelope of all cells.

Microtubules

Microtubules consist of 25-nm-diameter hollow tubes. Like actin, microtubules are undergoing continuous assembly and disassembly. They provide “tracks” for intracellular transport of vesicles and molecules. Such transport exists in all cells but is particularly important in axons. Transport requires specific ATPase motor molecules; **dynein** drives retrograde transport and **kinesin** drives anterograde transport. Microtubules are found in **true cilia and flagella**, and utilize dynein to convey motility to these structures. Microtubules form the mitotic spindle during mitosis and meiosis.

CELL ADHESION MOLECULES

Cell adhesion molecules are surface molecules that allow cells to adhere to one another or to components of the extracellular matrix. The expression of adhesion molecules on the surface of a given cell may change with time, altering its interaction with adjacent cells or the extracellular matrix.

Clinical Correlate

A first step in the invasion of malignant cells through an epithelium results from a loss of expression of cadherins that weakens the epithelium.

Clinical Correlate

Changes in intermediate filaments are evident in neurons in Alzheimer’s disease and in cirrhotic liver diseases.

Clinical Correlate

Colchicine prevents microtubule polymerization and is used to prevent neutrophil migration in gout. Vinblastine and vincristine are used in cancer therapy because they inhibit the formation of the mitotic spindle.

Cadherin and selectin are adhesion molecules that are **calcium ion-dependent**. The extracellular portion binds to a cadherin dimer on another cell (trans binding). The cytoplasmic portions of cadherins are linked to cytoplasmic actin filaments by the catenin complex of proteins.

Integrins are adhesion molecules that are **calcium-independent**. They are trans-membrane surface molecules with extracellular domains which bind to fibronectin and laminin, that are components of extracellular basement membrane. The cytoplasmic portions of integrins bind to actin filaments. Integrins form a portion of hemidesmosomes but are also important in interactions between leukocytes and endothelial cells.

CELL SURFACE SPECIALIZATIONS

Cell Adhesion

A cell must physically interact via cell surface molecules with its external environment, whether it be the extracellular matrix or **basement membrane**. The basement membrane is a sheet-like structure underlying virtually all epithelia, which consists of **basal lamina** (made of type IV collagen, glycoproteins [e.g., laminin], and proteoglycans [e.g., heparin sulfate]), and **reticular lamina** (composed of reticular fibers). Cell junctions anchor cells to each other, seal boundaries between cells, and form channels for direct transport and communication between cells. The 3 types of junctional complexes include **anchoring**, **tight**, and **gap junctions**.

Cell Junctions

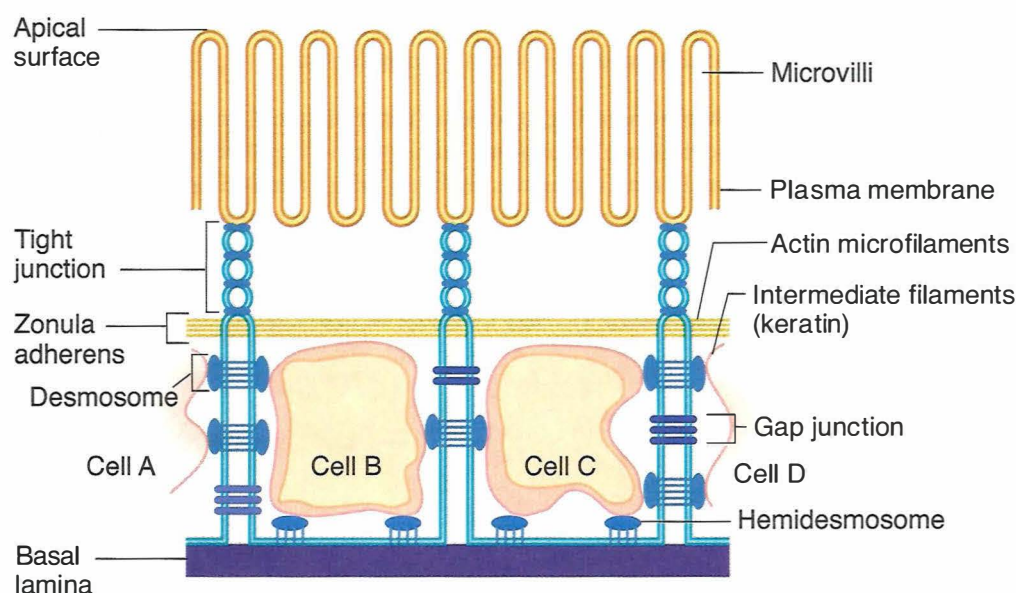

Figure I-1-10. Junctions

Clinical Correlate

Pemphigus Vulgaris (autoantibodies against desmosomal proteins in skin cells)

- Painful flaccid bullae (blisters) in oropharynx and skin that rupture easily
- Postinflammatory hyperpigmentation
- Treatment: corticosteroids

Bullous Pemphigoid (autoantibodies against basement-membrane hemidesmosomal proteins)

- Widespread blistering with pruritus
- Less severe than pemphigus vulgaris
- Rarely affects oral mucosa
- Can be drug-induced (e.g., middle-aged or elderly patient on multiple medications)
- Treatment: corticosteroids

Tight junctions (zonula occludens) function as barriers to diffusion and determine cell polarity. They form a series of punctate contacts of adjacent epithelial cells near the apical end or luminal surface of epithelial cells. The major components of tight junctions are occludins (ZO-1,2,3) and claudin proteins. These proteins span between the adjacent cell membranes and their cytoplasmic parts bind to actin microfilaments.

Zonula adherens forms a belt around the entire apicolateral circumference of the cell, immediately below the tight junction of epithelium. Cadherins span between the cell membranes. Like the tight junctions immediately above them, the cytoplasmic parts of cadherins are associated with actin filaments.

Desmosomes (macula adherens) function as anchoring junctions. Desmosomes provide a structural and mechanical link between cells. Cadherins span between the cell membranes of desmosomes and internally desmosomes are anchored to intermediate filaments in large bundles called tonofilaments.

Hemidesmosomes adhere epithelial cells to the basement membrane. The basement membrane is a structure that consists of the basal membrane of a cell and 2 underlying extracellular components, the basal lamina and the reticular lamina. The basal lamina is a thin felt-like extracellular layer composed of predominantly of type IV collagen associated with laminin, proteoglycans, and fibronectin that are secreted by epithelial cells. Fibronectin binds to integrins on the cell membrane, and fibronectin and laminin in turn bind to collagen in the basal lamina. Internally, like a desmosome, the hemidesmosomes are linked to intermediate filaments. Below the basal lamina is the reticular lamina, composed of reticular fibers.

Through the binding of extracellular components of hemidesmosomes to integrins, and thus to fibronectin and laminin, the cell is attached to the basement membrane and therefore to the extracellular matrix components outside the basement membrane. These interactions between the cell cytoplasm and the extracellular matrix have implications for permeability, cell motility during embryogenesis, and cell invasion by malignant neoplasms.

Gap junctions (communicating junctions) function in cell-to-cell communication between the cytoplasm of adjacent cells by providing a passageway for ions such as calcium and small molecules such as cyclic adenosine monophosphate (cAMP). The transcellular channels that make up a gap junction consist of connexons, which are hollow channels spanning the plasma membrane. Each connexon consists of 6 connexin molecules. Unlike other intercellular junctions, gap junctions are not associated with any cytoskeletal filament.



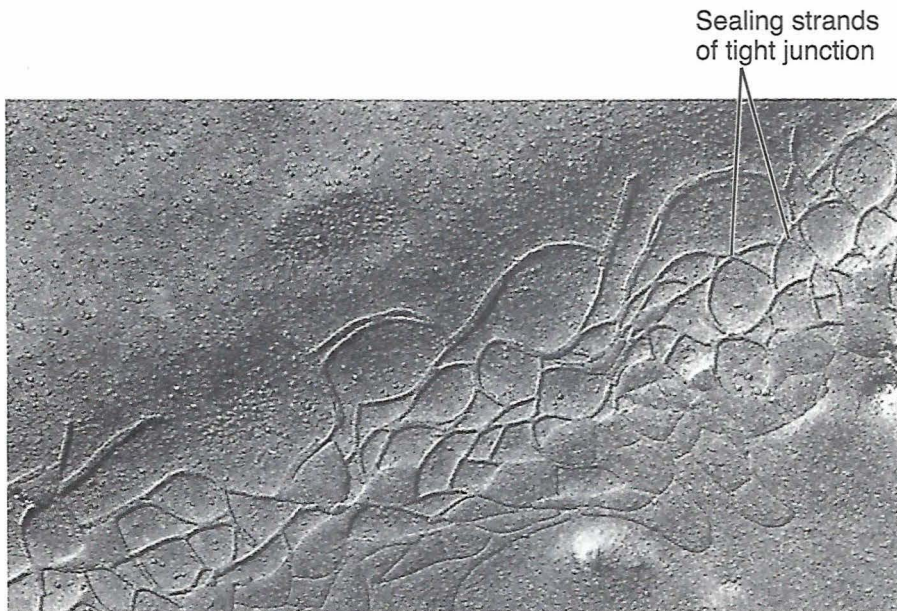

Copyright Lippincott Williams & Wilkins. Used with permission.

Figure I-1-11. Freeze-fracture of tight junction

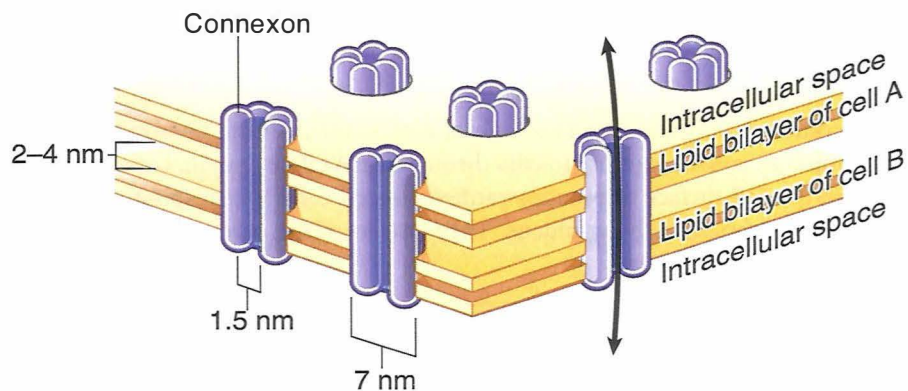

Figure I-1-12. Gap junction

Gap junctions—direct passage for small particles and ions between cells via **connexon** channel proteins

Microvilli

Microvilli contain a core of actin microfilaments and function to increase the absorptive surface area of an epithelial cell. They are found in columnar epithelial cells of the small and large intestine, cells of the proximal tubule of the kidney and on columnar epithelial respiratory cells.

Stereocilia are long, branched microvilli that are found exclusively in the male reproductive tract (e.g., epididymis).

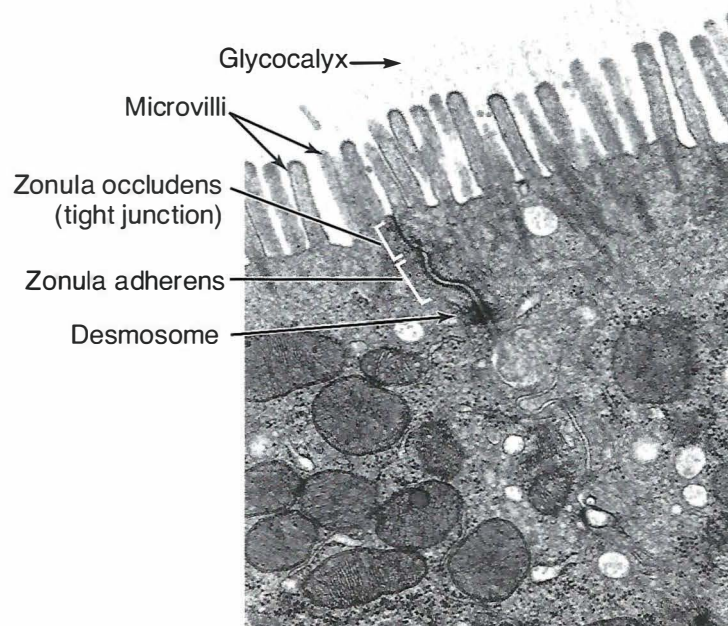

Figure I-1-13. Apical cell surface/cell junctions

Cilia

Cilia contain 9 peripheral pairs of microtubules and 2 central microtubules. The microtubules convey motility to cilia through the ATPase dynein. Cilia bend and beat on the cell surface of pseudostratified ciliated columnar respiratory epithelial cells to propel overlying mucus. They also form the core of the flagella, the motile tail of sperm cells.

Clinical Correlate

Kartagener syndrome is characterized by immotile spermatozoa and infertility. It is due to an absence of dynein that is required for flagellar motility. It is usually associated with chronic respiratory infections because of similar defects in cilia of respiratory epithelium.



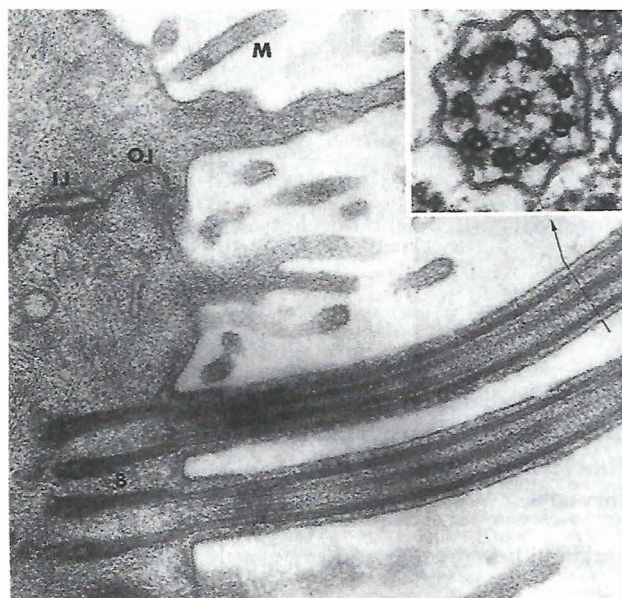

B = Basal body
IJ = Intermediate junction
M = Microvillus
OJ = Occluding junction

Copyright Lippincott Williams & Wilkins. Used with permission.

Figure I-1-14. Cilia

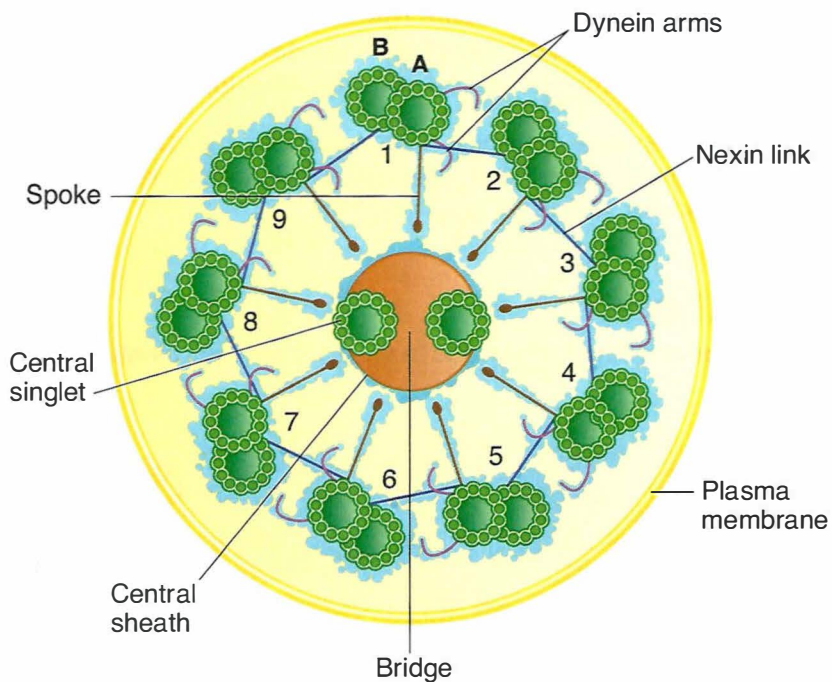

Figure I-1-15. Structure of the axoneme of a cilium

EPITHELIUM

Hematoxylin-and-Eosin Staining

The most common way to stain tissues for viewing in the light microscope is to utilize hematoxylin-and-eosin (H&E) staining.



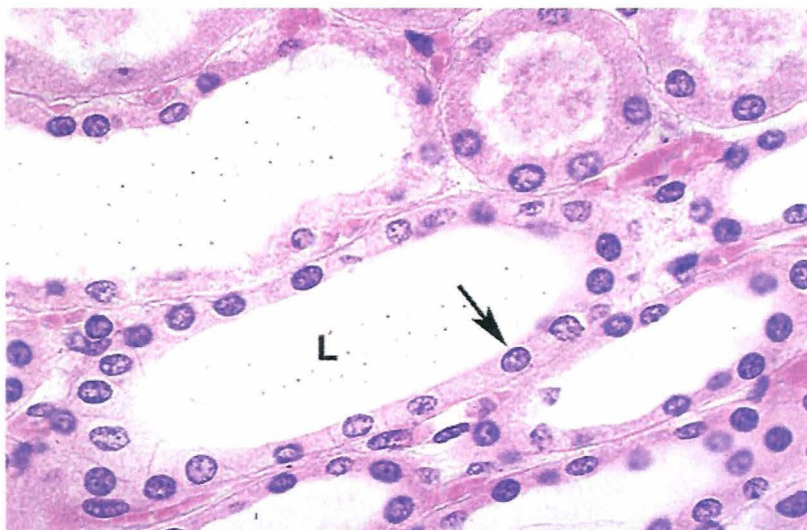

Copyright McGraw-Hill Companies. Used with permission.

Figure I-1-16. Kidney tubule simple cuboidal epithelium (arrow) stained with H&E, L-lumen

Hematoxylin is a blue dye which stains basophilic substrates that are the acidic cellular components such as DNA and RNA. Hematoxylin stains nuclei blue, and may tint the cytoplasm of cells with extensive mRNA in their cytoplasm.

Eosin is a pink-to-orange dye which stains acidophilic substrates such as basic components of most proteins. Eosin stains the cytoplasm of most cells and many extracellular proteins, such as collagen, pink.

Epithelial Types

Simple columnar epithelium is found in the small and large intestine.

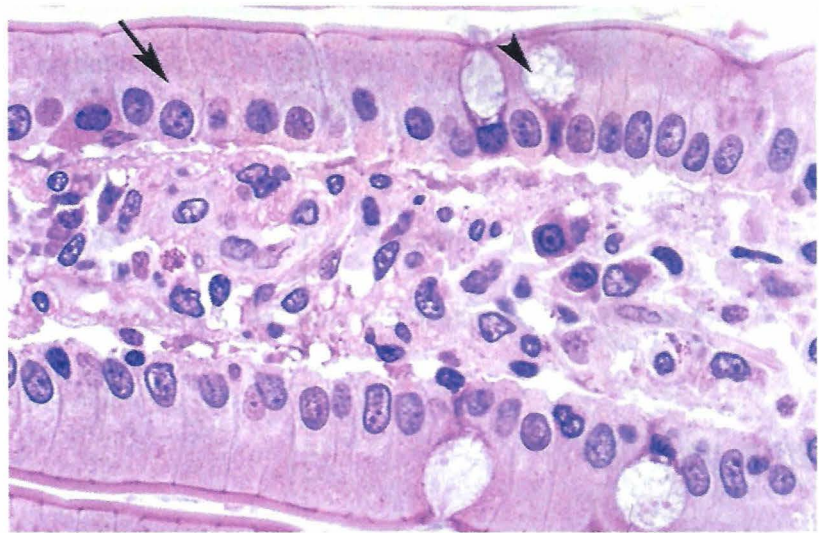

Copyright McGraw-Hill Companies. Used with permission.

Figure I-1-17. Small Intestine Simple Columnar Epithelium

Enterocytes (arrow), Goblet cells (arrowhead)

Simple squamous epithelium forms an endothelium that lines blood vessels, a mesothelium that forms part of a serous membrane or forms the epithelium lining of the inside of the renal glomerular capsule.



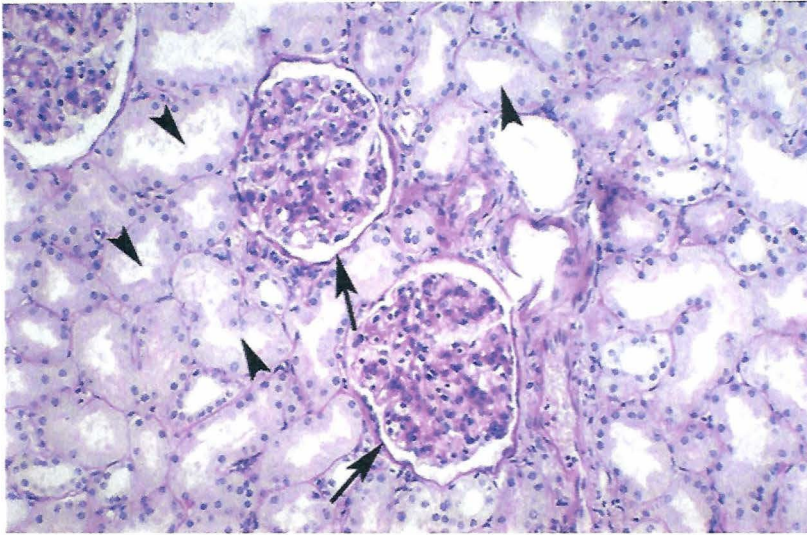

Copyright McGraw-Hill Companies. Used with permission.

Figure I-1-18. Kidney simple squamous epithelium (arrows), simple cuboidal epithelium (arrowheads)

Pseudostratified columnar epithelium is found in the nasal cavity, trachea, bronchi, and epididymis.



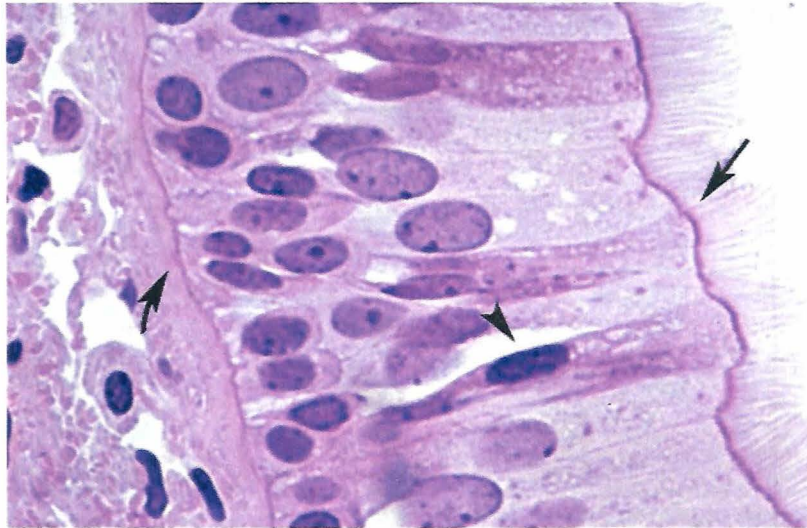

Copyright McGraw-Hill Companies. Used with permission.

Figure I-1-19. Trachea pseudostratified columnar epithelium with true cilia (arrow) and goblet cells (arrowhead), basement membrane (curved arrow)

Transitional epithelium is found in the ureter and bladder.



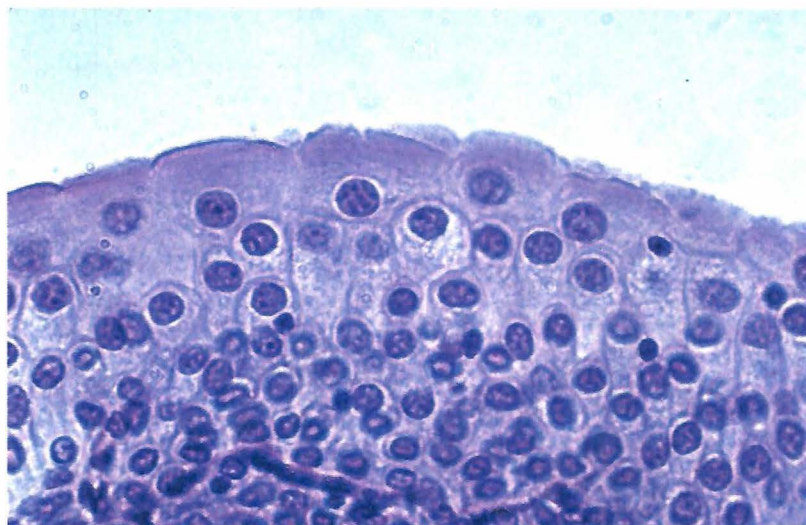

Copyright McGraw-Hill Companies. Used with permission.

Figure I-1-20. Bladder Transitional Epithelium

Stratified squamous epithelium is found in the oral cavity, pharynx, and esophagus (non-keratinized) and in the skin (keratinizing).



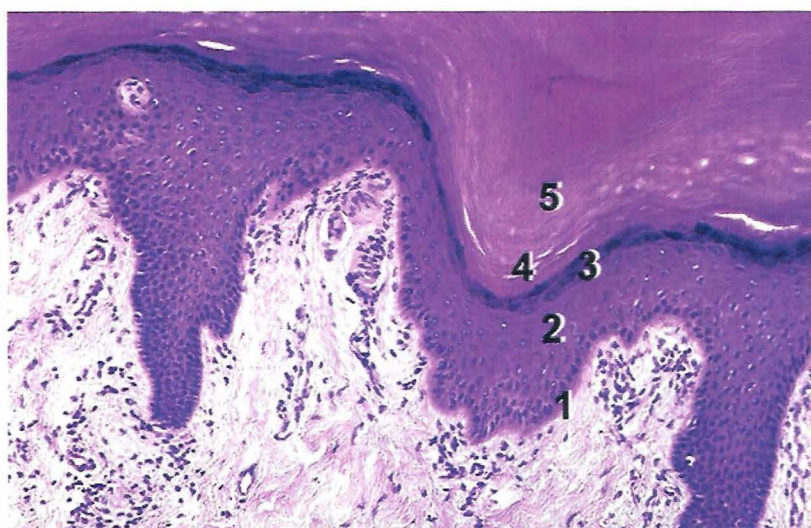

Copyright McGraw-Hill Companies. Used with permission.

Figure I-1-21. Stratified Squamous Epithelium (Thick Skin)

- (1) stratum basale (2) stratum spinosum (3) stratum granulosum
(4) stratum lucidum (5) stratum corneum

Simple cuboidal epithelium is the epithelium of the renal tubules and the secretory cells of salivary gland acini.

Stratified cuboidal epithelium is found in the ducts of salivary glands.

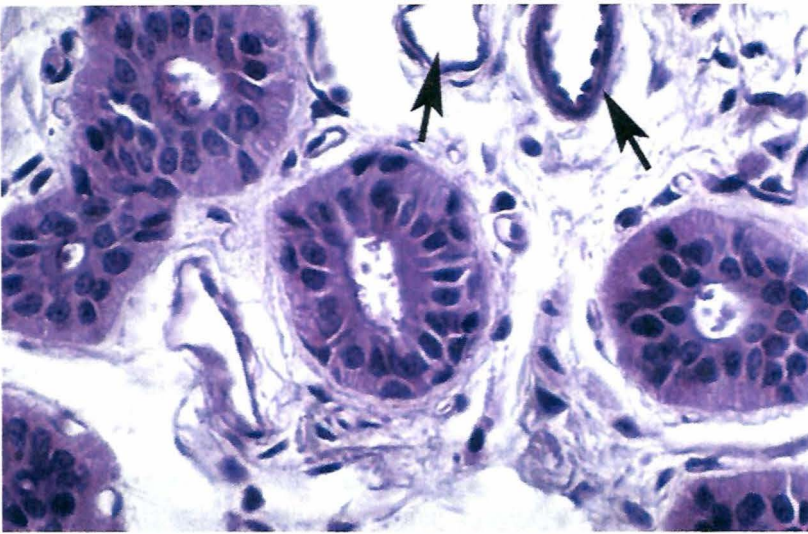

Copyright McGraw-Hill Companies. Used with permission.

Figure I-1-22. Ducts of salivary gland with stratified cuboidal epithelium small blood vessels with endothelium and smooth muscle (arrows)

Glands

- **Unicellular glands** are goblet cells found in the respiratory and GI epithelium.
- **Multicellular glands** may be exocrine (such as a salivary gland) or endocrine (as in the thyroid gland). All multicellular glands have tubules or acini formed mainly by a simple cuboidal epithelium. Only exocrine glands have ducts, which serve as conduits for glandular secretions to a body surface or to a lumen.



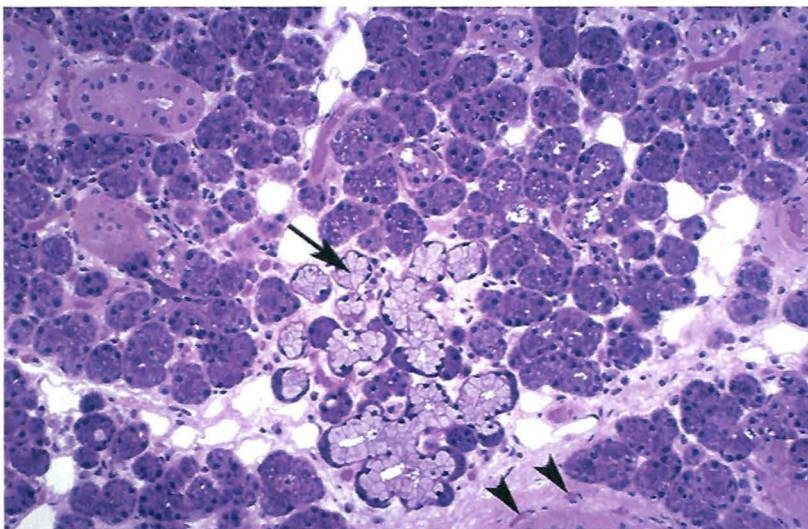

Copyright McGraw-Hill Companies. Used with permission.

Figure I-1-23. Submandibular gland

This gland is a mixed salivary gland with mucus acini (arrow) and darker staining serous acini; small blood vessels (arrowheads)

Chapter Summary

- Cell components include the nucleus, cytoplasm, cytoskeleton, and cell surface.

The Nucleus

- The **nucleus** consists of a nuclear envelope, lamina, nucleolus, and chromatin.
- Phosphorylation of the **lamina** during prophase of mitosis initiates nuclear disassembly into small vesicles.
- The **nucleolus** assembles ribosomes and synthesizes ribosomal RNA. The nucleolus has a fibrillar center that contains nontranscribed DNA.
- **Chromatin** is a complex of DNA, histone, and nonhistone proteins. DNA exists in 3 forms: B DNA, Z DNA, and A DNA. Histone proteins are positively charged and complex with DNA to form nucleosomes and solenoid fibers. Nonhistone proteins are neutral and perform diverse functions such as DNA repair, replication, transcription, and regulation of chromatin function. There are 2 forms of chromatin: euchromatin, which is transcriptionally active; and heterochromatin, which is transcriptionally inactive. Ten percent of chromatin is in the form of heterochromatin. The Barr body (inactive X chromosome) is heterochromatin.

The Cytoplasm

- The **cytoplasm** contains ribosomes, endoplasmic reticulum, Golgi apparatus, lysosomes, peroxisomes, mitochondria, and matrix.
- **Ribosomes** are composed of rRNA and protein. Large ribosomal units are synthesized in the nucleolus, whereas small ones are synthesized in the nucleus. Polysomes are formed from ribosomes associating with a single mRNA strand. There are 2 kinds of polysomes: free and membrane-bound. The former synthesize proteins destined for the nucleus, peroxisomes, or mitochondria. The latter form secretory proteins, lysosomal enzymes, and membrane proteins.
- **Endoplasmic reticulum** exists in 2 forms: smooth and rough. **Smooth endoplasmic reticulum** (SER) lacks ribosomes. It is involved in detoxification reactions—hydroxylation, via cytochrome P450, and conjugation. It forms glucose from glycogen via membrane-bound enzyme glucose-6 phosphatase and lipolysis by releasing fatty acid from triglyceride. Other products made here include phospholipids, lipoproteins, and sterols. SER in striated muscle is known as sarcoplasmic reticulum. Calcium ions are sequestered and released here. **Rough endoplasmic reticulum** (RER) contains ribosomes that synthesize proteins that are delivered to Golgi apparatus, lysosomes, and plasma membrane.
- **Lysosomes** are classified as primary or secondary. The latter are formed by fusion of the former with either phagosomes or cellular organelles. Lysosomes contain approximately 60 hydrolytic enzymes, all of which are acidic. They degrade DNA, RNA, lipids, glycoproteins, proteins, and phosphatases.

(Continued)

Chapter Summary (*Cont'd*)

- **Peroxisomes** are organelles that synthesize and degrade hydrogen peroxide, initiate β oxidation of very long-chain fatty acids, synthesize bile and exchange of phospholipid.
- **Mitochondria** are organelles bounded by 2 membranes—an outer and inner membrane. The inner membrane contains enzymes for electron transport and oxidative phosphorylation.
- **Mitochondrial matrix** contains dehydrogenases and mitochondrial DNA, which is always inherited from the mother. Thus, transmission of diseases of energy metabolism is from the mother. **Intramitochondrial granules** contain calcium and magnesium and are probably stored here. The **cytoskeleton** is a supportive network that contains microtubules, intermediate filaments, and microfilaments. Assembly of microtubules is important for spindle formation. Intermediate filaments contain tissue-specific proteins. Microfilaments are composed of actin.

Cell Surface

- Important cell-surface modifications include the basal and reticular lamina, tight junctions, desmosomes, gap junctions, microvilli, and cilia.

Connective Tissue

2

Connective tissue (CT) provides support for parenchymal cells (epithelial and other functional cell types) that carry out the specific tissue and organ functions. Parenchymal cells are not only attached to and supported by connective tissue, they also have active mechanical, chemical, and other interactions between parenchymal cells and components of the connective tissue. CT is comprised of support cells, guest cells, and their associated extracellular matrix (ECM) or ground substance.



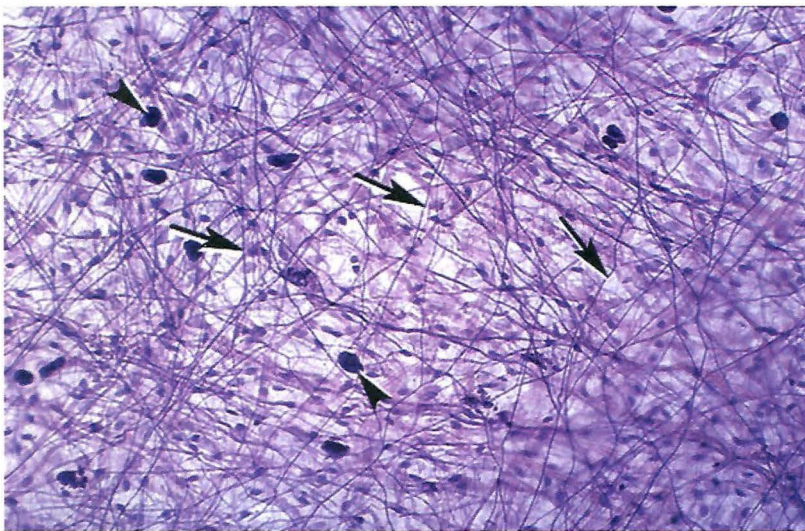

Copyright McGraw-Hill Companies. Used with permission.

Figure I-2-1. Loose connective tissue (LCT)

LCT contains collagen fibers and elastic fibers (arrows); mast cells are one type of CT permanent guest cell (arrowheads)

SUPPORT CELLS

Support cells include fibroblasts, myofibroblasts, chondroblasts, and osteoblasts and their derivatives, adipocytes.

Fibroblasts are the principle cells that produce collagen, and are also thought to have a role in the ordering of collagen fibrils and fibers in the ECM through attachment of the extracellular collagen to fibroblast membranes. Fibroblasts are more resistant to injury than most other cell types and are crucial in the response to injury.

Myofibroblasts share many of the features of fibroblasts (and may be derived from them), but additionally contain actin microfilaments and myosin thick filaments, adding an intrinsic ability of cell contraction. This is critical in reshaping tissue as it repairs after injury.

Note

There are 2 types of CT proper: loose and dense. Dense CT may be regular or irregular.

There are 4 types of special CT: adipose, cartilage, bone, and bone marrow.

Note**Tissue-specific macrophages:**

Kupffer cells—liver

Osteoclasts—bone

Microglia—CNS

Chondroblasts and chondrocytes produce the type II collagen in cartilage. Cartilage covers the articular surfaces of bones, and is found in the ears, nose, larynx, and tracheobronchial tree.

Osteoblasts and osteocytes produce the type I collagen in bone, along with other components of bone ECM (osteoid).

Adipocytes are the principal support cell in fat (adipose tissue) and may be found in other organs as well. There are 2 basic types of fat cells. In the adult, all or most fat is white fat or unilocular fat. A single adipocyte contains a single huge vacuole of fat (not membrane-bound), which pushes and flattens the cell nucleus to one side. Adipose cells have a surrounding external lamina and type III reticulin collagen fibers are found between the adipocytes. Brown fat or multilocular fat is a second type of fat found in fetuses and neonates (occasionally in small amounts in adults) that is composed of adipocytes with multiple small vacuoles of fat and with a round central nucleus. This type of fat is thought to be important in generating heat in the newborn.

PERMANENT GUEST CELLS

The **permanent guest cells** are macrophages and mast cells.

Macrophages (histiocytes) are phagocytic cells derived from bone marrow monocytes, which can leave the bloodstream, enter tissues, and remain there for long periods. Macrophages are motile, (they can move within the tissue), are phagocytic, and are a source of metalloproteinases, which can break down ECM components. They can process and present antigens to cells of the immune system, either locally or by travelling to distant sites of immune cell accumulation. Tissue macrophages can resemble fibroblasts.



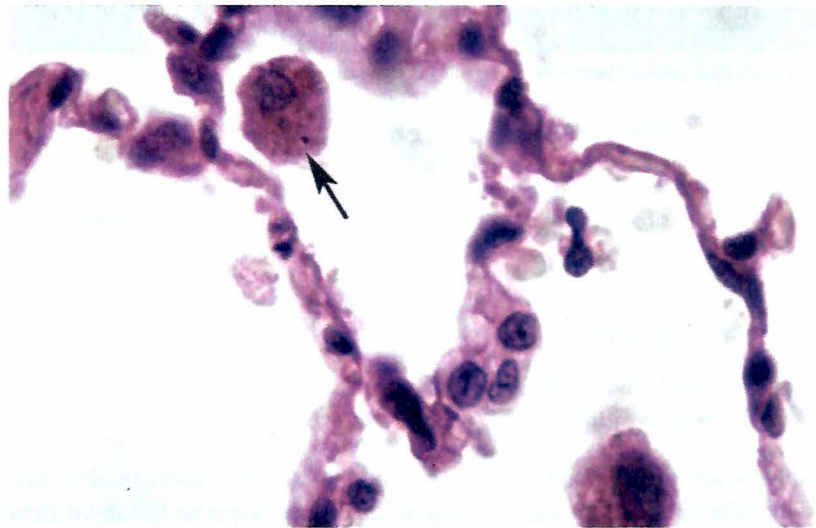

Copyright McGraw-Hill Companies. Used with permission.

Figure I-2-2. Alveolar macrophage (arrow) is a second type of permanent guest cell in connective tissue

Mast cells are closely related but not derived from blood basophils, and store inflammatory mediators such as histamine that have an early role in response to tissue injury, particularly immune mediated injury associated with immediate hypersensitivity reactions. IgE bound to the surface membrane of the mast cells mediates these reactions. Morphologically, mast cells contain large, membrane bound granules of their inflammatory mediators, which can best be visualized with special stains in the light microscope.

TRANSIENT CELLS

Transient cells migrate into connective tissue from the blood and include lymphocytes, plasma cells, neutrophils, eosinophils, basophils, and monocytes.

EXTRACELLULAR MATRIX

The **extracellular matrix** consists of fibrillar proteins (collagen, elastin, fibrillin, fibronectin), proteoglycans that are associated with water and form a gel matrix, and glycoproteins that form structural proteins and include laminin, entactin, and tenascin.

Fibrillar proteins are derived from soluble precursors synthesized and secreted by support cells of the CT. The most abundant is **collagen**, but various connective tissues may also have a variable content of elastin and fibrillin, and fibronectin, which help to anchor cells to basal lamina.

Collagen is produced by fibroblasts and myofibroblasts. The initial collagen molecule is a triple helix of chains, which are tightly bound and which exclude water from the helix (hydrophobic), thereby allowing very tight packing of the molecules. The molecule undergoes glycosylation and hydroxylation of various amino acids, resulting in procollagen. Procollagen is secreted into the extracellular space, where extracellular peptidases (also of fibroblast origin) cleave off a portion of the molecule to produce tropocollagen. Tropocollagen then self assembles into larger fibrils, which are visible with the electron microscope. Depending on the type of collagen and the tissue, fibrils may assemble into even larger collagen fibers, which can be visible with the light microscope. Collagen provides tensile strength to tissue.

Clinical Correlate

IgE-sensitized mast cells degranulate during hypersensitivity reactions (asthma, hay fever, eczema). The release of histamine during asthma causes difficulty breathing.

Table I-2-1. Collagen Synthesis

Collagen is a structural protein composed of a triple helix of amino acid chains containing a repeating tripeptide Gly-X-Y-Gly-X-Y, where the unique amino acids **hydroxyproline** and **hydroxylysine** are frequently found in the X position. Hydroxylation of proline and lysine requires ascorbate (vitamin C), deficiency of which leads to scurvy.



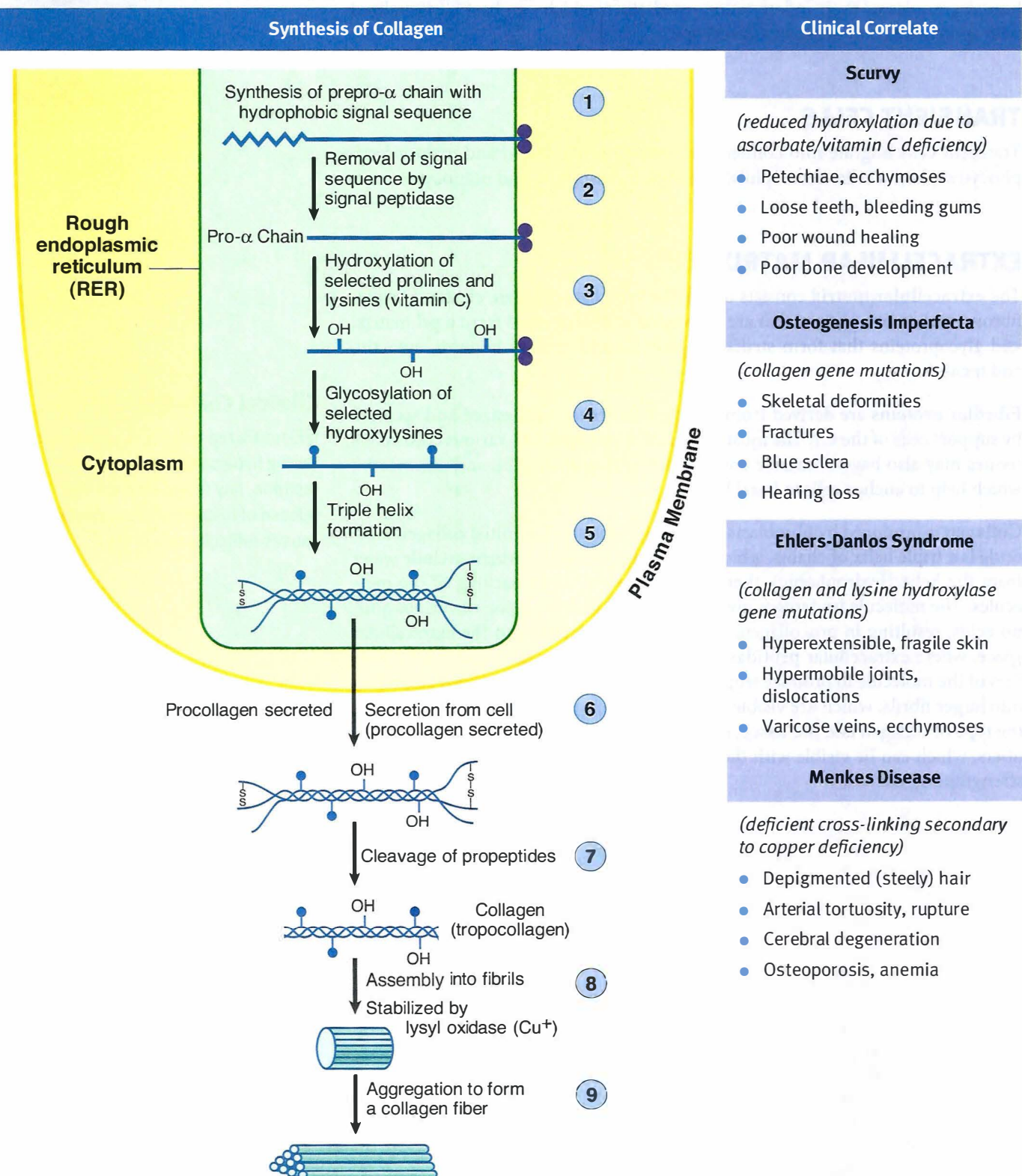

There are at least 25 different collagen chain types, and they can combine to produce at least 19 different collagens. Some form fibrils, others are associated with but are not the backbone of the fibrils, and yet others form a felt-like mesh rather than fibrils. An abbreviated list of the most important ones includes:

- **Type I collagen** is found in skin, tendon, ligaments, bone, and cornea. Most of the body's collagen is Type I.



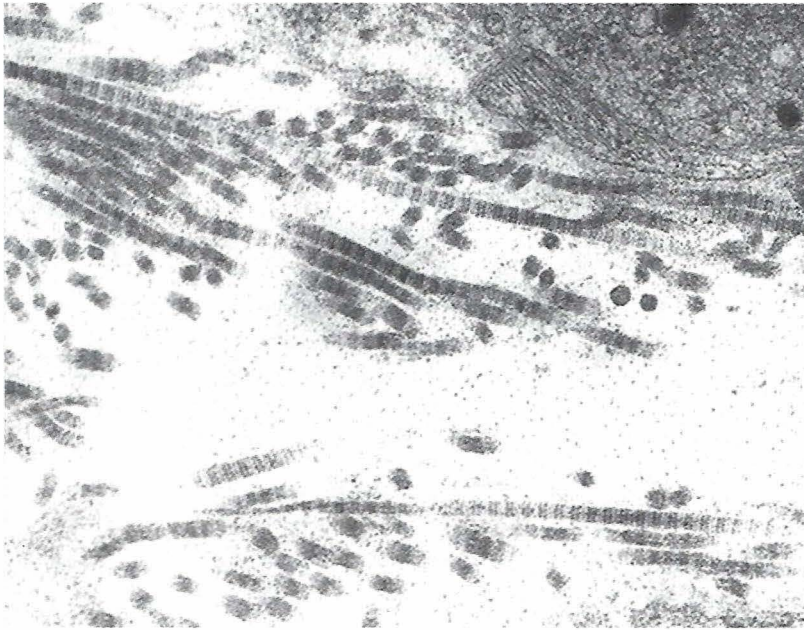

Copyright McGraw-Hill Companies. Used with permission.

Figure I-2-3. Collagen fibers with a banding pattern with repeating units of 64 nm in length.

- **Type II collagen** is found in cartilage, intervertebral discs, and vitreous body of the eye.
- **Type III collagen** is found in blood vessels, and forms reticular fibers in various organs and tissues.
 - Links the basal lamina of cells to the underlying ECM in many tissues.
 - Comprises the main supporting fibers in the ECM surrounding the parenchymal cells of lymphoid (lymph node and spleen) organs, bone marrow, and liver
- **Type IV collagen** is found in the basal lamina.

Clinical Correlate

Type III is the first collagen type synthesized in wound healing, and is then replaced by type I.

Clinical Correlate

In Marfan syndrome, elastic tissue is weakened.

- Ocular defects include myopia and detached lens.
- Skeletal defects are long arms, legs, fingers, and scoliosis.
- Cardiovascular defects are mitral valve prolapse and dilated aorta.



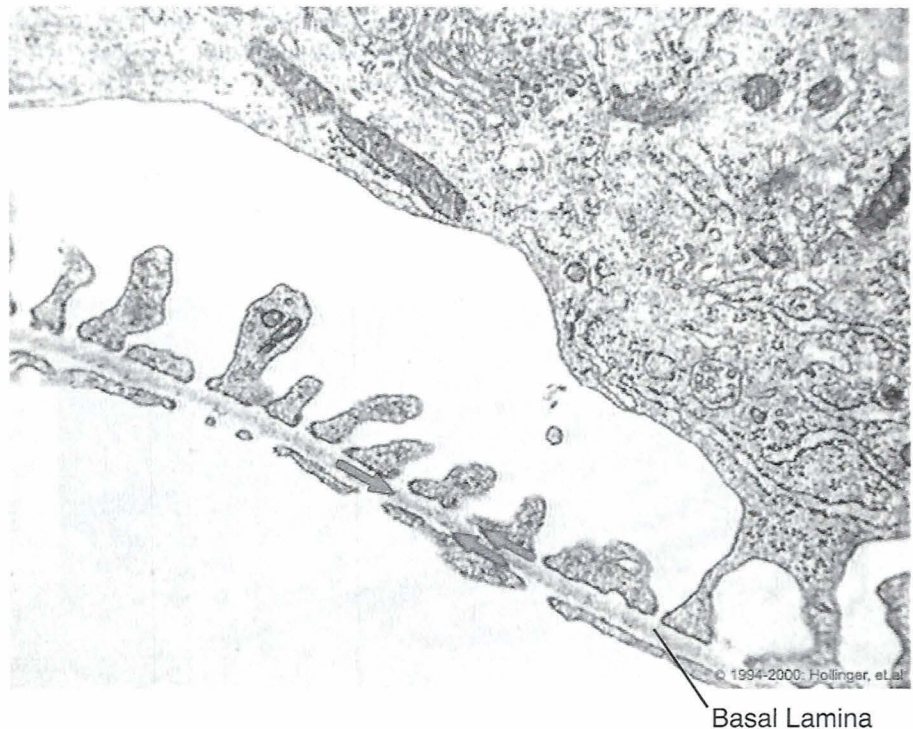

Figure I-2-4. Basal lamina

Collagen fibers in connective tissue can have a highly variable disposition, forming **loose irregular**, **dense regular**, or **dense irregular connective tissue**. Loose irregular connective tissue is found in the submucosa of many organs and the papillary dermis of the skin. Dense regular connective tissue is highly ordered and may be organized in larger parallel bundles in tendons or in other ordered arrangements such as bone and cornea. Dense irregular connective tissue is found in the dermis and capsules of various organs.

Elastic fibers are composed of elastin and fibrillin, 2 types of fibrillar proteins secreted by connective tissue supporting cells. They form fibers, which provide elasticity or resilience to tissues, meaning that they will return to their resting length after stretch. Elastic fibers are especially prominent in the dermis of the skin, the walls of blood vessels, especially arteries, and the lung.

Reticular fibers contain type III collagen and form capsules and stroma of lymphatic tissues, bone marrow, and the liver.

Fibronectin is another fibrillar protein in the extracellular matrix, again comprised of insoluble monomers secreted by connective tissue cells. Fibronectin can bind to collagen and other matrix components, as well as to cell-surface receptors, including epithelial cells, and therefore are important in the interactions of cells with matrix. There is another soluble form of fibronectin found in blood plasma, which has a role in blood clotting, wound healing and phagocytosis of bacteria.

Proteoglycans consist mostly of long unbranched glycosaminoglycans (GAGs) linked to a protein core. GAGs are highly negatively charged, due to many sulfated residues, attract positively charged cations around them. Proteoglycans form aggregates by being linked to a hyaluronan molecule by a linker protein. There are 5 major classes of glycosaminoglycans. They include hyaluronic acid (the only

one that does not form proteoglycans), chondroitin sulfate, dermatan sulfate, keratan sulfate and heparan sulfate. The major components of ECM include a gel formed by the interaction of water with proteoglycan aggregates. This gel resists compressive forces and provides a medium through which water soluble compounds can diffuse such as between blood vessels and parenchymal cells, including ions, nutrients, metabolites, growth factors, hormones, etc.

Glycoproteins have a relatively greater content of protein compared to proteoglycans. Laminin, entactin, and tenascin are non-filamentous structural glycoproteins in the ECM.

- Laminin is a component of the basement membrane of most epithelial and endothelial cells.
- Laminin binds integrins of the cell membrane and link the cell membrane to the basal lamina via entactin, which links laminin to the type IV collagen of the basal lamina.
- Tenascin is another important adhesion molecule in the cell.

If these 2 conditions are not present, fibroblasts replace the damaged parenchyma with scar tissue. Fibroblasts can be stimulated to proliferate and produce large amounts of extracellular collagen to fill in the defect. In either case, in regeneration or scar formation, macrophages clear away any debris of damaged cells and ECM components. Macrophages may already reside in the tissue or can be recruited from the blood stream. The recruitment, proliferation, and function of cells involved in wound healing is directed by the sequential expression and suppression of various growth factors and inflammatory mediators.

Clinical Correlate

If an organ is damaged, it may be able to restore itself through regeneration totally or nearly to the state it was in prior to injury. Regeneration requires a resident population of parenchymal cells able to replace lost ones, either stem cells or differentiated cells that still have the ability to proliferate.

Regeneration requires an intact underlying connective tissue support network, including an intact basal lamina, to guide the organization of newly formed parenchymal cells.

Chapter Summary

- Connective tissue (CT) provides support for parenchymal cells (epithelial and other functional cell types) that carry out the specific tissue and organ functions.
- Connective tissue is comprised of support cells, guest cells, and their associated extracellular matrix (ECM) or ground substance. **Support cells** include fibroblasts, myofibroblasts, chondroblasts, osteoblasts and their derivatives, adipocytes. The **permanent guest cells** are macrophages and mast cells.
- The **extracellular matrix** consists of fibrillar proteins (collagen, elastin, fibrillin, fibronectin), proteoglycans that are associated with water and form a gel matrix, and glycoproteins that form structural proteins and include laminin, entactin, and tenascin.
- **Fibrillar proteins** are mainly **collagen**, but various connective tissues may also have a variable content of elastin and fibrillin, and fibronectin, which help to anchor cells to basal lamina. **Collagen** is produced by fibroblasts and myofibroblasts.
- Type I collagen is found in skin, tendon, ligaments, bone, and cornea.
- Most of the body's collagen is type I. Type II collagen is found in cartilage, intervertebral discs, and in vitreous body of the eye.
- Type III collagen is found in blood vessels, and it forms reticular fibers in various organs and tissues. It links the basal lamina of cells to the underlying extracellular matrix in many tissues. Type III collagen comprises the main supporting fibers in the extracellular matrix surrounding the parenchymal cells of lymphoid (lymph node and spleen) organs, bone marrow, and liver.
- Type IV collagen is found in the basal lamina.
- **Elastic fibers** are composed of elastin and fibrillin and are especially prominent in the dermis of the skin, the walls of blood vessels, especially arteries, and the lung.
- **Fibronectin** can bind to collagen and other matrix components, as well as to cell surface receptors, including epithelial cells, and therefore are important in the interactions of cells with matrix.
- **Proteoglycans** consist mostly of long unbranched glycosaminoglycans (GAGs) linked to a protein core.
- **Glycoproteins** have a relatively greater content of protein compared to proteoglycans. Laminin, entactin, and tenascin are non-filamentous structural glycoproteins in the ECM.

CARTILAGE

Cartilage, like all connective tissue, consists of cells and extracellular matrix (ECM). The ECM is rich in type II collagen fibrils and glycosaminoglycans (GAGs). Some specialized types of cartilage may have additional components in the matrix. Cartilage is avascular, and it can serve as the template for bone formation.

Cartilage formation takes place by differentiation of multipotential mesenchymal cells into **chondroid precursor cells**, which give rise to **chondroblasts**, which give rise to **chondrocytes**. The cartilage mass is surrounded by **perichondrium**, a membrane of connective tissue containing the stem cells which can give rise to both fibroblasts and chondroid progenitor cells. The chondroid progenitor cells change from small elongated cells to chondroblasts, which are more oval shaped, with more cytoplasm. They secrete **type II collagen** and some GAGs to produce extracellular chondroid matrix. The immature matrix initially surrounding chondroblasts is relatively acidophilic (pink staining), as it has proportionately more collagen compared to GAGs. As the chondroblast matures into a more rounded chondrocyte trapped in a lacuna within the matrix, the matrix also matures with proportionately more GAGs compared to collagen and more basophilic (blue staining). As the mass of cartilage is formed, it is not penetrated by blood vessels.

Cartilage can enlarge in 2 ways. In **appositional growth**, new cells can be added from the outer perichondrium. In **internal** or **interstitial growth**, the chondrocytes embedded deep within the cartilage can continue to produce additional ECM.

Chondrocytes are not polarized and can secrete new matrix circumferentially, in contrast to osteoblasts, which secrete only in one direction, adding onto a surface. The interstitial growth depends more on continuing extracellular secretion and less on cell proliferation. Typically there are 1, 2, or 4 chondrocytes within a lacuna.

Types of Cartilage

There are 3 types of cartilage, all containing type II collagen and GAGs. Sometimes they have additional extracellular components produced by the chondrocytes.

Hyaline cartilage is the type of cartilage that forms a **template for bone formation** during embryogenesis, as well as comprising the articular **cartilage on the surface of bones at synovial joints**, and the cartilage of the nose, portions of the larynx, and the cartilage of the trachea and bronchi. Hyaline cartilage is rich in hyaluronic acid, chondroitin sulfate, and keratan sulfate. It has high water content, and resists compression, making it a good shock absorber.

Clinical Correlate

Rheumatoid arthritis may damage articular cartilage, causing joint pain and ankylosis. Gout results from the deposit of uric acid crystals in joints and is common in individuals using thiazide diuretics for hypertension.



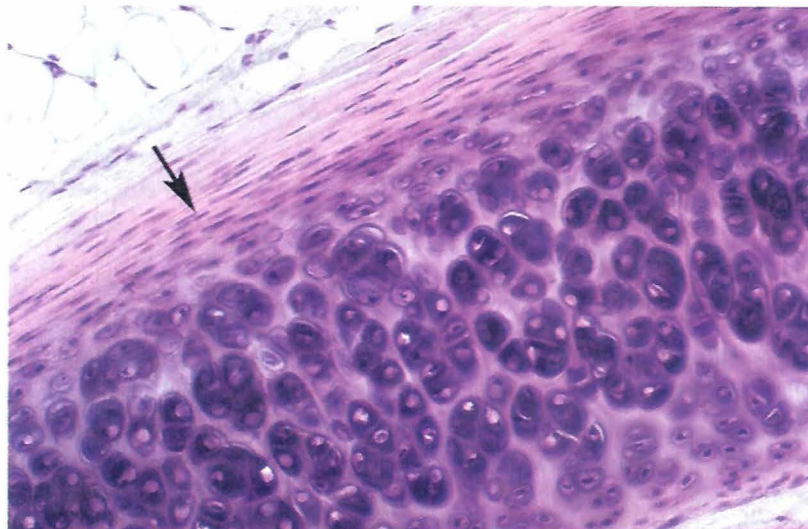

Copyright McGraw-Hill Companies. Used with permission.

Figure I-3-1. Tracheal hyaline cartilage perichondrium (arrow)

Elastic cartilage contains **elastic fibers** in addition to the other components of cartilage (type II collagen), giving it greater flexibility. It is found in the external ear, the auditory canal, and the epiglottis of the larynx.



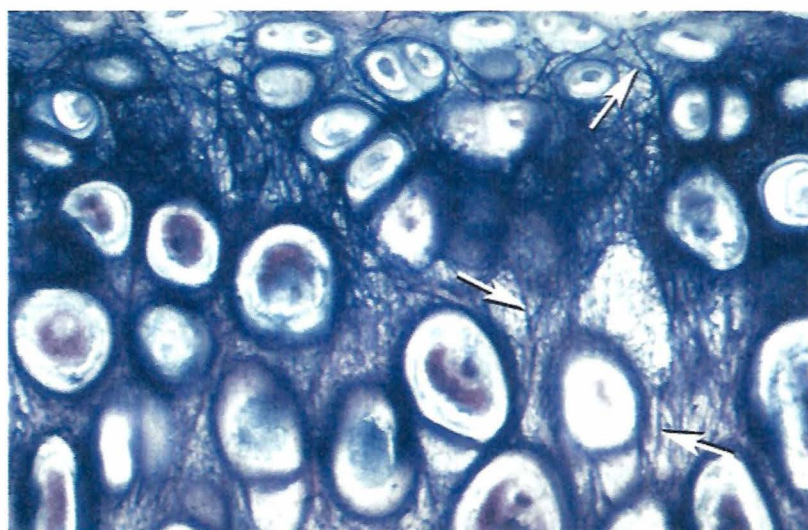

Copyright McGraw-Hill Companies. Used with permission.

Figure I-3-2. Elastic cartilage (external ear), elastic fibers (arrows)

Fibrocartilage has type I collagen in addition to type II, giving it greater resistance to being stretched (tensile strength), and is the type of cartilage found in intervertebral disks of the vertebral column and the menisci of the knee, and may form the attachment of ligaments and tendons to bone. Fibrocartilage **lacks a perichondrium** and contains **less water** in its ECM, compared to the other types of cartilage.

BONE

Bone is a unique connective tissue in that it not only has cells and ECM called osteoid including type I collagen and GAGs, but also the matrix is calcified and rigid. This requires adaptations of the resident cells not seen in most tissues. Unlike cartilage, bone is vascularized.

Bone Cells

Osteoblasts secrete bone ECM (**osteoid**). **Osteoblasts** are derived from **osteoprogenitor cells**, which are formed from multipotent mesenchymal stem cells, the same cells that form all connective tissue. These osteoprogenitor cells may be carried into preexisting cartilage in the connective tissue from surrounding blood vessels that grow into cartilage during embryogenesis or from connective tissue residing in the bone marrow spaces during subsequent bone growth and remodeling.



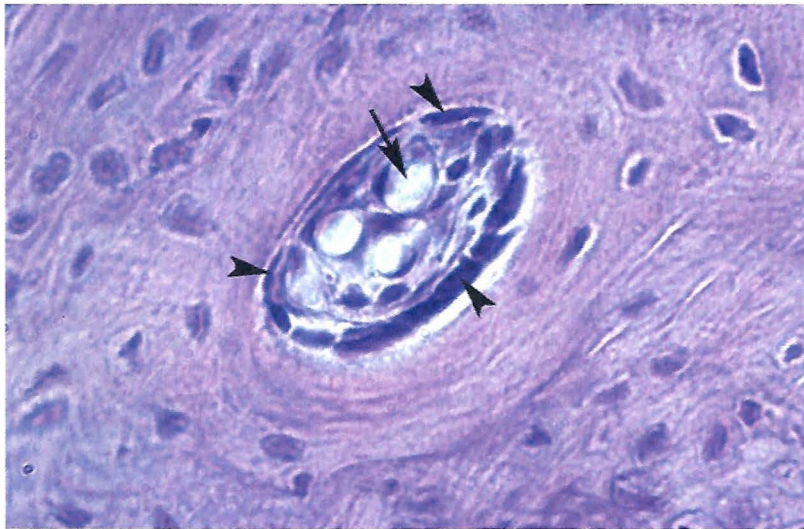

Copyright McGraw-Hill Companies. Used with permission.

Figure I-3-3. Haversian canal lined by osteoprogenitor cells and osteoblasts (arrowheads) and containing blood vessels (arrow)

Osteoblasts are specialized to synthesize and secrete the components of **osteoid**, **type I collagen**, and **GAGs**. The unique structure of the osteoid, in particular the ordering of the collagen, promotes the formation of a crystalline structure, **hydroxyapatite**, which is comprised of calcium and phosphate ions that are precipitated from the extracellular fluid. Osteoblasts usually adhere to a surface, such as cartilage or preexisting osteoid, and secrete new osteoid in a **polarized manner** onto the attached surface, leading to **appositional growth** of bone.

As osteoblasts are added, other osteoblasts become surrounded by osteoid and transform into osteocytes. These osteoblasts become totally surrounded by osteoid, and are responsible for maintenance of the bone matrix. Osteocytes extend through **canaliculi** that are tiny channels in the osteoid that form gap junctions with processes of other osteocytes. In this way, osteocytes can exchange signals, nutrients, and waste products. There is also a small amount of extracellular fluid surrounding each osteocyte and its intracanalicular processes. The combination of gap junctions and extracellular fluid allow survival of osteocytes embedded in bone.

Clinical Correlate

There are 2 forms of bone:

- Compact bone (solid mass)
- Spongy or cancellous bone (network of spicules or trabeculae separating spaces occupied by bone marrow)

Note**Osteoclastogenesis**

(1) Osteoblast produces macrophage colony-stimulating factor (M-CSF) that induces monocytes to become macrophages.

(2) Macrophage rank binds to osteoblast RANKL and macrophage becomes an osteoclast.

Note

Osteoclast activity is regulated by calcitonin and vitamin D₃.

Clinical Correlate

Osteoporosis is caused mainly by an estrogen deficiency in postmenopausal women, and results in an increase in osteoclasts.

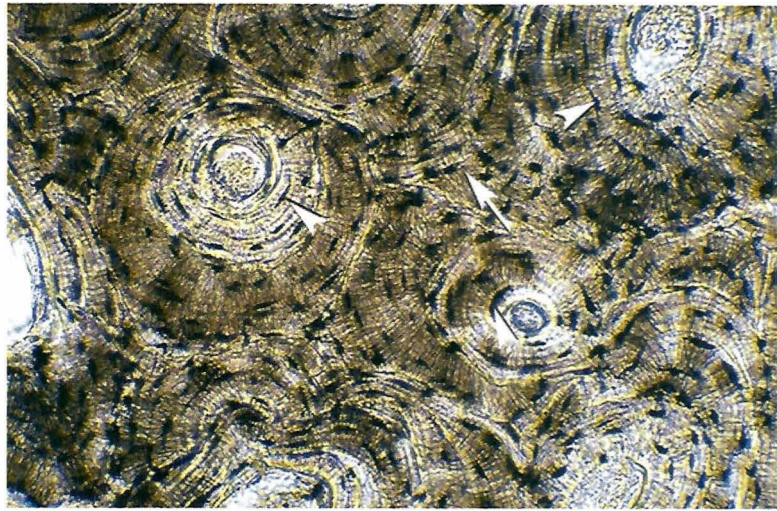

Copyright McGraw-Hill Companies. Used with permission.

Figure I-3-4. Bone stained with India ink to show osteocytes (arrowheads) in lacunae interconnected by canaliculi (arrow)

Osteoclasts are responsible for the breakdown of bone matrix, with release of calcium. Osteoclasts are derived from cells of blood monocyte lineage, which ultimately come from hematopoietic stem cells. During early embryogenesis and during bone formation or bone remodeling where there is no adjacent bone marrow, the precursor cells destined to become osteoclasts are recruited from circulating blood cells, or later from adjacent bone marrow.

Osteoclasts adhere to the surface of cartilage or bone. They form a tightly sealed pocket with the surface (involving intracellular actin filaments, osteoclast cell surface integrins, and osteopontin in the extracellular osteoid), and secrete acid and degradative enzymes into the sealed extracellular space. These enzymes break down the hydroxyapatite and organic matrix and the mobilized calcium and phosphate ions are released into the extracellular fluid. A Howship's lacuna is the space carved out of bone by an osteoclast.



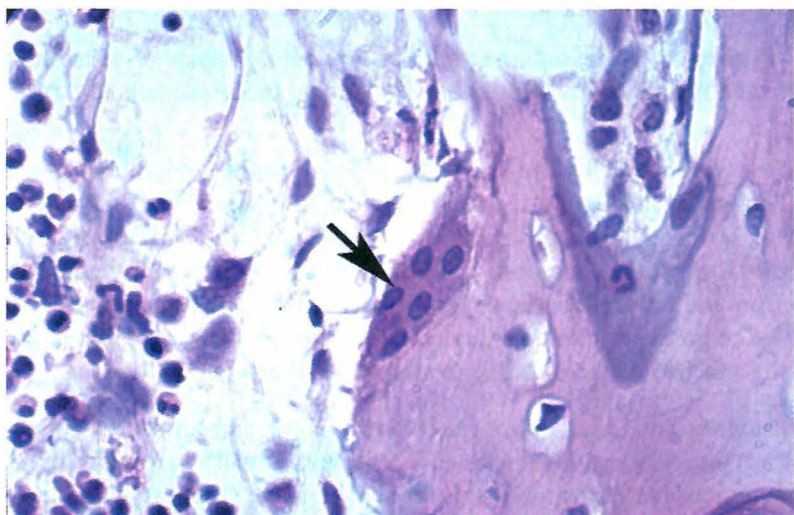

Copyright McGraw-Hill Companies. Used with permission.

Figure I-3-5. Multinucleated osteoclast

Mechanisms of Bone Formation

All bone, regardless of formation, undergoes remodeling throughout life. All 3 processes, **bone formation**, **bone growth**, and **bone remodeling**, have similarities.

Intramembranous bone formation

In **intramembranous bone formation**, primitive mesenchyme can give rise directly to bone. **Intramembranous** bone formation takes place in the formation of flat bones of the skull during embryogenesis, and in the growth in thickness of dense cortical bone on the surface of bones. During embryogenesis, flat bones begin as small collections of condensed mesenchymal cells that are induced to become osteoblasts. As the collections grow they fuse into interconnected cords (trabecula) with intervening mesenchyme. This forms **primary spongy bone**, and has randomly arranged collagen fibers in its matrix.

As the bone further develops, some trabeculae fuse to form dense **cortical bone**, without intervening large spaces filled with mesenchyme. The cortex gets remodeled into **lamellar bone**, and forms the outer surface of bones and does not have cavities for bone marrow and hematopoiesis. Other trabeculae widen and form an anastomosing network of trabeculae with intervening spaces that can house bone marrow, as the intervening mesenchyme becomes populated with hematopoietic cells.

- This is known as **trabecular** or **cancellous bone**, and comprises the interior of most bones, whose outer surface is covered by cortical bone.
- Thus, flat bones of the skull have 2 outer layers of cortical bone with intervening trabecular bone.



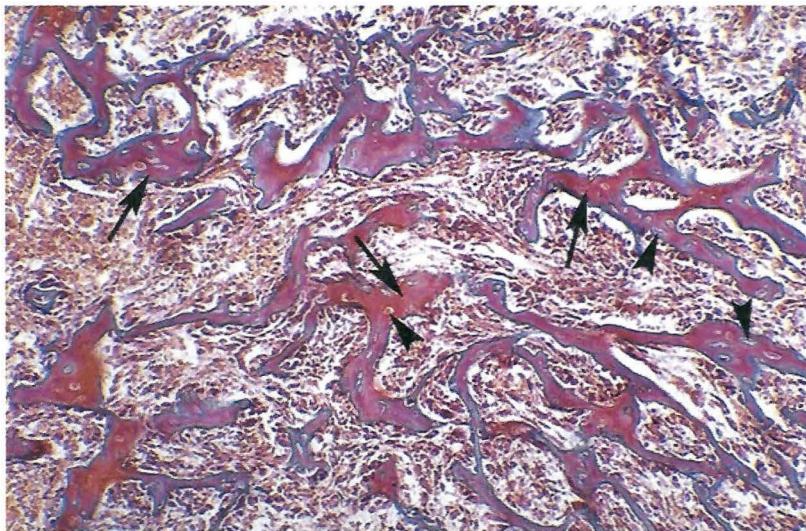

Copyright McGraw-Hill Companies. Used with permission.

Figure I-3-6. Intramembranous bone formation

Newly formed spicules (arrows) containing osteocytes in lacunae (arrowheads) are surrounded by mesenchyme of primary spongy bone

Clinical Correlate

Rickets results from calcium deficiency during bone growth and may be due to insufficient dietary Ca^+ or vitamin D.

Endochondral bone formation

In **endochondral bone formation**, bone is formed on the template of preexisting hyaline cartilage. Endochondral bone formation occurs in long bones of the extremities and in vertebrae and bones of the pelvis, and starts as a hyaline cartilaginous template that is formed from chondroblast and chondrocyte differentiation from chondroid progenitor cells derived from mesenchyme.

This process of laying osteoid on the surface of preexisting cartilage is **endochondral ossification**.

- In long bones, this initially takes place in the center of the shaft (**diaphysis**) of the cartilage template and is the **primary center of ossification**. This leads to the progressive replacement of the inner cartilage with trabecular bone, which progressively is laid down toward the ends of the bones, leading to increase in bone length.
- At the same time, other osteoprogenitor cells at the surface periosteum begin to lay down osteoid as a layer on the outer surface of the cartilage template, and this form of intramembranous bone formation will ultimately form the outer cortex of the long bones.
- Later in development, **secondary** (or late) **centers of ossification** form separately through a process of cartilage hypertrophy, ingrowth of vessels from outside the cartilage template, and replacement of cartilage by new trabecular bone and marrow. This takes place at the ends (epiphyses) of long bones.
- In long bones, most but not all of the cartilage is replaced by bone and marrow.
- At the ends of the bones that will form synovial joints, the cartilage persists; and at the interface of the epiphysis with the diaphysis, some of the cartilage persists as the **epiphyseal growth plate**, important in the elongation of bones.
- Depending on the complexity of shape of bones, there is some variation in the formation of primary and secondary centers of ossification. Both the initial surface dense cortical bone and the trabecular bone in the ossification centers is woven bone, later to be remodeled into lamellar bone.

In long bones, a band of cartilage is present at each end of the diaphysis and persists even after appearance of the secondary center of ossification and until the bone reaches its ultimate length. The progressive growth of this band of cartilage toward the ends of the bone by a combination of chondrocyte proliferation and interstitial growth of chondroid matrix is the mechanism by which the bone lengthens.

- Advancing cartilage is replaced by new bone, which advances behind the growing epiphyseal plate.
- At puberty, the bone growth eventually catches up and completely replaces this cartilage, halting the growth and closing the epiphyseal plate, an event recognizable on x-ray by loss of the previous relatively lucent band of cartilage near the epiphyseal-diaphyseal interface.



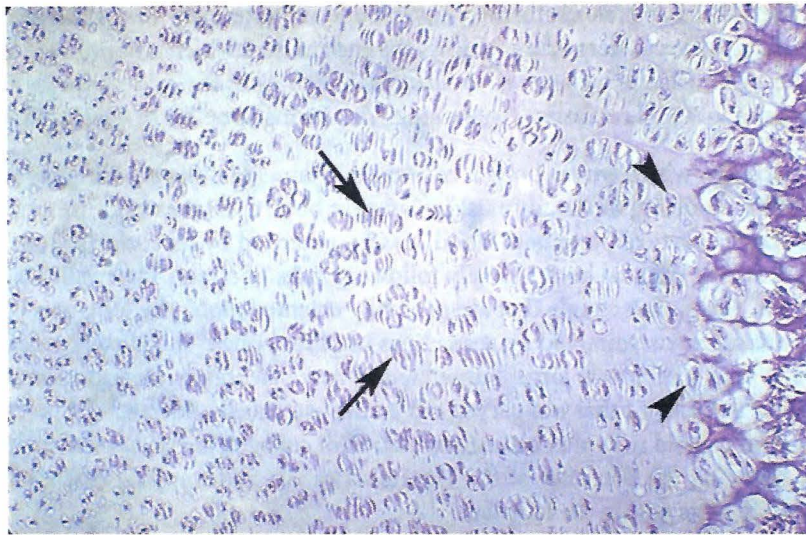

Copyright McGraw-Hill Companies. Used with permission.

Figure I-3-7. Endochondral Bone Formation

The hyaline cartilage is to the left and bone marrow is to the right. On the far left is the reserve zone of resting cartilage. In the middle is the zone of proliferation (arrows). On the right near the marrow is the zone of hypertrophy (arrowheads).

Sequence of Bone Growth

The epiphyseal growth plate shows the following sequence for bone growth from early fetal development up to puberty.

- The **reserve zone** consists of chondrocytes at the epiphyseal end of the growth plate.
- The **proliferating zone** is deep to the reserve zone and consists of proliferating chondrocytes that form clones aligned in columns parallel to the long axis of the bone.
- The **zone of hypertrophy** consists of chondrocytes deep to the proliferating zone that undergo hypertrophy by becoming larger and producing type X collagen and growth factors. Hypertrophic chondrocytes then undergo apoptosis.
- **Stem cells** of the neighboring perichondrium are induced to differentiate into osteoprogenitor cells, thereby changing the limiting membrane from perichondrium to periosteum. Osteoclast precursors, derived from monocytes, are recruited to this site, with osteoclasts leading the process by attacking cartilage matrix. Blood vessels grow into the cartilage, carrying with them on their surface primitive connective tissue and osteoprogenitor cells.

Once inside the cartilage, the osteoprogenitor cells adhere to the surface of spaces cleared into the cartilage, then differentiate into osteoblasts and deposit osteoid on the new cartilage matrix surface. The invasion occurs first in the spaces created by dying chondrocytes, leaving intervening columns of calcified chondroid matrix. Osteoblasts form on the surface of these chondroid matrix columns and deposit osteoid on their surfaces. The osteoid becomes mineralized and gradually leads to the formation of new **spicules** of woven bone. The spicules are gradually converted into **trabeculae** of cancellous bone with intervening bone marrow.

Note

Cortical or lamellar bone consists of:

- Periosteum
- Outer circumferential lamellae
- Osteons
- Inner circumferential lamellae
- Spongy bone
- Endosteum

Both the trabeculae of newly formed woven bone and the newly formed dense bone of the outer cortex undergo **remodeling**, the end result of which is to produce highly ordered lamellae of collagen in the matrix, which gives the mineralized osteoid greater strength and resistance to breaking. This forms **lamellar** or **cortical bone**.

The process by which woven bone is converted to lamellar bone is analogous to the constant remodeling of already existing lamellar bone that takes place throughout life. In dense cortical bone new blood vessels, preceded by osteoclasts, bore into the preexisting cortical bone, usually following lines of stress. The resulting tunnels form **Haversian canals** that are generally oriented along the long axis of the bone, but otherwise directed by stress lines in other bones. The Haversian canals start out with a relatively large diameter, and new osteoblasts form on the inner surface of the osteoid that was carved out by the osteoclasts. Successive concentric lamellae of osteoid with alternating orientation of collagen are laid down, progressively reducing the diameter of the Haversian canals and trapping osteocytes in concentric rings within the lamellae.

There is always a persisting small cylindrical space in the center of the concentric lamellae where a small amount of connective tissue with nourishing vessels persists. Even at their smallest, Haversian canals are much larger than the canaliculi that connect them.

An **osteon** is a Haversian canal with its surrounding lamellae constituents and forms the basic unit of mature lamellar bone. The resulting highly ordered lamellar bone is much stronger than immature woven bone. Lamellar bone will continue to be remodeled throughout life, so it is common to see **interstitial lamellae** that are incomplete portions of older osteons located between the more recent complete osteons.



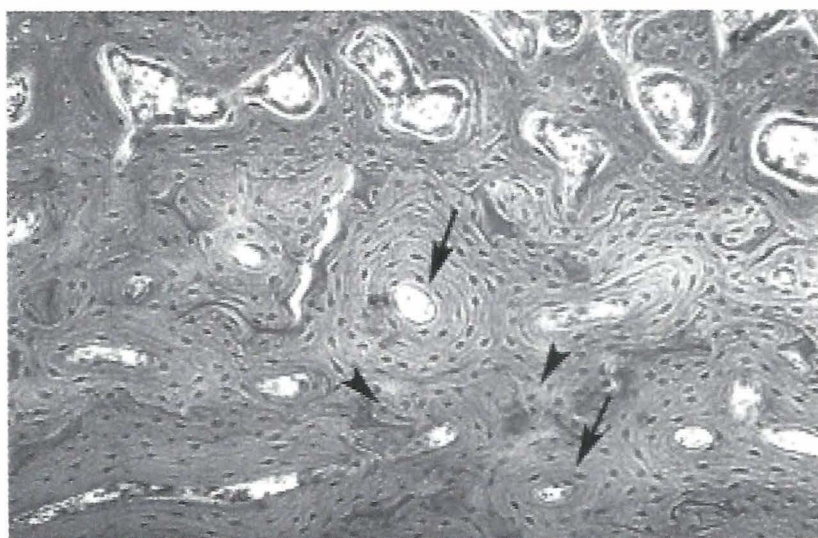

Copyright McGraw-Hill Companies. Used with permission.

Figure I-3-8. Osteons or Haversian systems

Each Haversian canal is surrounded by circumferential lamellae (arrows). Remnants of remodeled Haversian systems (arrowheads) form interstitial lamellae.

Trabeculae of cancellous bone are similarly remodeled. The process takes place mostly at the surface of the trabeculae, carried out by osteoclasts and osteoblasts from the adjacent marrow.

Mature long bones are covered on all surfaces by dense cortical bone with an outer periosteum, with the exception of articular surfaces, which are covered by hyaline articular cartilage. The inner bone at the epiphyses and the nearby end portions of the diaphyses (the flared metaphyses) are filled with cancellous bone and bone marrow. The central most portion of the diaphysis of larger long bones is filled with bone marrow, either hematopoietically active or fatty, without intervening bony trabeculae.

The main nutrient arteries of a long bone remain as relatively large arteries entering the diaphysis and the epiphyses. Once in the medullary cavity, they give rise to many small branches, some of which can reenter the cortex from the inner surface through **Volkman's canals**. In addition there are many small branches along the periosteum, which in turn may perforate into the cortical bone from the outside, also giving rise to additional Volkman's canals, all of which are perpendicular to Haversian canals. Volkman's canals are perpendicular to Haversian canals, and are distinguished by the lack of a surrounding osteon.

Chapter Summary

- **Cartilage** like all connective tissue, consists of cells and extracellular matrix (ECM).
- Cartilage formation takes place by differentiation of multipotential mesenchymal cells into **chondroid precursor cells**, which give rise to **chondroblasts**, which give rise to **chondrocytes**. Cartilage can enlarge in 2 ways. In appositional growth, new cells can be added from the outer perichondrium. In internal or interstitial growth, the chondrocytes embedded deep within the cartilage can continue to produce additional ECM. There are 3 types of cartilage, all containing type II collagen and glycosaminoglycans (GAGs), but sometimes with additional extracellular components, which were produced by the chondrocytes.
- **Hyaline cartilage** is the type of cartilage that forms a template for bone formation during embryogenesis, as well as comprising the cartilage on the surface of bones at synovial joints and the cartilage of the nose, portions of the larynx, and the cartilage of the trachea and bronchi. **Elastic cartilage** is found in the external ear, the auditory canal, and the epiglottis of the larynx. **Fibrocartilage** is the type of cartilage found in intervertebral disks of the vertebral column and the menisci of the knee, and may form the attachment of ligaments and tendons to bone.
- **Bone** is a unique connective tissue in that it not only has cells and ECM called osteoid, including type I collagen and GAGs, but also the matrix is calcified and rigid.
- **Osteoblasts** secrete bone extracellular matrix (**osteoid**). Osteoblasts are specialized to synthesize and secrete the components of osteoid, type I collagen, and GAGs.
- **Osteoclasts** are responsible for the breakdown of bone matrix, with release of calcium.
- All bone, regardless of formation, undergoes remodeling throughout life. All 3 processes—**bone formation**, **bone growth**, and **bone remodeling**—have similarities.
- In **intramembranous bone formation**, primitive mesenchyme can give rise directly to bone. In **endochondral bone formation**, bone is formed on the template of preexisting hyaline cartilage. Endochondral bone formation occurs in long bones of the extremities and vertebrae and bones of the pelvis, and starts as a hyaline cartilaginous template.
- An **osteon** is a Haversian canal with its surrounding lamellae constituents and forms the basic unit of mature lamellar bone. Trabeculae of cancellous bone are similarly remodeled. The process takes place mostly at the surface of the trabeculae, carried out by osteoclasts and osteoblasts from the adjacent marrow.

SKELETAL MUSCLE

Skeletal muscle consists of individual skeletal muscle cells (or myofibers). Skeletal muscle cells may be several cm in length and have a diameter of up to 100 microns. Skeletal muscle cells do not branch. Individual skeletal muscle cells typically contain multiple peripherally situated nuclei.

Skeletal Muscle Fiber Morphology and Function

Skeletal muscle connective tissue (Figure I-4-1):

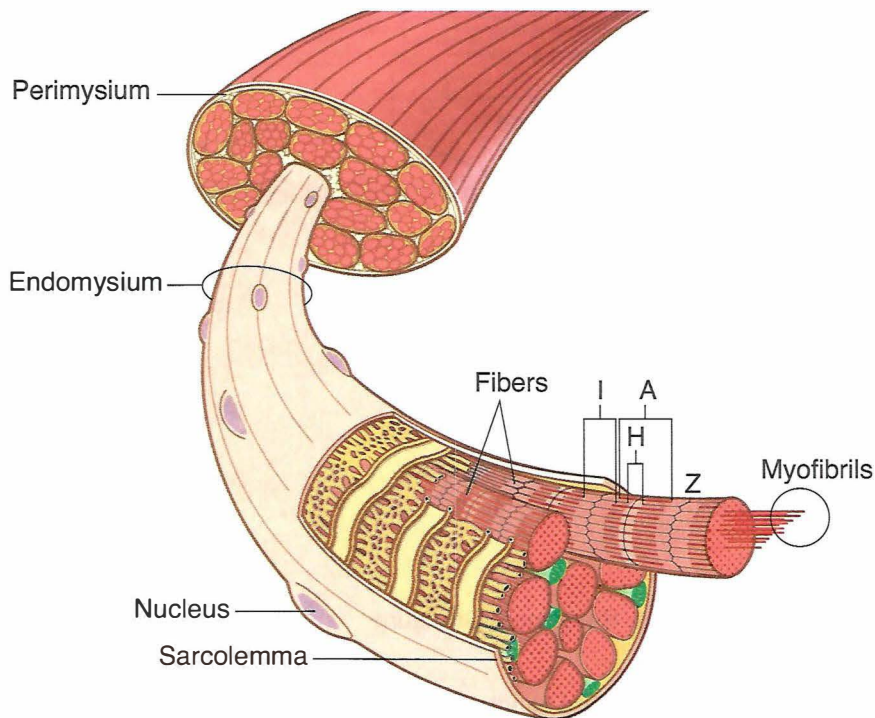

Figure I-4-1. Skeletal muscle cell and connective tissue coverings

Epimysium: dense connective tissue that surrounds the entire muscles

Perimysium: thin septa of connective tissue that extends inward from the epimysium and surrounds a bundle (fascicle) of muscle fibers

Endomysium: delicate connective tissue that surrounds each muscle fiber

Subcellular components (Figure I-4-2):

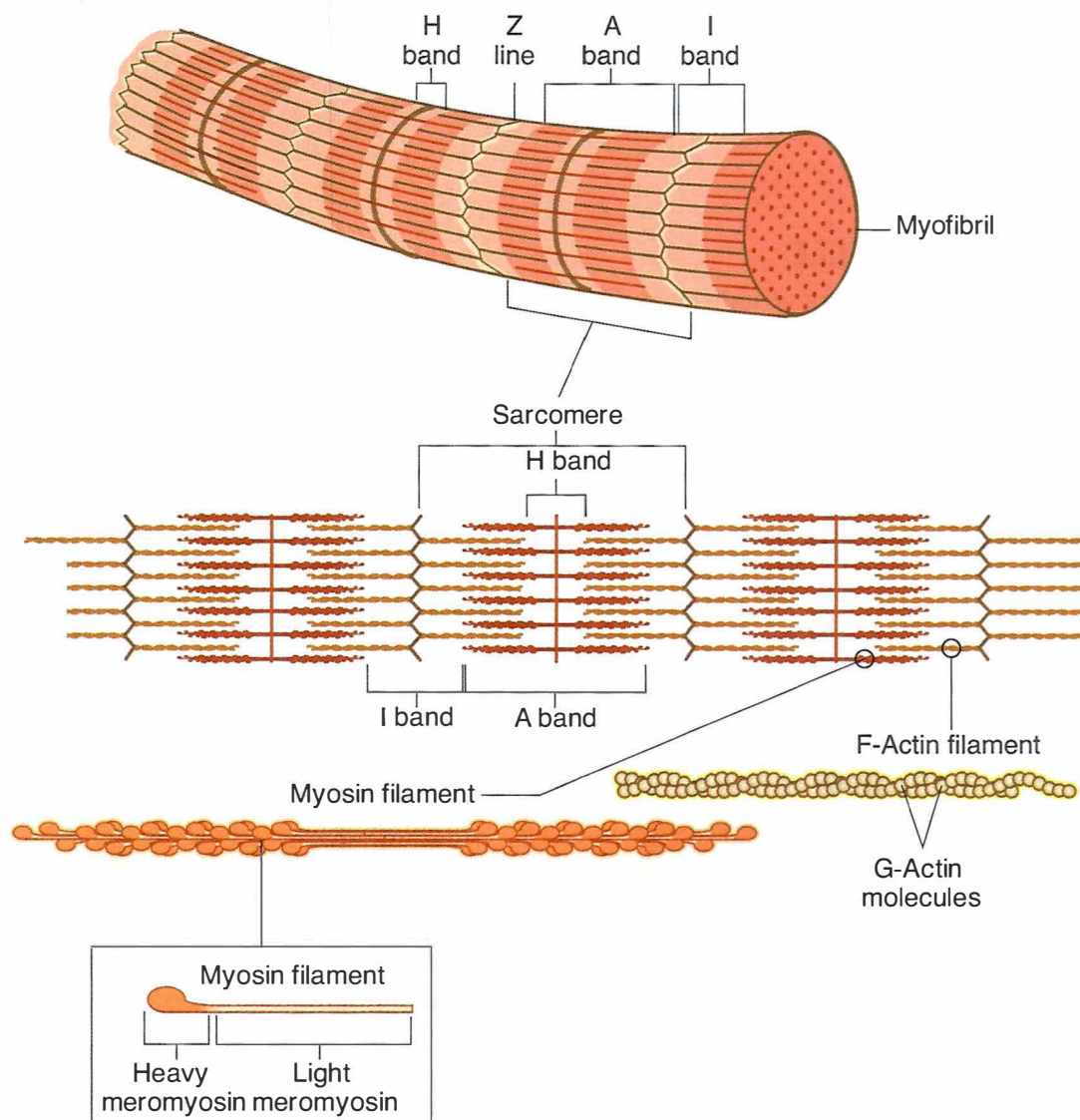

Figure I-4-2. Sarcomere Structure

Myofibrils: long, cylindrical bundles that fill the sarcoplasm of each fiber

Myofilaments: **actin** and **myosin**; are within the each myofibril and organize into units called **sarcomeres**

During contraction:

A band: no change

H band: shortens

I band: shortens

Z lines: move closer together

The Crossbridge Cycle

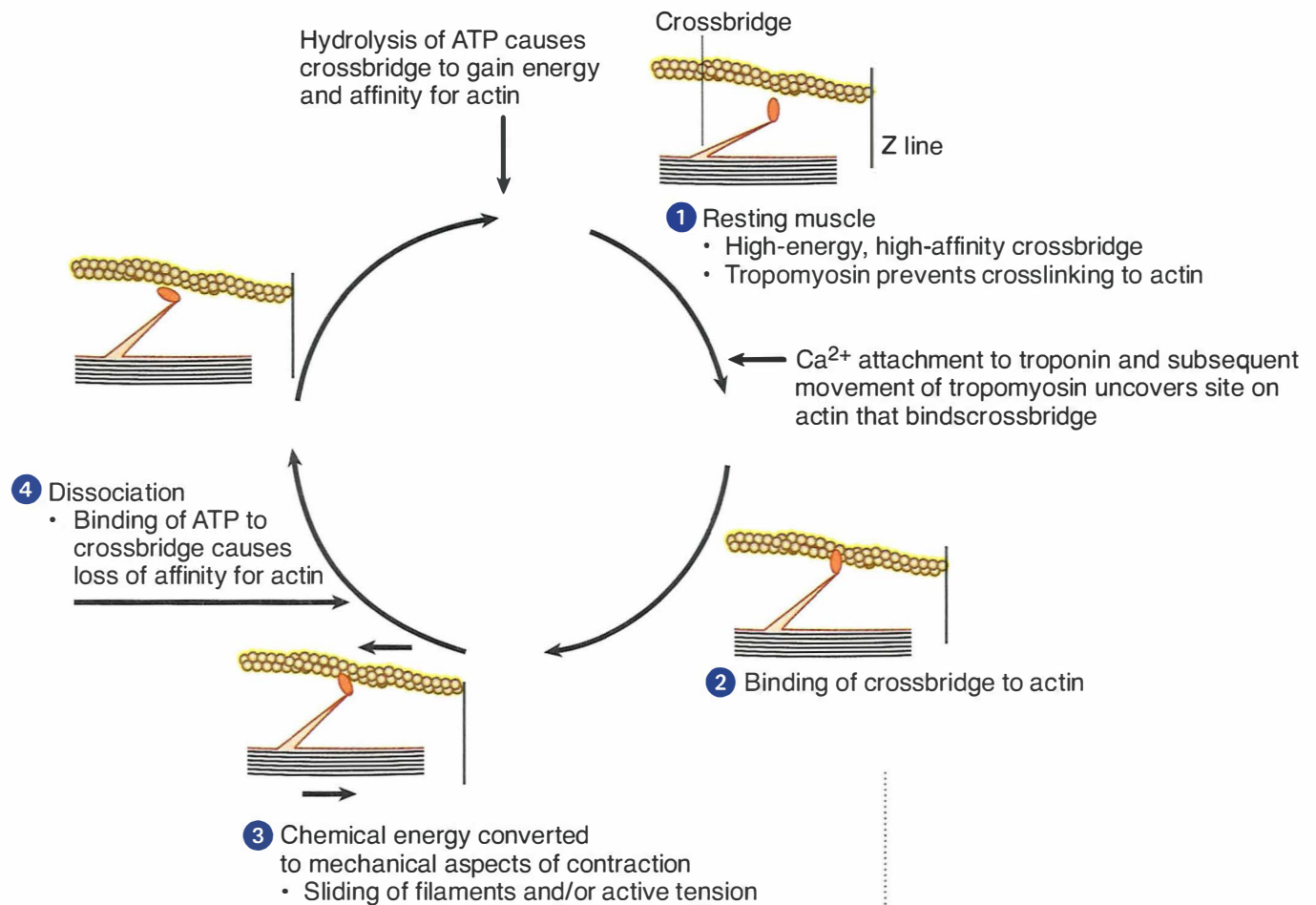

Figure I-4-3. Crossbridge Cycle

Table I-4-1. Red versus White Skeletal Muscle Fibers

Red Fibers (Type I)	White Fibers (Type II)
Slow contraction	Fast contraction
↓ ATPase activity	↑ ATPase activity
↑ Capacity for aerobic metabolism	↑ Capacity for anaerobic glycolysis
↑ Mitochondrial content	↓ Mitochondrial content
↑ Myoglobin (imparts red color)	↓ Myoglobin
Best for slow, posture-maintaining muscles, e.g., back (think chicken drumstick/thigh)	Best for fast, short-termed, skilled motions, e.g., extraocular muscles of eye, sprinter's legs, hands (think chicken breast meat and wings)

In skeletal muscle, striations are visible in the light microscope and consist of dark A bands and the light I bands. In a longitudinal section of an elongated muscle cell a pale H band in the center of the A band may be seen. The Z and M lines are usually not visible.



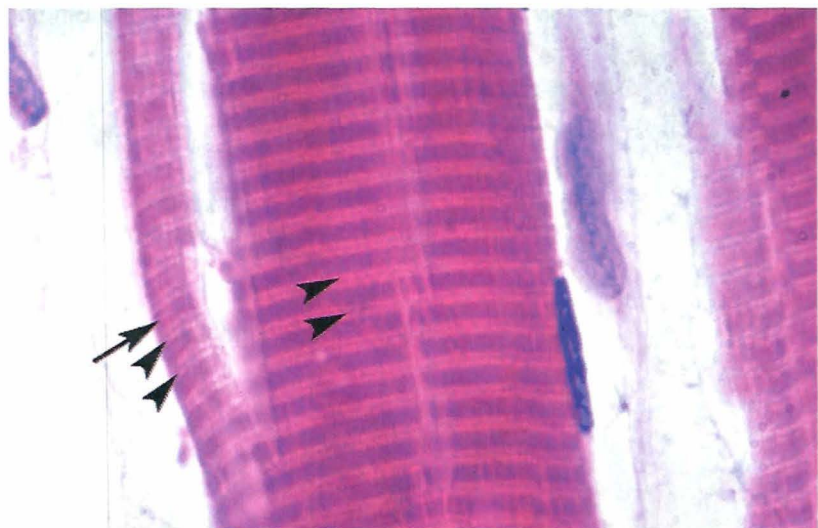

Copyright McGraw-Hill Companies. Used with permission.

Figure I-4-4. Skeletal muscle cell that consists of sarcomeres with dark A bands in the middle of the sarcomere (arrow) and light I bands (arrowheads). A peripheral nucleus is on the right side of the cell.

Table I-4-2. Structure, Function, and Pharmacology of Muscle

Characteristics	Skeletal	Cardiac	Smooth
Appearance	Striated, unbranched fibers	Striated, branched fibers	Nonstriated, fusiform fibers
	Z lines	Z lines	No Z lines; have dense bodies
	Multinucleated	Single central nucleus	Single nucleus
T tubules	Form triadic contacts with SR at A-I junction	Form dyadic contacts with SR near Z line	Absent; have limited SR
Cell junctions	Absent	Junctional complexes between fibers (intercalated discs), including gap junctions	Gap junctions
Innervation	Each fiber innervated	Electrical syncytium	Electrical syncytium
Action potential	Upstroke	Inward Na^+ current	Inward Na^+ current
		<ul style="list-style-type: none"> Inward Ca^{2+} current (SA node) Inward Na^+ current (atria, ventricles, Purkinje fibers) 	
	Plateau	<ul style="list-style-type: none"> No plateau (SA node) Plateau present (atria, ventricles, Purkinje fibers) 	No plateau
Excitation-contraction coupling	AP \rightarrow T tubules \rightarrow Ca^{2+} released from SR	Inward Ca^{2+} current during plateau \rightarrow Ca^{2+} release from SR	AP \rightarrow opens voltage-gated Ca^{2+} channels in sarcolemma; hormones and neurotransmitters \rightarrow open IP_3 -gated Ca^{2+} channels in SR
Calcium binding	Troponin	Troponin	Calmodulin

Abbreviations: AP, action potential; IP_3 , inositol triphosphate; SR, sarcoplasmic reticulum

An **endomysium** surrounds each skeletal muscle cell and provides insulation between adjacent cells. A **perimysium** surrounds a group or fascicle of muscle cells and is where capillaries are found. The **epimysium** surrounds the outside of the entire muscle, and is where larger blood vessels are found. Satellite cells and fibroblasts that have small dark nuclei with tightly condensed chromatin lie adjacent to each muscle cell.

The **Z lines** mark the ends of each sarcomere. The **A band** is in the center of the sarcomere and is the zone including all of the myosin filaments. The **H zone** is the zone with only myosin filaments in the center of the A band. The **M line** is in the center of the sarcomere. The **I band** is the zone with only actin filaments between the Z line and the start of the A zone. When a muscle cell contracts, the A band stays constant in width (the length of the myosin molecule). As the overlap of the actin and myosin filaments increases, both the I and H bands become smaller. The overlap region is the distance between the I and H bands, and grows as the I and H bands get smaller. During relaxation, the opposite happens.

Note

Desmin intermediate filaments link adjacent myofibrils at adjacent Z lines.

Actin thin filaments in muscle consist of 2 strands of **F-actin** forming a helix, around which tropomyosin filaments are wrapped. **Tropomyosin** serves as a site of attachment for troponin, which has 3 component parts: **troponin T** (which attaches to tropomyosin), **troponin C** (which binds calcium), and **troponin I** (which inhibits the interaction of actin and myosin). When cytosolic calcium increases, it binds to troponin C, which blocks the inhibition of actin/myosin binding by troponin I. The F-actin filaments have polarity. On each side of the sarcomere, the barbed or plus end inserts into a Z line (composed in part of desmin and actinin), while the other end faces toward, but does not reach, the M-line in the center of the sarcomere.

Myosin thick filaments are formed of a bipolar polymer of individual myosin molecules. Each myosin molecule consists of 2 identical heavy chains, which each contribute to the head and tail of the molecule, and 2 pairs of light chains, with one of each type bound to each head of the molecule. The structure of the **tail** end of the heavy chains allows the individual molecules to assemble into filaments, while the **head** ends can interact with myosin as well as hydrolyze ATP. When the myosin molecules self-assemble, they form a bipolar thick filament, with myosin heads at each end, and with a central region free of myosin heads. The central region is attached to the M line at the center of the sarcomere, and the myosin heads extend toward (but do not reach) the Z lines at the end of the sarcomere. The polarity of actin and myosin heads is reversed in the 2 halves of the sarcomere on either side of the M line, so that both halves pull toward the center when they contract.

Nebulin is a scaffolding protein that binds to actin filaments along their entire length and also insert into the Z line. It serves as a template to help **maintain constant length of the actin filaments**.

Titin is a scaffolding molecule that binds to myosin, and which is not only anchored in the M line but also extends beyond the free end of the myosin molecule to the Z line. The part bound to myosin again helps to **maintain the constant length of the myosin molecule**. The part that extends from the end of the myosin molecule to the Z line may act as a spring, which is compressed during contraction and which helps to restore the sarcomere to its resting length when the sarcomere relaxes, at the end of actin/myosin interaction.

Contractions of skeletal muscle produce force and movement by the interaction of thin actin (F-actin) and thick myosin (myosin II) filaments. The interaction uses energy derived from ATP and involves repetitive binding, sliding, release and reattachment of the head end of the myosin molecules to the adjacent actin filaments. The contraction is ultimately started by releasing calcium, which promotes binding and cocking of the myosin head, hydrolysis of ATP and movement of the myosin head back to its starting position. Relaxation of skeletal muscle involves a reduction of cytosolic calcium to halt the interaction of myosin and actin.

Clinical Correlate

Skeletal muscle has a limited ability to regenerate. Satellite cells are stem cells situated outside the plasma membrane that form new myoblasts.

Muscular dystrophies deplete the pool of satellite cells.

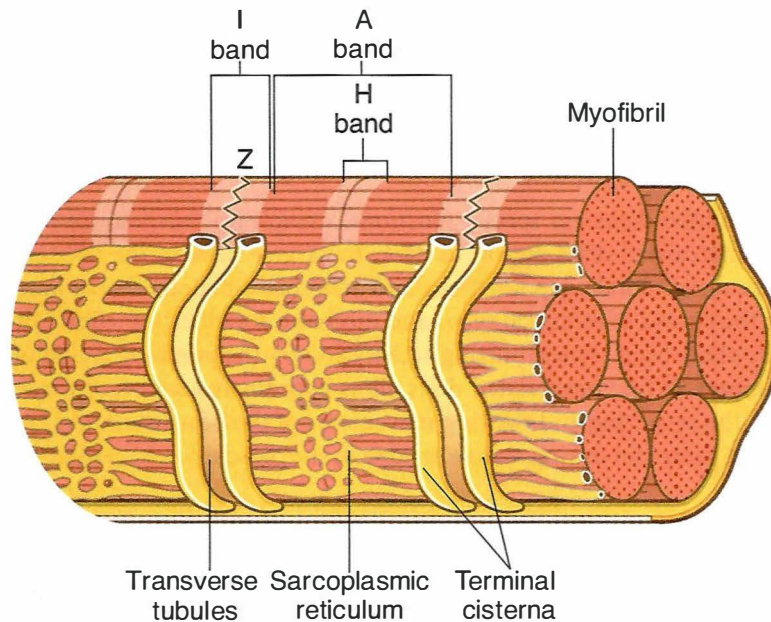

Figure I-4-5. Striated Muscle Fiber Showing Sarcoplasmic Reticulum and T-tubule System

T Tubules and the Sarcoplasmic Reticulum

The plasma membrane of skeletal muscle cells extends in folds into the cell as transverse tubules (T tubules), allowing rapid spread of the action potential throughout the cell. The apparent lumen of T tubules seen in cross section is actually an extension of the extracellular space into the interior of the muscle cell. The action potential also opens a voltage-sensitive calcium channel, which allows some extracellular calcium to enter the cell. This triggers the release of intracellular calcium sequestered in adjacent sarcoplasmic reticulum (SR) into the cytosol by opening SR membrane-located calcium channels. The bulk of the calcium that initiates skeletal muscle contraction comes from the SR rather than the extracellular space. This process is aided by the intimate relationship of the T tubules to the SR at the triads. Skeletal muscle relaxation results from a reduction of free cytosolic calcium by pumping calcium back into the SR by an energy-dependent calcium pump. In skeletal muscle the T-tubule triads are located near the A-I band junction.

CARDIAC MUSCLE

Cardiac muscle is striated in the same manner as skeletal muscle, but it differs in being composed of smaller cells (fibers) with only one or 2 nuclei. The nuclei are located centrally, instead of peripherally.

Layers of the Heart Wall

The heart wall is composed of 3 distinct layers: an outer epicardium, a middle myocardium and an inner endocardium. The epicardium, or visceral layer of serous pericardium, consists of a simple squamous epithelium (mesothelium) and its underlying connective tissue. The connective tissue contains a large number of fat cells and the coronary vessels. The muscular wall of the heart is the

myocardium and is composed mainly of cardiac muscle cells. The endocardium, which lines the chambers of the heart, is composed of a simple squamous epithelium, the endothelium, and a thin layer of connective tissue.

Intercalated Discs

Intercalated discs are special junctional complexes that join myocardial cells. The intercalated discs appear as dark, transverse lines in the light microscope. These discs contain gap junctions and adhering junctions. These junctions permit the spread of electrical (gap) and mechanical (adhering) effects through the walls of the heart, synchronizing activity and for the pumping action of the heart chambers. While intercalated discs allow coordinated action of the myocardial cells, the squeezing and twisting movements of the heart chambers (particularly the left ventricle) during systole are due to the disposition of cardiac myocytes.

Cardiac Conduction System

The **cardiac conduction system** is a specialized group of myocardial cells that initiates the periodic contractions of the heart due to their ability to depolarize at a faster rate than other cardiac myocytes. Electrical activity spreads through the walls of the atria from the SA node and is quickly passed by way of internodal fibers to the atrioventricular node. From the atrioventricular node, activity passes through the bundle of His and then down the right and left bundle branches in the interventricular septum. The bundle branches reach additional specialized cardiac muscle fibers known as Purkinje fibers in the ventricular walls.

- The Purkinje fibers run in several bundles along the endocardial surface and initiate ventricle activity starting at the apex of the ventricles.
- Purkinje fibers have a large cross section, a cytoplasm with few contractile fibrils and a large content of glycogen.

Cardiac muscle has a similar but somewhat less well developed T-tubule system compared to skeletal muscle that is located at the Z-line.



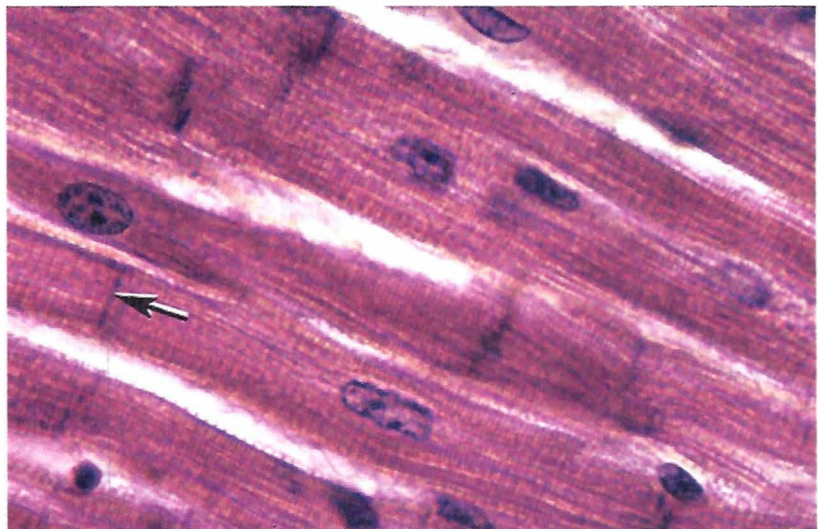

Copyright McGraw-Hill Companies. Used with permission.

Figure I-4-6. Cardiac muscle cells with centrally placed nuclei and intercalated disks (arrow)

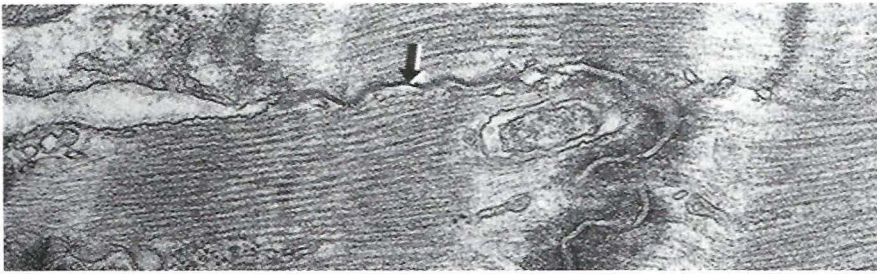

Copyright McGraw-Hill Companies. Used with permission.

Figure I-4-7. EM of part of an intercalated disk with gap junction (arrow) adjacent to an adhering junction with intracellular density.

SMOOTH MUSCLE

Smooth-muscle cells have a single central nucleus, are spindle-shaped, have a variable diameter and length depending on location, and are generally smaller than the cells of either skeletal or cardiac muscle. Smooth muscle often forms one or more layers of hollow tube-like structures in the body. Generally, smooth-muscle bundles (fascicles) run in various directions in the bladder and ureter, are circumferential in blood vessels, and form at least 2 discrete layers, an inner circular and an outer longitudinal layer, in the gastrointestinal tract.



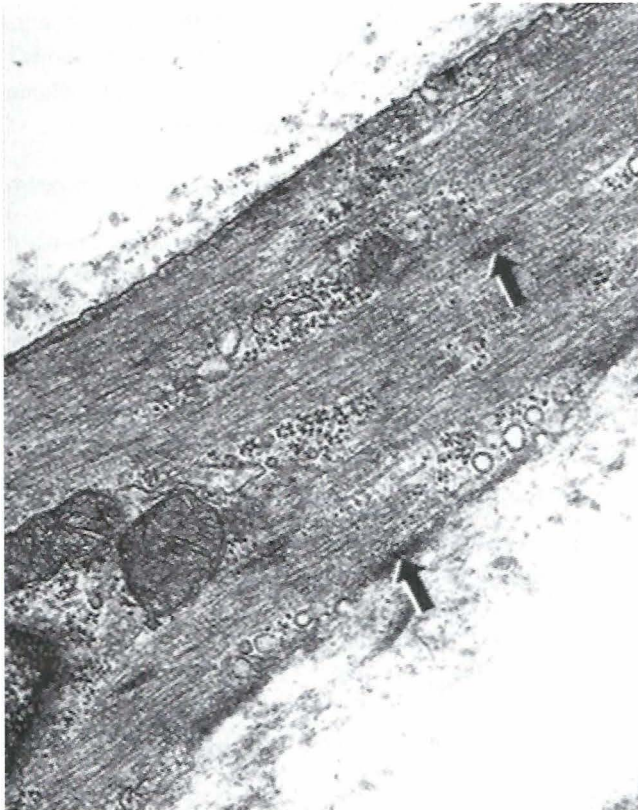

Copyright McGraw-Hill Companies. Used with permission.

Figure I-4-8. EM of part of a smooth-muscle cell with dense bodies (arrows) that form attachment sites for actin filaments

Smooth muscle is not striated because it lacks the sarcomeres and Z lines seen in striated muscle. Instead, the actin filaments are oriented in multiple oblique, roughly longitudinal, directions and are anchored to the inner cell membrane at multiple sites, not just at the ends of the cells (the arrangement in striated muscle). This **allows more shortening** of smooth-muscle cells compared to striated muscle. Instead of aligned Z bands, the actin filaments are anchored in **dense bodies** scattered within the cell cytoplasm. The dense bodies also anchor the contractile filaments to the cell surface membrane. In vascular smooth muscle, the dense bodies contain the intermediate filaments desmin and vimentin. In smooth muscle of the gastrointestinal tract, the dense bodies contain desmin but not vimentin. Smooth muscle lacks a T-tubular system, and the SR has a less ordered relationship to contractile fibers.

Chapter Summary

- Muscles are classified as skeletal, cardiac, or smooth.

Skeletal Muscle

- Skeletal muscle has 3 levels of connective tissue: **endomysium, perimysium, and epimysium**. Skeletal muscle is composed of long cylindrical fibers that **have dark (A) bands and light (I) bands**. A dark transverse line, the **Z line**, bisects each I band. Skeletal muscle fibers contain **myofibrils**, which in turn are composed of **sarcomeres**.
- **Sarcomeres** have **thick and thin filaments**. Thick filaments are centrally located in sarcomeres, where they interdigitate with thin filaments. The **I band contains thin filaments only, the H band contains thick filaments only, and the A bands contain both thick and thin filaments**.
- **Thin filaments** contain 3 proteins: **actin, tropomyosin, and troponin**.
- Actin forms a double helix, whereas tropomyosin forms an α -helix. Troponin includes 3 polypeptides: TnT, which binds to tropomyosin; TnC, which binds to calcium ions; and TnI, which inhibits actin–myosin interaction. **Thick filaments** are composed of myosin. Myosin has 2 heavy chains with globular head regions. The heads contain actin-binding sites and have ATPase activity. The **transverse tubular system (T-tubule system)** surrounds each myofibril and facilitates excitation-contraction coupling.

Cardiac Muscle

- Cardiac muscle has an arrangement of sarcomeres similar to that in skeletal muscles, *but the fibers are coupled through gap junctions*.
- **Smooth muscle** is found in the walls of blood vessels and hollow viscera. Gap junctions couple them electrically. Myofilaments of smooth muscles are not arrayed like in skeletal muscles; they are obliquely placed in order to form a latticework. Electrical or chemical signaling via hormones can trigger smooth muscles.

NEURONS

Neurons are cells that are morphologically and functionally polarized so that information may pass from one end of the cell to the other.

Neurons may be classified by the form and number of their processes as bipolar, unipolar, or multipolar. The cell body of the neuron contains the nucleus and membrane-bound cytoplasmic organelles typical of a eukaryotic cell, including endoplasmic reticulum (ER), Golgi apparatus, mitochondria, and lysosomes. The nucleus and nucleolus are prominent in neurons.

The cytoplasm contains Nissl substance, clumps of rough ER with bound polysomes. The cytoplasm also contains free polysomes; free and bound polysomes in the Nissl substance are sites of protein synthesis.

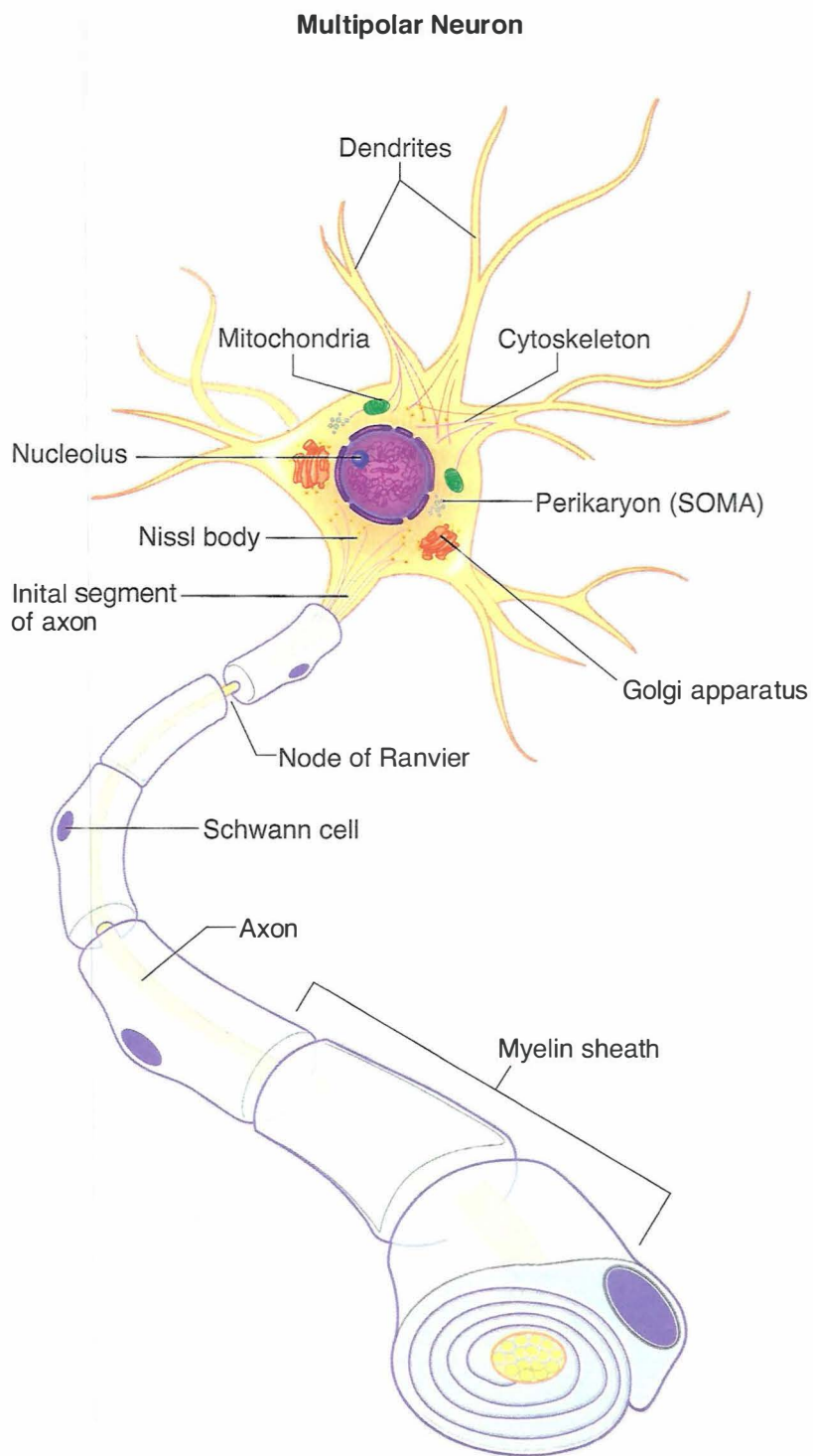

Figure I-5-1. Neuron Structure



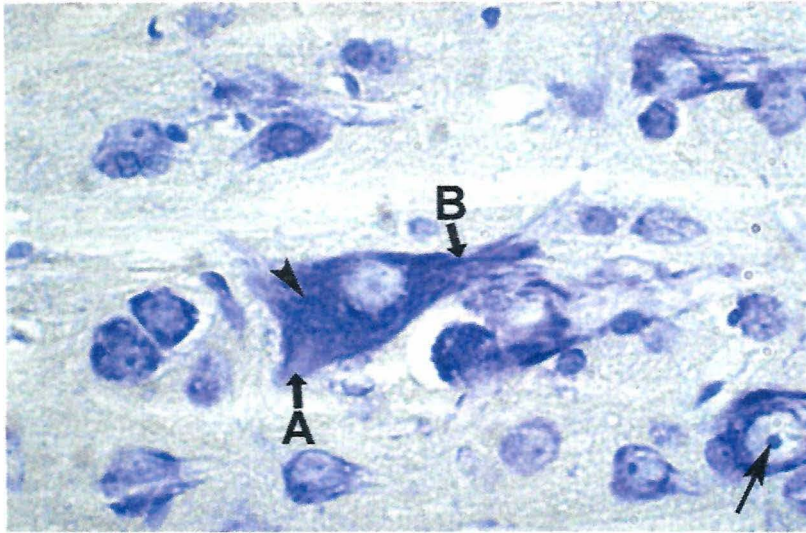

Copyright McGraw-Hill Companies. Used with permission.

Figure I-5-2. Neural Tissue with Nissl stain that stains rough ER in cell body (arrowhead) and proximal parts of dendrites (B)

The axon (A) lacks Nissl substance. The nucleus of an adjacent neuron has a prominent nucleolus (arrow).

Clinical Correlate

CNS Disease and Cytoplasmic Inclusions in Neurons

Lewy bodies are cytoplasmic inclusions of degenerating neurons of the substantia nigra, pars compacta, evident in patients with Parkinson's disease and in cortical and brain-stem neurons in patients with certain forms of dementia.

Negri bodies are eosinophilic cytoplasmic inclusions seen in degenerating neurons in the hippocampus and cerebellar cortex in patients with rabies.

Cytoskeleton

The **cytoskeleton of the neuron** consists of microfilaments, neurofilaments, and microtubules.

Neurofilaments provide structural support for the neuron and are most numerous in the axon and the proximal parts of dendrites.

Microfilaments form a matrix near the periphery of the neuron. A microfilament matrix is prominent in growth cones of neuronal processes and functions to aid in the motility of growth cones during development. A microfilament matrix is prominent in dendrites and forms structural specializations at synaptic membranes. **Microtubules** are found in all parts of the neuron, and are the cytoplasmic organelles used in axonal transport.



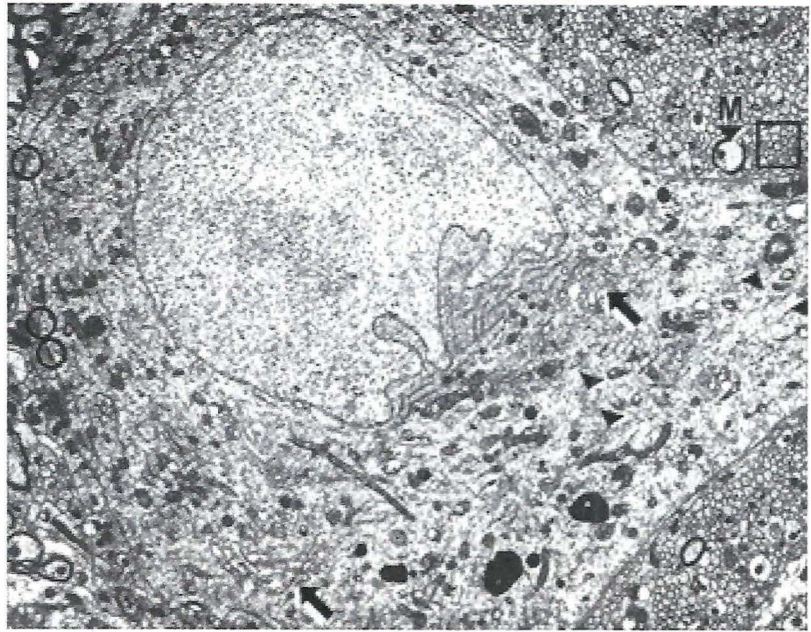

Copyright McGraw-Hill Companies. Used with permission.

Figure I-5-3. EM of Neuropil including the Cell Body of a Neuron with Rough ER (arrowheads) and Golgi (arrows)

Surrounding neuropil has myelinated axons(M) and unmyelinated bare axons (box).

Clinical Correlate

Microtubules and Neuronal Degenerative Diseases

In degenerative neuronal diseases of the CNS, a **tau protein** becomes excessively phosphorylated, which prevents crosslinking of microtubules. The affected microtubules form helical filaments and neurofibrillary tangles and senile plaques in the cell body and dendrites of neurons. **Neurofibrillary tangles** are prominent features of degenerating neurons in Alzheimer's disease, amyotrophic lateral sclerosis, and Down syndrome patients.

Dendrites taper from the cell body and provide the major surface for synaptic contacts with axons of other neurons. **Dendrites may contain spines**, which are small cytoplasmic extensions that dramatically increase the surface area of dendrites. Dendrites may be highly branched; the branching pattern of dendrites may be used to define a particular neuronal cell type.

The **axon** has a **uniform diameter** and **may branch at right angles into collaterals** along the length of the axon, in particular near its distal end. The proximal part of the axon is usually marked by an **axon hillock**, a tapered extension of the cell body that lacks Nissl substance.

The **initial segment** is adjacent to the axon hillock. The membrane of the initial segment contains numerous voltage-sensitive sodium ion channels. The initial segment is the "trigger zone" of an axon where conduction of electrical activity as an action potential is initiated.

If the axon is myelinated, the myelin sheath begins at the initial segment. The cytoplasm of the entire axon lacks free polysomes, Nissl substance, and Golgi apparatus but contains mitochondria and smooth ER.

Anterograde axonal transport moves proteins and membranes that are synthesized in the cell body through the axon to the synaptic terminal. In **fast anterograde transport**, there is a rapid (100–400 mm/day) movement of materials from the cell body to the axon terminal.

Fast anterograde transport is dependent on **kinesin**, which acts as the motor molecule.

Fast anterograde transport delivers precursors of peptide neurotransmitters to synaptic terminals. In **slow anterograde transport**, there is a slow (1–2 mm/day) anterograde movement of soluble cytoplasmic components. Cytoskeletal proteins, enzymes, and precursors of small molecule neurotransmitters are transported to synaptic terminals by slow anterograde transport. Slow transport is not dependent on microtubules or ATPase motor molecules.

Clinical Correlate

Neuropathies and Axonal Transport

- Disruption of fast anterograde transport may result in an axonal polyneuropathy and may be caused by anoxia, which affects mitochondrial oxidative phosphorylation; or by anticancer agents, such as colchicine and vinblastine, which depolymerize microtubules.
- In patients with diabetes, hyperglycemia results in an alteration of proteins that form microtubules, which may disrupt axonal transport. Patients may develop axonal polyneuropathies in long axons in nerves that produces a “glove-and-stockings” pattern of altered sensation and pain in the feet and then in the hands.

Retrograde axonal transport returns intracellular material from the synaptic terminal to the cell body to be recycled or digested by lysosomes.

Retrograde transport also uses microtubules and is slower than anterograde transport (60–100 mm/day). It is dependent on dynein, an ATPase, which acts as the retrograde motor molecule. Retrograde transport also permits communication between the synaptic terminal and the cell body by transporting trophic factors emanating from the postsynaptic target or in the extracellular space.

Glial and Supporting Cells in the CNS and PNS

The supporting, or glial, cells of the CNS are small cells, which differ from neurons. Supporting cells have only one kind of process and do not form chemical synapses. Unlike neurons, supporting cells readily divide and proliferate; gliomas are the most common type of primary tumor of the CNS.

Astrocytes are the most numerous glial cells in the CNS and have large numbers of radiating processes. They provide the structural support or scaffolding for the CNS and contain large bundles of intermediate filaments that consist of **glial fibrillary acidic protein** (GFAP). Astrocytes have uptake systems that

Clinical Correlate

Retrograde Axonal Transport and Neurological Disorders

The polio, herpes, and rabies viruses and tetanus toxins are taken up and retrogradely transported by axons that innervate skeletal muscle.

Herpes is taken up and retrogradely transported in sensory fibers and remains dormant in sensory ganglia.

remove the neurotransmitter glutamate and K^+ ions from the extracellular space. Astrocytes have foot processes that contribute to the blood–brain barrier by forming a glial-limiting membrane. Astrocytes hypertrophy and proliferate after an injury to the CNS; they fill up the extracellular space left by degenerating neurons by forming an astroglial scar. **Radial glia** are precursors of astrocytes that guide neuroblast migration during CNS development.

Microglia cells are the smallest glial cells in the CNS. Unlike the rest of the CNS neurons and glia, which are derived from neuroectoderm, microglia are derived from bone marrow monocytes and enter the CNS after birth. Microglia provide a link between cells of the CNS and the immune system. Microglia proliferate and migrate to the site of a CNS injury and phagocytose neuronal debris after injury. Pericytes are microglia that contribute to the blood–brain barrier.

GLIAL CELLS

Microglia and CNS Disorders

Microglia determine the chances of survival of a CNS tissue graft and are the cells in the CNS that are targeted by the HIV-1 virus in patients with AIDS. The affected microglia may produce cytokines that are toxic to neurons.

CNS microglia that become phagocytic in response to neuronal tissue damage may secrete toxic free radicals. Accumulation of free radicals, such as superoxide, may lead to disruption of the calcium homeostasis of neurons.

Oligodendrocytes form myelin for axons in the CNS. Each of the processes of the oligodendrocyte can myelinate individual segments of many axons. Unmyelinated axons in the CNS are not ensheathed by oligodendrocyte cytoplasm.

Schwann cells are the supporting cells of the peripheral nervous system (PNS), and are derived from neural crest cells. Schwann cells form the myelin for axons and processes in the PNS. Each Schwann cell forms myelin for only a single internodal segment of a single axon. Unmyelinated axons in the PNS are enveloped by the cytoplasmic processes of a Schwann cell. Schwann cells act as phagocytes and remove neuronal debris in the PNS after injury. A **node of Ranvier** is the region between adjacent myelinated segments of axons in the CNS and the PNS.

In all myelinated axons, nodes of Ranvier are sites that permit action potentials to jump from node to node (saltatory conduction). Saltatory conduction dramatically increases the conduction velocity of impulses in myelinated axons.



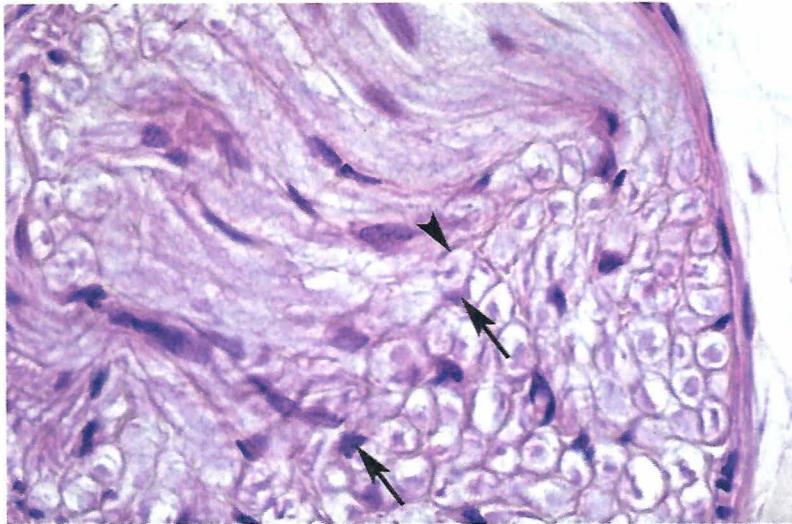

Copyright McGraw-Hill Companies. Used with permission.

Figure I-5-4. Section of a Peripheral Nerve
Endoneurial border of an individual axon (arrowhead)
and two Schwann cell nuclei (arrows) are shown.



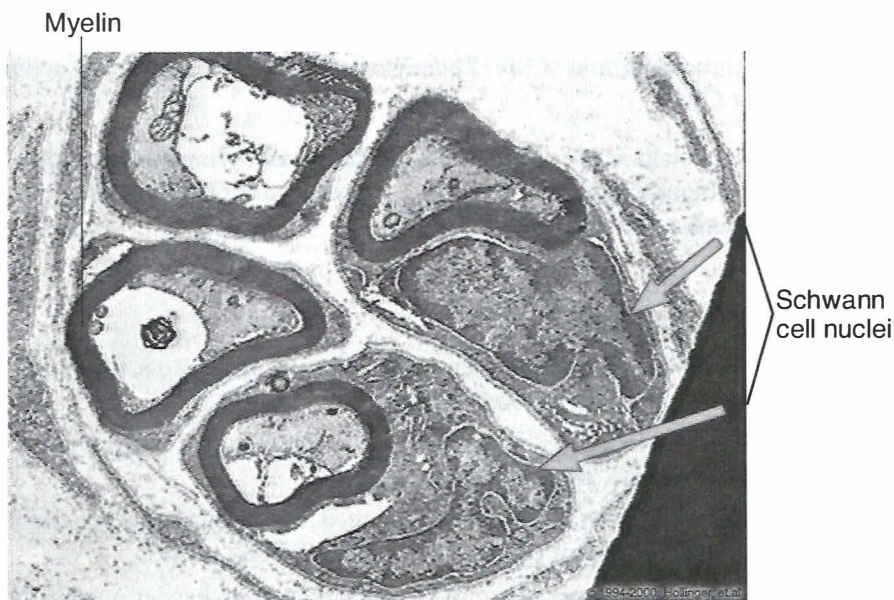

From the IMC, © 2010 DxR Development Group, Inc. All rights reserved.

Figure I-5-5. Axons Cut in Cross-Section

Multiple sclerosis (MS) is marked by the presence of plaques, which are sharply demarcated areas of demyelination. MS plaques tend to form in axons that course near the surfaces of the lateral ventricles, in the floor of the fourth ventricle, or near the pial surfaces of the brain stem or spinal cord.

- In patients with MS, multiple lesions appear over time, but the signs and symptoms may undergo exacerbation and remission

Clinical Correlate

Immune-Related Demyelinating Diseases, MS, and Guillain-Barré Syndrome

In MS, myelin formed by oligodendrocytes undergoes an inflammatory reaction that impairs impulse transmission in axons in the CNS.

- Commonly, 2 or more CNS sensory or motor neural systems are affected in separate attacks.
- The only cranial nerve or spinal nerve affected by MS is the optic nerve because all of the myelin sheaths of its axons are formed by oligodendrocytes.

In **Guillain-Barré syndrome**, myelin formed by Schwann cells in the PNS undergoes an acute inflammatory reaction after a respiratory or gastrointestinal illness. This reaction impairs or blocks impulse transmission of axons in the PNS, resulting in a polyneuropathy. Motor axons are always affected, producing weakness in the limbs. Weakness of cranial nerve (CN) innervated muscles (most commonly those innervated by CNs VI and VII) or respiratory muscles may be seen. Sensory deficits are mild or absent.

Ependymal cells line the ventricles in the adult brain. Some ependymal cells differentiate into choroid epithelial cells, forming part of the choroid plexus, which produces cerebrospinal fluid (CSF). Ependymal cells are ciliated; ciliary action helps circulate CSF.

Tanycytes are specialized ependymal cells that have basal cytoplasmic processes in contact with blood vessels; these processes may transport substances between a blood vessel and a ventricle.

Clinical Correlate

Drugs of Addiction and the Blood–Brain Barrier

Heroin, ethanol, and nicotine are lipid-soluble compounds that readily diffuse across the blood–brain barrier.

Blood–Brain Barrier

- The blood–brain barrier restricts access of micro-organisms, proteins, cells, and drugs to the nervous system.
- The blood–brain barrier consists of capillary endothelial cells, an underlying basal lamina, astrocytes, and pericytes.
- Cerebral capillary endothelial cells and their intercellular tight junctions are the most important elements of the blood–brain barrier.
- Astrocytes and pericytes are found at the blood–brain barrier outside the basal lamina. Astrocytes have processes with “end feet” that cover more than 95% of the basal lamina adjacent to the capillary endothelial cells.

Substances cross the blood–brain barrier into the CNS by diffusion, by selective transport, and via ion channels. Oxygen and carbon dioxide are lipid-soluble gases that readily diffuse across the blood–brain barrier. Glucose, amino acids, and vitamins K and D are selectively transported across the blood–brain barrier. Sodium and potassium ions move across the blood–brain barrier through ion channels.

Chapter Summary

- **Neurons** are composed of a cell body, dendrites, and an axon. They contain pigments such as melanin and lipofuscin.
- The **cell body** (soma or perikaryon) contains a nucleus, other cellular components, and rough endoplasmic reticulum (ER). Microtubules and neurofilaments form the cytoskeleton. They are important for axonal transport.
- **Dendrites** receive and transmit information to the cell body.
- **Axons** arise from the perikaryon or proximal dendrite. They contain microtubules and neurofilaments. Rapid axonal transport utilizes microtubules. Kinesins promote anterograde transport, whereas dynein promotes retrograde transport.
- **Myelin** is the covering of axons and is composed of phospholipids and cholesterol. Axons may be myelinated or nonmyelinated. Schwann cells myelinate a single peripheral nervous system (PNS) axon.
- **Neurons** may also associate with several axons (unmyelinated) without forming myelin. Oligodendrocytes form myelin in the central nervous system (CNS). One oligodendrocyte myelinates many axons.
- The **node of Ranvier** is a collar of naked axon between a proximal and distal bundle of myelin that has myelinated the axon. Its purpose is to allow rapid signal transport by rapidly moving from one node to the next. This process is called saltatory conduction.

LYMPH AND LYMPHATIC DRAINAGE

The lymphatic system drains lymph, excess fluid found in the extravascular space of most tissues. Lymphatic capillaries begin as blind tubes lined by endothelial cells with incomplete basal lamina and without tight junctions. The capillaries drain into larger lymphatic vessels, which have one-way valves, somewhat analogous to those of veins. Larger lymphatics have some surrounding smooth muscle.

Lymph Transport




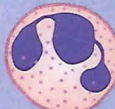

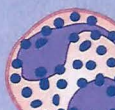
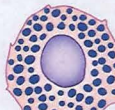
Lymph is first transported to lymph nodes, then by lymphatic vessels from one lymph node to the next, and then back into the systemic venous circulation, through the thoracic duct into the origin of the left brachiocephalic vein or through right lymphatic duct into the origin of the right brachiocephalic vein. Lymphatic vessels are not found in CNS, cartilage, bone, bone marrow, thymus, placenta, cornea, teeth and fingernails.

Most lymph is filtered through multiple lymph nodes on its way to the bloodstream. The lymph nodes, mucosal associated lymphoid tissue (MALT), and spleen act as filters which can collect circulating lymphocytes, antigen sources, antigen-presenting cells, and macrophages from the lymph, providing further opportunities for lymphocyte antigen–interaction, lymphocyte proliferation, and maturation.

Normally, red blood cells are not seen in lymphatics, and lymph is clear and relatively cell-poor. Some lymph, such as that draining from the small intestine after a meal, can have a high lipid content (chylomicrons) and appear opaque (chylous).



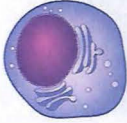
Antigen-Presenting Cells and Immune Cells

Table I-6-1. Cells of the Immune System: Myeloid and Lymphoid

MYELOID Cell	Location	Identifying Features	Function
Monocyte 	Bloodstream, 0–900/ μ L	Horseshoe-shaped nucleus	Phagocytic , differentiate into tissue macrophages
Macrophage 	Tissues	Ruffled membrane, cytoplasm with vacuoles and vesicles	Phagocytosis , secretion of cytokines , present antigen
Dendritic cell 	Epithelia, tissues	Long, cytoplasmic arms	Antigen capture , transport, and presentation (There are also plasmacytoid dendritic cells that look like plasma cells and produce interferon- α .)
Neutrophil 	Bloodstream, 1,800–7,800/ μ L 60–70% of WBCs	Multilobed nucleus; small, pink , specific granules	Phagocytosis of bacteria
Eosinophil 	Bloodstream, 0–450/ μ L 2–4% of WBCs	Bilobed nucleus; large, pink granules	Killing of antibody-coated parasites
Basophil 	Bloodstream, 0–200/ μ L 1% of WBCs	Bilobed nucleus; large, blue granules	Nonphagocytic , release pharmacologically active substances during allergy
Mast cell 	Tissues, mucosa, and epithelia	Small nucleus; cytoplasm packed with large, blue granules	Release of granules containing histamine, etc., during allergy

(Continued)

Table I-6-1. Cells of the Immune System (Cont'd.)

LYMPHOID Cell	Location	Identifying Features	Function
 Lymphocyte	Bloodstream, 1,000–4,000/ μ L, lymph nodes, spleen, submucosa, and epithelia	Large, dark nucleus; small rim of cytoplasm	B cells produce antibody TH cells regulate immune responses Cytotoxic T cells (CTLs) kill altered or infected cells
 Natural killer (NK) lymphocyte	Bloodstream, $\leq 10\%$ of lymphocytes	Lymphocytes with large cytoplasmic granules	Kill tumor/virus cell target antibody-coated cells
 Plasma cell	Lymph nodes, spleen, mucosal-associated lymphoid tissues, and bone marrow	Small dark nucleus, intensely staining Golgi apparatus, "clock face" chromatin pattern	End cell of B-cell differentiation, produce antibody

Abbreviations: CTL, cytotoxic T cell; NK, natural killer; TH, T-helper

The **antigen-presenting cells** in the immune system include follicular dendritic cells, dendritic cells (Langerhans cells), and macrophages that pick up and process antigen. The processed antigens are then presented to T cells that have specific T-cell receptors that recognize the antigen. The processed antigen must be presented in conjunction with host major histocompatibility protein complexes (MHCs) that are also on the surface of the antigen-presenting cell. The type of histocompatibility protein (MHC type I or MHC type II) required varies with the type of T cell.

T lymphocytes recognize antigens presented with MHC I complexes and T helper lymphocytes recognize antigens presented with MHC type II complexes. The T cells can proliferate, can form cytotoxic T cells, or can form cells that promote or suppress the immune response of antibody producing B cells that recognize the same antigens. The stimulated T cells can also travel via the bloodstream and populate other lymphoid tissues throughout the body.

B lymphocytes that express antibody with high-affinity binding to the antigen are stimulated by the T helper cells to proliferate, giving rise both to long-term memory cells, which can circulate to lymphoid tissue throughout the body; and to antibody-secreting plasma cells, which usually secrete their antibody locally and usually do not circulate in peripheral blood.

Note

Dendritic cells and macrophages are derived from monocytes. Follicular dendritic cells are **not** derived from monocytes and are found in lymph nodes.

Note**In a follicle (nodule):**

- (1) B-cells proliferate after helper T cells activate them by antigen presentation.
- (2) Mature B cells stop dividing, migrate around germinal centers and contact follicular cells.
- (3) B cells with high-affinity surface Ig migrate to medullary cords and become plasma cells that secrete IgM or IgG into lymph.
- (4) Mature B cells not antigen-specific accumulate in the mantle

LYMPH NODES

Lymph nodes contain a distinct cortex and a distinct medulla, with the cortex being subdivided into an outer cortex that contains germinal centers and an inner or paracortex. The B cells tend to proliferate in the pale-staining **germinal centers** of follicles of the outer **cortex**, while the T cells proliferate in the intervening diffuse inner or paracortex between and below the follicles.



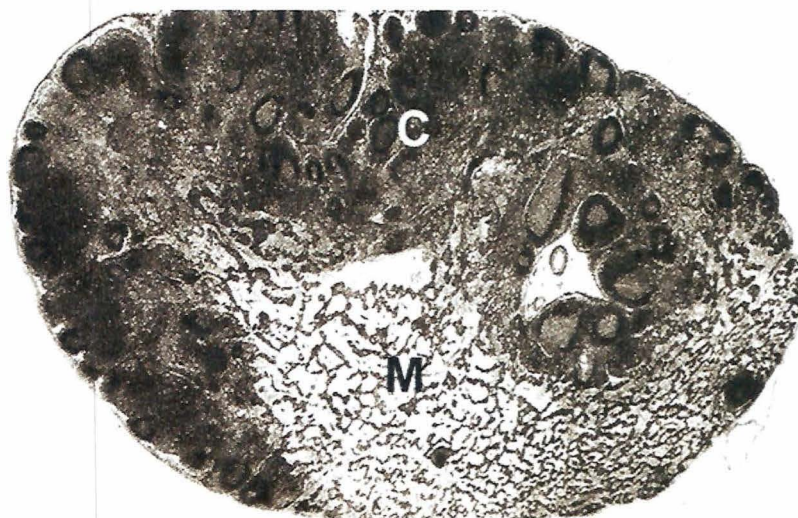

Copyright McGraw-Hill Companies. Used with permission.

Figure I-6-1. Lymph node with distinct cortex (C) and medulla (M)

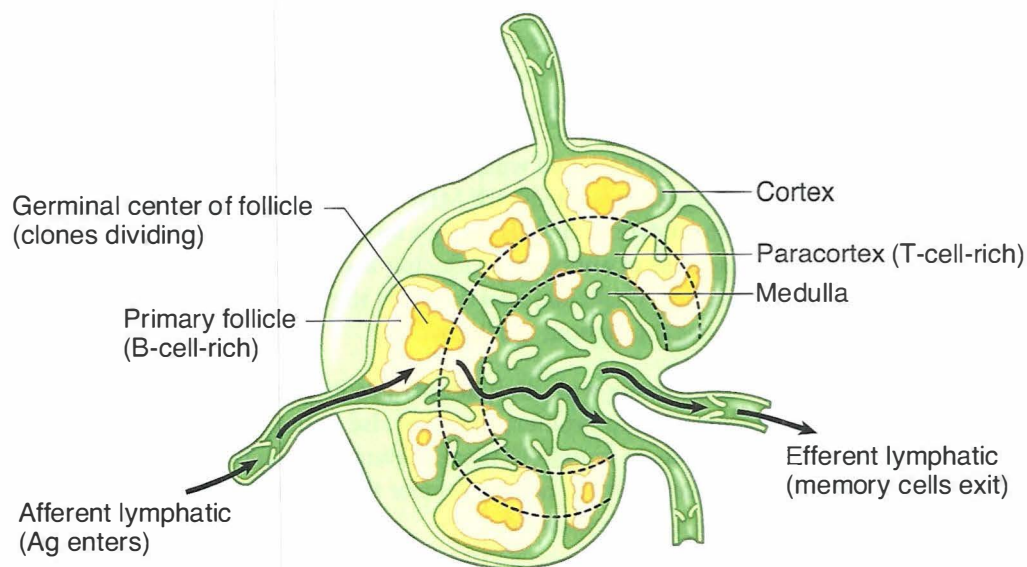

Figure I-6-2. Lymph node

Lymph Circulation

In lymph nodes, the B and T cells have exited the blood circulation, having come initially from bone marrow or thymus, respectively, but continue to circulate from one site to another for long periods, up to years. The lymph nodes also contain antigen-presenting cells and provide opportunities for lymphocytes to encounter antigens that they have been programmed to recognize, either for the first time or after prior encounter with resulting proliferation, maturation, and migration from another part of the immune system.

Afferent lymphatics carry lymph from peripheral tissues or other lymph nodes. Afferent lymphatics enter lymph nodes by piercing the capsule of the node around its periphery. The lymph drains into a peripheral **subcapsular sinus**, which empties into smaller paratrabecular sinuses that pass through the cortex of the node. In the cortex are resident **T and B lymphocytes, macrophages and antigen presenting cells**, and **stromal reticulin cells**, as well as small blood vessels, including post-capillary venules with high (cuboidal rather than squamous) endothelial cells (**HEVs**). HEVs are specialized to allow lymphocytes to exit the bloodstream in nodes or other extranodal lymphoid sites.

Efferent lymphatics convey **T-cell progeny and B memory cells** from the node at the medulla at the hilum of the node and travel via lymphatics to other lymph nodes or the bloodstream. Some B cells give rise to **plasma cells** that populate the medullary **cords** deep to the cortex and secrete antibody into blood and lymph, which is then carried to the rest of the body. Normally few if any plasma cells circulate in the peripheral blood, in contrast to other lymphocyte cell types.

MUCOSA-ASSOCIATED LYMPHOID TISSUE OF THE GUT (GALT)

In **mucosa-associated lymphoid tissue of the gut (GALT)** the overlying epithelium can be specialized to transport antigens through the epithelial layer to the underlying lymphoid cells. The **ileum** has a high concentration of GALT organized into **Peyer's patches**, which are partially covered on their luminal surface by special **microfold or M cells**. M cells are epithelial cells that can pick up antigens from the ileal lumen and present them to B cells, which have surface immunoglobulin that recognizes the antigens. The B cells that recognize antigen from the M cells then present the antigen to T-helper cells via follicular dendritic cells.



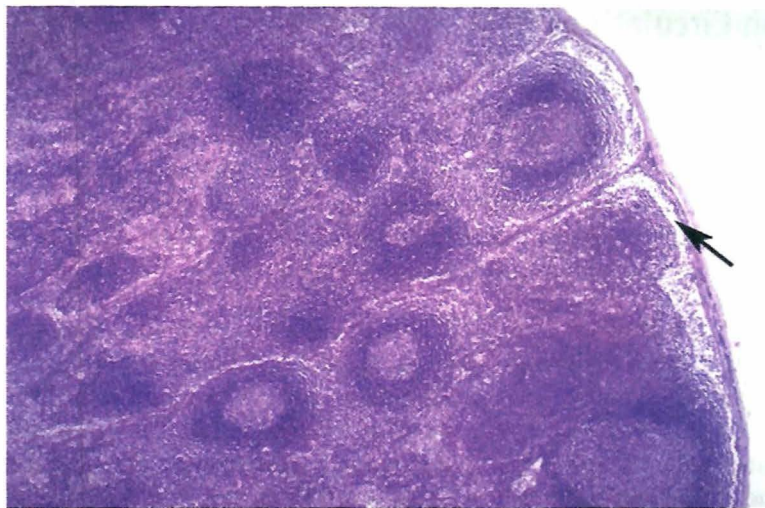

Copyright McGraw-Hill Companies. Used with permission.

Figure I-6-3. Cortex of a Lymph Node with Several Germinal Centers
Afferent lymphatics drain into the subcapsular sinus (arrow).



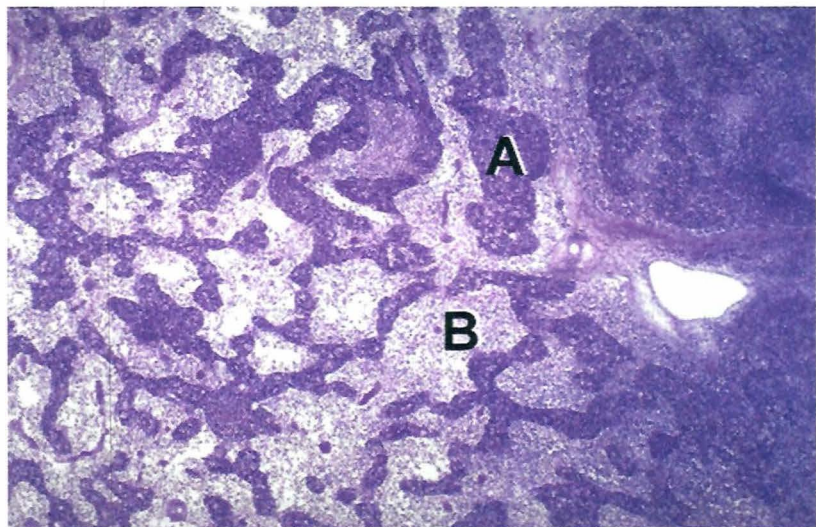

Copyright McGraw-Hill Companies. Used with permission.

Figure I-6-4. Medulla of a Node with Medullary Cords (A)
and Medullary Sinuses (B)

SPLEEN

In contrast to lymph nodes and thymus that have distinct layers (cortex and medulla) in which different functions are segregated, the white pulp of the spleen is arranged in periarteriolar aggregates of lymphocytes and antigen-processing cells surrounded by red pulp.

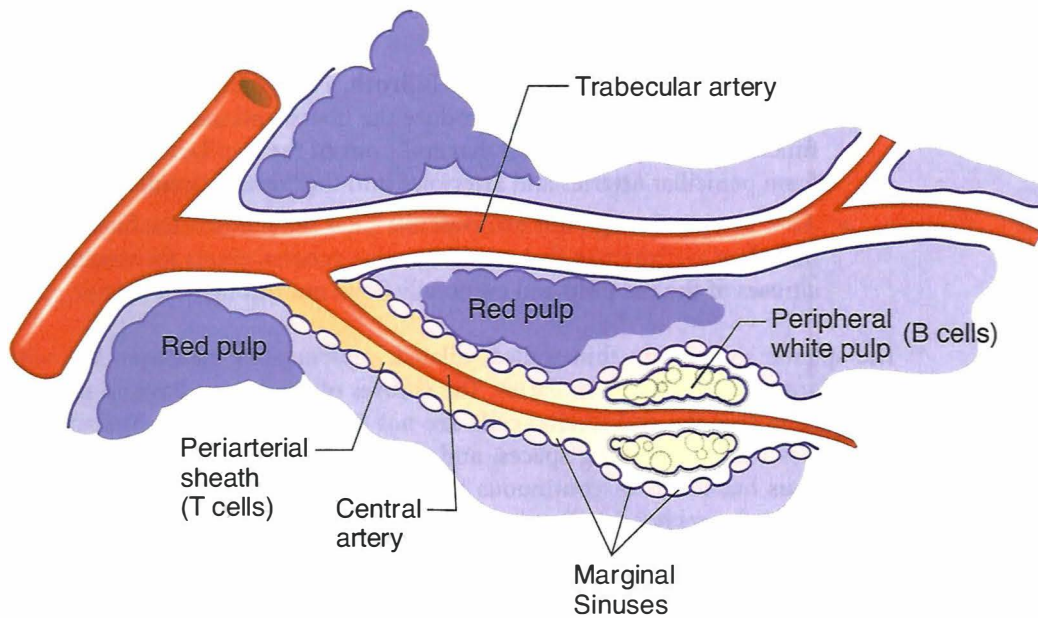

Figure I-6-5. Spleen Schematic



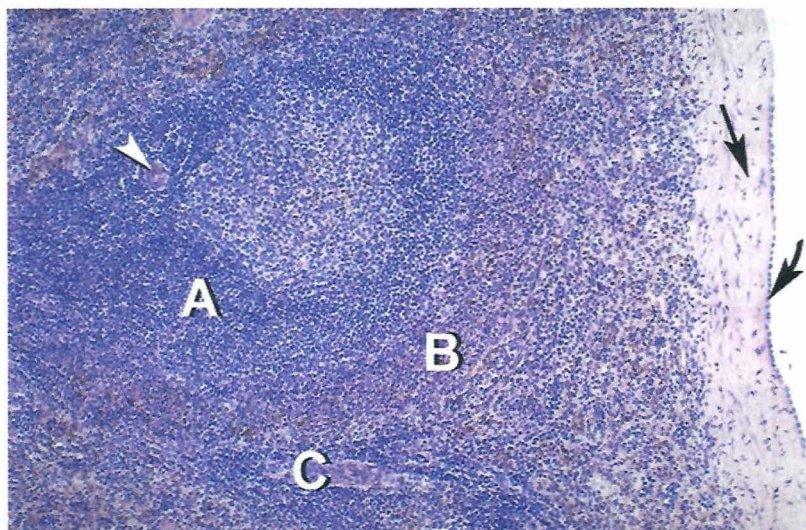

Copyright McGraw-Hill Companies. Used with permission.

Figure I-6-6. Spleen that lacks a distinct cortex and medulla.

Areas of white pulp (A) are randomly interspersed with red pulp (B) and connective tissue trabeculae (C). There is a dense connective tissue capsule (arrow), a covering layer of mesothelium (curved arrow) and central artery (arrowhead).

Red Pulp

Red pulp filters and clears the bloodstream of damaged or aging red blood cells, particulate matter, large antigens including bacteria and unwanted cells. It carries this function out in a distinct stroma with macrophages. The red pulp consists of cords and sinuses.

The red pulp is structured like the medulla of a lymph node, with areas of splenic parenchyma present between vascular sinuses.

- The red pulp consists of **cords of Billroth**, a collection of reticulin fibers, the reticular cells that produce the fibers, and macrophages that function as a filter for blood that spills out of the capillaries derived from penicillar arteries and arterioles into the “**open**” circulation.
- After passing through this extravascular filter mechanism, the blood, including erythrocytes that pass the testing process, enters the vascular **sinuses of the red pulp** and eventually flows out through the splenic vein.

The splenic sinuses are thin-walled, dilated, capillary-like channels, but with much larger lumens than capillaries. The **sinuses of the spleen** have an unusual structure in that the **endothelial cells are not tightly apposed** to one another, sometimes with intervening spaces, and the surrounding **basal lamina is not continuous** but forms discontinuous bands around the outside of the sinuses (analogous to barrel hoops). The sinusoids are relatively permeable to the passage of cells into and out of their lumens, and that gives neighboring macrophages easy access to the lumens of the sinusoids for removal of particulates and antigens.

White Pulp

White pulp is a site for collection of antigens from the bloodstream (in contrast to lymph nodes which collect antigens from lymph) and provides an optimal environment for T and B lymphocytes and antigen-presenting cells to respond to the antigens.

The **white pulp** is organized as a **sheath of T lymphocytes** that surround a small **central artery**. Adjacent to the central artery are **eccentric nodules of B lymphocytes**. Functionally, the B-cell nodules are equivalent to those of follicles in the outer cortex of a lymph node, and when some of the B cells respond to an antigen, germinal centers and mantles are formed, as in lymph nodes. The **periarterial lymphoid sheath (PALS)** is therefore a cylindrical structure, but is often seen in cross section in tissue, creating the rounded white-pulp areas.



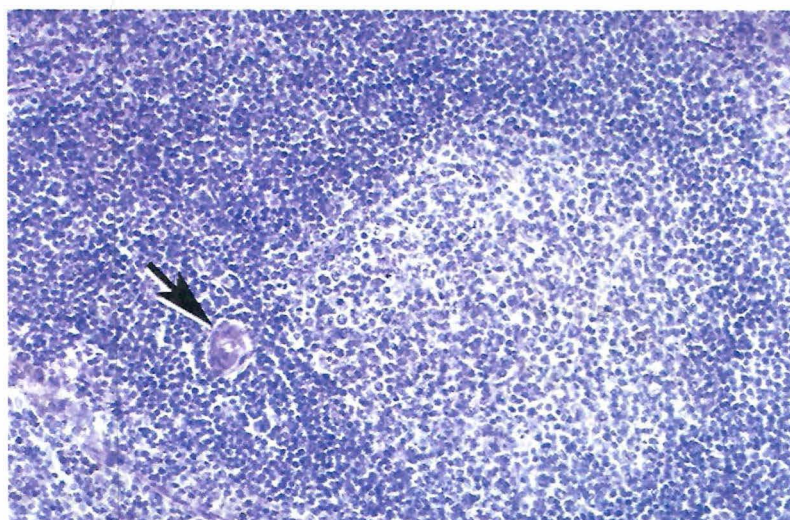

Copyright McGraw-Hill Companies. Used with permission.

Figure I-6-7. White Pulp

A central artery (arrow) lies adjacent to a light-staining germinal center.

After passing through the white pulp, the central artery gives rise to smaller **penicillar** arteries that enter the red pulp. Other radial artery and arteriolar branches of the central arteries empty into marginal located at the margin or outer zone of the white pulp, at its interface with red pulp. This provides an opportunity for blood-borne antigens to be removed from the blood by neighboring macrophages, making them available to antigen-processing cells, T and B lymphocytes of the white pulp, and initiating an immune response. These marginal sinuses eventually drain into splenic veins.

THYMUS

Like the lymph node, the thymus is divided into a distinct cortex and medulla. The thymus serves as a site of **maturation of T-lymphocyte precursors** after they exit from the bone marrow and arrive at the thymus via blood circulation. As these T cells develop, they are in intimate contact with **epithelial cells** of the thymus, also connected by desmosomes called **dendritic epithelial cells** because they have extensive thin branches of their cytoplasm extending out from the cell bodies. Because of the extensive branching of the epithelial cytoplasm there is extensive surface interaction possible between the developing T lymphocytes and thymic epithelial cells.

The thymic epithelial cells of the cortex are involved in clonal selection of T cells. As the cells complete this process, the second set of dendritic epithelial cells involved in clonal deletion of self-reactive T cells is located deeper in the medulla. The cortex is recognized by its darker staining. It has a high concentration of close-packed small lymphocytes with little cytoplasm and only a few epithelial cells and other cells. The medulla appears paler due to higher content of epithelial and other cells with more cytoplasm separating the lymphocyte nuclei. Medullary thymic epithelial cells form small aggregates of squamous epithelial cells called **Hassall's corpuscles**. **Hassall's corpuscles** are a reliable histologic marker for thymic medulla.

Another aspect of the thymus is that in the early stages of T-cell maturation when positive and negative selection are taking place, there is a functional **blood-thymic barrier** created by **cortical thymic epithelial cells**. These cells interact with the endothelium of thymic cortical blood vessels that “protects” the developing thymic lymphocytes from exposure to foreign antigens.

Note

95% of developing T cells die in the thymic cortex.

Note

The blood–thymus barrier consists of cortical thymic reticular cells joined by desmosomes, a dual basal lamina, and endothelial cells joined by tight junctions.

Note

Hassall's corpuscles secrete lymphopoietin that stimulates T-cell maturation in the medulla.



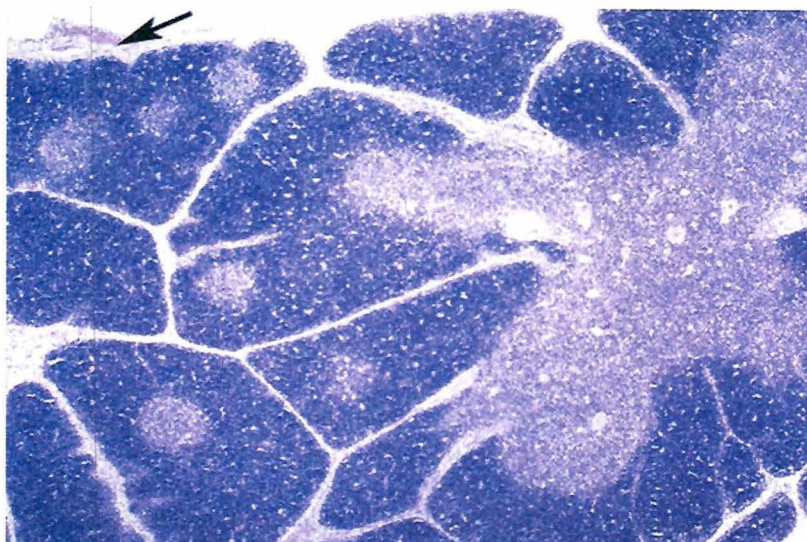

Copyright McGraw-Hill Companies. Used with permission.

Figure I-6-8. Thymus with dark-staining cortex, lighter-staining medulla and connective tissue capsule (arrow)



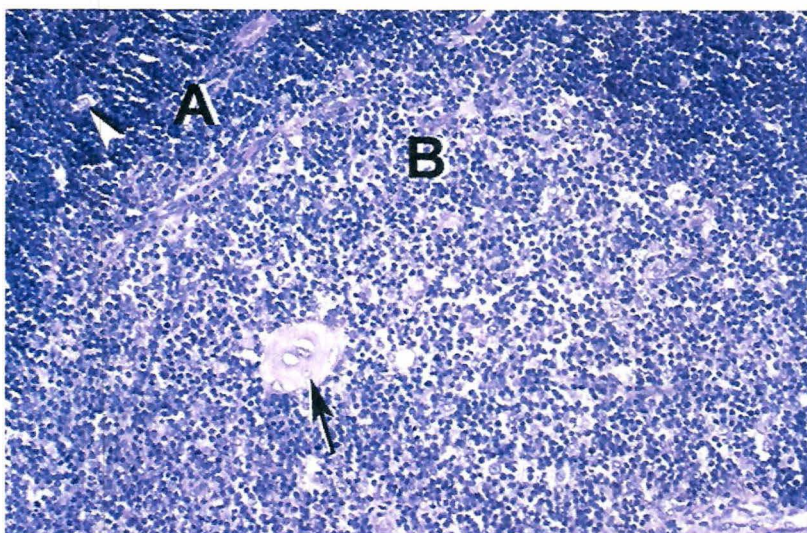

Copyright McGraw-Hill Companies. Used with permission.

Figure I-6-9. Thymic cortex (A), medulla (B), and Hassall's corpuscle (arrow)

- In the infant thymus there will be a well-developed outer cortex and a more central and pale medulla.
- In the thymus from an adult, most T-lymphocyte development is over and the thymus has undergone regression. This is characterized by a decrease in lymphocyte population, infiltration by adipose tissue, and loss of a clear distinction between cortex and medulla. Hassall's corpuscles are still present and often show central cystic degeneration.

- In both infant and adult thymus there are prominent extensions of the fibrous capsule (trabecula) that extend deep into the thymus, separating incomplete lobules of thymic tissue. This is a distinctive feature of thymus compared to other lymphoid organs such as spleen and lymph node, as they are not as well divided into lobules.

Chapter Summary

- **The thymus** contains trabeculae and has a cortical and medullary region. Epithelial reticular cells and Hassall's corpuscles are located within the medulla. The cortex lacks germinal centers. The thymus protects developing T cells by the blood–thymus barrier.
- **The lymph node** has 3 layers: outer cortical, inner cortical (paracortical), and medullary. The outer cortical layer contains most of the nodules and germinal centers. Most of the **B lymphocytes** reside here, whereas **T lymphocytes** reside in the paracortical layer. **Dendritic cells** within lymph nodes are antigen-presenting cells. High endothelial venules are the site of repopulation of lymph nodes and are located within the paracortical zones.
- **The spleen** is very vascular and has red and white pulp. **White pulp** is composed of lymphoid tissue. T lymphocytes are located in the periarterial sheaths, while peripheral white pulp and germinal centers contain B lymphocytes. **Red pulp** consists of splenic cords and venous sinusoids. Its function is to delay passage of defective red blood cells to enable their elimination through phagocytosis by macrophages.

Respiratory System

7

The lung is an organ that functions in the intake of oxygen and exhaling of CO_2 . Approximately 14 times each minute, we take in about 500 mL of air per breath. Inspired air will be spread over 120 square meters of the surface area of the lungs. The air–blood barrier has to be thin enough for air to pass across but tough enough to keep the blood cells inside their capillaries.

Lungs are opened to the outside world so that they are susceptible to environmental insults in the form of pollution and infectious bacteria.

The lungs receive the entire cardiac output and are positioned to modify various blood components. The pulmonary endothelium plays an active role in the metabolic transformation of lipoproteins and prostaglandins. **The enzyme that converts angiotensin I to angiotensin II is produced by the lung endothelial cells.**

Clinical Correlate

- Any disease that affects capillaries also affects the extensive capillary bed of the lungs. Bacteria which colonize the lungs may damage the barriers between the alveoli and the capillaries, gaining access to the bloodstream (a common complication of bacterial pneumonia).
- In individuals with allergies, smooth-muscle constriction reduces the diameter of air tubes and results in reduced air intake.
- Lung cancers commonly develop from bronchi (smoking, asbestos, and excessive radiation are the main causes).
- Mesothelioma is a malignant tumor of the pleura (causative agent: asbestos dust).

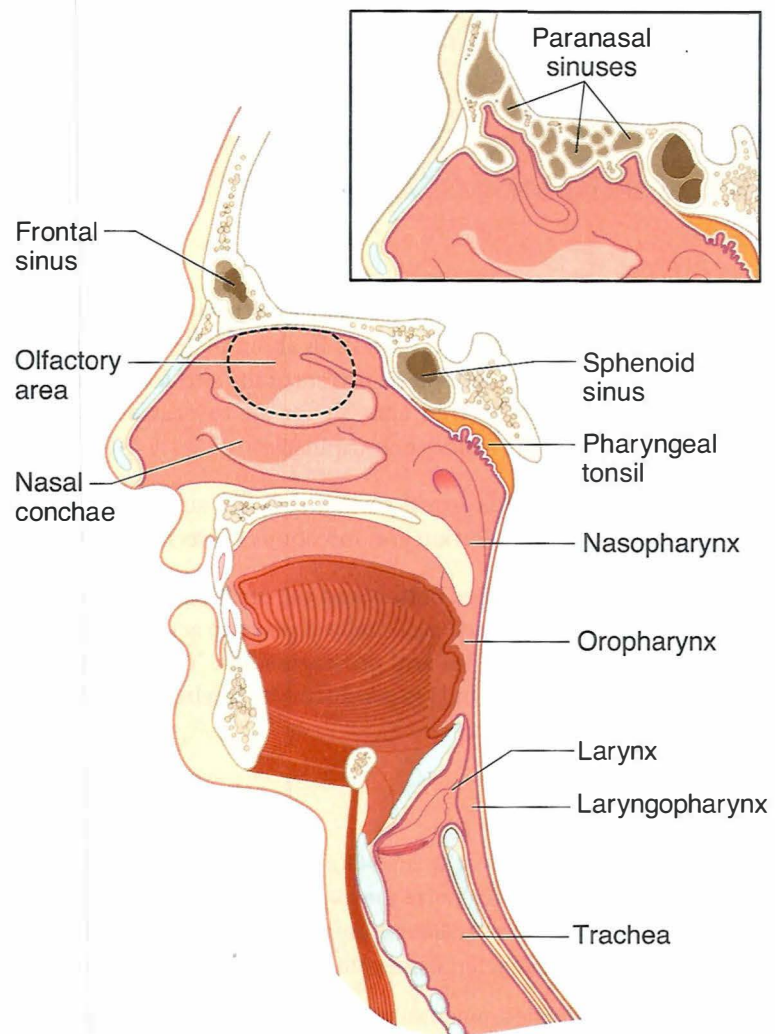

Figure I-7-1. Respiratory pathways

Table I-7-1. Histologic Features of Trachea, Bronchi, and Bronchioles

	Trachea	Bronchi	Bronchioles
Epithelia	Pseudostratified ciliated columnar (PCC) cells, goblet cells	PCC to simple columnar cells	Ciliated, some goblet cells, Clara cells in terminal bronchioles
Cartilage	16–20 C-shaped cartilaginous rings	Irregular plates	None
Glands	Seromucous glands	Fewer seromucous glands	None
Smooth muscle	Between open ends of C-shaped cartilage	Prominent	Highest proportion of smooth muscle in the bronchial tree
Elastic fibers	Present	Abundant	Abundant

PULMONARY DEFENSE MECHANISMS

Inhaled air contains hazardous dusts, chemicals, and microorganisms, yet lung tissue is usually sterile. Inhaled particles are deposited on the walls of airways according to size.

- Particles 10 microns in diameter or larger are trapped in the nose and are removed by sneezing, blowing, or swallowing.
- Particles 3–10 microns in diameter are trapped and removed by the tracheobronchial mucociliary escalator.
- Particles 0.5–3 microns in diameter (bacterial size) may reach the alveolar tissue and are removed by alveolar clearance.
- Macrophages that reside in the alveolar spaces phagocytose the small particles and transport them by amoeboid movement into bronchioles, lymphatics, and capillaries. Sometimes they remain trapped in connective tissue septa.

TRACHEA

The **trachea** is a hollow tube, about 10 cm in length (and about 2 cm in diameter), extending from the larynx to its bifurcation at the carina to form a primary bronchus for each lung. The most striking structures of the trachea are the C-shaped hyaline cartilage rings. In the human there are about 16 to 20 of them distributed along the length of the trachea. The rings overlap in the anterior part of the trachea. The free posterior ends of the C-shaped cartilages are interconnected by smooth-muscle cells.



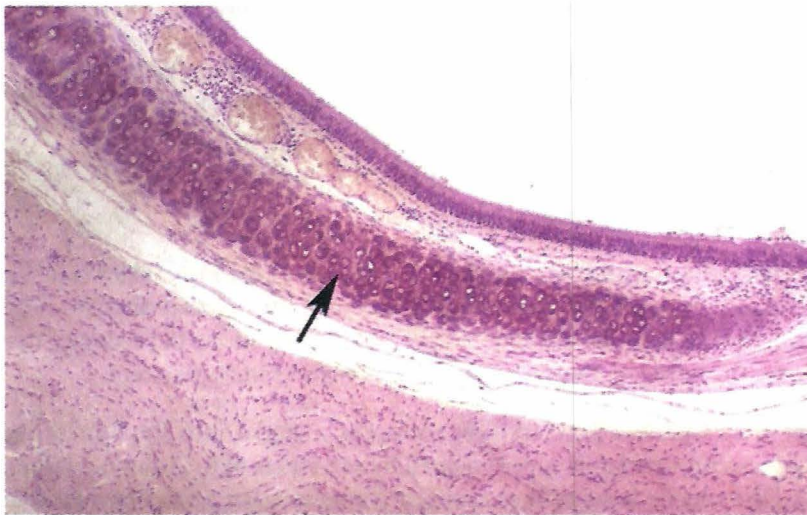

Copyright McGraw-Hill Companies. Used with permission.

Figure I-7-2. Trachea with a hyaline cartilage ring (arrow) and pseudostratified columnar epithelium

The trachea is composed of concentric rings of mucosa, submucosa, an incomplete muscularis, and an complete adventitia.

- The mucosa has 3 components: a pseudostratified epithelium, an underlying vascularized loose connective tissue (lamina propria) that contains immune cells, and a thin layer of smooth-muscle cells (muscularis mucosa).

Clinical Correlate

If mucosal clearance is ineffective, or the mechanism overwhelmed, infection (pathogenic bacteria) or pneumoconiosis (dust-related disease) may follow.

In cystic fibrosis, the secreted mucus is thick or viscous and the cilia have a difficult time moving it toward the pharynx. Patients with this disease have frequent infections of the respiratory system.

Clinical Correlate

Patients lacking dynein have immotile cilia or **Kartagener syndrome**.

With immotile cilia, patients are subject to many respiratory problems because their cilia cannot move this mucus layer with its trapped bacteria. Males also possess immotile sperm.

- The submucosa is a vascular service area containing large blood vessels. Collagen fibers, lymphatic vessels and nerves are also present in this layer.
- The outside covering of the trachea, the adventitia, is composed of several layers of loose connective tissue.

The epithelial lining of the trachea and bronchi is pseudostratified columnar in which all cells lie on the same basal membrane but only some reach the luminal surface. The only other place in the body with this epithelium is the male reproductive tract.



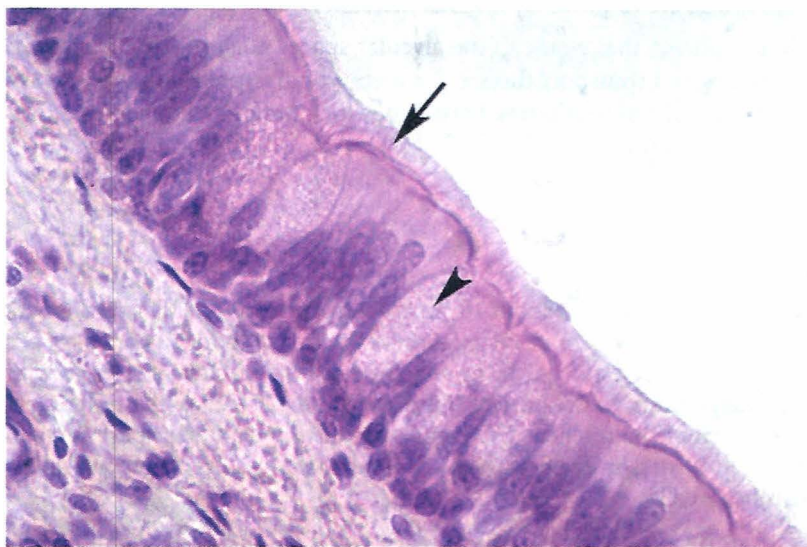

Copyright McGraw-Hill Companies. Used with permission.

Figure I-7-3. Pseudostratified columnar epithelium with goblet cells (arrowhead) surrounded by ciliated cells (arrow)

Tracheal Epithelial Cell Types

Columnar cells extend from the basal membrane to the luminal surface. These cells contain approximately 200 to 300 apical cilia per cell that are intermingled with microvilli. The cilia are motile and beat to help move the secreted mucus layer over the lining of the trachea and out of the respiratory system.

Goblet cells secrete a polysaccharide mucous material into the lumen of trachea. Mucus production is supplemented by secretions of the submucosal mixed glands. The mucus layer of the respiratory system traps particulate substances (dust, bacteria, and viruses) and absorbs noxious water-soluble gases such as ozone and sulfur dioxide. The mucus sticky layer is moved by the beating cilia toward the pharynx where it is swallowed. This movement is known as the mucociliary escalator system. Most material (dust and bacteria) is trapped in the mucus layer, and is removed and digested.

Pulmonary neuroendocrine (PNE) cells are comparable to the endocrine cells in the gut. These epithelial neuroendocrine cells have been given various names:

- **APUD cells** (Amino-Precursor-Uptake-Decarboxylase), **DNES cells** (Diffuse Neuro Endocrine System) and **K** (Kulchitsky) **cells**. The granules in these neuroendocrine cells contain hormones and active

peptides, bombesin (gastrin-releasing factor), leu-enkephalin, serotonin, and somatostatin. These cells occur in clusters and are often located at airway branch points.

- **Brush cells** may represent goblet cells that have secreted their products or intermediate stages in the formation of goblet or the tall ciliated cells. They have short microvilli on their apical surfaces. Some of these cells have synapses with intraepithelial nerves, suggesting that these cells may be sensory receptors.

Basal cells are stem cells for the ciliated and goblet cells. The stem cells lie on the basal membrane but do not extend to the lumen of the trachea. These cells, along with the epithelial neuroendocrine cells, are responsible for the pseudostratified appearance of the trachea.

BRONCHI

The **bronchial tree** forms a branching airway from the trachea to the bronchioles. When the primary bronchi enter the lung, they give rise to 5 secondary or lobar bronchi—3 for the right lung and 2 for the left. The 5 lobes are further subdivided into 10 tertiary or segmental bronchi in each lung, which form bronchopulmonary segments.



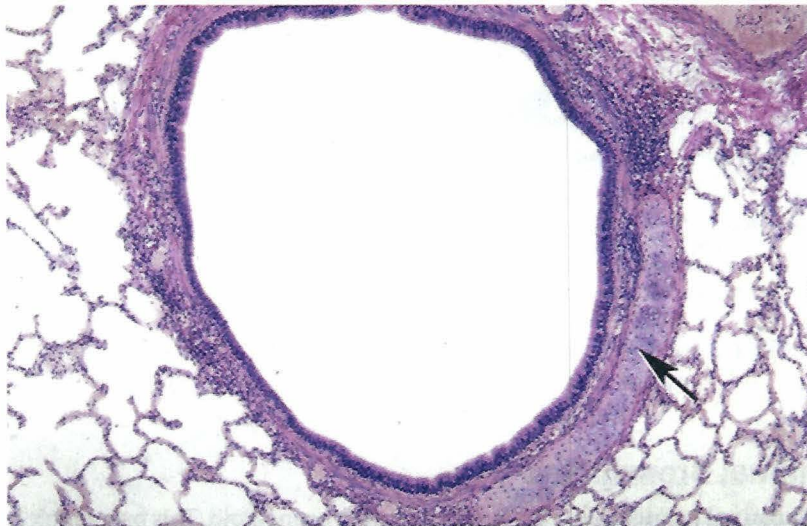

Copyright McGraw-Hill Companies. Used with permission.

Figure I-7-4. Bronchus with a plate of cartilage (arrow)

The epithelial lining of the bronchi is also pseudostratified. It consists of **ciliated columnar cells**, **basal cells**, **mucus cells**, **brush cells** and **neuroendocrine** (APUD, DNES, or K) **cells**. There are also seromucous glands in the submucosa that empty onto the epithelial surface via ducts. The walls of bronchi contain irregular plates of cartilage and circular smooth-muscle fascicles bound together by elastic fibers. The number of goblet cells and submucosa glands decreases from the trachea to the small bronchi.

Clinical Correlate

The columnar and goblet cells are sensitive to irritation. The ciliated cells become taller, and there is an increase in the number of goblet cells and submucosal glands.

Intensive irritation from smoking leads to a squamous metaplasia where the ciliated epithelium becomes a squamous epithelium. This process is reversible.

Clinical Correlate

Bronchial metastatic tumors arise from Kulchitsky cells.

Clinical Correlate

Cystic fibrosis that results in abnormally thick mucus is in part due to defective chloride transport by Clara cells.

Clinical Correlate

Chronic obstructive pulmonary disease (COPD) affects the bronchioles and includes emphysema and asthma.

- Emphysema is caused by a loss of elastic fibers and results in chronic airflow obstruction.
- Asthma is a chronic process characterized by a reversible narrowing of airways.
- Asthma is reversible; emphysema is not.

BRONCHIOLES

The **wall of a bronchiole** does not contain cartilage or glands. The smooth-muscle fascicles are bound together by elastic fibers. The epithelium is still ciliated, but is a simple cuboidal or columnar epithelium rather than pseudostratified. The epithelial lining of the airway is composed of **ciliated cells** (goblet and basal cells are absent in the terminal bronchioles) and an additional type called the **Clara cell**.

Clara cells (also called bronchiolar secretory cells) are nonciliated and **secrete a serous solution similar to surfactant**. They aid in the **detoxification of airborne toxins**, and serve as a **stem cell for the ciliated cells** and for themselves. The number of Clara cells increases in response to increased levels of pollutants like cigarette smoke. **Clara cells are most abundant in the terminal bronchioles, where they make up about 80 % of the epithelial cell lining**; they are also involved with chloride ion transport into the lumens of the terminal bronchioles.



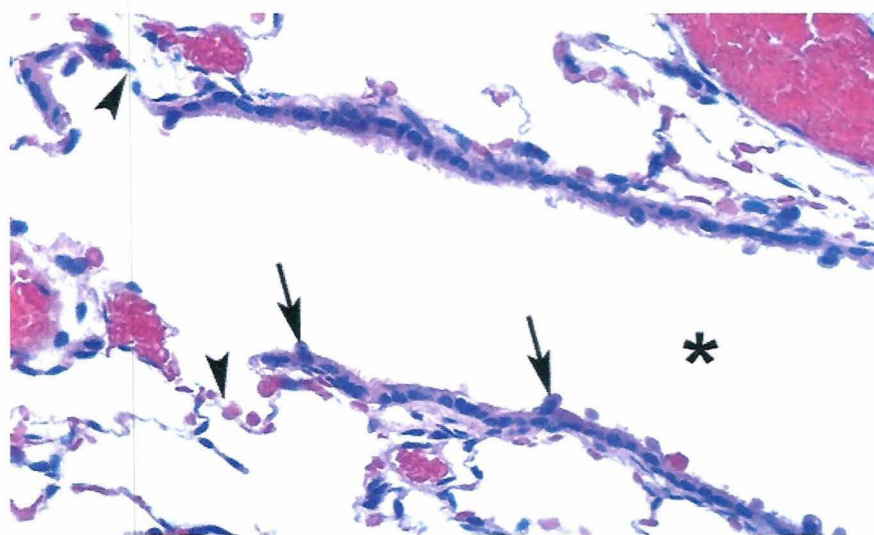

Copyright McGraw-Hill Companies. Used with permission.

Figure I-7-5. Terminal bronchiole lumen (asterisk) with epithelium containing ciliated cells and Clara cells (arrows)

Terminal Bronchioles

The **terminal bronchiole** is the last conducting bronchiole. This bronchiole is followed by **respiratory bronchioles** which are periodically interrupted by alveoli in their walls. The goblet cells are absent from the epithelial linings of the respiratory bronchioles, but are still lined with a sparse ciliated cuboidal epithelium that prevent the movement of mucous into the alveoli. After the last respiratory bronchiole, the wall of the airway disappears and air enters the alveoli.

ALVEOLAR DUCTS, ALVEOLAR SACS, AND THE ALVEOLI

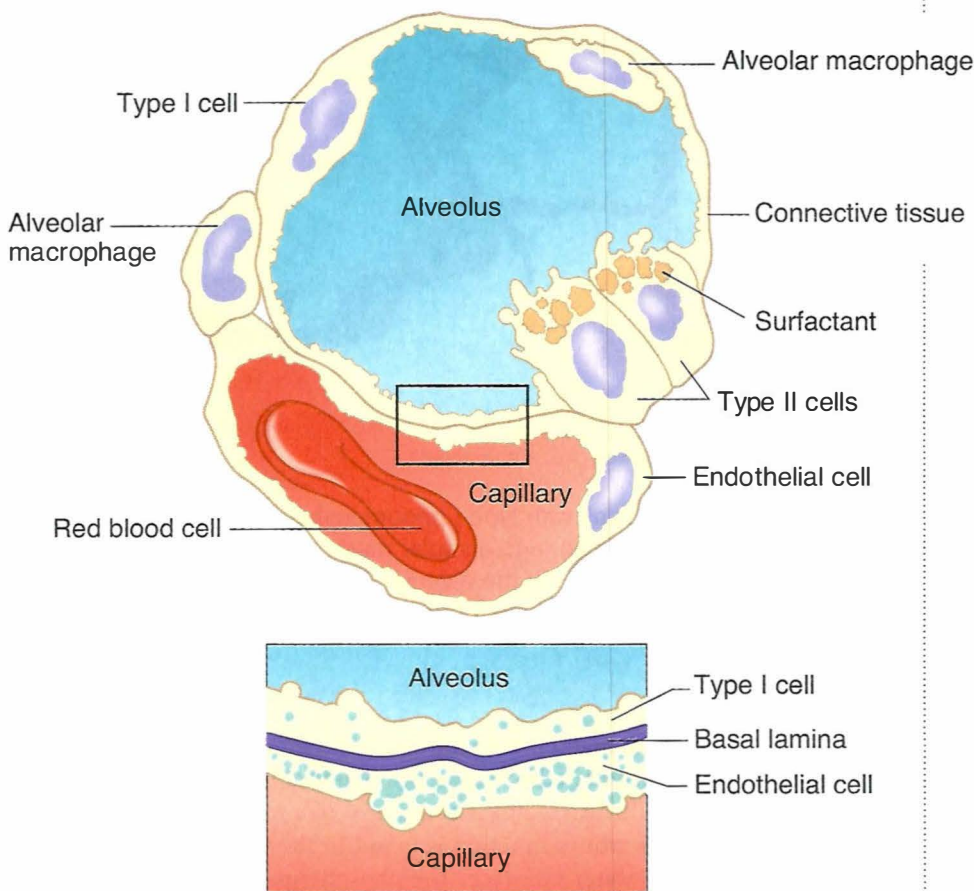

Figure I-7-6. Alveolus and blood–air barrier

The **alveolar ducts and sacs** have little or no walls and consist almost entirely of alveoli. The alveoli constitute 80 to 85% of the volume of the normal lung. There are 300 million alveoli in the lungs. Each alveolus is approximately 200 microns in diameter. The cuboidal epithelium of the respiratory bronchioles and the alveolar ducts are continuous with the squamous cells lining the alveoli.

The **type I pneumocyte** is the major cell lining cell of the alveolar surfaces (also called small alveolar cell or alveolar type I cell).

- These cells represent only 40% of the alveolar lining cells, but are spread so thinly that they cover about 90 to 95% of the surface.
- These cells are post-mitotic.

The **type II pneumocyte** is the other major alveolar cell (also called the great alveolar cell because of its size). Other names for this cell type include granular pneumocyte, septal cell, corner cell, niche cell, and alveolar type II.

- Though they constitute 60% of the cells lining the alveoli, they form only 5 to 10% of the surface.
- They are large, round cells with “myelin figures” in their apical cytoplasm which represent the remnants of surfactant after histological processing.
- The type II cells serve as stem cells for themselves and the type I cell.



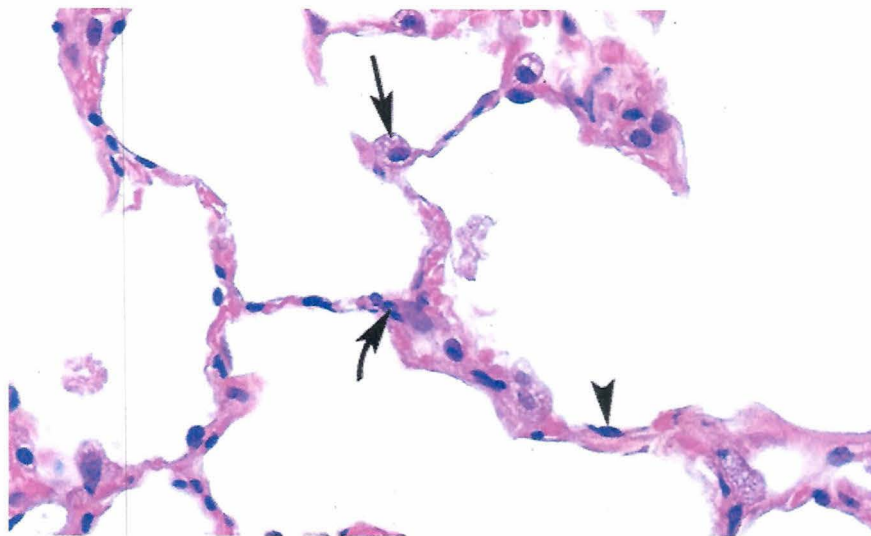

Copyright McGraw-Hill Companies. Used with permission.

Figure I-7-7. Alveoli with type I pneumocytes (arrowhead), type II pneumocytes (arrow), and alveolar macrophage (curved arrow) in the alveolar wall.

Clinical Correlate

Surfactant is synthesized after week 35 of gestation. Corticosteroids induce the fetal synthesis of surfactant. High insulin levels in diabetic mothers antagonize the effects of corticosteroids.

Infants of diabetic mothers have a higher incidence of respiratory distress syndrome.

Surfactant

Surfactant is essential to maintain the normal respiratory mechanics of the alveoli. Production of surfactant in the fetus is essential for the survival of the neonate as it takes its first breath. Surfactant is composed of a mixture of phospholipids and surfactant proteins whose function is to aid in the spreading of the surfactant at the alveolar air–water interface. The phospholipid in surfactant acts as a detergent which lowers the surface tension of the alveoli, and prevents alveolar collapse during expiration.

Most surfactant is recycled back to Type II cells for reutilization; some of it undergoes phagocytosis by macrophages.

Alveolar Wall

In the **alveolar wall** under the alveolar epithelium is a rich network of capillaries arising from pulmonary arteries. The alveolar wall contains a variety of cells and extracellular fibers. The cells include fibroblasts, macrophages, myofibroblasts, smooth-muscle cells, and occasional mast cells. Type I and II collagens, as well as elastic fibers, are in the septa. Type I collagen is present primarily in the walls of the bronchi and bronchioles. Twenty percent of the mass of the lung consists of collagen and elastic fibers. Elastic fibers are responsible for the stretching and recoiling activities of the alveoli during respiration. These microscopic elements are responsible for the recoil of the lungs during expiration.

Gas exchange occurs between capillary blood and alveolar air across the blood–gas barrier. This barrier consists of surfactant, the squamous Type I pneumocytes, a shared basal lamina, and capillary endothelium. The distance between the lumen of the capillary and the lumen of the alveolus can be as thin as 0.1 microns. There are openings in the wall of most alveoli that form the **pores of Kohn**. These pores are thought to be important in collateral ventilation. The diameter of these alveolar pores can be as large as 10 to 15 microns.

Alveolar Macrophages

The **alveolar macrophages** are derived from monocytes that exit the blood vessels in the lungs. The resident alveolar macrophages can undergo limited mitoses to form additional macrophages. These cells can reside in the interalveolar septa as well as in the alveoli. Alveolar macrophages that patrol the alveolar surfaces may pass through the pores of Kohn.

There are about 1 to 3 macrophages per alveolus. Alveolar macrophages vary in size from 15 to 40 microns in diameter. These macrophages represent the last defense mechanism of the lung. Macrophages can pass out of the alveoli to the bronchioles and enter the lymphatics or become trapped in the moving mucus layer and propelled toward the pharynx to be swallowed and digested. About 100 million lung macrophages are swallowed each day.

Clinical Correlate

Alveolar macrophages have several other names: **dust cells** because they have phagocytosed dust or cigarette particles, and **heart failure cells** because they have phagocytosed blood cells that have escaped into the alveolar space during congestive heart failure.

Chapter Summary

- The nasal cavities have 2 major areas: respiratory and olfactory.
- **The respiratory area** is lined by pseudostratified, ciliated columnar epithelium. Goblet cells are present as well. **The olfactory area** is in the posterosuperior area and contains bipolar neurons. Olfactory neurons are constantly replenished. **Paranasal sinuses** are located in the frontal, maxillary, ethmoid, and sphenoidal bones. They communicate with the nasal cavities. The **nasopharynx** is composed of stratified, squamous nonkeratinized epithelium. The **pharyngeal tonsil** is an aggregate of nodular and diffuse lymphatic tissue within the posterior wall of the nasopharynx.
- Histologic features of the trachea, bronchi, and bronchioles are described in Table I-7-1. **Respiratory bronchioles** contain alveoli and branch to form alveolar ducts, which terminate in alveolar sacs and are lined by squamous alveolar epithelium. **Alveoli** are terminal, thin-walled sacs of the respiratory tree responsible for gaseous exchange. They contain 2 kinds of cells.
 - **Type I cells** provide a thin surface for gaseous exchange
 - **Type II cells** produce surfactant.

Alveolar macrophages (dust cells) are located on the surface of alveoli and within the interalveolar connective tissue. They are derived from monocytes.

Gastrointestinal System

8

The alimentary or gastrointestinal (GI) tract is a muscular tube that runs from the oral cavity to the anal canal. The GI tract walls are composed of 4 layers: mucosa, submucosa, muscularis externa, and serosa.



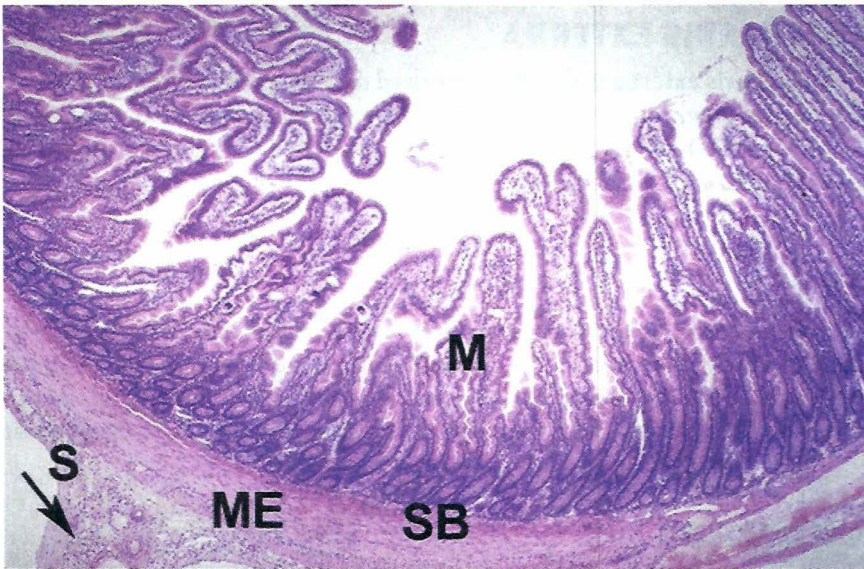

Copyright McGraw-Hill Companies. Used with permission.

Figure I-8-1. Organization of the GI tract

Mucosa (M) submucosa (SB), muscularis externa (ME), serosa or visceral peritoneum (S), mesentery (arrow)

MUCOSA

The **mucosa** is the innermost layer and has 3 components.

- The **epithelium** lining the lumen varies in different regions depending on whether the function is primarily conductive and protective (stratified squamous; in the pharynx and esophagus), or secretory and absorptive (simple columnar; stomach and intestine).
- The **lamina propria** is a layer of areolar connective tissue that supports the epithelium and attaches it to the underlying muscularis mucosae. Numerous capillaries form extensive networks in the lamina propria (particularly in the small intestine).

Within the lamina propria are blind-ended lymphatic vessels (lacteals) that carry out absorbed nutrients and white blood cells (particularly lymphocytes). The GALT (gut-associated lymphoid tissue), responsible for IgA production, is located within the lamina propria.

- The **muscularis mucosa** is a thin smooth-muscle layer that marks the inner edge of the mucosa. The muscle confers some motility to the mucosa and facilitates discharge of secretions from glands. In the small intestine, a few strands of smooth muscle may run into the lamina propria and up to the tips of the villi.

SUBMUCOSA

The **submucosa** is a layer of loose areolar connective tissue that attaches the mucosa to the muscularis externa and houses the larger blood vessels and mucus-secreting glands.

MUSCULARIS EXTERNA

The **muscularis externa** is usually comprised of 2 layers of muscle: an inner circular and an outer longitudinal. The muscularis externa controls the lumen size and is responsible for peristalsis. The muscle is striated in the upper third of the esophagus and smooth elsewhere.

SEROSA

The **serosa** is composed of a mesothelium (a thin epithelium lining the thoracic and abdominal cavities) and loose connective tissue and comprises the outermost membrane. In the abdominal cavity, the serosa surrounds each intestinal loop and then doubles to form the mesentery within which run blood and lymphatic vessels.

Clinical Correlate

Hirschsprung disease or aganglionic megacolon is a genetic disease present in approximately 1 out of 5,000 live births. It may result from mutations that affect the migration of neural crest cells into the gut. This results in a deficiency of terminal ganglion cells in Auerbach's plexus and affects of digestive tract motility, particularly in the rectum (peristalsis is not as effective and constipation results).

INNERVATION

The GI tract has both intrinsic and extrinsic innervation. The intrinsic innervation is entirely located within the walls of the GI tract. The **intrinsic** system is capable of autonomous generation of peristalsis and glandular secretions. An interconnected network of ganglia and nerves located in the submucosa forms the Meissner's plexus and controls much of the intrinsic motility of the lining of the alimentary tract. Auerbach's plexus contains a second network of neuronal ganglia, and is located between the 2 muscle layers of the muscularis externa. All GI-tract smooth muscle is interconnected by gap junctions.

The **extrinsic** autonomic innervation to the GI tract is from the parasympathetic (stimulatory) and sympathetic (inhibitory) axons that modulate the activity of the intrinsic innervation. Sensory fibers accompany the parasympathetic nerves and mediate visceral reflexes and sensations, such as hunger and rectal fullness. Visceral pain fibers course back to the CNS with the sympathetic innervation. Pain results from excessive contraction and or distention of the smooth muscle. Visceral pain is referred to the body wall dermatomes that match the sympathetic innervation to that GI tract structure.

IMMUNE FUNCTIONS

The lumen of the GI tract is normally colonized by abundant bacterial flora. The majority of the bacteria in the body—comprising about 500 different species—are in our gut, where they enjoy a rich growth medium within a long, warm tube. Most of these bacteria are beneficial (vitamins B₁₂ and K production, additional

digestion, protection against pathogenic bacteria) but a few species of pathogenic microbes appear at times. Our gut has defense mechanisms to fight these pathogens (GALT and Paneth cells).

REGIONAL DIFFERENCES

Major differences lie in the general organization of the mucosa (glands, folds, villi, etc.) and in the types of cells comprising the epithelia and associated glands in the GI tract.

Table I-8-1. Histology of Specific Regions

Region	Major Characteristics	Mucosal Cell Types at Surface	Function of Surface Mucosal Cells
Esophagus	<ul style="list-style-type: none"> Nonkeratinized stratified squamous epithelium Skeletal muscle in muscularis externa (upper 1/3) Smooth muscle (lower 1/3) 	—	—
Stomach (body and fundus)	<i>Rugae</i> : shallow pits; deep glands	Mucus cells Chief cells Parietal cells Enteroendocrine (EE) cells	Secrete mucus; form protective layer against acid; tight junctions between these cells probably contribute to the acid barrier of the epithelium. Secrete pepsinogen and lipase precursor Secrete HCl and intrinsic factor Secrete a variety of peptide hormones
Pylorus	Deep pits; shallow, branched glands	Mucous cells Parietal cells EE cells	Same as above Same as above High concentration of gastrin
Small intestine	Villi, plicae, and crypts	Columnar absorptive cells	Contain numerous microvilli that greatly increase the luminal surface area, facilitating absorption
Duodenum	Brunner glands, which discharge alkaline secretion	Goblet cells Paneth cells EE cells	Secrete acid glycoproteins that protect mucosal linings Contains granules that contain lysozyme. May play a role in regulating intestinal flora High concentration of cells that secrete cholecystokinin and secretin
Jejunum	Villi, well developed plica, crypts	Same cell types as found in the duodenal epithelium	Same as above
Ileum	Aggregations of lymph nodules called Peyer's patches	M cells found over lymphatic nodules and Peyer's patches	Endocytose and transport antigen from the lumen to lymphoid cells
Large intestine	Lacks villi, crypts	Mainly mucus-secreting and absorptive cells	Transports Na ⁺ (actively) and water (passively) out of lumen

Oral Cavity

The epithelium of the oral cavity is a stratified squamous epithelium. Mucous and serous secretions of the salivary glands lubricate food, rinse the oral cavity, moisten the food for swallowing and provide partial antibacterial protection. Secretions of IgA from plasma cells within the connective tissue are transported through the gland epithelia to help protect against microbial attachment and invasion.

Esophagus

The esophagus is also lined by a stratified squamous epithelium. In the lower part of the esophagus there is an abrupt transition to the simple columnar epithelium of the stomach. Langerhans cells—macrophage-like antigen-presenting cells—are present in the epithelial lining. The muscularis externa of the esophagus consists of striated muscle in the upper third, smooth muscle in the distal third, and a combination of both in the middle third.



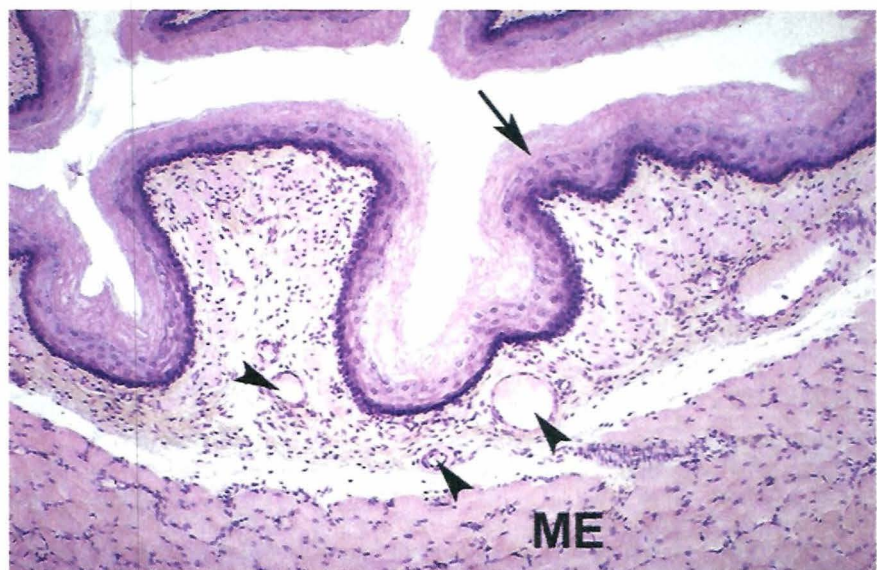

Copyright McGraw-Hill Companies. Used with permission.

Figure I-8-2. Esophagus with non-keratinizing stratified squamous epithelium (arrow) and a thin lamina propria with vessels (arrowheads)

The underlying muscularis externa (ME) is skeletal muscle from the upper half of the esophagus

Stomach

The stomach has 3 distinct histological areas: the cardia, body, and pyloric antrum. The mucosa of the stomach is thrown into folds (rugae) when empty, but disappears when the stomach is full. The surface is lined by a simple columnar epithelium. The stomach begins digestion by initiating the chemical and enzymatic breakdown of ingested food. Proteins are initially denatured by the acidic gastric juice before being hydrolyzed to polypeptide fragments by the enzyme pepsin. The chyme consists of denatured and partially broken-up food particles suspended in a semi-fluid, highly acidic medium.

Table I-8-2. Gastric Secretions

Secretion Product	Cell Type	Region of Stomach	Stimulus for Secretion	Inhibitors of Secretion	Action of Secretory Product
HCl Intrinsic factor	Parietal (oxyntic) cells	Body/fundus	<ul style="list-style-type: none"> • Gastrin • ACh (from vagus) • Histamine 	<ul style="list-style-type: none"> • Low pH inhibits (by inhibiting gastrin) • Prostaglandins • Chyme in duodenum (via GIP and secretin) 	<ul style="list-style-type: none"> • Kills pathogens • Activates pepsinogen to pepsin <p>Necessary for vitamin B₁₂ absorption by ileum; forms complex with vitamin B₁₂</p>
Pepsinogen (zymogen, precursor of pepsin)	Chief cells	Body/fundus	<ul style="list-style-type: none"> • ACh (from vagus) • Gastrin • HCl 	H ⁺ (via somatostatin)	<ul style="list-style-type: none"> • Converted to pepsin by ↓ pH and pepsin (autocatalytic) • Digests up to 20% of proteins
Gastrin	G cells	Antrum	<ul style="list-style-type: none"> • Small peptides/aa • Vagus (via GRP) • Stomach distention 	H ⁺ (via somatostatin)	<ul style="list-style-type: none"> • ↑ HCl secretion (parietal cells) • ↑ pepsinogen secretion (chief cells) • ↑ histamine secretion by ECL cells
Mucus	Mucous cells	Entire stomach	ACh (from vagus)		Forms gel on mucosa to protect mucosa from HCl and pepsin; traps HCO ₃ ⁻ to help neutralize acid

Abbreviations: aa, amino acids; ACh, acetylcholine; ECL, enterochromaffin-like cells; GIP, gastric inhibitory peptide; GRP, gastrin-releasing peptide.

Gastric pits form numerous deep tubular invaginations that line the inner surface of the stomach. The gastric pits are closely spaced; they penetrate into the thickness of the mucosa and extend into gastric glands. The transition between pits and glands is marked by the isthmus, where there is a narrowing of the lumen, and by a change in cellular composition of the epithelium. The glands are coiled in the cardiac and pyloric regions of the stomach and straight in the fundus and body regions. Glands in the body of the stomach deliver gastric juice (containing HCl and enzymes, rennin and lipase) to each pit, and from there to the stomach lumen. There are about 5 million glands in the stomach, secreting some 2 liters of fluid per day.

Mucus-secreting cells are located on the inner surface of the stomach, in the pit and in the neck, the transitional region between pits and glands. These cells produce a thick layer of mucus which covers and protects the stomach. The mucus falls into 2 categories: the surface mucus is composed of neutral glycoproteins, while the mucus secreted by the neck mucus cells is composed of acidic glycoproteins. In cardiac and pyloric regions, mucus cells are also the major cell type in the glands.

Clinical Correlate

Acetylcholine and gastrin increase HCL secretion by parietal cells. Histamine potentiates both by binding to the histamine H_2 receptor. Cimetidine and H_2 antagonist inhibits histamine.

Clinical Correlate

Infection by *Helicobacter pylori* affects the gastric mucosal lining and allows pepsin, HCL, and proteases to erode the mucosa.

Hematemesis and melena are common clinical findings.



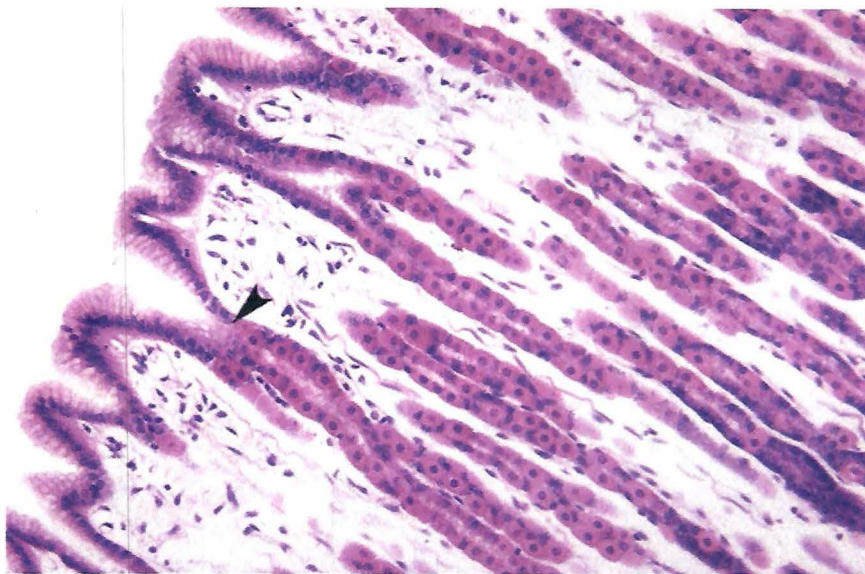

Copyright McGraw-Hill Companies. Used with permission.

Figure I-8-3. Cardia part of the stomach with gastric pits and coiled gastric glands.

Stem cells that regenerate all stomach cells are located at the isthmus (arrowhead)

Oxyntic or parietal cells secrete 0.1N HCl into the stomach lumen and bicarbonate ions into the lamina propria (a byproduct of the acid production) in response to histamine, gastrin, and acetylcholine. These cells also secrete intrinsic factor (a glycoprotein necessary for absorption of vitamin B_{12}).

- Vitamin B_{12} is required for production of erythrocytes; deficiencies result in pernicious anemia and a disruption of peripheral and central nervous system myelin (see subacute combined degeneration in *Neuroscience* section).

Parietal cells are located in the upper regions of the gastric glands. They have a broader base and a narrower apex. The structure of parietal cells varies greatly depending on their functional state. Resting cells contain 2 deep invaginations of the apical surface (canaliculi) that are narrow and have a fairly smooth surface. **Within the cell are numerous elongated tubulo-vesicles.** Upon activation, the tubulovesicles fuse with the cell membrane and provide a dramatic increase in surface area of the cell membrane in the canaliculi, which becomes covered by numerous microvilli. The additional surface area is essential for providing the location for the H^+/K^+ -ATPase, which utilizes energy from ATP hydrolysis to pump H^+ from the cytoplasm into the gland lumen and K^+ back into the cell, leaving luminal H^+ and Cl^- available to form HCl. High blood flow is essential for clearing the bicarbonate which accumulates as part of the acid-producing mechanism. Therefore, the gastric glands are surrounded by an extensive capillary network.

Chief or peptic cells secrete pepsinogen, an enzyme precursor that is stored in secretory (zymogen) granules before its induced secretion. Pepsinogen is inactive and protects the peptic cells from autodigestion. Low pH, in the stomach lumen, converts pepsinogen to pepsin.



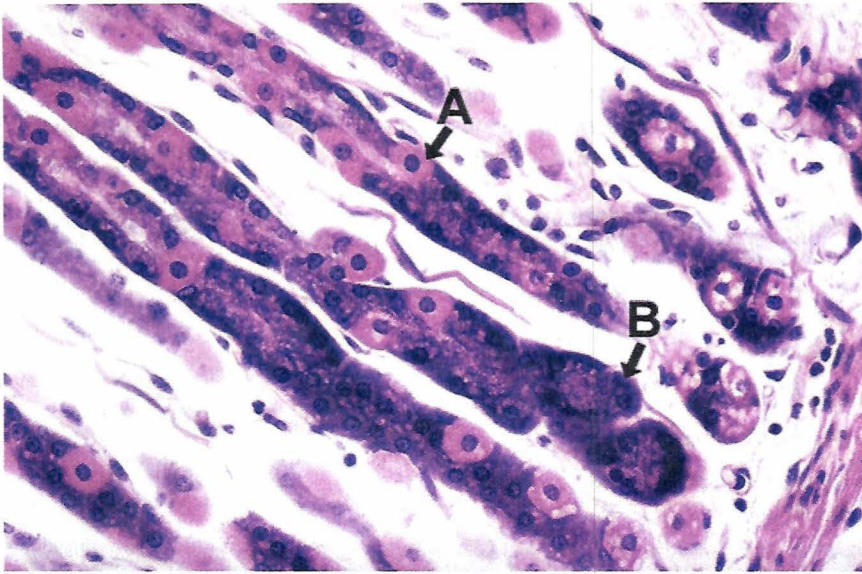

Copyright McGraw-Hill Companies. Used with permission.

Figure I-8-4. Stomach near the base of gastric glands

Pale-staining parietal cells (A) and chief cells (B) are shown.

The **enteroendocrine cells** or APUD cells (amine precursor uptake and decarboxylation) are present throughout the GI tract and are also found in the respiratory tract. They constitute a diffuse neuroendocrine system that collectively accounts for more cells than all other endocrine organs in the body. Enteroendocrine cells are dispersed throughout the GI tract so that they can receive and transmit local signals.

Table I-8-3. Gastrointestinal Hormones

Gastrointestinal hormones are released into the systemic circulation after physiologic stimulation (e.g., by food in gut), can exert their effects independent of the nervous system when administered exogenously, and have been chemically identified and synthesized. The 5 gastrointestinal hormones include **secretin**, **gastrin**, **cholecystokinin (CCK)**, **gastric inhibitory peptide (GIP)**, and **motilin**.

Hormone	Source	Stimulus	Actions
Gastrin*[‡]	G cells of gastric antrum	<ul style="list-style-type: none"> • Small peptides, amino acids, Ca^{2+} in lumen of stomach • Vagus (via GRP) • Stomach distension • Inhibited by: H^+ in lumen of antrum 	<ul style="list-style-type: none"> • \uparrow HCl secretion by parietal cells • Trophic effects on GI mucosa • \uparrow pepsinogen secretion by chief cells • \uparrow histamine secretion by ECL cells
CCK*	I cells of duodenum and jejunum	<ul style="list-style-type: none"> • Fatty acids, monoglycerides • Small peptides and amino acids 	<ul style="list-style-type: none"> • Stimulates gallbladder contraction and relaxes sphincter of Oddi • \uparrow pancreatic enzyme secretion • Augments secretin-induced stimulation of pancreatic HCO_3^- • Inhibits gastric emptying • Trophic effect on exocrine pancreas/gallbladder
Secretin[†]	S cells of duodenum	<ul style="list-style-type: none"> • \downarrow pH in duodenal lumen • Fatty acids in duodenal lumen 	<ul style="list-style-type: none"> • \uparrow pancreatic HCO_3^- secretion (neutralizes H^+) • Trophic effect on exocrine pancreas • \uparrow bile production • \downarrow gastric H^+ secretion
GIP[†]	K cells of duodenum and jejunum	Glucose, fatty acids, amino acids	<ul style="list-style-type: none"> • \uparrow insulin release • \downarrow gastric H^+ secretion
Motilin	Enterochromaffin cells in duodenum and jejunum	Absence of food for >2 hours	Initiates MMC motility pattern in stomach and small intestine

(Continued)

Clinical Correlate

[‡]Zollinger-Ellison syndrome (gastrinoma)

Non- β islet-cell pancreatic or pyloric tumor that produces gastrin, leading to \uparrow in gastric acid secretion and development of peptic ulcer disease

Table I-8-3. Gastrointestinal Hormones (Cont'd.)

PARACRINES/ NEUROCRINES	Source	Stimulus	Actions
Somatostatin	D cells throughout GI tract	↓ pH in lumen	<ul style="list-style-type: none"> • ↓ gallbladder contraction, pancreatic secretion • ↓ gastric acid and pepsinogen secretion • ↓ small intestinal fluid secretion • ↓ ACh release from the myenteric plexus and decreases motility • ↓ α-cell release of glucagon, and β-cell release of insulin in pancreatic islet cells
Histamine	Enterochromaffin cells	<ul style="list-style-type: none"> • Gastrin • ACh 	↑ gastric acid secretion (directly, and potentiates gastrin and vagal stimulation)
GRP	Vagal nerve endings	Cephalic stimulation, gastric distension	Stimulates gastrin release from G cells
Pancreatic polypeptide	F cells of pancreas, small intestine	Protein, fat, glucose in lumen	↓ pancreatic secretion
Enteroglucagon	L cells of intestine	—	<ul style="list-style-type: none"> • ↓ gastric, pancreatic secretions • ↑ insulin release

Abbreviations: CCK, cholecystokinin; ECL, enterochromaffin-like cells; GIP, gastric inhibitory peptide; GRP, gastrin-releasing peptide.

*Member of gastrin-CCK family

†Member of secretin-glucagon family

The **stem cells** responsible for the regeneration of all types of cells in the stomach epithelium are **located in the isthmus**. Their mitotic rate can be influenced by the presence of gastrin and by damage (aspirin, alcohol, bile salt reflux). Renewal of many gastric epithelial cells occurs every 4–7 days.

- Although the stem cells are capable of differentiating into any of the stomach cell types, there is evidence that the position of the cell along the gland influences its fate.
- In contrast to the short life span (4–5 days) of the cells near the acidic environment, the chief cells—deep within the glands—may have a life span greater than 190 days.

Small Intestine

The small intestine is tubular in shape and has a total length of about 21 feet. The effective internal surface area of the small intestine is greatly increased by the plicae circulares, villi and microvilli.

Plicae circulares (circular folds or valves of Kerckring) are foldings of the inner surface that involve both mucosa and sub-mucosa. Plicae circulares increase the surface area by a factor of 3.

Villi arise above the muscularis mucosae and they include the lamina propria and epithelium of the mucosa. Villi increase the surface area by a factor of 10.

Microvilli of the absorptive epithelial cells increase the surface area by a factor of 20–30. The surface area of microvilli is increased even further by the presence surface membrane glycoproteins, constituting the glycocalyx to which enzymes are bound.

The luminal surface of the small intestine is perforated by the openings of numerous tubular invaginations (the crypts of Lieberkühn) analogous to the glands of the stomach. The crypts penetrate through the lamina propria and reach the muscularis mucosae.

The small intestine completes digestion, absorbs the digested food constituents (amino acids, monosaccharides, fatty acids) and transports it into blood and lymphatic vessels. Three subdivisions—**duodenum**, **jejunum**, **ileum**—perform different digestive functions.

- For **carbohydrates**, pancreatic amylase completes the hydrolysis of polysaccharides to disaccharides that is initiated by salivary amylase in the mouth.
- For **proteins**, pancreatic enzymes, trypsin, chymotrypsin, elastase and carboxypeptidase mediate further digestion to small peptide fragments.
- For **dietary fat**, pancreatic lipase hydrolyzes fat to free fatty acids and monoglycerides. These combine with bile salts to form micelles. The micelles diffuse across the surface membrane of microvilli and then to the smooth endoplasmic reticulum (SER) where triglycerides are resynthesized and processed into chylomicrons in the Golgi apparatus. Chylomicrons are transported out the basal surface into the lamina propria and diffuse into the lacteals in the center of the villus.
- **Sugars and amino acids** are absorbed through the enterocytes and then transported to the capillary network immediately below the epithelium.

The small intestine participates in the **digestion and absorption** of nutrients. It has specialized villi on the epithelial surface to aid in this function.

The **duodenum** is the proximal pyloric end of the small intestine. Distal to the duodenum is the **jejunum**, and then the **ileum**.

In the small intestine, the chyme from the stomach is **mixed** with mucosal cell secretions, exocrine pancreatic juice, and bile.

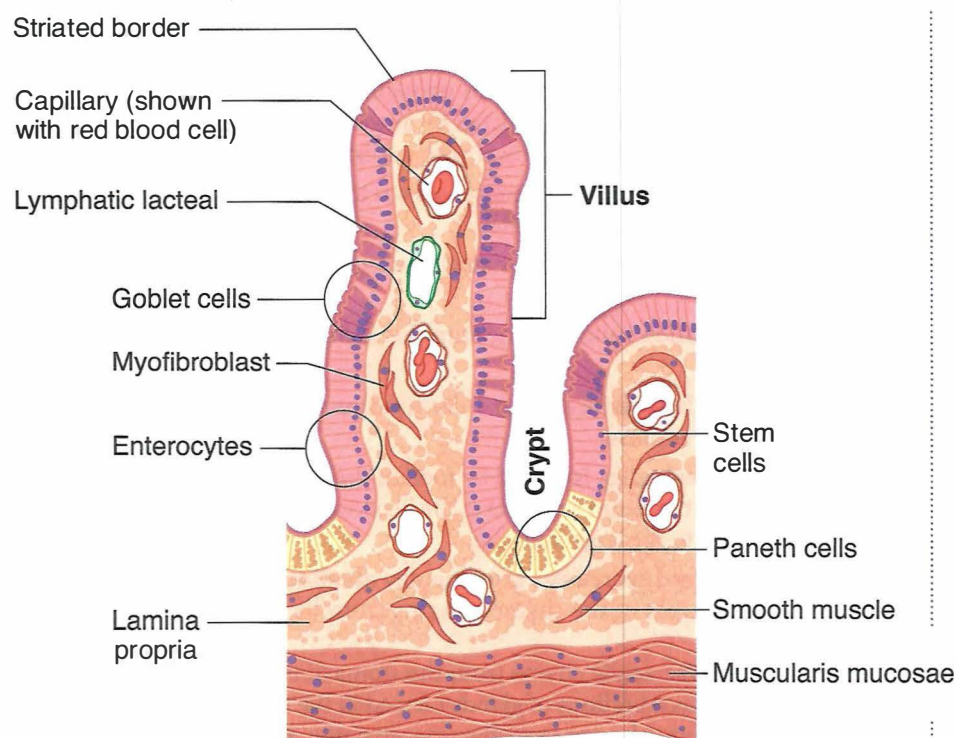

Figure I-8-5. Villus Structure

Mucus production occurs in surface epithelial cells throughout the GI tract, **Brunner glands** in the duodenum, and **goblet cells** in the mucosa throughout the intestine.

Mucus functions include lubrication of the GI tract, binding bacteria, and trapping immunoglobulins where they have access to pathogens.

The **rate of mucus** secretion is increased by cholinergic stimulation, chemical irritation, and physical irritation.

Intestinal Motility

- **Small-bowel slow waves** move caudally in the circular smooth muscle. The rate slows from approximately 12/min in the jejunum to approximately 9/min in the ileum.
- **Segmentation contractions** are ring-like contractions that **mix intestinal contents**. They occur at random “nodes” along the intestine. These relax, and then new nodes are formed at the former internodes. This action moves the chyme back and forth, increasing mucosal exposure to the chyme.

Clinical Correlate

Any compromise of the mucous protection can lead to significant damage and irritation of the gastrointestinal tract, leading to gastritis, duodenitis, or even peptic ulcer disease.

Clinical Correlate

Peristalsis is activated by the **parasympathetic system**. For those suffering from decreased intestinal motility manifesting as constipation (paralytic ileus, diabetic gastroparesis), dopaminergic and cholinergic agents are often used (e.g., metoclopramide).

- **Peristalsis** is a reflex response initiated by stretching of the lumen of the gut. There is contraction of muscle at the oral end and relaxation of muscle at the caudal end, thus **propelling the contents caudally**. Although peristalsis is modulated by autonomic input, it can occur even in isolated loops of small bowel with no extrinsic innervation.
 - The intrinsic control system senses stretch with calcitonin gene-related polypeptide neurons (CGRP).
 - The contractile wave is initiated by acetylcholine (ACh) and substance P.
 - The relaxation caudal to the stimulus is initiated by nitric oxide (NO) and VIP.
- **Parasympathetic stimulation** ↑ contractions and **sympathetic stimulation** ↓ contractions.
- The **gastroileal reflex** is caused by food in the stomach, which stimulates peristalsis in the ileum and relaxes the ileocecal valve. This delivers intestinal contents to the large intestine.
- Small-intestinal **secretions** are generally **alkaline**, serving to neutralize the acidic nature of the chyme entering from the pylorus.

In the **duodenum**, the acidic chyme from the stomach is neutralized by the neutral or alkaline mucus secretions of glands located in the submucosa or Brunner's glands. The duodenum also receives digestive enzymes and bicarbonate from the pancreas and bile from the liver (via gallbladder) through the bile duct, continuing the digestive process.



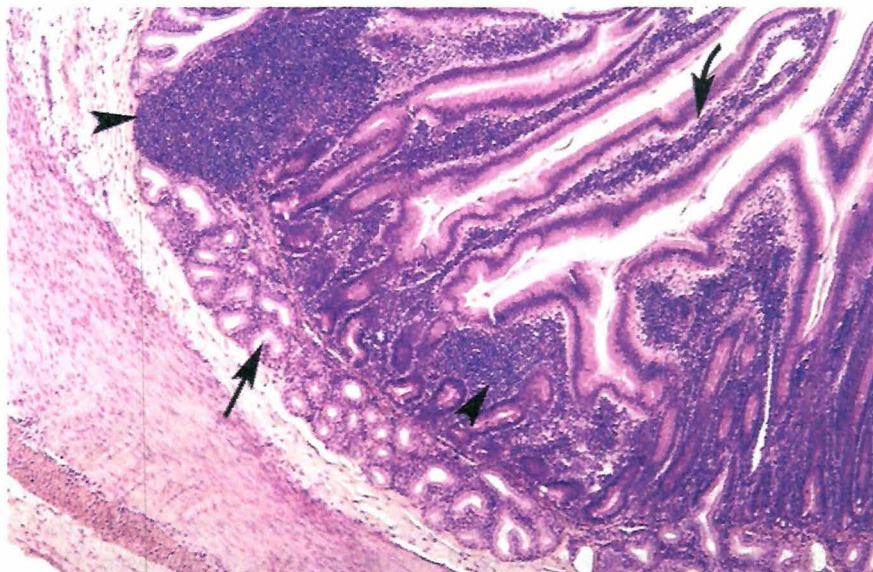

Copyright McGraw-Hill Companies. Used with permission.

Figure I-8-6. Duodenum with villi (curved arrow) and submucosal Brunner glands (arrow)

Patches of lymphatic tissue are in the lamina propria (arrowheads).

In the **jejunum**, the digestion process continues via enterocyte-produced enzymes and absorbs food products. The plicae circulares are best developed here. In the **ileum**, a major site of immune reactivity, the mucosa is more heavily infiltrated with lymphocytes and the accompanying antigen-presenting cells than the duodenum and jejunum. Numerous primary and secondary lymphatic nodules (Peyer's patches) are always present in the ileum's mucosa, though their location is not

fixed in time. In the infant, maternal IgGs that are ingested are recognized by the Fc receptors in microvilli and endocytosed to provide passive immunity. In the adult, only trace amounts of intact proteins are transferred from lumen to lamina propria, but IgAs produced in GALT in the ileum are transported in the opposite direction into the lumen.

Histologically, the duodenum contains submucosal Brunner's glands, and the ileum contains Peyer's patches in the lamina propria. The jejunum can be easily recognized because it has neither Brunner's glands nor Peyer's patches. **Throughout the small intestine, the simple columnar intestinal epithelium has 5 types of differentiated cells, all derived from a common pool of stem cells that line the villi and crypts.**

1. **Goblet cells** secrete mucous that protects the surface of the intestine with a viscous fluid consisting of glycoproteins (20% peptides, 80% carbohydrates). The peptides are synthesized in the rough endoplasmic reticulum (RER) and the oligosaccharides added in the Golgi. Granules containing the condensed mucous collect in the apical region of the cell (hence the goblet shape) and are exocytosed together. Mucus protection must be balanced with permeability since digested foods and fluids must reach the epithelial surface.
2. **Enterocytes** have 2 major functions. Enterocytes participate in the final digestion steps and they absorb the digested food (in the form of amino acids, monosaccharides, and emulsified fats) by transporting it from the lumen of the intestine to the lamina propria, where it is carried away by blood vessels and lymphatics. Enterocyte-produced enzymes are bound to the glycocalyx of microvilli and include oligo peptidases which hydrolyze peptides to amino acids; and disaccharidases and oligosaccharidases which convert the sugars to monosaccharides (mainly glucose), galactose, and fructose.
3. **Paneth cells** are cells located at the base of the crypts, especially in the jejunum and ileum; they contain visible acidophilic secretory granules located in the apical region of the cells. These cells protect the body against pathogenic microorganisms by secreting lysozyme and defensins (or cryptins) that destroy bacteria. Their life span is about 20 days.



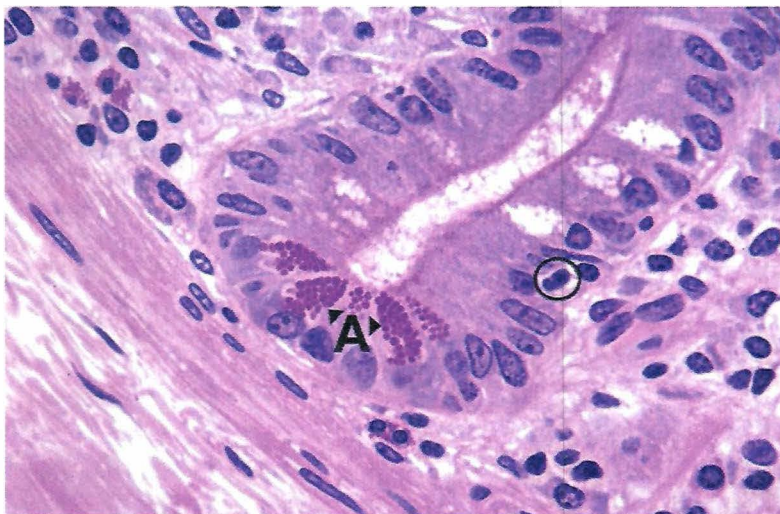

Copyright McGraw-Hill Companies. Used with permission.

Figure I-8-7. Cells at the base of crypts of Lieberkühn include Paneth cells (A) with large apical granules of lysozyme, and an adjacent stem cell (circle) undergoing mitosis.

4. **Enteroendocrine cells** of the small and large intestine, like those of the stomach, secrete hormones that control the function of the GI tracts and associated organs. They are located in the lower half of the crypts and are detectable by silver-based stains.
5. **Stem cells** are located in the crypts, about one-third of the way up from the bottom. Their progeny differentiate into all the other cell types. **The epithelial lining of the small intestine, particularly that covering the villi, completely renews itself every 5 days (or longer, during starvation).** The newly created cells (goblet, enterocytes, and enteroendocrine cells) migrate up from the crypts, while the cells at the tips of microvilli undergo apoptosis and slough off. There is also a group of fibroblasts that accompany these epithelial cells as they move toward the tips of the villi. Other cells move to the base of the crypts, replenishing the population of Paneth and enteroendocrine cells.

The **lamina propria** underlying the villi contains an extensive network of small blood vessels and capillaries. The capillary bed is immediately below the intestinal epithelium. The fenestrated capillaries carry out the absorbed sugars and amino acids, which get delivered directly to the liver via the portal circulation. In the center of each villus is a dead-end lymphatic with a large lumen. These lymphatic vessels are called lacteals because they transport emulsified fat; thus, the lacteals appear white after a heavy fat meal. The lymphatic vessels also carry out activated lymphocytes.

The **serosa** is the connective tissue and mesothelial covering of the small intestine. This is the peritoneum of gross anatomy. The duodenum is largely retroperitoneal and is only partially covered by a serosa. The jejunum and ileum are peritoneal structures and are almost completely covered by a serosa and are suspended by a double layer of a mesothelium emanating from the body wall. This double layer is the mesentery and is traversed by the neurovascular structures supplying the small intestine.

Gut-associated lymphatic tissue (GALT): Throughout the intestine, the lamina propria is heavily infiltrated with macrophages and lymphocytes. Peyer's patches are patches of GALT that are prominent in the ileum. M cells in the epithelium transport luminal antigens to their base, where they are detected by B lymphocytes and taken up by antigen-presenting macrophages. Lymphocytes that have interacted with antigens in a Peyer's patch migrate to the lymph nodes, mature, and home back to the intestine where they differentiate into plasma cells and produce IgA. IgA is transcytosed to the intestinal lumen and adsorbed onto the glycocalyx, where it is strategically situated to neutralize viruses and toxins and inhibit bacteria from adhering.



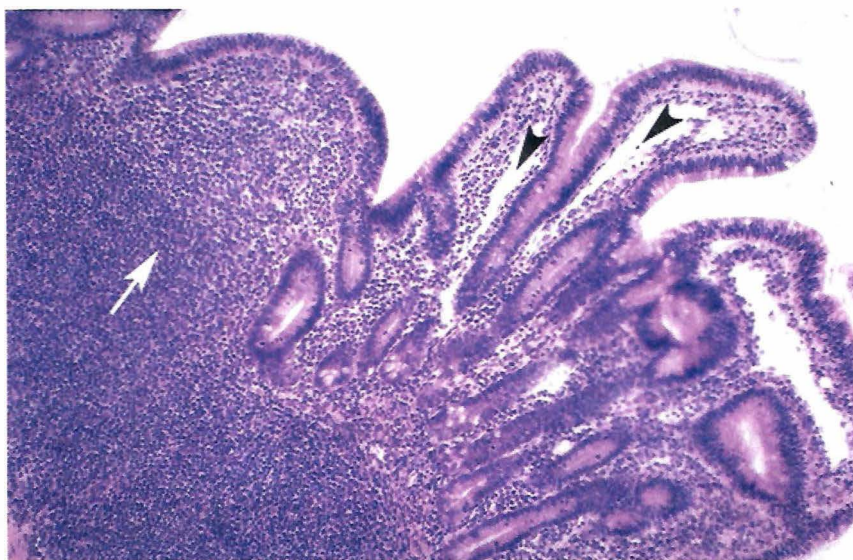

Copyright McGraw-Hill Companies. Used with permission.

Figure I-8-8. Ileum with Payer's patches (arrow) and central lacteals (arrowheads) in the lamina propria of the villi

A second function of **GALT** is immune suppression. This is a mechanism that enables the animal to ingest and digest foods without launching an attack against these foreign invaders, by suppressing the immune response to antigens in the food. The same antigens injected into the blood would mount an immune response. Mast cells are also present in the lamina propria. They secrete histamines, which are chemotactic agents for neutrophils and eosinophils. Mast cells are involved in local defense against enteric parasites.

Clinical Correlate

The malfunction of GALT with autoimmune basis results in chronic inflammatory diseases of the gut. Crohn's disease (which affects mostly the ileum) and ulcerative colitis (which affects the large intestine) are examples

- The immune system mistakes microbes normally found in the intestines for foreign or invading substances and launches an attack.
- In the process, the body sends white blood cells into the lining of the intestines, where they produce chronic inflammation and generate harmful products that ultimately lead to ulcerations and bowel injury.

Large Intestine

The **large intestine** includes the cecum (with appendix), ascending, transverse, and descending colon, sigmoid colon, rectum, and anus. The large intestine has a wide lumen, strong musculature, and longitudinal muscle that is separated into 3 strands, the teniae coli. The inner surface has no plicae and no villi but consists of short crypts of Lieberkühn.

General features

- The colon is larger in diameter and shorter in length than is the small intestine. Fecal material moves from the **cecum**, through the colon (**ascending, transverse, descending, and sigmoid colons**), rectum, and anal canal.
- Three longitudinal bands of muscle, the **teniae coli**, constitute the outer layer. Because the colon is longer than these bands, pouching occurs, creating **haustra** between the teniae and giving the colon its characteristic “caterpillar” appearance.
- The mucosa has **no villi**, and mucus is secreted by short, inward-projecting colonic glands.
- Abundant lymphoid follicles are found in the cecum and appendix, and more sparsely elsewhere.
- The major functions of the colon are **reabsorption of fluid and electrolytes** and **temporary storage of feces**.

Colonic motility

- **Peristaltic waves** briefly open the normally closed ileocecal valve, passing a small amount of chyme into the cecum. Peristalsis also advances the chyme in the colon. Slow waves, approximately 2/min, are initiated at the ileocecal valve and increase to approximately 6/min at the sigmoid colon.
- **Segmentation contractions** mix the contents of the colon back and forth.
- **Mass movement contractions** are found only in the colon. Constriction of long lengths of colon propels large amounts of chyme distally toward the anus. Mass movements propel feces into the rectum. Distention of the rectum with feces initiates the **defecation reflex**.

Absorption

The mucosa of the colon has great absorptive capability. **Na⁺ is actively transported with water following, and K⁺ and HCO₃⁻ are secreted into the colon.**

Defecation

Feces: Contains undigested plant fibers, bacteria, inorganic matter, and water. Nondietary material (e.g., sloughed-off mucosa) constitutes a large portion of the feces. In normal feces, 30% of the solids may be bacteria. Bacteria synthesize **vitamin K**, B-complex vitamins, and folic acid; split urea to NH₃; and produce small organic acids from unabsorbed fat and carbohydrate.

Defecation: Rectal distention with feces activates intrinsic and cord reflexes that cause relaxation of the internal anal sphincter (smooth muscle) and produce the urge to defecate. If the external anal sphincter (skeletal muscle innervated by the **pudendal nerve**) is then voluntarily relaxed, and intra-abdominal pressure is increased via the **Valsalva maneuver**, defecation occurs. If the external sphincter is held contracted, the urge to defecate temporarily diminishes.

Gastrocolic reflex: Distention of the stomach by food **increases the frequency of mass movements** and produces the urge to defecate. This reflex is mediated by **parasympathetic nerves**.

Throughout the large intestine, the epithelium contains goblet, absorptive, and enteroendocrine cells. Unlike the small intestine, about half of the epithelial cells are mucus-secreting goblet cells, providing lubrication. The major function of the large intestine is fluid retrieval. Some digestion is still occurring, mainly the breakdown of cellulose by the permanent bacterial flora. Stem cells are in the lower part of the crypts.



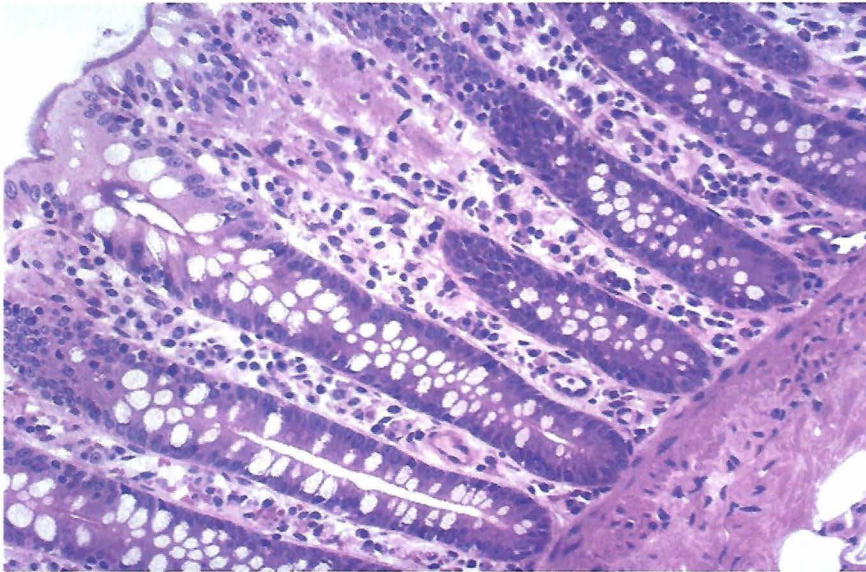

Copyright McGraw-Hill Companies. Used with permission.

Figure I-8-9. Large intestine with crypts but no villi and many light-staining goblet cells interspersed among enterocytes

Clinical Correlate

Loss of water in the large intestine can be life-threatening in cholera and other intestinal infections. Irradiation and antimitotic compounds in cancer treatment destroy the rapidly dividing stem cells. Because the epithelium is not replaced, malabsorption and diarrhea develop until quiescent stem cells repopulate.

GASTROINTESTINAL GLANDS

Salivary Glands

The major salivary glands are all branched tubuloalveolar glands, with secretory **acini** that drain into **ducts**, which drain into the oral cavity. Acini contain **serous**, **mucous**, or both types of secretory cells, as well as **myoepithelial cells**, both surrounded by a basal lamina. Serous cells secrete various proteins and enzymes. Mucous cells secrete predominantly glycosylated mucins. Plasma cells in the underlying connective tissue, mainly in the parotid gland, secrete IgA molecules, which are transported across acinar and small ductal epithelial cells and secreted into saliva.

Table I-8-4. Gastrointestinal Physiology

Appetite

Appetite is primarily regulated by 2 regions of the hypothalamus: a feeding center and a satiety center. Normally, the feeding center is active but is transiently inhibited by the satiety center.

Hypothalamus

	Location	Stimulation	Destruction
Feeding center	Lateral hypothalamic area	Feeding	Anorexia
Satiety center	Ventromedial nucleus of hypothalamus	Cessation of feeding	Hypothalamic obesity syndrome

Hormones That May Affect Appetite

Cholecystokinin (CCK)	<ul style="list-style-type: none">Released from I cells in the mucosa of the small intestineCCK-A receptors are in the peripheryCCK-B receptors are in the brainBoth reduce appetite when stimulated
Calcitonin	<ul style="list-style-type: none">Released mainly from the thyroid glandHas also been reported to decrease appetite by an unknown mechanism

Mechanical Distention

- Distention of the alimentary tract inhibits appetite, whereas the contractions of an empty stomach stimulate it.
- Some satiety is derived from mastication and swallowing alone.

Miscellaneous

Other factors that help to determine appetite and body weight include body levels of fat and genetic factors.

(Continued)

Table I-8-4. Gastrointestinal Physiology (Cont'd.)

Saliva	
Salivary glands	<ul style="list-style-type: none"> • Produce approximately 1.5 L/day of saliva • Presence of food in the mouth; the taste, smell, sight, or thought of food; or the stimulation of vagal afferents at the distal end of the esophagus increase production of saliva
Submandibular Parotid Sublingual	
Functions	<ul style="list-style-type: none"> • Initial triglyceride digestion (lingual lipase) • Initial starch digestion (α-amylase) • Lubrication
Composition	<p>Ions: HCO_3^- $3 \times$ [plasma]; K^+ $7 \times$ [plasma]; Na^+ $0.1 \times$ [plasma]; Cl^- $0.15 \times$ [plasma]</p> <p>Enzymes: α-amylase, lingual lipase</p> <p>Hypotonic</p> <p>pH: 7–8</p> <p>Flow rate: alters the composition</p> <p>Antibacterial: lysozyme, lactoferrin, defensins, IgA</p>
Regulation	<p>Parasympathetic \uparrow synthesis and secretion of watery saliva via muscarinic receptor stimulation; (anticholinergics \rightarrow dry mouth)</p> <p>Sympathetic \uparrow synthesis and secretion of viscous saliva via β-adrenergic receptor stimulation</p>

The ducts that drain the glands increase in size and are lined by an epithelium that transitions from cuboidal to columnar to pseudostratified to stratified columnar cells. The smallest ducts, **intercalated ducts**, have myoepithelial cells; the next larger ducts, **striated ducts**, have columnar cells with basal striations, caused by basal infolding of cell membranes between prominent mitochondria. These columnar cells make the saliva hypotonic by transporting Na and Cl ions out of saliva back into the blood.

Clinical Correlate

The parotid gland is the major site of the mumps and rabies viruses that are transmitted in saliva.

Benign tumors most frequently appear at the parotid gland; their removal is complicated by the facial nerve traversing the gland.



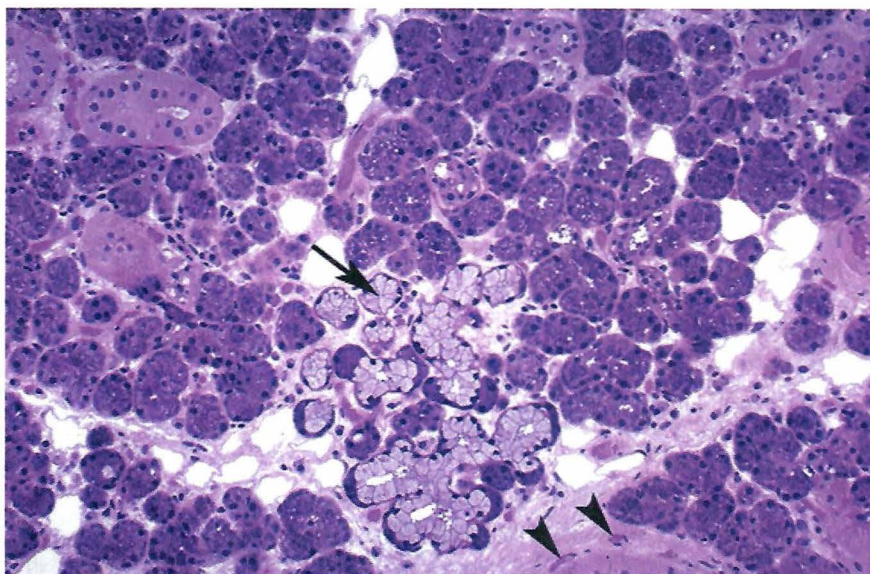

Copyright McGraw-Hill Companies. Used with permission.

Figure I-8-10. Submandibular with a mix of light-staining mucous acini (arrow) adjacent to dark-staining serous acini

Small vessels (arrowheads)

- The **parotid glands** lie on the surface of the masseter muscles in the lateral face, in front of each external auditory meatus. The parotids are **entirely serous** salivary glands that drain inside each cheek through **Stensen's ducts** which open above the second upper molar tooth. The parotid glands contribute 25% of the volume of saliva.
- The **submandibular glands** lie inside the lower edge of the mandible, and are mixed serous/mucous glands with a **predominance of serous** cells. They drain in the floor of the mouth near the base of the tongue through **Wharton's ducts**. The submandibular glands contribute 70% of the volume of saliva.
- The **sublingual glands** lie at the base of the tongue, and are also mixed serous/mucous glands with a **predominance of mucous** cells. They drain into the mouth through multiple small ducts. The sublingual glands contribute 5% of the volume of saliva.

Exocrine Pancreas

The pancreas is a branched tubuloacinar exocrine gland with **acini**. The acini are composed of secretory cells that produce multiple digestive enzymes including proteases, lipases, and amylases. Acinar cells are functionally polarized, with basophilic RER at their basal ends below the nucleus, and membrane-bound, enzyme-containing eosinophilic **zymogen granules** toward their apex.

Table I-8-5. Pancreatic Secretions

The exocrine secretions of the pancreas are produced by the **acinar cells**, which contain numerous enzyme-containing granules in their cytoplasm, and by the **ductal cells**, which secrete HCO_3^- . The secretions reach the duodenum via the **pancreatic duct**.

Bicarbonate (HCO_3^-)

- HCO_3^- in the duodenum **neutralizes HCl in chyme** entering from the stomach. This also deactivates pepsin.
- When H^+ enters the duodenum, S cells secrete **secretin**, which acts on pancreatic ductal cells to increase HCO_3^- production.
- HCO_3^- is produced by the action of **carbonic anhydrase** on CO_2 and H_2O in the pancreatic ductal cells. HCO_3^- is secreted into the lumen of the duct in exchange for Cl^- .

Pancreatic enzymes

- Approximately 15 enzymes are produced by the pancreas, which are responsible for **digesting proteins, carbohydrates, lipids, and nucleic acids**.
- When small peptides, amino acids, and fatty acids enter the duodenum, **CCK** is released by I cells, stimulating pancreatic enzyme secretion.
- **ACh** (via vagovagal reflexes) also stimulates enzyme secretion and potentiates the action of secretin.
- **Protection of pancreatic acinar cells against self-digestion:**
 - **Proteolytic enzymes are secreted as inactive precursors**, which are activated in the gut lumen. For example, the duodenal brush border enzyme, **enterokinase**, converts trypsinogen to the active enzyme, trypsin. Trypsin then catalyzes the formation of more trypsin and activates chymotrypsinogen, procarboxypeptidase, and phospholipases A and B. Ribonucleases, amylase, and lipase do not exist as proenzymes.
 - Produce **enzyme inhibitors** to inactivate trace amounts of active enzyme formed within.

Enzyme	Reaction Catalyzed
Proteases:	
Trypsin	Proteins → peptides
Chymotrypsin	Proteins → peptides
Carboxypeptidase	Peptides → amino acids
Polysaccharidase:	
Amylase	Starch and glycogen → maltose, maltotriose, and α -limit dextrins
Lipases:	
Phospholipases A and B	Phospholipids → phosphate, fatty acids, and glycerol
Esterases	Cholesterol esters → free cholesterol and fatty acids
Triacylglycerol lipases	Triglycerides → fatty acids and monoglycerides
Nucleases:	
Ribonuclease	RNA → ribonucleotides
Deoxyribonuclease	DNA → deoxyribonucleotides

The endocrine-producing cells of the **islets of Langerhans** are embedded within the exocrine pancreas.



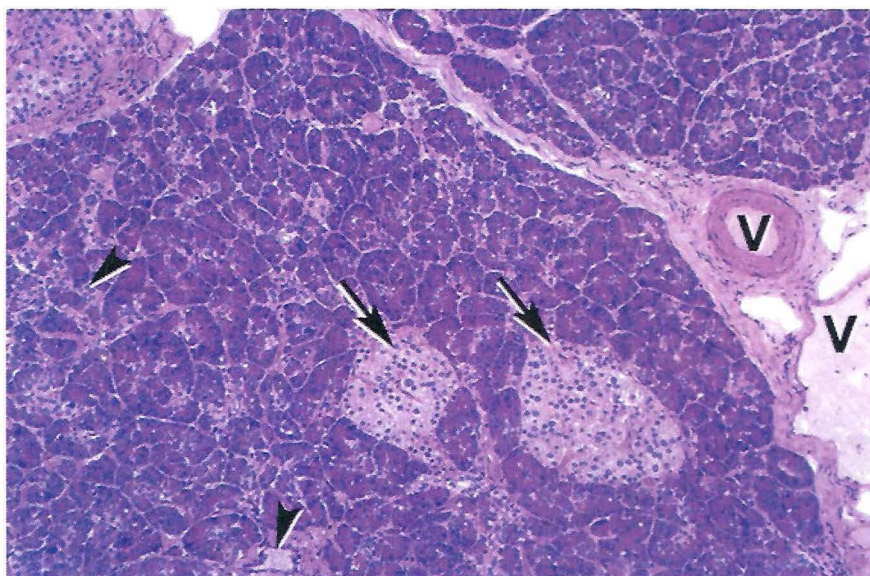

Copyright McGraw-Hill Companies. Used with permission.

Figure I-8-11. Pancreas with light-staining islets of Langerhans (arrows) surrounded by exocrine acini with ducts (arrowheads) and adjacent blood vessels (V)

Unlike salivary glands, the **pancreas lacks myoepithelial cells** in acini and **lacks striated ducts**. Also, unlike salivary glands, the cells of the intercalated ducts extend partially into the lumen of pancreatic acini as **centroacinar cells**. The pancreas does not usually have mucinous cells in acini, but may have mucinous cells in its ducts.

The pancreas is protected from auto-digestive destruction by the proteolytic enzymes it secretes by producing the enzymes as inactive **proenzymes in the zymogen granules**. Pancreatic cells also produce **trypsin inhibitor** to prevent proteolytic activation of the proenzymes within the pancreas. Tight junctions between acinar and ductal epithelial cells prevent leakage of enzymes back into the pancreatic tissue.

In the duodenal lumen, pancreatic enzymes are activated by **enterokinase in the brush border** of enterocytes. This activates pancreatic trypsinogen to **trypsin**, which in turn activates the other proteolytic enzymes from the pancreas. Amylase and lipase are produced in active form, but have no substrate available within the pancreas.

Pancreatic secretion is stimulated by **cholecystokinin**, a product of duodenal enteroendocrine cells, which binds to receptors on acinar cells to stimulate enzyme secretion. **Secretin**, also a product of duodenal enteroendocrine cells, binds to receptors on intercalated duct cells to **stimulate secretion of bicarbonate and water**.

Pancreatic acini drain via progressively larger ducts into the duodenum. The main pancreatic **duct (of Wirsung)** is the distal portion of the dorsal pancreatic duct that joined the ventral pancreatic duct in the head of the pancreas. The main duct typically joins with the common bile duct and enters the duodenum through the **ampulla of Vater** (controlled by the **sphincter of Oddi**). Sometimes the pancreas has a persistent accessory duct with separate drainage into the duodenum, the **accessory duct of Santorini**, and a persisting remnant of the proximal part of the dorsal pancreatic duct.

Liver

The liver is the largest organ and gland (both exocrine and endocrine) in the body. **Hepatocytes**, of endodermal epithelial origin, carry out both exocrine and endocrine functions. The liver has unusual capillaries, the hepatic **sinusoids**, that facilitate exchange (uptake and secretion) between hepatocytes and blood. The liver has **Kupffer cells**, specialized cells of the mononuclear phagocyte system (blood monocyte derived) which patrol the **space of Disse** between hepatocytes and blood.

The liver has epithelial lined exocrine (excretory) ducts, the **bile ducts**, lined by **biliary epithelium**, which drain hepatocyte products (bile) into the duodenum, ultimately through the common bile duct. Blood flow into the liver is dual (75% from **portal vein**, 25% from **hepatic artery**), while blood flow out is via **hepatic veins** into the inferior vena cava.

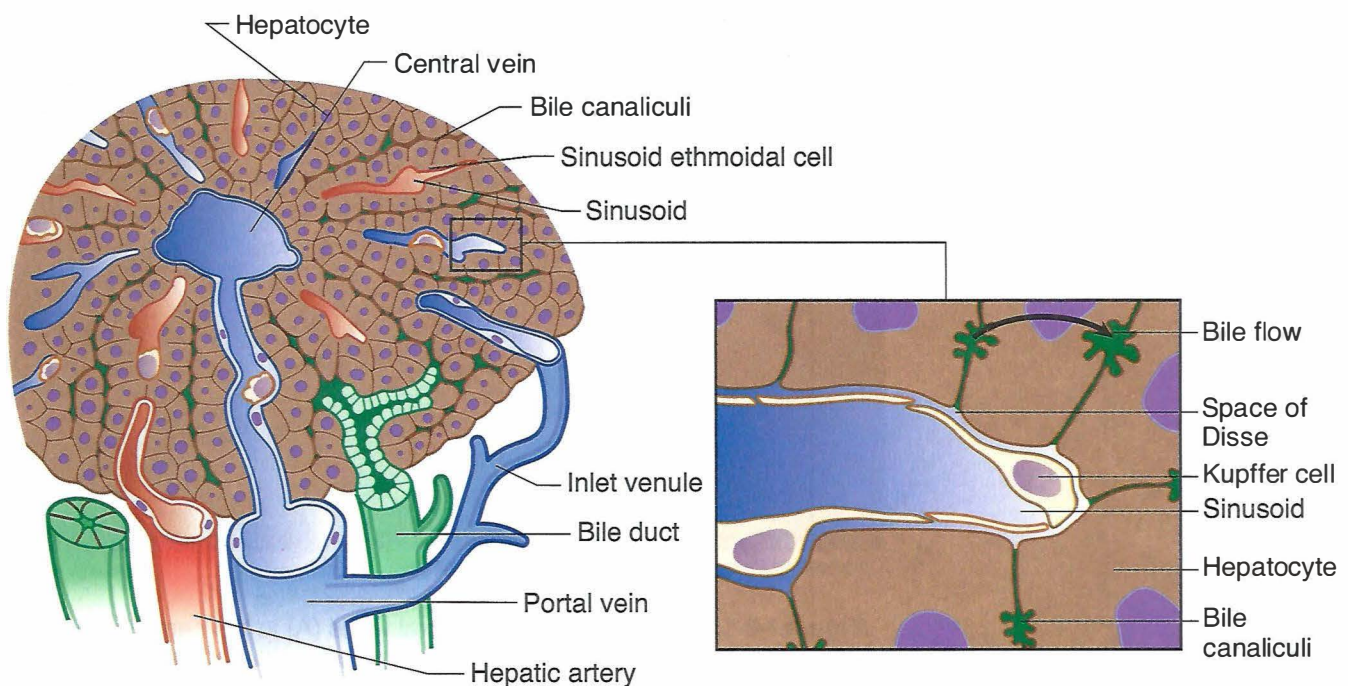

Figure I-8-12. Organization of a Liver Lobule

Hepatocytes are functionally polarized, like many other epithelial cells, but rather than being polarized along a single axis, each hepatocyte has multiple “**basal**” and “**apical**” surfaces.

- Where 2 hepatocytes abut, their “apical” surfaces form bile **canaliculi**, extracellular grooved bile channels joined by tight and occluding junctions between adjacent hepatocytes. Bile is secreted into bile canaliculi, which drains into progressively larger bile ducts and empties into the duodenum.
- Where a hepatocyte abuts a sinusoid, its membrane has microvilli, representing a “basal” or basolateral surface. Exchange between blood and hepatocytes is facilitated by the surface microvilli. This exchange occurs in the space of Disse which is between the fenestrated endothelial cells of the sinusoid and the basal surface of hepatocytes.

The hepatic artery and portal vein enter and the common hepatic duct exits the liver in the hepatic **hilum**. Within the liver, branches of the hepatic artery, portal vein, and bile duct tend to run together in thin connective tissue bands. When seen in cross section, these 3 structures and their connective tissue are called a **portal triad or portal tract**. Blood from portal vein and hepatic artery branches both flow through and mix in hepatic sinusoids that run between cords or plates of hepatocytes. After passing by hepatocytes, the sinusoidal blood flows into hepatic venules, which form progressively larger branches draining into the right and left hepatic veins which drain into the inferior vena cava.

A **classic hepatic lobule** is a hexagonal structure with a portal tract at each corner of the hexagon and a central vein in the center of the hexagon. Blood flow is from the triads into the central vein and bile flow is opposite, from the central vein to the triads.



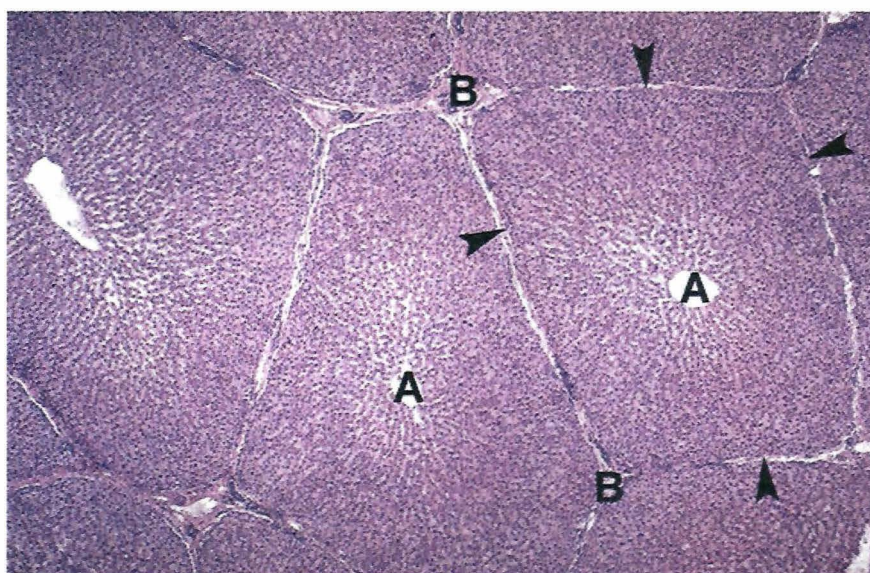

Copyright McGraw-Hill Companies. Used with permission.

Figure I-8-13. Liver lobules with central veins (A) in the center of each lobule and connective tissue (arrowheads) separating each lobule and portal triads at each point of the lobule (B)

A **portal lobule** is a triangular structure with a central vein at each corner and a portal tract in the center. Bile flows from the periphery of the portal lobule into the central triad.

A **hepatic acinus** is based on blood flow from the hepatic artery branches to central veins. As hepatic arterial blood flow enters the sinusoids from side branches extending away from the center of the hepatic triad (rather than directly from the triad), the center of the acinus is conceived of as centered on such a branch extending out from a triad (or between 2 triads) and ending at 2 nearby central veins, resulting in a roughly elliptical structure with portal tracts at the 2 furthest poles and 2 central veins at the 2 closest edges.

In the acinus, the hepatocytes receiving the first blood flow (and the most oxygen and nutrients) are designated **zone 1**, while those receiving the last blood flow (and least oxygen and nutrients) are near the central veins and designated **zone 3**. **Zone 2** hepatocytes are in between zones 1 and 3. This model helps to

explain the **differential effect on hepatocytes of changes in blood flow, oxygenation, etc.** Zone 3 is most susceptible to injury by decreased oxygenation of blood or decreased blood flow into the liver (as well as stagnation of blood drainage out of the liver due to congestive heart failure).

The metabolic activity of hepatocytes varies within the zones of the acinus. Zone 1 hepatocytes are most involved in glycogen synthesis and plasma protein synthesis (albumin, coagulation factors and complement components). Zone 3 cells are most concerned with lipid, drug, and alcohol metabolism and detoxification.

Different functions of the hepatocyte are concentrated in different organelles.

- **Rough endoplasmic reticulum (RER)** is responsible for protein synthesis (e.g., albumin, coagulation factors, complement components, and lipoproteins).
- **Smooth endoplasmic reticulum (SER)** has many enzymes associated with its membranes and is responsible for synthesis of cholesterol and bile acids, conjugation (solubilization) of bilirubin and lipid soluble drugs, formation of glycogen under control of insulin (glycogen rosettes are often associated with SER) and breakdown of glycogen to glucose (glycogenolysis) under the control of glucagon and epinephrine, and detoxification of lipid soluble drugs (e.g., phenobarbital), including via the microsomal enzyme oxidizing system (MEOS).
- The **Golgi apparatus** is responsible for glycosylation of proteins and packaging some proteins for secretion.
- **Lysosomes** are responsible for degradation of aged plasma glycoproteins taken up from the blood.
- **Peroxisomes** are responsible for breakdown of hydrogen peroxide.

Ito cells (stellate cells) are mesenchymal cells that live in the space of Disse. They contain fat and are involved in **storage of fat-soluble vitamins, mainly vitamin A.**

Bile formation by hepatocytes serves both an exocrine and excretory function. Bile salts secreted into the duodenum aid in fat emulsification and absorption, as well as excretion of endogenous metabolites (bilirubin) and drug metabolites that cannot be excreted by the kidney. **Bile** consists of a mixture of **bile salts** (conjugated bile acids), **conjugated bilirubin** (and other conjugated endogenous or drug metabolites), **cholesterol**, **phospholipids**, **electrolytes**, and **water**.

Bile acids are synthesized from cholesterol by hepatocytes, and subsequently conjugated in SER to produce **bile salts**. Specific transporters at the bile canaliculus secrete bile salts into bile. Within the gut lumen some bile salts are partially metabolized by gut bacteria to produce other bile salts (deoxycholic and lithocholic acid). All of these bile salts can be reabsorbed, principally in the small intestine, and recycled in bile (the **enterohepatic circulation** of bile).

The liver excretes bilirubin, a metabolic breakdown product of hemoglobin from old red blood cells. Bilirubin is not very water-soluble, and is transported in plasma bound to protein, chiefly albumin. Hepatocytes have specific transport proteins that import bilirubin into their cytoplasm, where the hepatocytes then “solubilize” the bilirubin by **conjugating** it, chiefly to **glucuronic acid**. This solubilized form of bilirubin is then secreted into bile by a specific transport system at the canaliculus.

Clinical Correlate

When stimulated during liver injury, Ito cells may release type I collagen and other matrix components into the space of Disse, **contributing to scarring** of the liver in some diseases (cirrhosis due to ethanol). This may lead to the development of portal hypertension, portacaval anastomoses, and esophageal or rectal bleeding.

Clinical Correlate

Disturbance of the balance in the components of bile can lead to precipitation of one or more of the bile components, resulting in stone (or **calculus**) formation or **lithiasis** in the gallbladder and/or bile ducts.

Note**Bile has 3 main functions:**

- (1) Absorption of fats from intestinal lumen
- (2) Excretion
- (3) Transport of IgA

Finally, bile serves as a conduit of IgA, which hepatocytes transport from plasma into bile, and which is a major source of intraluminal IgA for the intestine (in addition to plasma cells in the lamina propria of the gut mucosa).

Gallbladder

The gallbladder is lined by a simple columnar epithelium with both absorptive and mucin secretory function, with underlying lamina propria. Unlike the gut tube, the gallbladder **lacks muscularis mucosae and submucosa**, and the muscularis externa is not organized into 2 distinct layers like the gut. The surface of the gallbladder is covered by peritoneal serosa (mesothelium). The gallbladder has a wide end, the **fundus**, and a narrowing **neck**, which empties into the **cystic duct** and which has spiral valves of Heister. The cystic duct joins the **common hepatic duct** to form the **common bile duct**, which joins the pancreatic duct at or just before the ampulla of Vater.



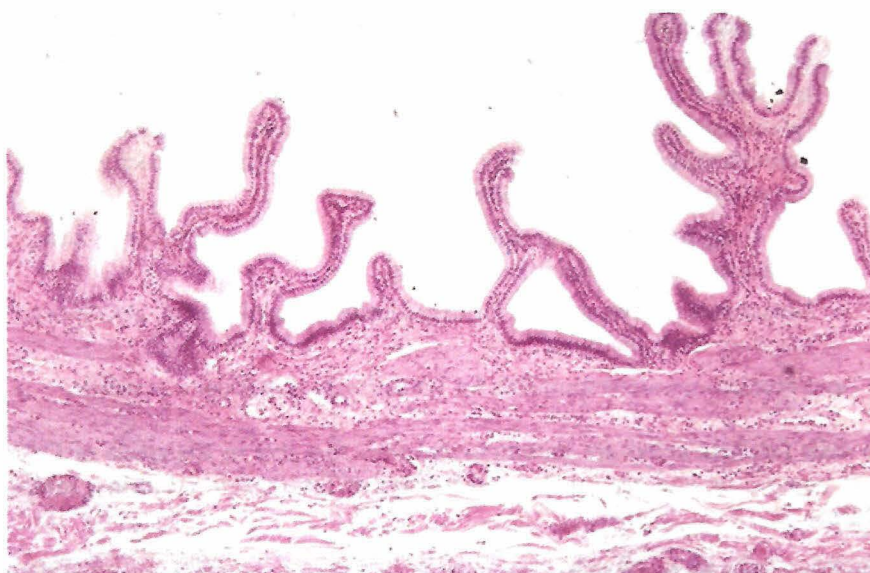

Copyright McGraw-Hill Companies. Used with permission.

Figure I-8-14. Gallbladder with folds lined by a simple columnar epithelium with no goblet cells

The gallbladder stores and concentrates bile by absorption of electrolytes and water. After a meal, entrance of lipid into the duodenum stimulates enteroendocrine cells of the duodenum to secrete cholecystokinin, which stimulates contraction and emptying of the gallbladder. At the same time, it relaxes the sphincter of Oddi in the ampulla of Vater. This delivers a bolus of bile into the duodenum when needed to emulsify dietary lipid, after it has been broken down by pancreatic lipase.

Chapter Summary

- The **gastrointestinal (GI) system** includes the **digestive tract** and its associated **glands**. The regional comparisons of the **digestive tract** are given in Table I-8-1.
- The associated **glands** are **salivary glands, pancreas, liver, and the gallbladder**. The **salivary glands** are compared in Table I-8-2.
- The **pancreas** has an *exocrine* portion and an *endocrine* portion. The exocrine portion is composed of *acini* and *duct cells*. **Acini** secrete enzymes that cleave proteins, carbohydrates, and nucleic acids. **Duct cells** secrete water, electrolytes, and bicarbonate.
- The **liver** is the largest gland in the body. The parenchyma is made up of hepatocytes arranged in cords within lobules.
 - Hepatocytes produce proteins, secrete bile, store lipids and carbohydrates, and convert lipids and amino acids into glucose.
 - They detoxify drugs by oxidation, methylation, or conjugation, and they are capable of regeneration.

Liver **sinusoids**, found between hepatic cords, are lined with endothelial cells and scattered **Kupffer cells**, which phagocytose red blood cells.

- The **biliary system** is composed of bile caliculi, hepatic ducts, the cystic duct, and the common bile duct. The **gallbladder** is lined by simple tall columnar cells and has a glycoprotein surface coat. It concentrates bile by removing water through active transport of sodium and chloride ions (especially the former).
 - Gallbladder contraction is mediated via cholecystokinin, a hormone produced by enteroendocrine cells in the mucosa of the small intestine.

Urinary System

9

The urinary system consists of 2 kidneys, 2 ureters, the bladder, and the urethra.

Table I-9-1. Basic Functions of the Kidneys

Fluid balance	Maintain normal extracellular fluid (ECF) and intracellular fluid (ICF) volumes
Electrolytes	Balance excretion with intake to maintain normal plasma concentrations
Wastes	Excrete metabolic wastes (nitrogenous products, acids, toxins, etc.)
Fuels	Reabsorb metabolic fuels (glucose, lactate, amino acids, etc.)
Blood pressure	Regulate ECF volume for the long-term control of blood pressure
Acid–base	Regulate absorption and excretion of H^+ and HCO_3^- to control acid–base balance

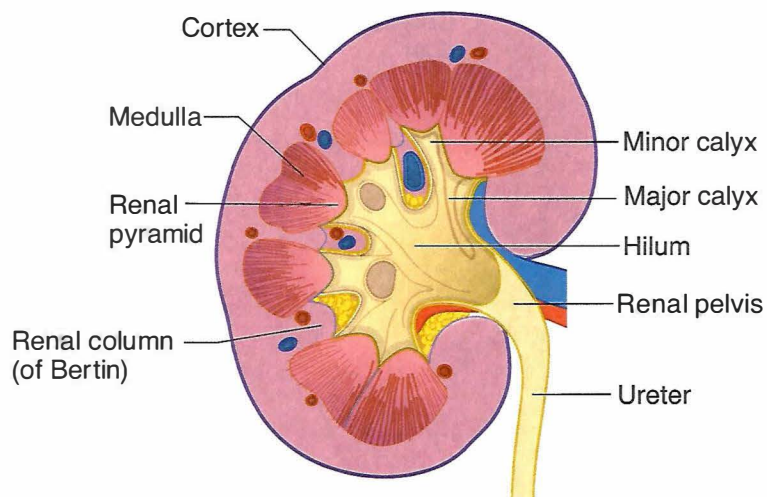

Figure I-9-1. Organization of the Kidney

URINARY FUNCTIONS

The urinary system functions in the removal of waste products from blood. The kidney also functions in fluid balance, salt balance, and acid-base balance. The kidney functions as an endocrine gland; it produces and releases renin, which leads to an increase in extracellular fluid volume; erythropoietin, which stimulates erythropoiesis; and prostaglandins, which act as vasodepressors.

A sagittal section through the center of a kidney shows a capsule (connective tissue) surrounding and protecting the organ, a wide band of cortex showing radial striations and the presence of glomeruli, and a medulla in the shape of an inverted pyramid. The medulla in turn shows an outer and inner zone. The blunted tip of the pyramid, called the **papilla**, borders a space that is surrounded by calices of the ureter. The collecting ducts are invaginations of the papilla's epithelium and the urine drains from their open ends into the calices.

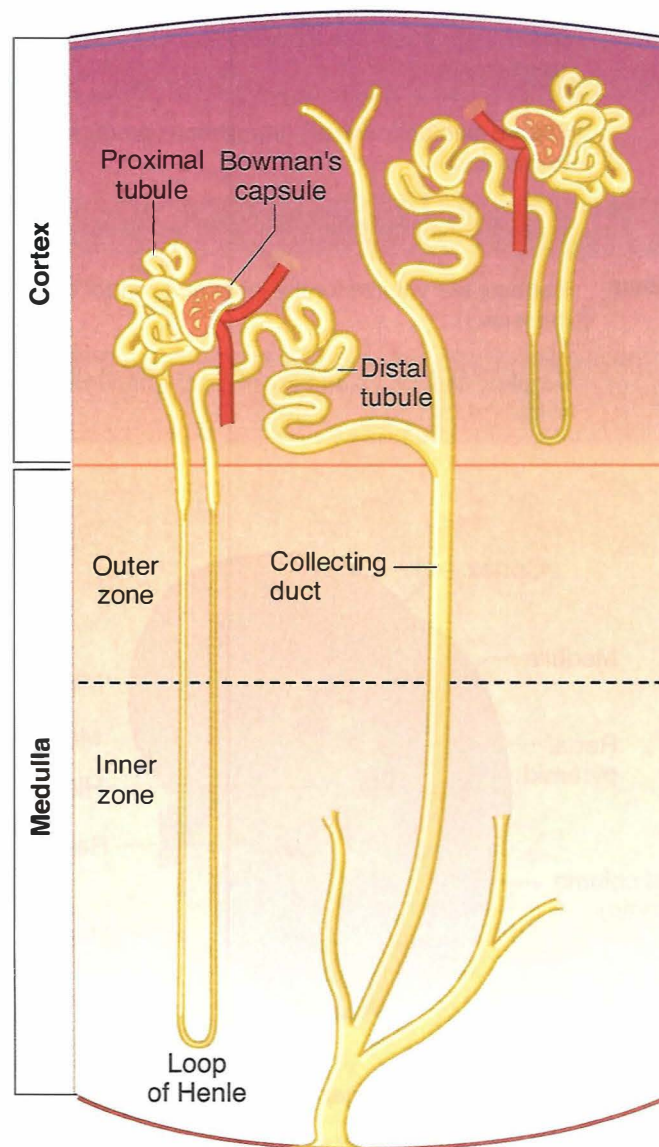

Figure I-9-2. Uriniferous tubule

Organization

The cortex is divided into lobules, and contains nephron elements mixed with vascular elements and stroma (a small amount of connective tissue). At the center of each lobule is a medullary ray, containing tubules that are parallel to each other and oriented radially in the cortex. The tubules in the medullary rays are continuous with those in the medulla. Along the 2 edges of each lobule are glomeruli, located along one or 2 rows. Radially oriented arterioles and venules with a large lumen are located at the edges of the lobules.

The medulla is comprised of radially arranged straight tubules which run from cortex to papilla, vascular elements, and stroma (a small amount of connective tissue). The medulla is divided into 2 zones. A wide strip in proximity to the cortex, the outer medulla contains profiles of tubules with different appearances. The inner medulla has fewer profiles of similar tubes.

Blood Circulation

The renal artery enters the kidney at the hilum, near the ureter. The artery branches into interlobar arteries, which travel to the medulla–cortex border remaining outside the medullary pyramids. The vessels branch into arcuate arteries (and veins) that follow the edge of the cortex. The arcuate arteries branch into interlobular arterioles that travel tangentially in the cortex at the edges of the lobules. Intralobular arterioles, feeding the glomeruli, branch off the interlobular arterioles at each renal corpuscle.

The kidneys receive 25% of total cardiac output, 1,700 liters in 24 hours. Each intralobular arteriole enters a renal corpuscle at the vascular pole as afferent arteriole and forms a convoluted tuft of capillaries (the glomerulus). A second arteriole (the efferent arteriole) exits the corpuscle. This is a unique situation due to the fact that the pressure remains high in the glomerulus in order to allow filtration.

The efferent arterioles carrying blood out of the glomeruli make a second capillary bed. This second capillary bed has lower blood pressure than the glomerulus and it connects to venules at its distal end. The arteriole–capillary–arteriole–capillary–vein sequence in the kidney is unique in the body. The efferent arterioles from glomeruli in the upper cortex divide into a complex capillary system in the cortex.

NEPHRON

The functional unit within the kidney is the nephron. Each kidney contains 1–1.3 million nephrons. Nephrons connect to collecting ducts, and collecting ducts receive urine from several nephrons and converge with each other before opening to and letting the urine flow out of the kidney. The nephron and the collecting duct form the uriniferous tubule.

The nephron is a tube about 55 mm in length in the human kidney. It starts at one end with Bowman's capsule, which is the enlarged end of the nephron. Bowman's capsule has been invaginated by a tuft of capillaries of the glomerulus so that it has 2 layers: the visceral layer is in direct contact with the capillary endothelium, and the parietal layer surrounds an approximately spherical urinary space. Bowman's capsule and glomerulus of capillaries form a renal corpuscle.

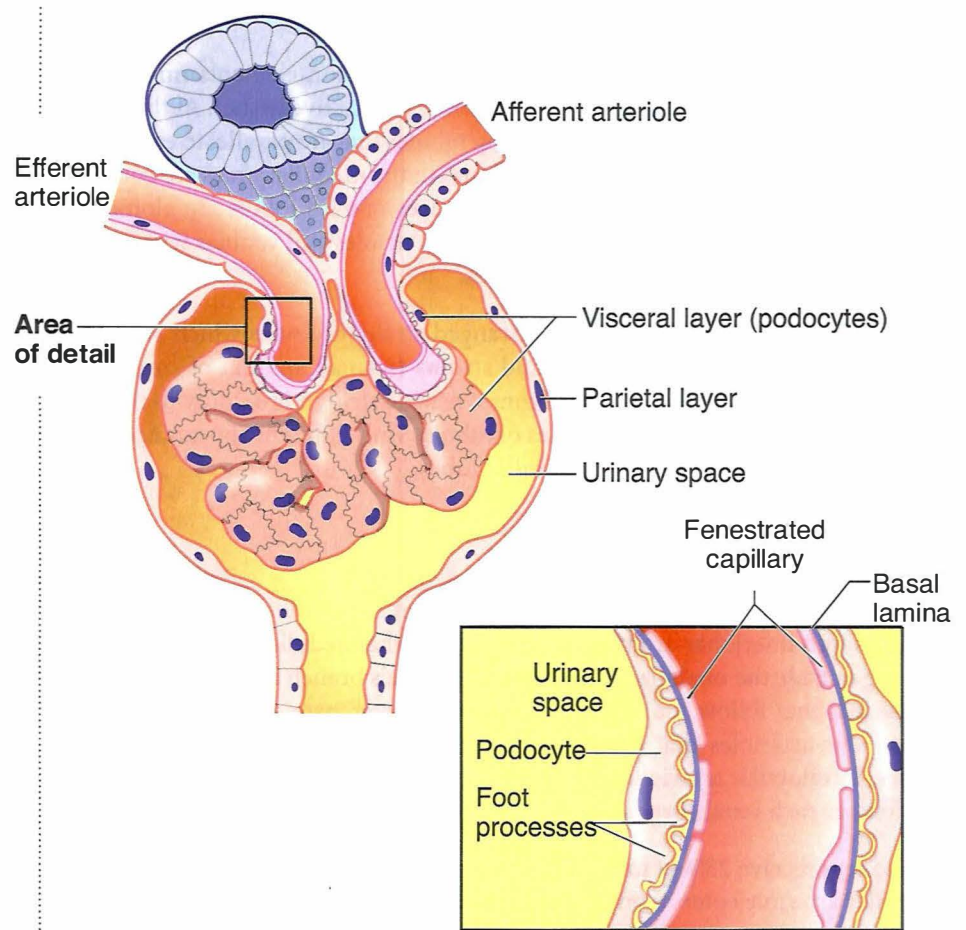

Figure I-9-3. Bowman's Capsule Diagram

The urine starts as a filtrate in the urinary space of Bowman's capsule, between the visceral and parietal layers. The filtrate is greatly reduced in volume and altered in composition as it moves along the nephron, forming urine.



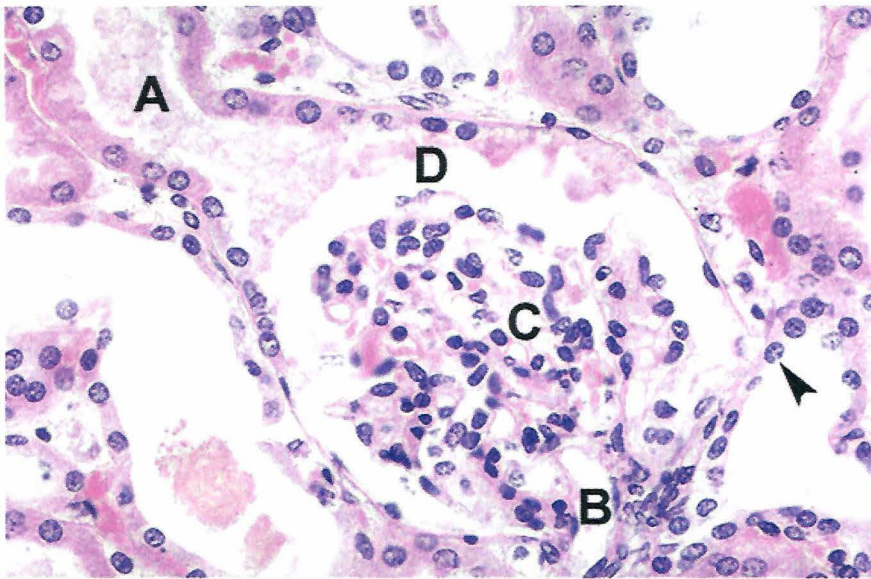

Copyright McGraw-Hill Companies. Used with permission.

Figure I-9-4. Renal corpuscle proximal tubule (A), vascular pole (B), glomerulus (C), and urinary space (D)

Simple cuboidal epithelium of the distal tubule (arrowhead)

Renal Corpuscle

The parietal layer of Bowman's capsule is continuous with the walls of the proximal convoluted tubule (PCT). The visceral layer cells are called podocytes and have a complex shape; the cell body has extensive primary and secondary foot processes which surround the blood vessels. The foot processes of the podocytes lie a basal lamina that is shared by capillary endothelial cells. The podocyte foot processes almost completely cover the capillary surfaces, leaving small slits in between.



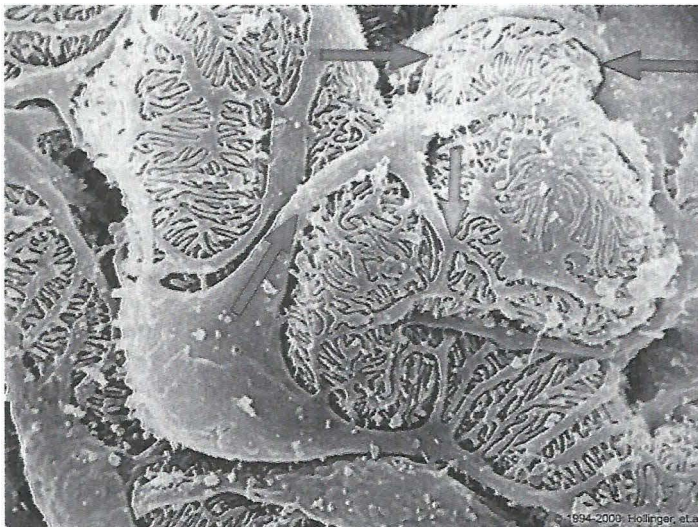

From the IMC, © 2010 DxR Development Group, Inc. All rights reserved.

Figure I-9-5. Scanning electron micrograph demonstrating podocytes with their processes (arrows)



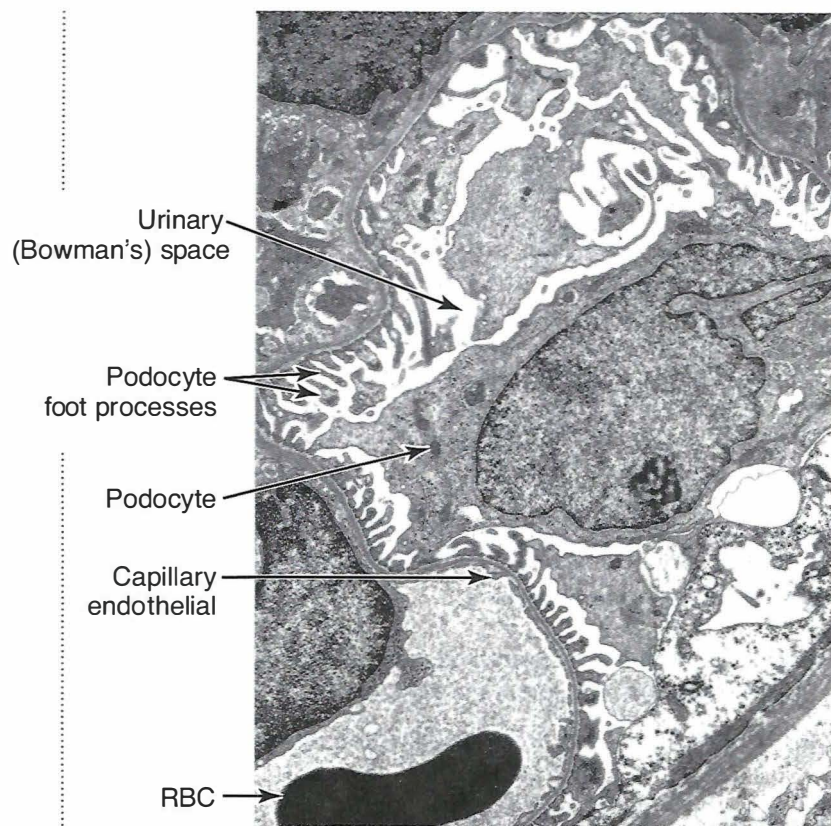

From the IMC, © 2010 DxR Development Group, Inc. All rights reserved.

Figure I-9-6 Transmission electron micrograph demonstrating podocytes

Blood plasma is filtered from the lumen of the capillary to the urinary space across the combined capillary endothelium-podocyte complex. Fenestrations in the endothelium are large (50–100 nm) and occupy 20% of the capillary surface. Fenestrations block the exit of cells, but allow free flow of plasma. The shared basal lamina of podocytes and endothelium constitutes the first, coarser filtration barrier; it blocks the passage of molecules larger than 70 kD.

The thin diaphragms covering the slit openings between the podocyte foot processes constitutes a more selective filter. The slits are composed of elongated proteins which arise from the surface of the adjacent foot process cell membranes and join in the center of the slit, in a zipper-like configuration. The width of the junction between 2 adjacent podocytes varies between 20 and 50 nm, possibly as a function of perfusion pressures of the glomerulus.

The major protein components of the slit diaphragm are specific (nephtrin, podocyn) and generic components of other cell junctions (cadherins).

Podocyte foot processes are motile (they contain actin and myosin). They are connected to each other by the slit diaphragm and to the basal lamina. The slit diaphragm molecular complex is associated with the actin cytoskeleton. Alterations in composition and/or arrangement of these complexes are found in many forms of human and experimental diseases.

Large, negatively charged complexes in the basal lamina and the lateral surfaces of the podocyte feet help to slow diffusion of negatively charged molecules (such as albumin) across the lamina, and may help the uptake of positively charged

Clinical Correlate

The absence of **nephtrin** protein renders podocytes incapable of forming foot processes and slit diaphragms, and results in a congenital nephrotic syndrome, NPHS1.

molecules by binding them. The viscous gel consistency of the basal lamina is also a factor in retarding the diffusion of macromolecules.

Proximal Convolved Tubule

The proximal convoluted tubule (PCT) opens at the urinary pole of Bowman's capsule. The PCT follows a circuitous path and ends with a straight segment that connects to the loop of Henle. PCT cells are tall, and they have a pink cytoplasm, long apical microvilli, and extensive basal invaginations. Numerous large mitochondria are located between the basal invaginations. The lateral borders of adjacent cells are extensively interdigitated. These characteristics are typical of cells involved in active transport. The lumen of the PCT is frequently clouded by microvilli which do not preserve well during the histologic preparation process.

Loop of Henle

The loop of Henle has a smaller diameter than the PCT and has descending and ascending limbs which go in opposite directions. Some loops of Henle have a wider segment before the distal tubule. The straight and convoluted segments of the distal convoluted tubule (DCT) follow. The straight portions of the PCT and DCT have traditionally been assigned to the loop of Henle (constituting the thick ascending and descending limbs) but they are now thought to be part of the PCT and DCT to which they are more similar. The special disposition of the loops of Henle descending and ascending branches, coupled with their specific transport and permeability properties, allow them to operate as "countercurrent multipliers," creating a gradient of extracellular fluid tonicity in the medulla. This is used to modulate urine tonicity and final volume.

Distal Convolved Tubule

The DCT comes back to make contact with its own glomerulus, and then connects to the collecting tubule, which receives urine from several nephrons and is open at its far end. The epithelium of DCT, loops of Henle, and collecting ducts have variable thicknesses and more or less well-defined cell borders. Some have limited surface microvilli. In general, these tubes either do much less active transport than the PCT or are involved only in passive water movements.

Collecting Ducts

Collecting ducts are lined by principal cells and intercalated cells. The cell outline of these cells is more distinct than that of the PCT or the DCT. Principal cells respond to aldosterone.

Mesangial Cells

Mesangial cells (also known as Polkissen or Lacis cells) are located between capillaries, under the basal lamina but outside the capillary lumen. There is no basal lamina between mesangial and endothelial cells. Mesangial cells are phagocytic and may be involved in the maintenance of the basal lamina. Abnormalities of mesangial cells are detected in several diseases resulting in clogged and/or distorted glomeruli.

Note

Renal cortex and medullary fibroblasts (interstitial cells) produce erythropoietin.

Note

Diuretics act by inhibiting Na^+ resorption, leading to an increase in Na^+ and water excretion.

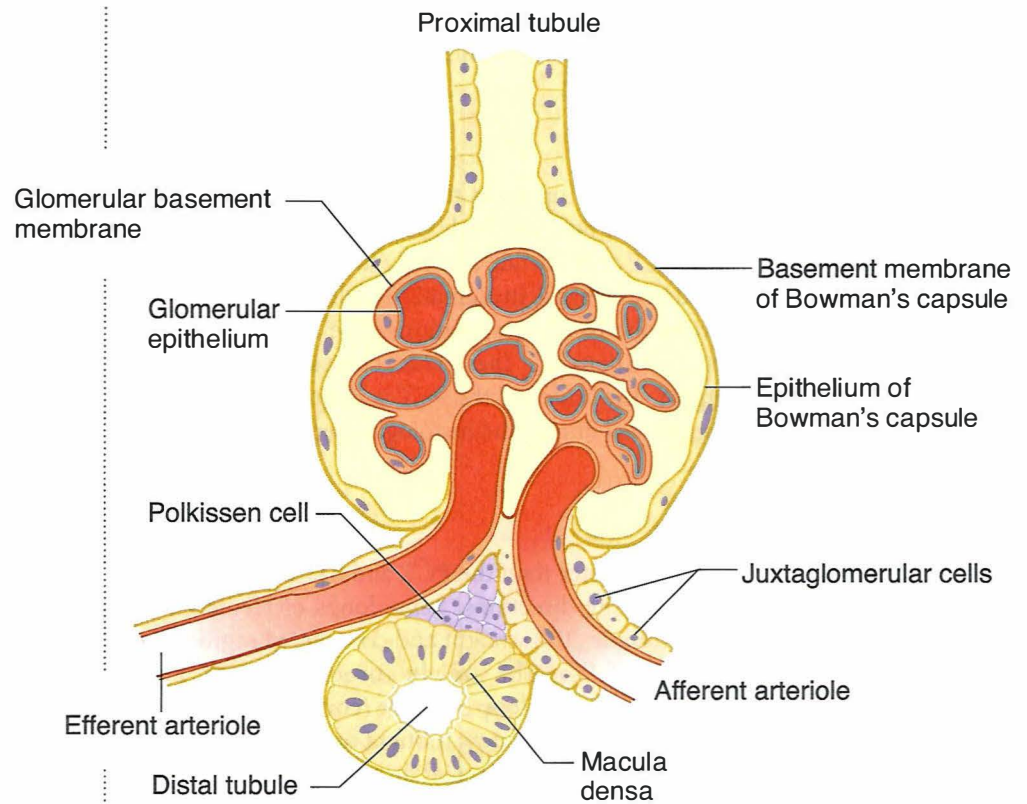

Figure I-9-7. Renal corpuscle and juxtaglomerular apparatus

Juxtaglomerular Complex

The juxtaglomerular (JG), complex is a complex comprising JG apparatus (in the wall of the afferent arteriole), the macula densa (a special domain of the DCT), and a group of mesangial cells. The JG cells are modified smooth-muscle cells which secrete renin.

The macula densa is formed by tall cuboidal cells in the wall of the DCT which detect sodium levels in the tubular fluid.

Chapter Summary

- The **kidney** has 3 major regions: the hilum, cortex, and medulla.
 - The **hilum** is the point of entrance and exit for the renal vessels and ureter. The upper expanded portion of the ureter is called **the renal pelvis**, and divides into 2 or 3 **major calyces** and several **minor calyces**.
 - The **cortex** has several renal columns that penetrate the entire depth of the kidney.
 - The **medulla** forms a series of pyramids that direct the urinary stream into a minor calyx.
- The **uriniferous tubule** is composed of the **nephron** and **collecting tubule**.
 - The **nephron** contains the **glomerulus** (a tuft of capillaries interposed between an afferent and efferent arteriole). Plasma filtration occurs here. **Bowman's capsule** has an inner visceral and outer parietal layer. The space between is the urinary space. The **visceral layer** is composed of podocytes resting on a basal lamina, which is fused with the capillary endothelium. The **parietal layer** is composed of simple squamous epithelium that is continuous with the proximal tubule epithelial lining. The **proximal convoluted tubule** is the longest and most convoluted segment of the nephron. Most of the glomerular filtrate is reabsorbed here. The **loop of Henle** extends into the medulla and has a thick and thin segment. It helps to create an osmotic gradient important for concentration of the tubular filtrate. The **distal convoluted tubule** reabsorbs sodium and chloride from the tubular filtrate.
 - The **collecting tubules** have a range of cells from cuboidal to columnar. Water removal and urine concentration occur here with the help of the antidiuretic hormone. The blood supply is via renal artery and vein.
- The **vasa rectae** supply the medulla. They play an important role in maintaining the **osmotic gradient**. The **juxtaglomerular apparatus (JGA)** is composed of **juxtaglomerular cells**, which are myoepithelial cells in the afferent arteriole. They secrete **renin**. The JGA also contains **Polkissen cells** (function unknown), located between afferent and efferent arterioles, and the **macula densa**. Macula densa cells are located in the wall of the distal tubule, located near the afferent arteriole. They sense sodium concentration in tubular fluid.

Male Reproductive System

10

TESTIS

The testis is surrounded by a dense fibrous capsule called the **tunica albuginea**. The tunica albuginea is continuous with many of the interlobular septa that divide the testis into approximately 250 pyramidal compartments (testicular lobules).

Within each lobule are 1-4 tubes, **seminiferous tubules**, where spermatozoa are produced. Each tubule is a coiled, non-branching closed loop that is 150–200 μm in diameter and 30–70 cm in length. Both ends of each tubule converge on the rete testes. The seminiferous tubules contain spermatogenic cells, Sertoli cells, and a well-defined basal lamina. Several layers of **myoepithelial cells** adhere to the basal lamina. The myoid cells, which exhibit properties of smooth muscle cells, may help propel the sperm from the seminiferous tubule to the rete testis.

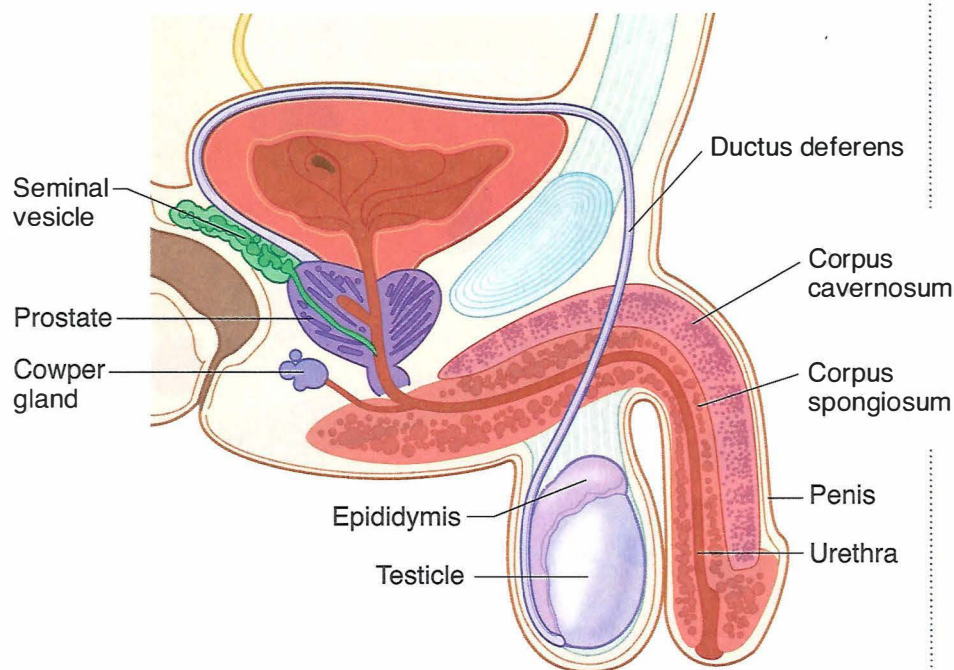

Figure I-10-1. Male reproductive system

Note

The blood–testis barrier is formed by tight junctions between Sertoli cells and protects primary spermatocytes and their progeny.

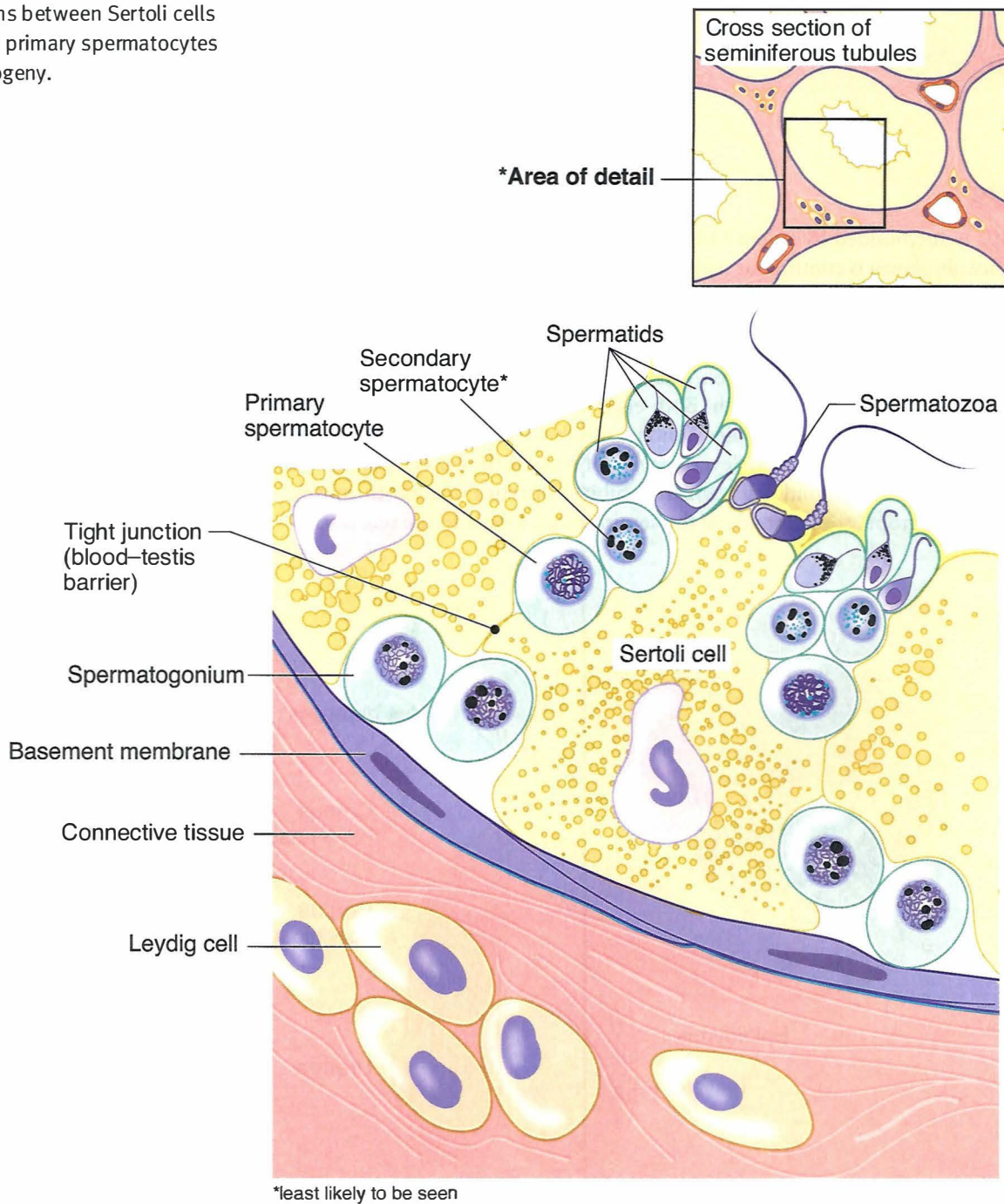

Figure I-10-2. Seminiferous tubule diagram

Spermatogenesis

The spermatogenic cells (germinal epithelium) are stacked in 4 to 8 layers that occupy the space between the basement membrane and the lumen of the seminiferous tubule. The stem cells (**spermatogonia**) are adjacent to the basement membrane. As the cells develop, they move from the basal to the luminal side of the tubule.

At puberty the stem cells resume mitosis, producing more stem cells as well as differentiated spermatogonia (type A and B) that are committed to meiosis. **Type B spermatogonia** differentiate into primary spermatocytes that enter meiosis. **Primary spermatocytes** ($4n$, diploid) pass through a long prophase (10 days to 2 weeks) and after the first meiotic division form 2 secondary spermatocytes ($2n$, haploid). The **secondary spermatocytes** rapidly undergo the second meiotic division in a matter of minutes (**and are rarely seen in histologic sections**) to produce the **spermatids** ($1n$, haploid).

The progeny of a single maturing spermatogonium remain connected to one another by cytoplasmic bridges throughout their differentiation into mature sperm.



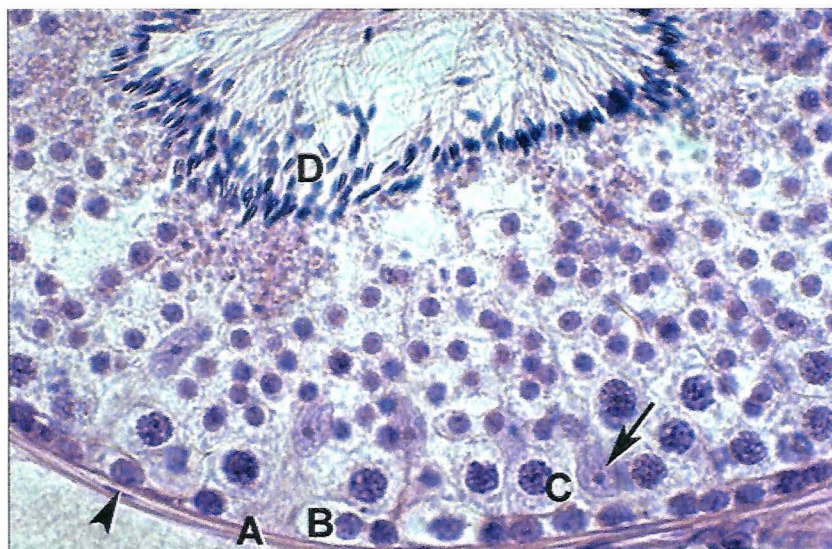

Copyright McGraw-Hill Companies. Used with permission.

Figure I-10-3. Seminiferous tubule surrounded by a basement membrane (A) and myoepithelial cells

Spermatogonia (B) lie on the basement membrane, primary spermatocytes (C), and spermatozoa (D) are inside the blood testis barrier.

Sertoli cells (arrow) have elongate, pale-staining nuclei.

Spermiogenesis

Spermiogenesis transforms haploid spermatids into spermatozoa. This process of differentiation involves formation of the acrosome, condensation, and elongation of the nucleus; development of the flagellum; and loss of much of the cytoplasm.

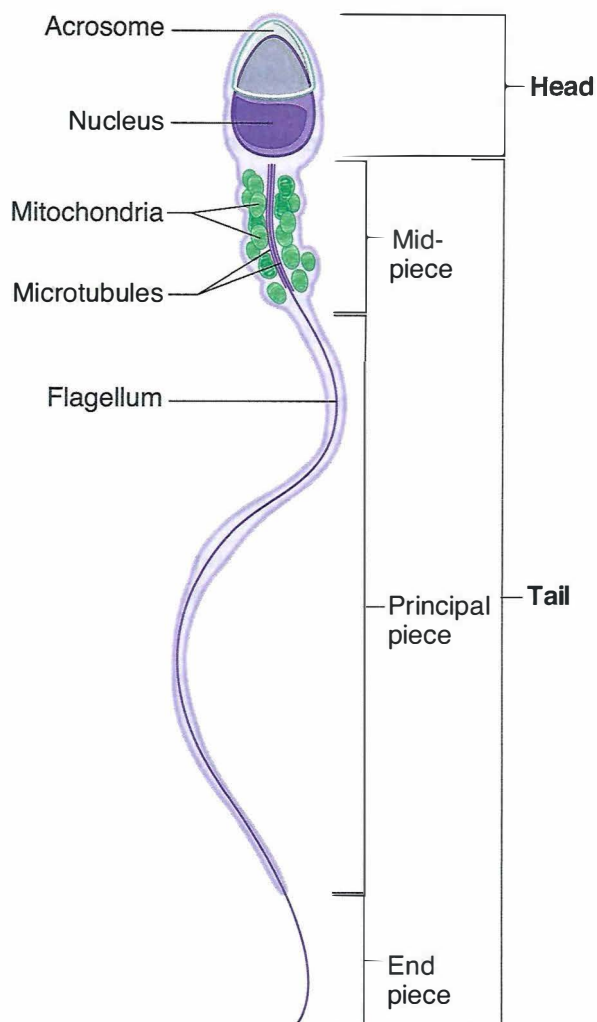

Figure I-10-4. Spermatozoan

The **acrosome**, which is located over the anterior half of the nucleus, is derived from the Golgi complex of the spermatid and contains several hydrolytic enzymes such as hyaluronidase, neuraminidase, and acid phosphatase; these enzymes dissociate cells of the corona radiata and digest the zona pellucida of the recently produced secondary oocyte. The acrosome serves as a specialized lysosome. The centrioles migrate to the end of the cell that is opposite of the acrosome cap and one centriole elongates to form a **flagellum**.

The basic structure of a flagellum is similar to that of a cilium. Movement is a result of the interaction among microtubules, ATP, and dynein.

Sertoli Cells and the Blood–Testis Barrier

Sertoli cells are tall columnar epithelial cells. These multifunctional cells are the predominant cells in the seminiferous tubule prior to puberty and in elderly men but comprise only 10% of the cells during times of maximal spermatogenesis.

- Irregular in shape; the base adheres to the basal lamina and the apical end extends to the lumen. The nucleus tends to be oval with the long axis oriented perpendicular to the basement membrane.
- The cytoplasmic extensions make contact with neighboring Sertoli cells via tight junctions, forming the blood–testis barrier by separating the seminiferous tubule into a basal and an adlumenal compartment.
- Have abundant smooth endoplasmic reticulum, some rough endoplasmic reticulum, a well-developed Golgi complex, lysosomes, microtubules, and microfilaments. Microtubules and microfilaments likely function to aid in the release of the spermatozoa.
- Do not divide during the reproductive period.
- Support, protect, and provide nutrition to the developing spermatozoa. During spermiogenesis, the excess spermatid cytoplasm is shed as residual bodies that are phagocytized by Sertoli cells. They also phagocytize germ cells that fail to mature.
- Secrete **androgen-binding protein** that binds testosterone and dihydrotestosterone. High concentrations of these hormones are essential for normal germ-cell maturation. The production of androgen-binding protein is stimulated by **follicle-stimulating hormone** (FSH receptors are on Sertoli cells).
- Secrete **inhibin**, which suppresses FSH synthesis.
- Produce anti-Müllerian hormone during fetal life that suppresses the development of female internal reproductive structures.

The blood–testis barrier is a network of Sertoli cells which divides the seminiferous tubule into a basal compartment (containing the spermatogonia and the earliest primary spermatocytes) and an adlumenal compartment (containing the remaining spermatocytes and spermatids). The basal compartment has free access to material found in blood, while the more advanced stages of spermatogenesis are protected from blood-borne products by the **barrier** formed by the tight junctions between the Sertoli cells. The primary spermatocytes traverse this barrier by a mechanism not yet understood.

Interstitial Tissues of the Testis

The interstitial tissue lying between the seminiferous tubules is a loose network of connective tissue composed of fibroblasts, collagen, blood and lymphatic vessels, and **Leydig cells** (also called interstitial cells). The Leydig cells synthesize testosterone.

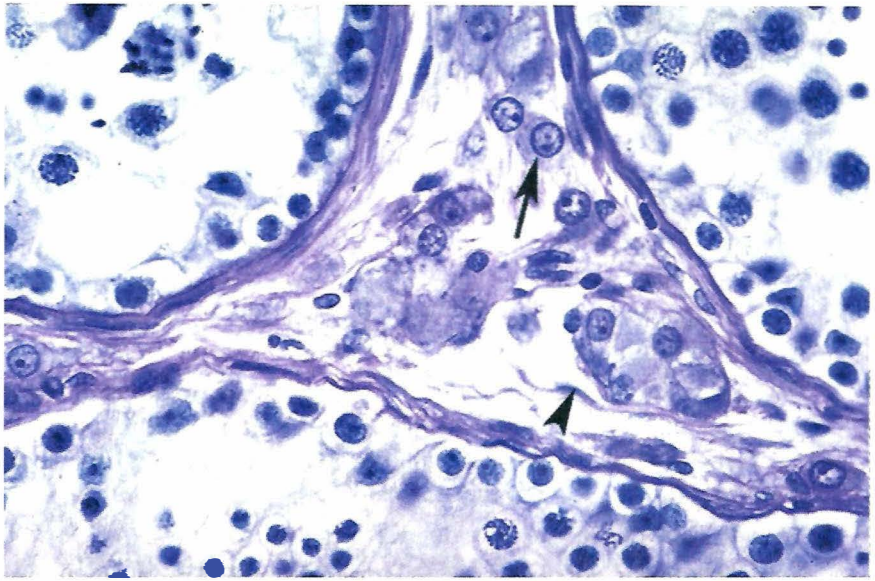

Copyright McGraw-Hill Companies. Used with permission.

Figure I-10-5. Interstitium between seminiferous tubules contains Leydig cells (arrow) and fibroblasts (arrowhead)

GENITAL DUCTS

The seminiferous tubules empty into the **rete testis** and then into 10–20 **ductuli efferentes**. The ductuli are lined by a single layer of epithelial cells, some of which are ciliated. The ciliary action propels the nonmotile spermatozoa. The non-ciliated cells reabsorb some of the fluid produced by the testis. A thin band of smooth muscle surrounds each ductus.



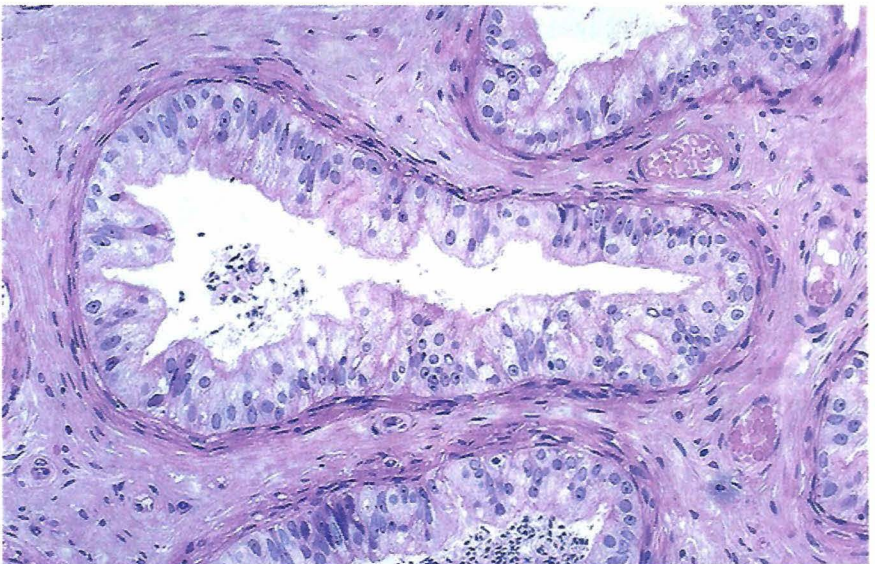

Copyright McGraw-Hill Companies. Used with permission.

Figure I-10-6. Efferent ductules with ciliated cuboidal and columnar cells

The spermatozoa pass from the ducti efferentes to the **epididymis**. The major function of this highly convoluted duct (approximately 5 m long) is the accumulation, storage, and maturation of spermatozoa. It is in the **epididymis** that the spermatozoa become motile. The epididymis is lined with a pseudostratified columnar epithelium which contains stereocilia (tall microvilli) on the luminal surface. This epithelium resorbs testicular fluid, phagocytizes residual bodies and poorly formed spermatozoa, and secretes substances thought to play a role in the maturation of spermatozoa.



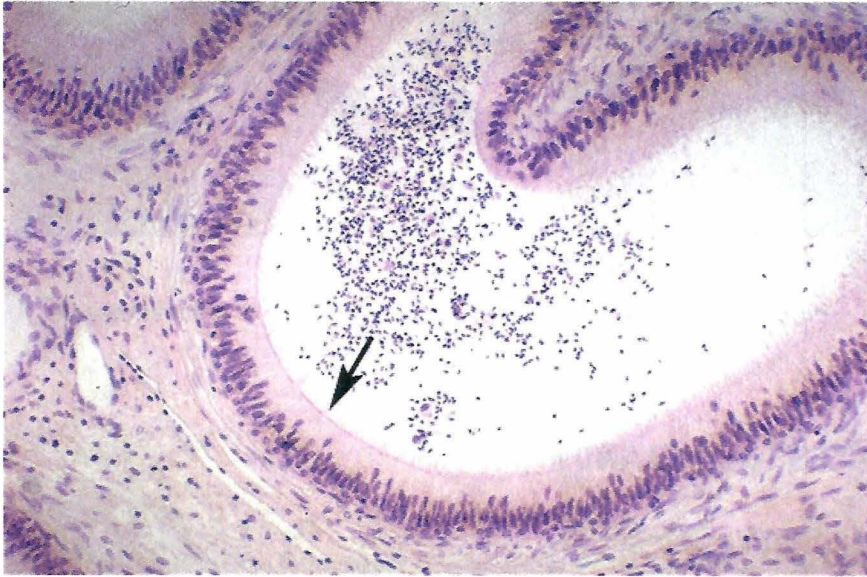

Copyright McGraw-Hill Companies. Used with permission.

Figure I-10-7. Epididymis lined by pseudostratified columnar epithelium with stereocilia (arrow)

The **ductus (vas) deferens** conducts spermatozoa from the epididymis to the ejaculatory duct and then into the prostatic **urethra**. The ductus (vas) deferens is a thick walled muscular tube consisting of an inner and outer layer of longitudinal smooth muscle and an intermediate circular layer. Vasectomy or the bilateral ligation of the vas deferens prevents movement of spermatozoa from the epididymis to the urethra.



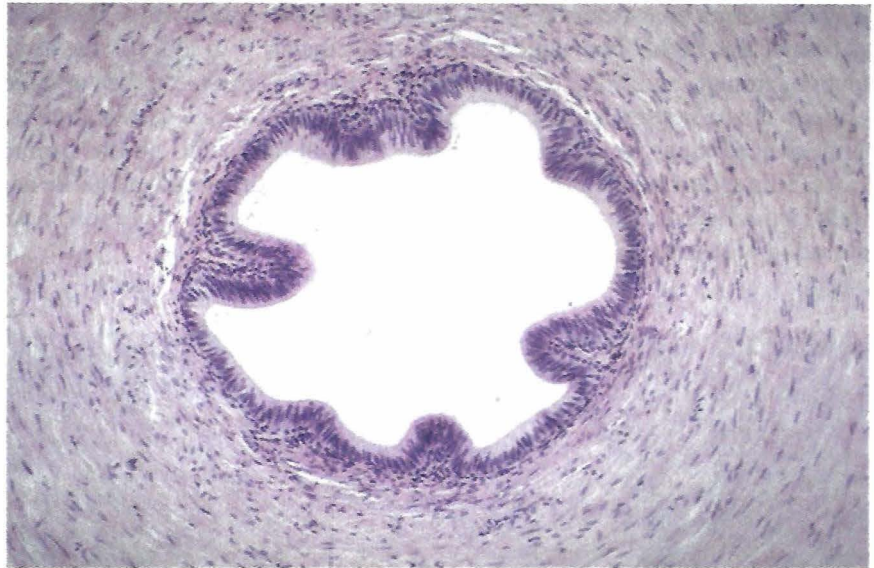

Copyright McGraw-Hill Companies. Used with permission.

Figure I-10-8. Ductus deferens with thick layers of smooth muscle

ACCESSORY GLANDS

Seminal Vesicles

The **seminal vesicles** are a pair of glands situated on the posterior and inferior surfaces of the bladder. These highly convoluted glands have a folded mucosa lined with pseudostratified columnar epithelium. The columnar epithelium is rich in secretory granules that displace the nuclei to the cell base.

The seminal vesicles produce a secretion that constitutes approximately 70% of human ejaculate and is rich in spermatozoa-activating substances such as fructose, citrate, prostaglandins, and several proteins. Fructose, which is a major nutrient for sperm, provides the energy for motility. The duct of each seminal vesicle joins a ductus deferens to form an ejaculatory duct. The ejaculatory duct traverses the prostate to empty into the prostatic urethra.

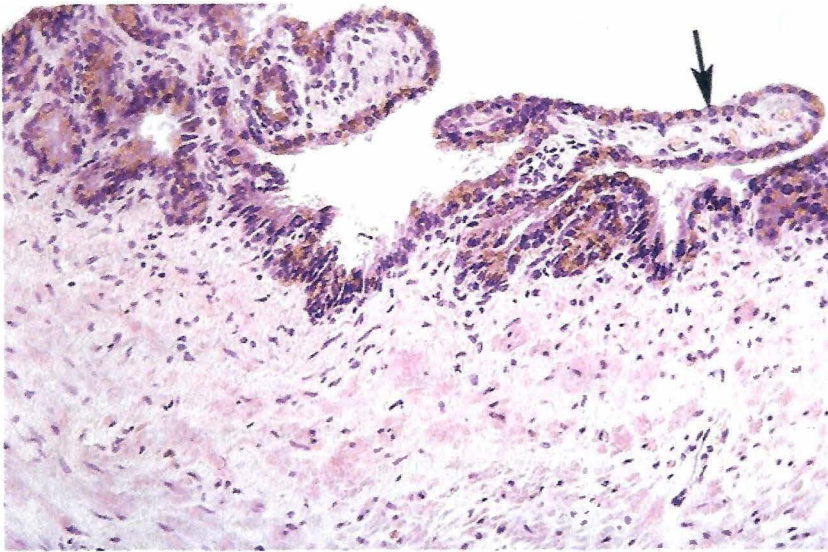

Copyright McGraw-Hill Companies. Used with permission.

Figure I-10-9. Seminal vesicle showing mucosal folds lined with pseudostratified columnar epithelium (arrow)

Prostate

The **prostate** is a collection of 30–50 branched tubuloalveolar glands whose ducts empty into the urethra. The prostate is surrounded by a fibroelastic capsule that is rich in smooth muscle. There are 2 types of glands in the prostate, periurethral submucosal glands and the main prostatic glands in the periphery. Glandular epithelium is pseudostratified columnar with pale, foamy cytoplasm and numerous secretory granules. The products of the secretory granules include acid phosphatase, citric acid, fibrinolysin, and other proteins.



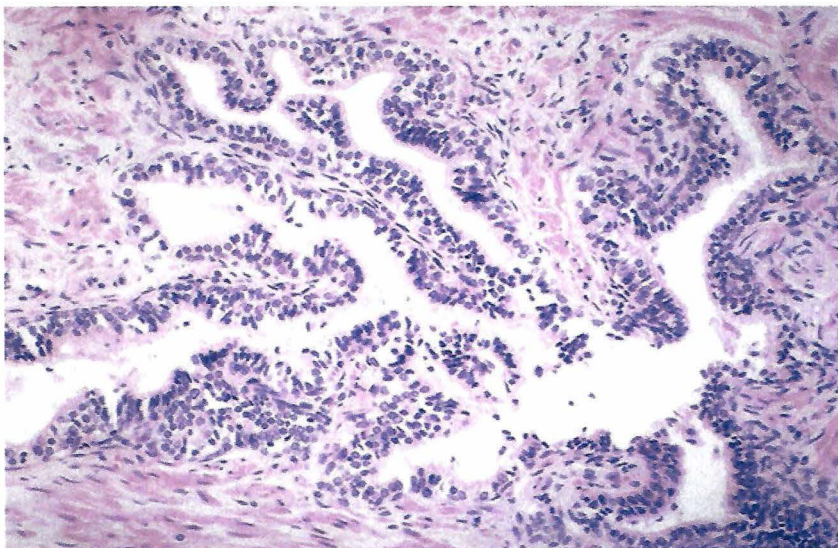

Copyright McGraw-Hill Companies. Used with permission.

Figure I-10-10. Prostate with tubuloalveolar glands lined by pseudostratified columnar epithelium

Table I-10-1. Diseases of the Prostate**Prostatic carcinoma**

- Most common cancer in men; usually occurs after age 50, and the incidence increases with age
- Associated with race (more common in African Americans than in Caucasians, relatively rare in Asians)
- May present with urinary problems or a palpable mass on rectal examination
- Prostate cancer more common than lung cancer, but lung cancer is bigger killer
- Metastases may occur via the lymphatic or hematogenous route
- Bone commonly involved with osteoblastic metastases, typically in the pelvis and lower vertebrae
- Elevated PSA, together with an enlarged prostate on digital rectal exam, highly suggestive of carcinoma
- Most patients present with advanced disease and have a 10-year survival rate of <30%
- *Treatment:* surgery, radiation, and hormonal modalities (orchiectomy and androgen blockade).

Benign prostatic hyperplasia

- Formation of large nodules in the periurethral region (median lobe) of the prostate
- May narrow the urethral canal to produce varying degrees of urinary obstruction and difficulty urinating
- It is increasingly common after age 45; incidence increases steadily with age
- Can follow an asymptomatic pattern, or can result in urinary symptoms and urinary retention

Prostatitis**Acute**

- Results from a bacterial infection of the prostate
- Pathogens are often organisms that cause urinary tract infection
- *Escherichia coli* most common
- Bacteria spread by direct extension from the posterior urethra or the bladder; lymphatic or hematogenous spread can also occur

Chronic

- Common cause of recurrent urinary tract infections in men
- Two types: bacterial and nonbacterial
- Both forms may be asymptomatic or may present with lower back pain and urinary symptoms

PENIS

The **penis** is comprised of 3 cylindrical bodies of erectile tissue: 2 corpora cavernosa and a single corpus spongiosum through which the urethra runs. The cylinders are each surrounded by a dense fibrocollagenous sheath, the tunica albuginea.



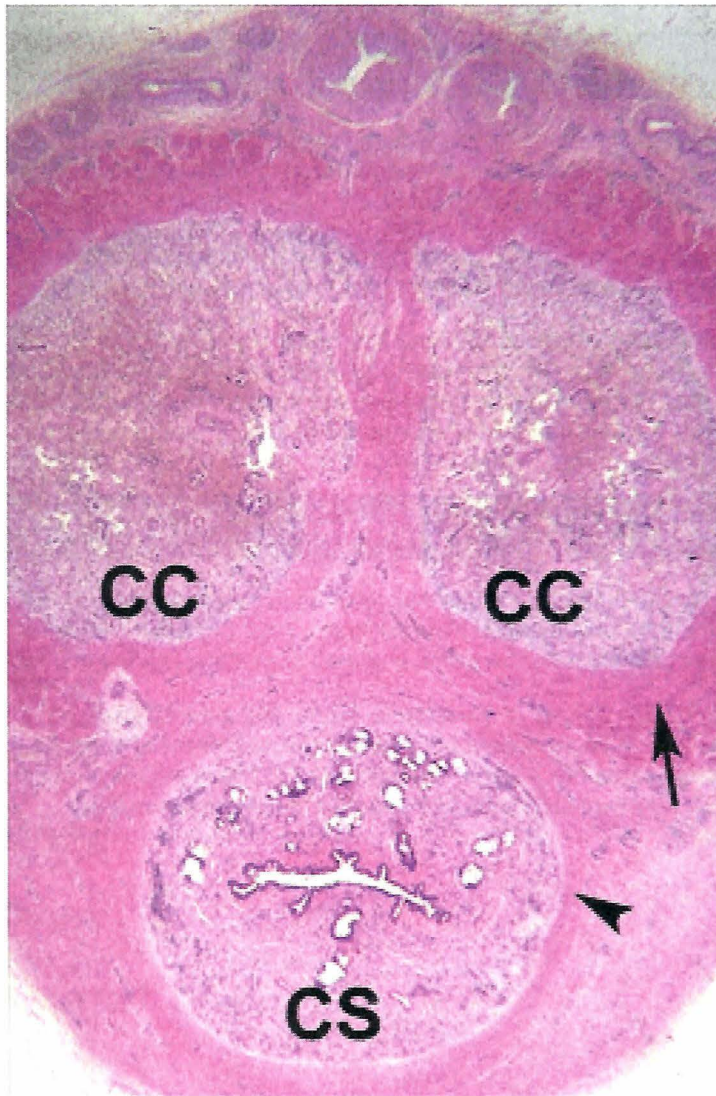

Copyright McGraw-Hill Companies. Used with permission.

Figure I-10-11. Penis Cross-Section

Penile urethra is in the corpus spongiosum (CS) that is ventral to a pair of corpora cavernosa (CC).

Erectile bodies are surrounded by fibrous tissue (arrow and arrowhead).

Table I-10-2. Male Reproductive Physiology

Penile Erection
Erection occurs in response to parasympathetic stimulation (pelvic splanchnic nerves). Nitric oxide is released, causing relaxation of the corpus cavernosum and corpus spongiosum, which allows blood to accumulate in the trabeculae of erectile tissue.
Ejaculation
<ul style="list-style-type: none"> • Sympathetic nervous system stimulation (lumbar splanchnic nerves) mediates movement of mature spermatozoa from the epididymis and vas deferens into the ejaculatory duct. • Accessory glands such as the bulbourethral (Cowper) glands, prostate, and seminal vesicles secrete fluids that aid in sperm survival and fertility. • Somatic motor efferents (pudendal nerve) that innervate the bulbospongiosus and ischiocavernosus muscles at the base of the penis stimulate the rapid ejection of semen out the urethra during ejaculation. Peristaltic waves in the vas deferens aid in a more complete ejection of semen through the urethra.
Clinical Correlate
<ul style="list-style-type: none"> • Injury to the bulb of the penis may result in extravasation of urine from the urethra into the superficial perineal space. From this space, urine may pass into the scrotum, into the penis, and onto the anterior abdominal wall. • Accumulation of fluid in the scrotum, penis, and anterolateral abdominal wall is indicative of a laceration of either the membranous or penile urethra (deep to Scarpa fascia). This can be caused by trauma to the perineal region (saddle injury) or laceration of the urethra during catheterization.

Chapter Summary

- The **testes** contain seminiferous tubules and connective tissue stroma. **Seminiferous tubules** are the site of spermatogenesis. The epithelium contains Sertoli cells and spermatogenic cells.
 - **Sertoli cells** synthesize **androgen-binding protein** and provide the **blood–testis barrier**.
 - **Spermatogenic cells** are germ cells located between Sertoli cells. They include spermatogonia, primary and secondary spermatocytes, spermatids, and spermatozoa.

Spermatozoa number about 60,000 per mm³ of seminal fluid. Each one has a **head**, which contains chromatin. At the apex of the nucleus is the **acrosome**. The tail contains **microtubules**.

- **Interstitial cells of Leydig** are located between the seminiferous tubules in the interstitial connective tissue. They synthesize **testosterone** and are activated by **luteinizing hormone** from the anterior pituitary.
- The **genital ducts** are composed of tubuli recti, rete testis, efferent ductules, ductus epididymis, ductus deferens, and ejaculatory ducts.
 - Spermatozoa undergo maturation and increased motility within the ductus (vas) epididymis.
 - Spermatozoa are stored in the efferent ductules, epididymis, and proximal ductus deferens.
- The **urethra** extends from the urinary bladder to the tip of the penis. The prostatic urethra is composed of transitional epithelium and the distal urethra of stratified epithelium.
- **Seminal vesicles** secrete alkaline, viscous fluid rich in fructose. They do not store spermatozoa.
- Secretions from the **prostate gland** are rich in citric acid, lipids, zinc, and acid phosphatase.
- **Bulbourethral gland** secretes mucous fluid into the urethra for lubrication prior to ejaculation.
- The **penis** is composed of 3 cylindrical bodies of erectile tissue: **corpora cavernosa**, **corpus spongiosum**, and **trabeculae of erectile tissue**. The corpora cavernosa is surrounded by the **tunica albuginea**.

Female Reproductive System

11

OVARY

The paired **ovaries** have 2 major functions: to produce the female gametes and to produce the steroid hormones which prepare the endometrium for conception and maintain pregnancy should fertilization occur. The ovaries are 3 cm long, 1.5 cm wide, and 1 cm thick. They consist of a **medullary region**, which contains a rich vascular bed with a cellular loose connective tissue, and a **cortical region** where the ovarian follicles reside.

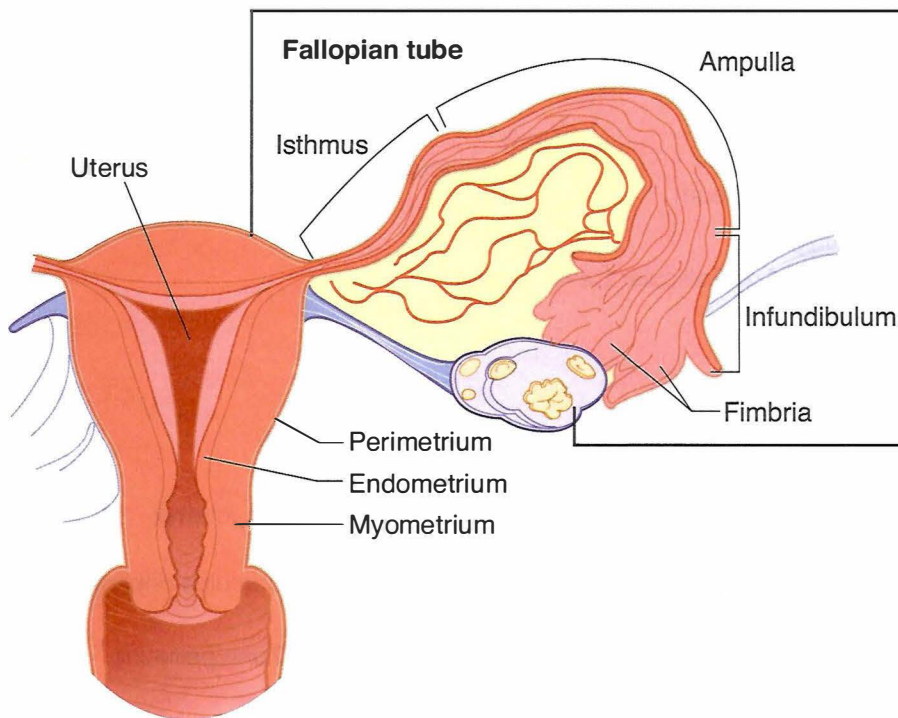

Figure I-11-1. Female Reproductive System

Folliculogenesis and Ovulation

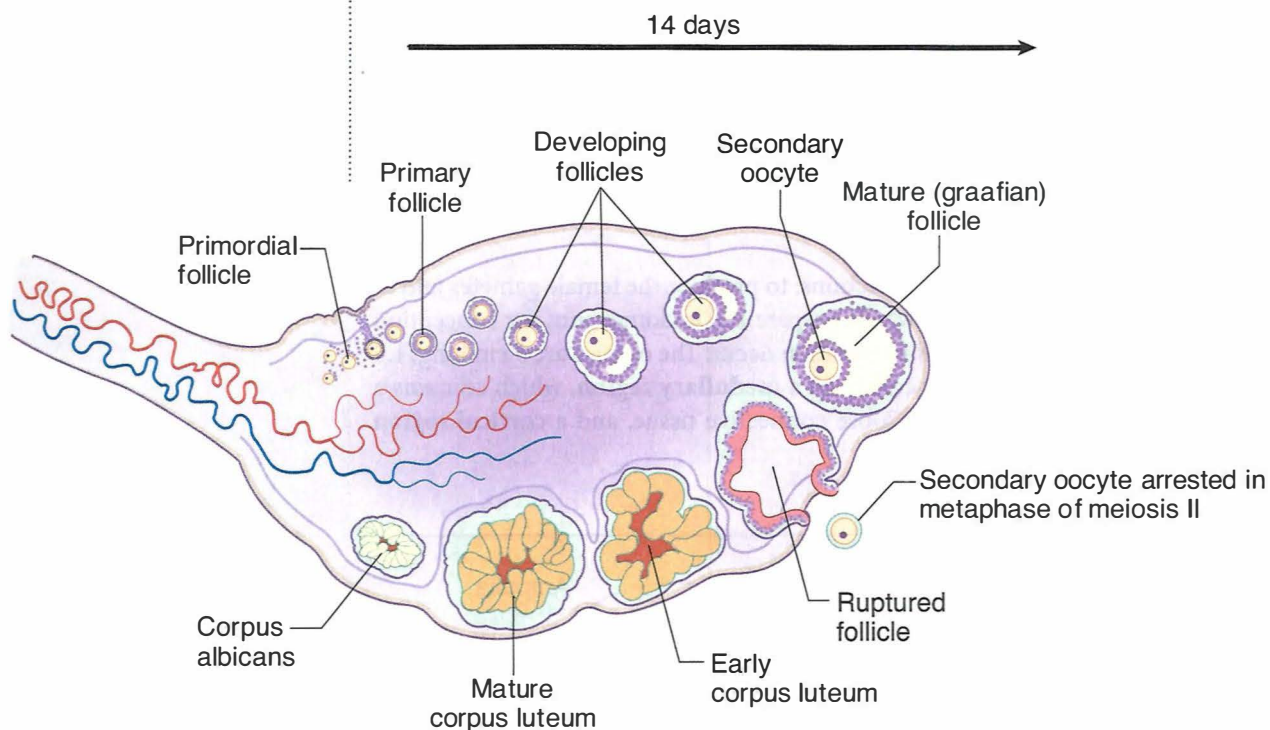

Figure I-11-2. Follicular Development

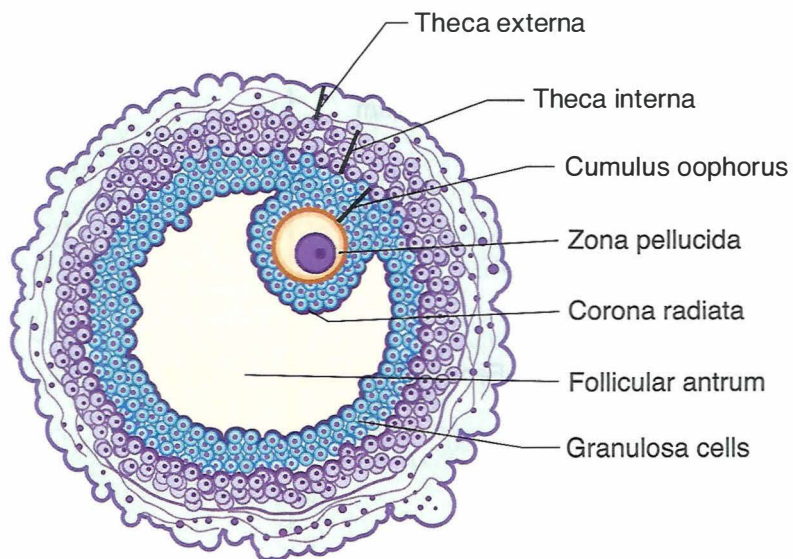

Figure I-11-3. Graafian Follicle

Ovarian Follicles

An ovarian follicle consists of an oocyte surrounded by one or more layers of follicular cells, the **granulosa cells**. In utero, each ovary initially contains 3 million primordial germ cells. Many undergo atresia as the number of follicles in a normal young adult woman is estimated to be 400,000. A typical woman will ovulate only around 450 ova during her reproductive years. All other follicles (with their oocytes) will fail to mature and will undergo atresia.

Before birth, primordial germ cells differentiate into oogonia that proliferate by mitotic division until they number in the millions. They all enter prophase of the first meiotic division in utero and become arrested (they are now designated as **primordial follicles**). The primordial follicles consist of a primary oocyte surrounded by a single layer of squamous follicular cells, which are joined to one another by desmosomes.

Around the time of sexual maturity, the primordial follicles undergo further growth to become **primary follicles** in which the oocyte is surrounded by 2 or more layers of cuboidal cells. In each menstrual cycle after puberty, several primary follicles enter a phase of rapid growth. The oocyte enlarges and the surrounding follicular cells (now called granulosa cells) proliferate. Gap junctions form between the granulosa cells. A thick layer of glycoprotein called the **zona pellucida** is secreted (probably by both the oocyte and granulosa cells) in the space between the oocyte and granulosa cells. Cellular processes of the granulosa cells and microvilli of the oocyte penetrate the zona pellucida and make contact with one another via gap junctions. Around this time the stroma surrounding the follicle differentiates into a cellular layer called the **theca folliculi**. These cells are separated from the granulosa cells by a thick basement membrane. As development proceeds, 2 zones are apparent in the theca: the **theca interna** (richly vascularized) and the **theca externa** (mostly connective tissue). Cells of the theca interna synthesize androgenic steroids that diffuse into the follicle and are converted to estradiol by the granulosa cells.



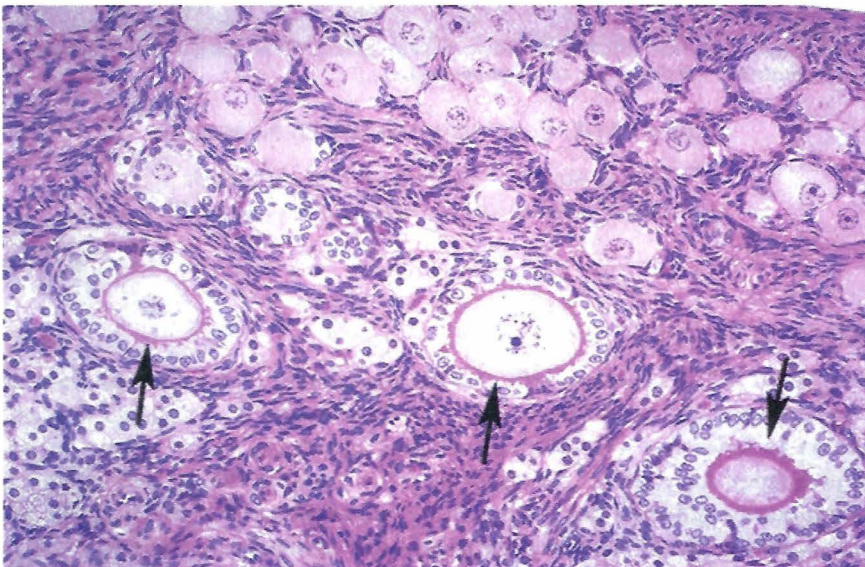

Copyright McGraw-Hill Companies. Used with permission.

Figure I-11-4. Ovary

Small primordial follicles are at top and 3 primary follicles (arrows) with cuboidal granulosa cells and a thin zona pellucida are below.

As the follicle grows, follicular fluid, which contains mainly plasma, glycosaminoglycans and steroids accumulates between the cells. The cavities containing the fluid coalesce and form a larger cavity, the **antrum**. At this point, when the antrum is present, the follicles are called **secondary follicles**. The oocyte is at its full size and it is situated in a thickened area of the granulosa called the **cumulus oophorus**.

The mature follicle (**graafian follicle**) completes the first meiotic division (haploid, $2N$ amount of DNA) just prior to ovulation. The first polar body contains little cytoplasm and remains within the zona pellucida. The Graafian follicle rapidly commences the second meiotic division where it arrests in metaphase awaiting ovulation and fertilization. The second meiotic division is not completed unless fertilization occurs. The fluid filled antrum has greatly enlarged in the Graafian follicle and the cumulus oophorus diminishes leaving the oocyte surrounded by the corona radiata. After ovulation, the corona radiata remains around the ovum where it persists throughout fertilization and for some time during the passage of the ovum through the oviduct.



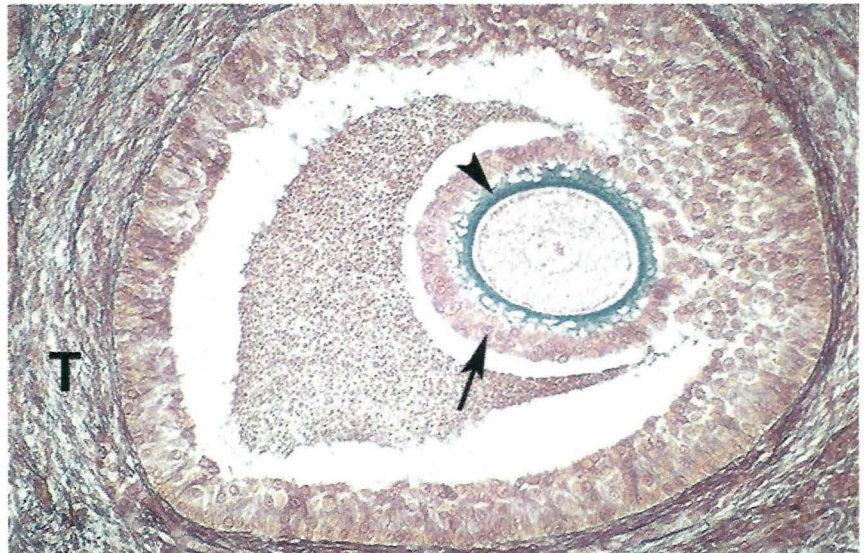

Copyright McGraw-Hill Companies. Used with permission.

Figure I-11-5. Secondary follicle with an antrum

Follicle is surrounded by a corona radiata of granulosa cells (arrow) and by a zona pellucida.

Follicular Atresia

Most ovarian follicles undergo **follicular atresia**. In this process, the follicular cells and oocytes die and are phagocytized. Atresia is occurring constantly although there are periods when it is maximal, including just after birth and during puberty and pregnancy. Additionally, during each cycle, a group of follicles is stimulated to develop but by mid-cycle one (or possibly 2) dominates and is ovulated. The rest undergo atresia. Atresia can take place at any point during development of a follicle.

Ovulation

Ovulation occurs approximately mid-cycle and is stimulated by a surge of luteinizing hormone secreted by the anterior pituitary. Ovulation consists of rupture of the mature follicle and liberation of the secondary oocyte (ovum) that will be caught by the infundibulum, the dilated distal end of the oviduct. The ovum remains viable for a maximum of 24 hours. Fertilization most commonly occurs in the ampulla of the oviduct. If not fertilized, the ovum undergoes autolysis in the oviduct.

Corpus Luteum

After ovulation, the wall of the follicle collapses and becomes extensively infolded, forming a temporary endocrine gland called the **corpus luteum**. During this process the blood vessels and stromal cells invade the previously avascular layer of granulosa cells and the granulosa cells and those of the theca interna hypertrophy and form lutein cells (granulosa lutein cells and theca lutein cells). The granulosa lutein cells now secrete progesterone and estrogen and the theca lutein cells secrete androstenedione and progesterone. Progesterone prevents the development of new follicles, thereby preventing ovulation.

In the absence of pregnancy the corpus luteum lasts only 10–14 days. The lutein cells undergo apoptosis and are phagocytized by invading macrophages. The site of the corpus luteum is subsequently occupied by a scar of dense connective tissue, the **corpus albicans**.

When pregnancy does occur, human chorionic gonadotropin produced by the placenta will stimulate the corpus luteum for about 6 months and then decline. It continues to secrete progesterone until the end of pregnancy. The corpus luteum of pregnancy is large, sometimes reaching 5 cm in diameter.

OVIDUCTS

The **oviduct** (Fallopian tube) is a muscular tube of about 12 cm in length. One end extends laterally into the wall of the uterus and the other end opens into the peritoneal cavity next to the ovary. The oviduct receives the ovum from the ovary, provides an appropriate environment for its fertilization, and transports it to the uterus. The **infundibulum** opens into the peritoneal cavity to receive the ovum. Finger-like projections (fimbriae) extend from the end of the tube and envelop the ovulation site to direct the ovum to the tube.

Adjacent to the infundibulum is the **ampulla**, where fertilization usually takes place. A slender portion of the oviduct called the **isthmus** is next to the ampulla. The **intramural segment** penetrates the wall of the uterus.



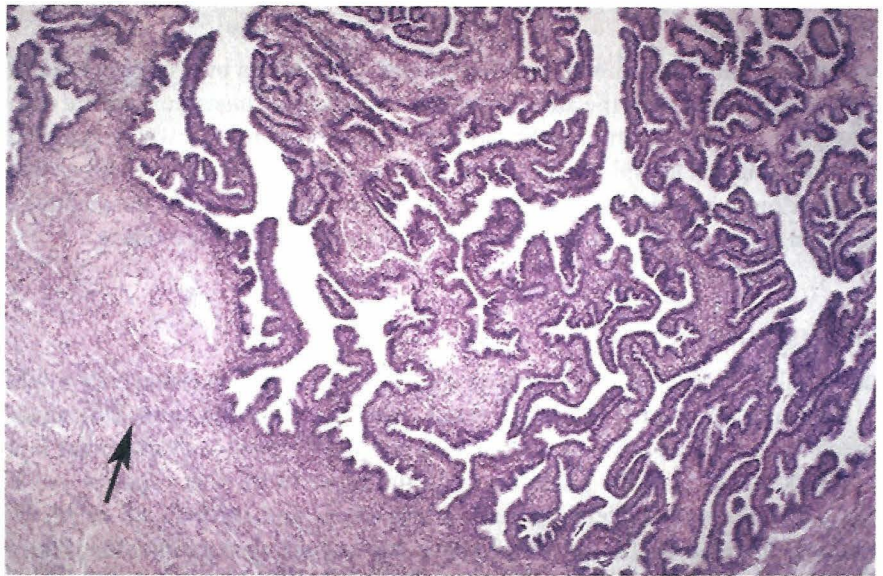

Copyright McGraw-Hill Companies. Used with permission.

Figure I-11-6. Oviduct with simple columnar epithelium and underlying layer of smooth muscle (arrow)

The wall of the oviduct has 3 layers: a mucosa, a muscularis, and a serosa composed of visceral peritoneum. The mucosa has longitudinal folds that are most numerous in the ampulla. The epithelium lining the mucosa is simple columnar. Some cells are ciliated and the other are secretory. The cilia beat toward the uterus, causing movement of the viscous liquid film (derived predominantly from the secretory cells) that covers the surface of the cells. The secretion has nutrient and protective functions for the ovum and promotes activation of spermatozoa. Movement of the liquid together with contraction of the muscle layer transports the ovum or fertilized egg (zygote) to the uterus.

Ciliary action is not essential, so women with **immotile cilia syndrome (Kartagener's syndrome)** will have a normal tubal transport of the ovum. The muscularis consists of smooth-muscle fibers in an inner circular layer and an outer longitudinal layer.

An **ectopic pregnancy** occurs when the fertilized ovum implants, most commonly in the wall of the ampulla of the oviduct. Partial development proceeds for a time but the tube is too thin and the embryo cannot survive. The vascular placental tissues that have penetrated the thin wall cause brisk bleeding into the lumen of the tube and peritoneal cavity when the tube bursts.

UTERUS

The **uterus** is a pear-shaped organ that consists of a fundus which lies above the entrance sties of the oviducts; a **body (corpus)** which lies below the entry point of the oviducts and the internal os; a narrowing of the uterine cavity; and a lower cylindrical structure, the **cervix**, which lies below the internal os. The wall of the uterus is relatively thick and has 3 layers. Depending upon the part of the uterus, there is either an outer serosa (connective tissue and mesothelium) or adventitia (connective tissue). The 2 other layers are the **myometrium** (smooth muscle) and the **endometrium** (the mucosa of the uterus).

The myometrium is composed of bundles of smooth-muscle fibers separated by connective tissue. During pregnancy, the myometrium goes through a period of growth as a result of hyperplasia and hypertrophy. The endometrium consists of epithelium and lamina propria containing simple tubular glands that occasionally branch in their deeper portions. The epithelial cells are a mixture of ciliated and secretory simple columnar cells.

The endometrial layer can be divided into 2 zones. The **functionalis** is the part that is sloughed off at menstruation and replaced during each menstrual cycle, and the **basalis** is the portion retained after menstruation that subsequently proliferates and provides a new epithelium and lamina propria. The bases of the uterine glands, which lie deep in the basalis, are the source of the stem cells that divide and migrate to form the new epithelial lining.



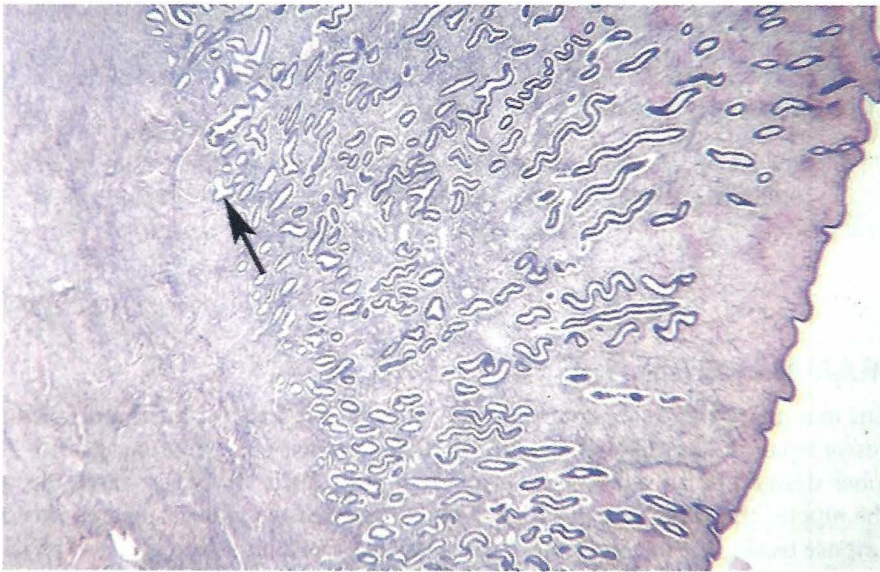

Copyright McGraw-Hill Companies. Used with permission.

Figure I-11-7. Uterine wall with endometrium

Simple tubular glands to the right of arrow
and myometrium to the left of arrow

VAGINA

The wall of the **vagina** has no glands and consists of 3 layers: the mucosa, a muscular layer, and an adventitia. The mucus found in the vagina comes from the glands of the uterine cervix. The epithelium of the mucosa is stratified squamous. This thick layer of cells contains glycogen granules and may contain some keratohyalin. The muscular layer of the vagina is composed of longitudinal bundles of smooth muscle.



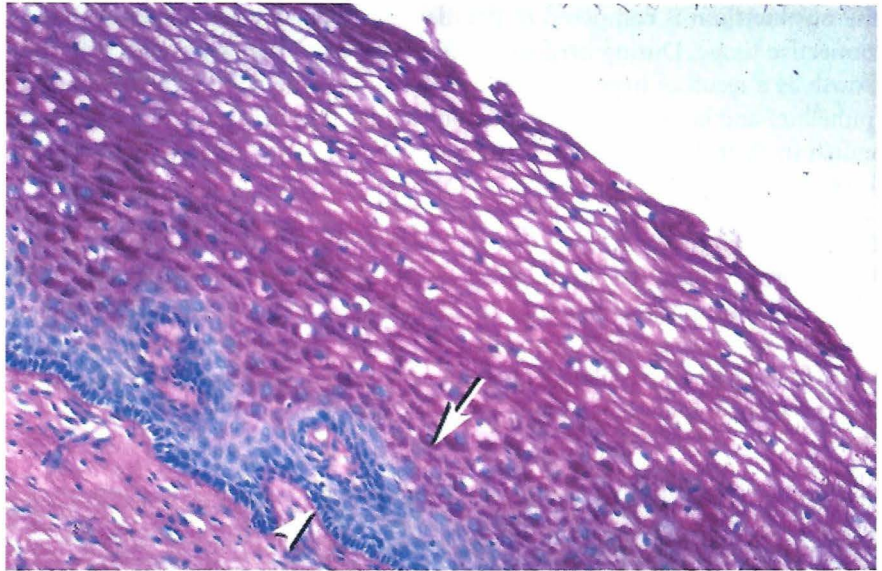

Copyright McGraw-Hill Companies. Used with permission.

Figure I-11-8. Vaginal epithelium with vacuolated stratified squamous epithelial cells that contain glycogen, which is removed during histological processing

MAMMARY GLANDS

The mammary glands are not part of the reproductive tract but are important accessory glands. The mammary gland is a tubuloalveolar gland consisting of 15–20 lobes drained by an equal number of lactiferous ducts that open at the tip of the nipple. The lobes are separated by connective tissue and varying amounts of adipose tissue. The histological structure varies according to sex, age, and physiologic status.

At birth the gland consists only of short branching lactiferous ducts with no associated alveoli. As puberty approaches in the female, the ducts elongate and branch under the influence of ovarian hormones, and small spherical masses of epithelial cells appear at the ends of the branches. These cells are capable of forming functional acini in response to hormonal stimulation. Between the epithelial cells and the basal lamina are myoepithelial cells.



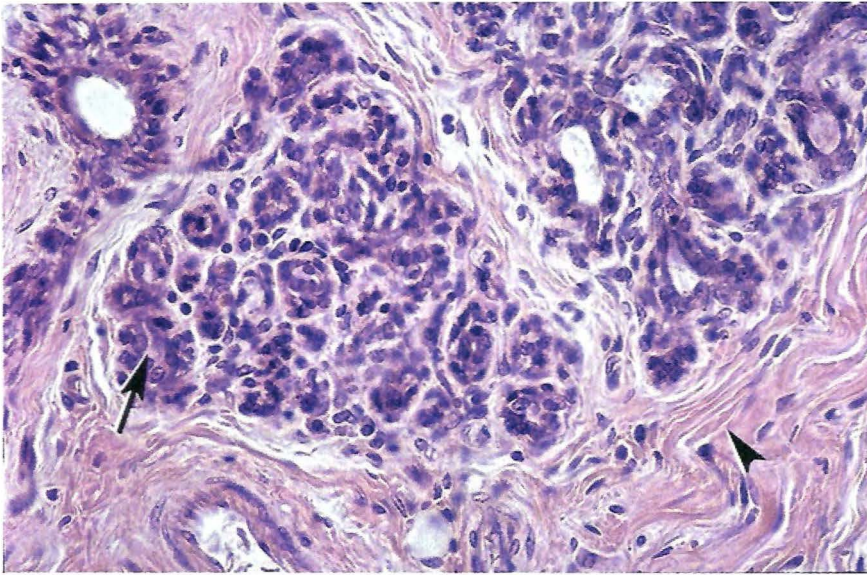

Copyright McGraw-Hill Companies. Used with permission.

Figure I-11-9. Breast tissue containing modified mammary gland tissue (arrow) surrounded by dense regular connective tissue (arrowhead)

The mammary glands enlarge significantly during pregnancy as a result of proliferation of alveoli at the ends of the terminal ducts. Alveoli are spherical collections of epithelial cells that become the active milk-secreting structures during lactation. The milk accumulates in the lumen of the alveoli and in the lactiferous ducts. Lymphocytes and plasma cells are located in the connective tissue surrounding the alveoli. The plasma cell population increases significantly at the end of pregnancy and is responsible for the secretion of IgA that confers passive immunity on the newborn.

Clinical Correlate

Breast cancer affects about 9% of women born in the United States. Most of the cancers (carcinomas) arise from epithelial cells of the lactiferous ducts.

Chapter Summary

- The female reproductive system is composed of ovaries, fallopian tubes, uterus, cervix, vagina, external genitalia, and mammary glands. The **ovaries** have 2 regions, the **cortex** and **medulla**. The former contain **follicles** and the latter vascular and neural elements. There are approximately 400,000 follicles at birth, of which approximately 450 reach maturity in the adult. The remaining follicles undergo atresia.
- Maturation involves the formation of the primary, secondary, and finally, the **Graafian follicle**. During ovulation, a rise in antral fluid causes the follicle to rupture. The ovum will degenerate in 24 hours unless fertilized by the spermatozoan. Following ovulation, the **follicle changes** in the following manner: **theca interna cells** become theca lutein cells and secrete **estrogen**; while follicular cells become **granulosa lutein cells**, producing **progesterone**. If the ovum is fertilized, the **corpus luteum** persists for 3 months, producing progesterone. Its survival is dependent upon **human chorionic gonadotropin** secreted by the developing embryo. Thereafter, the placenta produces progesterone, required to maintain pregnancy.
- The **fallopian tube** is divided into the infundibulum, ampulla, isthmus, and interstitial segment. Fallopian tubes are lined by a mucosa containing cilia that beat toward the uterus, except in the infundibulum, where they beat toward the fimbria. Fertilization occurs in the ampulla, which is also the most frequent site of ectopic pregnancies.
- The **uterus** has 3 coats in its wall:
 - The **endometrium** is a basal layer and superficial functional layer. The latter is shed during menstruation.
 - The **myometrium** is composed of smooth muscle.
 - The **perimetrium** consists of the peritoneal layer of the broad ligament.

The **menstrual cycle** results in cyclical endometrial changes. The first 3–5 days are characterized by menstrual flow. Thereafter, the **proliferative stage** commences. During this time, lasting 14 days, the endometrium regrows. This phase is estrogen-dependent. During the **secretory phase**, the endometrium continues to hypertrophy, and there is increased vascularity. This phase is progesterone-dependent. The **premenstrual phase** is marked by constriction of spiral arteries leading to breakdown of the functional layer. Failure of fertilization leads to a drop in progesterone and estrogen levels, and degeneration of the corpus luteum about 2 weeks after ovulation.

- The **placenta** permits exchange of nutrients and removal of waste products between maternal and fetal circulations. The fetal component consists of the **chorionic plate** and **villi**. The maternal component is **decidua basalis**. Maternal blood is separated from fetal blood by the cytotrophoblast and syncytiotrophoblast.
- The **vagina** contains no glands. It is lined by stratified, squamous epithelium, rich in glycogen. During the **estrogenic phase**, its pH is acidic. During the **postestrogenic phase**, the pH is alkaline and vaginal infections could occur.

GENERAL FEATURES

The integument consists of the skin (epidermis and dermis) and associated appendages (sweat glands, sebaceous glands, hairs, and nails). It is considered to be the largest organ in the body. The integument constitutes approximately 16% of total body weight. The integument functions to protect the body from injury, desiccation, and infection. It also participates in sensory reception, excretion, thermoregulation, and maintenance of water balance.

EPIDERMIS

The epidermis is the outermost layer of the integument (Figure I-12-1). It is a stratified squamous epithelial layer of ectodermal origin. It is devoid of blood vessels and consists of 4 or 5 layers, from deep to superficial.

Layers

The layers of the epidermis are:

- **Stratum basale** (stratum germinativum) is a proliferative basal layer of columnar-like cells that contain the fibrous protein keratin.
- **Stratum spinosum** is a multilaminar layer of cuboidal-like cells that are bound together by means of numerous desmosomal junctions.
- **Stratum granulosum** consists of flat polygonal cells filled with basophilic keratohyalin granules. Viewed at the electron microscopic level, these cells also contain numerous membrane-coating granules.
- **Stratum lucidum** is the transitional zone of flat eosinophilic or pale-staining anucleated cells found only in regions with a thick stratum corneum.
- **Stratum corneum** is the superficial stratum consisting of several layers of flat, anucleated, and cornified (keratinized) cells.

Cell Types

The epidermis contains several cell types:

- **Keratinocytes** are the most numerous and are responsible for the production of the family of keratin proteins that provide the barrier function of the epidermis.
- **Melanocytes** are derivatives of neural crest ectoderm. They are found in the dermis and are also scattered among the keratinocytes in the basal layers of the epidermis. These cells produce the pigment melanin in the form of melanosomes that are transferred to keratinocytes.

Clinical Correlate

Pemphigus is an autoimmune blistering disorder caused by disruption of desmosomes linking keratinocytes.

Psoriasis results from an increase in the number of proliferating cells in stratum basale plus stratum spinosum. In addition, there is an increase in the rate of cell turnover. This results in greater epidermal thickness and continuous turnover of the epidermis.

Clinical Correlate

Albinism occurs when melanocytes are unable to synthesize melanin (either by absence of tyrosinase activity or inability of cells to take up tyrosine).

Vitiligo is a disorder in which melanocytes are destroyed. It is thought to occur secondary to autoimmune dysfunction, leading to depigmentation.

Clinical Correlate

Bullous pemphigoid is an autoimmune blistering disorder of the dermis–epidermis junction. Immunofluorescence studies demonstrate the presence of IgG that is directed against an antigen in the lamina lucida.

- **Langerhans cells** are members of the immune system and function as antigen-presenting cells.
- **Merkel cells** are found in the basal epidermis and appear to function in concert with the nerve fibers that are closely associated with them. At the electron microscopic level, their cytoplasm contains numerous membrane-bound granules that resemble those of catecholamine-producing cells.

DERMIS

The dermis is a connective tissue layer of mesodermal origin below the epidermis and its basement membrane.

Dermis–Epidermal Junction

The dermis–epidermal junction is characterized by numerous papillary interdigitations of the dermal connective tissue and epidermal epithelium, especially in thick skin. This increases the surface area of attachment and brings blood vessels in closer proximity to the epidermal cells.

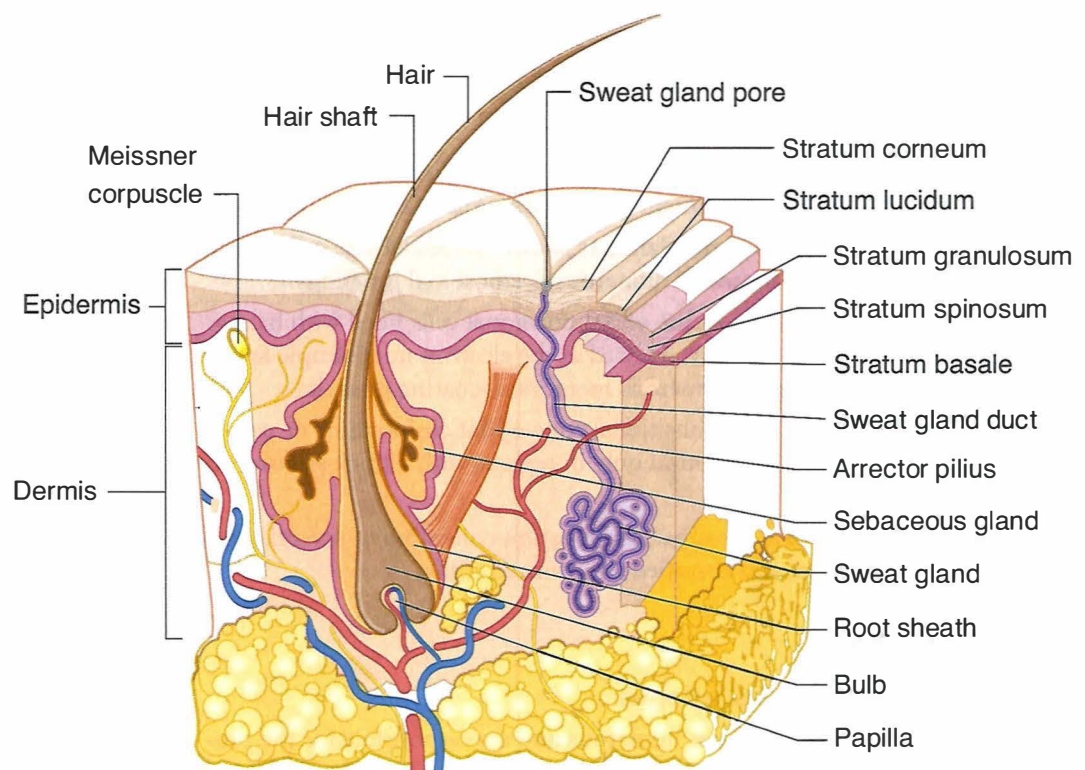

Figure I-12-1. Skin

HYPODERMIS

The hypodermis is a layer of loose vascular connective tissue infiltrated with adipocytes, and it corresponds to the superficial fascia of gross anatomy. The hypodermis fastens the skin to underlying muscles and other structures.

SWEAT GLANDS

Sweat glands are epidermal derivatives. Two types are compared in Table I-12-1.

Table I-12-1. Features of Eccrine and Apocrine Sweat Glands

	Eccrine	Apocrine
Size	0.4 mm diameter	3–5 mm diameter
Location	Essentially everywhere, with some exceptions (e.g., glans penis)	Axillary, areolar, and anal region
Site of opening	Skin surface	Hair follicles
Discharge	Watery, little protein, mainly H ₂ O, NaCl, urea, NH ₃ , and uric acid	Viscous, odor-producing
Innervation	Cholinergic	Adrenergic

SEBACEOUS GLANDS

Sebaceous glands are simple, branched holocrine acinar glands. They usually discharge their secretions onto the hair shaft within hair follicles. They are found in the dermis throughout the skin, except on the palms and soles. Sebaceous glands lubricate hairs and cornified layers of the skin to minimize desiccation.

HAIR

Hairs are long, filamentous projections consisting of keratinized epidermal cells. They develop from epidermal invaginations called hair follicles. Bundles of smooth-muscle cells, called arrector pili muscles, are attached to the hair follicle at one end and to the papillary dermis at the other. Contraction of these muscles raises the hairs and dimples the epidermis (“goose flesh”). The follicles and associated sebaceous glands are known as pilosebaceous units.

NAILS

Nails, like hair, are a modified stratum corneum of the epidermis. They contain hard keratin that forms in a manner similar to the formation of hair. Cells continually proliferate and keratinize from the stratum basale of the nail matrix.

Chapter Summary

- The **integument** consists of the skin (epidermis and dermis) and associated appendages (sweat and sebaceous glands, hairs, and nails). It is the largest organ in the body. The **epidermis** is devoid of blood vessels and contains a stratified squamous epithelium derived primarily from **ectoderm**. It is composed of 5 layers in thick skin: **stratum basale**, which is a proliferative layer of columnar/cuboidal cells, showing mitotic activity; **stratum spinosum**, which is a multilaminar layer of cuboidal/polygonal cells; **stratum granulosum**, which has more flattened polygonal cells containing basophilic granules; **stratum lucidum**, which is a thin, eosinophilic layer of squamous cells; and **stratum corneum**, which is a thick layer containing anucleate keratinized cells. All 5 layers contain various amounts of keratin.
- The **epidermis** contains 4 cell types:
 - **Keratinocytes**, which produce keratin
 - **Melanocytes** derived from neural crest cells that produce melanin
 - **Langerhans cells**, which are antigen-presenting cells
 - **Merkel cells**, associated with nerve fibers.

The **dermis** is a connective tissue layer mainly of **mesodermal origin**. Other layers are the dermis–epidermal junction and hypodermis. The latter contains adipocytes.

- **Sweat glands** may be eccrine or apocrine. These are compared in Table I-12-1.
- **Sebaceous glands** are branched holocrine acinar glands that discharge their secretions onto hair shafts within hair follicles. They are absent in the palms and soles.
- **Hair** is comprised of keratinized epidermal cells. Hair follicles and the associated sebaceous glands are known as pilosebaceous units.
- **Nails** are modified stratum corneum of the epidermis and contain hard keratin. Cells continually proliferate and keratinize from the stratum basale of the nail matrix.

SECTION



Early Embryology

Gonad Development

1

INDIFFERENT GONAD

Although sex is determined at fertilization, the gonads initially go through an **indifferent stage** between weeks 4 and 7 when there are no specific ovarian or testicular characteristics.

The indifferent gonads develop in a longitudinal elevation or ridge of **intermediate mesoderm** called the **urogenital ridge**.

Primordial Germ Cells

Primordial germ cells arise from the lining cells in the **wall of the yolk sac**.

At week 4, primordial germ cells migrate into the indifferent gonad.

Components of the Indifferent Gonad

- **Primordial germ cells** migrate into the gonad from the yolk sac and provide a critical inductive influence on gonad development.
- **Primary sex cords** are fingerlike extensions of the surface epithelium that grow into the gonad that are populated by the migrating primordial germ cells.
- **Mesonephric (Wolffian)** and the **paramesonephric (Mullerian)** ducts of the indifferent gonad contribute to the male and female genital tracts, respectively.

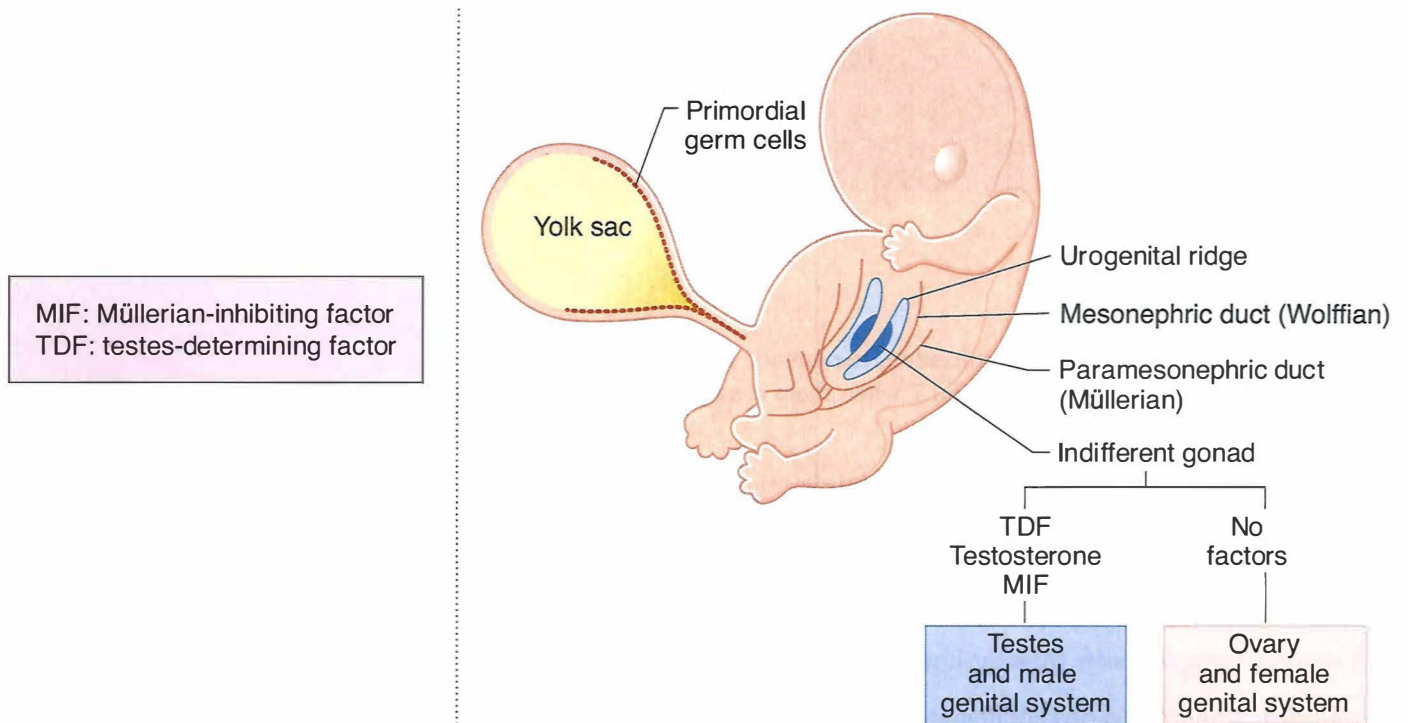

Figure II-1-1. Development of Testes and Ovary

TESTES AND OVARY

The indifferent gonad will develop into either the testes or ovary (Figure II-1-1).

Testes

Development of the testes and male reproductive system is directed by:

- The **Sry gene** on the short arm of the **Y chromosome**, which encodes for **testes-determining factor (TDF)**
- **Testosterone**, which is secreted by the **Leydig cells**
- **Müllerian-inhibiting factor (MIF)**, which is secreted by the **Sertoli cells**
- **Dihydrotestosterone (DHT)**: external genitalia

Ovary

Development of the female reproductive system requires estrogen.

MEIOSIS

Meiosis occurs within the testes and ovary. This is a specialized process of cell division that produces the male gamete (**spermatogenesis**) and female gamete (**oogenesis**). There are notable differences between spermatogenesis and oogenesis, discussed below.

Meiosis consists of 2 cell divisions, meiosis I and meiosis II (Figure II-1-2).

Meiosis I

In meiosis I, the following events occur:

- **Synapsis**—the pairing of 46 homologous chromosomes
- **Crossing over**—the exchange of segments of DNA
- **Disjunction**—the separation of 46 homologous chromosomes **without** centromere-splitting

Meiosis II

In meiosis II:

- Synapsis does not occur.
- Crossing over does not occur.
- Disjunction occurs **with** centromere-splitting.

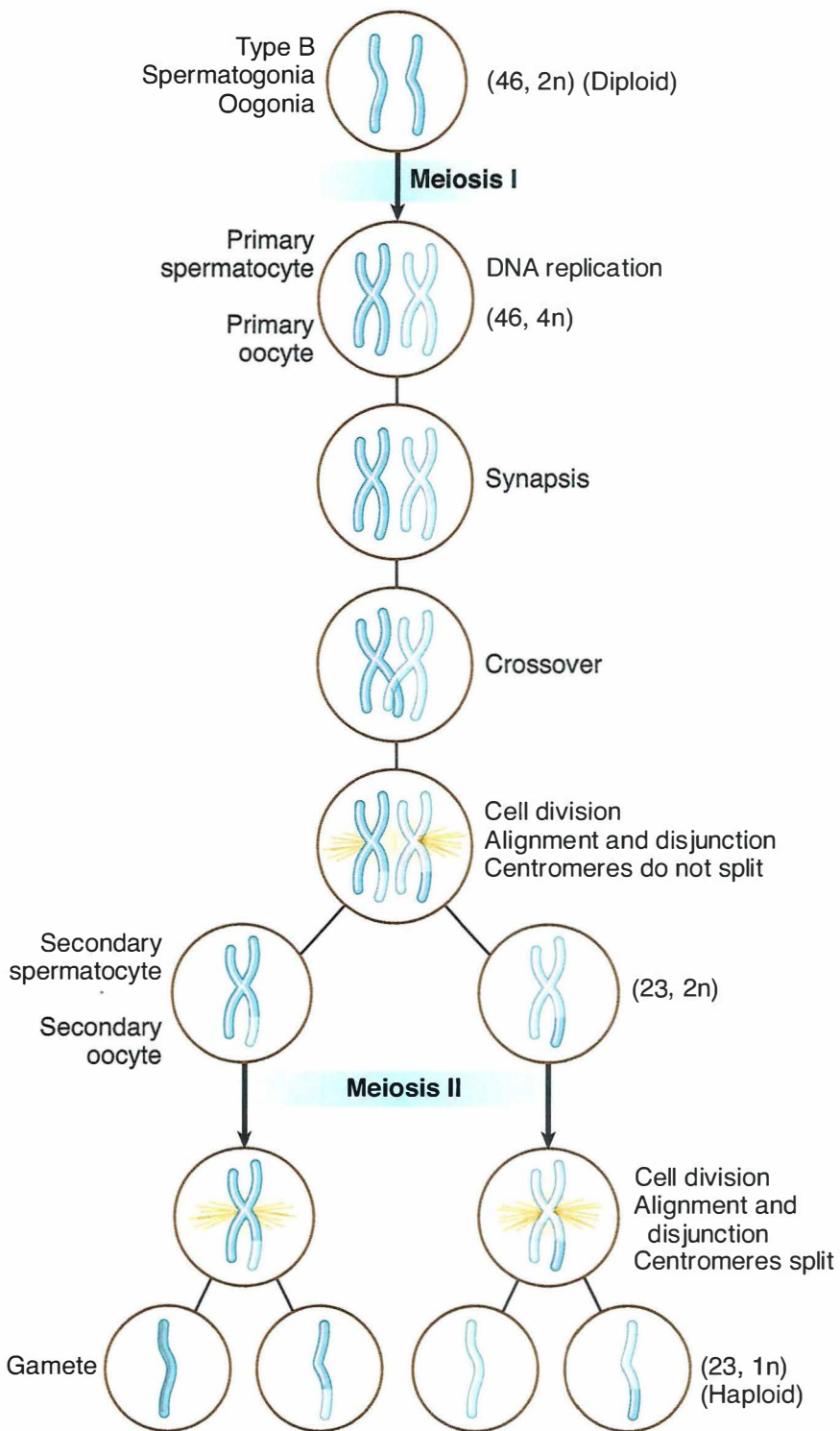

Figure II-1-2. Meiosis

SPERMATOGENESIS

- Primordial germ cells arrive in the indifferent gonad at week 4 and remain **dormant until puberty**.
- When a boy reaches puberty, primordial germ cells differentiate into **type A spermatogonia**, which serve as stem cells throughout adult life.
- Some type A spermatogonia differentiate into **type B spermatogonia**.
- Type B spermatogonia enter meiosis I to form **primary spermatocytes**.
- Primary spermatocytes form 2 **secondary spermatocytes**.
- Secondary spermatocytes enter meiosis II to form 2 **spermatids**.
- Spermatids undergo **spermiogenesis**, which is a series of morphological changes resulting in the mature **spermatozoa**.

OOGENESIS

- Primordial germ cells arrive in the indifferent gonad at week 4 and differentiate into oogonia.
- Oogonia enter meiosis I to form **primary oocytes**. All primary oocytes are formed by **month 5 of fetal life** and are **arrested the first time in prophase (diplotene) of meiosis I** and remain arrested until puberty.
- Primary oocyte arrested in meiosis I are present at birth.
- When a girl reaches puberty, during each monthly cycle a primary oocyte becomes unarrested and completes meiosis I to form a secondary oocyte and polar body.
- The secondary oocyte becomes **arrested the second time in metaphase of meiosis II** and is ovulated.
- At fertilization within the uterine tube, the secondary oocyte completes meiosis II to form a **mature oocyte** and **polar body**.

Chapter Summary

- The indifferent gonad begins development in a column of intermediate mesoderm called the urogenital ridge during week 4. Primordial germ cells arise in the wall of the yolk sac and migrate to the indifferent gonad.
 - In the male, a testis develops from the indifferent gonad due to the presence of testis-determining factor (TDF), which is produced on the short arm of the Y chromosome. Testosterone secreted by the Leydig cells and Müllerian-inhibiting factor (MIF) secreted by the Sertoli cells also contribute to the development of the genital system.
 - In the female, an ovary develops in the absence of any factors.
- Meiosis is a specialized type of cell division that produces the male and female gametes during spermatogenesis and oogenesis, respectively. Meiosis consists of 2 cell divisions: meiosis I and meiosis II.
 - In meiosis I, the events include synapsis, exchange of DNA, and disjunction, resulting in a reduction from 46 to 23 chromosomes.
 - In meiosis II, there is a reduction of DNA from $2n$ to $1n$.
- Oogenesis begins in the female during the early weeks of development, and by month 5 of fetal life all of the primary oocytes are formed and become arrested in prophase of meiosis I until puberty. After puberty, during each monthly menstrual cycle, a secondary oocyte develops in the Graafian follicle and is then arrested a second time in metaphase of meiosis II, which is then ovulated. Meiosis II is completed only if there is fertilization.
- In the male, spermatogenesis begins after puberty in the seminiferous tubules and moves through meiosis I and II without any arrested phases to produce spermatids. Spermatids undergo spermiogenesis to develop into the adult spermatozoa.

Week 1: Beginning of Development

2

BEGINNING OF DEVELOPMENT

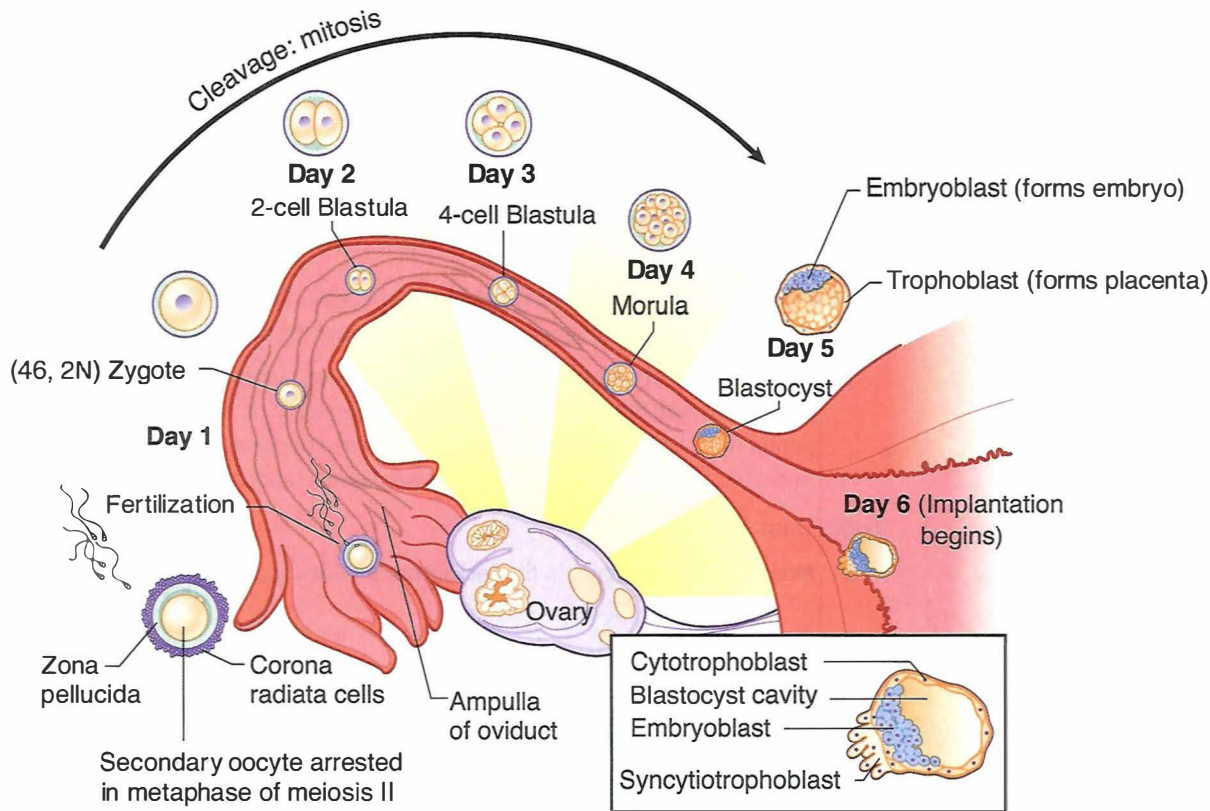

Figure II-2-1. Week 1

Fertilization occurs in the **ampulla of the uterine tube** when the male and female pronuclei fuse to form a **zygote**. At fertilization, the secondary oocyte rapidly completes meiosis II.

Prior to fertilization, spermatozoa undergo 2 changes in the female genital tract:

1. **Capacitation:** Occurs over about 7 hours in the female reproductive tract and consists of the removal of several proteins from the plasma membrane of the acrosome of the spermatozoa.
2. **Acrosome Reaction:** Release of hydrolytic enzymes from the acrosome used by the sperm to penetrate the zona pellucida. This results in a **cortical reaction** that prevents other spermatozoa penetrating the zona pellucida thus preventing polyspermy.

During the first 4 to 5 days of the first week, the zygote undergoes rapid mitotic division (**cleavage**) in the oviduct to form a **blastula**, consisting of increasingly smaller **blastomeres**. This becomes the **morula** (32-cell stage).

A **blastocyst** forms as fluid develops in the morula. The blastocyst consists of an inner cell mass known as the **embryoblast**, and the outer cell mass known as the **trophoblast**, which becomes the placenta.

At the end of the first week, the trophoblast differentiates into the **cytotrophoblast** and **syncytiotrophoblast** and then implantation begins (see below).

Clinical Correlate

Ectopic Pregnancy

Tubal

- The **most common form** of ectopic pregnancy; usually occurs when the blastocyst **implants within the ampulla** of the uterine tube because of delayed transport
- **Risk factors:** endometriosis, pelvic inflammatory disease (PID), tubular pelvic surgery, or exposure to diethylstilbestrol (DES)
- **Clinical signs:** abnormal or brisk uterine bleeding, sudden onset of abdominal pain that may be confused with appendicitis, missed menstrual period (e.g., LMP 60 days ago), positive human chorionic gonadotropin (hCG) test, culdocentesis showing intraperitoneal blood, positive sonogram

Abdominal

- Most commonly occurs in the **rectouterine pouch** (pouch of Douglas)

Implantation

The **zona pellucida** must degenerate for implantation to occur.

The blastocyst usually implants within the **posterior wall of the uterus**.

The embryonic pole of blastocyst implants first.

The blastocyst implants within the **functional layer** of the endometrium during the **progestational phase** of the menstrual cycle.

Chapter Summary

- Fertilization occurs in the ampulla of the uterine tube with the fusion of the male and female pronuclei to form a zygote. During the first 4–5 days of the first week, the zygote undergoes rapid mitotic division (cleavage) in the oviduct to form a morula before entering the cavity of the uterus.
- A blastocyst forms as fluid develops in the morula, resulting in a blastocyst that consists of an inner cell mass known as the embryoblast (becomes the embryo) and the outer cell mass known as the trophoblast (becomes the placenta). At the end of the first week, the trophoblast differentiates into the cytotrophoblast and syncytiotrophoblast and then implantation begins.

Week 2: Formation of the Bilaminar Embryo

3

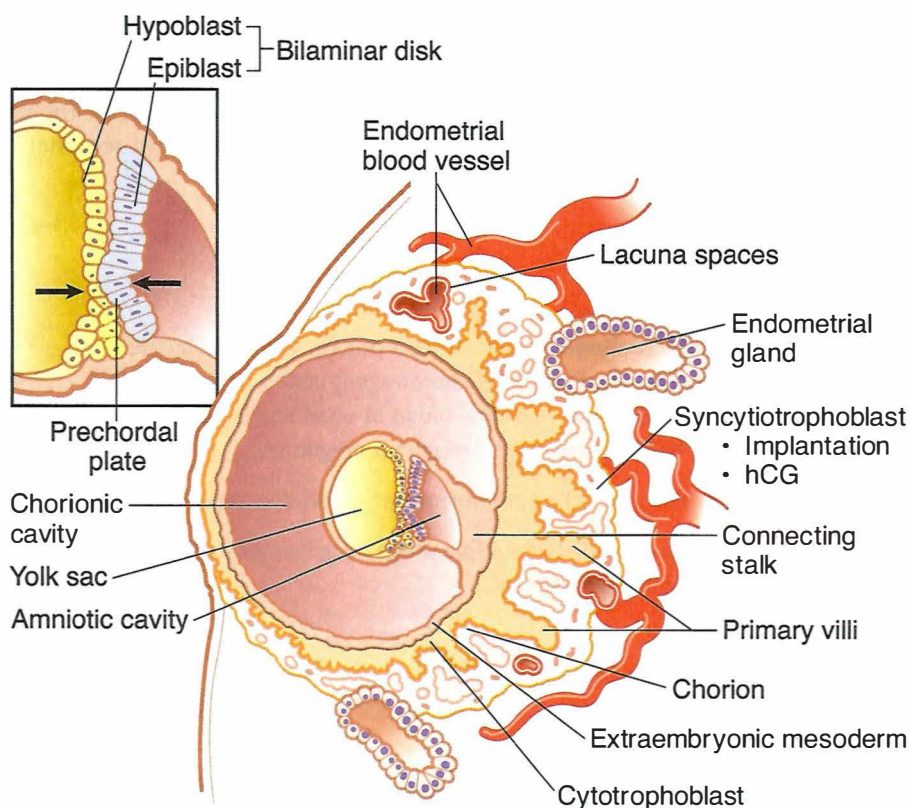

Figure II-3-1. Week 2

- The embryoblast differentiates into the **epiblast** and **hypoblast**, forming a **bilaminar embryonic disk**.
- The epiblast forms the **amniotic cavity** and hypoblast cells migrate to form the **primary yolk sac**.
- The **prechordal plate**, formed from fusion of epiblast and hypoblast cells, is the site of the future **mouth**.

Extraembryonic mesoderm is derived from the epiblast. **Extraembryonic somatic mesoderm** lines the cytotrophoblast, forms the connecting stalk, and covers the amnion. **Extraembryonic visceral mesoderm** covers the yolk sac.

The connecting stalk suspends the conceptus within the chorionic cavity. The wall of the chorionic cavity is called the **chorion**, consisting of extraembryonic somatic mesoderm, the cytotrophoblast, and the syncytiotrophoblast.

The **syncytiotrophoblast** continues its growth into the endometrium to make contact with endometrial blood vessels and glands. **No mitosis occurs in the syncytiotrophoblast.** The cytotrophoblast is mitotically active.

Hematopoiesis occurs initially in the mesoderm surrounding the yolk sac (up to 6 weeks) and later in the fetal liver, spleen, thymus (6 weeks to third semester), and bone marrow.

Clinical Correlate

Human chorionic gonadotropin (hCG) is a glycoprotein produced by the syncytiotrophoblast. It stimulates progesterone production by the corpus luteum. hCG can be assayed in maternal blood or urine and is the basis for early pregnancy testing. hCG is detectable throughout pregnancy.

- **Low hCG** levels may predict a spontaneous abortion or ectopic pregnancy.
- **High hCG** levels may predict a multiple pregnancy, hydatidiform mole, or gestational trophoblastic disease.

Chapter Summary

- In the second week, implantation is completed with the rapid growth and erosion of the syncytiotrophoblast into the endometrium of the uterus where early utero-placental circulation is established. The inner cell mass of the first week differentiates into the epiblast and hypoblast cells and forms a bilaminar embryonic disk. An amniotic cavity develops from the epiblast and the primary yolk sac replaces the blastocyst cavity.
- The extraembryonic mesoderm and chorion are formed in the second week.

Embryonic Period (Weeks 3–8)

4

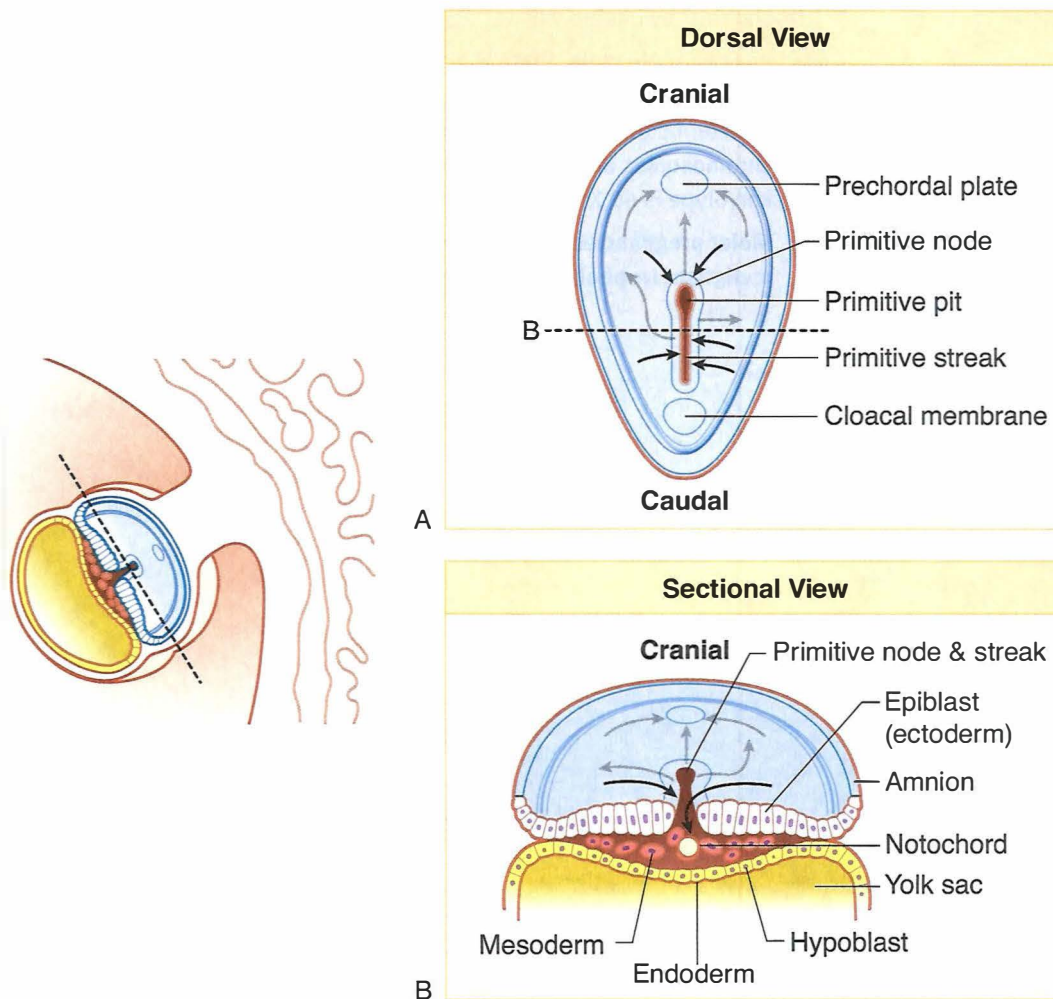

Figure II-4-1. Week 3

- **Gastrulation**—process that produces the 3 primary germ layers: **ectoderm**, **mesoderm**, and **endoderm**; begins with the formation of the **primitive streak** within the epiblast
- Ectoderm forms **neuroectoderm** and **neural crest cells**.
- Mesoderm forms **paraxial mesoderm** (35 pairs of somites), **intermediate mesoderm**, and **lateral mesoderm**.
- All major organ systems begin to develop during the **embryonic period** (weeks 3–8). By the end of this period, the embryo begins to look human.
- **Third week**: Gastrulation and early development of nervous and cardiovascular systems; corresponds to first missed period.

Clinical Correlate

Sacroccygeal teratoma: a tumor that arises from remnants of the primitive streak; often contains various types of tissue (bone, nerve, hair, etc)

Chordoma: a tumor that arises from remnants of the notochord, found either intracranially or in the sacral region

Hydatidiform mole: results from the partial or complete replacement of the trophoblast by dilated villi

- In a **complete mole**, there is no embryo; a haploid sperm fertilizes a blighted ovum and reduplicates so that the karyotype is 46,XX, with all chromosomes of paternal origin. In a **partial mole**, there is a haploid set of maternal chromosomes and usually 2 sets of paternal chromosomes so that the typical karyotype is 69,XXY.
- **Molar pregnancies have high levels of hCG, and 20% develop into a malignant trophoblastic disease, including choriocarcinoma.**

Table II-4-1. Germ Layer Derivatives

Ectoderm	Mesoderm	Endoderm
Surface ectoderm Epidermis Hair Nails Inner ear, external ear Enamel of teeth Lens of eye Anterior pituitary (Rathke's pouch) Parotid gland Anal canal below pectinate line	Muscle Smooth Cardiac Skeletal Connective tissue All serous membranes Bone and cartilage Blood, lymph, cardiovascular organs Adrenal cortex Gonads and internal reproductive organs Spleen Kidney and ureter Dura mater	Forms epithelial lining of: GI track: foregut, midgut, and hindgut Lower respiratory system: larynx, trachea, bronchi, and lung Genitourinary system: urinary bladder, urethra, and lower vagina Pharyngeal pouches: <ul style="list-style-type: none"> • Auditory tube and middle ear • Palatine tonsils • Parathyroid glands • Thymus
Neuroectoderm Neural tube Central nervous system Retina and optic nerve Pineal gland Neurohypophysis Astrocytes Oligodendrocytes	Notochord Nucleus pulposus	Forms parenchyma of: <ul style="list-style-type: none"> • Liver • Pancreas • Submandibular and sublingual glands • Follicles of thyroid gland
Neural crest ectoderm Adrenal medulla Ganglia Sensory—Pseudounipolar Neurons Autonomic—Postganglionic Neurons Pigment cells Schwann cells Meninges Pia and arachnoid mater Pharyngeal arch cartilage Odontoblasts Parafollicular (C) cells Aorticopulmonary septum Endocardial cushions		

Yolk sac derivatives:

- Primordial germ cells
- Early blood cells and blood vessels

Chapter Summary

- The critical events of the third week are gastrulation and early development of the nervous and cardiovascular systems. Gastrulation is the process which establishes 3 primary germ layers that derive from epiblast: ectoderm, mesoderm, and endoderm. Gastrulation begins with the development of the primitive streak and node. The adult derivatives of ectoderm, mesoderm, and endoderm are given in Table II-4-1.

SECTION



Gross Anatomy

Back and Autonomic Nervous System

1

VERTEBRAL COLUMN

Embryology

During week 4, **sclerotome** cells of the somites (mesoderm) migrate medially to surround the spinal cord and notochord. After proliferation of the caudal portion of the sclerotomes, the vertebrae are formed, each consisting of the caudal part of one sclerotome and the cephalic part of the next.

Vertebrae

The vertebral column is the central component of the axial skeleton which functions in muscle attachments, movements, and articulations of the head and trunk.

- The vertebrae provide a flexible support system that transfers the weight of the body to the lower limbs and also provides protection for the spinal cord.
- The vertebral column (Figure III-1-1) is composed of 32–33 vertebrae (7 cervical, 12 thoracic, 5 lumbar, and the fused 5 sacral, and 3–4 coccygeal), intervertebral disks, synovial articulations (zygapophyseal joints) and ligaments.

~33 vertebrae
31 spinal nerves

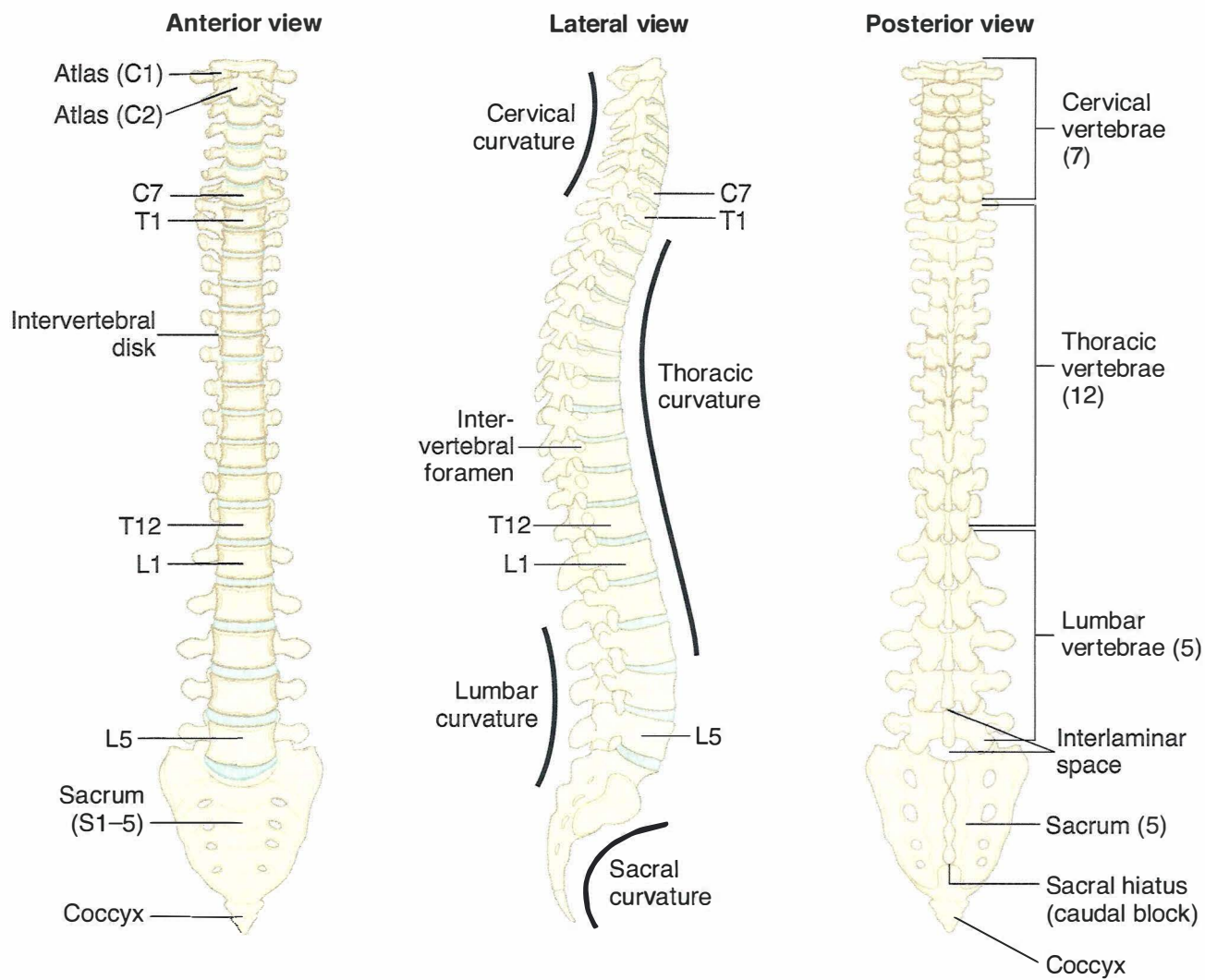

Figure III-1-1. Vertebral Column

A **typical vertebra** (Figure III-1-2) consists of an anterior **body** and a posterior **vertebral arch** consisting of 2 **pedicles** and 2 **laminae**. The vertebral arch encloses the **vertebral (foramen) canal** that houses the spinal cord. **Vertebral notches** of adjacent pedicles form **intervertebral foramina** that provide for the exit of the spinal nerves. The dorsal projecting **spines** and the lateral projecting **transverse processes** provide attachment sites for muscles and ligaments.

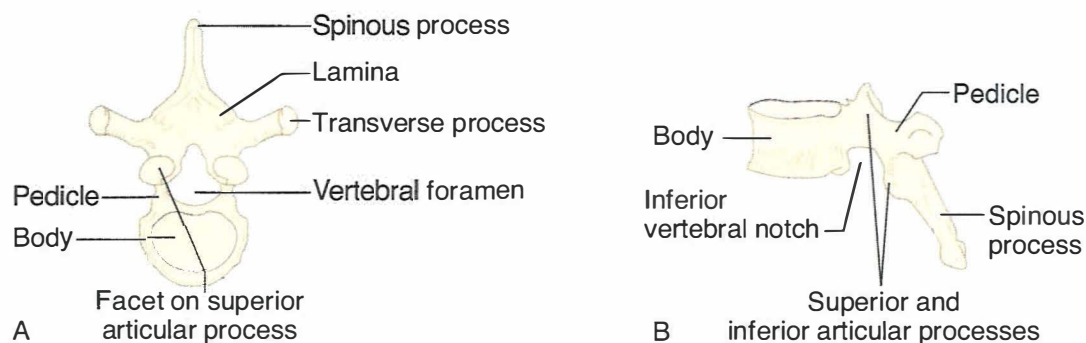

Figure III-1-2. Typical Vertebra

Intervertebral Disks

The **intervertebral disks** (Figure III-1-3) contribute to about 25% of the length of the vertebral column. They form the cartilaginous joints between the vertebral bodies and provide limited movements between the individual vertebrae.

- Each intervertebral disk is numbered by the vertebral body **above** the disk.
- Each intervertebral disk is composed of the following:
 - **Anulus fibrosus** consists of the outer concentric rings of fibrocartilage and fibrous connective tissue. The annuli connect the adjacent bodies and provide limited movement between the individual vertebrae.
 - **Nucleus pulposus** is an inner soft, elastic, compressible material that functions as a shock absorber for external forces placed on the vertebral column. The nucleus pulposus is the postnatal remnant of the **notochord**.

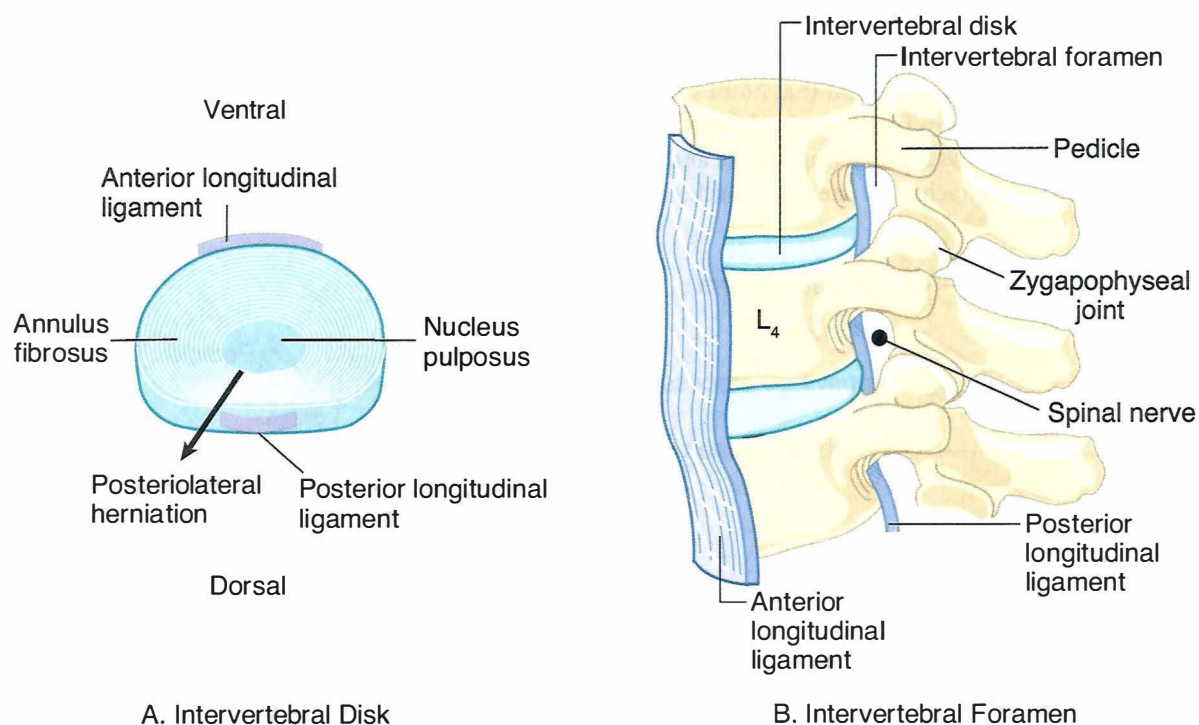

Figure III-1-3. Intervertebral Disks

Clinical Correlate

The herniation of a nucleus pulposus is most commonly in a **posterolateral** direction due to the strength and position of the posterior longitudinal ligament (Figure III-1-3-A).

Ligaments of the Vertebral Column

The vertebral bodies are strongly supported by 2 longitudinal ligaments (Figure III-1-3). Both ligaments are firmly attached to the intervertebral disks and to the bodies of the vertebrae.

- **Anterior longitudinal ligament:** The anterior ligament forms a broad band of fibers that connects the anterior surfaces of the bodies of the vertebrae between the cervical and sacral regions. It prevents **hyperextension** of the vertebrae and is often involved in “whiplash” accidents.
- **Posterior longitudinal ligament:** The posterior ligament connects the posterior surfaces of the vertebral bodies and is located in the vertebral canal. The posterior ligament limits **flexion** of the vertebral column. This ligament causes the herniation of a disk to be positioned **posterolaterally**.

Herniated Disk

The **nucleus pulposus** may herniate through the **annulus fibrosus**. The herniated nucleus pulposus may compress the spinal nerve roots, resulting in pain along the involved spinal nerve (sciatica).

- Herniation usually occurs in the lower lumbar (L4/L5 or L5/S1) or lower cervical (C5/C6 or C6/C7) parts of the vertebral column.
- The herniated disk will usually compress the spinal nerve roots **one number below** (Figure III-1-4) the involved disk (e.g., the herniation of the L4 disk will compress the L5 roots, or herniation of the C7 disk will compress the C8 nerve roots).

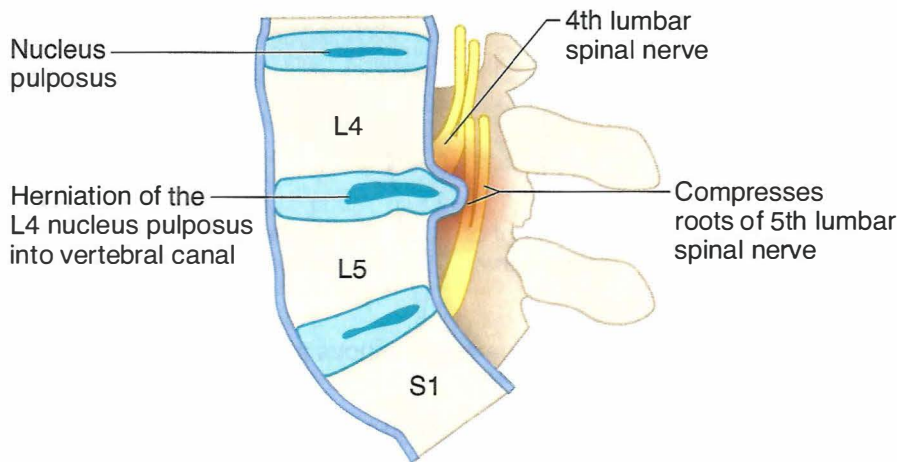

Figure III-1-4. Herniated Intervertebral Disk

Intervertebral Foramen

The intervertebral foramina (Figure III-1-3-B) are formed by successive intervertebral notches and provide for the passage of the **spinal nerve**. The boundaries of the foramina are:

- **Anterior:** Bodies of the vertebrae and **intervertebral disks**
- **Posterior:** Zygapophyseal joint and **articular processes**
- **Superior and inferior:** Pedicles of the vertebrae

SPINAL MENINGES

The spinal cord is protected and covered by 3 connective tissue layers within the vertebral canal: the pia mater, dura mater, and arachnoid (Figure III-1-5).

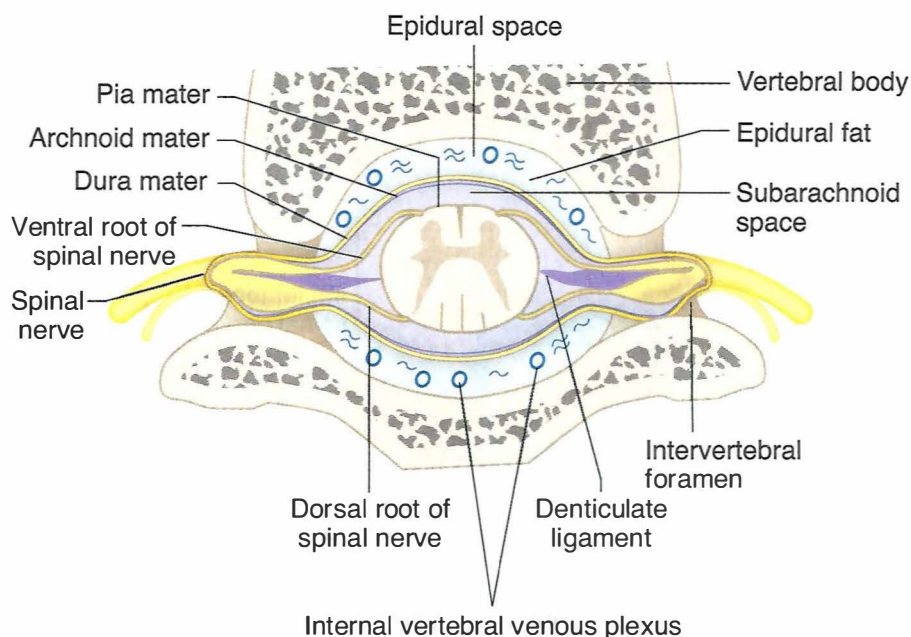

Figure III-1-5. Cross-Section of Vertebral Canal

Pia Mater

The **pia mater** is tightly attached to the surface of the spinal cord and provides a delicate covering of the cord.

- The spinal cord, with its covering of pia mater, terminates at the **L1 or L2 vertebral levels** in the adult.
- There are 2 specializations of the pia mater that are attached to the spinal cord:
 - The **denticulate ligaments** are bilateral thickenings of pia mater that run continuously on the lateral sides of the midpoint of the cord. They separate the ventral and dorsal roots of the spinal nerves and anchor to the dura mater.
 - The **filum terminale** is a continuation of the pia mater distal to the lower end of the spinal cord. The filum terminale is part of the **cauda equina** which is composed of ventral and dorsal roots of lumbar and sacral nerves that extend below the inferior limit of the spinal cord.

Dura Mater

The **dura mater** is a tough, cylindrical covering of connective tissue forming a **dural sac** which envelops the entire spinal cord and cauda equina.

- The dura mater and dural sac terminate inferiorly at the **second sacral vertebra level**.
- Superiorly, the dura mater continues through the foramen magnum and is continuous with the meningeal layer of the cranial dura.

Arachnoid

The **arachnoid** is a delicate membrane which completely lines the inner surface of the dura mater and dural sac. It continues inferiorly and terminates at the **second sacral vertebra**.

Two Spaces Related to the Meninges

The **epidural space** (Figure III-1-5) is located between the inner walls of the vertebral canal and the dura mater. It contains fat and the **internal vertebral venous plexus**. The venous plexus runs the entire length of the epidural space and continues superiorly through the foramen magnum to connect with dural venous sinuses in the cranial cavity.

The **subarachnoid space** (Figure III-1-5) is a pressurized space located between the arachnoid and pia mater layers. It contains **cerebrospinal fluid (CSF)**, which bathes the spinal cord and spinal nerve roots within the dural sac, and terminates at the **second sacral vertebral level**.

Clinical Correlate

The internal vertebral venous plexus is valveless and connects with veins of the pelvis, abdomen, and thorax. It provides a route of metastasis of cancer cells to the vertebral column and the cranial cavity.

Two Important Vertebral Levels

L1 or L2 vertebrae: inferior limit of the **spinal cord** in adult (**conus medullaris**)

S2 vertebra: inferior limit of the **dural sac** and the **subarachnoid space** (cerebrospinal fluid)

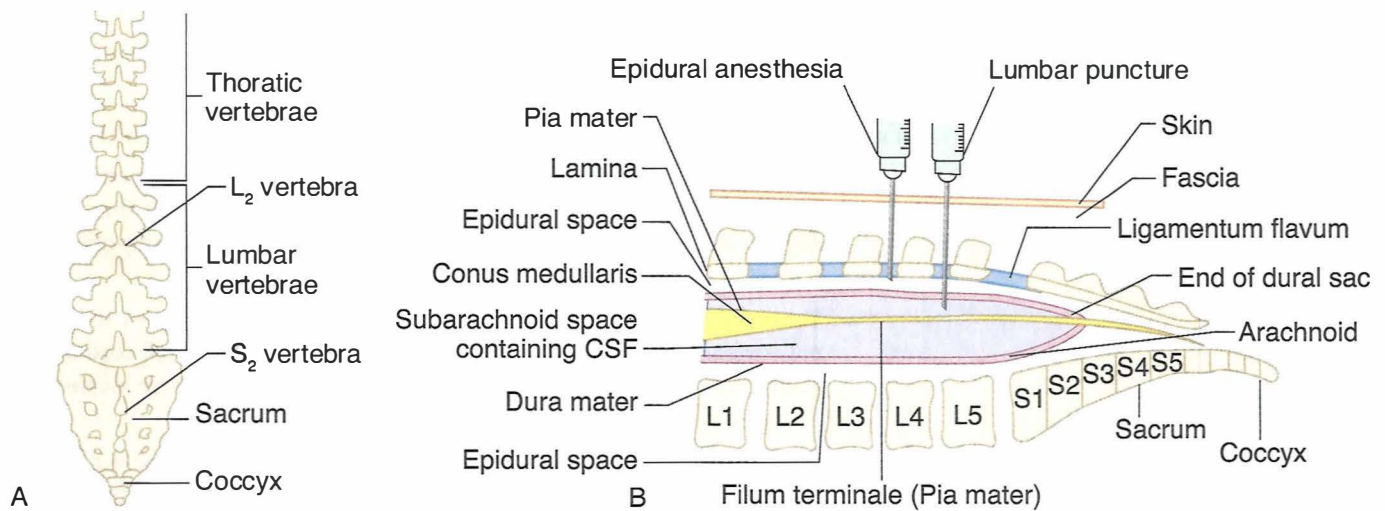

Figure III-1-6. Important Vertebral Levels

SPINAL NERVES

There are 31 pairs of **spinal nerves** (Figure III-1-7) attached to each of the segments of the spinal cord: 8 cervical, 12 thoracic, 5 lumbar, 5 sacral, and 1 coccygeal. The spinal nerves with the cranial nerves form part of the **peripheral nervous system**.

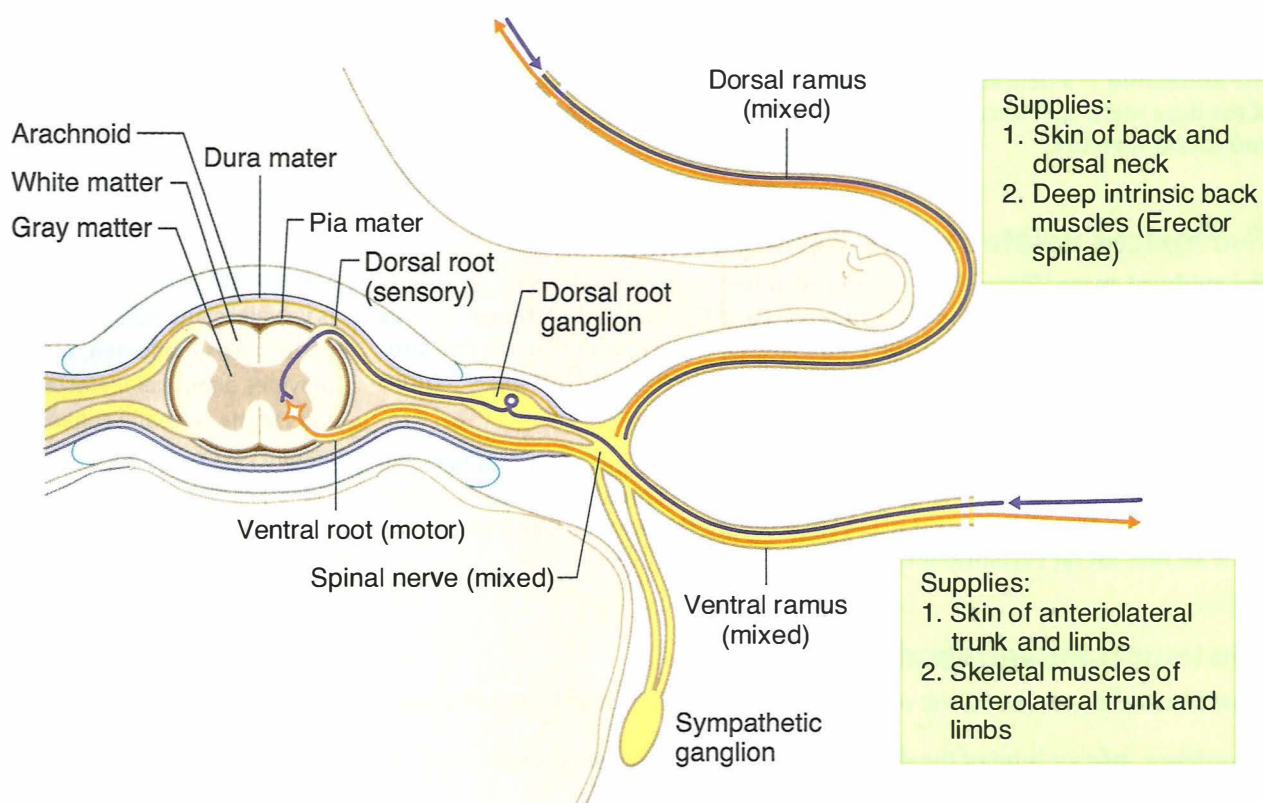

Figure III-1-7. Cross Section of Spinal Cord and Parts of Spinal Nerve

Each spinal nerve is formed by the following components (Figure III-1-7):

- **Dorsal root:** The dorsal root carries **sensory** fibers from the periphery into the dorsal aspect of the spinal cord. On each dorsal root there is a **dorsal root ganglion** (sensory) which contains the pseudounipolar cell bodies of the nerve fibers that are found in the dorsal root.
- **Ventral root:** The ventral root arises from the ventral aspect of the spinal cord and carries axons of **motor** neurons from the spinal cord to the periphery. The cell bodies of the axons in the ventral root are located in the ventral or lateral horns of the spinal cord gray matter.
- **Spinal nerve:** The spinal nerve is formed by the union of the ventral and dorsal roots. The spinal nerve exits the vertebral column by passing through the intervertebral foramen.
- **Dorsal rami:** The dorsal rami innervate the skin of the dorsal surface of the back, neck, zygapophyseal joints, and intrinsic skeletal muscles of the deep back.
- **Ventral rami:** The ventral rami innervate the skin of the anterolateral trunk and limbs, and the skeletal muscles of the anterolateral trunk and limbs (ventral rami form the brachial and lumbosacral plexuses).

Relationship of Exit of Spinal Nerves and Vertebral Levels

The spinal nerves exit the vertebral column by a specific relationship to the vertebrae as described.

1. The cervical nerves C1–C7 exit the intervertebral foramina **superior** to the pedicles of the same-numbered vertebrae.
2. The C8 nerve exits the intervertebral foramen **inferior** to the C7 pedicle. This is the transition point.
3. All nerves beginning with T1 and below will exit the intervertebral foramina **inferior** to the pedicle of the same-numbered vertebrae.

Lumbar Puncture

A **lumbar puncture** is used to inject anesthetic material in the epidural space or to withdraw CSF from the subarachnoid space.

- A spinal tap is typically performed at the **L4–L5 interspace**.
- A horizontal line drawn at the **top of the iliac crest** marks the level of the L4 vertebra.
- When a lumbar puncture is performed in the midline, the needle passes through the **interlaminar space** of the vertebral column found between the laminae of the lumbar vertebrae (Figure III-1-8).
- The interlaminar spaces are covered by the highly elastic **ligamentum flava**.

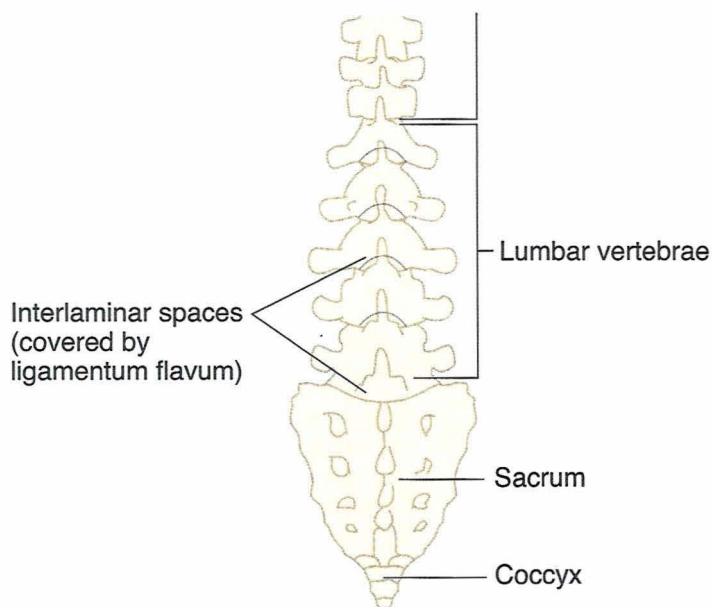

Figure III-1-8. Interlaminar Spaces

Clinical Correlate

During a lumbar puncture a needle is passed through the interlaminar space while the vertebral column is flexed. The needle passes through the following layers:

- Skin
- Superficial fascia
- Deep fascia
- Supraspinous ligament
- Interspinous ligament
- Interlaminar space
- Epidural space
- Dura
- Arachnoid
- Subarachnoid space

AUTONOMIC NERVOUS SYSTEM

The autonomic nervous system (ANS) is concerned with the motor innervation of smooth muscle, cardiac muscle, and glands of the body.

Anatomically and functionally, the ANS is composed of 2 motor divisions: (1) **sympathetic** and (2) **parasympathetic** (Figure III-1-9). In both divisions, 2 neurons form an autonomic pathway.

- **Preganglionic neurons** have their neuronal cell bodies in the **CNS** (formed by neuroectoderm); their axons exit in cranial and spinal nerves.
- **Postganglionic neurons** have cell bodies in **autonomic ganglia** in the **peripheral nervous system** (PNS) (formed by neural crest cells)

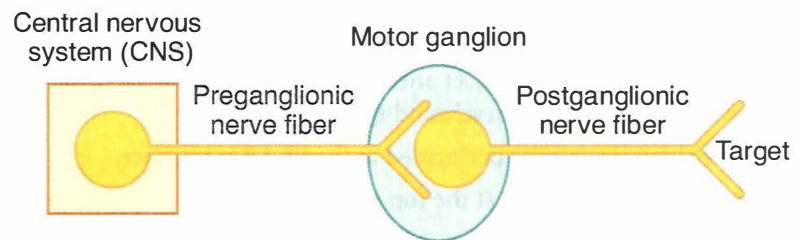

Figure III-1-9. Autonomic Nervous System

Sympathetic Nervous System

The **preganglionic cell bodies** of the sympathetic nervous system are found in the **lateral horn** gray matter of spinal cord segments **T1–L2** (14 segments).

The **postganglionic cell bodies** of the sympathetic system are found in one of 2 types of motor ganglia in the PNS:

- **Chain or paravertebral**
- **Collateral or prevertebral** (found only in abdomen or pelvis)

Table III-1-1. Sympathetic = Thoracolumbar Outflow

Origin (Preganglionic)	Site of Synapse (Postganglionic)	Innervation (Target)
Spinal cord levels T1–L2	Sympathetic chain ganglia (paravertebral ganglia)	Smooth muscle, cardiac muscle and glands of body wall and limbs (T1–L2), head (T1–2) and thoracic viscera (T1–5).
Thoracic splanchnic nerves T5–T12	Prevertebral ganglia (collateral) (e.g., celiac, aorticorenal, superior mesenteric ganglia)	Smooth muscle and glands of the foregut and midgut
Lumbar splanchnic nerves L1–L2	Prevertebral ganglia (collateral) (e.g., inferior mesenteric and pelvic ganglia)	Smooth muscle and glands of the pelvic viscera and hindgut

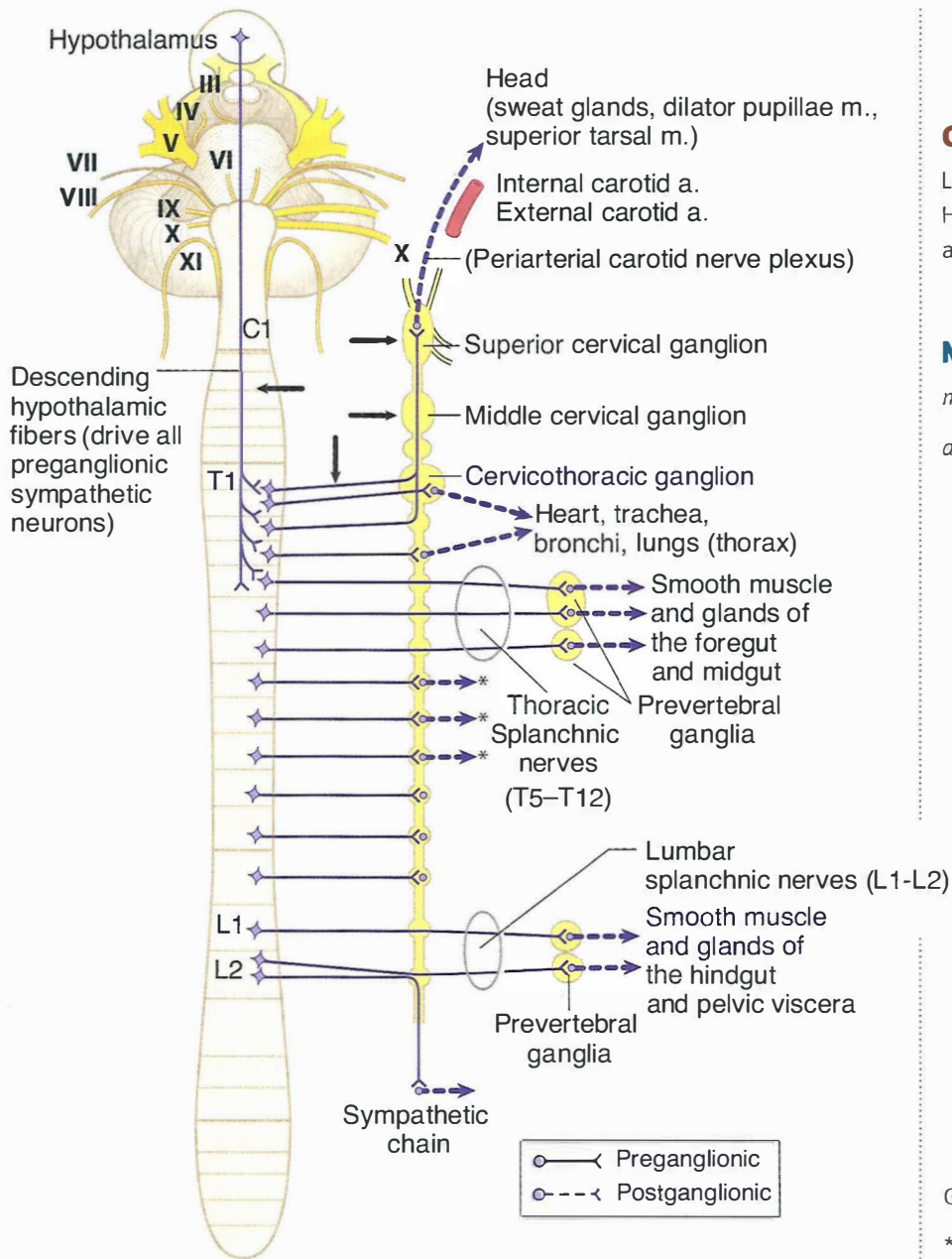

Figure III-1-10. Overview of Sympathetic Outflow

Clinical Correlate

Lesions at arrows result in ipsilateral Horner syndrome (ptosis, miosis, and anhydrosis).

Note

m = muscle

a = artery

Gray rami

*Rejoin branches of spinal nerve to body wall and limbs

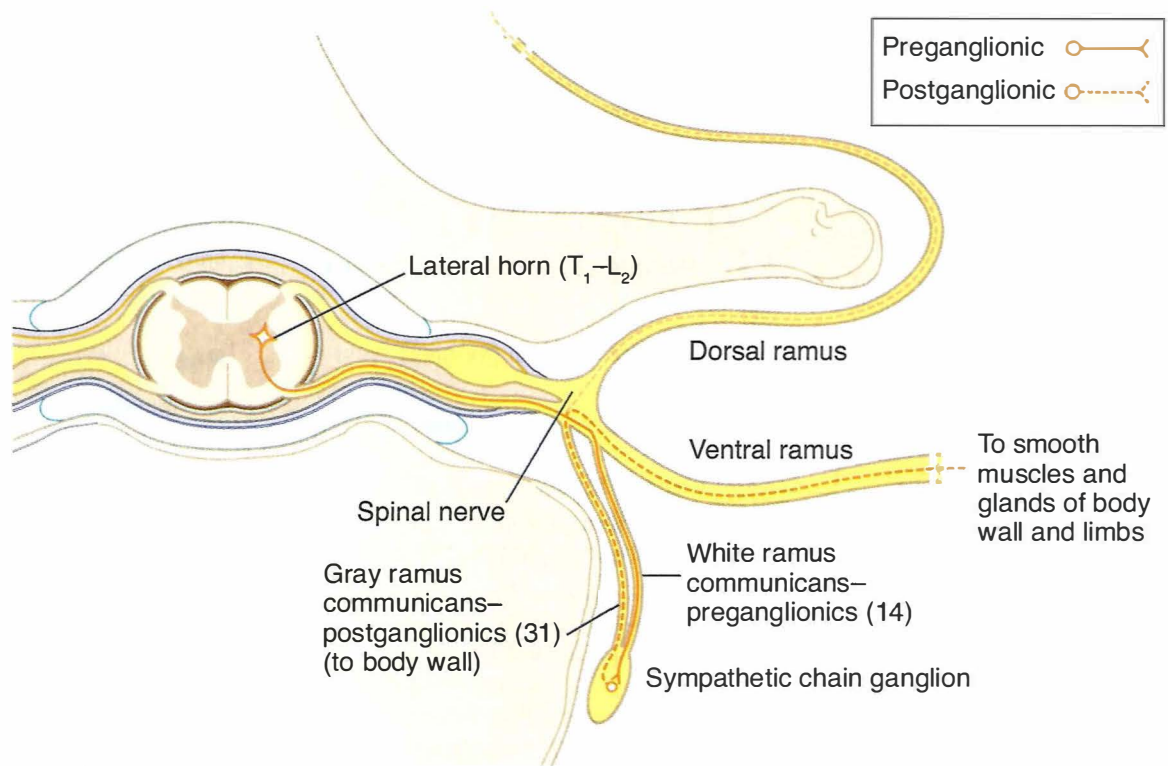

Figure III-1-11. Cross Section of Spinal Cord Showing Sympathetic Outflow

Note

White rami are preganglionic sympathetics that all enter the sympathetic trunk of ganglia. They may synapse with ganglion at point of entry or go up or down and synapse above or below point of entry. If a white ramus does not synapse, it passes through ganglion and becomes a root of a thoracic or lumbar splanchnic nerve.

Parasympathetic Nervous System

The **preganglionic cell bodies** of the parasympathetic nervous system are found in the CNS in one of 2 places:

- Gray matter of brain stem associated with **cranial nerves III, VII, IX, and X**, or
- Spinal cord gray in **sacral segments S2 3, and 4 (pelvic splanchnics)**

The **postganglionic cell bodies** of the parasympathetic nervous system are found in **terminal ganglia** in the PNS that are usually located near the organ innervated or in the wall of the organ.

Table III-1-2. Parasympathetic = Craniosacral Outflow

Origin (Preganglionic)	Site of Synapse (Postganglionic)	Innervation (Target)
Cranial nerves III, VII, IX	4 cranial ganglia	Glands and smooth muscle of the head
Cranial nerve X	Terminal ganglia (in or near the walls of viscera)	Viscera of the neck, thorax , foregut , and midgut
Pelvic splanchnic nerves S 2, 3, 4	Terminal ganglia (in or near the walls of viscera)	Hindgut and pelvic viscera (including the bladder, rectum, and erectile tissue)

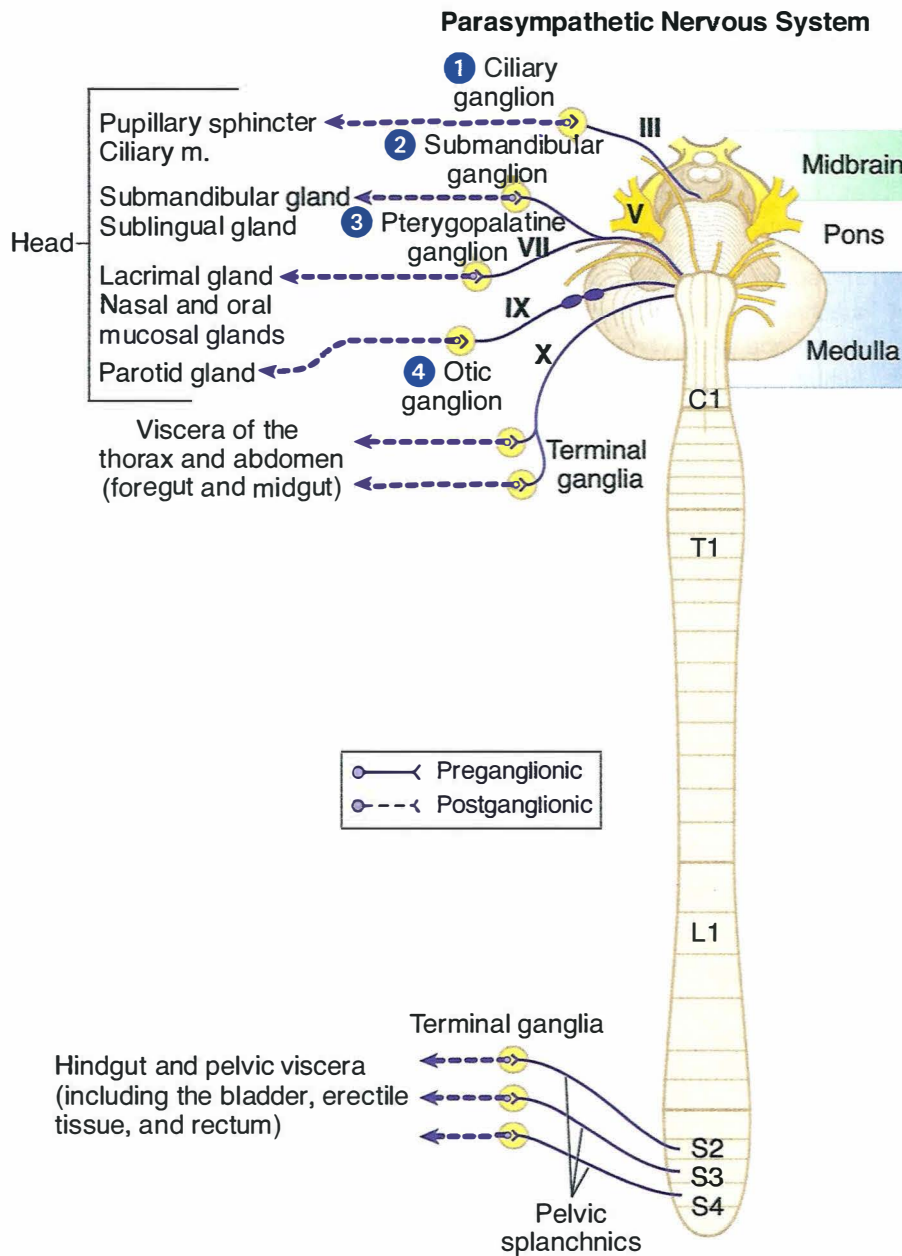

Figure III-1-12. Overview of Parasympathetic Outflow

Chapter Summary

Vertebral Column

- The vertebral column is composed of a series of cervical, thoracic, lumbar, sacral, and coccygeal vertebrae connected by intervertebral disks and ligaments. The disks consist of an outer core of fibrocartilage, the annulus fibrosus, and an inner part—the nucleus pulposus—which develop from the notochord. Herniation of the nucleus pulposus is usually posterolateral where it can compress a spinal nerve at the intervertebral foramen.
- The spinal nerve exits the vertebral column at the intervertebral foramen. The foramen is bound superiorly and inferiorly by the pedicles of the vertebrae, anteriorly by the vertebral bodies and intervertebral disks, and posteriorly by the zygapophyseal joint.
- The spinal cord is covered by 3 protective layers of meninges: dura mater, arachnoid, and pia mater. The dura and dural sac terminate inferiorly at the second sacral vertebra, and the spinal cord terminates at the second lumbar vertebra. The cauda equina fills the lower part of the dural sac and contains the filum terminale and the ventral and dorsal roots of the lumbar and sacral spinal nerves. Between the arachnoid and pia is the subarachnoid space that contains cerebrospinal fluid (CSF), and between the dura mater and the vertebrae is the epidural space, which contains fat and a plexus of veins. Spinal taps are performed at the level of the L4 vertebra (located at the horizontal level of the iliac crest) to avoid puncturing the spinal cord.

Autonomic Nervous System

- The autonomic nervous system (ANS) provides visceral motor innervation to smooth muscle, cardiac muscle, and glands. The ANS is divided into 2 divisions: sympathetic (thoracolumbar) and parasympathetic (craniosacral). The peripheral distribution of these 2 divisions consists of 2 neurons: preganglionic neuron (cell bodies in the CNS) and postganglionic neuron (cell bodies in motor ganglia in PNS).
- Sympathetic preganglionic cell bodies are found in the lateral horn of the gray matter of spinal cord segments T1–L2. These synapse with postganglionic cell bodies located in either chain (paravertebral) ganglia or collateral (prevertebral) ganglia. Sympathetics to the body wall, head, and thoracic viscera synapse in the chain ganglia. Sympathetics to the foregut and midgut (thoracic splanchnic nerves: T5–T12) and to the hindgut and pelvic viscera (lumbar splanchnic nerves: L1–L2) synapse in collateral ganglia. Interruption of sympathetic innervation to the head results in ipsilateral Horner's syndrome.
- Parasympathetic preganglionic neuron cell bodies are located in the brain stem nuclei of cranial nerves III, VII, IX, X, or in the gray matter of the spinal cord segments S2–S4 (pelvic splanchnics). The preganglionic neurons synapse with postganglionic neurons in terminal ganglia scattered throughout the body. Parasympathetics to the head originate in cranial nerves III, VII, and IX; those to the thorax, foregut, and midgut originate in cranial nerve X; and those to the hindgut and pelvic viscera originate in the S2–S4 cord segments.

CHEST WALL

Breast

The breast (mammary gland) is a subcutaneous glandular organ of the superficial pectoral region. It is a modified sweat gland, specialized in women for the production and secretion of milk. A variable amount of fat surrounds the glandular tissue and duct system and is responsible for the shape and size of the female breast.

Cooper ligaments

Cooper ligaments are suspensory ligaments that attach the mammary gland to the skin and run from the skin to the deep fascia.

Arterial supply

There is an extensive blood supply to the mammary tissues. The 2 prominent blood supplies are:

- **Internal thoracic artery (internal mammary)**, a branch of the subclavian artery which supplies the medial aspect of the gland.
- **Lateral thoracic artery**, a branch of the axillary artery which contributes to the blood supply to the lateral part of the gland. On the lateral aspect of the chest wall, the lateral thoracic artery courses with the **long thoracic nerve**, superficial to the serratus anterior muscle.

Lymphatic drainage

The lymphatic drainage of the breast is critical due to its important role in metastasis of breast cancer. The lymphatic drainage of the breast follows 2 primary routes (Figure III-2-1):

1. Laterally, most of the lymphatic flow (75%) drains from the nipple and the superior, lateral, and inferior quadrants of the breast to the **axillary nodes**, initially to the **pectoral group**.
2. From the medial quadrant, most lymph drains to the **parasternal nodes**, which accompany the internal thoracic vessels. It is also through this medial route that cancer can spread to the **opposite breast**.

Clinical Correlate

The presence of a tumor within the breast can distort Cooper ligaments, which results in dimpling of the skin (orange-peel appearance).

Clinical Correlate

During a radical mastectomy, the **long thoracic nerve** (serratus anterior muscle) may be lesioned during ligation of the lateral thoracic artery. A few weeks after surgery, the female may present with a **winged scapula** and weakness in abduction of the arm above 90°.

The **thoracodorsal nerve** supplying the latissimus dorsi muscle may also be damaged during mastectomy, resulting in weakness in extension and medial rotation of the arm.

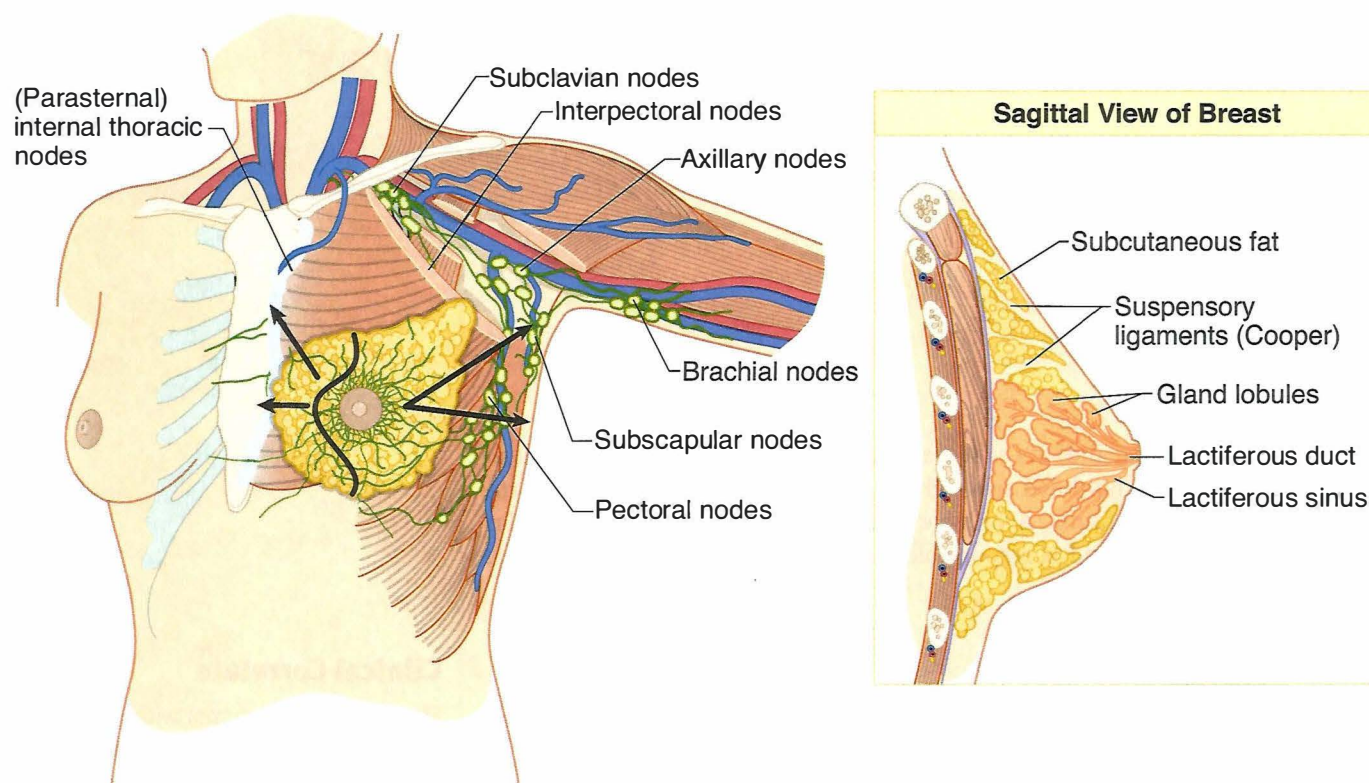

Figure III-2-1. Breast

EMBRYOLOGY OF LOWER RESPIRATORY SYSTEM

During week 4 of development, the lower respiratory system (trachea, bronchi, and lungs) begins to develop as a single **respiratory (laryngotracheal) diverticulum** of endoderm from the ventral wall of the **foregut** (Figure III-2-2). The respiratory epithelium develops from **endoderm** while the muscles, connective tissues, and cartilages develop from **mesoderm**.

- The respiratory diverticulum enlarges distally to form the **lung bud**.
- The diverticulum and lung bud then bifurcates into the 2 **bronchial buds**, which then undergo a series of divisions to form the major part of the bronchial tree (main, secondary, and tertiary bronchi) by the sixth month.
- The tertiary segmental bronchi are related to the bronchopulmonary segments of the lungs.
- To separate the initial communication with foregut, the **tracheoesophageal septum** forms to separate the esophagus from the trachea.
- A critical timeline in lung development is the **25–28th weeks**. By this time, the Type I and II pneumocytes are present and gas exchange and surfactant production are possible. Premature fetuses born during this time can survive with intensive care. The amount of surfactant production is critical.

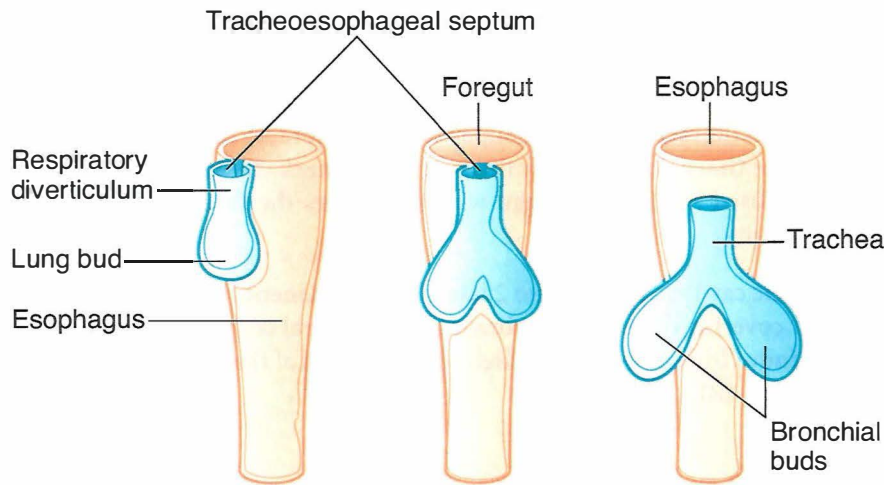

Figure III-2-2. Development of the Lower Respiratory System

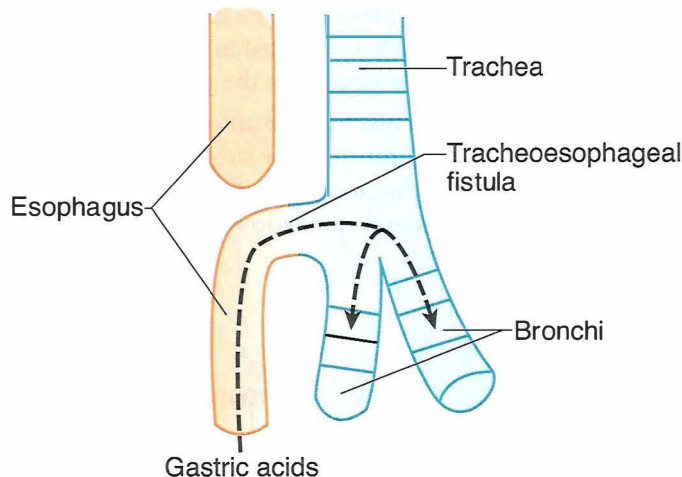

Figure III-2-3. Tracheoesophageal Fistula (Most Common Type)

Clinical Correlate

A **tracheoesophageal fistula** is an abnormal communication between the trachea and esophagus caused by a malformation of the tracheoesophageal septum. It is generally associated with the following:

- **Esophageal atresia** and **polyhydramnios** (increased volume of amniotic fluid)
- Regurgitation of milk
- Gagging and cyanosis after feeding
- Abdominal distention after crying
- **Reflux** of gastric contents into lungs causing pneumonitis

The fistula is most commonly (90% of all cases) located between the esophagus and the **distal third of the trachea** (Figure III-2-3).

Clinical Correlate

Pulmonary hypoplasia occurs when lung development is stunted. This condition has 2 congenital causes: (1) **congenital diaphragmatic hernia** (a herniation of abdominal contents into the thorax, which affects the development of the left lung), or (2) **bilateral renal agenesis** (this causes **oligohydramnios**, which increases the pressure on the fetal thorax and Potter's sequence). One of the features of Potter's sequence is bilateral pulmonary hypoplasia.

Clinical Correlate

Passage of instruments through the intercostal space is done in the **lower part** of the space to avoid the intercostal neurovascular structures (as during a thoracentesis).

An intercostal nerve block is done in the **upper portion** of the intercostal space.

ADULT THORACIC CAVITY

The **thoracic cavity** is kidney-shaped on cross section and is bounded antero-laterally by the bony thorax (sternum, ribs, and intercostal spaces) and posteriorly by the thoracic vertebrae. Superiorly, the thoracic cavity communicates through the **thoracic inlet** with the base of the neck. Inferiorly, the **thoracic outlet** is closed by the diaphragm which separates the thoracic from the abdominal cavity.

The thoracic cavity is divided into 2 **lateral compartments** containing the lungs and their covering of serous membranes and a **central compartment** called the **mediastinum** (discussed later) which contains most of the viscera of the thorax (Figure III-2-4B).

Intercostal Spaces

- There are 11 **intercostal spaces** within the thoracic wall (Figure III-2-4A). The spaces are filled in by 3 layers of intercostal muscles and their related fasciae and are bounded superiorly and inferiorly by the adjacent ribs.
- The **costal groove** is located along the inferior border of each rib (upper aspect of the intercostal space) and provides protection for the intercostal nerve, artery, and vein which are located in the groove. The vein is most superior and the nerve is inferior in the groove (VAN).
- The intercostal arteries are contributed to anteriorly from branches of the internal thoracic artery (branch of the subclavian artery) and posteriorly from branches of the thoracic aorta. Thus, the intercostal arteries can provide a potential collateral circulation between the subclavian artery and the thoracic aorta.



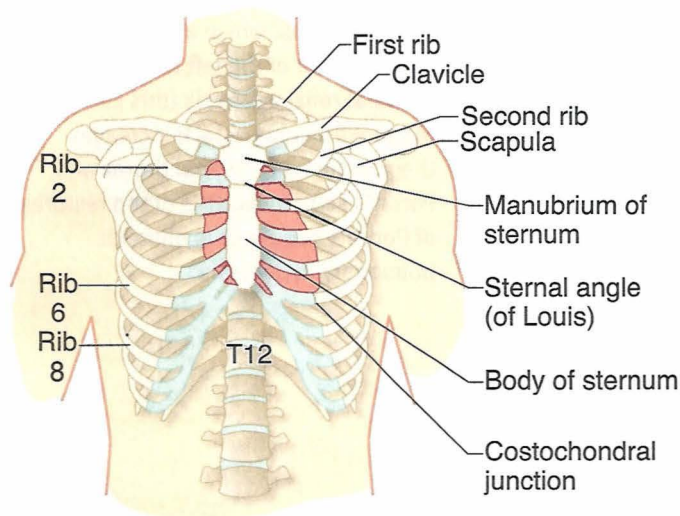

A. Thoracic Wall



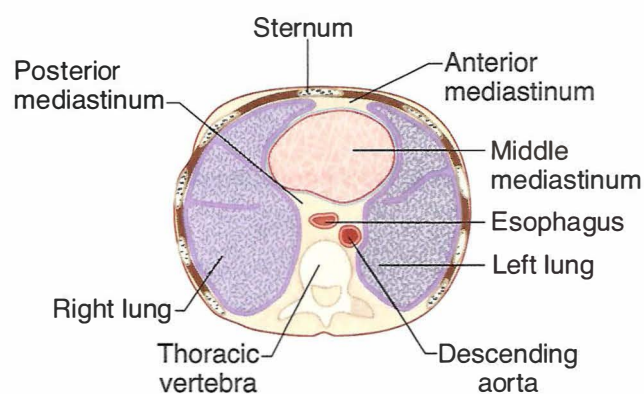

B. (Transverse section) thoracic cavity

Figure III-2-4. Thoracic Cavity

PLEURA AND PLEURAL CAVITY

Serous Membranes

Within the thoracic and abdominal cavities there are 3 serous mesodermal-derived membranes which form a covering for the lungs (**pleura**), heart (**pericardium**), and abdominal viscera (**peritoneum**).

Each of these double-layered membranes permits friction-reducing movements of the viscera against adjacent structures.

The outer layer of the serous membranes is referred to as the **parietal layer**; and the inner layer which is applied directly to the surface of the organ, is called the **visceral layer**. The 2 layers are continuous and there is a potential space (pleural cavity) between the parietal and visceral layers containing a thin layer of serous fluid.

Pleura

The **pleura** is the serous membrane that invests the lungs in the lateral compartments of the thoracic cavity (Figure III-2-5). The external **parietal pleura** lines and attaches to the inner surfaces of the chest wall, diaphragm, and mediastinum. The innermost **visceral** layer reflects from the parietal layer at the hilum of the lungs and is firmly attached to and follows the contours of the lung. Visceral and parietal pleura are continuous at the root of the lung.

The **parietal pleura** is regionally named by its relationship to the thoracic wall and mediastinum (Figure III-2-5):

- **Costal parietal pleura** is lateral and lines the inner surfaces of the ribs and intercostal spaces
- **Diaphragmatic parietal pleura** lines the thoracic surface of the diaphragm
- **Mediastinal parietal pleura** is medial and lines the mediastinum. The mediastinal pleura reflects and becomes continuous with the visceral pleura at the hilum.
- **Cervical parietal pleura** extends into the neck above the first rib where it covers the apex of the lung.

The **visceral pleura** tightly invests the surface of the lungs, following all of the fissures and lobes of the lung.

Innervation of Pleura

The **parietal pleura** has extensive **somatic** sensory innervation provided by nerves closely related to different aspects of the pleura.

- The **intercostal nerves** supply the **costal** and peripheral portions of the **diaphragmatic** pleura.
- The **phrenic nerve** supplies the central portion of the **diaphragmatic** pleura and the **mediastinal** pleura.

The **visceral pleura** is supplied by visceral sensory nerves that course with the autonomic nerves.

Clinical Correlate

Respiratory distress syndrome is caused by a deficiency of surfactant (type II pneumocytes). This condition is associated with premature infants, infants of diabetic mothers, and prolonged intrauterine asphyxia. Thyroxine and cortisol treatment increase the production of surfactant.

Surfactant deficiency may lead to **hyaline membrane disease**, whereby repeated gasping inhalations damage the alveolar lining. Hyaline membrane disease is characterized histologically by collapsed alveoli (atelectasis) and eosinophilic (pink) fluid covering the alveoli.

Clinical Correlate

Inflammation of the parietal pleural layers (**pleurisy**) produces sharp pain upon respiration. Costal inflammation produces local dermatome pain of the chest wall via the intercostal nerves; whereby mediastinal irritation produces referred pain via the phrenic nerve to the shoulder dermatomes of C3-5.

Clinical Correlate

Open pneumothorax occurs when air enters the pleural cavity following a penetrating wound of the chest cavity. Air moves freely through the wound during inspiration and expiration. During inspiration, air enters the chest wall and the mediastinum will shift toward other side and compress the opposite lung. During expiration, air exits the wound and the mediastinum moves back toward the affected side.

Tension pneumothorax occurs when a piece of tissue covers and forms a flap over the wound. During inspiration, air enters the chest cavity, which results in a shift of the mediastinum toward the other side, compressing the opposite lung. During expiration, the piece of tissue prevents the air from escaping the wound, which increases the pressure and the shift toward the opposite side is enhanced. This severely reduces the opposite lung function and venous return to the heart and can be life-threatening.

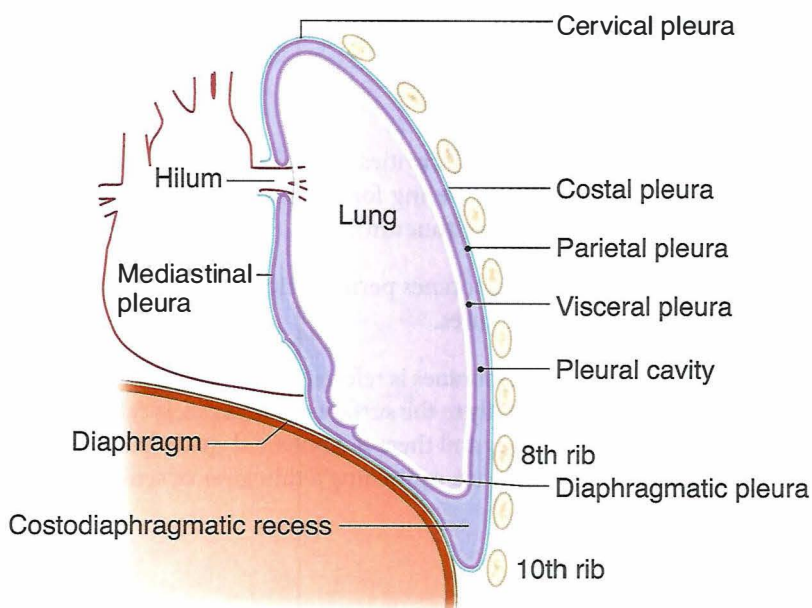

Figure III-2-5. Layers of the Pleura

Pleural Cavity

The **pleural cavity** is the potential space between the parietal and visceral layers of the pleura (Figure III-2-5). It is a closed space which contains a small amount of serous fluid that lubricates the opposing parietal and visceral layers.

The introduction of air into the pleural cavity may cause the lung to collapse, resulting in a **pneumothorax** which causes shortness of breath and painful respiration. The lung collapses due to the loss of the negative pressure of the pleural cavity during a pneumothorax.

Pleural Reflections

Pleural reflections are the areas where the parietal pleura abruptly changes direction from one wall to the other, outlining the extent of the pleural cavities (Figure III-2-6).

- The sternal line of reflection is where the costal pleura is continuous with the mediastinal pleura posterior to the sternum (from costal cartilages 2–4). The pleural margin then passes inferiorly to the level of the sixth costal cartilage.
- Note that around the chest wall, there are **2 rib interspaces** separating the inferior limit of parietal pleural reflections from the inferior border of the lungs and visceral pleura: between ribs 6–8 in the **midclavicular line**, ribs 8–10 in the **midaxillary line**, and ribs 10–12 at the vertebral column (**vertebral line**), respectively (Figure III-2-6).

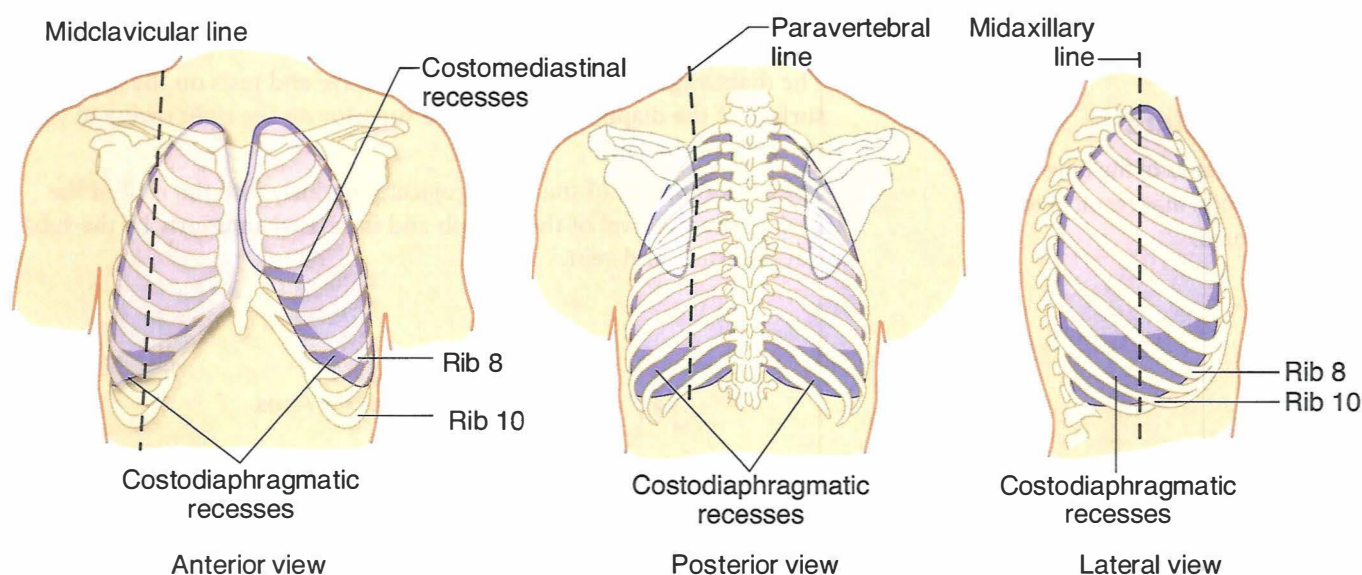

Figure III-2-6. Pleural Reflections and Recesses

Pleural Recesses

Pleural recesses are potential spaces not occupied by lung tissue except during deep inspiration (Figure III-2-6).

- **Costodiaphragmatic recesses** are spaces below the inferior borders of the lungs where costal and diaphragmatic pleura are in contact.
- The **costomediastinal recess** is a space where the left costal and mediastinal parietalpleura meet, leaving a space caused by the cardiac notch of the left lung. This space is occupied by the lingula of the left lung during inspiration.

In A Nutshell

	Visceral Pleura	Parietal Pleura
Midclavicular line	6th rib	8th rib
Midaxillary line	8th rib	10th rib
Paravertebral line	10th rib	12th rib

LUNGS

The lungs and the pleural membranes are located in the lateral compartment of the thoracic cavity. The lungs are separated from each other in the midline by the mediastinum. The **hilum** of the lung is on the medial surface and serves for passage of structures in the root of the lung: the pulmonary vessels, primary bronchi, nerves, and lymphatics.

Surfaces and Regions

Each of the lungs has 3 surfaces (Figure III-2-7):

- The **costal surface** is smooth and convex and is related laterally to the ribs and tissues of the chest wall.
- The **mediastinal surface** is concave and is related medially to the middle mediastinum and the heart. The mediastinal surfaces contain the **root** of the lung and a deep **cardiac impression**, more pronounced on the left lung.
- The **diaphragmatic surface** (base) is concave and rests on the superior surface of the diaphragm. It is more superior on the right owing to the presence of the liver.
- The **apex** (cupola) of the lung projects superiorly into the root of the neck above the level of the first rib and is crossed anteriorly by the subclavian artery and vein.

Clinical Correlate

A tumor at the apex of the lung (Pancoast tumor) may result in thoracic outlet syndrome.

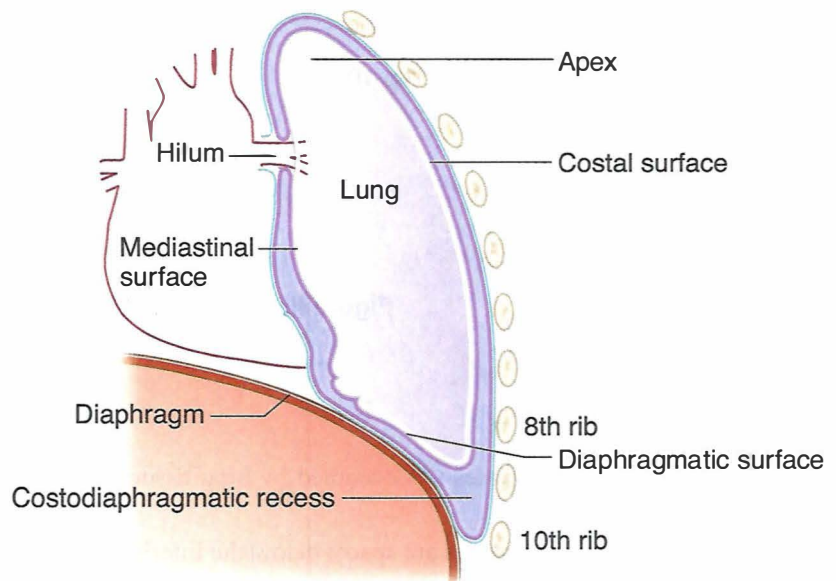

Figure III-2-7. Surfaces of the Lung

Lobes and Fissures

- The **right lung** is divided into 3 lobes (**superior, middle, inferior**) separated by 2 fissures, the **oblique** and **horizontal fissures** (Figure III-2-8). The horizontal fissure separates the superior from the middle lobe and the oblique fissure separates the middle from the inferior lobe.
- The **left lung** is divided into 2 lobes (**superior, inferior**) separated by an **oblique fissure** (Figure III-2-8). The **lingula** of the upper lobe of the left lung corresponds to the middle lobe of the right lung.
- The **horizontal fissure** of the right lung follows the curvature of the **4th rib**, ending medially at the 4th costal cartilage.
- The **oblique fissure** of both lungs projects anteriorly at approximately the **5th intercostal space** in the midclavicular line, ending medially deep to the 6th costal cartilage.

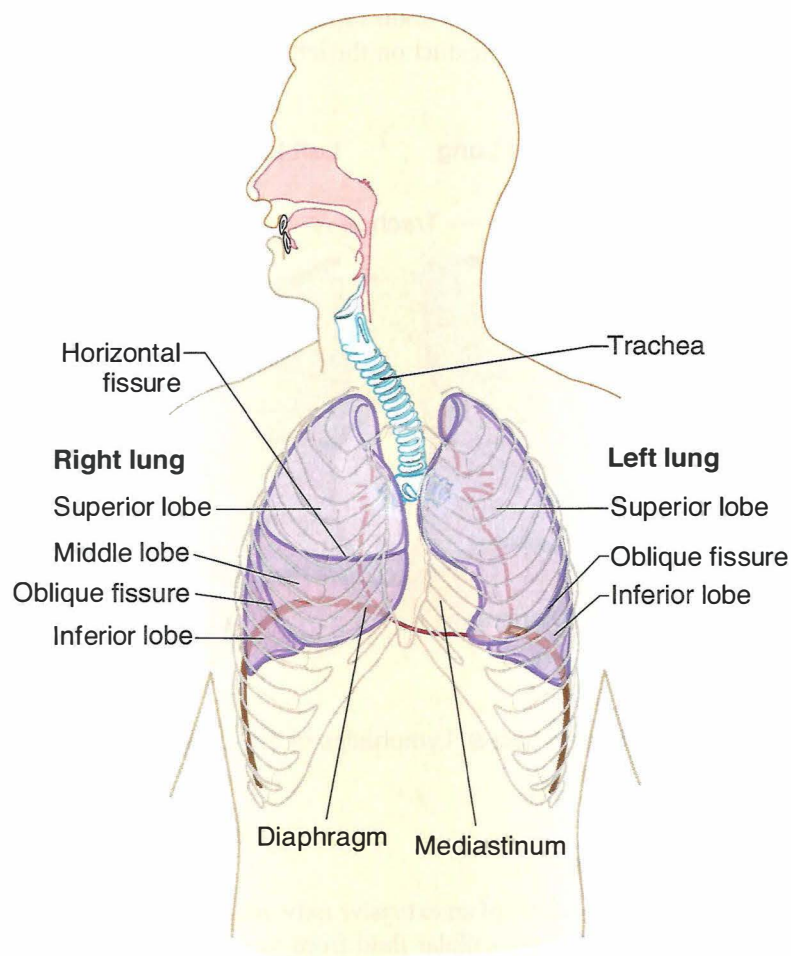

Figure III-2-8. Lobes and Fissures of Lungs

Clinical Correlate

The superior lobe of the **right lung** projects anteriorly on the chest wall **above** the **4th rib** and the middle lobe projects anteriorly **below** the 4th rib.

A small portion of the inferior lobe of both lungs projects **below** the 6th rib anteriorly but primarily projects to the **posterior chest wall**.

Clinical Correlate

To listen to **breath sounds** of the **superior lobes** of the right and left lungs, the stethoscope is placed on the superior area of the anterior chest wall (**above the 4th rib** for the right lung).

For **breath sounds** from the **middle lobe of the right lung**, the stethoscope is placed on the anterior chest wall **inferior to the 4th rib** and medially toward the sternum.

For the **inferior lobes** of both lungs, **breath sounds** are primarily heard on the **posterior chest wall**.

Clinical Correlate

Aspiration of a foreign body will more often enter the **right primary bronchus**, which is shorter, wider, and more vertical than the left primary bronchus. When the individual is vertical, the foreign body usually falls into the **posterior basal segment** of the **right inferior lobe**.

Lymphatic Drainage

The lymphatic drainage of the lungs is extensive and drains by way of **superficial** and **deep** lymphatic plexuses. The superficial plexus is immediately deep to the visceral pleura. The deep plexus begins deeply in the lungs and drains through **pulmonary nodes** which follow the bronchial tree toward the hilum.

The major nodes (Figure III-2-9) involved in the lymphatic drainage of these 2 plexuses are:

- **Bronchopulmonary (hilar) nodes** are located at the hilum of the lungs. They receive lymph drainage from both superficial and deep lymphatic plexuses, and they drain into the tracheobronchial nodes.
- **Tracheobronchial nodes** are located at the bifurcation of the trachea, and they drain into the right and left bronchomediastinal nodes and trunk.
- **Bronchomediastinal nodes and trunk** are located on the right and left sides of the trachea, and they drain superiorly into either the right lymphatic duct or the thoracic duct on the left.

Clinical Correlate

The lymphatic drainage from the **lower lobe of the left lung** also drains across the midline into the **right bronchomediastinal** lymphatic trunk and nodes, then continues along the right pathway to the right lymphatic duct. This is important to consider with metastasis of lung cancer.

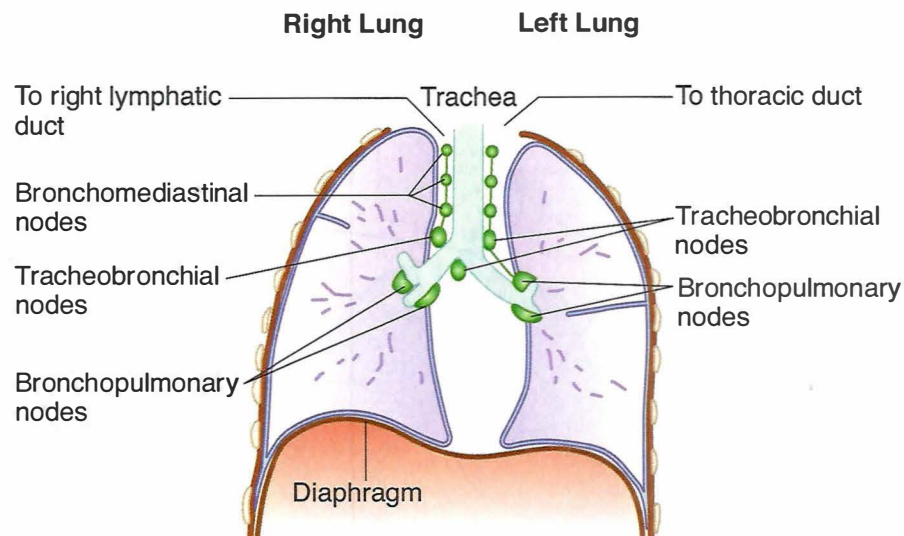

Figure III-2-9. Lymphatics of the Lungs

Lymphatic System

The **lymphatic system** consists of an extensive network of lymph capillaries, vessels, and nodes that drain extracellular fluid from most of the body tissues and organs. The lymph flow will return to the blood venous system by 2 major lymphatic vessels, the **right lymphatic duct** and the **thoracic duct** on the left (Figure III-2-10A). These 2 vessels drain into the junction of the internal jugular and the subclavian veins on their respective sides.

- The **thoracic duct** carries all lymphatic drainage from the body below the diaphragm and on the left side of the trunk and head above the diaphragm (Figure III-2-10B).
- The **right lymphatic duct** drains lymph flow from the right head and neck and the right side of the trunk above the diaphragm (Figure III-2-10B).



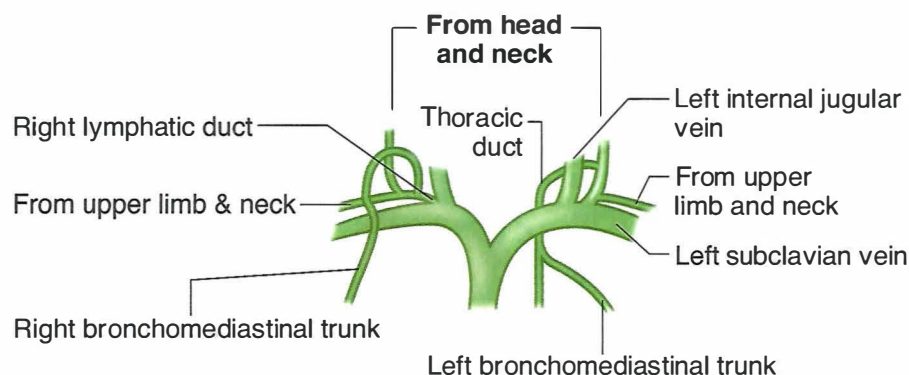

A. Right lymphatic and thoracic ducts



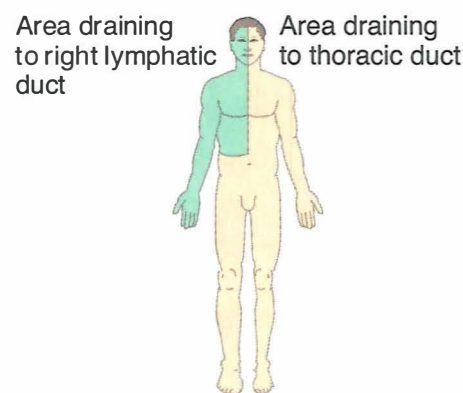

B. General lymphatic drainage

Figure III-2-10

EMBRYOLOGY OF THE HEART

Formation of Heart Tube

The heart begins to develop from splanchnic **mesoderm** in the latter half of the third week within the cardiogenic area of the cranial end of the embryo. **Neural crest cells** migrate into the developing heart and play an important role in cardiac development. The cardiogenic cells condense to form a pair of primordial heart tubes which will fuse into a single **heart tube** (Figure III-2-11) during body folding.

- The heart tube undergoes dextral looping (bends to the right) and rotation.
- The upper truncus arteriosus (ventricular) end of the tube grows more rapidly and folds downward and **ventrally** and to the right.
- The atria and sinus venosus lower part of the tube fold upward and **dorsally** and to the left. These foldings begin to place the chambers of the heart in their postnatal anatomic positions (Figure III-2-11).

Adult structures derived from dilatations of the primitive heart

The primitive heart tube forms 4 dilatations and a cranial outflow tract, the truncus arteriosus. The fates of these are shown in Table III-2-1.

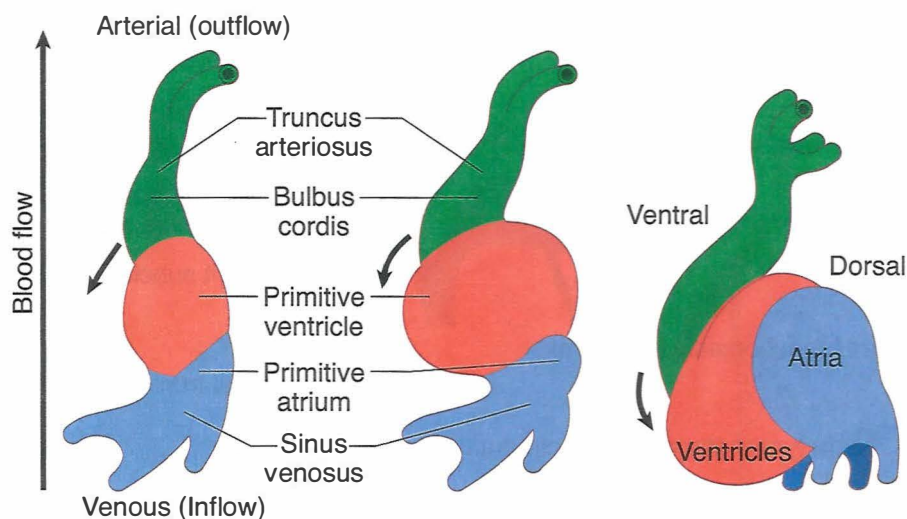

Figure III-2-11. Development of the Heart Tube

Table III-2-1. Adult Structures Derived From the Dilatations of the Primitive Heart

Embryonic Dilatation	Adult Structure
Truncus arteriosus (neural crest)	Aorta; Pulmonary trunk; Semilunar valves
Bulbus cordis	Smooth part of right ventricle (conus arteriosus) Smooth part of left ventricle (aortic vestibule)
Primitive ventricle	Trabeculated part of right ventricle Trabeculated part of left ventricle
Primitive atrium*	Trabeculated part of right atrium (pectinate muscles) Trabeculated part of left atrium (pectinate muscles)
Sinus venosus (the only dilation that does not become subdivided by a septum)	Right—Smooth part of right atrium (sinus venarum) Left—Coronary sinus and oblique vein of left atrium

*The **smooth-walled part** of the **left atrium** is formed by incorporation of parts of the **pulmonary veins** into its wall. The **smooth-walled part** of the **right atrium** is formed by the incorporation of the **right sinus venosus**.

Fetal Circulation

Venous systems associated with the fetal heart

There are 3 major venous systems that flow into the sinus venosus end of the heart tube.

- **Viteline (omphalomesenteric) veins** drain deoxygenated blood from the yolk stalk; they will coalesce and form the veins of the liver (sinusoids, hepatic portal vein, hepatic vein) and part of the inferior vena cava.
- **Umbilical vein** carries oxygenated blood from the placenta.
- **Cardinal veins** carry deoxygenated blood from the body of the embryo; they will coalesce and contribute to some of the major veins of the body (brachiocephalic, superior vena cava, inferior vena cava, azygos, renal).

Arterial systems associated with the fetal heart

During fetal circulation, oxygenated blood from the placenta to the fetus passes through the **umbilical vein**. Three **vascular shunts** develop in the fetal circulation to bypass blood flow around the liver and lungs (Figure III-2-12).

1. The **ductus venosus** allows oxygenated blood in the umbilical vein to bypass the sinusoids of the liver into the inferior vena cava and to the right atrium. From the right atrium, oxygenated blood flows mostly through the foramen ovale into the left atrium then left ventricle and into the systemic circulation.
2. The **foramen ovale** develops during atrial septation to allow oxygenated blood to bypass the pulmonary circulation. Note that this is a **right-to-left** shunting of blood during fetal life.
3. During fetal circulation, the superior vena cava drains deoxygenated blood from the upper limbs and head into the right atrium. Most of this blood flow is directed into the right ventricle and into the pulmonary trunk. The **ductus arteriosus** opens into the underside of the aorta just **distal** to the origin of the left subclavian artery and shunts this deoxygenated blood from the pulmonary trunk to the aorta to bypass the pulmonary circulation.

The shunting of blood through the foramen ovale and through the ductus arteriosus (right to left) during fetal life occurs because of a **right-to-left pressure gradient**.

Pressure Gradients:

Fetal
R → L

Postnatal
L → R

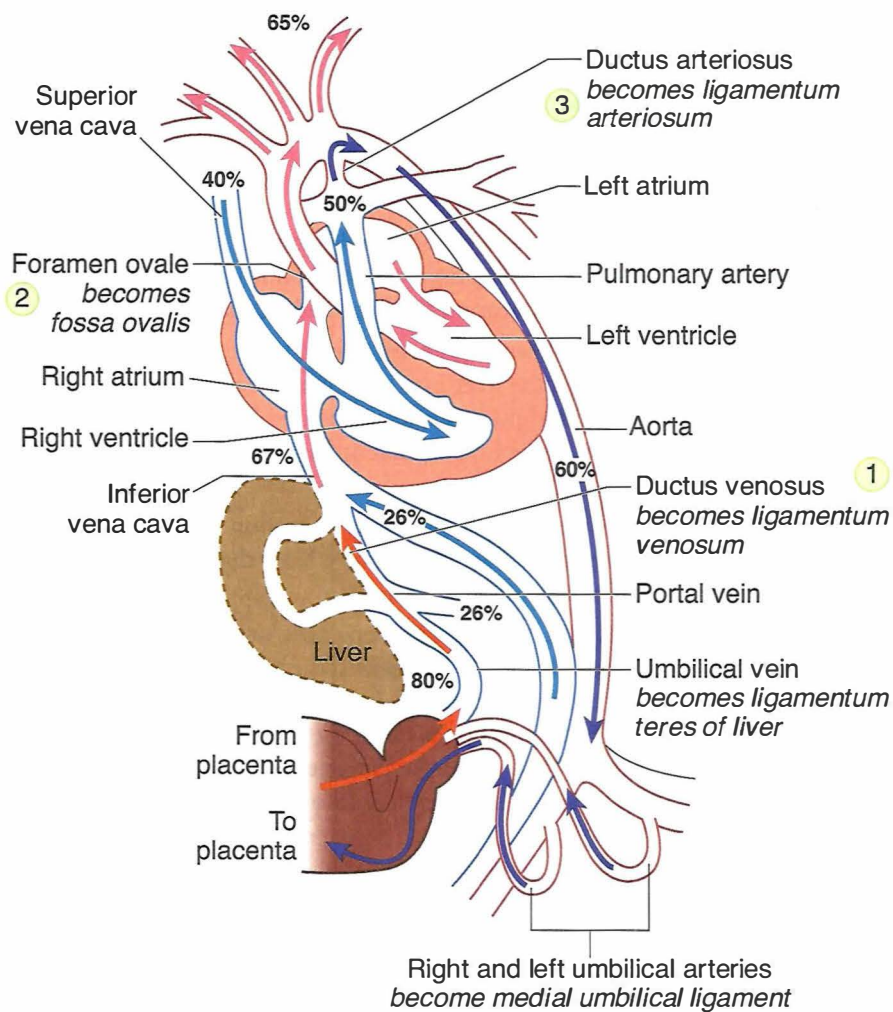

Figure III-2-12. Fetal Circulation and Shunts

Postnatal circulation

Following birth, these 3 shunts will close because of changes in the pressure gradients and in oxygen tensions. The umbilical vein closes and reduces blood flow into the right atrium. The ductus venosus also closes. Lung expansion reduces pulmonary resistance and results in increased flow to the lungs and increased venous return to the left atrium.

- Closure of the foramen ovale occurs as a result of the increase in left atrial pressure and reduction in right atrial pressure.
- Closure of the ductus venosus and ductus arteriosus occurs over the next several hours as a result of the contraction of smooth muscles in its wall and increased oxygen tension.
- The release of bradykinin and the immediate drop of prostaglandin E at birth also facilitate the closure of the ductus arteriosus.

The changes which occur between pre- and postnatal circulation are summarized in Table III-2-2.

Table III-2-2. Adult Vestiges Derived from the Fetal Circulatory System

Changes After Birth	Remnant in Adult
Closure of right and left umbilical arteries	Medial umbilical ligaments
Closure of the umbilical vein	Ligamentum teres of liver
Closure of ductus venosus	Ligamentum venosum
Closure of foramen ovale	Fossa ovalis
Closure of ductus arteriosus	Ligamentum arteriosum

SEPTATION OF THE HEART TUBE

Except for the **sinus venosus** of the embryonic heart tube that initially develops into right and left horns, the ventricular, atrial, and truncus parts of the heart tube, which are originally a common chamber, will undergo septation into a right and left heart structure. The septation of the atria and ventricles occurs simultaneously beginning in week 4 and is mostly finished in week 8. Most of the common congenital cardiac anomalies result from defects in the formation of these septa.

Atrial Septation

During fetal life, blood is shunted from the right to the left atrium via the foramen ovale (FO). Note that during fetal circulation, right atrial pressure is higher than left due to the large bolus of blood directed into the right atrium from the placenta and to high pulmonary resistance.

The FO has to remain open and functional during the entire fetal life to shunt oxygenated blood from the right atrium into the left atrium.

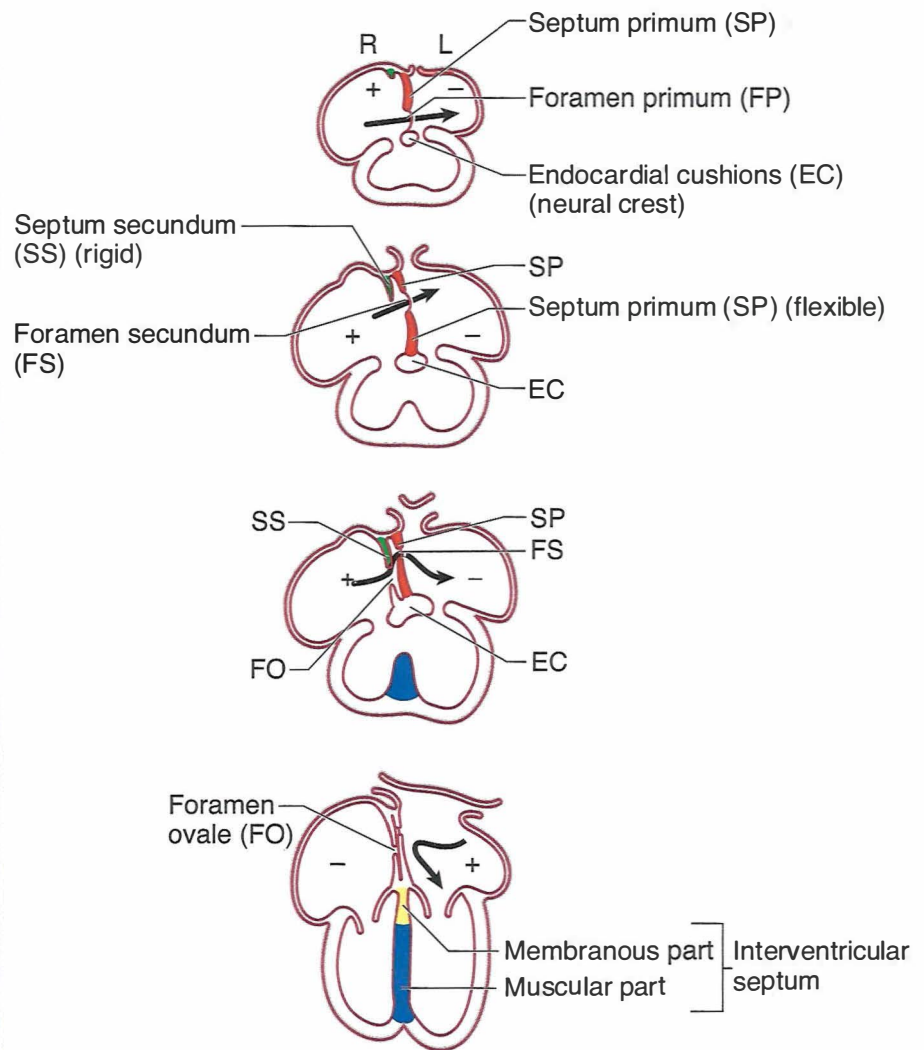

Figure III-2-13. Formation of Atrial Septum

The **common atrium** (Figure III-2-13) is divided into right and left atria by a series of events involving 2 septa and 2 foramina, beginning in week 4. The structures involved in the septation are listed below:

- The flexible **septum primum** (SP) grows inferiorly from the roof of the common atrium toward the **endocardial cushions**, a centrally located mass of mesoderm in the developing heart. Initially, the SP does not reach and fuse with the endocardial cushions. The endocardial cushions form the right and left atrioventricular canals and contribute to the formation of the atrioventricular valves, membranous part of the interventricular septum, and aorticopulmonary septum. **Neural crest cells** migrate into the cushions and facilitate their development.
- The **foramen primum** (FP) is located between the inferior edge of the SP and the endocardial cushion; it is obliterated when the SP later fuses with the endocardial cushions.
- The **foramen secundum** (FS) forms within the upper part of the SP just before the FP closes to maintain the right-to-left shunting of oxygenated blood that entered the right atrium via the inferior vena cava.

- The rigid **septum secundum** (SS) forms to the right of the SP from the roof of the atrium, descends, and partially covers the FS. It does not fuse with the endocardial cushions.
- The **foramen ovale** (FO) is the opening between SP and SS.

Closure of the FO normally occurs immediately after birth and is caused by increased left atrial pressure resulting from changes in the pulmonary circulation and decreased right atrial pressure that have been caused by the closure of the umbilical vein (Figure III-2-14).

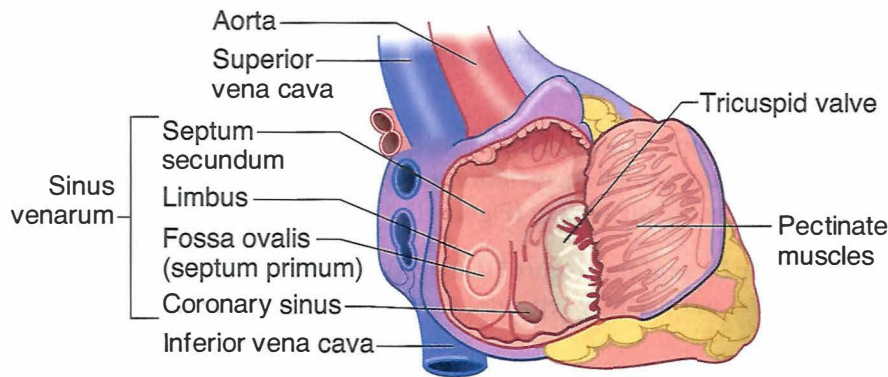

Figure III-2-14. Postnatal Atrial Septum

Atrial Septal Defects

Atrial septal defect (ASD) is one of several congenital heart defects. It is more common in female births than in male. Postnatally, ASDs result in **left-to-right shunting** and are **non-cyanotic conditions**.

Two clinically important ASDs are the **secundum** and **primum** types.

1. **Secundum-type ASD** (Figure III-2-15) is the most common ASD. It is caused by either an excessive resorption of the SP or an underdevelopment and reduced size of the SS or both. This ASD results in variable openings between the right and left atria in the central part of the atrial septum above the limbus. If the ASD is small, clinical symptoms may be delayed as late as age 30.

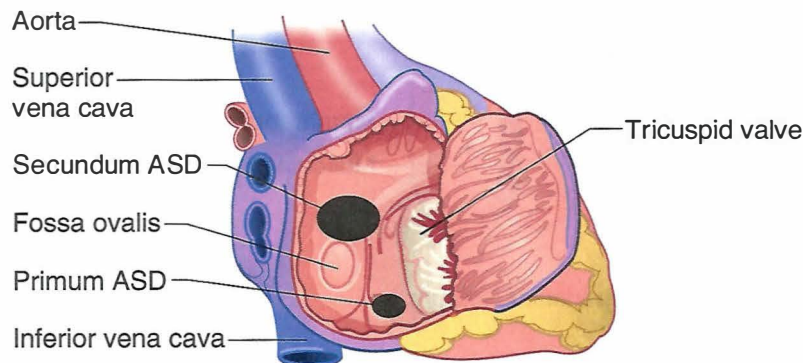

Figure III-2-15. Secundum and Primum Atrial Septal Defect

In A Nutshell

Postnatal Shunts:

Right-to-left shunts are **cyanotic conditions**.

Left-to-right shunts are **non-cyanotic conditions**.

Clinical Correlate

Ventricular septal defect (VSD) is the most common of the congenital heart defects, being more common in males than in females. The most common VSD is a **membranous ventricular septal defect**, associated with the failure of **neural crest** cells to migrate into the endocardial cushions.

Clinical Correlate

Membranous VSD

A membranous VSD is caused by the failure of the membranous interventricular (IV) septum to develop, and it results in **left-to-right shunting** of blood through the IV foramen. Patients with left-to-right shunting complain of **excessive fatigue upon exertion**. Left-to-right shunting of blood is **noncyanotic** but causes increased blood flow and pressure to the lungs (pulmonary hypertension). Pulmonary hypertension causes marked proliferation of the tunica intima and media of pulmonary muscular arteries and arterioles. Ultimately, the pulmonary resistance becomes higher than systemic resistance and causes **right-to-left shunting** of blood and late **cyanosis**. At this stage, the condition is called **Eisenmenger complex**.

2. **Primum type ASD** is less common than secundum ASD and results from a failure of the septum primum to fuse with the endocardial cushions, and may be combined with defects of the endocardial cushions. Primum ASDs occur in the lower aspect of the atrial wall, usually with a normal formed fossa ovalis. If the endocardial cushion is involved, a primum ASD can also be associated with a defect of the membranous interventricular septum and the atrioventricular valves.

Ventricular Septation

The development of the **interventricular (IV) septum** begins in the fourth week and is usually completed by the end of the seventh week. Unlike atrial septation, the IV septum will develop and close completely by the eighth week without any shunting between the ventricles.

The adult IV septum consists of 2 parts: a large, **muscular component** forming most of the septum; and a thin, **membranous part** forming a small component at the superior aspect of the septum (Figure III-2-16A).

The **muscular IV septum** (Figure III-2-16B) develops in the floor of the ventricle, ascends, and partially separates the right and left ventricles, leaving the **IV foramen**.

The **membranous IV septum** closes the IV foramen. It forms by the fusion of the following:

- Right conotruncal ridge
- Left conotruncal ridge
- Endocardial cushion (**neural crest cells**) are associated with the endocardial cushion and the conotruncal ridges

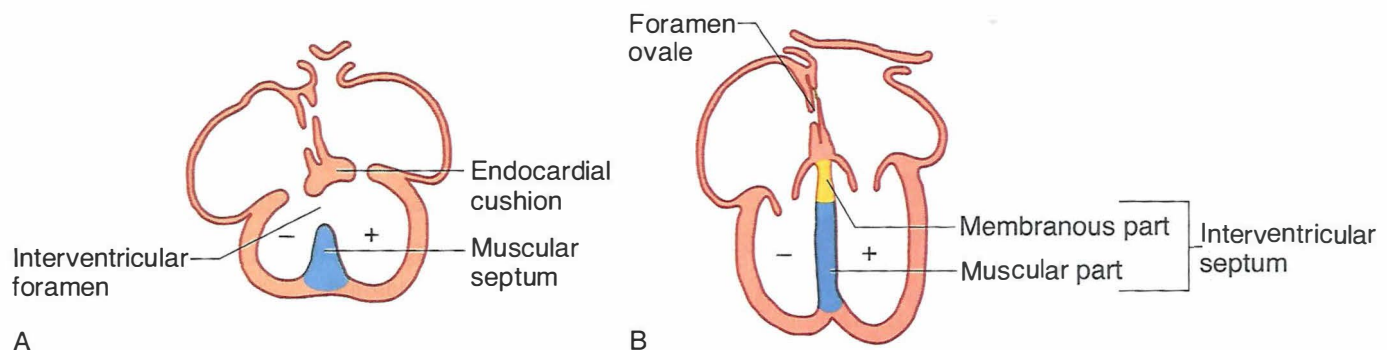

Figure III-2-16. Interventricular Septum

Patent Ductus Arteriosus

A **patent ductus arteriosus** (PDA) (Figure III-2-17) occurs when the ductus arteriosus (a connection between the pulmonary trunk and aorta) fails to close after birth. PDA is common in premature infants and in cases of maternal rubella infection.

- Postnatally, a PDA causes a **left-to-right** shunt (from aorta to pulmonary trunk) and is **non-cyanotic**. The newborn presents with a machine-like murmur.
- Normally, the ductus arteriosus closes within a few hours after birth via smooth-muscle contraction to form the **ligamentum arteriosum**. Prostaglandin E (PGE) and low oxygen tension sustain patency of the ductus arteriosus in the fetal period.
- PGE is used to keep the PDA open in certain heart defects (transposition of great vessels).
- PGE inhibitor (e.g., indomethacin), acetylcholine, histamine, and catecholamines promote closure of the ductus arteriosus in a premature birth.

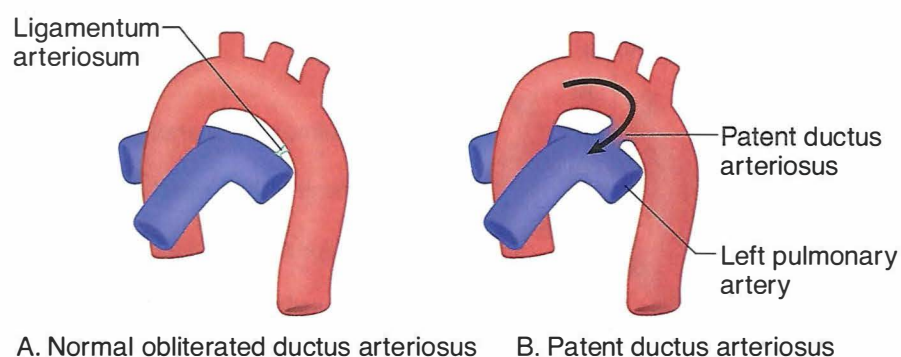

Figure III-2-17. Ductus Arteriosus

Septation of the Truncus Arteriosus

The **septation of the truncus arteriosus** occurs during the eighth week. **Neural crest cells** migrate into the conotruncal and bulbar ridges of the truncus arteriosus, which grow in a **spiral fashion** and fuse to form the **aorticopulmonary (AP) septum**. The AP septum divides the truncus arteriosus into the **aorta** and **pulmonary trunk** (Figure III-2-18).

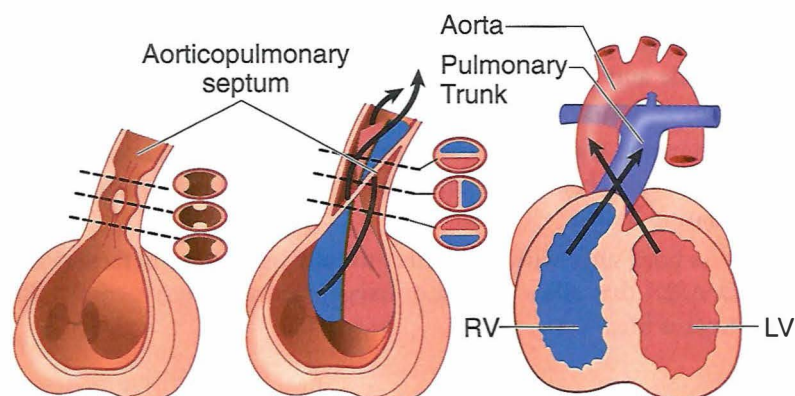

Figure III-2-18. Formation of the Aorticopulmonary Septum

Truncus arteriosus defects

Three classic **cyanotic congenital heart abnormalities** occur with defects in the development of the aorticopulmonary septum and are related to the failure of neural crest cells to migrate into the truncus arteriosus:

1. **Tetralogy of Fallot** (Figure III-2-19) is the **most common** cyanotic congenital heart defect. Tetralogy occurs when the AP septum fails to align properly and shifts anteriorly to the right. This causes **right-to-left** shunting of blood with resultant **cyanosis** that is usually present sometime after birth. Imaging typically shows a boot-shaped heart due to the enlarged right ventricle.

- There are 4 major defects in Tetralogy of Fallot:
 - Pulmonary stenosis (most important)
 - Overriding aorta (receives blood from both ventricles)
 - Membranous interventricular septal defect
 - Right ventricular hypertrophy (develops secondarily)

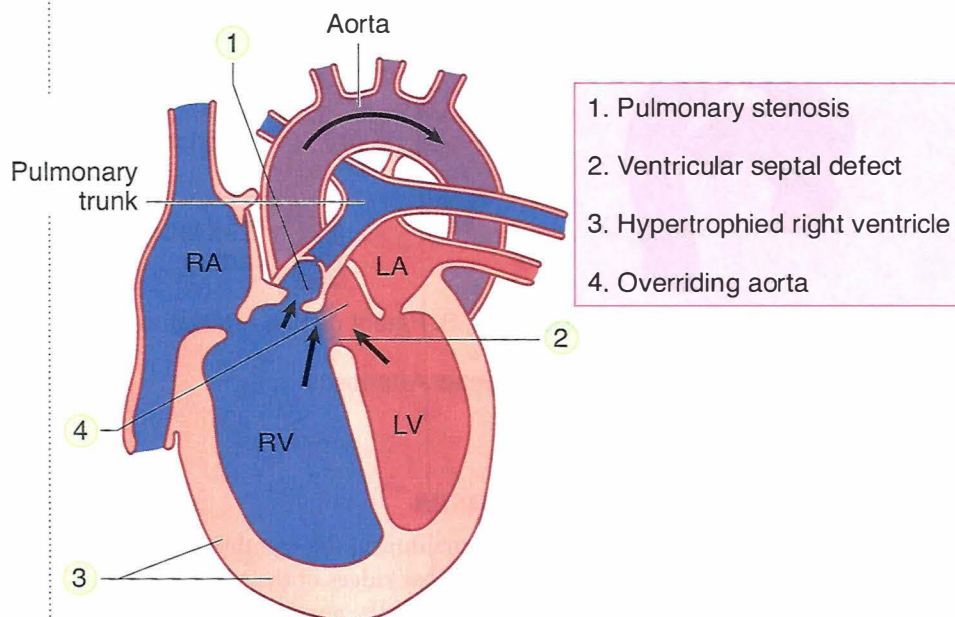

Figure III-2-19. Tetralogy of Fallot

2. **Transposition of the great vessels** (Figure III-2-20) occurs when the AP septum fails to develop in a spiral fashion and results in the aorta arising from the right ventricle and the pulmonary trunk arising from the left ventricle. This causes **right-to-left** shunting of blood with resultant **cyanosis**.

- Transposition is the most common cause of severe cyanosis that persists immediately at birth. Transposition results in producing 2 closed circulation loops.
- Infants born alive with this defect usually have other defects (PDA, VSD, ASD) that allow mixing of oxygenated and deoxygenated blood to sustain life.

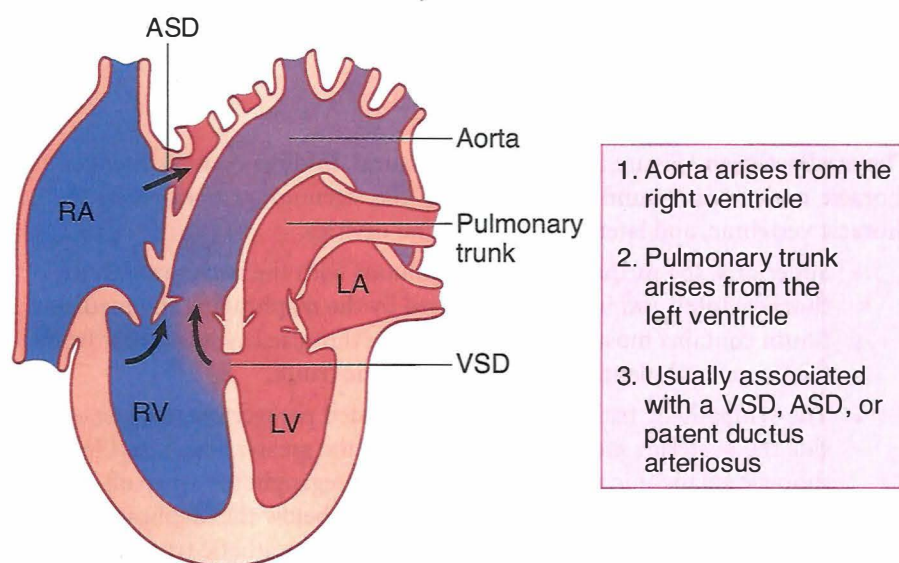

Figure III-2-20. Transposition of the Great Vessels

3. **Persistent truncus arteriosus** (Figure III-2-21) occurs when there is only partial development of the AP septum. This results in a condition where only one large vessel leaves the heart that receives blood from both the right and left ventricles. This causes **right-to-left** shunting of blood with resultant **cyanosis**. This defect is always accompanied by a membranous VSD.

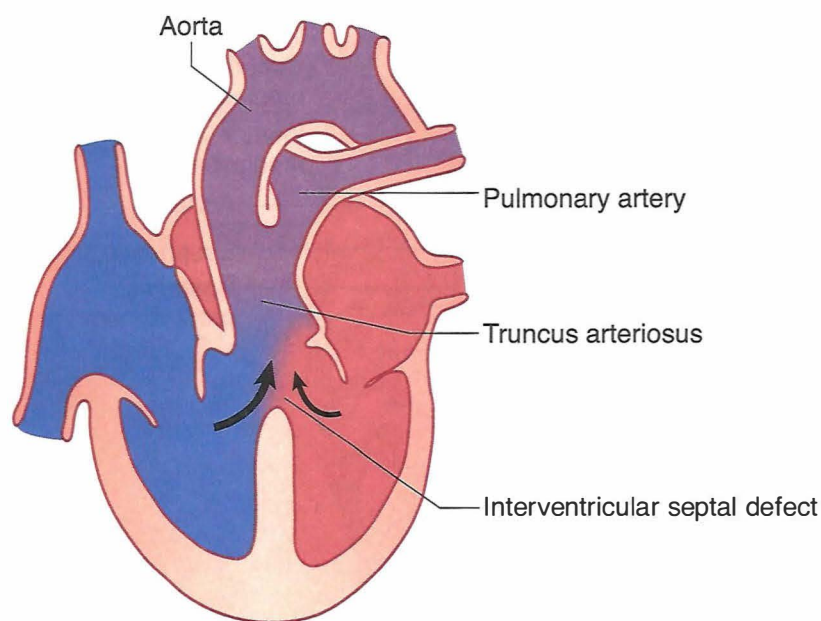

Figure III-2-21. Persistent Truncus Arteriosus

In A Nutshell

Non-cyanotic congenital (left-to-right) heart defects at birth:

- Atrial septal defect
- Ventricular septal defects
- Patent ductus arteriosus

Cyanotic congenital (right-to-left) heart defects at birth

- Transposition of great vessels
- Tetralogy of Fallot
- Persistent truncus arteriosus

MEDIASTINUM

General Features

The **mediastinum** (Figure III-2-22) is the central, midline compartment of the thoracic cavity. It is bounded anteriorly by the sternum, posteriorly by the 12 thoracic vertebrae, and laterally by the pleural cavities.

- Superiorly, the mediastinum is continuous with the neck through the **thoracic inlet**; and inferiorly, is closed by the diaphragm. The mediastinum contains most of the viscera of the thoracic cavities except from the lungs (and pleura) and the sympathetic trunk.
- The sympathetic trunks are primarily located paravertebrally, just outside the posterior mediastinum. However, the greater, lesser, and least thoracic splanchnic nerves, which convey preganglionic sympathetic fibers to the collateral (prevertebral) ganglia below the diaphragm, enter the posterior mediastinum after leaving the sympathetic trunks.
- The mediastinum is divided into **superior** and **inferior** mediastina by a plane passing from the **sternal angle (of Louis)** anteriorly to the intervertebral disc between T4 and T5 posteriorly. The sternal angle and plane are **important clinical landmarks**. The inferior mediastinum is classically subdivided into **anterior**, **middle**, and **posterior** mediastina.

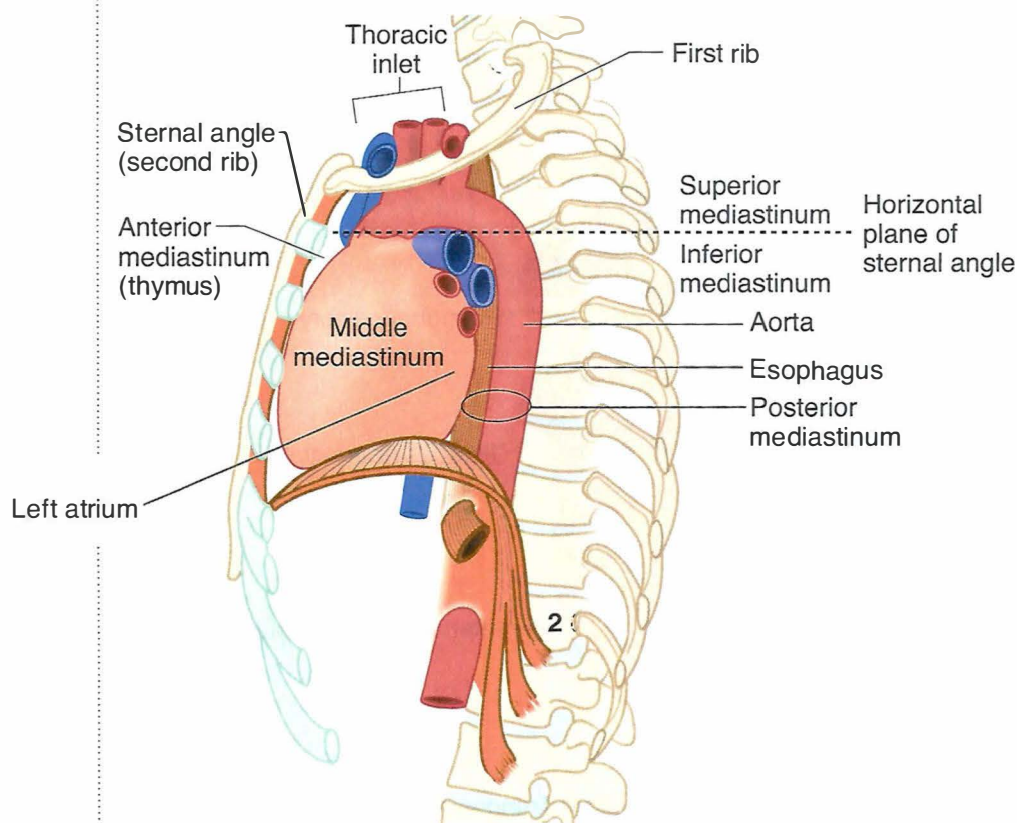

Figure III-2-22. Divisions of the Mediastinum

Anterior Mediastinum

The anterior mediastinum is the small interval between the sternum and the anterior surface of the pericardium. It contains fat and areolar tissue and the inferior part of the **thymus gland**. A tumor of the thymus (**thymoma**) can develop in the anterior or superior mediastina

Posterior Mediastinum

The **posterior mediastinum** is located between the posterior surface of the pericardium and the T5-T12 thoracic vertebrae. Inferiorly, it is closed by the diaphragm.

There are 4 vertically oriented structures coursing within the posterior mediastinum:

- **Thoracic (descending) aorta**
 - Important branches are the **bronchial, esophageal, and posterior intercostal arteries**
 - Passes through the **aortic hiatus** (with the thoracic duct) at the T12 vertebral level to become the abdominal aorta
- **Esophagus**
 - Lies immediately posterior to the left primary bronchus and the **left atrium**, forming an important radiological relationship
 - Covered by the **anterior and posterior esophageal plexuses** which are derived from the left and right vagus nerves, respectively
 - Passes through the **esophageal hiatus** (with the vagal nerve trunks) at the T10 vertebral level
 - Is constricted (1) at its origin from the pharynx, (2) posterior to the arch of the aorta, (3) posterior to the left primary bronchus, and (4) at the esophageal hiatus of the diaphragm.
- **Thoracic duct**
 - Lies posterior to the esophagus and between the thoracic aorta and azygos vein
 - Ascends the posterior and superior mediastina and drains into the junction of the left subclavian and internal jugular veins
 - Arises from the cisterna chyli in the abdomen (at vertebral level L1) and enters the mediastinum through the **aortic hiatus** of the diaphragm
- **Azygos system of veins**
 - Drains the posterior and thoracic lateral wall
 - Communicates with the inferior vena cava in the abdomen and terminates by arching over the root of the right lung to empty into the **superior vena cava** above the pericardium
 - Forms a **collateral venous circulation** between the inferior and superior vena cava

Middle Mediastinum

The middle mediastinum contains the heart and great vessels and pericardium and will be discussed later.

Superior Mediastinum

The **superior mediastinum** (Figure III-2-22) is located between the manubrium of the sternum, anteriorly, and the thoracic vertebrae 1-4, posteriorly. As with all mediastina, the parietal pleura and the lungs form the lateral boundary. The thoracic inlet connects superiorly with the neck and the horizontal plane through the sternal angle forms the inferior boundary.

- The superior mediastinum contains the thymus, great arteries and veins associated with the upper aspect of the heart, trachea, and esophagus.
- The vagus and phrenic nerves and the thoracic duct (Figure III-2-23) also course through the mediastinum.
- Note that the pulmonary trunk and arteries are located completely in the middle mediastinum and are not found in the superior mediastinum.

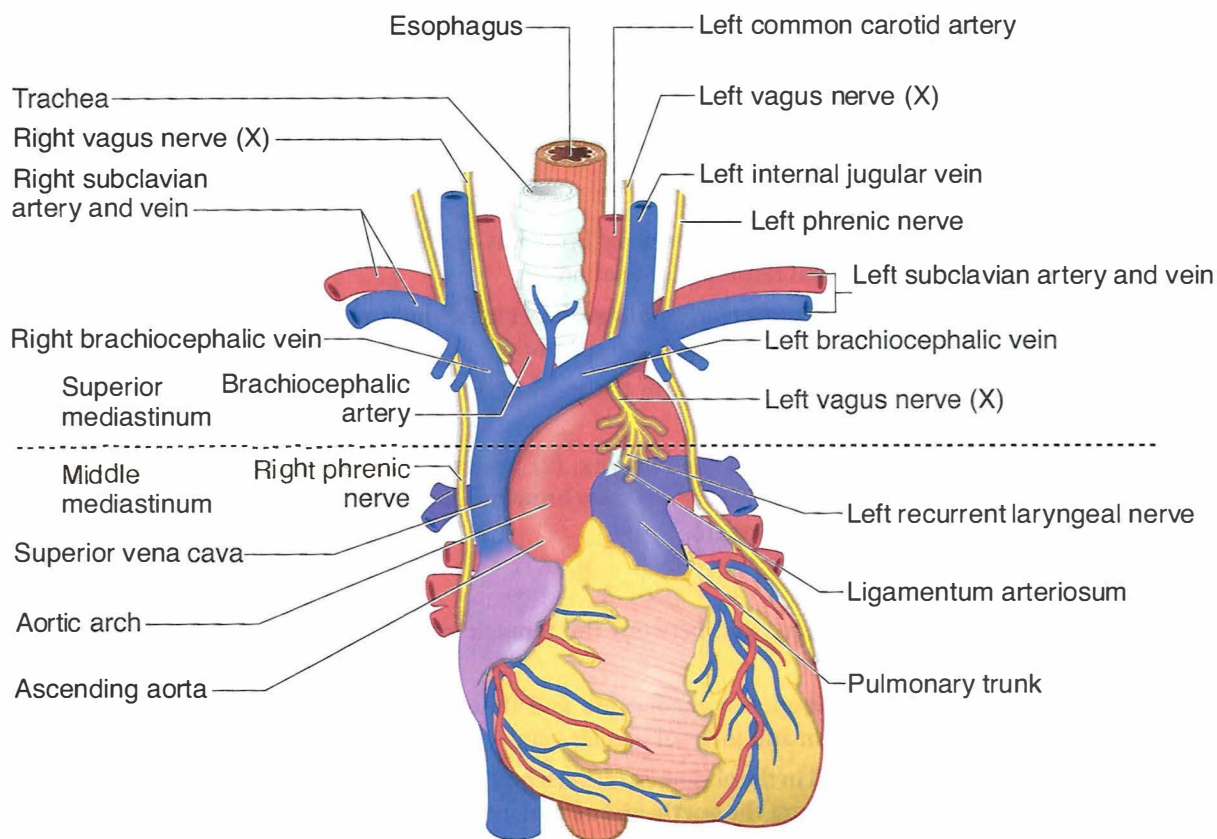

Figure III-2-23. Structures of the Mediastinum

The relationships of these structures in the superior mediastinum are best visualized in a **ventral to dorsal** orientation between the sternum anteriorly and the vertebrae posteriorly:

- **Thymus:** Located posterior to the manubrium, usually atrophies in the adult and remains as fatty tissue
- **Right and left brachiocephalic veins:** Right vein descends almost vertically and the left vein obliquely crosses the superior mediastinum posterior to the thymic remnants.
 - The 2 veins join to form the **superior vena cava** posterior to the **right first costal cartilage**.
 - The superior vena cava descends and drains into the right atrium **deep to the right third costal cartilage**.
- **Aortic arch and its 3 branches:** Aortic arch begins and ends at the plane of the sternal angle and is located just **inferior** to the left brachiocephalic vein. As a very important radiological landmark, the origins of the 3 branches of the aortic arch (**brachiocephalic, left common carotid, and left subclavian**) are directly **posterior** to the left brachiocephalic vein.
- **Trachea:** Lies posterior to the aortic arch and bifurcates at the level of T4 vertebra to form the right and left primary bronchi. The **carina** is an internal projection of cartilage at the bifurcation.
- **Esophagus:** Lies posterior to the trachea and courses posterior to the left primary bronchus to enter the posterior mediastinum

In addition to these structures, the superior mediastinum also contains the **right and left vagus** and **phrenic nerves** and the superior end of the **thoracic duct**.

Vagus nerves

- Right and left vagus nerves contribute to the pulmonary and cardiac plexuses.
- In the neck, the right vagus nerve gives rise to the **right recurrent laryngeal nerve**, which passes under the right subclavian artery to ascend in the groove between the esophagus and the trachea to reach the larynx. **Note:** The right recurrent laryngeal nerve is not in the mediastinum.
- The left vagus nerve gives rise to the **left recurrent laryngeal nerve** in the superior mediastinum, which passes under the aortic arch and ligamentum arteriosum to ascend to the larynx (Figure III-2-23).

Thoracic duct

The thoracic duct is the largest lymphatic channel in the body. It returns lymph to the venous circulation at the junction of the left internal jugular vein and the left subclavian vein.

Phrenic nerves

Phrenic nerves arise from the ventral rami of **cervical nerves 3, 4, and 5**. The nerves are the sole motor supply of the diaphragm and convey sensory information from the central portion of both the superior and inferior portions of the diaphragm and parietal pleura. Both phrenic nerves pass through the middle mediastinum lateral between the fibrous pericardium and pleura, and anterior to the root of the lung.

Clinical Correlate

The **left recurrent laryngeal nerve** (Figure III-2-23) curves under the aortic arch distal to the ligamentum arteriosum where it may be damaged by pathology (e.g., malignancy or aneurysm of the aortic arch), resulting in paralysis of the left vocal folds. The right laryngeal nerve is not affected because it arises from the right vagus nerve in the root of the neck and passes under the subclavian artery.

Either the right or the left recurrent laryngeal nerve may be lesioned with thyroid gland surgery.

Coarctation of the Aorta

Coarctation of the aorta is a narrowing of the aorta distal to the origin of the left subclavian artery. Two types are usually identified based on if the constriction is found proximal or distal to the opening of the ductus arteriosus (DA).

- **Preductal coarctation** (infantile type) is less common and occurs proximal to the DA (Figure III-2-24A). The DA usually remains patent and provides blood flow via the DA to the descending aorta and the lower parts of the body.
- **Postductal coarctation** (adult type) is more common and occurs distal to the DA (Figure III-2-24B). In postductal coarctation, the DA usually closes and obliterates.
 - This results in the intercostal arteries providing collateral circulation between the internal thoracic artery and the thoracic aorta to provide blood supply to the lower parts of the body (Figure III-2-24C).
 - These patients will be hypertensive in the upper body (head, neck, and upper limbs) and hypotensive with weak pulses in the lower limbs.
 - Enlargement of the intercostal arteries results in **costal notching** on the lower border of the ribs, evident in imaging.

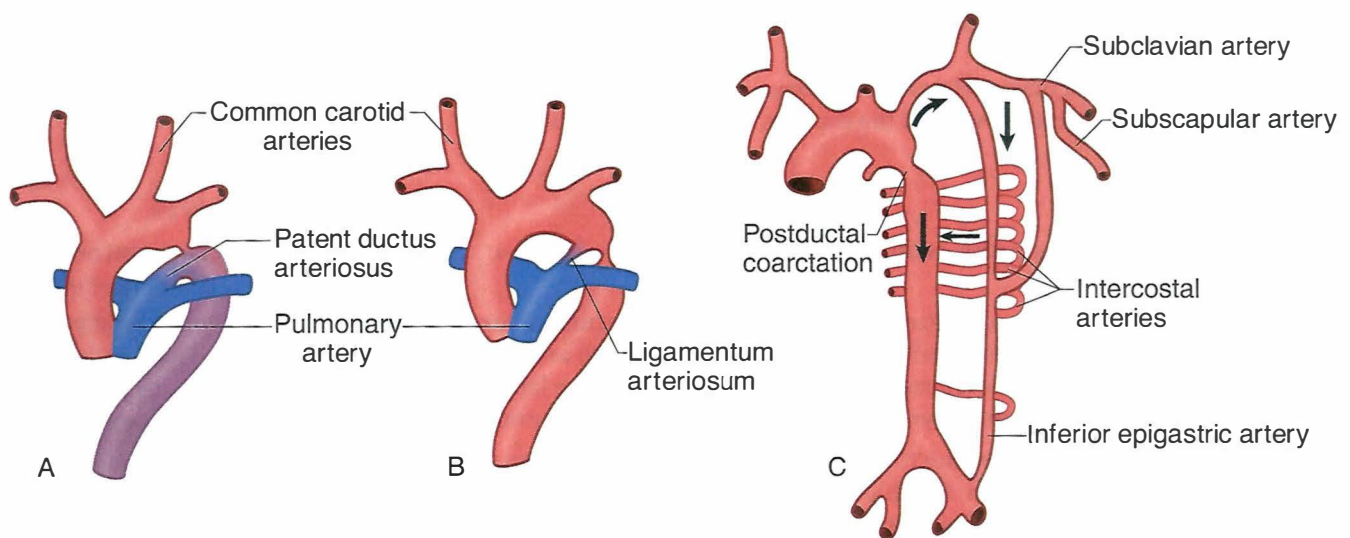

Figure III-2-24. Coarctation of the Aorta: (A) Preductal; (B) Postductal; (C) Collateral Circulation

Middle Mediastinum

The middle mediastinum contains the pericardium, the heart, parts of the great vessels, and the phrenic nerves.

Pericardium

The pericardium (Figure III-2-25) is the serous sac covering the heart and is the only one of the 3 serous membranes that has 3 layers: an outer **fibrous layer** and a double-layered **parietal and visceral serous** layers.

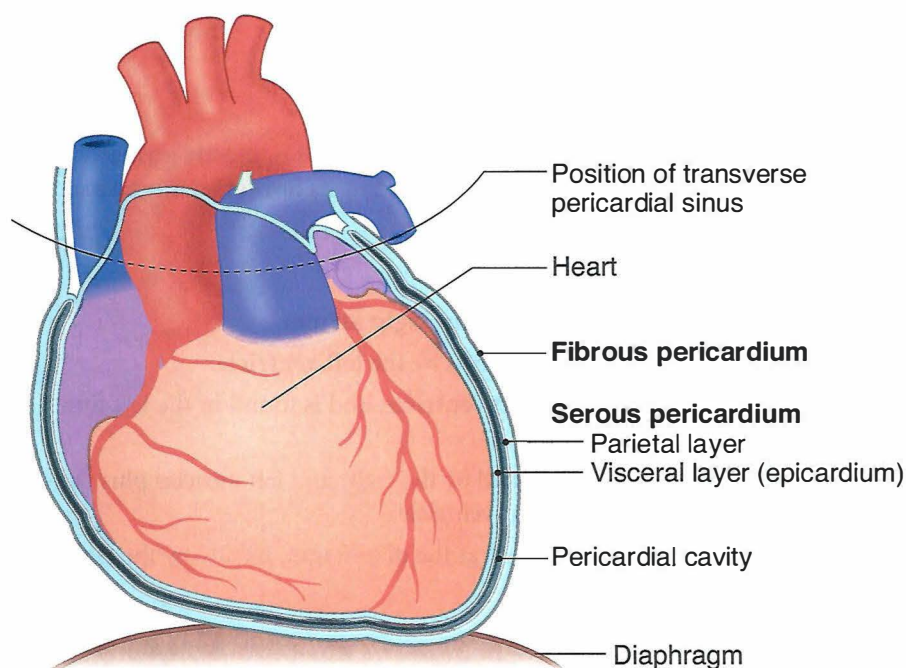

Figure III-2-25. Layers of the Pericardium

The **fibrous pericardium** surrounds the entire heart and the great vessels at the upper aspect of the heart. It is firmly attached below to the central tendon of the diaphragm and superiorly to the adventitia of the great vessels at the plane of the sternal angle (level of the second rib). The fibrous pericardium is very strong and maintains the position of the heart within the middle mediastinum.

The **serous pericardium** is double-layered and formed by the outer **parietal layer** that lines the inner aspect of the fibrous pericardium and the inner **visceral layer** (epicardium) that covers the surface of the heart. The reflection between these 2 serous layers is at the base of the great vessels.

The **pericardial cavity** is the potential space between the parietal and visceral layers containing a small amount of serous fluid that allows free movement of the beating heart. The pericardial cavity is expanded to form 2 sinuses:

- The **transverse pericardial sinus** is a space posterior to the ascending aorta and pulmonary trunk and anterior to the superior vena cava and pulmonary veins. Note that it separates the great arteries from the great veins. The transverse sinus is useful in cardiac surgery to allow isolation of the aorta and pulmonary trunk.
- The **oblique pericardial sinus** is the blind, inverted, U-shaped space posterior to the heart and bounded by reflection of serous pericardium around the 4 pulmonary veins and the inferior vena cava as they enter the heart.

Clinical Correlate

Cardiac tamponade is the pathological accumulation of fluids (serous or blood) within the pericardial cavity.

The fluid compresses the heart and restricts venous filling during diastole and reduces cardiac output. A

pericardiocentesis is performed with a needle at the **left infrasternal angle** through the cardiac notch of the left lung to remove the fluid.

HEART

External Features of the Heart

The heart lies obliquely within the middle mediastinum, mostly posterior to the sternum. Externally, the heart can be described by its **borders** and **surfaces**.

Borders of the heart (Figure III-2-26)

- The **right border** is formed by the **right atrium**.
- The **left border** is mainly formed by the **left ventricle**.
- The **apex** is the tip of the **left ventricle**, and is found in the left fifth intercostal space.
- The superior border is formed by the right and left auricles plus the conus arteriosus of the right ventricle.
- The inferior border is formed at the diaphragm, mostly by the right ventricle.

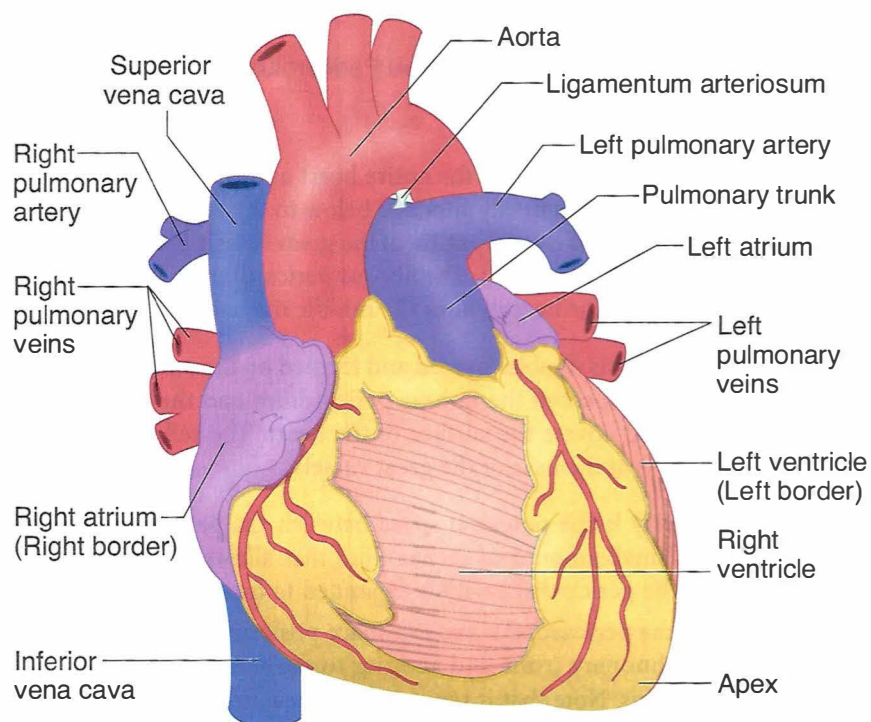

Figure III-2-26. Sternocostal View of the Heart

Surfaces of the heart (Figure III-2-27)

- The **anterior (sternocostal)** surface is formed primarily by the **right ventricle**.
- The **posterior surface** is formed primarily by the **left atrium**.
- The **diaphragmatic surface** is formed primarily by the **left ventricle**.

Sulci of the heart (Figure III-2-27)

There are 3 main sulci (**coronary** and the **anterior and posterior interventricular**) that course on the surfaces of the heart and contain the major vessels of the heart and epicardial fat.

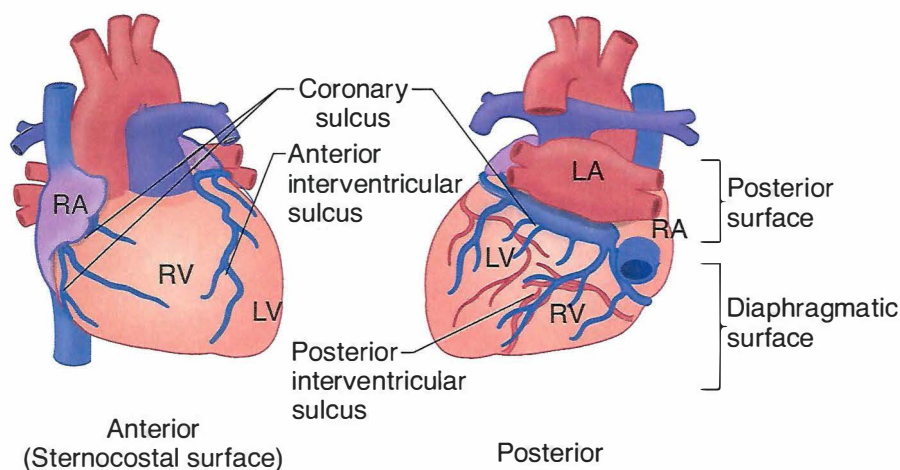

Figure III-2-27. Surfaces of Heart with Sulci

Surface projections

Surface projections of the heart may be traced on the anterior chest wall (Figure III-2-28).

- The **upper right** aspect of the heart is deep to the **third right costal cartilage**.
- The **lower right** aspect of the heart is deep to the **sixth right costal cartilage**.
- The **upper left** aspect of the heart is deep to the **left second costal cartilage**.
- The **apex** of the heart is in the **left fifth intercostal space** at the midclavicular line.
- The **right border** extends between the margin of the third right costal cartilage to the sixth right costal cartilage just to the right of the sternum.
- The **left border** extends between the fifth left intercostal space to the second left costal cartilage.
- The **inferior border** extends from the sixth right costal cartilage to the fifth left intercostal space at the midclavicular line.
- The **superior border** extends from the inferior margin of the second left costal cartilage to the superior margin of the third right costal cartilage.

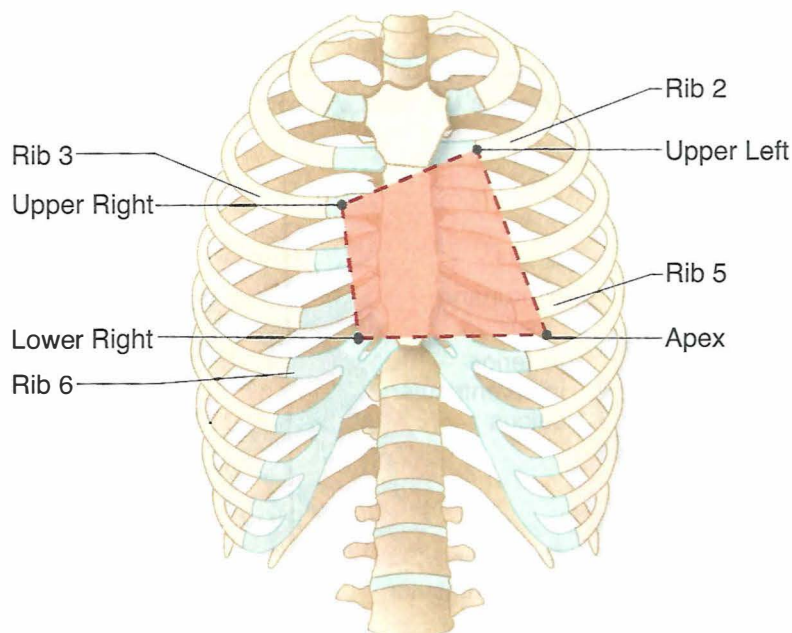

Figure III-2-28. Surface Projections of the Heart

Internal Features of the Heart

Chambers of the Heart

1. Right atrium

The right atrium (Figure III-2-29) receives venous blood from the entire body with the exception of blood from the pulmonary veins.

- **Auricle**

The auricle is derived from the fetal atrium; it has rough myocardium known as pectinate muscles.

- **Sinus Venarum**

The sinus venarum is the smooth-walled portion of the atrium, which receives blood from the superior and inferior venae cavae. It developed from the **right sinus venosus**.

- **Crista Terminalis**

The crista terminalis is the vertical ridge that separates the smooth from the rough portion (pectinate muscles) of the right atrium; it extends longitudinally from the superior vena cava to the inferior vena cava. The **SA node** is in the upper part of the crista terminalis.

- **Fossa Ovalis**

The fossa ovalis is the remnant of the foramen ovale, an opening in the interatrial septum which allows blood entering the right atrium from the inferior vena cava to pass directly to the left side of the heart.

- **Tricuspid Valve**

The right AV (tricuspid) valve communicates with the right ventricle.

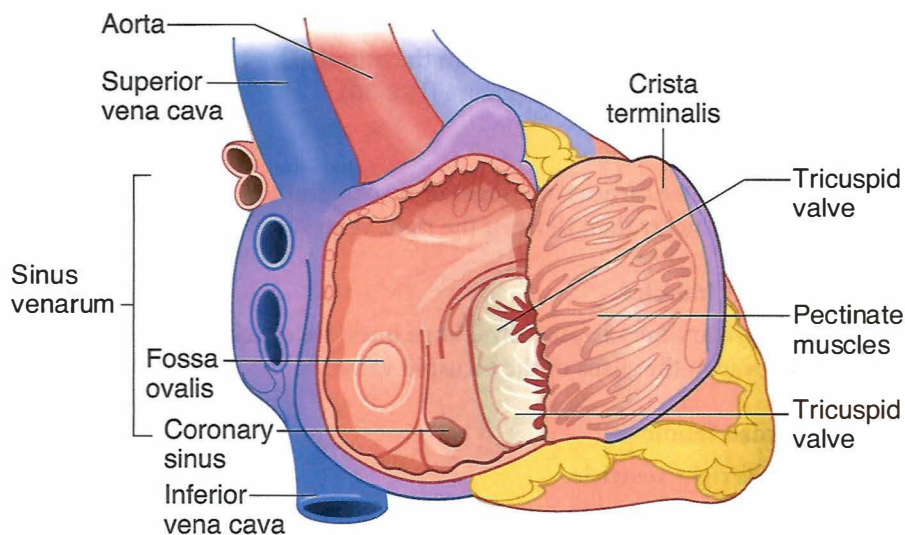

Figure III-2-29. Inside the Right Atrium

2. Left atrium

The left atrium receives oxygenated blood from the lungs via the pulmonary veins. There are 4 openings: the upper right and left and the lower right and left pulmonary veins.

- **Bicuspid Valve**

The left AV orifice is guarded by the mitral (bicuspid) valve; it allows oxygenated blood to pass from the left atrium to the left ventricle.

3. Right ventricle

The right ventricle (Figure III-2-30) receives blood from the right atrium via the tricuspid valve; outflow is to the pulmonary trunk via the pulmonary semilunar valve.

- **Trabeculae Carneae**

The trabeculae carneae are ridges of myocardium in the ventricular wall.

- **Papillary Muscles**

The papillary muscles project into the cavity of the ventricle and attach to cusps of the AV valve by the strands of the chordae tendineae.

- **Chordae Tendineae**

The chordae tendineae are fibrous cords between the papillary muscles and the valve leaflets that control closure of the valve during contraction of the ventricle.

- **Infundibulum**

The infundibulum is the smooth area of the right ventricle leading to the pulmonary valve.

- **Septomarginal Trabecula (moderator band)**

This is a band of cardiac muscle between the interventricular septum and the anterior papillary muscle that conducts part of the cardiac conduction system.

4. Left Ventricle

Blood enters from the left atrium through the mitral valve and is pumped out to the aorta through the aortic valve (Figure III-2-30).

- **Trabeculae Carneae**

The trabeculae carneae are ridges of myocardium in the ventricular wall, normally thicker than those of the right ventricle.

- **Papillary Muscles**

The papillary muscles, usually 2 large ones, are attached by the chordae tendineae to the cusps of the bicuspid valve.

- **Chordae Tendinae**

Same as right ventricle.

- **Aortic Vestibule**

The aortic vestibule leads to the aortic semilunar valve and ascending aorta.

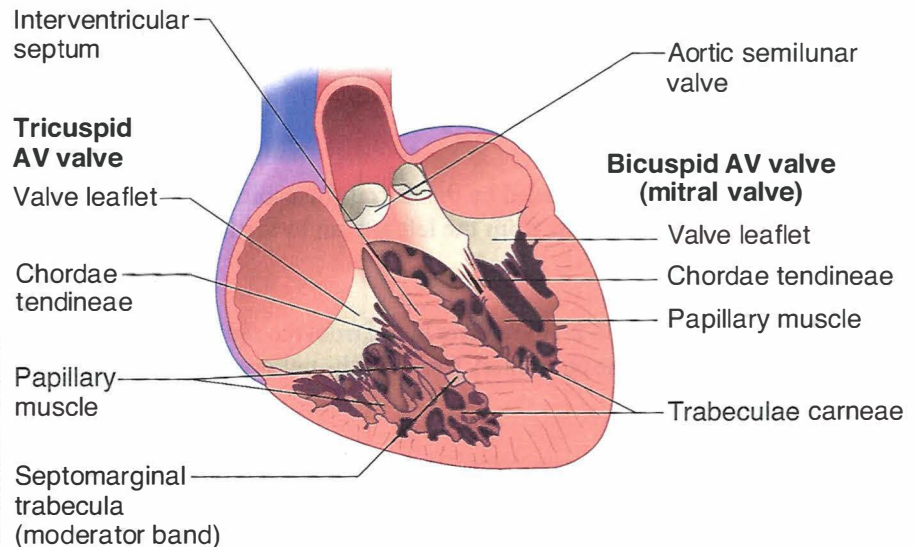

Figure III-2-30. Right and Left Ventricles

Auscultation of Heart Valves

Points of auscultation of the **semilunar valves** (aortic and pulmonary) and the **atrioventricular valves** (tricuspid and mitral or bicuspid) are shown in Figure III-2-31. The first heart sound occurs at the closure of the atrioventricular valves at the beginning of systole and the second heart sound occurs at the closure of the aortic and pulmonary semilunar valves at the end of systole.

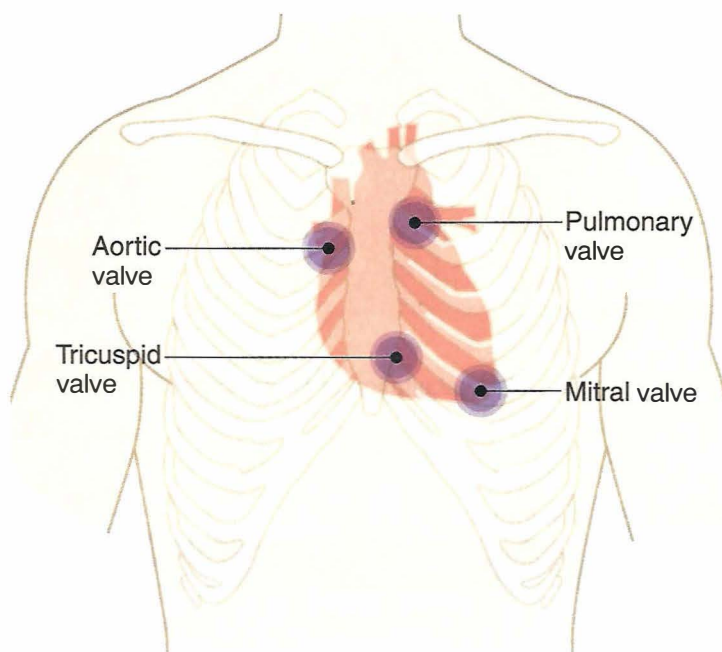

Figure III-2-31. Surface Projections of the Heart

Heart Murmurs

Murmurs in valvular heart disease result when there is **valvular insufficiency or regurgitation** (the valves fail to close completely) or **stenosis** (narrowing of the valves). The **aortic and mitral valves** are more commonly involved in valvular heart disease.

For most of ventricular systole, the mitral valve should be closed and the aortic valve should be open, so that “common **systolic** valvular defects” include **mitral insufficiency** and **aortic stenosis**. For most of ventricular diastole, the mitral valve should be open and the aortic valve should be closed, so that “common **diastolic** valvular defects” include **mitral stenosis** and **aortic insufficiency**.

A heart murmur is heard downstream from the valve. Thus, stenosis is orthograde direction from valve and insufficiency is retrograde direction from valve.

Auscultation sites for mitral and aortic murmurs are shown in Figure III-2-32.

Valves of the Heart

1. Atrioventricular

Right Heart: Tricuspid

Left Heart: Bicuspid

2. Semilunar

Aortic (3 cusps)

Pulmonary (3 cusps)

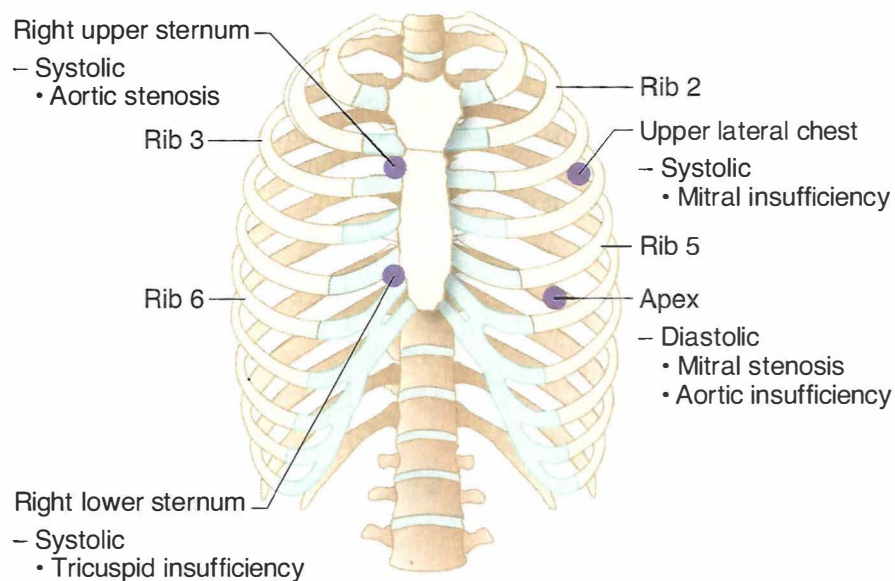

Figure III-2-32. Auscultation of Heart Murmurs

Table III-2-3. Heart Murmurs

	Stenosis	Insufficiency
A-V Valves	Diastolic Murmur	Systolic Murmur
Tricuspid (right)		
Mitral (left)		
Outflow Valves	Systolic Murmur	Diastolic Murmur
Pulmonic (right)		
Aortic (left)		

Arterial Supply of the Heart

The blood supply to the myocardium is provided by branches of the **right and left coronary arteries**. These 2 arteries are the only branches of the ascending aorta and arise from the **right and left aortic sinuses of the ascending aorta**, respectively. Blood flow enters the coronary arteries during diastole.

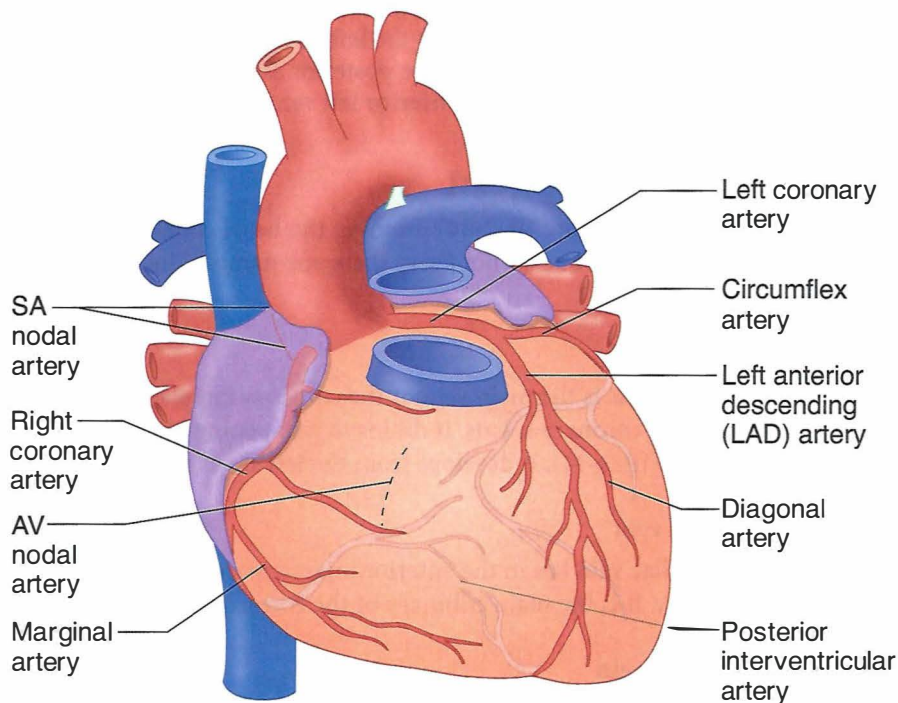

Figure III-2-33. Arterial Supply to the Heart

Right coronary artery

The **right coronary artery** (Figure III-2-33) courses in the coronary sulcus and supplies major parts of the right atrium and the right ventricle.

The branches of the right coronary include the following:

- **Sinoatrial (SA) nodal artery:** One of the first branches of the right coronary, it encircles the base of the superior vena cava to supply the **SA node**.
- **Atrioventricular (AV) nodal artery:** It arises from the distal end of the right coronary artery as it forms the posterior interventricular artery and penetrates the interatrial septum to supply the **AV node**.
- **Posterior interventricular artery:** It is the terminal distribution of the right coronary artery and courses in the posterior interventricular sulcus to supply parts of the right and left ventricles and, importantly, **the posterior third** of the interventricular septum.

Left coronary artery

The **left coronary artery** (Figure III-2-33) travels a short course between the left auricle and ventricle, and divides into 2 branches: **anterior interventricular or left anterior descending (LAD) artery** and **circumflex artery**.

- The **anterior interventricular artery** descends in the anterior interventricular sulcus and provides branches to the (1) **anterior left ventricle wall**, (2) **anterior two-thirds of the interventricular septum**, (3) **bundle of His**, and (4) **apex**. The LAD is the most common site of coronary occlusion.

Clinical Correlate

In myocardial infarction, the left anterior descending artery is obstructed in 50% of cases, the right coronary in 30%, and the circumflex artery in 20% of cases.

- The **circumflex artery** courses around the left border of the heart in the coronary sulcus and supplies (1) the **left border of the heart** via the **marginal branch** and (2) ends on the posterior aspect of the left ventricle and supplies the **posterior-inferior** left ventricular wall.

Venous Drainage of the Heart

The major cardiac veins (Figure III-2-34) draining the heart course in the sulci and accompany the arteries but do not carry the same names. The major veins are the following:

- **Coronary sinus**

The coronary sinus is the main vein of the coronary circulation; it lies in the posterior coronary sulcus. It drains to an opening in the right atrium (Figure III-2-34). It develops from the **left sinus venosus**.

- **Great cardiac vein**

The great cardiac vein lies in the anterior interventricular sulcus with the LAD artery. It is the main tributary of the coronary sinus.

- **Middle cardiac vein**

The middle cardiac vein lies in the posterior interventricular sulcus with the posterior interventricular artery. It joins the coronary sinus.

- **Venae cordis minimae (thebesian veins) and anterior cardiac veins**

The venae cordis minimae and anterior cardiac veins open directly to the chambers of the heart.

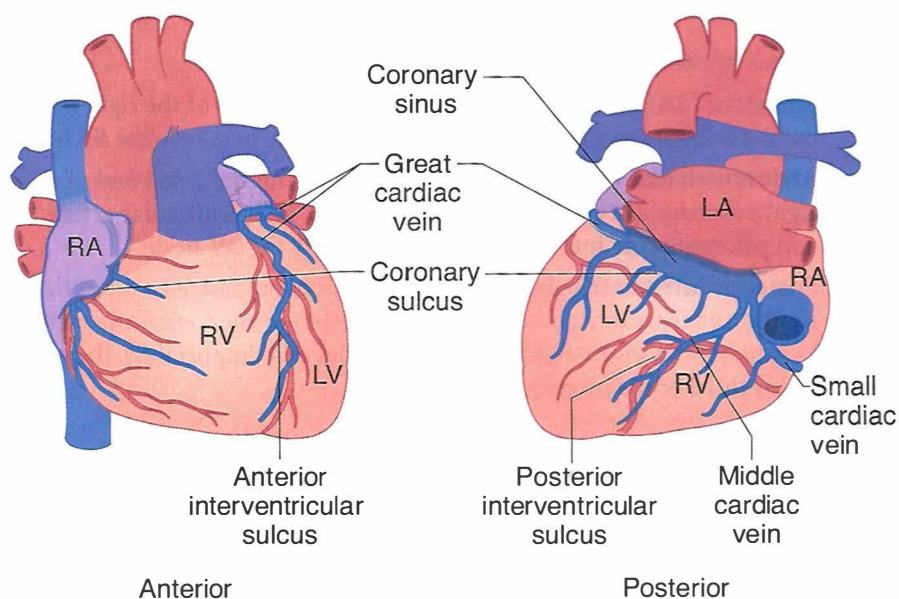

Figure III-2-34. Venous Drainage of the Heart

Conducting System of the Heart

SA node

The SA node initiates the impulse for contraction of heart muscle (and is therefore termed the “pacemaker” of the heart). It is located at the superior end of the crista terminalis, where the superior vena cava enters the right atrium (Figure III-2-35).

The SA node is supplied by the SA nodal branch of the **right coronary artery**.

Impulse production is speeded up by sympathetic nervous stimulation; it is slowed by parasympathetic (vagal) stimulation.

AV node

The AV node receives impulses from the SA node. The AV node is located in the interatrial septum near the opening of the coronary sinus. The AV node slows the impulse so that it reaches the ventricles after it has reached the atria.

The AV node is supplied by the **right coronary artery**.

Bundle of His

The **bundle of His** originates in the AV node. It conducts impulses to the right and left ventricles. It is supplied by the **LAD artery**.

In the right ventricle, the moderator band (septomarginal trabecula) contains the right bundle branch.

Impulses pass from the right and left bundle branches to the papillary muscles and ventricular myocardium.

Innervation

The cardiac plexus is a combination of sympathetic and parasympathetic (vagal) fibers.

- **Sympathetic** stimulation increases the heart rate. Nerves that sense **pain** associated with coronary artery ischemia (angina) follow the **sympathetic pathways** back into spinal cord segments T1–T5.
- **Parasympathetic** stimulation slows the heart rate. Sensory nerves that carry the afferent limb of cardiac **reflexes** travel with the **vagus nerve**.

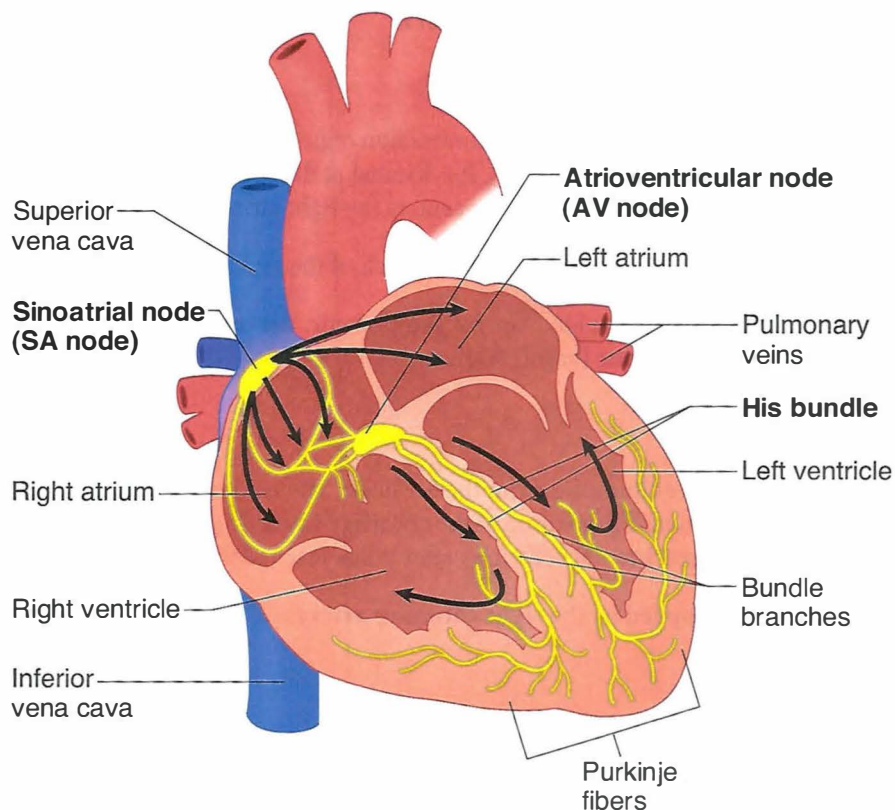

Figure III-2-35. Cardiac Conduction System

DIAPHRAGM

Composition

The diaphragm is composed of a muscular portion and a central tendon. It is dome-shaped, and descends upon contraction of its muscular portion. It is innervated by the **phrenic nerves** that arise from spinal cord segments C3 through C5.

Apertures in the Diaphragm

Caval hiatus

Located to the right of the midline at the level of T8, within the central tendon (Figure III-2-36)

Transmits the inferior vena cava and some branches of the right phrenic nerve

Esophageal hiatus

Located to the left of the midline at the level of T10, within the muscle of the right crus

Transmits the esophagus and the anterior and posterior vagus trunks

Aortic hiatus

Located in the midline at the level of T12, behind the 2 crura. Transmits the aorta and the thoracic duct.

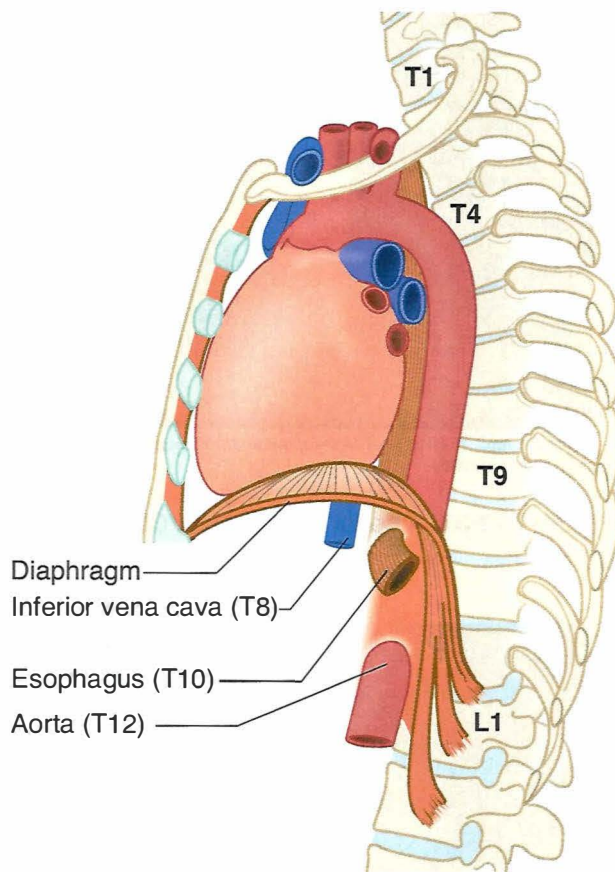

Figure III-2-36. The Diaphragm

The diaphragm is formed by the fusion of tissues from 4 different sources:

1. The septum transversum gives rise to the central tendon of the diaphragm.
2. The pleuroperitoneal membranes give rise to parts of the tendinous portion of the diaphragm.
3. The dorsal mesentery of the esophagus gives rise to the crura of the diaphragm.
4. The body wall contributes muscle to the periphery of the diaphragm.

Clinical Correlate

Pain Referral

Because the innervation to the diaphragm (motor and sensory) is primarily from C3 through C5 spinal nerves, pain arising from the diaphragm (e.g., subphrenic abscess) is referred to these dermatomes in the shoulder region.

Clinical Correlate

A **congenital diaphragmatic hernia** is a herniation of abdominal contents into the pleural cavity due to the failure of the **pleuroperitoneal membranes** to develop properly. The hernia is most commonly found on the left posterolateral side and causes pulmonary hypoplasia.

An **esophageal hiatal hernia** is a herniation of the stomach into the pleural cavity due to an abnormally large esophageal hiatus to the diaphragm. This condition renders the esophagogastric sphincter incompetent so that contents reflux into the esophagus.



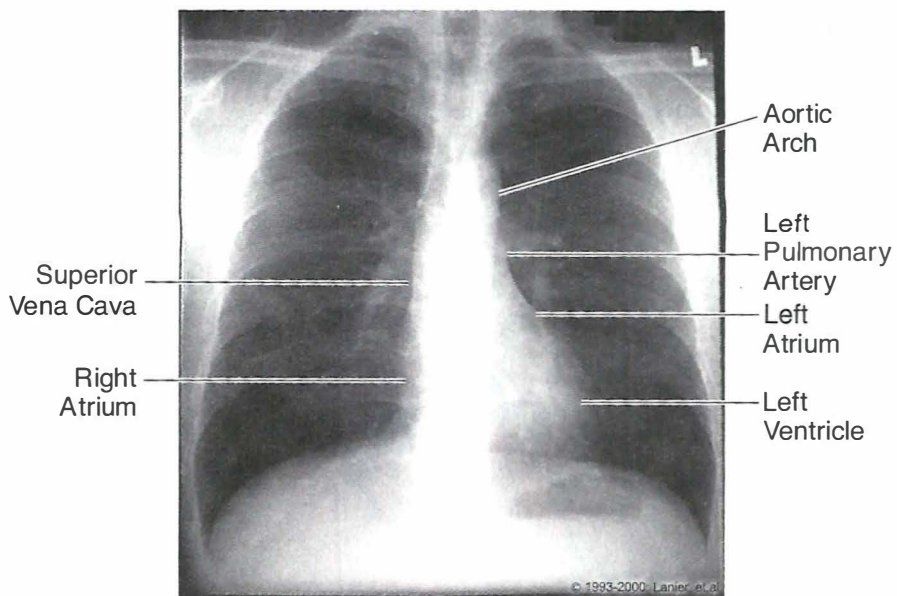

From the IMC, © 2010 DxR Development Group, Inc.
All rights reserved.

Figure III-2-37. Anterior Projection of Chest, Male



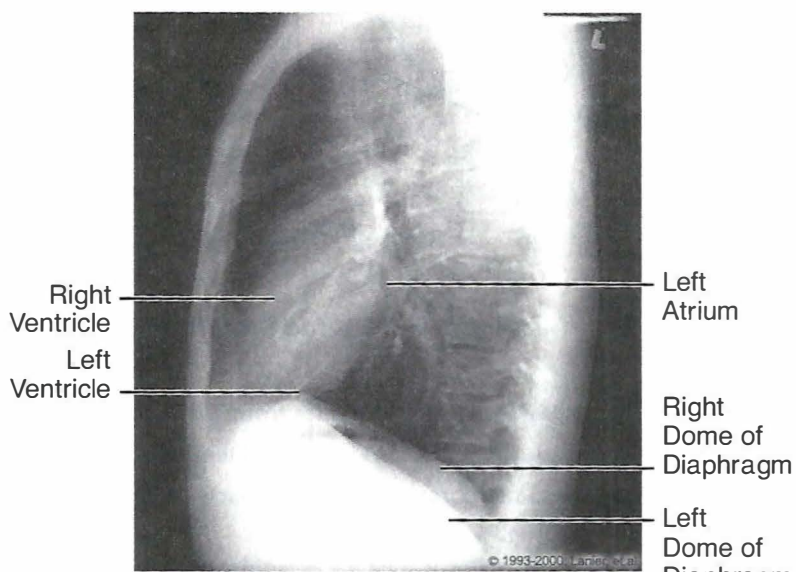

From the IMC, © 2010 DxR Development Group, Inc.
All rights reserved.

Figure III-2-38. Lateral Projection of Chest, Male

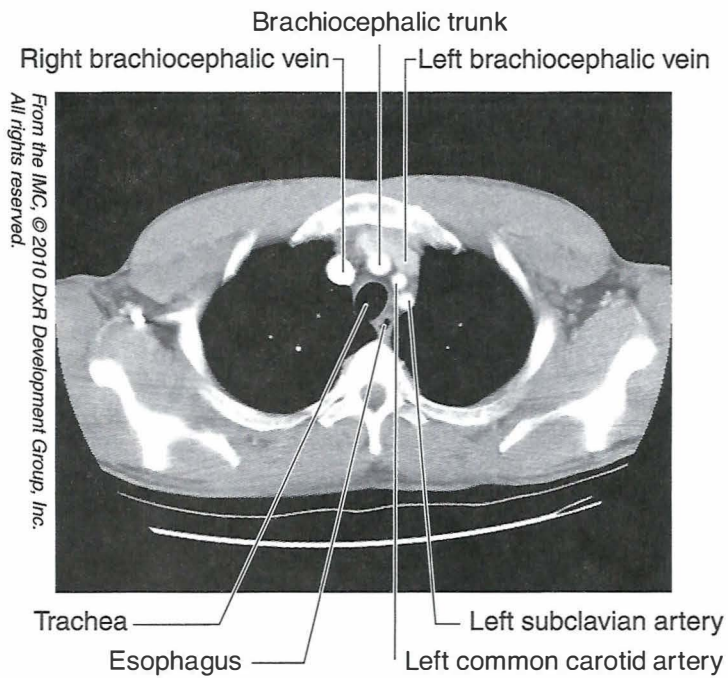

Figure III-2-39. Chest: CT, T2

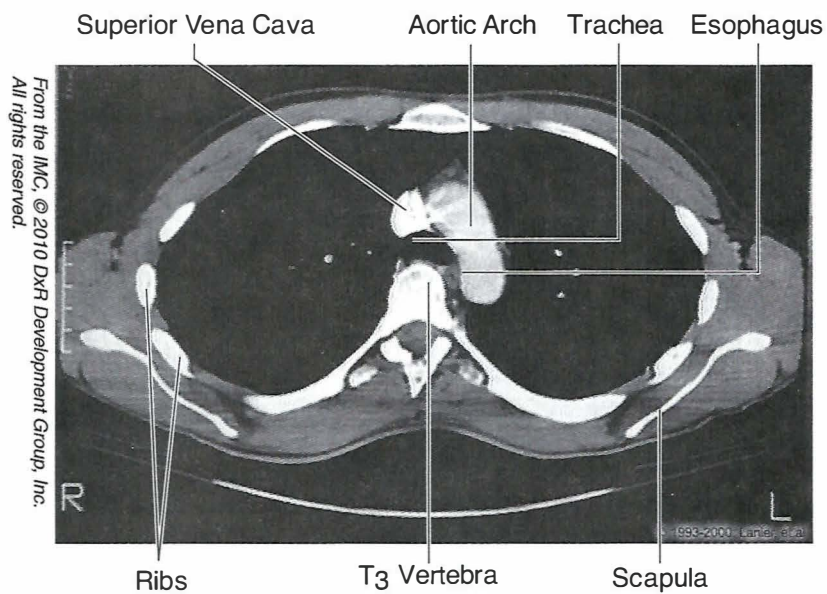

Figure III-2-40. Chest: CT, T3

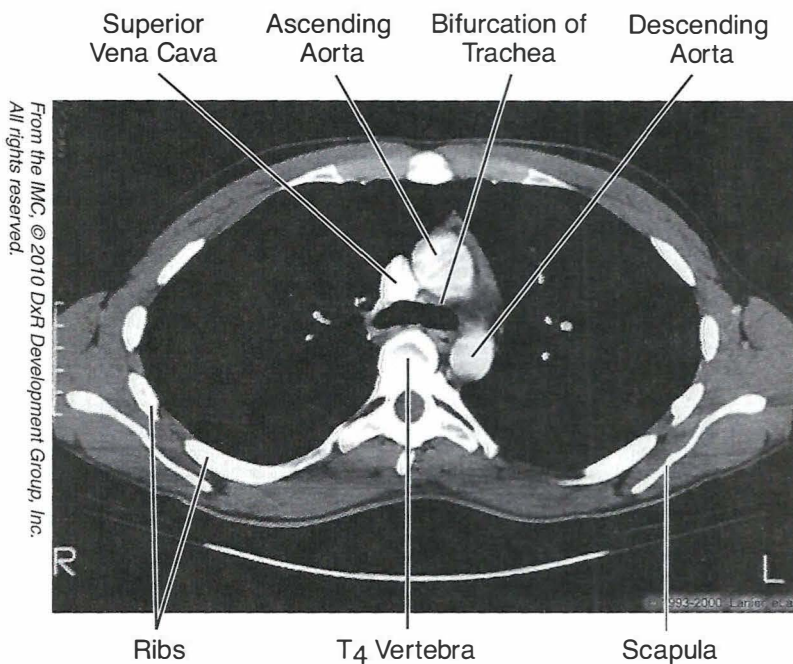

Figure III-2-41. Chest: CT, T4

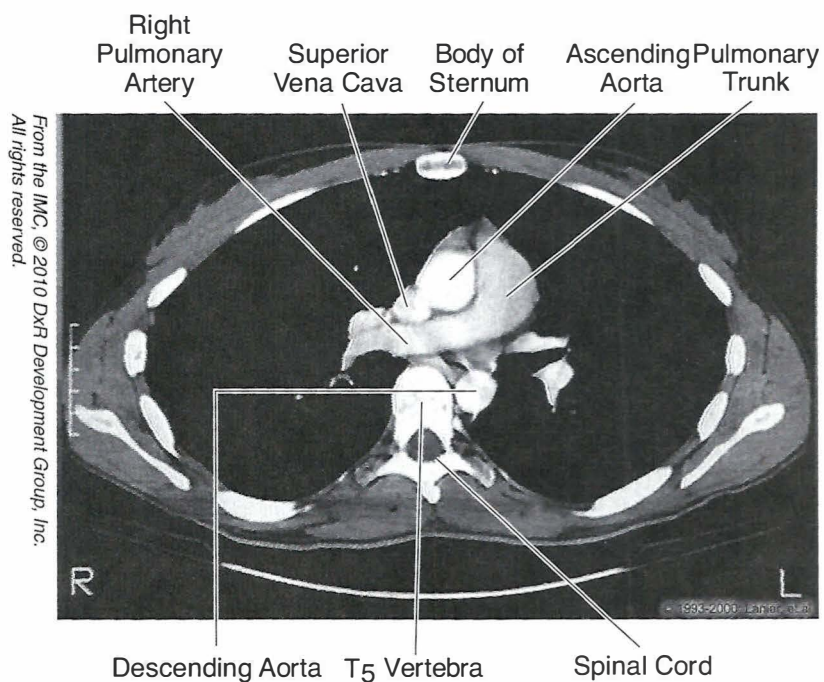

Figure III-2-42. Chest: CT, T5

Copyright Lippincott Williams & Wilkins.
Used with permission.



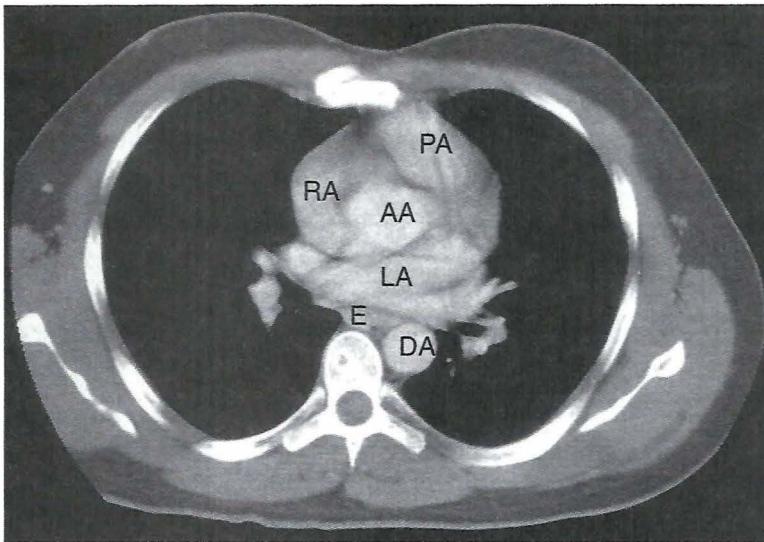

PA = pulmonary artery
RA = right atrium
AA = ascending aorta
LA = left atrium
E = esophagus
DA = descending aorta

Figure III-2-43. Chest: CT, T5



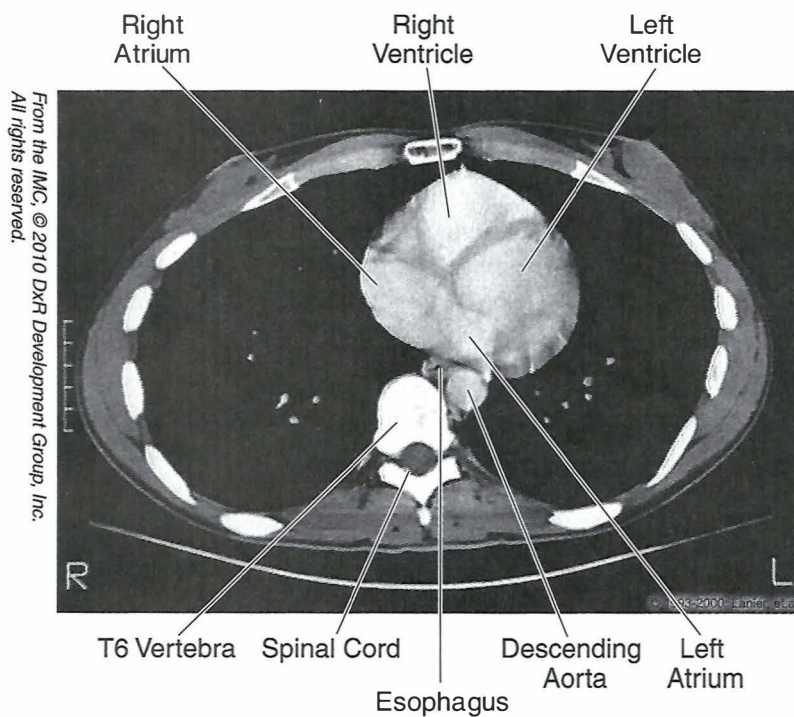

From the IMC, © 2010 DXR Development Group, Inc.
All rights reserved.

Figure III-2-44. Chest: CT, T6

Chapter Summary

- The chest wall is formed by 12 thoracic vertebrae, 12 pairs of ribs, and the sternum. An important landmark on the anterior chest wall is the sternal angle found where the 2nd rib articulates with the sternum.
- The respiratory system develops as an endodermal outgrowth of the foregut. The tracheoesophageal septum separates the lung buds from the foregut. Improper development of this septum will produce an abnormal communication between the trachea and esophagus, a tracheoesophageal fistula.
- The lungs are surrounded by the pleura, which is divided into the parietal pleura lining, the inner surface of the thoracic cavity, and the visceral pleura that is attached to the surface of the lung. Between these 2 layers is the pleural cavity containing a small amount of serous fluid. The lungs demonstrate costal, mediastinal, and diaphragmatic surfaces and an apex that projects through the thoracic inlet into the root of the neck. Oblique and horizontal fissures divide the lungs into lobes.
- Heart development begins with the formation of a primitive heart tube, which develops from the lateral plate mesoderm in the third week. The arterial end of the heart tube is called the truncus arteriosus and will develop into the aorta and pulmonary trunk. The sinus venosus at the venous end of the heart tube will develop into the coronary sinus and the smooth part of the right atrium. The primitive atrial and ventricle chambers divide into right and left chambers following development of interatrial and interventricular septae. Ventricular septal defects result from failure of the membranous septum to develop. Failure of the foramen ovale to close at birth results in atrial septal defects. Fetal circulation involves 3 shunts: ductus venosus, ductus arteriosus, and the foramen ovale. After birth these shunts shut down following changes in the circulatory system.
- The thoracic cavity is divided into the superior mediastinum above the plane of the sternal angle and the inferior mediastinum (anterior, middle, and posterior mediastina) below that sternal plane. The superior mediastinum contains the superior vena cava, aortic arch and its branches, trachea, esophagus, thoracic duct, and the vagus and phrenic nerves. The anterior mediastinum is anterior to the heart and contains remnants of the thymus. The middle mediastinum contains the heart and great vessels and the posterior mediastinum containing the thoracic aorta, esophagus, thoracic duct, azygos veins, and vagus nerve. The inferior vena cava passes through the diaphragm at the caval hiatus at the level of the 8th thoracic vertebra, the esophagus through the esophageal hiatus at the 10th thoracic vertebra, and the aorta course through the aortic hiatus at the level of the 12th thoracic vertebra.
- Covering the heart is the pericardium formed by an outer, tough fibrous layer and a doubled-layered serous membrane divided into parietal and visceral layers. The pericardial cavity is located between these 2 serous layers and includes the transverse and oblique pericardial sinuses.

(Continued)

Chapter Summary

- The external surface of the heart consists of several borders: the right border formed by the right atrium, the left border formed by the left ventricle, the base formed by the 2 atria, and the apex at the tip of the left ventricle. The anterior surface is formed by the right ventricle, the posterior surface formed mainly by the left atrium, and a diaphragmatic surface is formed primarily by the left ventricle.
- Arterial supply to the heart muscle is provided by the right and left coronary arteries, which are branches of the ascending aorta. The right coronary artery supplies the right atrium, the right ventricle, the sinoatrial and atrioventricular nodes, and parts of the left atrium and left ventricle. The distal branch of the right coronary artery is the posterior interventricular artery that supplies, in part, the posterior aspect of the interventricular septum.
- The left coronary artery supplies most of the left ventricle, the left atrium, and the anterior part of the interventricular septum. The 2 main branches of the left coronary artery are the anterior interventricular artery and the circumflex artery.
- Venous drainage of the heart is provided primarily by the great cardiac and middle cardiac veins and the coronary sinus, which drains into the right atrium.
- Sympathetic innervation increases the heart rate while the parasympathetics slows the heart rate. These autonomic fibers fire upon the conducting system of the heart.
 - The sinoatrial node initiates the impulse for cardiac contraction.
 - The atrioventricular node receives the impulse from the sinoatrial node and transmits that impulse to the ventricles through the bundle of His. The bundle divides into the right and left bundle branches and Purkinje fibers to the 2 ventricles.

ANTERIOR ABDOMINAL WALL

Surface Anatomy

Linea Alba

The linea alba is a shallow groove that runs vertically in the median plane from the xiphoid to the pubis. It separates the right and left rectus abdominis muscles. The components of the rectus sheath intersect at the linea alba.

Linea Semilunaris

The linea semilunaris is a curved line defining the lateral border of the rectus abdominis, a bilateral feature.

Planes and Regions

The anterior abdominal wall is divided into 9 regions separated by several planes and lines (Figure III-3-1).

Subcostal plane

The subcostal plane (horizontal) passes through the inferior margins of the 10th costal cartilages at the level of the third lumbar vertebra.

Transpyloric plane

The transpyloric plane passes through the L1 vertebra, being half the distance between the pubis and the jugular notch. The plane passes through several important abdominal landmarks useful for radiology: pylorus of the stomach (variable), fundus of gallbladder, neck and body of the pancreas, hila of kidneys, first part of the duodenum, and origin of the superior mesenteric artery

Midclavicular lines

The midclavicular lines (vertical) are the 2 planes that pass from the midpoint of the clavicle to the midpoint of the inguinal ligament on each side.

RH: right hypochondrium
LH: left hypochondrium
RL: right lumbar
LL: left lumbar
RI: right inguinal
LI: left inguinal

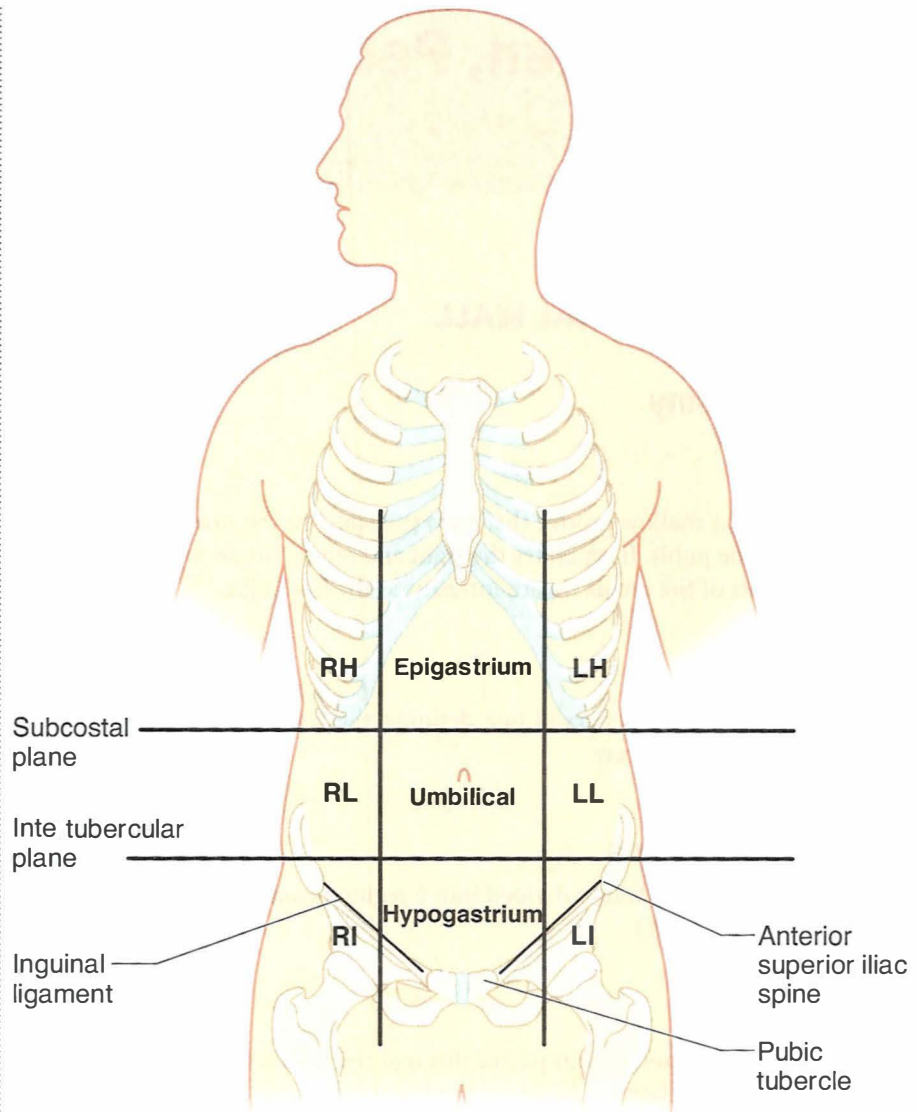

Figure III-3-1. Regions and Planes of the Abdomen

In A Nutshell

Layers of the anterior abdominal wall

1. Skin
2. Superficial fascia
 - a. Camper (fatty)
 - b. Scarpa (fibrous)
3. External oblique
4. Internal oblique
5. Transversus abdominis
6. Transversalis fascia
7. Extraperitoneal
8. Parietal peritoneum

MUSCLES AND FASCIAE OF ANTERIOR BODY WALL

The anterolateral abdominal body wall is a multilayer of fat, fasciae, and muscles (with their aponeuroses) that support and protect the abdominal contents. Three flat abdominal muscles are arranged in layers and the rectus abdominis is oriented vertically adjacent to the midline, extending between the costal margin and the pubis. Abdominal muscles are important in respiration, defecation, micturition, childbirth, etc. The layers of tissue that make up the abdominal wall are described superficial to deep.

Layers of Anterior Abdominal Wall

Skin

Superficial fascia: The superficial fascia of the anterior abdominal wall below the umbilicus consists of 2 layers:

- **Camper** (fatty) fascia is the outer, subcutaneous layer of superficial fascia that is variable in thickness owing to the presence of fat.
- **Scarpa** (membranous) fascia is the deeper layer of superficial fascia devoid of fat. It is continuous into the perineum with various perineal fascial layers (Colles' fascia, dartos fascia of the scrotum, superficial fascia of the clitoris or penis).

Muscles

External abdominal oblique muscle and aponeurosis (Figure III-3-2): This is the most superficial of the 3 flat muscles of the abdominal wall. Its contributions to the abdominal wall and inguinal region are the following:

- **Inguinal ligament** is the inferior rolled under aponeurotic fibers of the external oblique that extend between the anterior superior iliac spine and the pubic tubercle. Medially, the fibers of the inguinal ligament form a flattened, horizontal shelf called the **lacunar ligament** that attaches deeply to the pectineal line of the pubis and continues as the pectineal ligament. Lacunar ligament forms the medial border of a femoral hernia.
- **Superficial inguinal ring** is a vertical triangular cleft in the external oblique aponeurosis that represents the medial opening of the inguinal canal just superior and lateral to the pubic tubercle. It transmits the structures of the female and male inguinal canals.
- **External spermatic fascia** is the outer layer of the 3 coverings of the spermatic cord formed at the superficial inguinal ring in males.
- **Rectus sheath:** The external aponeuroses contribute to the layers of the rectus sheath.

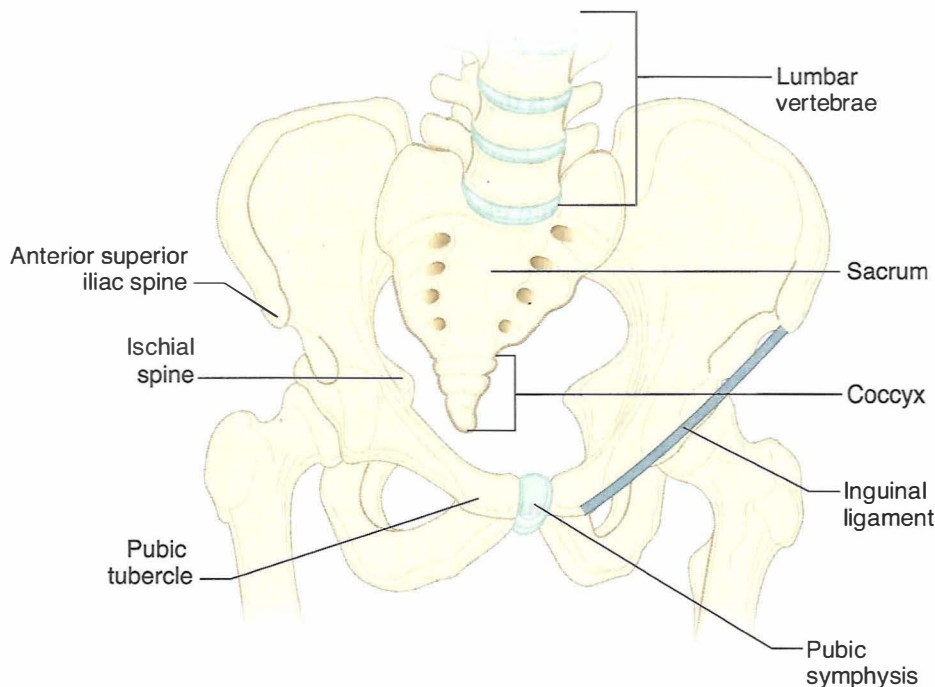

Figure III-3-1A. Osteology of the Abdominopelvic Cavity

Internal abdominal oblique muscle and aponeurosis: This middle layer of the 3 flat muscles originates, in part, from the lateral two-thirds of the inguinal ligament. The internal oblique fibers course medially and arch over the inguinal canal in parallel with the arching fibers of the transversus abdominis muscle. The contributions of the internal abdominal oblique to the abdominal wall and inguinal region are the following:

Conjoint tendon (falx inguinalis) is formed by the combined arching fibers of the internal oblique and the transversus abdominis muscles that insert on the pubic crest posterior to the superficial inguinal ring.

Rectus sheath: The internal aponeuroses contribute to the layers of the rectus sheath.

Cremasteric muscle and fascia represent the middle layer of the spermatic fascia covering the spermatic cord and testis in the male. It forms in the inguinal canal.

Transversus abdominis muscle and aponeurosis: This is the deepest of the flat muscles. The transversus muscle originates, in part, from the lateral one-third of the inguinal ligament and arches over the inguinal canal with the internal oblique fibers to contribute to the **conjoint tendon**. The aponeuroses of the transversus muscle also contribute to the layers of the rectus sheath. Note that it does not contribute to any of the layers of the spermatic fasciae.

Abdominopelvic Fasciae and Peritoneum

Transversalis fascia: This fascia forms a continuous lining of the entire abdominopelvic cavity. Its contributions to the inguinal region include the following (Figure III-3-2):

- **Deep inguinal ring** is formed by an outpouching of the transversalis fascia immediately above the midpoint of the inguinal ligament and represents the lateral and deep opening of the inguinal canal. The **inferior epigastric vessels** are **medial** to the deep ring.
- **Internal spermatic fascia** is the deepest of the coverings of the spermatic cord formed at the deep ring in the male.
- **Femoral sheath** is an inferior extension of the transversalis fascia deep to the inguinal ligament into the thigh containing the femoral artery and vein and the femoral canal (site of femoral hernia).
- **Rectus sheath:** The transversalis fascia contributes to the posterior layer of the rectus sheath.

Extraperitoneal connective tissue: This is a thin layer of loose connective tissue and fat surrounding the abdominopelvic cavity, being most prominent around the kidneys. The **gonads** develop from the urogenital ridge within this layer.

Parietal peritoneum: This is the outer serous membrane that lines the abdominopelvic cavity.

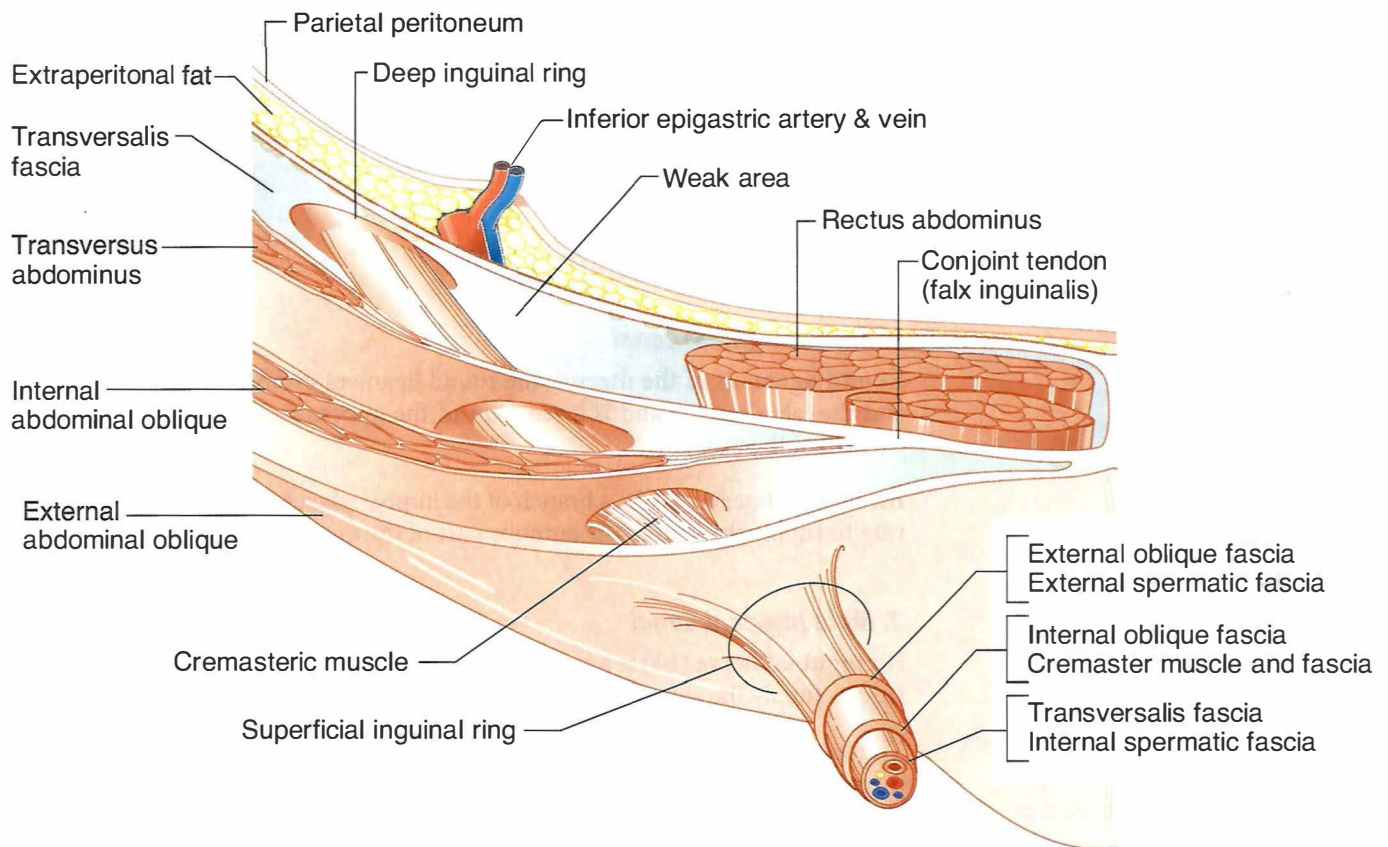

Figure III-3-2. Layers of Anterolateral Abdominal Wall and Inguinal Canal

Nerves, Blood Vessels, and Lymphatics of Abdominal Wall

Innervation of the skin and musculature of the anterior abdominal wall is via branches of the ventral primary rami of the lower 6 thoracic spinal nerves (includes the subcostal nerve), plus the iliohypogastric and ilioinguinal branches of the ventral primary rami of L1.

The major **arterial blood supply** to the anterior wall is derived from the superior epigastric branch of the internal thoracic artery, as well as the inferior epigastric and the deep circumflex iliac branches of the external iliac artery.

Venous drainage from the anterior wall is to the superficial epigastric, the lateral thoracic veins superiorly and the great saphenous vein inferiorly.

Lymph drainage from tissues of the anterior wall is to axillary nodes superiorly and to superficial inguinal nodes inferiorly.

INGUINAL REGION AND CANAL

The **inguinal canal** (Figure III-3-2) is the oblique passage way (approximately 4 cm long) in the lower aspect of the anterior abdominal wall running parallel and superior to the medial half of the inguinal ligament. Clinically, the inguinal region is important because it is the area where inguinal hernias occur.

Clinical Correlate

A **varicocele** develops when blood collects in the pampiniform venous plexus and causes dilated and tortuous veins. This may result in swelling and enlargement of the scrotum or enlargement of the spermatic cord above the scrotum. Varicoceles are more prominent when standing because of the blood pooling into the scrotum. A varicocele will reduce in size when the individual is horizontal.

Clinical Correlate

Cancers of the **penis** and **scrotum** will metastasize to the **superficial inguinal lymph nodes**, and **testicular** cancer will metastasize to the **aortic (lumbar) nodes**.

Clinical Correlate

In males, a **cremasteric reflex** can be demonstrated by lightly touching the skin of the upper medial thigh, resulting in a slight elevation of the testis. The sensory fibers of the reflex are carried by the L1 fibers of the **ilioinguinal nerve** and the motor response is a function of the genital branch of the **genitofemoral nerve** that innervates the cremasteric muscle.

The entrance into the canal is the **deep inguinal ring**, located just lateral to the inferior epigastric vessels and immediately superior to the midpoint of the inguinal ligament.

The **superficial inguinal ring** is the medial opening of the canal superior to the pubic tubercle.

Contents of the Inguinal Canal

1. Female Inguinal Canal

Round ligament of the uterus: The round ligament extends between the uterus and the labia majora and is a remnant of the gubernaculum that forms during descent of the ovary.

Ilioinguinal nerve (L1) is a branch of the lumbar plexus that exits the superficial ring to supply the skin of the anterior part of the mons pubis and labia majora.

2. Male Inguinal Canal

Ilioinguinal nerve (L1) is a branch of the lumbar plexus that exits the superficial ring to supply the skin of the lateral and anterior scrotum.

The **spermatic cord** is formed during descent of the testis and contains structures that are related to the testis. The cord begins at the deep ring and courses through the inguinal canal and exits the superficial ring to enter the scrotum. The spermatic cord is covered by 3 layers of spermatic fascia: external, middle, and internal. The cord contains the following:

- **Testicular artery:** A branch of the abdominal aorta that supplies the testis.
- **Pampiniform venous plexus:** An extensive network of veins draining the testis located within the scrotum and spermatic cord. The veins of the plexus coalesce to form the testicular vein at the deep ring. The venous plexus assists in the regulation of the temperature of the testis.
- **Vas deferens** (ductus deferens) and its artery
- **Autonomic nerves**
- **Lymphatics:** Lymphatic drainage of the testis will drain into the lumbar (aortic) nodes of the lumbar region and not to the superficial inguinal nodes which drain the rest of the male perineum.

Fascial Layers of Spermatic Cord

There are 3 fascial components derived from the layers of the abdominal that surround the spermatic cord (Figure III-3-2):

1. **External spermatic fascia** is formed by the aponeuroses of the **external abdominal oblique** muscle at the superficial ring.
2. **Middle or cremasteric muscle and fascia** are formed by fibers of the **internal abdominal oblique** within the inguinal canal. The cremasteric muscle elevates the testis and helps regulate the thermal environment of the testis.
3. **Internal spermatic fascia** is formed by the **transversalis fascia** at the deep ring.

Boundaries of the Inguinal Canal

Roof

Formed by fibers of the internal abdominal oblique and the transverse abdominis muscles arching over the spermatic cord (Figure III-3-2)

Anterior Wall

Formed by aponeurosis of the external abdominal oblique throughout the inguinal canal and the internal abdominal oblique muscle laterally

Floor

Formed by **inguinal ligament** throughout the entire inguinal canal and the lacunar ligament at the medial end

Posterior Wall: The posterior wall is divided into lateral and medial areas:

- **Medial area** is formed and reinforced by the fused aponeurotic fibers of the internal abdominal oblique and transversus abdominis muscles (**conjoint tendon**).
- **Lateral area** is formed by the **transversalis fascia** and represents the **weak area** of the posterior wall.
- **Inferior epigastric artery and vein** ascend the posterior wall just lateral to the weak area and just medial to the deep ring.

Descent of the Testes

The testis develops from the mesoderm of the urogenital ridge within the extra-peritoneal connective tissue layer.

- During the last trimester, the testis descends the posterior abdominal wall inferiorly toward the deep inguinal ring guided by the fibrous **gubernaculum**s.
- An evagination of the parietal peritoneum and the peritoneal cavity extends into the inguinal canal called the **processus vaginalis** (Figure III-3-3). The open connection of the processus vaginalis with the peritoneal cavity closes before birth.
- A portion of the processus vaginalis remains patent in the scrotum and surrounds the testis as the **tunica vaginalis**.

Clinical Correlate

Failure of one or both of the testes to descend completely into the scrotum results in **cryptorchidism**, which may lead to sterility if bilateral.

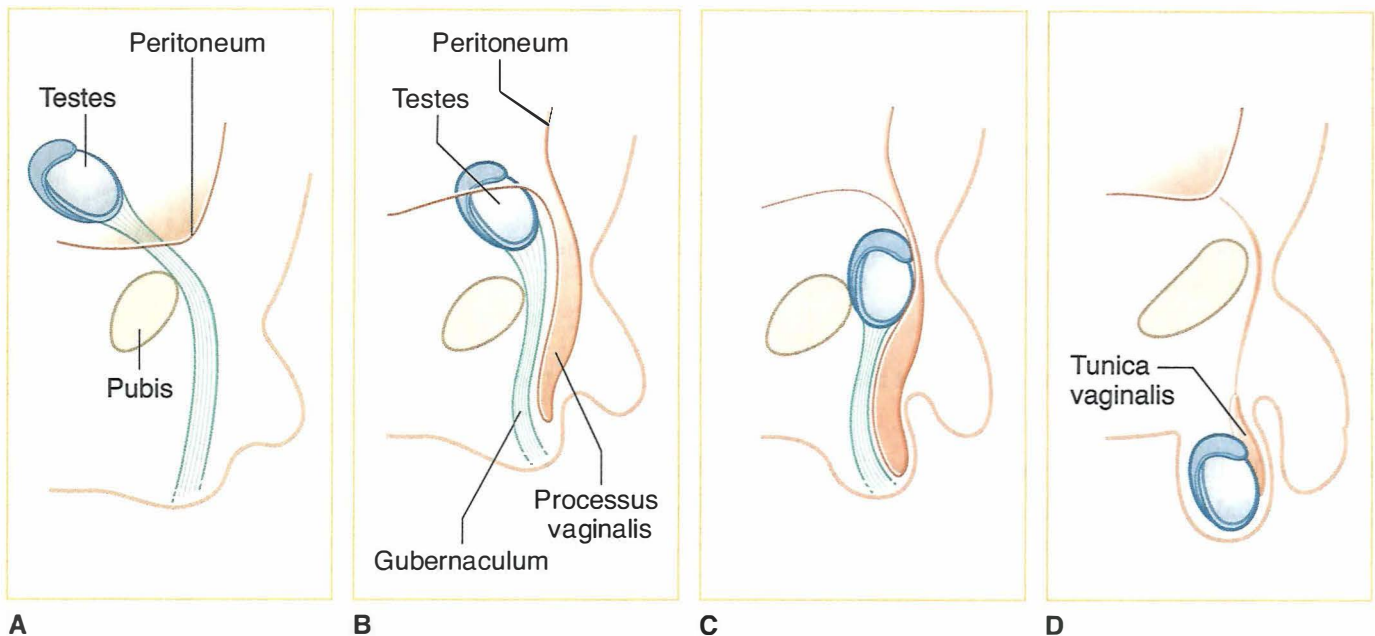

Figure III-3-3. Descent of the Testes

Clinical Correlate

A persistent process vaginalis often results in a **congenital indirect inguinal hernia**.

Clinical Correlate

A collection of serous fluid in the tunica vaginalis forms a **hydrocele**, resulting in an enlarged scrotum. A hydrocele does not reduce in size when the patient is lying down.

In A Nutshell

Direct hernias are found **medial** to the inferior epigastric vessels, and indirect inguinal hernias occur **lateral** to the inferior epigastric vessels.

Inguinal Hernias

Herniation of abdominal viscera can occur in one of several weak aspects of the abdominal wall (e.g. inguinal, femoral, umbilical, or diaphragmatic). Inguinal hernias are the most common of the abdominal hernias and occur more frequently in males due to the inherent weakness of the male inguinal canal. Inguinal hernias occur superior to the inguinal ligament.

Two types of inguinal hernias are described (Figure III-3-4).

1. **Indirect inguinal hernias** result when abdominal contents protrude through the deep inguinal ring **lateral** to the inferior epigastric vessels.
 - After passing through the inguinal canal and superficial ring, the viscera can continue and coil in the scrotum.
 - Indirect hernias follow the route taken by the testis and are found **within** the spermatic cord.
 - They are covered by the 3 layers of spermatic fascia.
2. During a **direct inguinal hernia**, the abdominal contents protrude through the weak area of the posterior wall of the inguinal canal **medial** to the inferior epigastric vessels (in the **inguinal [Hesselbach's] triangle**).
 - Direct hernias rupture through the posterior wall of the inguinal canal and are usually found on the surface of the spermatic cord and bulge at the superficial ring.
 - They may be covered by only the external layer of spermatic fascia.

Note that both direct and indirect hernias may exit through the superficial ring but only indirect hernias pass through the deep ring.

Clinical Correlate

Direct inguinal hernias usually pass through the **inguinal (Hasselbach's) triangle**:

- **Lateral border:** inferior epigastric vessels
- **Medial border:** rectus abdominis muscle
- **Inferior border:** inguinal ligament

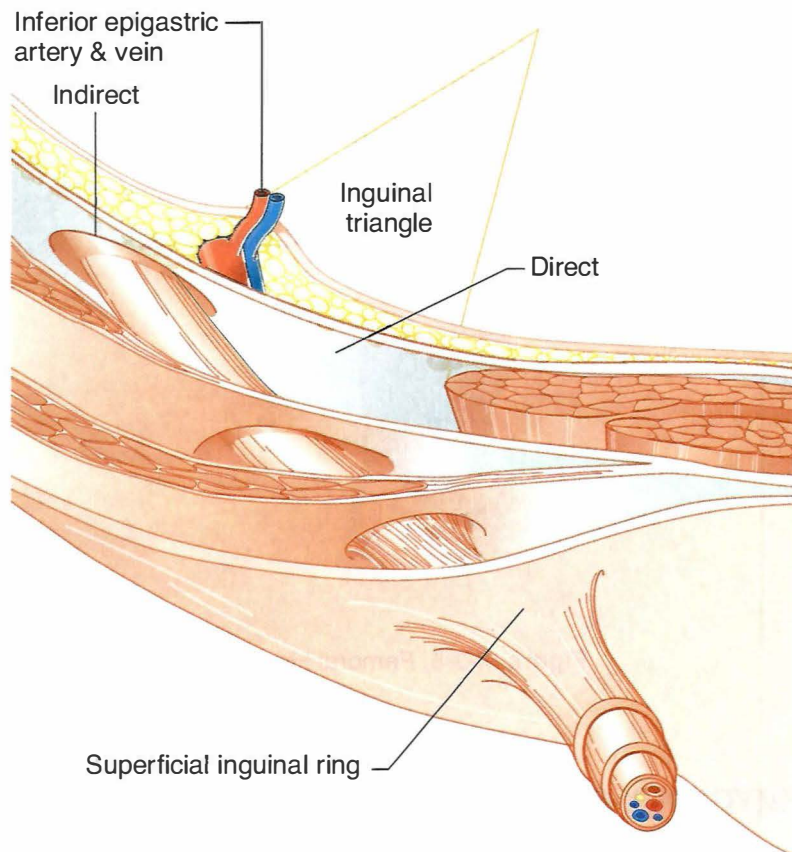

Figure III-3-4. Inguinal Hernia

Clinical Correlate

- Inguinal hernias pass **above** the inguinal ligament.
- Femoral hernias pass **below** the inguinal ligament.

Femoral Hernias

Most often occur in women (Figure III-3-5)

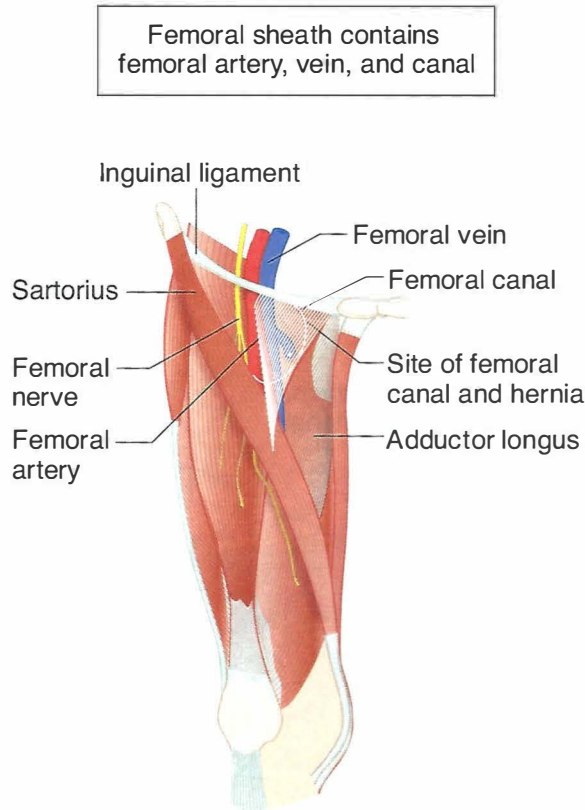

Figure III-3-5. Femoral Hernia

EMBRYOLOGY OF THE GASTROINTESTINAL SYSTEM**Primitive Gut Tube**

- The primitive gut tube is formed by incorporation of the **yolk sac** into the embryo during 2 body foldings: **head to tail (cranial-caudal)** and **lateral foldings** (Figure III-3-6).
- The epithelial lining of the mucosa of the primitive gut tube is derived from **endoderm**. The lamina propria, muscularis mucosae, submucosa, muscularis externa, and adventitia/serosa are derived from **mesoderm**.
- The primitive gut tube is divided into **the foregut, midgut, and hindgut**, each supplied by a specific artery and autonomic nerves (Table III-3-1).

Table III-3-1. Adult Structures Derived from Each of the 3 Divisions of the Primitive Gut Tube

Foregut	Midgut	Hindgut
Artery: celiac	Artery: superior mesenteric	Artery: inferior mesenteric
Parasympathetic innervation: vagus nerves	Parasympathetic innervation: vagus nerves	Parasympathetic innervation: pelvic splanchnic nerves
Sympathetic innervation: <ul style="list-style-type: none"> Preganglionics: thoracic splanchnic nerves, T5–T9 Postganglionic cell bodies: celiac ganglion 	Sympathetic innervation: <ul style="list-style-type: none"> Preganglionics: thoracic splanchnic nerves, T9–T12 Postganglionic cell bodies: superior mesenteric ganglion 	Sympathetic innervation: <ul style="list-style-type: none"> Preganglionics: lumbar splanchnic nerves, L1–L2 Postganglionic cell bodies: inferior mesenteric ganglion
Referred Pain: Epigastrium	Referred Pain: Umbilical	Referred Pain: Hypogastrium
Foregut Derivatives	Midgut Derivatives	Hindgut Derivatives
Esophagus	Duodenum (second, third, and fourth parts)	Transverse colon (distal third—splenic flexure)
Stomach	Jejunum	Descending colon
Duodenum (first and second parts)	Ileum	Sigmoid colon
Liver	Cecum	Rectum
Pancreas	Appendix	Anal canal (above pectinate line)
Biliary apparatus	Ascending colon	
Gallbladder	Transverse colon (proximal two-thirds)	

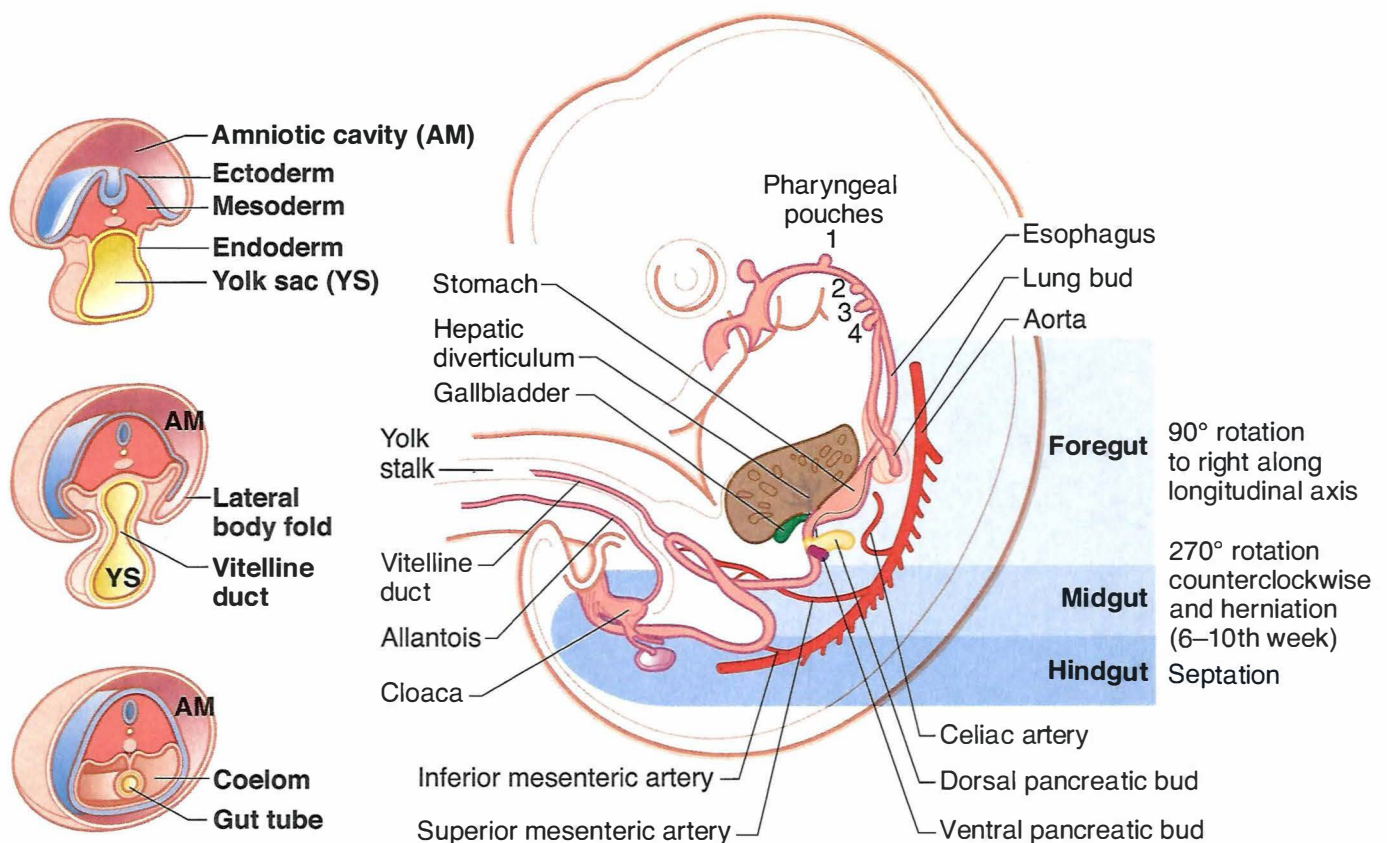

**Figure III-3-6. Development of Gastrointestinal Tract**

In A Nutshell

The lower respiratory tract, liver and biliary system, and pancreas all develop from an **endodermal outgrowth of the foregut**.

Development and Rotation of Foregut

After body foldings and the formation of the gut tube, the foregut is suspended from the dorsal body wall by the **dorsal embryonic mesentery** and from the ventral body wall by the **ventral embryonic mesentery** (Figure III-3-7A). Note that the **liver** develops in the ventral embryonic mesentery, and the **spleen** and dorsal pancreatic bud develop in the dorsal embryonic mesentery.

- The abdominal foregut rotates 90° (clockwise) around its longitudinal axis. The original left side of the stomach before rotation becomes the ventral surface after rotation and its anterior and posterior borders before rotation will become the **lesser and greater curvatures**, respectively.
- Foregut rotation results in the liver, lesser omentum (ventral embryonic mesentery), pylorus of the stomach, and duodenum moving to the **right**; and the spleen, pancreas, and greater omentum (dorsal embryonic mesentery) moving to the **left** (Figure III-3-7A).
- The ventral embryonic mesentery will contribute to the **lesser omentum** and **the falciform ligament**, both of which attach to the liver.
- The dorsal embryonic mesentery will contribute to the **greater omentum** and the **gastro-splenic** and **splenorenal** ligaments, all of which attach to the spleen or the greater curvature of the stomach.

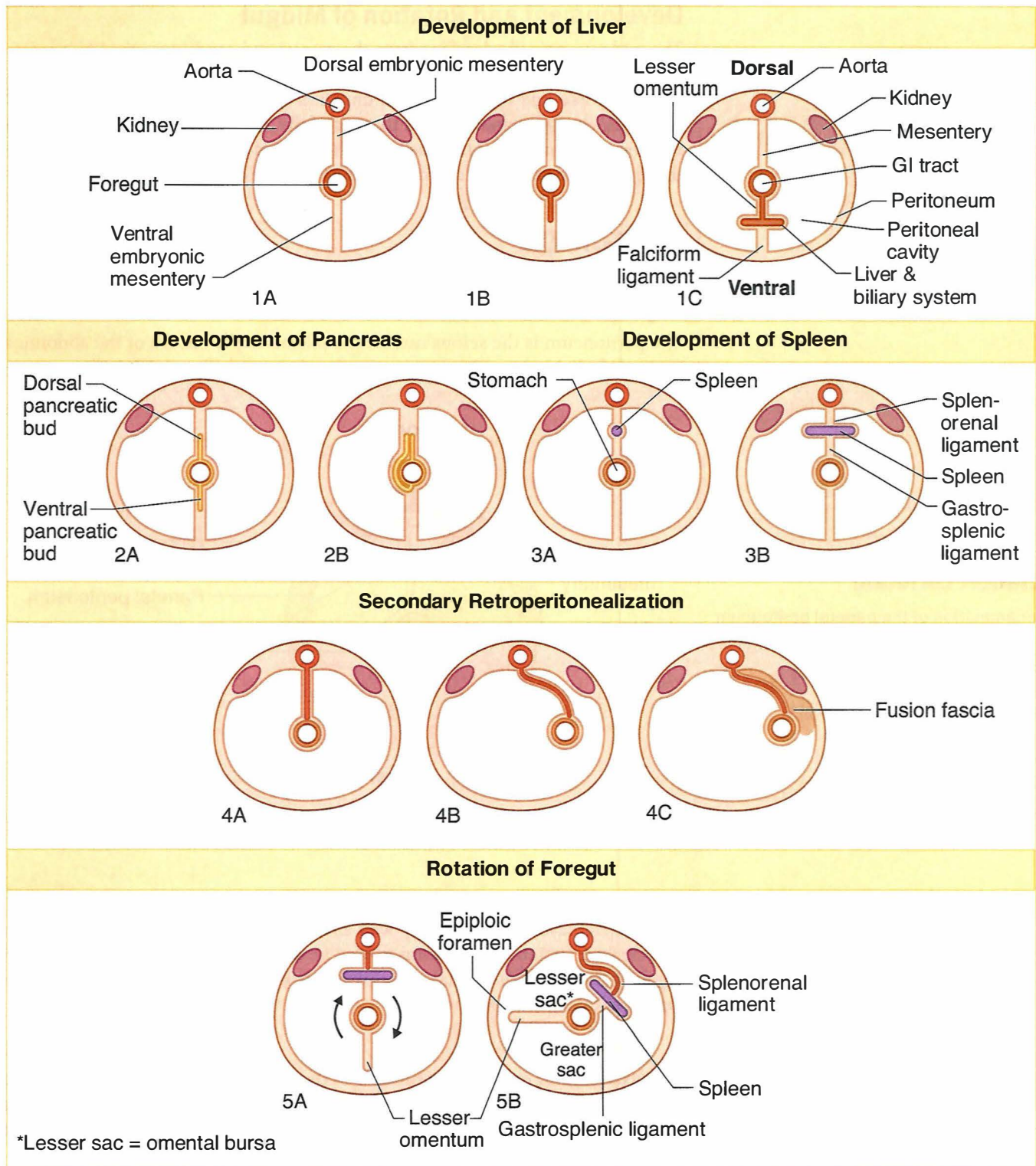

Figure III-3-7A. Cross-Sectional View of Foregut Development and Rotation

Clinical Correlate

Inflammation of the parietal peritoneum (peritonitis) results in sharp pain that is localized over the area.

Development and Rotation of Midgut

The midgut originally develops from the cranial and caudal intestinal loops. During the sixth to the tenth week the midgut herniates into the umbilical cord. During herniation into and return from the umbilical cord, the midgut undergoes a 270° counterclockwise rotation around the axis of the **superior mesenteric artery**. This rotation results in the jejunum being on the left, and the ileum and cecum being on the right. It also causes the colon to assume the shape of an inverted “U.”

PERITONEUM

Layers of Peritoneum

The peritoneum is the serous membrane related to the viscera of the abdominal cavity. It is divided into 2 layers: **parietal** and **visceral** (Figure III-3-7B).

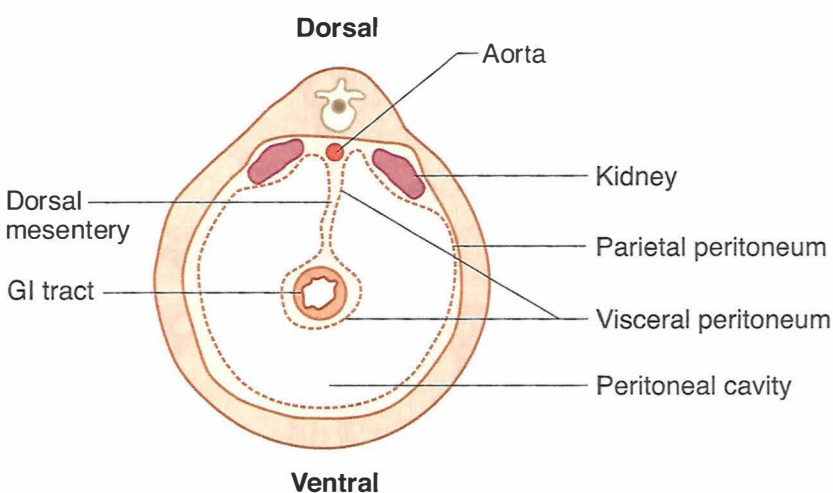

Figure III-3-7B. Peritoneum

1. Parietal Layer

The parietal layer lines the body wall and covers the retroperitoneal organs on one surface. Parietal peritoneum is very sensitive to somatic pain and is innervated by the lower intercostal nerves and the ilioinguinal and the iliohypogastric nerves of the lumbar plexus.

2. Visceral Layer

The visceral layer encloses the surfaces of the intraperitoneal organs. The visceral peritoneum usually forms double-layered peritoneal membranes (mesenteries) that suspend parts of the GI tract from the body wall. The mesenteries allow for the passage of vessels, nerves, and lymphatics to reach the GI tract.

Different terms describe the postnatal remnants of mesenteries in the abdomen (Figures III-3-8 and III-3-9) and include the following:

- **Omentum:** Lesser and greater omenta attach to the lesser or greater curvatures of the stomach, respectively.
- **Mesocolon:** Transverse and sigmoid mesocolon attach to the transverse colon or the sigmoid colon, respectively.
- **Ligaments:** Reflections of mesenteries between organs or the body wall, named according to their attachments

Peritoneal Cavity

The peritoneal cavity is the potential space located between the parietal and visceral peritoneal layers. The 90° rotation and the shift of the embryonic mesenteries divides the peritoneal cavity into 2 sacs (Figures III-3-7A and III-3-9).

- **The lesser sac (omental bursa)** is a cul-de-sac formed posterior to the stomach and the lesser omentum
- **The greater sac** is formed by the larger area of the remaining peritoneal cavity. The only communication between the lesser sac and the greater sac is the **epiploic foramen (of Winslow)**.

Intraperitoneal versus Retroperitoneal Organs

The abdominal viscera are classified according to their relationship to the peritoneum (Table III-3-2).

- **Intraperitoneal organs** are suspended by a mesentery and are almost completely enclosed in visceral peritoneum. These organs are mobile.
- **Retroperitoneal organs** are partially covered on one side with parietal peritoneum and are immobile or fixed organs. Many retroperitoneal organs were originally suspended by a mesentery and become secondarily retroperitoneal.

Secondary Retroperitonealization: Parts of the gut tube (most of the duodenum, pancreas, ascending colon, descending colon, part of rectum) fuse with the body wall by way of fusion of visceral peritoneum with parietal peritoneum. This results in these organs becoming secondarily retroperitoneal and the visceral peritoneum covering the organ being renamed as the parietal peritoneum. The vessels within the mesentery of these gut structures become secondarily retroperitoneal.

Table III-3-2. Intraperitoneal and Retroperitoneal Organs

Major Intraperitoneal Organs (suspended by a mesentery)	Major Secondary Retroperitoneal Organs (lost a mesentery during development)	Major Primary Retroperitoneal Organs (never had a mesentery)
Stomach	Duodenum, 2nd and 3rd parts	Kidneys
Liver and gallbladder		Adrenal glands
Spleen	Head, neck, and body of pancreas	Ureters
Duodenum, 1st part	Ascending colon	Aorta
Tail of pancreas	Descending colon	Inferior vena cava
Jejunum	Upper rectum	Lower rectum
Ileum		Anal canal
Appendix		
Transverse colon		
Sigmoid colon		

Epiploic Foramen (of Winslow)

The **epiploic foramen** is the opening between omental bursa and greater peritoneal sac (Figures III-3-7, III-3-8, and III-3-9). The boundaries of the epiploic foramen are the following:

Anteriorly: Hepatoduodenal ligament and the hepatic portal vein

Posteriorly: Inferior vena cava

Superiorly: Caudate lobe of the liver

Inferiorly: First part of the duodenum

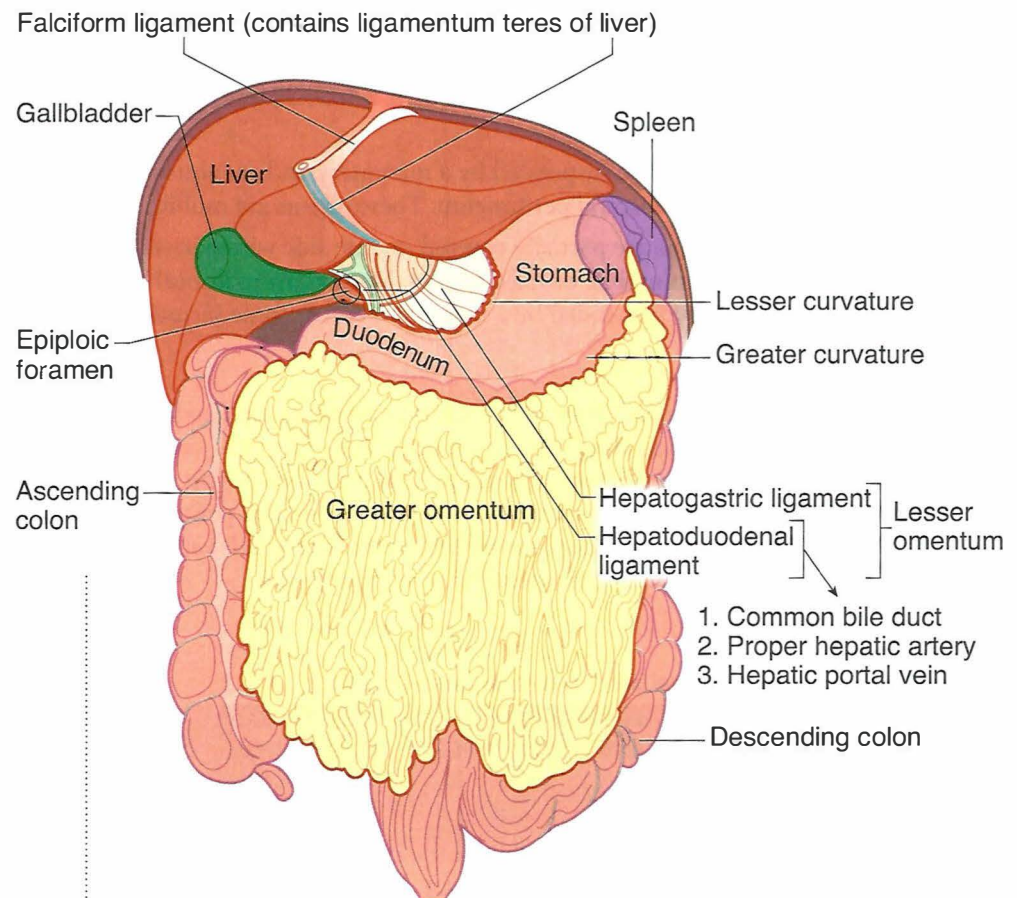

Figure III-3-8. Peritoneal Membranes



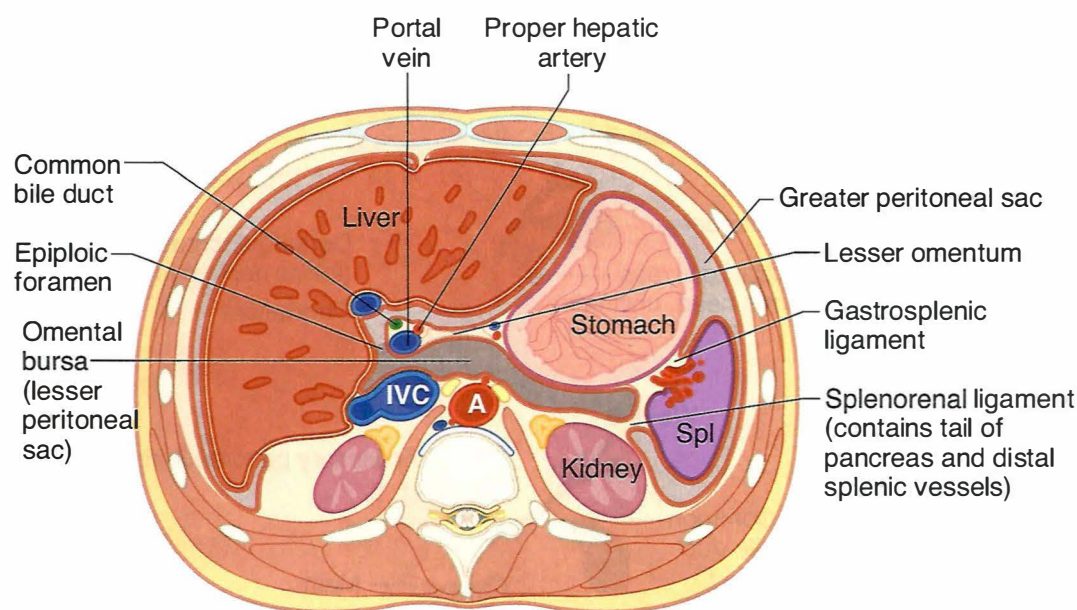

IVC = inferior vena cava

A = aorta

Spl = spleen

Figure III-3-9. Greater and Lesser Peritoneal Sacs

DEVELOPMENT OF ABDOMINAL VISCERA

Liver

The hepatic diverticulum develops as an outgrowth of the **endoderm** of the foregut in the region of the duodenum near the border between the foregut and the midgut (Figure III-3-7A).

- This diverticulum enters the ventral embryonic mesentery and distally becomes the liver and gallbladder and proximally becomes the biliary duct system.
- The part of the ventral embryonic mesentery between the liver and gut tube becomes the **lesser omentum**, and the part between the liver and ventral body wall becomes the **falciform ligament**.

Pancreas

The pancreas develops from 2 pancreatic diverticula (buds), which evaginate from the **endodermal** lining of the foregut in the region of duodenum (Figure III-3-10).

- The ventral bud rotates around the gut tube to fuse with the dorsal bud, together to form a single pancreas.
- The **dorsal pancreatic bud** forms the **neck, body, and tail of the pancreas**.
- The **ventral pancreatic bud** forms the **head and uncinate process**.

Clinical Correlate

A defect in the rotation and fusion of the ventral and dorsal buds results in an **annular pancreas** which can **constrict or obstruct** the duodenum and result in **polyhydramnios**.

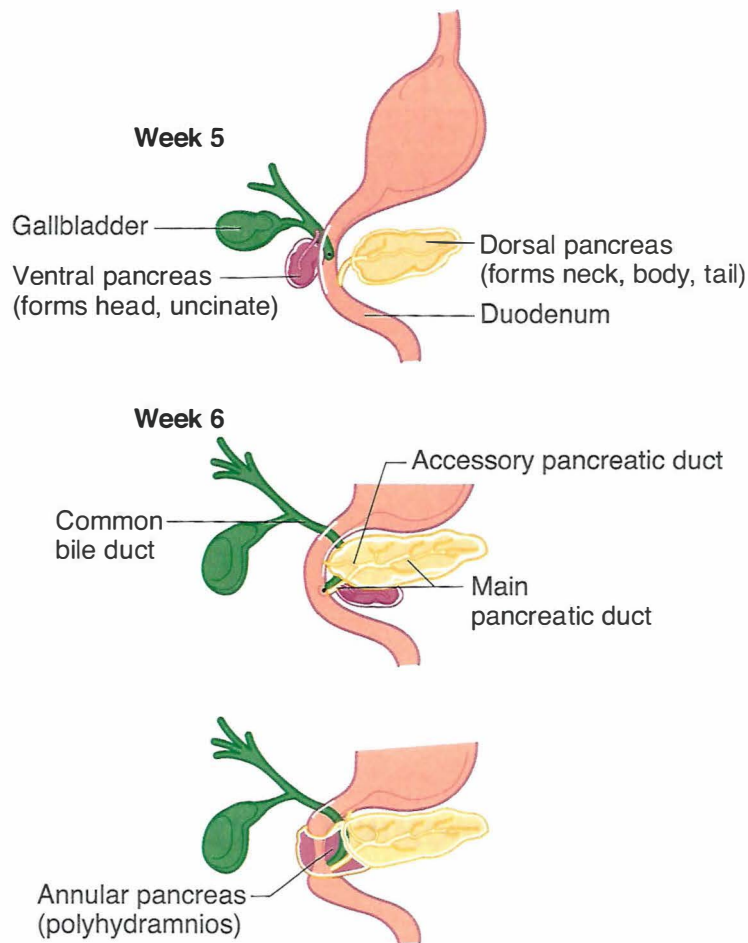

Figure III-3-10. Development of the Pancreas and Duodenum

Spleen

The spleen develops from **mesoderm** within the dorsal embryonic mesentery (Figure III-3-7A). The embryonic mesentery between the spleen and the gut tube becomes the **gastrosplenic ligament**. The mesentery between the spleen and the dorsal body wall becomes the **splenorenal ligament**.

CONGENITAL ABNORMALITIES OF THE GUT TUBE

Hypertrophic Pyloric Stenosis

Occurs when the muscularis externa hypertrophies, causing a narrow pyloric lumen. This condition is associated with **polyhydramnios**; projectile, nonbilious vomiting; and a small knot at the right costal margin.

Extrahepatic Biliary Atresia

Occurs when the lumen of the biliary ducts is occluded owing to incomplete recanalization. This condition is associated with jaundice, white-colored stool, and dark-colored urine.

Annular Pancreas

Occurs when the ventral and dorsal pancreatic buds form a ring around the duodenum, thereby causing an obstruction of the duodenum and polyhydramnios

Duodenal Atresia

Occurs when the lumen of the duodenum is occluded owing to failed recanalization. This condition is associated with **polyhydramnios**, bile-containing vomitus, and a distended stomach.

Omphalocele

An omphalocele occurs when the midgut loop fails to return to the abdominal cavity and remains in the umbilical stalk.

- The viscera herniate through the **umbilical ring** and are contained in a **shiny sac** of amnion at the base of the umbilical cord.
- Omphalocele is often associated with multiple anomalies of the heart and nervous system with a high mortality rate (25%).

Gastroschisis

Gastroschisis occurs when the abdominal viscera herniate through the body wall directly into the amniotic cavity, usually to the right of the umbilicus.

- This is a defect in the closure of the lateral body folds and a weakness of the anterior wall at the site of absorption of the right umbilical vein.
- Note that the viscera do not protrude through the umbilical ring and are not enclosed in a sac of amnion.

Ileal (Meckel) Diverticulum

Occurs when a remnant of the vitelline duct persists, thereby forming a blind pouch on the antimesenteric border of the ileum. This condition is often asymptomatic but occasionally becomes inflamed if it contains ectopic gastric, pancreatic, or endometrial tissue, which may produce ulceration. They are found 2 feet from the ileocecal junction, are 2 inches long, and appear in 2% of the population.

Vitelline Fistula

Occurs when the vitelline duct persists, thereby forming a direct connection between the intestinal lumen and the outside of the body at the umbilicus. This condition is associated with drainage of meconium from the umbilicus.

Malrotation of Midgut

Occurs when the midgut undergoes only partial rotation and results in abnormal position of abdominal viscera. This condition may be associated with **volvulus** (twisting of intestines).

Colonic Aganglionosis (Hirschsprung Disease)

Results from the failure of **neural crest** cells to form the myenteric plexus in the sigmoid colon and rectum. This condition is associated with loss of peristalsis and immobility of the hindgut, fecal retention and abdominal distention of the transverse colon (megacolon).

ABDOMINAL VISCERA

Liver

The liver has 2 surfaces: a superior or **diaphragmatic** surface and an inferior or a **visceral** surface (Figure III-3-11). It lies mostly in the right aspect of the abdominal cavity and is protected by the rib cage. The liver is invested by visceral peritoneum:

- The reflection of visceral peritoneum between the diaphragmatic surface of the liver and the diaphragm forms the **falciform ligament**, which continues onto the liver as the coronary ligament and the right and left triangular ligaments.
- The extension of visceral peritoneum between the visceral surface of the liver and the first part of the duodenum and the lesser curvature of the stomach forms the **hepatoduodenal** and **hepatogastric ligaments** of the **lesser omentum**, respectively.

The liver is divided into 2 lobes of unequal size as described below (Figure III-3-11).

- Fissures for the ligamentum teres and the ligamentum venosum, the porta hepatis, and the fossa for the gallbladder further subdivide the right lobe into the right lobe proper, the quadrate lobe, and the caudate lobe.
- The quadrate and caudate lobes are anatomically part of the right lobe but functionally part of the left. They receive their blood supply from the left branches of the portal vein and hepatic artery and secrete bile to the left hepatic duct.

The liver has a central hilus, or porta hepatis, which receives venous blood from the **portal vein** and arterial blood from the **hepatic artery**.

- The central hilus also transmits the common bile duct, which collects bile produced by the liver.
- These structures, known collectively as the portal triad, are located in the hepatoduodenal ligament, which is the right free border of the lesser omentum.

The **hepatic veins** drain the liver by collecting blood from the liver sinusoids and returning it to the inferior vena cava.

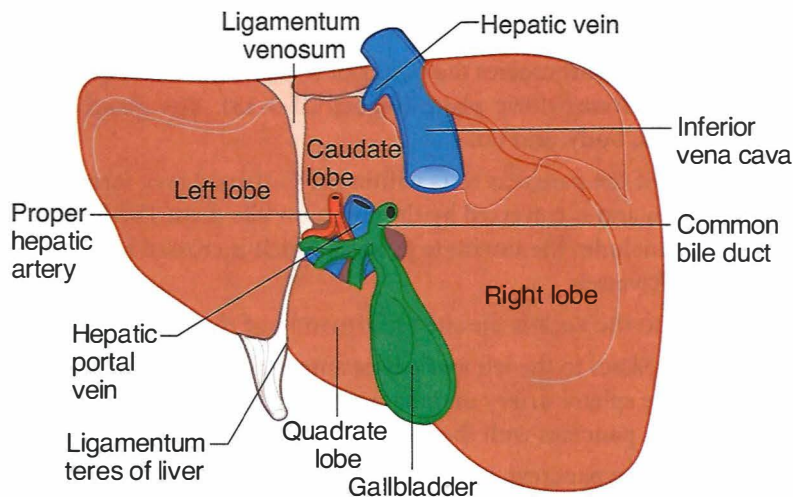

Figure III-3-11. Visceral Surface of the Liver

Gallbladder

The gallbladder lies in a fossa on the visceral surface of the liver to the right of the quadrate lobe. It stores and concentrates bile, which enters and leaves through the cystic duct.

- The cystic duct joins the common hepatic duct to form the **common bile duct** (Figure III-3-12).
- The common bile duct descends in the hepatoduodenal ligament, then passes posterior to the first part of the duodenum (Figure III-3-12). The common bile duct penetrates the head of the pancreas where it joins the main pancreatic duct and forms the **hepatopancreatic ampulla**, which drains into the second part of the duodenum at the **major duodenal papilla**.

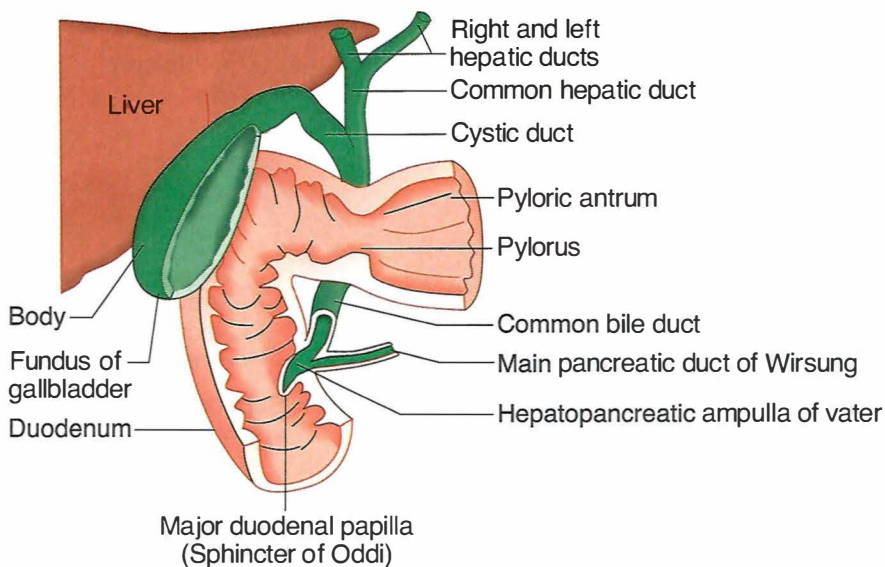

Figure III-3-12. Biliary Ducts

Pancreas

The pancreas horizontally crosses the posterior abdominal wall at approximately at the level of the transpyloric plane (Figure III-3-13). The gland consists of 4 parts: **head, neck, body, and tail**.

- The head of the pancreas rests within the C-shaped area formed by the duodenum and is traversed by the common bile duct. The head of the pancreas includes the **uncinate process** which is crossed by the superior mesenteric vessels.
- Posterior to the neck is the site of formation of the hepatic portal vein.
- The body passes to the left and passes anterior to the aorta and the left kidney. The splenic artery undulates along the superior border of the body of the pancreas with the splenic vein coursing posterior to the body.
- The tail of the pancreas enters the **splenorenal ligament** to reach the hilum of the spleen. The tail is the only part of the pancreas that is **intraperitoneal**.

Clinical Correlate

Carcinoma of the pancreas commonly occurs in the **head of the pancreas** and may constrict the main **pancreatic duct** and the **common bile duct**. Obstruction of the bile duct may result in **jaundice**.

The main **pancreatic duct** (Figures III-3-12 and III-3-13) courses through the body and tail of the pancreas to reach the head of the pancreas, where it joins with the common bile duct to form the hepatopancreatic ampulla.

The head of the pancreas receives its blood supply from the **superior and inferior pancreaticoduodenal branches** of the gastroduodenal and superior mesenteric arteries, respectively. This region is important for **collateral circulation** because there are anastomoses between these branches of the celiac trunk and superior mesenteric artery.

The neck, body, and tail of the pancreas receive their blood supply from the **splenic artery**.

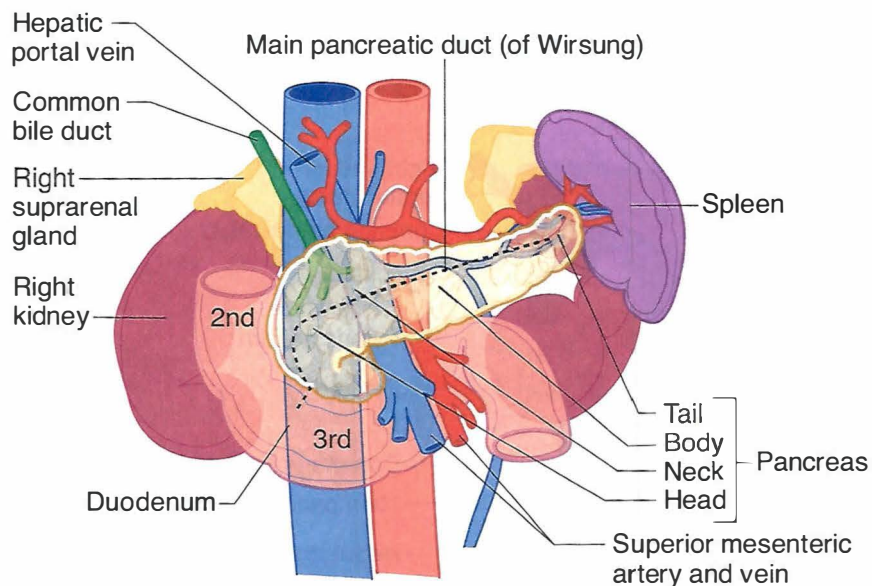

Figure III-3-13. Adult Pancreas

Spleen

The spleen is a peritoneal organ in the upper left quadrant that is deep to the left 9th, 10th, and 11th ribs. The visceral surface of the spleen is in contact with the left colic flexure, stomach, and left kidney. Inasmuch as the spleen lies above the costal margin, a normal-sized spleen is not palpable.

The splenic artery and vein reach the hilus of the spleen by traversing the **spleno-renal ligament**.

Stomach

The stomach has a right **lesser curvature**, which is connected to the porta hepatis of the liver by the lesser omentum (hepatogastric ligament), and a left **greater curvature** from which the greater omentum is suspended (Figure III-3-8).

The cardiac region receives the esophagus; and the dome-shaped upper portion of the stomach, which is normally filled with air, is the fundus. The main central part of the stomach is the body. The pyloric portion of the stomach has a thick muscular wall and narrow lumen that empties into the duodenum approximately in the transpyloric plane (L1 vertebra).

Duodenum

The duodenum is C-shaped, has 4 parts, and is located retroperitoneal except for the first part.

- The first part is referred to as the duodenal cap (bulb). The gastroduodenal artery and the common bile duct descend posterior to the first part.
- The second part (descending) receives the **common bile duct** and main **pancreatic duct** (Figures III-3-10 and III-3-12) at the hepatopancreatic ampulla (of Vater). Smooth muscle in the wall of the duodenal papilla is known as the sphincter of Oddi.
- Note that the foregut terminates at the point of entry of the common bile duct; the remainder of the duodenum is part of the midgut.

Jejunum and Ileum

The jejunum begins at the duodenojejunal junction and comprises 2/5 of the remaining small intestine. The beginning of the ileum is not clearly demarcated; it consists of the distal 3/5 of the small bowel.

The jejunoileum is suspended from the posterior body wall by the mesentery proper. Although the root of the mesentery is only 6 inches long, the mobile part of the small intestine is approximately 22 feet in length.

Colon

Cecum

The cecum is the first part of the colon, or large intestine, and begins at the ileocecal junction. It is a blind pouch, which often has a mesentery and gives rise to the vermiform appendix. The appendix has its own mesentery, the mesoappendix.

Clinical Correlate

The spleen may be lacerated with a fracture of the **9th, 10th, or 11th rib on the left side**.

Clinical Correlate

A **sliding hiatal hernia** occurs when the cardia of the stomach herniates through the esophageal hiatus of the diaphragm. This can damage the vagal trunks as they pass through the hiatus.

Ascending colon

The ascending colon lies retroperitoneally and lacks a mesentery. It is continuous with the transverse colon at the right (hepatic) flexure of colon.

Transverse colon

The transverse colon has its own mesentery called the **transverse mesocolon**. It becomes continuous with the descending colon at the left (splenic) flexure of colon. The midgut terminates at the junction of the proximal two-thirds and distal one-third of the transverse colon.

Descending colon

The descending colon lacks a mesentery. It joins the sigmoid colon where the large bowel crosses the pelvic brim.

Sigmoid colon

The sigmoid colon is suspended by the **sigmoid mesocolon**. It is the terminal portion of the large intestine and enters the pelvis to continue as the rectum.

Rectum

The superior one-third of the rectum is covered by peritoneum anteriorly and laterally. It is the fixed, terminal, straight portion of the hindgut.

Anal Canal

- The **anal canal** is about 1.5 inches long and opens distally at the anus. The anal canal is continuous with the rectum at the pelvic diaphragm where it makes a 90-degree posterior bend (anorectal flexure) below the rectum.
- The **puborectalis component** of the pelvic diaphragm pulls the flexure forward, helping to maintain fecal continence.
- The **internal anal sphincter** is circular smooth muscle that surrounds the anal canal. The **sympathetics** (lumbar splanchnics) **increase** the tone of the muscle and the **parasympathetics** (pelvic splanchnics) **relax** the muscle during defecation.
- The **external anal sphincter** is circular voluntary skeletal muscle surrounding the canal that is voluntarily controlled by the inferior rectal branch of the **pudendal nerve** and **relaxes** during defecation.
- The anal canal is divided in an upper and lower parts separated by the **pectinate line**, an elevation of the mucous membrane at the distal ends of the anal columns. A comparison of the features of the anal canal above and below the pectinate line is shown in Table III-3-3.

Table III 3-3. Comparison of Features Above and Below the Pectinate Line

Above	Below
Visceral (ANS) sensory innervation	Somatic sensory innervation
Portal venous drainage	Caval venous drainage
Drain to iliac lymph nodes	Drain to superficial inguinal nodes
Internal hemorrhoids (painless)	External hemorrhoids (painful)
Endoderm	Ectoderm

Abbreviations: ANS, autonomic nervous system

ARTERIAL SUPPLY TO ABDOMINAL VISCERA

The blood supply to the abdominal viscera and the body wall is provided by branches of the abdominal aorta. The aorta enters the abdomen by passing through the aortic hiatus of the diaphragm at the **T12 vertebra** (Figure III-3-14). It descends on the lumbar vertebra just to the left of the midline and bifurcates at the **L4 vertebral level**. During its short course in the abdomen, the aorta gives origin to 3 groups of branches: (a) 3 **unpaired visceral branches**, (b) 3 **paired visceral branches**, and (c) several **parietal branches** to the body wall.



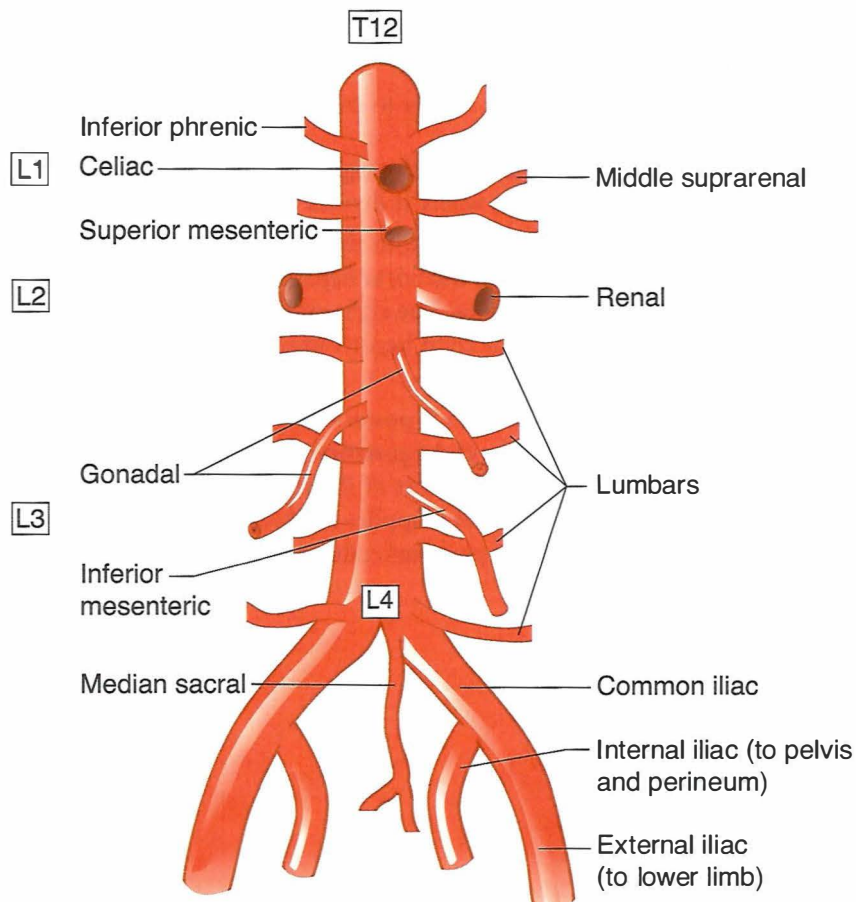

Note

Abdominal Aorta Branches

Visceral branches

Unpaired

- Celiac (foregut)
- Superior mesenteric (midgut)
- Inferior mesenteric (hindgut)

Paired

- Middle suprarenals
- Renals
- Gonadals

Parietal branches

Unpaired

- Medial sacral

Paired

- Inferior phrenics
- Lumbars
- Common iliac

Figure III-3-14. Visceral and Parietal Branches of the Abdominal Aorta

Clinical Correlate

The most common site for an abdominal aneurysm is in the area between the renal arteries and the bifurcation of the abdominal aorta. Signs include decreased circulation to the lower limbs and pain radiating down the back of the lower limbs. The most common site of atherosclerotic plaques is at the bifurcation of the abdominal aorta.

Clinical Correlate

- The **splenic artery** may be subject to erosion by a penetrating ulcer of the **posterior wall** of the stomach into the lesser sac.
- The **left gastric artery** may be subject to erosion by a penetrating ulcer of the **lesser curvature** of the stomach.
- The **gastrooduodenal artery** may be subject to erosion by a penetrating ulcer of the **posterior wall** of the first part of the duodenum.

Three Unpaired Visceral Arteries

Celiac Artery (Trunk)

The **celiac artery** (Figure III-3-15) is the blood supply to the structures derived from the foregut. The artery arises from the anterior surface of the aorta just inferior to the aortic hiatus at the level of T12–L1 vertebra. The celiac artery passes above the superior border of the pancreas and then divides into 3 retroperitoneal branches.

The **left gastric artery** courses superiorly and upward to the left to reach the **lesser curvature** of the stomach. The artery enters the lesser omentum and follows the lesser curvature distally to the pylorus. The distribution of the left gastric includes the following:

- **Esophageal branch** to the distal one inch of the esophagus in the abdomen
- **Most of the lesser curvature**

The **splenic artery** is the longest branch of the celiac trunk and runs a very tortuous course along the superior border of the pancreas. The artery is retroperitoneal until it reaches the tail of the pancreas, where it enters the splenorenal ligament to enter the hilum of the spleen. The distributions of the splenic artery include:

- **Direct branches to the spleen**
- **Direct branches to the neck, body, and tail of pancreas**
- **Left gastroepiploic artery** that supplies the left side of the **greater curvature** of the stomach
- **Short gastric branches** that supply to the **fundus** of the stomach

The **common hepatic artery** passes to the right to reach the superior surface of the first part of the duodenum, where it divides into its 2 terminal branches:

- **Proper hepatic artery** ascends within the hepatoduodenal ligament of the lesser omentum to reach the porta hepatis, where it divides into the **right and left hepatic arteries**. The right and left arteries enter the 2 lobes of the liver, with the right hepatic artery first giving rise to the **cystic artery** to the gallbladder.
- **Gastrooduodenal artery** descends posterior to the first part of the duodenum and divides into the **right gastroepiploic artery** (supplies the pyloric end of the greater curvature of the stomach) and the **superior pancreaticoduodenal arteries** (supplies the head of the pancreas, where it anastomoses the inferior pancreaticoduodenal branches of the superior mesenteric artery).

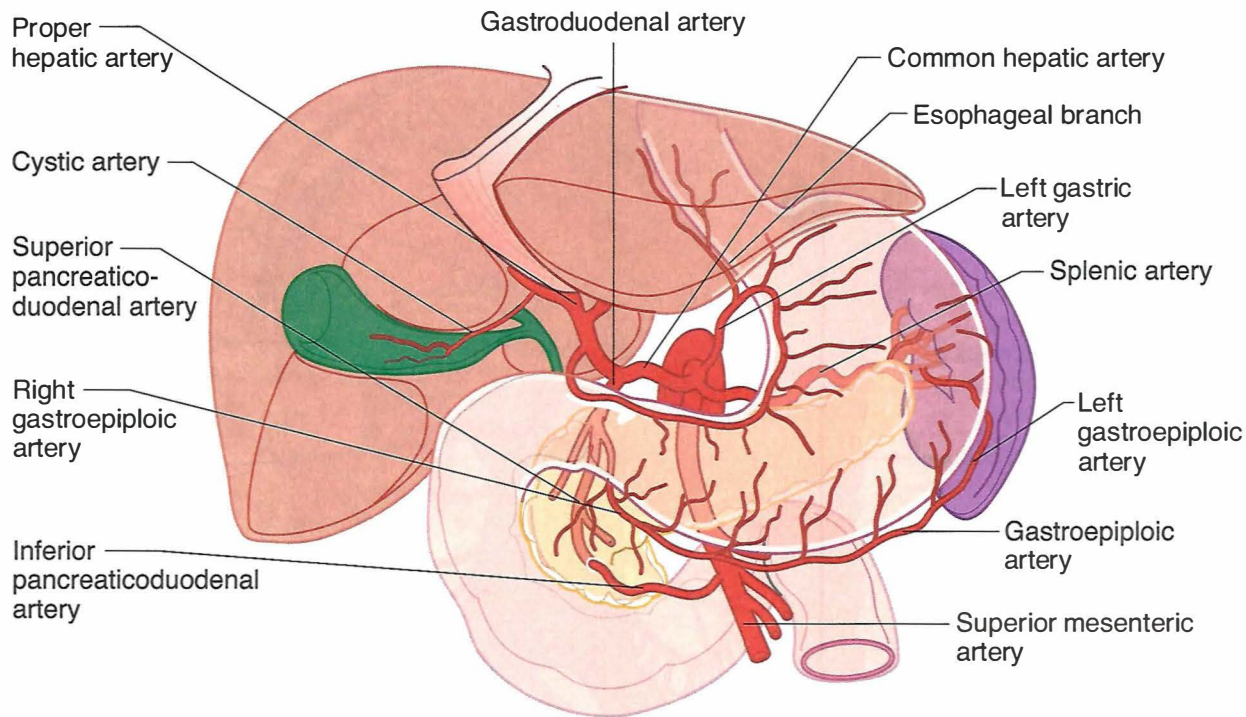

Figure III-3-15. Celiac Artery

Superior Mesenteric Artery

The **superior mesenteric artery (SMA)** (Figure III-3-16) supplies the viscera of the midgut. The SMA arises from the aorta deep to the neck of the pancreas just below the origin of the celiac artery at the L1 vertebral level. It then descends anterior to the uncinate process of the pancreas and the third part of the duodenum to enter the mesentery proper. The superior mesenteric vein is to the right of the artery. Branches of the SMA include:

1. **Inferior pancreaticoduodenal arteries** which anastomose with the superior pancreaticoduodenal branches of the gastroduodenal artery in the head of the pancreas
2. **Intestinal arteries** arise as 12–15 branches from the left side of the SMA and segmentally supply the jejunum and ileum. Distally, they form vascular arcades and vasa recta arteries at the wall of the gut.
3. **Ileocolic artery** is the most inferior branch which descends to the lower right quadrant to supply the distal ileum and cecum.
4. **Right colic artery** passes to the right to supply the ascending colon.
5. **Middle colic artery** ascends and enters the transverse mesocolon to supply the proximal two-thirds of the transverse colon.

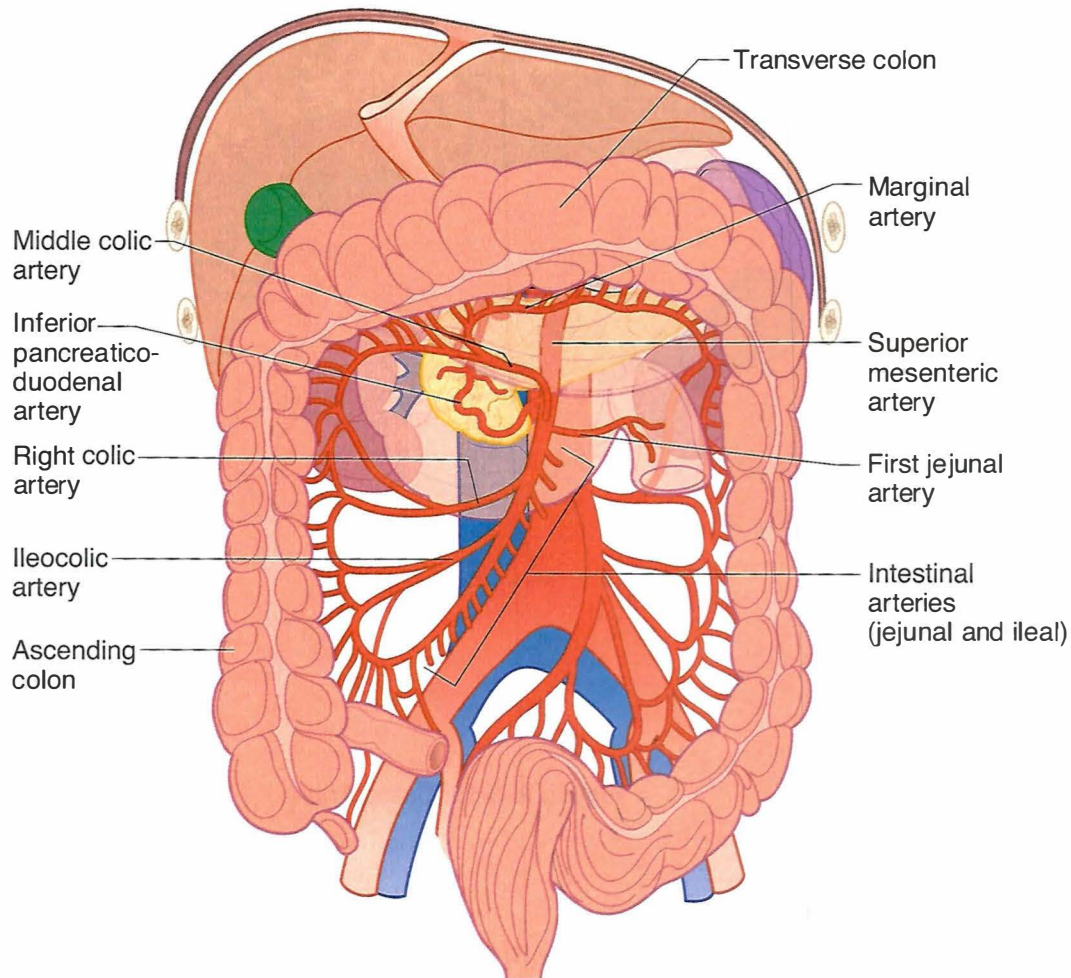

Figure III-3-16. Distribution of Superior Mesenteric Artery

Clinical Correlate

Branches of the **celiac** and **superior mesenteric arteries** form a collateral circulation within the head of the pancreas (Figure III-3-15).

Inferior Mesenteric Artery

The **inferior mesenteric artery (IMA)** (Figure III-3-17) is the third unpaired visceral branch of the aorta that supplies the hindgut (distal third of the transverse colon to the pectinate line). The IMA arises from the aorta just above its bifurcation at the level of the L3 vertebra. It descends retroperitoneally and inferiorly to the left and gives rise to 3 branches:

1. **Left colic artery** supplies the distal third of the transverse colon and the descending colon
2. **Sigmoid arteries** to the sigmoid colon
3. **Superior rectal artery** descends into the pelvis and supplies the superior aspect of the rectum and anal canal.

The branches of the SMA and IMA to the ascending, transverse and descending parts of the large intestines are interconnected by a continual arterial arch called the **marginal artery**. The marginal artery provides a collateral circulation between the parts of the large intestines if there is a vascular obstruction in some part of the SMA and IMA.

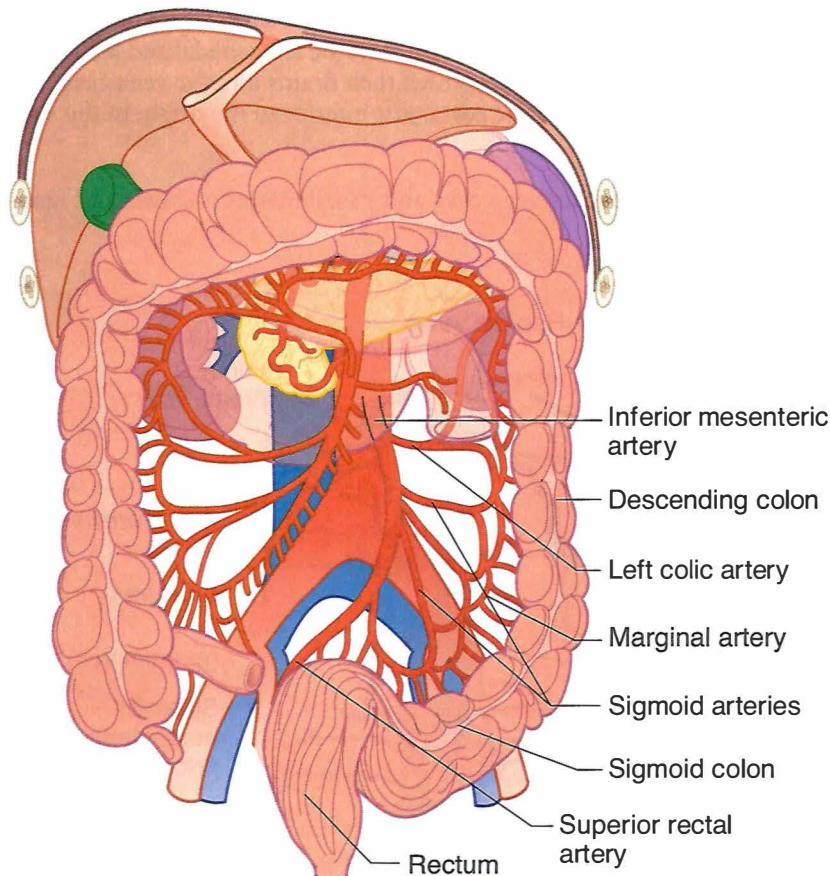

Figure III-3-17. Distribution of Inferior Mesenteric Artery

Three Paired Visceral Arteries

- **Middle suprarenal arteries** branch from the aorta above the renal arteries and supply the medial parts of the suprarenal gland.
- **Renal arteries** are large paired vessels that arise from the aorta at the upper border of the L2 vertebra. They course horizontally to the hila of the kidneys. The right renal artery is the longer than the left and passes posterior to the inferior vena cava.
- **Gonadal arteries** arise from the anterior surface of the aorta just inferior to the renal arteries. They descend retroperitoneally on the ventral surface of the psoas major muscle.

VENOUS DRAINAGE OF ABDOMINAL VISCERA

Inferior Vena Cava

The **inferior vena cava** forms to the right of the lumbar vertebrae and the abdominal aorta by the union of the 2 common iliac veins at the **L5 vertebral level** (Figure III-3-18). The inferior vena cava ascends to the right of the midline and passes through the caval hiatus of the diaphragm at the **T8 vertebral level**. The inferior vena cava receives blood from the lower limbs, pelvis and perineum, paired abdominal viscera, and body wall. Note that the vena cava does not receive blood directly from the GI tract, except the lower rectum and anal canal.

Clinical Correlate

The **splenic flexure** is the most common site of bowel ischemia.

Clinical Correlate

The **left renal vein** may be compressed by an **aneurysm of the superior mesenteric artery** as the vein crosses anterior to the aorta. Patients with compression of the left renal vein may have renal and adrenal hypertension on the left, and, in males, a varicocele on the left.

Note that the **right tributaries** (right gonadal, right suprarenal) drain separately into the inferior vena cava. But on the left side, the left gonadal and left suprarenal veins drain into the left renal vein, which then drains into the vena cava. The left renal vein crosses anterior to the aorta, just inferior to the origin of the superior mesenteric artery.

The drainage of the inferior vena cava and its tributaries is shown in Figure III-3-18.

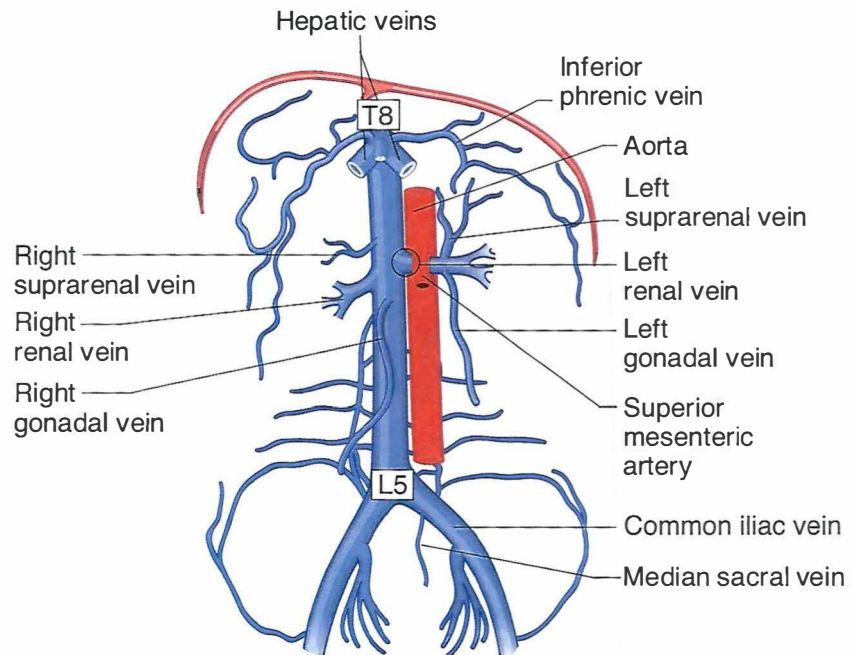

Figure III-3-18. Inferior Vena Cava and Tributaries

Hepatic Portal System

The **hepatic portal system** is an extensive network of veins that receives the blood flow from the GI tract above the pectinate line. The venous flow is carried to the liver via the **hepatic portal vein** where it enters the liver sinusoids, which drain to the hepatic veins, which then drain into the inferior vena cava and ultimately into the right atrium.

The hepatic portal vein is formed by the union of the **superior mesenteric** (drains midgut) and **splenic** (drains foregut) veins posterior to the **neck of the pancreas**. The **inferior mesenteric vein** (drains hindgut) usually drains into splenic vein. (Figure III-3-19).

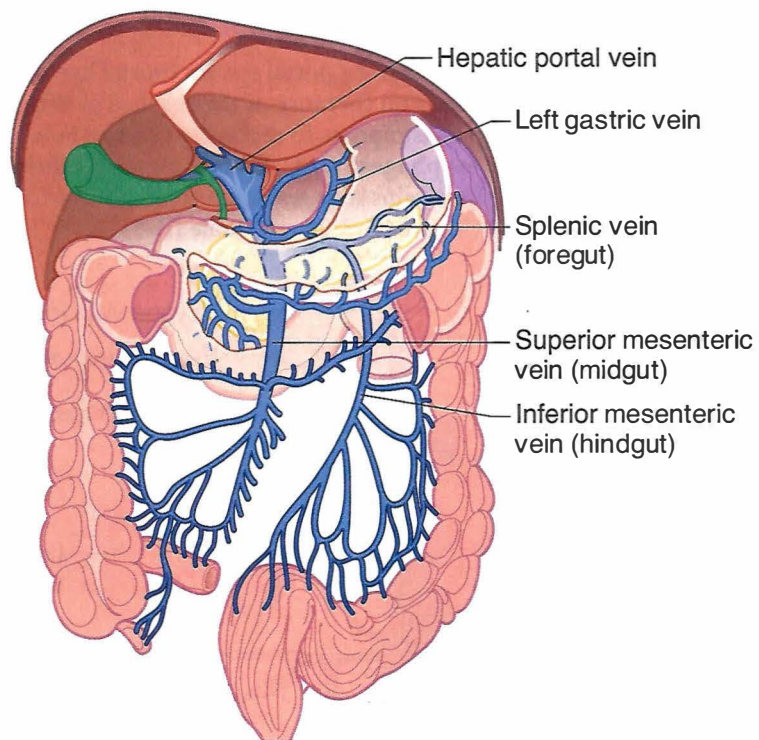

Figure III-3-19A. Hepatic Portal System

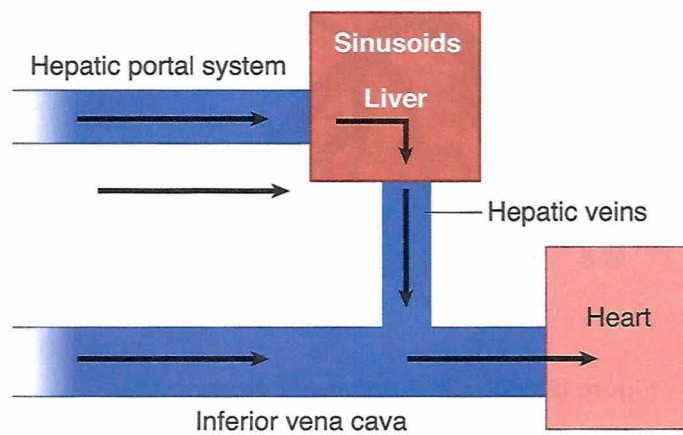

Figure III-3-19B. Comparison of Normal Caval and Portal Blood Flow

Portacaval (Systemic) Anastomoses

If there is an obstruction to flow through the portal system (portal hypertension), blood can flow in a retrograde direction (because of the absence of valves in the portal system) and pass through anastomoses to reach the caval system. Sites for these anastomoses include the **esophageal veins**, **rectal veins**, and **thoracoepi-gastric veins**. Enlargement of these veins may result in esophageal varices, hemorrhoids, and a caput medusae (Figure III-3-20 and Table III-3-4).

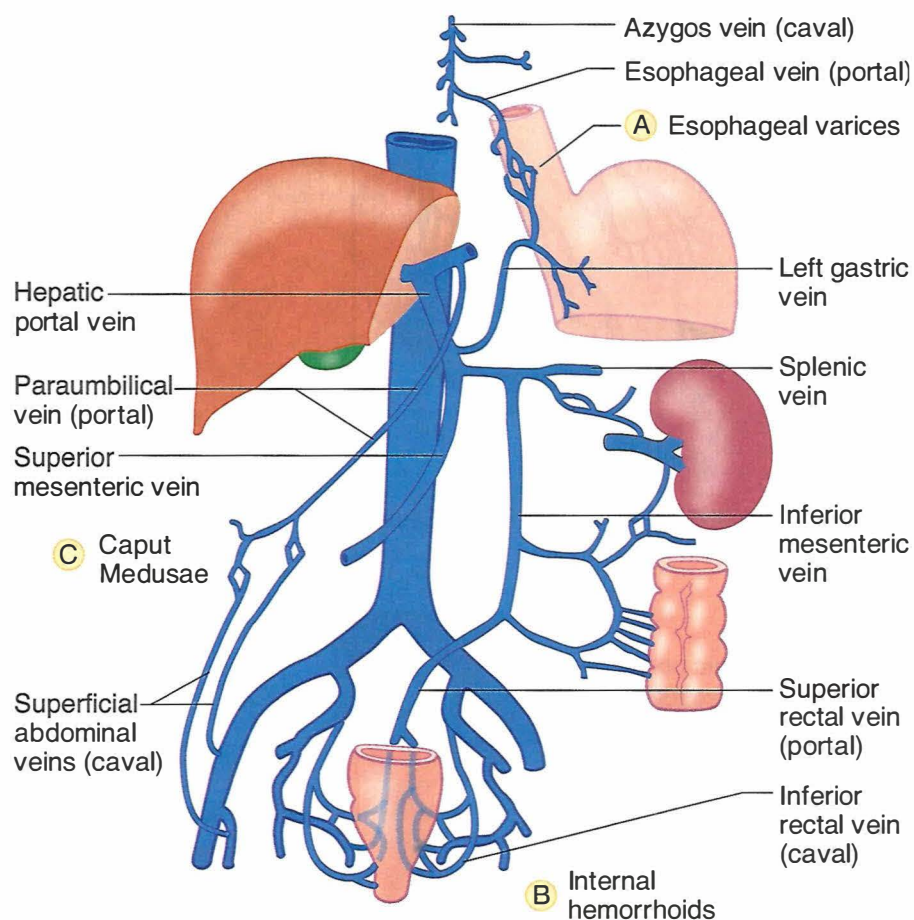

Figure III-3-20. Chief Portacaval Anastomoses

Table III-3-4. Sites of Portacaval Anastomoses

Sites of Anastomoses	Portal	Caval	Clinical Signs
Umbilicus	Paraumbilical veins	Superficial veins of the anterior abdominal wall	Caput medusa
Rectum	Superior rectal veins (inferior mesenteric vein)	Inferior rectal veins (internal iliac vein)	Internal hemorrhoids
Esophagus	Esophageal veins (left gastric veins)	Veins of the thoracic esophagus, which drain into the azygos system	Esophageal varices

POSTERIOR ABDOMINAL BODY WALL

Embryology of Kidneys and Ureter

Renal development is characterized by 3 successive, slightly overlapping kidney systems: pronephros, mesonephros, and metanephros (Figure III-3-21).

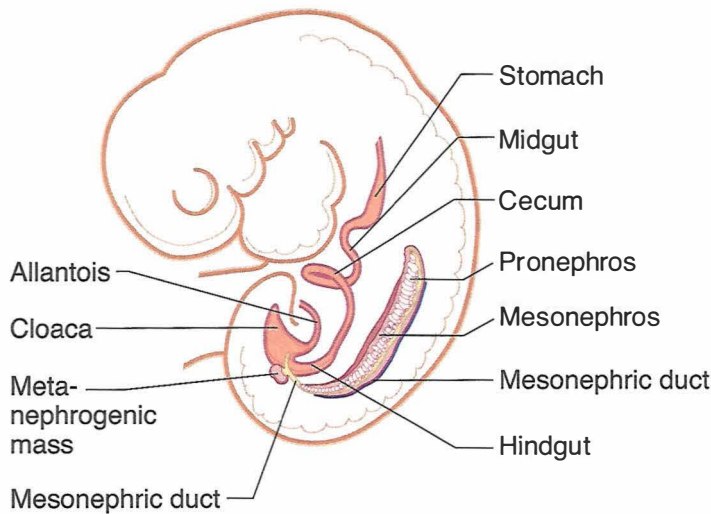

Figure III-3-21. Pronephros, Mesonephros, and Metanephros

Pronephros

During week 4, segmented nephrotomes appear in the cervical intermediate mesoderm of the embryo. These structures grow laterally and canalize to form nephric tubules. The first tubules formed regress before the last ones are formed. By the end of week 4, the pronephros disappears and does not function.

Mesonephros

In week 5, the mesonephros appears as S-shaped tubules in the intermediate mesoderm of the thoracic and lumbar regions of the embryo.

- The medial end of each tubule enlarges to form a Bowman's capsule into which a tuft of capillaries, or glomerulus, invaginates.
- The lateral end of each tubule opens into the **mesonephric (Wolffian) duct**, an intermediate mesoderm derivative. The duct drains into the hindgut.
- Mesonephric tubules function temporarily and degenerate by the beginning of month 3. The mesonephric duct persists in the male as the ductus epididymidis, ductus deferens, and the ejaculatory duct. It disappears in the female.

Metanephros

During week 5, the metanephros, or permanent kidney, develops from 2 sources: the **ureteric bud**, a diverticulum of the mesonephric duct, and the **metanephric mass** (blastema), from intermediate mesoderm of the lumbar and sacral regions (Figure III-3-22).

The **ureteric bud** penetrates the metanephric mass, which condenses around the diverticulum to form the metanephrogenic cap. The bud dilates to form the renal pelvis, which subsequently splits into the cranial and caudal major calyces. Each major calyx buds into the metanephric tissue to form the minor calyces. One to 3 million collecting tubules develop from the minor calyces, thus forming the renal pyramids. The ureteric bud forms the **drainage components** of the urinary system (calyces, pelvis, ureter).

Penetration of collecting tubules into the **metanephric mass** induces cells of the tissue cap to form **nephrons**, or excretory units.

- Lengthening of the excretory tubule gives rise to the proximal convoluted tubule, the loop of Henle, and the distal convoluted tubule.

Positional change of the kidneys

The kidneys develop in the pelvis but appear to ascend into the abdomen as a result of fetal growth of the lumbar and sacral regions. With their ascent, the ureters elongate, and the kidneys become vascularized by arteries which arise from the abdominal aorta.



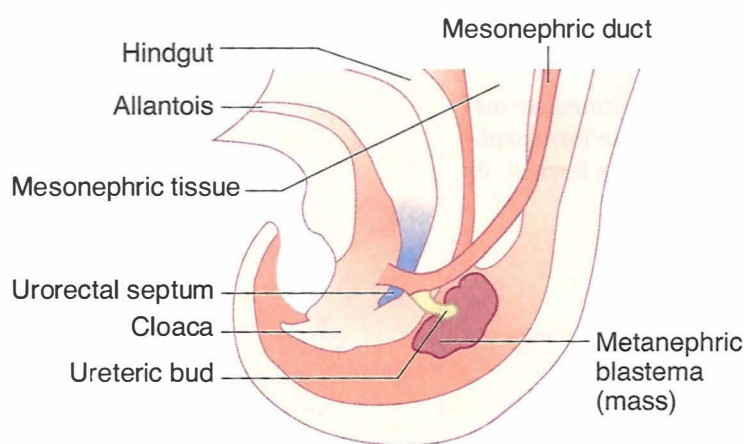

End of Week 5



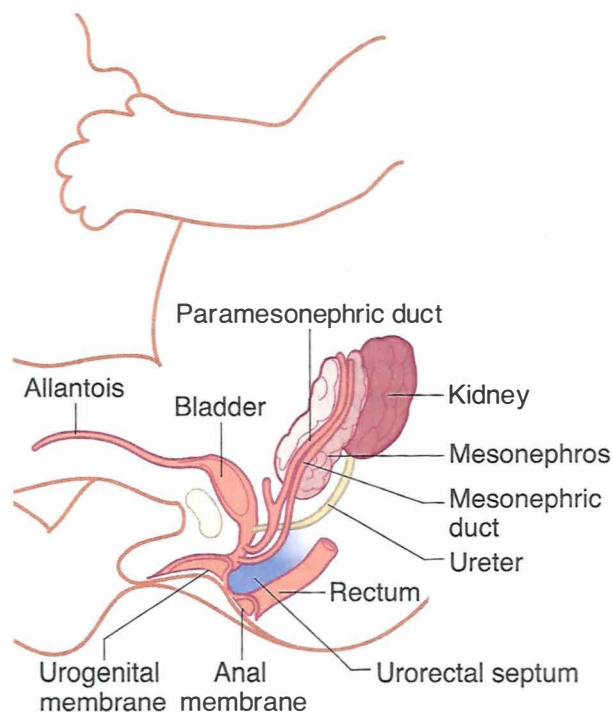

End of Week 8

Figure III-3-22. Development of the Urinary System

Embryology of Bladder and Urethra

The **hindgut** does not rotate but it is divided into 2 parts by the **urorectal septum**. The urorectal septum divides the cloaca into the **anorectal canal** and the **urogenital sinus** by week 7 (Figure III-3-23).

The **urogenital sinus** is divided into 3 parts:

- The **upper** (cranial) and largest part of the urogenital sinus (endoderm) becomes the **urinary bladder**, which is initially continuous with the **allantois**.
 - The lumen of the allantois becomes obliterated to form a fibrous cord, the **urachus**. The urachus connects the apex of the bladder to the umbilicus. In the adult, this structure becomes the **median umbilical ligament**.
 - The **trigone of the bladder** is formed by the incorporation of the caudal mesonephric ducts into the dorsal bladder wall. This mesodermal tissue is eventually covered by endodermal epithelium so that the entire lining of the bladder is of **endodermal origin**. The smooth muscle of the bladder is derived from splanchnic mesoderm.
 - The mesonephric ducts also from the **ejaculatory ducts** as they enter the prostatic urethra.
- The **middle** part of the urogenital sinus (endoderm) will form all of the **urethra** of the female and the **prostatic, membranous, and proximal spongy urethra** in the male.
 - The **prostate gland** in the male is formed by an endodermal outgrowth of the prostatic urethra.
- The **inferior** part of the sinus forms the **lower vagina** and contributes to the primordia of the penis or the clitoris.

The **anorectal canal** forms the hindgut distally to the pectinate line.

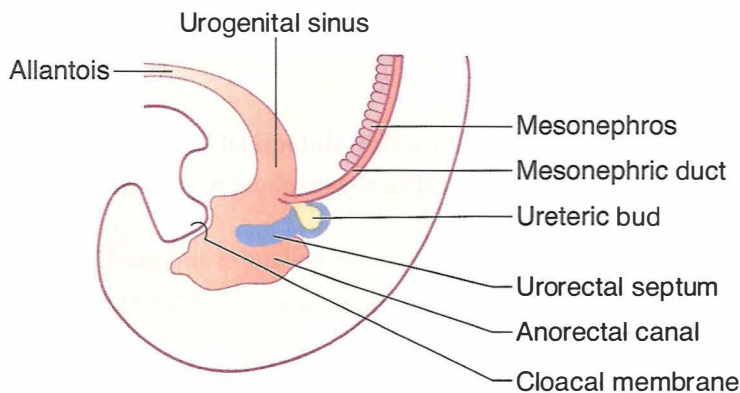

Figure III-3-23. Development of Bladder and Urethra

Congenital Abnormalities of the Renal System

- **Renal agenesis**

Renal agenesis results from failure of one or both kidneys to develop because of early degeneration of the ureteric bud. Unilateral agenesis is fairly common; bilateral agenesis is fatal (associated with oligohydramnios, and the fetus may have **Potter sequence**: clubbed feet, pulmonary hypoplasia, and craniofacial anomalies).

- **Pelvic and horseshoe kidney**

Pelvic kidney is caused by a failure of one kidney to ascend. **Horseshoe kidney** (usually **normal renal function**, predisposition to calculi) is a fusion of both kidneys at their ends and failure of the fused kidney to ascend. The horseshoe kidney hooks under the origin of the **inferior mesenteric artery**.

- **Double ureter**

Caused by the early splitting of the ureteric bud or the development of 2 separate buds

- **Patent urachus**

Failure of the allantois to be obliterated results in urachal fistulas or sinuses. In male children with congenital valvular obstruction of the prostatic urethra or in older men with enlarged prostates, a patent urachus may cause drainage of urine through the umbilicus.

Posterior Abdominal Wall and Pelvic Viscera

Kidneys

The kidneys are a pair of bean-shaped organs approximately 12 cm long. They extend from vertebral level T12 to L3 when the body is in the erect position (Figure III-3-24A and -24B). The right kidney is positioned slightly lower than the left because of the mass of the liver.

- **Kidney's Relation to the Posterior Abdominal Wall**

Both kidneys are in contact with the diaphragm, psoas major, and quadratus lumborum (Figure III-3-24).

- Right kidney—contacts the above structures and the 12th rib
- Left kidney—contacts the above structures and the 11th and 12th ribs

Ureters

Ureters are fibromuscular tubes that connect the kidneys to the urinary bladder in the pelvis. They run posterior to the ductus deferens in males and posterior to the uterine artery in females. They begin as continuations of the renal pelves and run retroperitoneally, crossing the external iliac arteries as they pass over the pelvic brim.

Ureter's Relation to the Posterior Abdominal Wall

The ureter lies on the **anterior surface** of the **psoas major muscle**.

Clinical Correlate

Blockage by Renal Calculi

The most common sites of ureteral constriction susceptible to blockage by renal calculi are:

- Where the renal pelvis joins the ureter
- Where the ureter crosses the pelvic inlet
- Where the ureter enters the wall of the urinary bladder

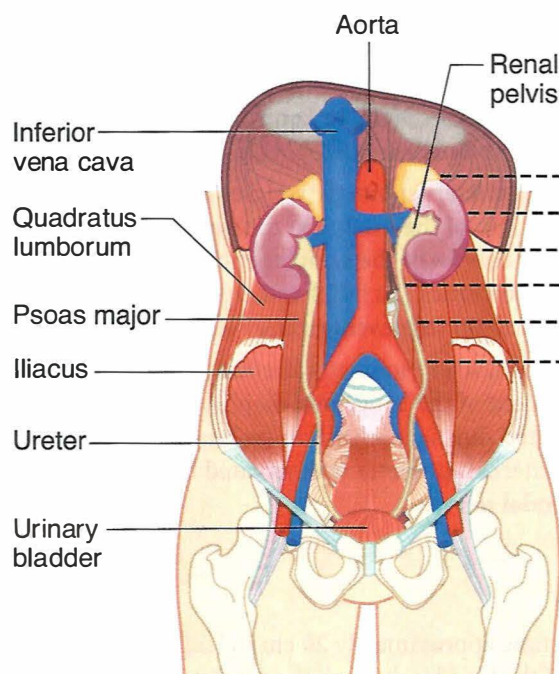

Figure III-3-24A. Muscles of the Posterior Abdominal Wall

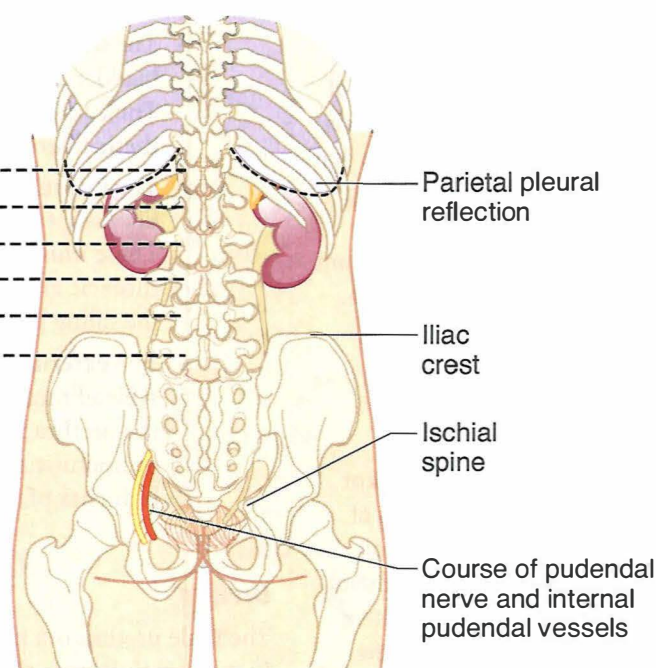

Figure III-3-24B. Bony Landmarks of the Posterior Abdominal Wall

Urinary Bladder

• Structure

- The urinary bladder is covered superiorly by peritoneum.
- The body is a hollow muscular cavity.
- The neck is continuous with the urethra (Figures III-3-26 and -27).
- The trigone is a smooth, triangular area of mucosa located internally at the base of the bladder.
- The base of the triangle is superior and bounded by the 2 openings of the ureters. The apex of the trigone points inferiorly and is the opening for the urethra.

• Blood Supply

- The bladder is supplied by vesicular branches of the internal iliac arteries.
- The vesicular venous plexus drains to internal iliac veins.

• Lymphatics

- Drain to the external and internal iliac nodes

• Innervation

- Parasympathetic innervation is from sacral segments S2, S3, and S4. The preganglionic parasympathetic fibers travel in **pelvic splanchnic nerves** to reach the **detrusor muscle**.
- Sympathetic innervation is through fibers derived from L1 through L2 (**lumbar splanchnics**). These fibers supply the **trigone muscle** and the **internal urethral sphincter**.

In A Nutshell

Parasympathetic fibers facilitate micturition and sympathetic fibers inhibit micturition.

Clinical Correlate

Spastic bladder results from lesions of the spinal cord **above the sacral spinal cord levels**. There is a loss of inhibition of the parasympathetic nerve fibers that innervate the detrusor muscle during the filling stage. Thus, the detrusor muscle responds to a minimum amount of stretch, causing urge incontinence.

Clinical Correlate

Atonic bladder results from lesions **to the sacral spinal cord segments** or the sacral spinal nerve roots. Loss of pelvic splanchnic motor innervation with loss of contraction of the detrusor muscle results in a full bladder with a continuous dribble of urine from the bladder.

Clinical Correlate

Weakness of the **puborectalis** part of the levator ani muscle may result in **rectal incontinence**.

Weakness of the **sphincter urethrae** part of the urogenital diaphragm may result in **urinary incontinence**.

• Muscles

- The **detrusor muscle** forms most of the smooth-muscle walls of the bladder and contracts during emptying of the bladder (micturition). The contraction of these muscles is under control of the parasympathetic fibers of the **pelvic splanchnics** (S2, 3, 4)
- The **internal urethral sphincter** (sphincter vesicae) is smooth-muscle fibers that enclose the origin of the urethra at the **neck of the bladder**. These muscles are under control of the sympathetic fibers of the lower thoracic and **lumbar splanchnics** (T11-L2) and are activated during the filling phase of the bladder to prevent urinary leakage.
- The **external urethral sphincter** (sphincter urethrae) is the voluntary skeletal muscle component of the urogenital diaphragm that encloses the urethra and is **relaxed** during micturition (voluntary muscle of micturition). The external sphincter is innervated by perineal branches of the **pudendal nerve**.

Urethra

The male urethra is a muscular tube approximately 20 cm in length. The urethra in men extends from the neck of the bladder through the prostate gland (prostatic urethra) to the urogenital diaphragm of the perineum (membranous urethra), and then to the external opening of the glans (penile or spongy urethra) (Figure III-3-26).

The male urethra is anatomically divided into 3 portions: prostatic, membranous, and spongy (penile).

- The **distal spongy urethra** of the male is derived from the ectodermal cells of the glans penis.

The female urethra is approximately 4 cm in length and extends from the neck of the bladder to the external urethral orifice of the vulva (Figure III-3-27).

PELVIS

Pelvic and Urogenital Diaphragms

The **pelvic and urogenital diaphragms** (Figure III-3-25) are 2 important skeletal muscle diaphragms that provide support of the pelvic and perineal structures. They are each innervated by branches of the pudendal nerve.

- The **pelvic diaphragm** forms the muscular floor of the pelvis and separates the pelvic cavity from the perineum. The pelvic diaphragm is a strong support for the pelvic organs and transmits the distal parts of the genitourinary system and GI tract from the pelvis to the perineum.
 - The diaphragm is formed by 2 layers of fascia and the 2 muscles: the **levator ani** and coccygeus.
 - The **puborectalis** component of the levator ani muscle forms a muscular sling around the anorectal junction, marks the boundary between the rectum and anal canal and is important in fecal continence.

- The muscular **urogenital diaphragm** (Figure III-3-25) is located in the perineum inferior to the pelvic diaphragm. It is formed by 2 muscles (**sphincter urethrae** and deep transverse perineus muscles) which extend horizontally between the 2 ischiopubic rami.
 - The diaphragm is penetrated by the urethra in the male and the urethra and vagina in the female.
 - The sphincter urethrae muscle serves as an **external urethral sphincter** (voluntary muscle of micturition) which surrounds the membranous urethra and maintains urinary continence.

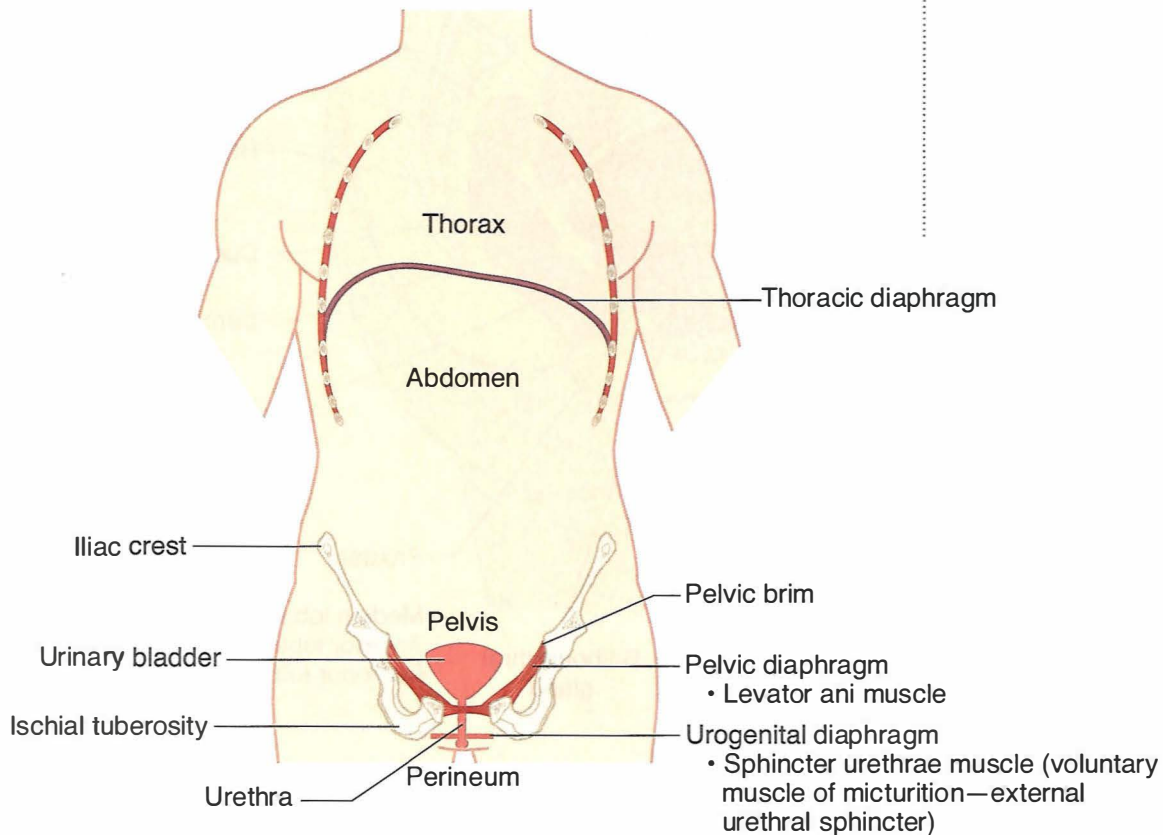

Figure III-3-25. Pelvic Diaphragm

Male Pelvic Viscera

The position of organs and peritoneum in the male pelvis is illustrated in Figure III-3-26.

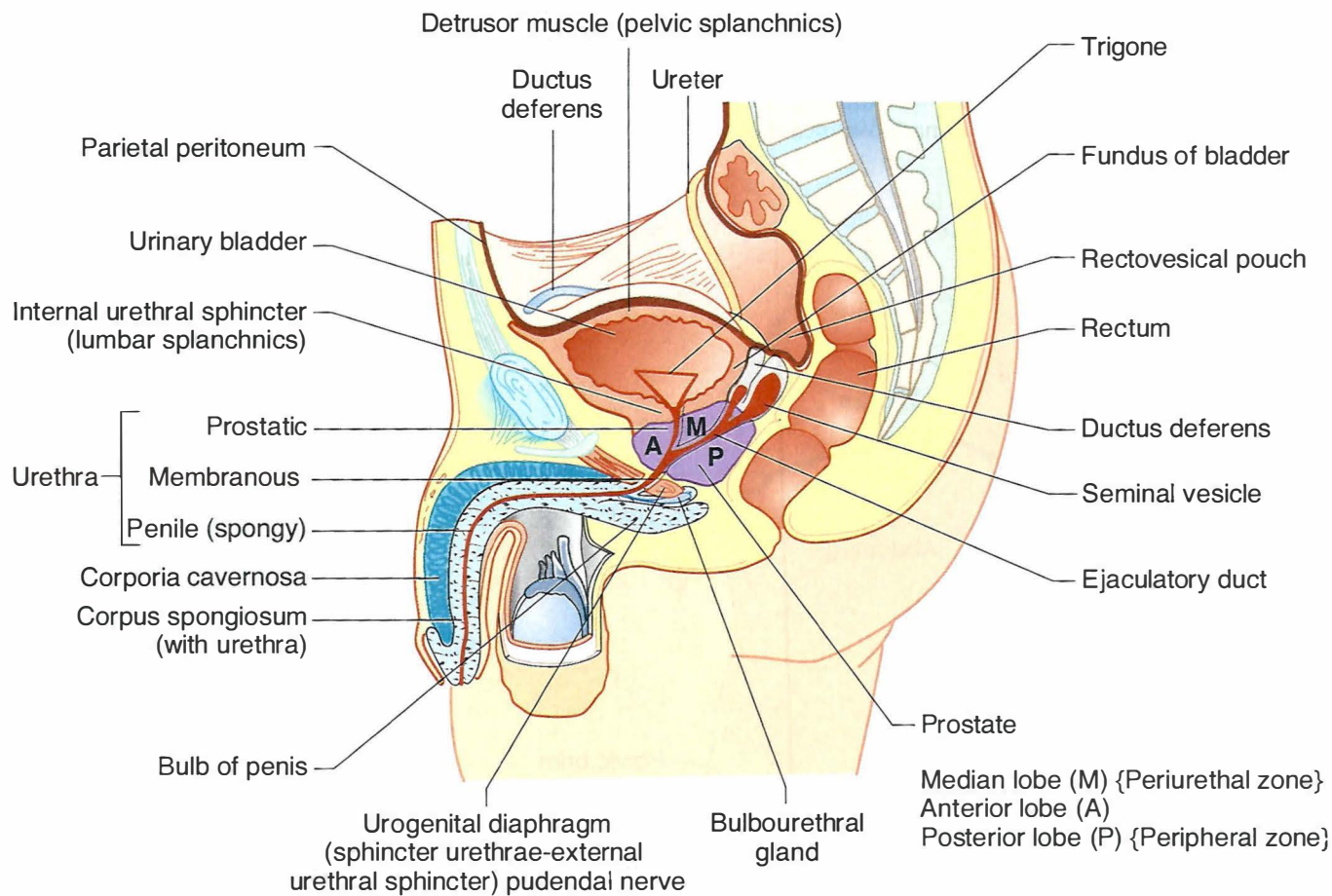

Figure III-3-26. Male Pelvis

Clinical Correlate

Hyperplasia of the Prostate

An enlarged prostate gland will compress the urethra. The patient will complain of the urge to urinate often and has difficulty with starting urination.

Because the prostate gland is enclosed in a dense connective tissue capsule, hypertrophy will compress the prostatic portion of the urethra.

Female Pelvic Viscera

The position of organs and peritoneum in the female pelvis is illustrated in Figure III-3-27.

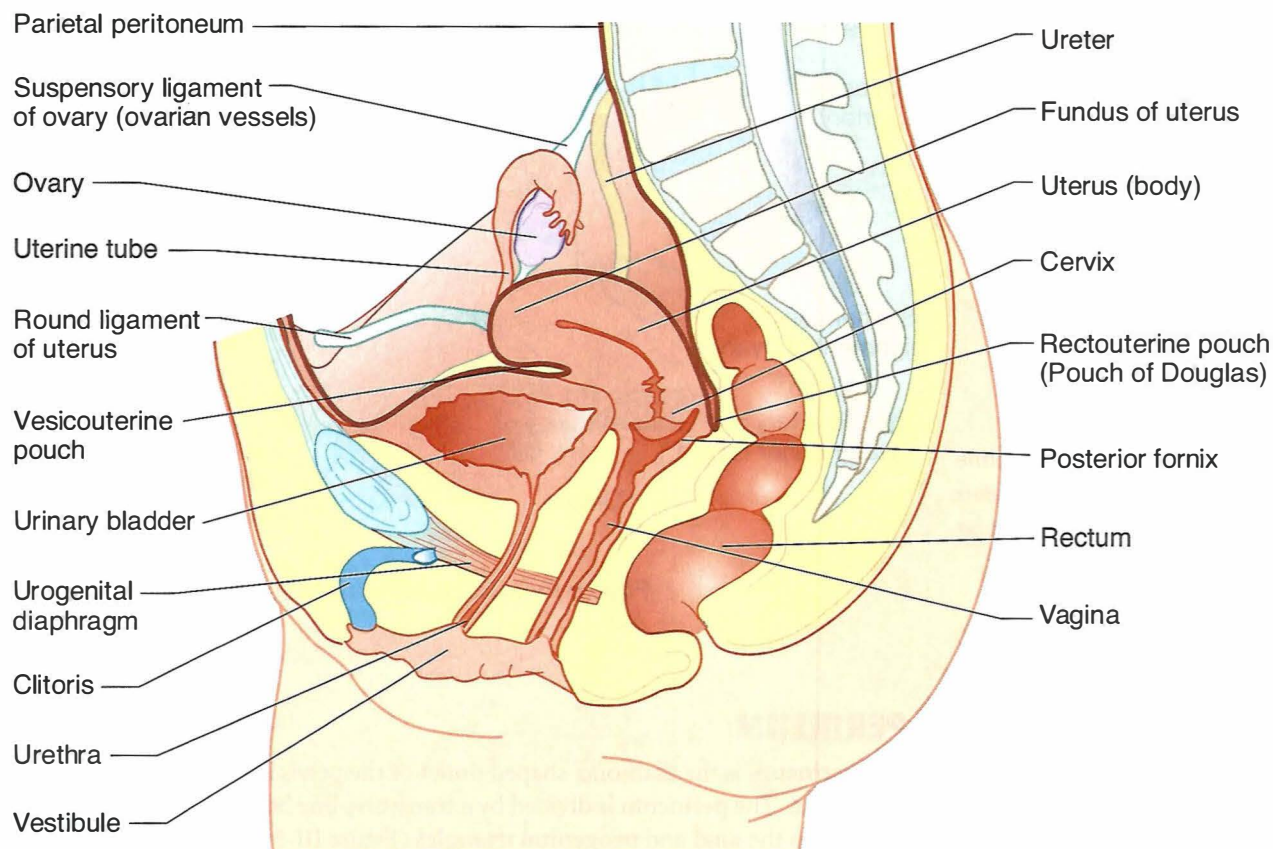

Figure III-3-27. Female Pelvis

Clinical Correlate

The ureter courses just medial to the suspensory ligament of the ovary and must be protected when ligating the ovarian vessels.

Clinical Correlate

Support for pelvic viscera is provided by the pelvic and urogenital diaphragms, perineal membrane, perineal body, and the transverse (cardinal) cervical and uterosacral ligaments. Weakness of support structures may result in **prolapse** of the uterus into the vagina or **herniation** of the bladder or rectum into the vagina.

Clinical Correlate

The ureter passes **inferior** to the uterine artery 1 to 2 centimeters from the cervix ("water under the bridge") and must be avoided during surgical procedures.

Clinical Correlate

A **pudendal nerve block** to anesthetize the perineum is performed as the pudendal nerve crosses posterior to the **ischial spine** (Figure III-3-24B).

Uterus and Broad Ligament

Figure III-3-28 illustrates a **posterior view** of the female reproductive tract.

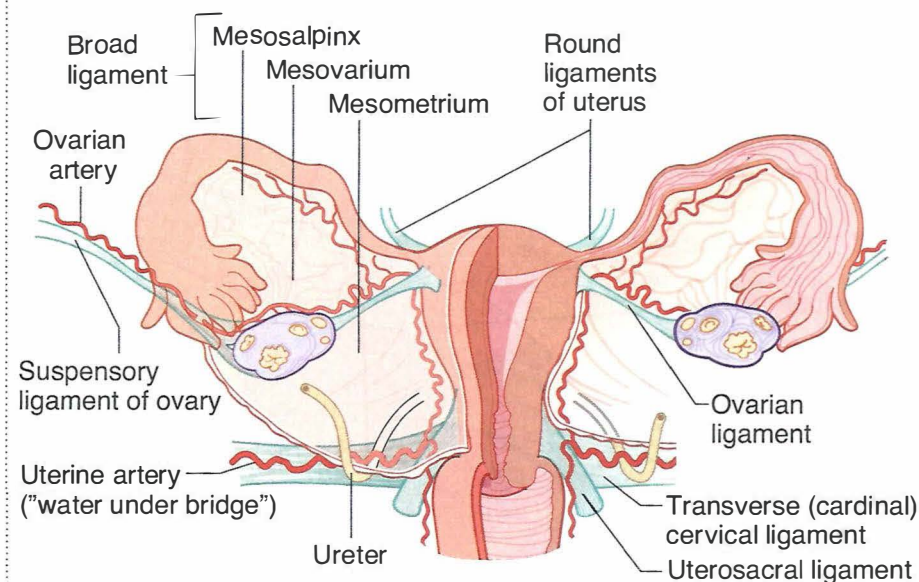

Figure III-3-28. Broad Ligament

PERINEUM

The **perineum** is the diamond-shaped outlet of the pelvis located below the pelvic diaphragm. The perineum is divided by a transverse line between the ischial tuberosities into the **anal** and **urogenital triangles** (Figure III-3-29).

- The sensory and motor innervation to the perineum is provided by the **pudendal nerve** (S2, 3, 4) of the sacral plexus.
- The blood supply is provided by the **internal pudendal artery**, a branch of the internal iliac artery.
- The pudendal nerve and vessels cross the ischial spine posteriorly to enter the perineum (Figure III-3-24 B).

Anal Triangle

The **anal triangle** is posterior and contains the **anal canal** surrounded by the fat-filled **ischioanal fossa**.

- The anal canal is guarded by a smooth-muscle **internal anal sphincter** innervated by the ANS and an **external anal sphincter** of skeletal muscle innervated by the pudendal nerve.
- The pudendal canal transmitting the pudendal nerve and internal pudendal vessels is found on the lateral aspect of the ischioanal fossa (Figure III-3-29).

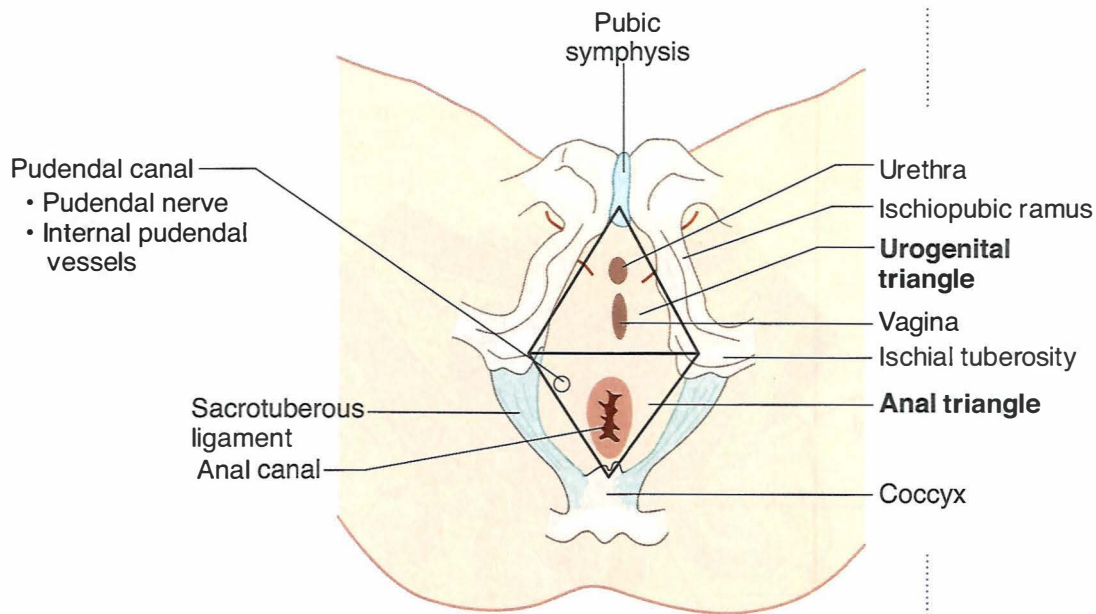

Figure III-3-29. Perineum of Female

Urogenital Triangle

The **urogenital triangle** forms the anterior aspect of the perineum and contains the superficial and root structures of the external genitalia. The urogenital triangle is divided into **superficial** and **deep perineal spaces (pouches)** (Figure III-3-30).

Superficial Perineal Pouch (Space)

The superficial perineal pouch is located between the **perineal membrane** of the urogenital diaphragm and the **superficial perineal (Colles') fascia**.

It contains:

- Crura of penis or clitoris: erectile tissue
- Bulb of penis (in the male): erectile tissue; contains urethra
- Bulbs of vestibule (in the female): erectile tissue in lateral walls of vestibule
- Ischiocavernosus muscle: skeletal muscle that covers crura of penis or clitoris
- Bulbospongiosus muscle: skeletal muscle that covers bulb of penis or bulb of vestibule
- Greater vestibular (Bartholin) gland (in female only): homologous to Cowper gland

Deep Perineal Pouch (Space)

The deep perineal pouch is formed by the fasciae and muscles of the **urogenital diaphragm**. It contains:

- Sphincter urethrae muscle—serves as voluntary external sphincter of the urethra

In A Nutshell

The **bulbourethral (Cowper) glands** are located in the **deep perineal pouch** of the male.

The **greater vestibular (Bartholin) glands** are located in the **superficial perineal pouch** of the female.

- Deep transverse perineal muscle
- Bulbourethral (Cowper) gland (in the male only)—duct enters bulbar urethra

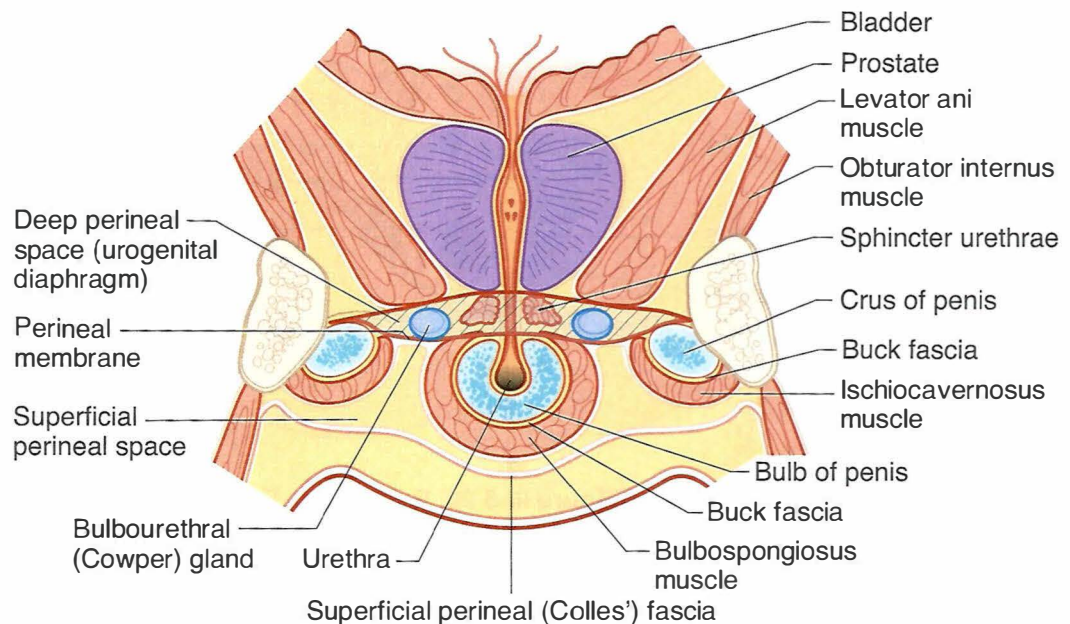

Figure III-3-30. Superficial and Deep Perineal Pouches of Male

Clinical Correlate

In the male, injury to the bulb of the penis may result in extravasation of urine from the urethra into the superficial perineal space. From this space, urine may pass into the scrotum, into the penis, and onto the anterior abdominal wall in the plane deep to Scarpa fascia.

External Genitalia

Male

Crura of penis are continuous with the corpora cavernosa of the penis.

Bulb of penis is continuous with corpus spongiosum of the penis (contains urethra).

Corpora cavernosa and corpus spongiosum form the shaft of the penis.

Male Reproductive Physiology

Penile Erection

- Erection occurs in response to **parasympathetic** stimulation (pelvic splanchnic nerves).
- **Nitric oxide** is released, causing relaxation of the corpus cavernosum and corpus spongiosum, which allows blood to accumulate in the trabeculae of erectile tissue.

Emission

- **Sympathetic** nervous system stimulation (lumbar splanchnic nerves) mediates movement of mature spermatozoa from the epididymis and vas deferens into the ejaculatory duct.
- Accessory glands, such as the *bulbourethral* (Cowper) glands, prostate, and seminal vesicles, secrete fluids that aid in sperm survival and fertility.

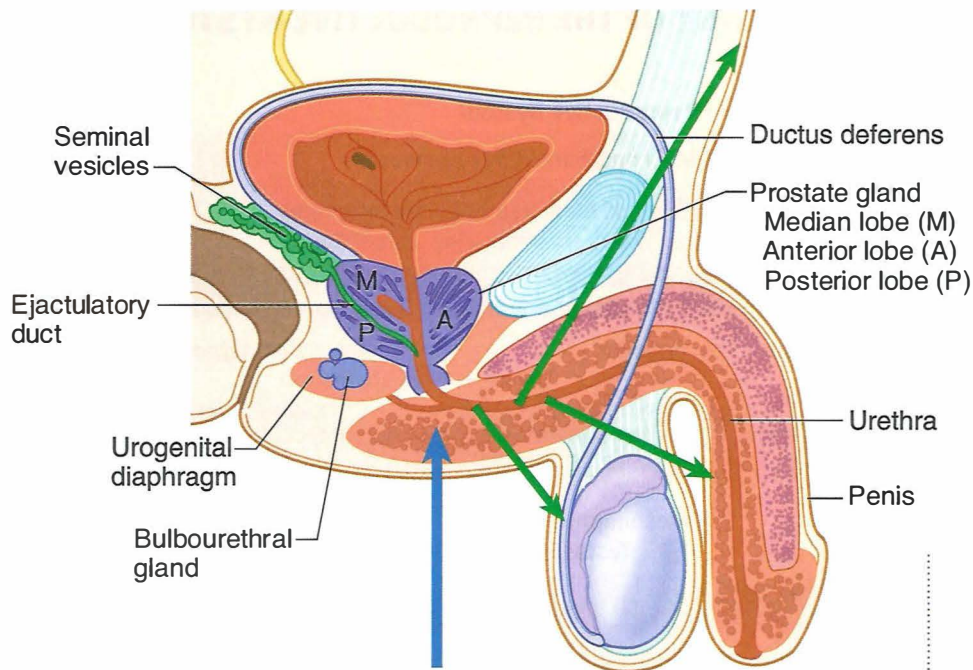

Figure III-3-30A. Male Reproductive System

Ejaculation

- **Somatic motor efferents** (pudendal nerve) that innervate the bulbospongiosus and ischiocavernosus muscles at the base of the penis stimulate the rapid ejection of semen out the urethra during ejaculation. Peristaltic waves in the vas deferens aid in a more complete ejection of semen through the urethra.

Female

Crura of the clitoris are continuous with the corpora cavernosa of the clitoris.

Bulbs of vestibule are separated from the vestibule by the labia minora.

Urethra and vagina empty into the vestibule.

Duct of greater vestibular glands enters the vestibule.

Pelvic and Perineal Innervation

The **pudendal nerve (S2, S3, S4 ventral rami)** and its branches innervate the skeletal muscles in the pelvic and urogenital diaphragms, the external anal sphincter and the sphincter urethrae, skeletal muscles in both perineal pouches, and the skin that overlies the perineum.

EMBRYOLOGY OF THE REPRODUCTIVE SYSTEM

Table III-3-5. Embryology of Reproductive System

Male and Female Development		
Adult Female and Male Reproductive Structures Derived From Precursors of the Indifferent Embryo		
Adult Female	Indifferent Embryo	Adult Male
Ovary, follicles, rete ovarii	Gonads	Testes, seminiferous tubules, rete testes
	TDF $\xrightarrow{+}$	
Uterine tubes, uterus, cervix, and upper part of vagina	Paramesonephric ducts	Appendix of testes
	MIF $\xrightarrow{-}$	
Duct of Gartner	Mesonephric ducts	Epididymis, ductus deferens, seminal vesicle, ejaculatory duct
	Testosterone $\xrightarrow{+}$	
Clitoris	Genital tubercle	Glans and body of penis
Labia minora	Urogenital folds	Ventral aspect of penis
Labia majora	Labioscrotal swellings	Scrotum

Abbreviations: DHT, dihydrotestosterone; MIF, Müllerian-inhibiting factors; TDF, testes-determining factor

Congenital Reproductive Anomalies

Female Pseudointersexuality

- 46,XX genotype
- Have ovarian (but no testicular) tissue and masculinization of the female external genitalia
- Most common cause is **congenital adrenal hyperplasia**, a condition in which the fetus produces excess androgens

Male Pseudointersexuality

- 46,XY genotype
- Testicular (but no ovarian) tissue and stunted development of male external genitalia
- Most common cause is inadequate production of dihydrotestosterone due to a 5 α -reductase deficiency

5 α -reductase 2 deficiency

- Caused by a mutation in the **5 α -reductase 2 gene** that renders 5 α -reductase 2 enzyme underactive in catalyzing the conversion of testosterone to dihydrotestosterone
- *Clinical findings*: underdevelopment of the penis and scrotum (microphallus, hypospadias, and bifid scrotum); prostate gland; epididymis, ductus deferens, seminal vesicle, and ejaculatory duct are normal
- At puberty, these patients undergo virilization due to an increased **T:DHT ratio**.

Complete androgen insensitivity (CAIS, or testicular feminization syndrome)

- Occurs when a fetus with a 46,XY genotype develops testes and female external genitalia with a rudimentary vagina; the uterus and uterine tubes are generally absent
- Testes may be found in the labia majora and are surgically removed to circumvent malignant tumor formation.
- Individuals present as normal-appearing females, and their psychosocial orientation is female despite their genotype.
- Most common cause is a mutation in the **androgen receptor (AR) gene** that renders the AR inactive.

Abnormalities of the Penis and Testis**Hypospadias**

- Occurs when the urethral folds fail to fuse completely, resulting in the external urethral orifice opening onto the **ventral** surface of the penis.
- Generally associated with a poorly developed penis that curves ventrally, known as **chordee**.

Epispadias

- Occurs when the external urethral orifice opens onto the **dorsal** surface of the penis.
- Generally associated with exstrophy of the bladder.

Undescended testes (cryptorchidism)

Occurs when the testes fail to descend into the scrotum. Normally occurs within 3 months after birth.

- Bilateral cryptorchidism results in sterility.
- The undescended testes may be found in the abdominal cavity or in the inguinal canal.

Hydrocele of the testes

Occurs when a small patency of the processus vaginalis remains so that peritoneal fluid can flow into the processus vaginalis. Results in a fluid-filled cyst near the testes.

RADIOLOGY OF THE ABDOMEN AND PELVIS

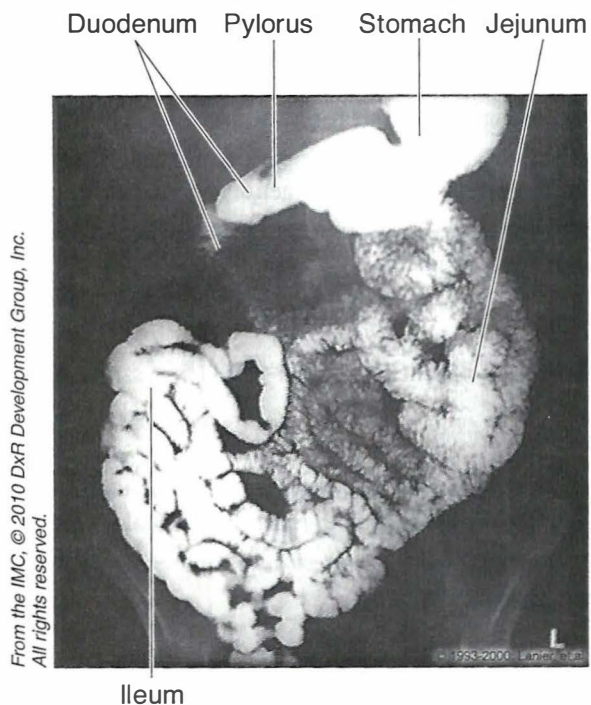

Figure III-3-31. Abdomen: Upper GI, Small Bowel

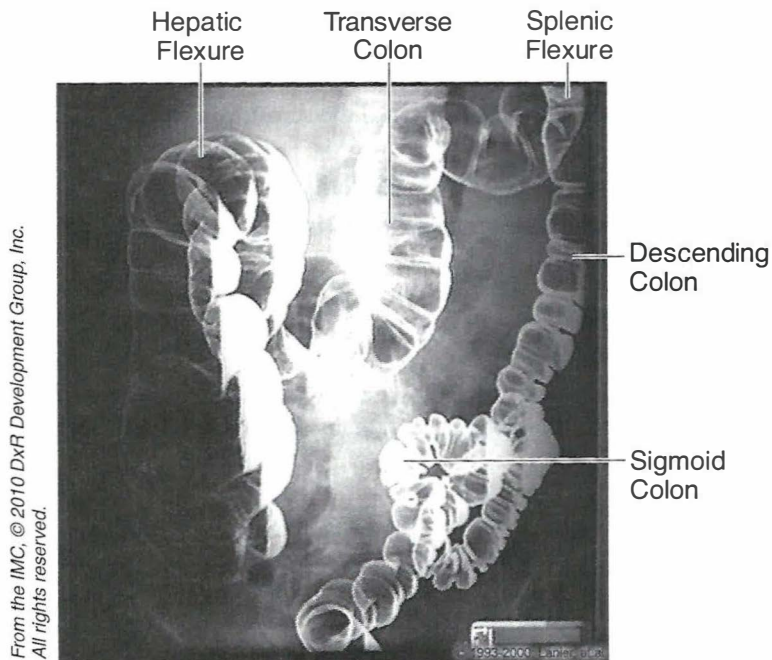

Figure III-3-32. Abdomen: Barium Enema

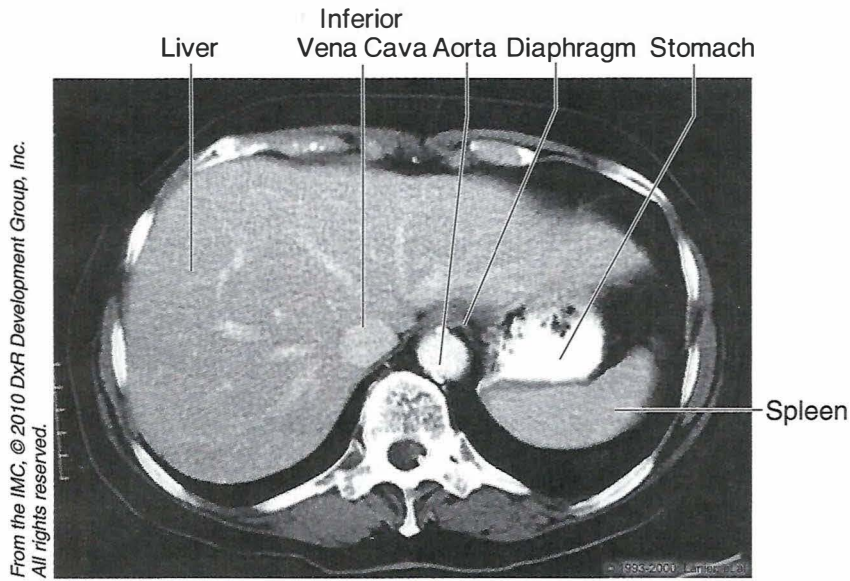

Figure III-3-33. Abdomen: CT, T11

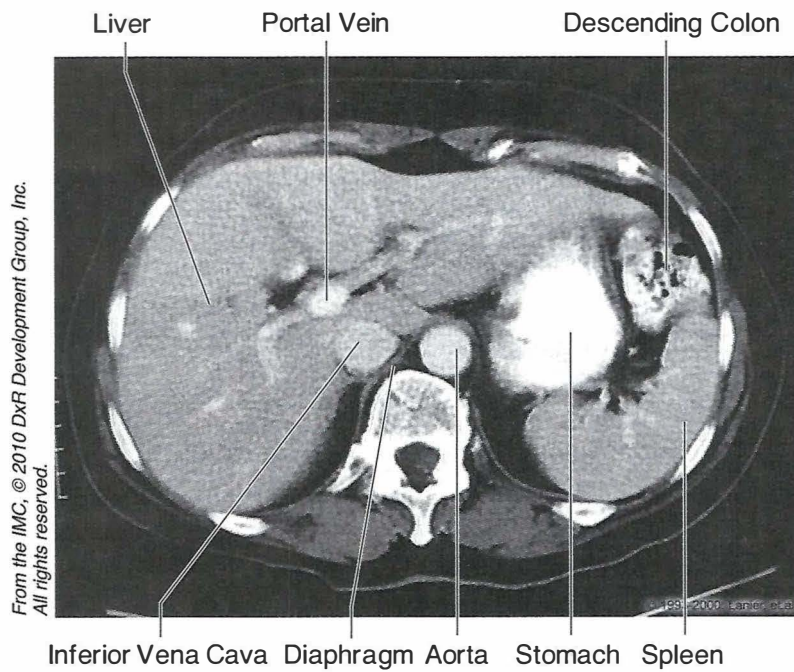

Figure III-3-34. Abdomen: CT, T12

From the IMC, © 2010 DxR Development Group, Inc.
All rights reserved.

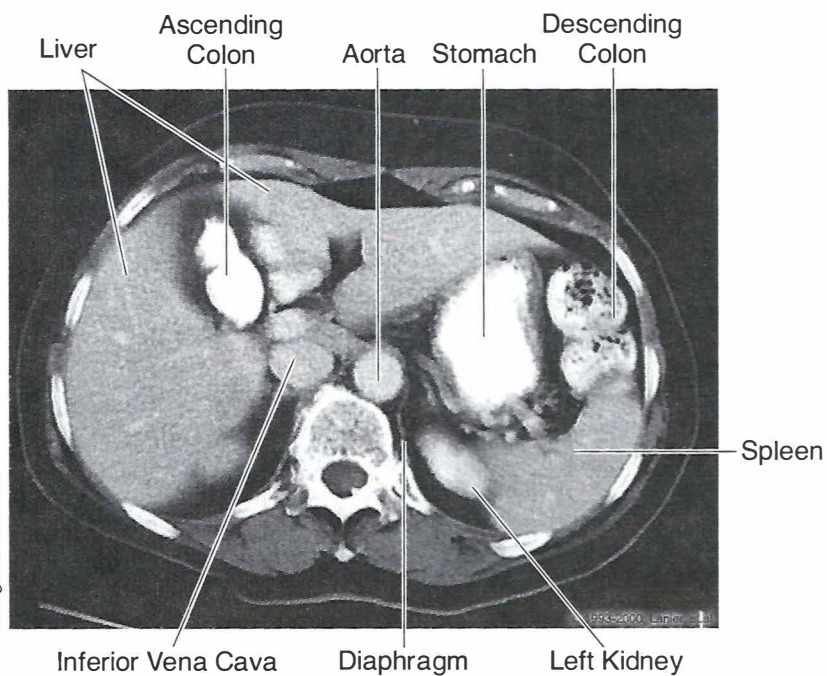

Figure III-3-35. Abdomen: CT, T12

From the IMC, © 2010 DxR Development Group, Inc.
All rights reserved.

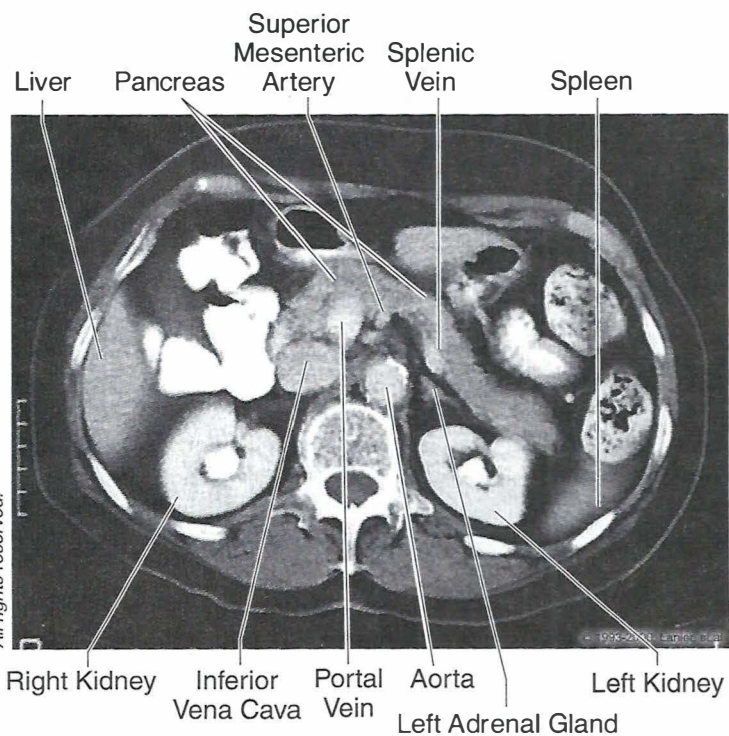

Figure III-3-36. Abdomen: CT, L1

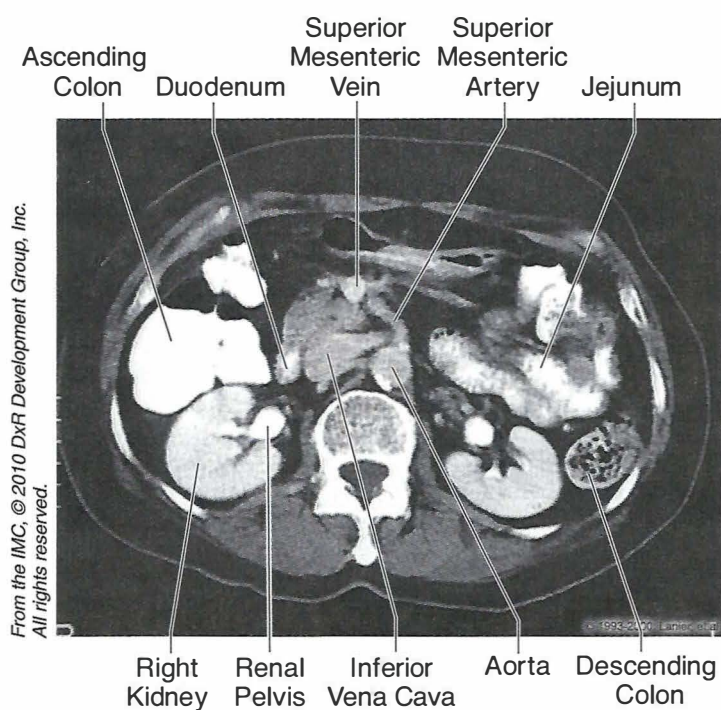

Figure III-3-37. Abdomen: CT, L2

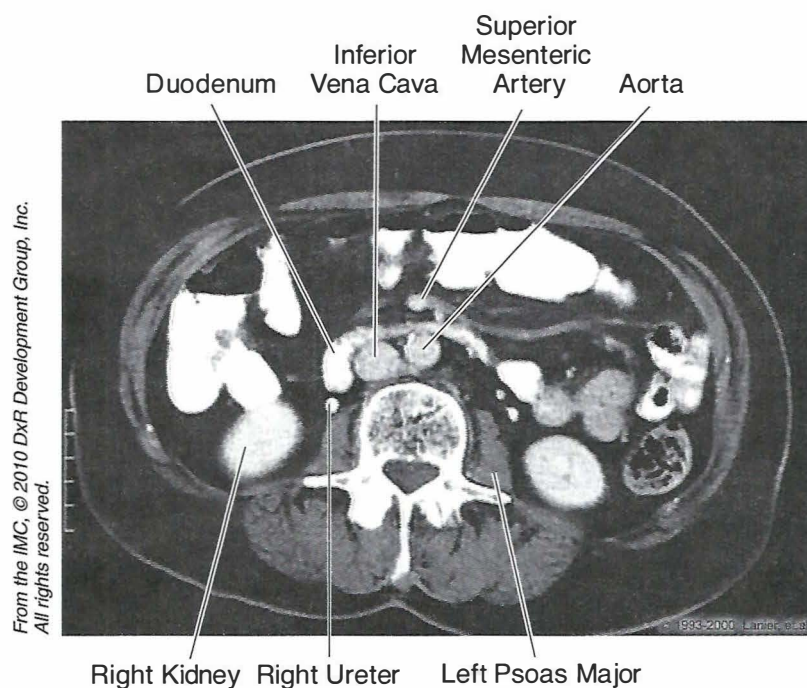

Figure III-3-38. Abdomen: CT, L3

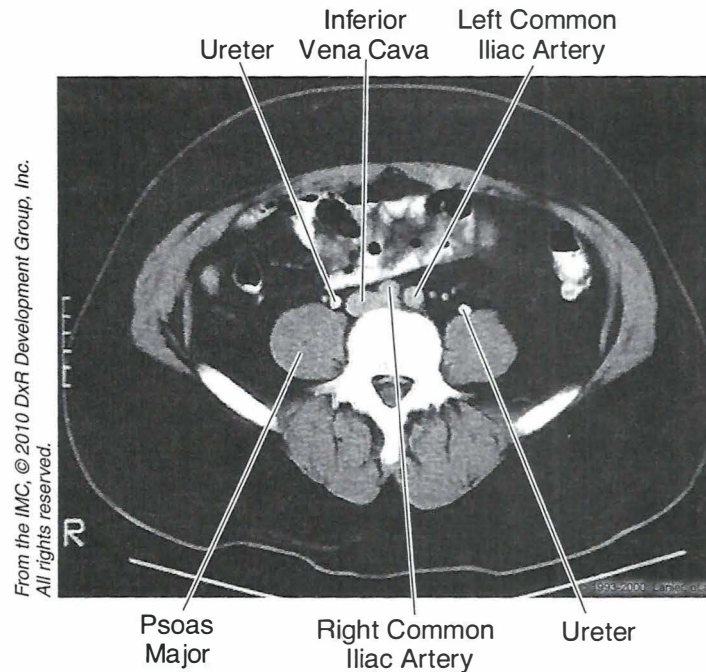

Figure III-3-39. Abdomen: CT, L4

Chapter Summary

- The abdominal wall consists primarily of 3 flat muscles (external oblique, internal oblique, and transversus abdominis muscles), rectus abdominis muscle, and the transversalis fascia.
- The inguinal canal contains the round ligament in the female and the spermatic cord in the male. The inguinal canal is an oblique canal through the lower abdominal wall beginning with the deep inguinal ring laterally and the superficial inguinal ring medially. Weakness of the walls of the canal can result in 2 types of inguinal hernias: direct and indirect.
- A direct hernia emerges through the posterior wall of the inguinal canal medial to the inferior epigastric vessels.
- An indirect hernia passes through the deep inguinal ring lateral to the inferior epigastric vessels and courses through the inguinal canal to reach the superficial inguinal ring.
- A persistent processus vaginalis often results in a congenital indirect inguinal hernia.
- The gastrointestinal (GI) system develops from the primitive gut tube formed by the incorporation of the yolk sac into the embryo during body foldings. The gut tube is divided in the foregut, midgut, and hindgut.
- Defects in the development of the GI tract include annular pancreas, duodenal atresia, Meckel diverticulum, and Hirschsprung disease.

(Continued)

Chapter Summary (*Cont'd*)

- The foregut, midgut, and hindgut are supplied by the celiac trunk, superior mesenteric artery, and inferior mesenteric artery, respectively. These arteries and their branches reach the viscera mainly by coursing in different parts of the visceral peritoneum. Venous return from the abdomen is provided by the tributaries of the inferior vena cava, except for the GI tract. Blood flow from the GI tract is carried by the hepatic portal system to the liver before returning to the inferior vena cava by the hepatic veins.
- Diseases of the liver result in obstruction of flow in the portal system and portal hypertension. Four collateral portal-caval anastomoses develop to provide retrograde venous flow back to the heart: esophageal, rectal, umbilical, and retroperitoneal.
- The viscera of the GI system are covered by the peritoneum, which is divided into the parietal layer lining the body wall and the visceral layer extending from the body wall and covering the surface of the viscera. Between these layers is the potential space called the peritoneal cavity.
- The peritoneal cavity is divided into the greater peritoneal sac and the lesser peritoneal sac (omental bursa). Entrance into the omental bursa from the greater sac is the epiploic foramen that is bound anteriorly by the lesser omentum and posteriorly by the inferior vena cava.
- The kidneys develop from intermediate mesoderm by 3 successive renal systems: pronephros, mesonephros, and metanephros. The mesonephric kidney is the first functional kidney that develops during the first trimester. The final or metanephric kidney develops from 2 sources: the ureteric bud that forms the drainage part of the kidney and the metanephric mass that forms the nephron of the adult kidney.
- The urinary bladder develops from the urogenital sinus, which is formed after division of the cloaca by the urorectal septum.
- The kidneys are located against the posterior abdominal wall between the T12 and L3 vertebrae. Posterior to the kidneys lie the diaphragm and the psoas major and quadratus lumborum muscles. The superior pole of the kidney lies against the parietal pleura posteriorly. The ureters descend the posterior abdominal wall on the ventral surface of the psoas major muscle and cross the pelvic brim to enter the pelvic cavity.

(Continued)

Chapter Summary (*Cont'd*)

Pelvis

- The pelvic cavity contains the inferior portions of the GI and urinary systems along with the reproductive viscera. The pelvic viscera and their relationships are shown for the male and female pelvis in Figures III-3-26 and III-3-27, respectively.
- There are 2 important muscular diaphragms related to the floor of the pelvis and the perineum: the pelvic diaphragm and the urogenital diaphragm, respectively. Both of these consist of 2 skeletal muscle components under voluntary control and are innervated by somatic fibers of the lumbosacral plexus.
- The pelvic diaphragm forms the floor of the pelvis where it supports the weight of the pelvic viscera and forms a sphincter for the anal canal. The urogenital diaphragm is located in the perineum (deep perineal space) and forms a sphincter for the urethra. Both diaphragms are affected by an epidural injection.
- The broad ligament of the female is formed by 3 parts: the mesosalpinx, which is attached to the uterine tube; the mesovarium attached to the ovary; and the largest component, the mesometrium, attached to the lateral surface of the uterus. In the base of the broad ligament, the ureter passes inferior to the uterine artery just lateral to the cervix.
- The suspensory ligament of the ovary is a lateral extension of the broad ligament extending upward to the lateral pelvic wall. This ligament contains the ovarian vessels, lymphatics, and autonomic nerves.

Perineum

- The perineum is the area between the thighs bounded by the pubic symphysis, ischial tuberosity, and coccyx. The area is divided into 2 triangles. Posteriorly, the anal triangle contains the anal canal, external anal sphincter, and the pudendal canal that contains the pudendal nerve and internal pudendal vessels. Anteriorly is the urogenital triangle, containing the external and deep structures of the external genitalia.
- The urogenital triangle is divided into 2 spaces. The superficial perineal space contains the root structures of the penis and clitoris, associated muscles, and the greater vestibular gland in the female. The deep perineal space is formed by the urogenital diaphragm and contains the bulbourethral gland in the male.

BRACHIAL PLEXUS

The **brachial plexus** provides the motor and sensory innervation to the upper limb and is formed by the ventral rami of C5 through T1 spinal nerves (Figure III-4-1).

Five major nerves arise from the brachial plexus:

- The **musculocutaneous, median, and ulnar** nerves contain **anterior division fibers** and innervate muscles in the anterior arm, anterior forearm, and palmar compartments that function mainly as flexors.
- The **axillary and radial** nerves contain **posterior division fibers** and innervate muscles in the posterior arm and posterior forearm compartments that function mainly as extensors.

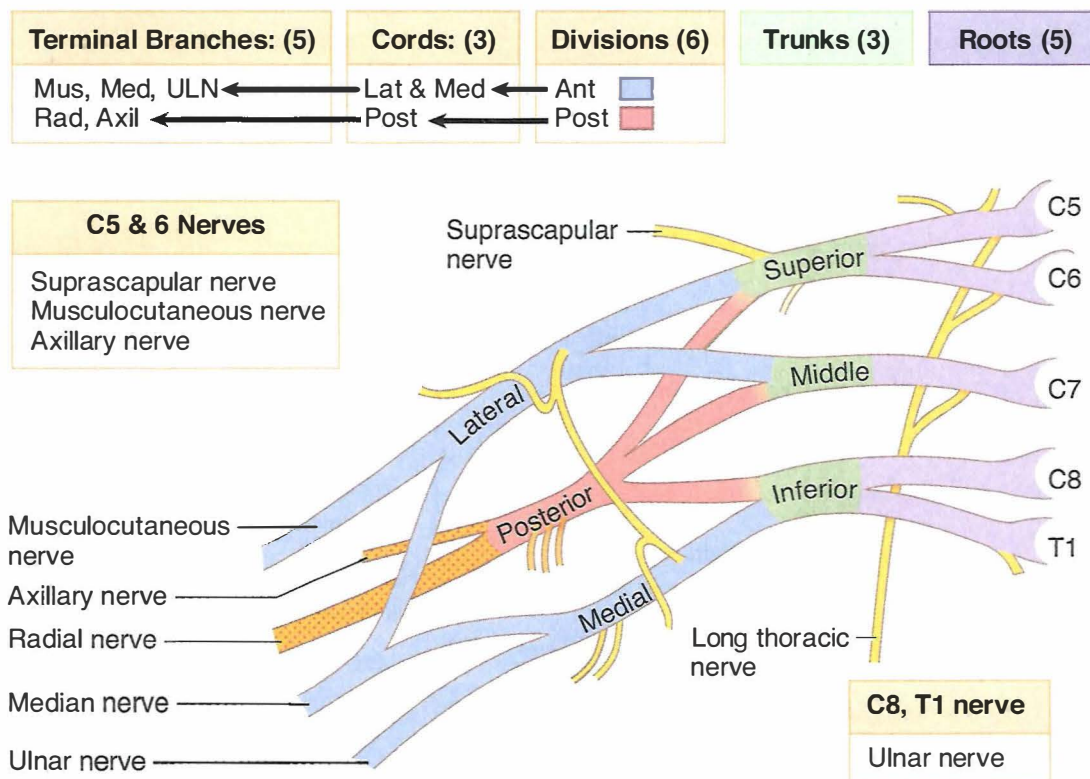

Figure III-4-1. Brachial Plexus

MUSCLE INNERVATION

Terminal Nerves of Upper Limbs

The motor innervation by the 5 terminal nerves of the arm muscles is summarized in Table III-4-1.

Table III-4-1. Major Motor Innervations by the 5 Terminal Nerves

Terminal Nerve	Muscles Innervated	Primary Actions
Musculocutaneous nerve C5–6	All the muscles of the anterior compartment of the arm	Flex elbow Supination (biceps brachii)
Median nerve C5–T1	A. Forearm <ul style="list-style-type: none"> • Anterior compartment except 1.5 muscles by ulnar nerve (flexor carpi ulnaris and the ulnar half of the flexor digitorum profundus) B. Hand <ul style="list-style-type: none"> • Thenar compartment • Central compartment Lumbricals: Digits 2 and 3 	Flex wrist and all digits Pronation Opposition of thumb Flex metacarpophalangeal (MP) and extend interphalangeal (PIP and DIP) joints of digits 2 and 3
Ulnar nerve C8–T1	A. Forearm <p>Anterior Compartment: 1 [1/2] muscles not innervated by the median nerve</p> B. Hand <ul style="list-style-type: none"> • Hypothenar compartment • Central compartment <ul style="list-style-type: none"> – Interossei muscles: Palmar and Dorsal • Lumbricals: Digits 4 & 5 • Adductor pollicis 	Flex wrist (weak) and digits 4 and 5 <div style="display: flex; align-items: center;"> <div style="font-size: 3em; margin-right: 10px;">{</div> <div> Dorsal – Abduct digits 2-5 (DAB) Palmar – Adduct digits 2-5 (PAD) Assist Lumbricals in MP flexion and IP extension digits 2–5 </div> </div> Flex MP and extend PIP & DIP joints of digits 4 and 5 Adduct the thumb
Axillary nerve C5–6	Deltoid Teres minor	Abduct shoulder—15°–110° Lateral rotation of shoulder
Radial nerve C5–T1	Posterior compartment muscles of the arm and forearm	Extend MP, wrist, and elbow Supination (supinator muscle)

Collateral Nerves

In addition to the 5 terminal nerves, there are several collateral nerves that arise from the brachial plexus proximal to the terminal nerves (i.e., from the rami, trunks, or cords). These nerves innervate proximal limb muscles (shoulder girdle muscles). Table III-4-2 summarizes the collateral nerves.

Table III-4-2. The Collateral Nerves of the Brachial Plexus

Collateral Nerve	Muscles or Skin Innervated
Dorsal scapular nerve	Rhomboids
Long thoracic nerve	Serratus anterior—protracts and rotates scapular superiorly
Suprascapular nerve C5–6	Supraspinatus—abduct shoulder 0–15° Infraspinatus—laterally rotate shoulder
Lateral pectoral nerve	Pectoralis major
Medial pectoral nerve	Pectoralis major and minor
Upper subscapular nerve	Subscapularis
Middle subscapular (thoracodorsal) nerve	Latissimus dorsi
Lower subscapular nerve	Subscapularis and teres major
Medial brachial cutaneous nerve	Skin of medial arm
Medial antebrachial cutaneous nerve	Skin of medial forearm

Segmental Innervation to Muscles of Upper Limbs

The **segmental innervation** to the muscles of the upper limbs has a **proximal–distal gradient**, i.e., the more proximal muscles are innervated by the higher segments (C5 and C6) and the more distal muscles are innervated by the lower segments (C8 and T1). Therefore, the intrinsic shoulder muscles are innervated by C5 and C6, the intrinsic hand muscles are innervated by C8 and T1, the distal arm and proximal forearm muscles are innervated by C6 and C7, and the more distal forearm muscles are innervated by C7 and C8.

SENSORY INNERVATION

The skin of the palm is supplied by the median and ulnar nerves. The **median** supplies the lateral 3½ digits and the adjacent area of the lateral palm and the thenar eminence. The **ulnar** supplies the medial 1½ digits and skin of the hypothenar eminence. The **radial** nerve supplies skin of the dorsum of the hand in the area of the first dorsal web space, including the skin over the anatomic snuffbox.

The sensory innervation of the hand is summarized in Figure III-4-2.

Note: Palm sensation is not affected by carpal tunnel syndrome; the superficial palmar cutaneous branch of median nerve passes superficial to the carpal tunnel.

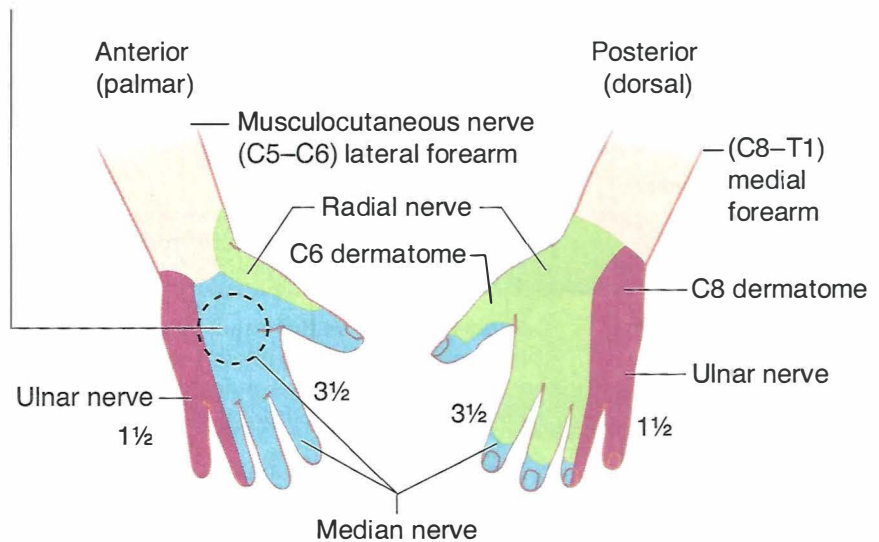

Figure III-4-2. Sensory Innervation of the Hand and Forearm

NERVE INJURIES

Remember: Follow clues in the questions as to the location of the injury. An injury will manifest in symptoms distal to the site of injury.

Thoughts on Muscle–Nerve Lesions

- Without specifically naming all the muscles, assign a function to the various compartments of the limbs.
Example: posterior arm = extension of the forearm and shoulder
- List the nerve(s) that innervate those muscles or that area.
Example: posterior arm = radial nerve
- You have an area of the limb, a function of the muscles within that area, and a nerve responsible for that function.

Now you can damage a nerve and note what function(s) is lost or weakened.

UPPER AND LOWER BRACHIAL PLEXUS LESIONS

Upper (C5 and C6) Brachial Plexus Lesion: Erb-Duchenne Palsy (Waiter's Tip Syndrome)

- Usually occurs when the head and shoulder are forcibly separated (e.g., accident or birth injury or herniation of disk)
- Trauma will damage C5 and C6 spinal nerves (roots) of the upper trunk.
- Primarily affects the **axillary, suprascapular, and musculocutaneous nerves** with the loss of intrinsic muscles of the shoulder and muscles of the anterior arm (Figure III-4-1).
- Arm is medially rotated and adducted at the shoulder: Loss of **axillary** and **suprascapular** nerves. The unopposed latissimus dorsi and pectoralis major muscles pull the limb into adduction and medial rotation at the shoulder.
- The forearm is extended and pronated: loss of **musculocutaneous** nerve.
- Sign is "waiter's tip."
- Sensory loss on lateral forearm to base of thumb: loss of musculocutaneous nerve

Lower (C8 and T1) Brachial Plexus Lesion: Klumpke's Paralysis

- Usually occurs when the upper limb is forcefully abducted above the head (e.g., grabbing an object when falling, thoracic outlet syndrome or birth injury)
- Trauma will injure the **C8 and T1** spinal nerve roots of inferior trunk.
- Primarily affects the ulnar nerve and the intrinsic muscles of the hand with a weakness of the median innervated muscles of the hand (Figure III-4-1)
- Sign is combination of "claw hand" and "ape hand" (median nerve).
- May include a Horner syndrome.
- Sensory loss on medial forearm and medial 1½ digits

Table III-4-3. Lesions of Roots of Brachial Plexus

Lesioned Root	C5	C6	C8	T1
Dermatome paresthesia	Lateral border of upper arm	Lateral forearm to thumb	Medial forearm to little finger	Medial arm to elbow
Muscles affected	Deltoid Rotator cuff Serratus anterior Biceps Brachioradialis	Biceps Brachioradialis Brachialis Supinator	Finger flexors Wrist flexors Hand muscles	Hand muscles
Reflex test	—	Biceps tendon	—	—
Causes of lesions	Upper trunk compression	Upper trunk compression	Lower trunk compression	Lower trunk compression

LESIONS OF BRANCHES OF THE BRACHIAL PLEXUS

- Sensory deficits precede motor weakness
- Proximal lesions: more signs

Radial Nerve

Axilla: (Saturday night palsy or using crutches)

- Loss of extension at the elbow, wrist and MP joints
- Weakened supination
- Sensory loss on posterior arm, forearm, and dorsum of thumb
- Distal sign is “**wrist drop.**”

Mid-shaft of humerus at radial groove or lateral elbow (lateral epicondyle or radial head dislocation)

- Loss of forearm extensors of the wrist and MP joints
- Weakened supination
- Sensory loss on the posterior forearm and dorsum of thumb
- Distal sign is “**wrist drop.**”

Note: Lesions of radial nerve distal to axilla, elbow extension are spared.

Wrist: laceration

- No **motor loss**
- Sensory loss only on dorsal aspect of thumb (first dorsal web space)

Median Nerve

Elbow: (Supracondylar fracture of humerus)

- Weakened wrist flexion (with ulnar deviation)
- Loss of pronation
- Loss of digital flexion of lateral 3 digits resulting in the inability to make a complete fist; sign is “**hand of benediction**”
- Loss of thumb opposition (opponens pollicis muscle); sign is **ape (simian) hand**
- Loss of first 2 lumbricals
- Thenar atrophy (flattening of thenar eminence)
- Sensory loss on palmar surface of the lateral hand and the palmar surfaces of the lateral 3½ digits

Note: A lesion of median nerve at elbow results in the “hand of benediction” and “ape hand.”

Wrist: carpal tunnel or laceration

- Loss of thumb opposition (opponens pollicis muscle); sign is **ape or simian hand**
- Loss of first 2 lumbricals

- Thenar atrophy (flattening of thenar eminence)
- Sensory loss on the palmar surfaces of lateral 3½ digits. Note sensory loss on lateral palm may be spared (Figure III-4-2).

Note: Lesions of median nerve at the wrist present without benediction hand and with normal wrist flexion, digital flexion, and pronation.

Ulnar Nerve

Elbow (medial epicondyle), wrist (lacerations), or fracture of hook of hamate

- Loss of hypothenar muscles, third and fourth lumbricals, all interossei and adductor pollicis
- With elbow lesion there is minimal weakening of wrist flexion with radial deviation
- Loss of **abduction** and **adduction of digits 2–5** (interossei muscles)
- Weakened interphalangeal (IP) extension of digits 2–5 (more pronounced in digits 4 and 5)
- Loss of thumb adduction
- Atrophy of the hypothenar eminence
- Sign is “**claw hand**.” Note that clawing is greater with a wrist lesion.
- Sensory loss on medial 1½ digits

Axillary Nerve

Fracture of the surgical neck of the humerus or inferior dislocation of the shoulder

- Loss of abduction of the arm to the horizon
- Sensory lost over the deltoid muscle

Musculocutaneous Nerve

- Loss of elbow flexion and weakness in supination
- Loss of sensation on lateral aspect of the forearm

Long Thoracic Nerve

- Often damaged during a radical mastectomy or a stab wound to the lateral chest (nerve lies on superficial surface of serratus anterior muscle).
- Loss of abduction of the arm above the horizon to above the head
- Sign of “**winged scapula**”; patient unable to hold the scapula against the posterior thoracic wall

Suprascapular Nerve

- Loss of shoulder abduction between 0 and 15 degrees (supraspinatus muscle)
- Weakness of lateral rotation of shoulder (infraspinatus muscle)

Table III-4-4. Effects of Lesions to Branches of the Brachial Plexus

Lesioned Nerve	Axillary (C5, C6)	Musculo-cutaneous (C5, C6, C7)	Radial (C5, C6, C7, C8)	Median (C6, C7, C8, T1)	Ulnar (C8, T1)
Altered sensation	Lateral arm	Lateral forearm	Dorsum of hand over first dorsal interosseous and anatomic snuffbox	Lateral 3½ digits; lateral palm	Medial 1½ digits; medial palm
Motor weakness	Abduction at shoulder	Flexion of forearm Supination	Wrist extension Metacarpophalangeal extension Supination	Wrist flexion Finger flexion Pronation Thumb opposition	Wrist flexion Finger spreading Thumb adduction Finger extension
Common sign of lesion	—	—	Wrist drop	Ape hand Hand of benediction Ulnar deviation at wrist	Claw hand Radial deviation at wrist
Causes of lesions	Surgical neck fracture of humerus Dislocated humerus	Rarely lesioned	Saturday night palsy Midshaft fracture of humerus Subluxation of radius Dislocated humerus	Carpal tunnel compression Supracondylar fracture of humerus Pronator teres syndrome	Fracture of medial epicondyle of humerus Fracture of hook of hamate Fracture of clavicle

ARTERIAL SUPPLY AND MAJOR ANASTOMOSES

Arterial Supply to the Upper Limb (Figure III-4-3)

Subclavian artery

Branch of brachiocephalic trunk on the right and aortic arch on the left.

Axillary artery

- From the first rib to the posterior edge of the teres major muscle
- Three major branches:
 - Lateral thoracic artery—supplies mammary gland; runs with long thoracic nerve
 - Subscapular artery—collateral to shoulder with suprascapular branch of subclavian artery
 - Posterior humeral circumflex artery—at surgical neck with axillary nerve

Brachial artery

Profunda brachii artery with radial nerve in radial groove—at midshaft of humerus

Radial artery

Deep palmar arch

Ulnar artery

- Common interosseus artery
- Superficial palmar arch

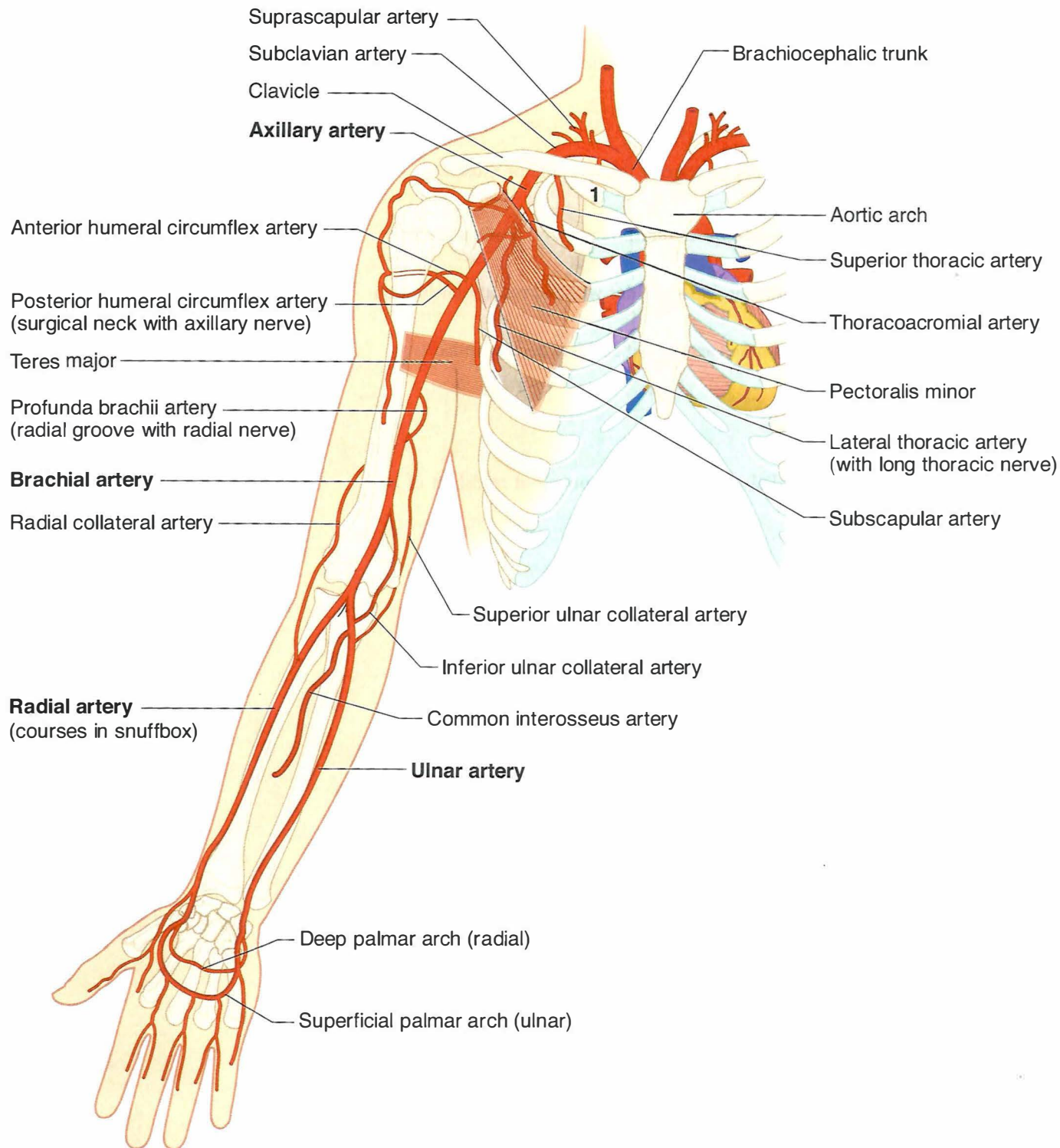

Figure III-4-3. Arterial Supply to the Upper Limb

Collateral Circulation

Shoulder

Subscapular branch of axillary and suprascapular branch of subclavian arteries

Hand

Superficial and deep palmar arches

CARPAL TUNNEL

The carpal tunnel is the fibro-osseous tunnel located on the ventral aspect of the wrist (Figure III-4-4).

- The tunnel is bounded **anteriorly** by the **flexor retinaculum** and **posteriorly** by the proximal row of **carpal bones (lunate)**.
- The carpal tunnel transmits 9 tendons and the radial and ulnar bursae (4 tendons of the **flexor digitorum superficialis**, 4 tendons of the **flexor digitorum profundus**, and the tendon of the **flexor pollicis longus**) and the **median nerve**.
- There are **no** blood vessels or any branches of the radial or ulnar nerves in the carpal tunnel.

Carpal Tunnel Syndrome

Entrapment of the median nerve and other structures in the carpal tunnel due to any condition that reduces the space results in **carpal tunnel syndrome**. The median nerve is the only nerve affected and the patient will present with atrophy of the thenar compartment muscles and weakness of the thenar muscles (opposition of the thumb—**ape hand**).

There is also **sensory loss** and numbness on the palmar surfaces of the **lateral 3½ digits**. Note that the skin on the lateral side of the palm (thenar eminence) is spared because the **palmar cutaneous branch of the median nerve** which supplies the lateral palm enters the hand **superficial** to the flexor retinaculum and does not course through the carpal tunnel (Figure III-4-2).

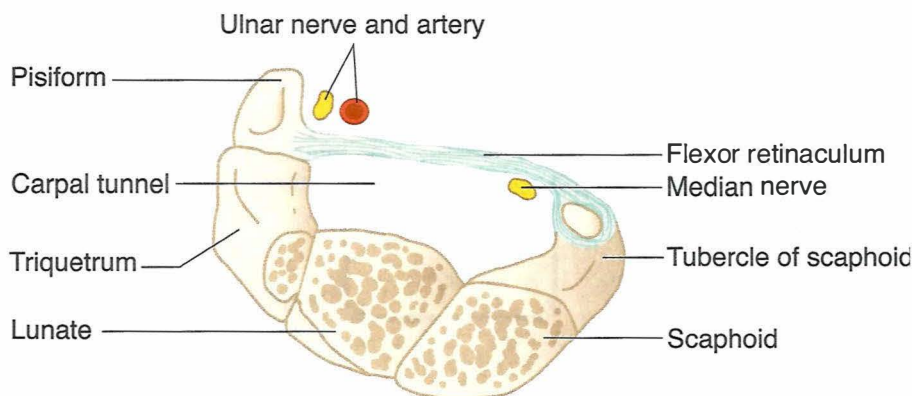

Figure III-4-4. Carpal Tunnel at Proximal Row of Carpal Bones

Clinical Correlate

Carpal tunnel syndrome compresses the median nerve.

ROTATOR CUFF

The tendons of rotator cuff muscles strengthen the glenohumeral joint and include the **supraspinatus**, **infraspinatus**, **teres minor**, and **subscapularis** (the **SITS**) muscles. The tendons of the muscles of the rotator cuff may become torn or inflamed.

The tendon of the **supraspinatus** is most commonly affected. Patients with rotator cuff tears experience pain anteriorly and superiorly to the glenohumeral joint during abduction.

Clinical Correlate

Humeral Head Dislocation

Dislocation of the humeral head from the glenohumeral joint typically occurs through the inferior portion of the joint capsule where the capsule is the slackest and is not reinforced by a rotator cuff tendon (Figure III-4-5). After inferior dislocation, the humeral head is pulled superiorly and comes to lie anterior to the glenohumeral joint.

Dislocation may injure the **axillary** or **radial** nerve.

Clinical Correlate

A rupture or tear of the rotator cuff follows chronic use of the shoulder or a fall with an abducted upper limb. The **supraspinatus** muscle is the most frequently damaged muscle of the rotator cuff.

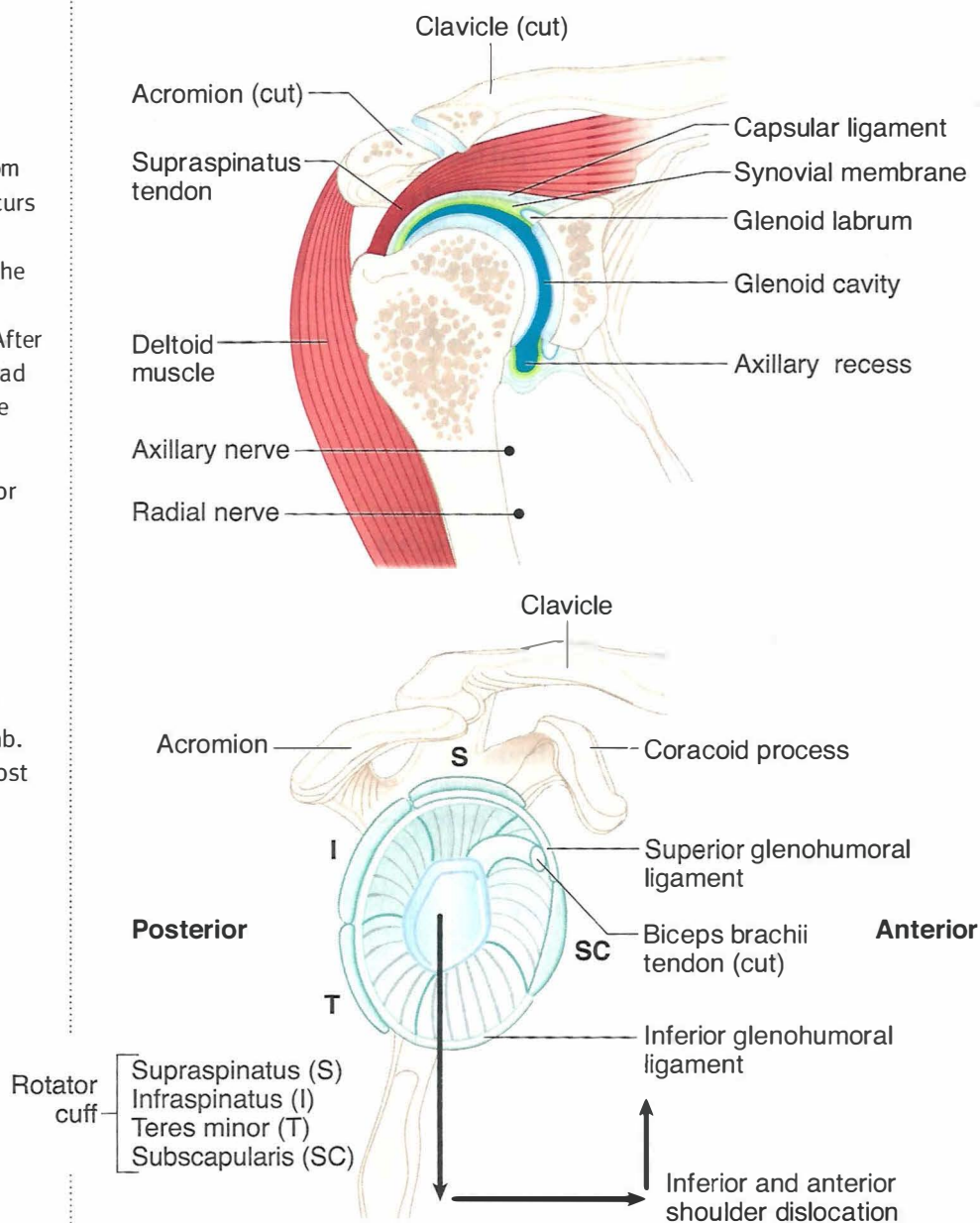

Figure III-4-5. Rotator Cuff

RADIOLOGY

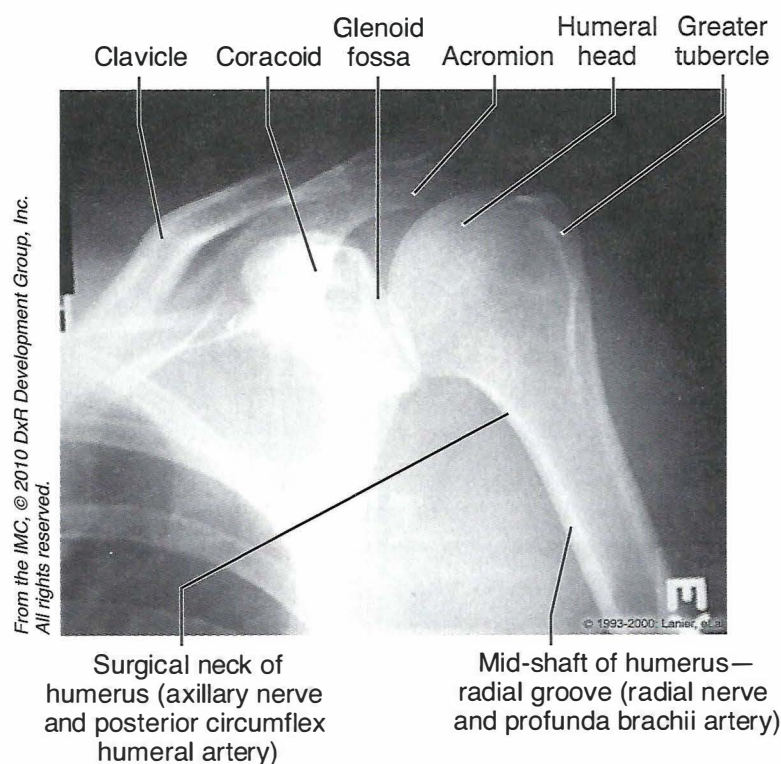

Figure III-4-6. Upper Extremities: Anteroposterior View of Shoulder (External Rotation)

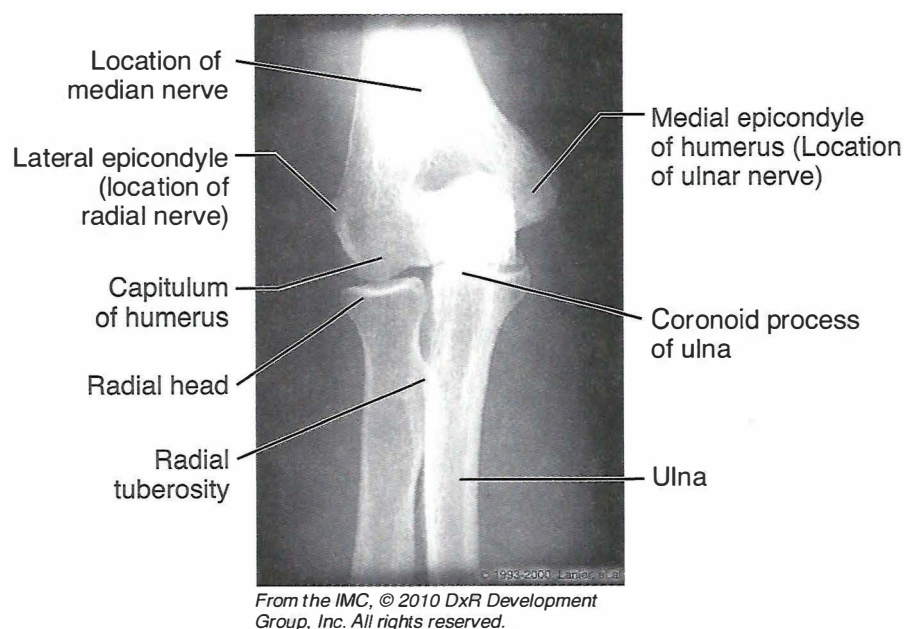

Figure III-4-7. Upper Extremities: Anteroposterior View of Elbow

Clinical Correlate

Humeral Surgical Neck Fracture

The axillary nerve accompanies the posterior humeral circumflex artery as it passes around the surgical neck of the humerus.

A fracture in this area could lacerate both the artery and nerve.

Mid-Shaft (Radial Groove) Humeral Fracture

The radial nerve accompanies the profunda brachii artery.

Both could be damaged as a result of a mid-shaft humeral fracture.

What deficits would result from laceration of the radial nerve?

Clinical Correlate

The **scaphoid** is the most frequently fractured of the carpal bones. This fracture may separate the proximal head of the scaphoid from its blood supply (which enters the bone at the distal head) and may result in **avascular necrosis** of the proximal head.

The **lunate** is the most commonly dislocated carpal bone (it dislocates anteriorly into the carpal tunnel and may compress the median nerve).

Clinical Correlate

Carpal Tunnel Syndrome

Results from compression of the median nerve within the tunnel.

Fracture of the Hook of the Hamate

A fall on the outstretched hand may fracture the hook of the hamate, which may damage the ulnar nerve as it passes into the hand.

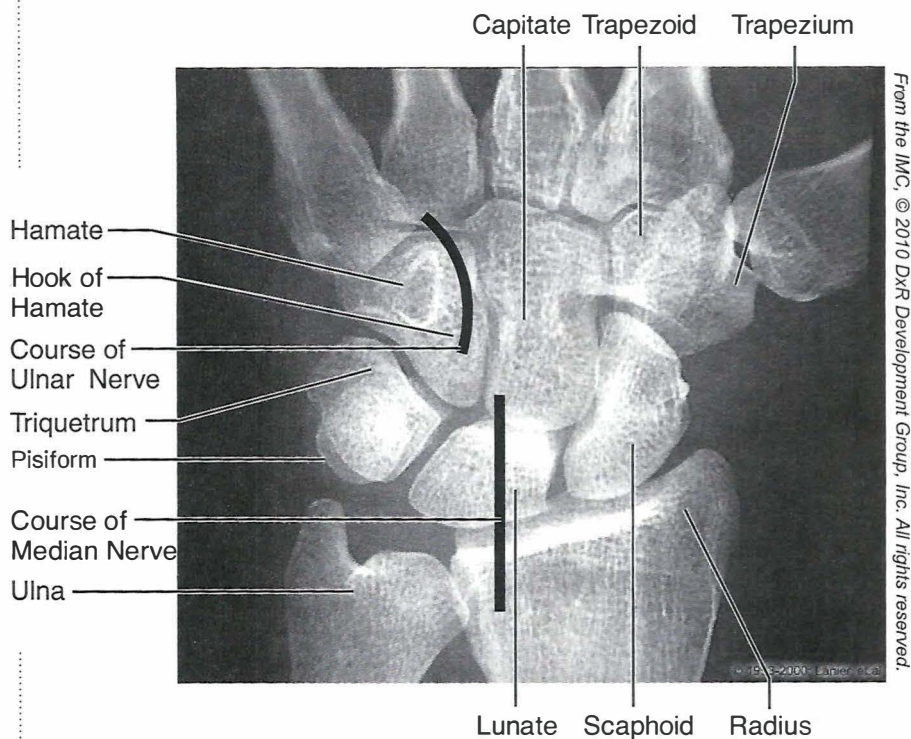

Figure III-4-8. Upper Extremities: Posteroanterior View of Wrist

Chapter Summary

- The motor and sensory supply of the upper limb is provided by the brachial plexus. The plexus is formed by the ventral rami of spinal nerves C5–T1. These rami form superior, middle, and inferior trunks in the posterior triangle of the neck. Anterior and posterior division fibers from each of the 3 trunks enter the axilla and establish the innervation of the muscles in the anterior and posterior compartment of the limb. The compartments of the limb and their innervations are given in Table III-4-1.
- In the axilla, cords of the brachial plexus are formed and give rise to many of the named branches of the brachial plexus including the 5 terminal branches: musculocutaneous, median, ulnar, radial, and axillary nerves.
- Damage to the upper trunk (C5 and C6) of the brachial plexus (Erb paralysis) results in the arm being medially rotated and adducted with the forearm extended and pronated due to loss of the axillary, suprascapular, and musculocutaneous nerves. A lower trunk (C8 and T1) lesion causes a combined claw and ape hand.
- Other major lesions of branches of the brachial plexus include wrist drop (radial nerve), ape hand (median nerve), claw hand (ulnar nerve), loss of elbow flexion (musculocutaneous nerve), and loss of shoulder abduction (suprascapular and axillary nerves).
- Sensory supply from the palmar surface of the hand is supplied by the median nerve (laterally) and the ulnar nerve (medially) and on the dorsal surface of the hand by the radial nerve (laterally) and the ulnar nerve (medially).
- The shoulder joint is supported by the rotator cuff muscles: supraspinatus, infraspinatus, teres minor, and subscapularis muscles. These muscles hold the head of the humerus in the glenoid fossa.
- At the wrist, the carpal tunnel is the space deep to the flexor retinaculum and ventral to the carpal bones. The median nerve passes through the canal with the tendons of the flexor digitorum superficialis and flexor digitorum profundus and the tendon of the flexor pollicis longus muscle. There are no vessels in the carpal tunnel.
- The arteries that supply blood to the upper limb are a continuation of the subclavian artery. The axillary, brachial, radial, ulnar, and the superficial and deep palmar arch arteries give rise to a number of branches to the limb (Figure III-4-3).

LUMBOSACRAL PLEXUS

The **lumbosacral plexus** provides the motor and sensory innervation to the lower limb and is formed by ventral rami of the L2 through S3 spinal nerves.

- The major nerves of the plexus are the:
 - **Femoral nerve**—posterior divisions of L2 through L4
 - **Obturator nerve**—anterior divisions of L2 through L4
 - **Tibial nerve**—anterior divisions of L4 through S3
 - **Common fibular nerve**—posterior divisions of L4 through S2
 - **Superior gluteal nerve**—posterior divisions of L4 through S1
 - **Inferior gluteal nerve**—posterior divisions of L5 through S2
- The tibial nerve and common fibular nerve travel together through the gluteal region and thigh in a common connective tissue sheath and together are called the **sciatic nerve**.
- The common fibular nerve divides in the proximal leg into the **superficial and deep fibular nerves**.

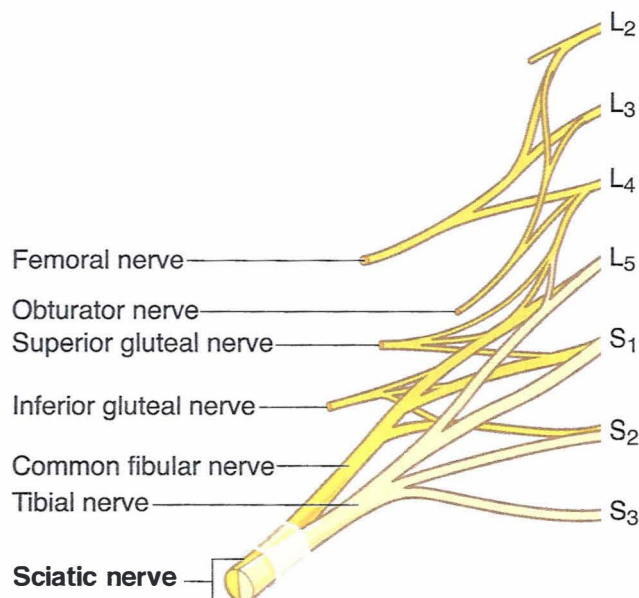

Figure III-5-1. Lumbosacral Plexus

Terminal Nerves of Lumbosacral Plexus

The terminal nerves of the lumbosacral plexus are described in Table III-5-1.

Table III-5-1. Terminal Nerves of Lumbosacral Plexus

Terminal Nerve	Origin	Muscles Innervated	Primary Actions
Femoral nerve	L2 through L4 posterior divisions	Anterior compartment of thigh (quadriceps femoris, sartorius, pectineus)	Extend knee Flex hip
Obturator nerve	L2 through L4 anterior divisions	Medial compartment of thigh (gracilis, adductor longus, adductor brevis, anterior portion of adductor magnus)	Adduct thigh Medially rotate thigh
Tibial nerve	L4 through S3 anterior divisions	Posterior compartment of thigh (semimembranosus, semitendinosus, long head of biceps femoris, posterior portion of adductor magnus) Posterior compartment of leg (gastrocnemius, soleus, flexor digitorum longus, flexor hallucis longus, tibialis posterior) Plantar muscles of foot	Flex knee Extend thigh Plantar flex foot (S1–2) Flex digits Inversion
Common fibular nerve	L4 through S2 posterior divisions	Short head of biceps femoris	Flex knee
Superficial fibular nerve		Lateral compartment of leg (fibularis longus, fibularis brevis)	Eversion
Deep fibular nerve		Anterior compartment of leg (tibialis anterior, extensor hallucis, extensor digitorum, fibularis tertius)	Dorsiflex foot (L4–5) Extend digits Inversion

Collateral Nerves of Lumbosacral Plexus

The collateral nerves of the lumbosacral plexus (to the lower limb) are summarized in Table III-5-2.

Table III-5-2. Collateral Nerves of Lumbosacral Plexus

Collateral Nerve	Origin	Muscles or Skin Innervated	Primary Actions
Superior gluteal nerve	L4 through S1 posterior divisions	Gluteus medius, gluteus minimus, tensor fasciae latae	Stabilize pelvis Abduct hip
Inferior gluteal nerve	L5 through S2 posterior divisions	Gluteus maximus	Extension of hip Lateral rotation of thigh
Nerve to superior gemellus and obturator internus	L5 through S2 posterior divisions	Superior gemellus, obturator internus	Lateral rotation of thigh
Nerve to inferior gemellus and quadratus femoris	L4 through S1 posterior divisions	Inferior gemellus, quadratus femoris	Lateral rotation of thigh
Lateral femoral cutaneous nerve	L2 through L3 posterior divisions	Skin of anterolateral thigh	—
Posterior femoral cutaneous nerve	S1 through S2 posterior divisions and S2 through S3 anterior divisions	Skin of posterior thigh	—

Segmental Innervation to Muscles of Lower Limb

The **segmental innervation** to the muscles of the lower limb has a **proximal-distal gradient**, i.e., the more proximal muscles are innervated by the higher segments and the more distal muscles are innervated by the lower segments.

- The muscles that cross the **anterior side of the hip** are innervated by **L2 and L3**.
- The muscles that cross the **anterior side of the knee** are innervated by **L3 and L4**.
- The muscles that cross the **anterior side of the ankle** are innervated by **L4 and L5 (dorsiflexion)**.
- The muscles that cross the **posterior side of the hip** are innervated by **L5–S2**.
- The muscles that cross the **posterior side of the knee** are innervated by **L5 and S2**.
- The muscles that cross the **posterior side of the ankle** are innervated by **S1 and S2 (plantar flexion)**.

Clinical Correlate

The **common fibular nerve** crosses the lateral aspect of the knee at the neck of the fibula, where it is the most frequently damaged nerve of the lower limb. Patients will present with loss of dorsiflexion at the ankle (**foot drop**), loss of **eversion**, and sensory loss on the lateral surface of the leg and the dorsum of the foot.

Clinical Correlate

The **common fibular nerve** may be compressed by the **piriformis muscle** when the nerve passes through the piriformis instead of inferior to the muscle with the tibial nerve. **Piriformis syndrome** results in motor and sensory loss to the lateral and anterior compartments of the leg.

Clinical Correlate

The **sciatic nerve** is often damaged following posterior hip dislocation. A complete sciatic nerve lesion results in sensory and motor deficits in the posterior compartment of the thigh and all functions below the knee.

NERVE INJURIES AND ABNORMALITIES OF GAIT**Superior Gluteal Nerve**

- Weakness in abduction of the hip
- Impairment of gait; patient cannot keep pelvis level when standing on one leg.
- Sign is “Trendelenburg gait.”

Inferior Gluteal Nerve

- Weakened hip extension
- Difficulty rising from a sitting position or climbing stairs

Femoral Nerve

- Weakened hip flexion
- Weakened extension of the knee
- Sensory loss on the anterior thigh, medial leg, and foot

Obturator Nerve

- Loss of adduction of the thigh as well as sensory loss on medial thigh

Sciatic Nerve

- Weakened extension of the thigh
- Loss of flexion of the knee
- Loss of all functions below the knee
- Sensory loss on the posterior thigh, leg (except medial side), and foot

Tibial nerve only

- Weakness in flexion of the knee
- Weakness in plantar flexion
- Weakened inversion
- Sensory loss on the leg (except medial) and plantar foot

Common fibular nerve (neck of fibula)

Produces a combination of deficits of lesions of the deep and superficial fibular nerves

Deep fibular nerve

- Weakened inversion
- Loss of extension of the digits
- Loss of dorsiflexion (“foot drop”)
- Sensory loss limited to skin of the first web space between the great and second toes

Superficial fibular nerve

- Loss of eversion of the foot
- Sensory loss on anterolateral leg and dorsum of the foot, except for the first web space

Sensory Innervation of the Lower Leg and Foot

- The lateral leg and the dorsum of the foot are supplied mainly by the **superficial fibular nerve**, with the exception of the first dorsal web space, which is supplied by the **deep fibular nerve** (Figure III-5-2).
- The sole of the foot is supplied by the **lateral** and **medial plantar branches** of the **tibial nerve**.
- The sural nerve (a combination of both peroneal and tibial branches) supplies the posterior leg and lateral side of the foot.
- The **saphenous nerve** (a branch of the femoral nerve) supplies the medial leg and medial foot.

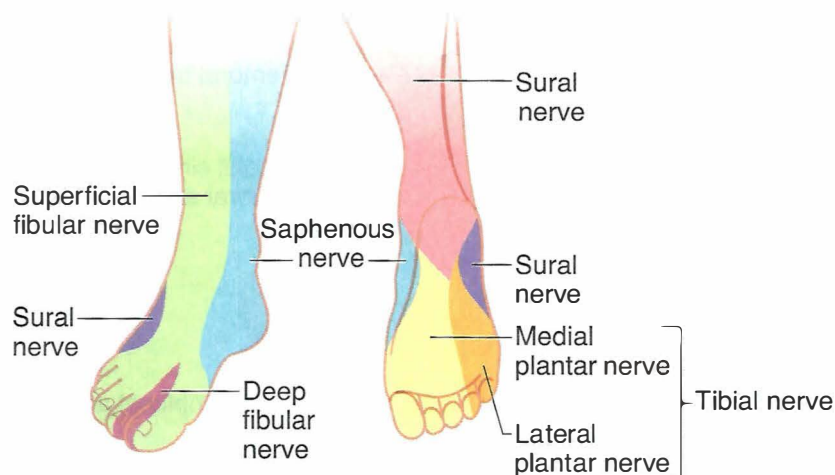

Figure III-5-2. Sensory Innervation of the Lower Leg and Foot

ARTERIAL SUPPLY AND MAJOR ANASTOMOSES

Figure III-5-3 illustrates the arterial supply to the legs.

Obturator artery—supplies medial compartment of thigh

External iliac artery

Femoral artery

Profunda femoris artery

- Medial circumflex femoral artery—supplies head of femur (avascular necrosis)
- Lateral circumflex femoral artery
- Perforating arteries—supplies posterior compartment of thigh

Popliteal artery—supplies knee joint

Clinical Correlate

Most of the blood supply to the head of the femur (arising mostly from the medial femoral circumflex artery) ascends along the neck of the femur. Fracture of the femoral neck can compromise this blood supply and lead to **avascular necrosis of the head of the femur**.

Anterior tibial artery—courses with deep fibular nerve in anterior compartment of leg

- Dorsalis pedis artery—pulse on dorsum of foot lateral to extensor hallucis longus tendon; used to note quality of blood supply to foot

Posterior tibial artery—courses with tibial nerve in posterior compartment of leg and passes posterior to the medial malleolus

- Fibular artery—supplies lateral compartment of leg
- Plantar arterial arch
- Lateral plantar artery
- Medial plantar artery

Clinical Correlate

Tibial shaft fractures can cause lacerations of the anterior or posterior tibial arteries, producing either anterior or posterior **compartment syndromes**.

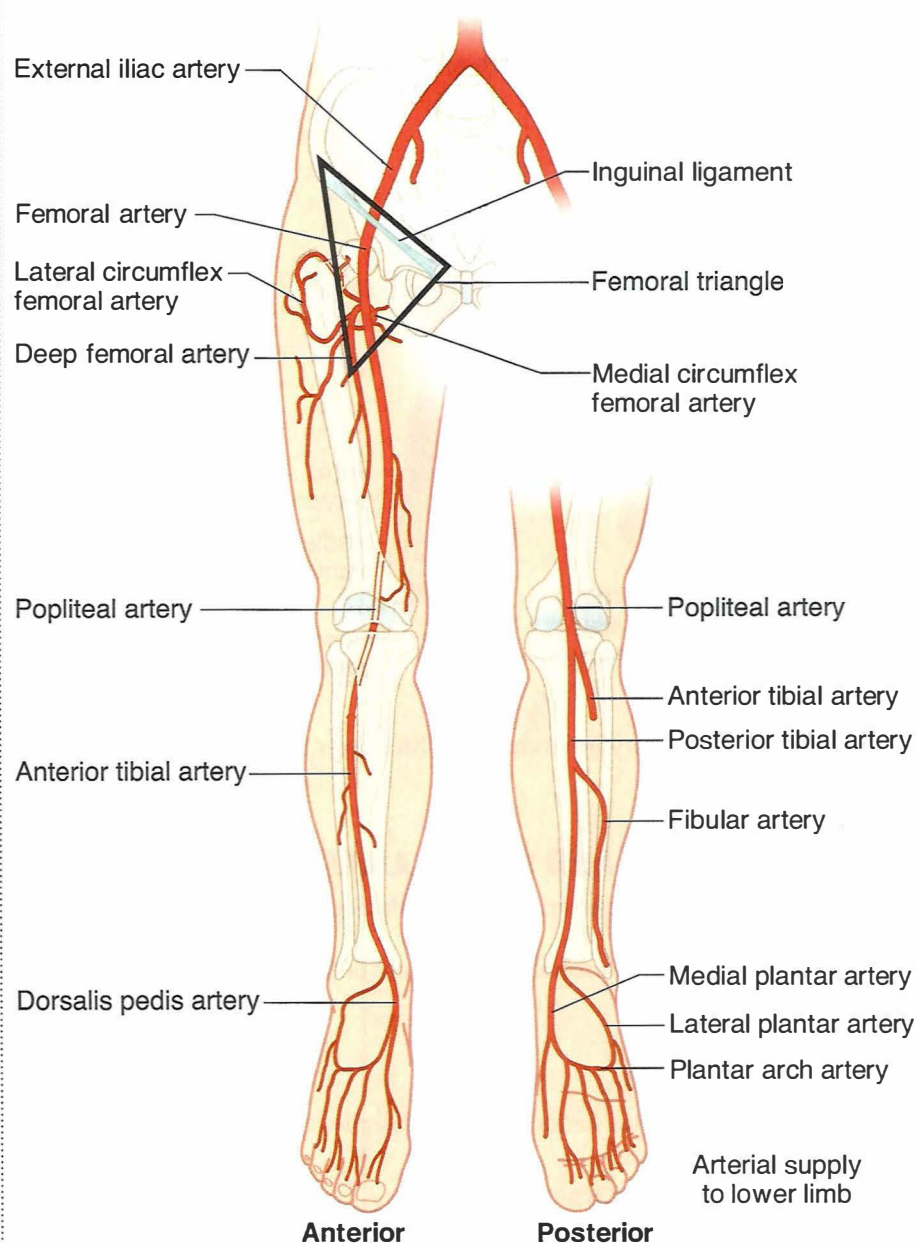

Figure III-5-3. Arterial Supply to Lower Limb

FEMORAL TRIANGLE

- The femoral triangle is bounded by the inguinal ligament, and the sartorius and adductor longus muscles (Figure III-5-3).
- Within the triangle are the femoral sheath (containing the femoral artery and vein and canal) and the femoral nerve (which is outside of the femoral sheath).
- Passing under the inguinal ligament (from lateral to medial) are the femoral nerve, femoral artery, femoral vein, an empty space within the femoral sheath called the femoral canal, and inguinal lymph nodes within the femoral canal (NAVEL). The femoral canal is the site of **femoral hernias**.

HIP

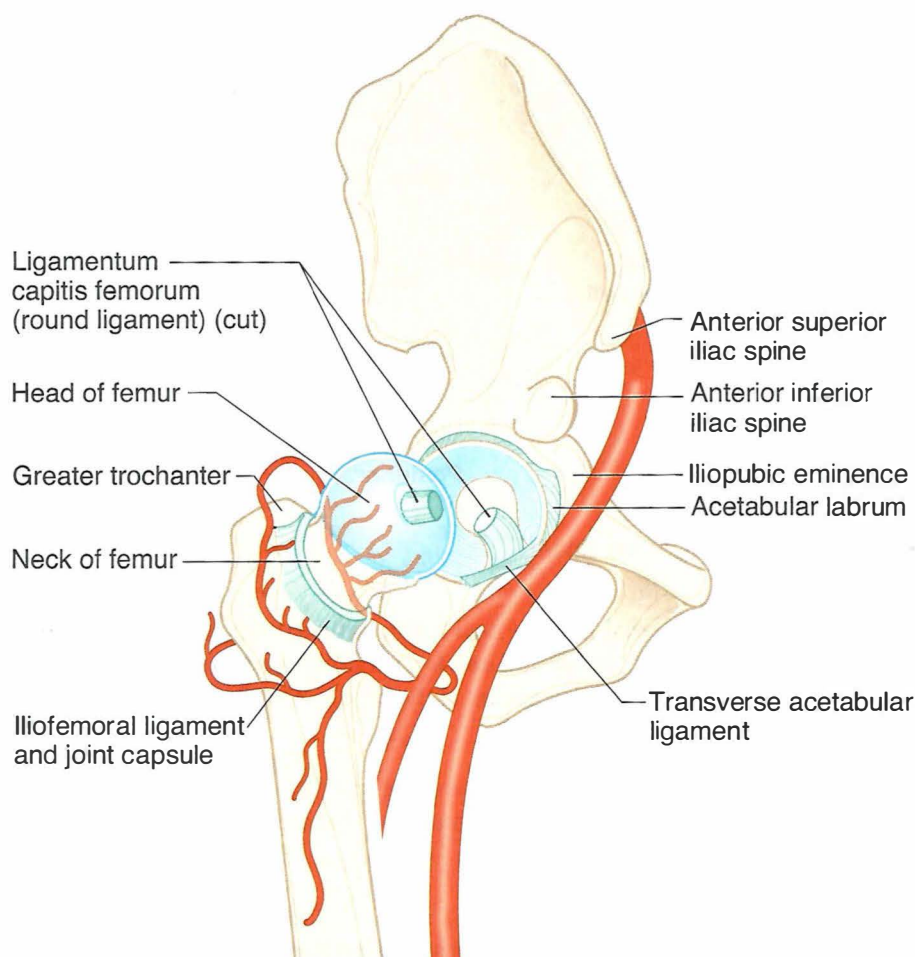

Figure III-5-4. Hip

- The hip joint is formed by the **head of the femur** and the **acetabulum**.
- The fibrous capsule of the hip joint is reinforced by 3 ligamentous thickenings: **iliofemoral ligament**, **ischiofemoral ligament**, and **pubofemoral ligament**.
- Most of the blood supply to the head of the femur (arising mostly from the medial femoral circumflex artery) ascends along the neck of the

femur. Fracture of the femoral neck can compromise this blood supply and lead to **avascular necrosis** of the head of the femur.

KNEE JOINT

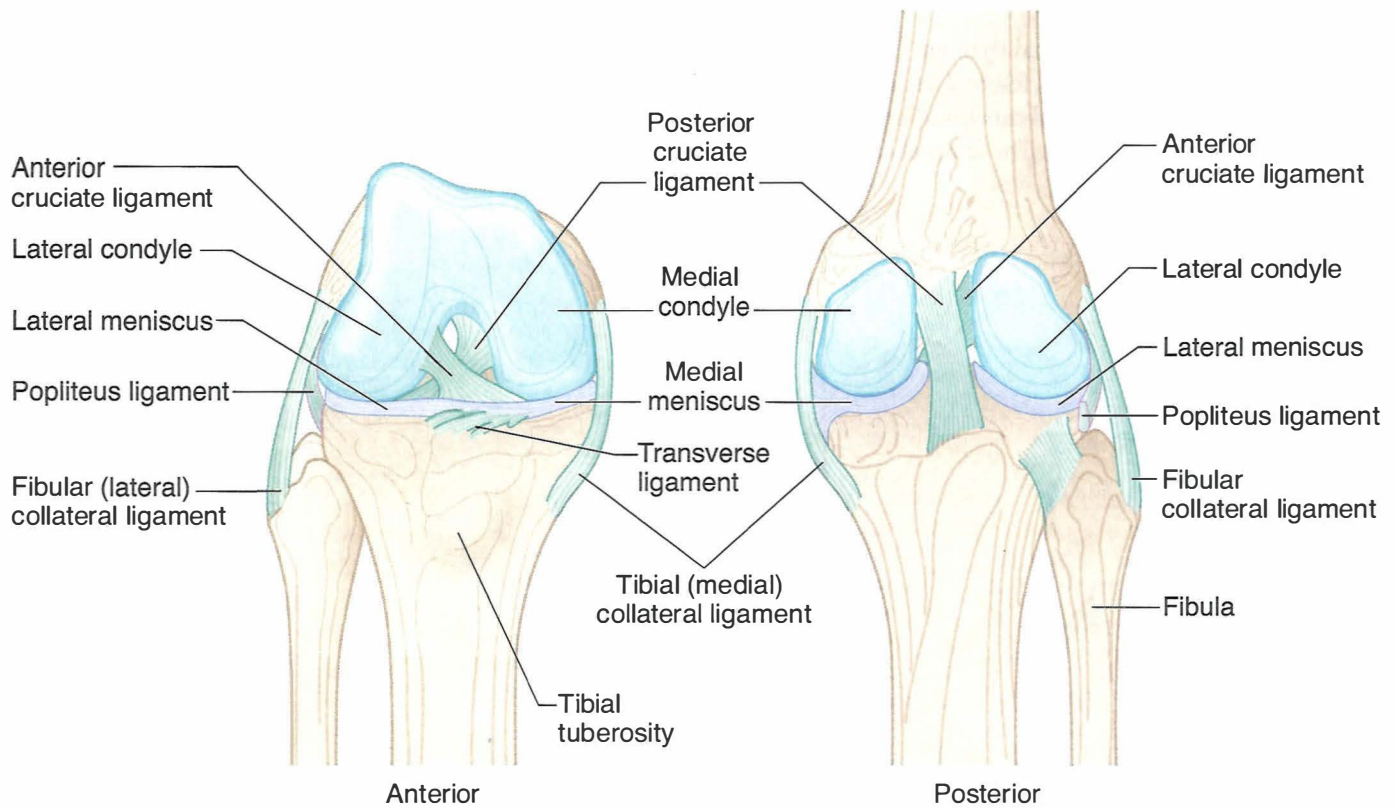

Figure III-5-5. Structures of the Knee

The knee joint is a synovial joint formed by the articulations of the **medial and lateral femoral condyles**, the **medial and lateral tibial condyles**, and the **patella** (Figure III-5-5). The primary movement at the knee joint is flexion and extension of the leg.

The knee joint is a weight-bearing joint and the stability of the joint depends on the muscles (quadriceps and hamstring muscles) that cross the joint. The knee is strengthened by several sets of ligaments.

Clinical Correlate

The tibial collateral ligament is the most frequently torn ligament at the knee, commonly seen following lateral trauma to the knee.

Tibial (medial) and fibular (lateral) collateral ligaments

Tibial collateral ligament extends from the medial epicondyle of the femur inferiorly to attach to the medial aspect of the tibia. It is firmly attached to the capsule and medial meniscus. The tibial ligament prevents **lateral displacement** (abduction) of the tibia under the femur.

Fibular collateral ligament extends from the lateral condyle of the femur inferiorly to attach to the head of the fibula and is not attached to the lateral meniscus. The fibular ligament prevents **medial displacement** (adduction) of the tibia under the femur.

The collateral ligaments are taut with knee extension.

Anterior and Posterior Cruciate Ligaments

These are intracapsular ligaments but are located outside the synovial membrane (Figures III-5-5 and -6).

- **Anterior cruciate ligament (ACL)** attaches to the anterior aspect of the tibia and courses superiorly, posteriorly, and laterally to attach to the lateral condyle of the femur. The anterior ligament prevents **anterior displacement** of the tibia under the femur. Tension on the ACL is greatest when the knee is extended and resists hyperextension. It is weaker than the posterior cruciate ligament.
- **Posterior cruciate ligament (PCL)** attaches to the posterior aspect of the tibia and courses superiorly, anteriorly, and medially to attach to the medial condyle of the femur. The PCL prevents **posterior displacement** of the tibia under the femur. Tension on the PCL is greatest when the knee is flexed.

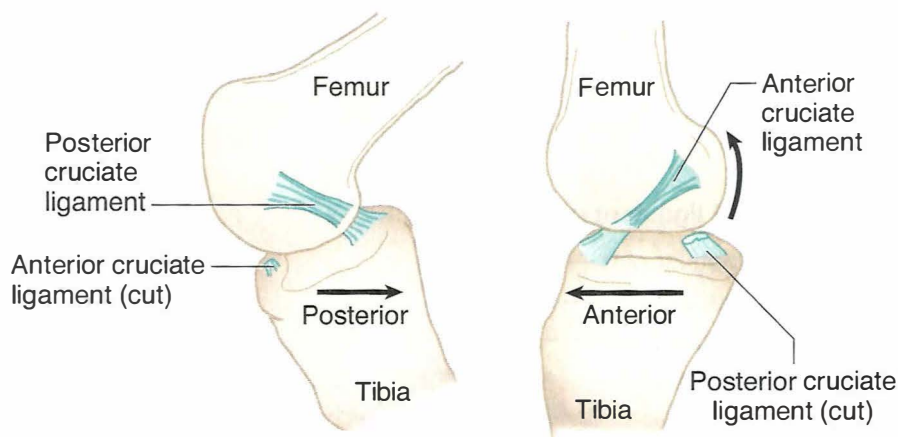

Figure III-5-6. Anterior and Posterior Cruciate Ligaments

Medial and Lateral Menisci

These are intracapsular wedges of fibrocartilage located between the articulating condyles that help make the articulating surfaces more congruent and also serve as shock absorbers.

- **Medial meniscus** is C-shaped and is firmly attached to the tibial collateral ligament. Therefore, it is less mobile and is more frequently injured than the lateral meniscus.
- **Lateral meniscus** is circular and more mobile. It is not attached to the fibular collateral ligament.

Clinical Correlate

The tests for the integrity of the anterior and posterior cruciate ligaments are the **anterior and posterior drawer signs**. Tearing of the anterior cruciate ligaments allows the tibia to be easily pulled **forward** (anterior drawer sign). Tearing of the posterior cruciate ligament allows the tibia to be easily pulled **posteriorly** (posterior drawer sign).

Common Knee Injuries

The 3 most commonly injured structures at the knee are the tibial collateral ligament, the medial meniscus, and the ACL (**the terrible or unhappy triad**)—usually results from a blow to the lateral aspect of the knee with the foot on the ground.

Patients with a **medial meniscus tear** have pain when the leg is medially rotated at the knee.

ANKLE JOINT

Clinical Correlate

- Inversion sprains are most common.
- Anterior talofibular ligament is frequently damaged.

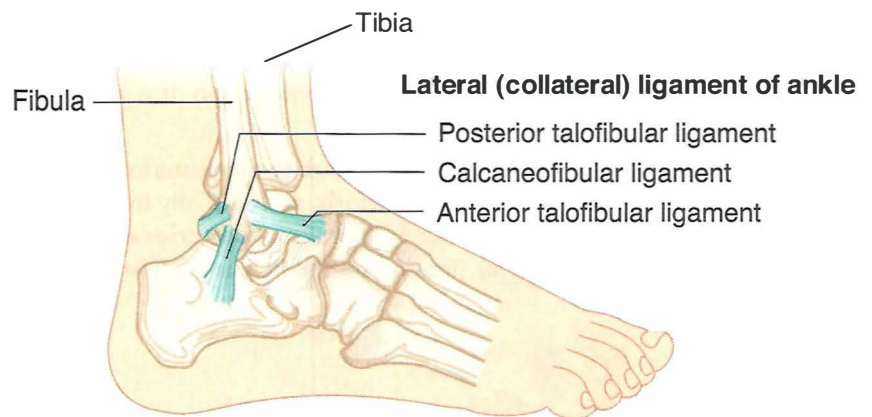

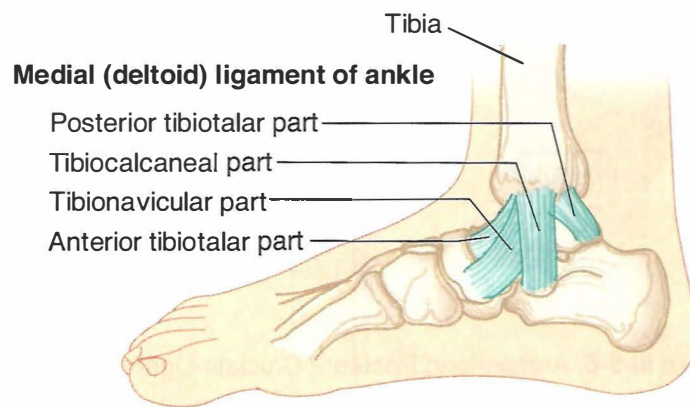

Figure III-5-7. Structures of the Ankle

RADIOLOGY

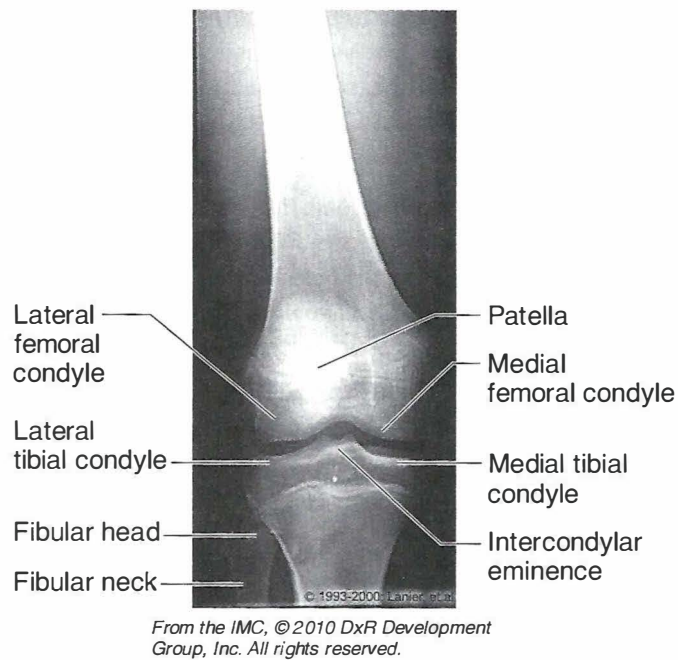

Figure III-5-8. Lower Extremities: Anteroposterior View of Knee

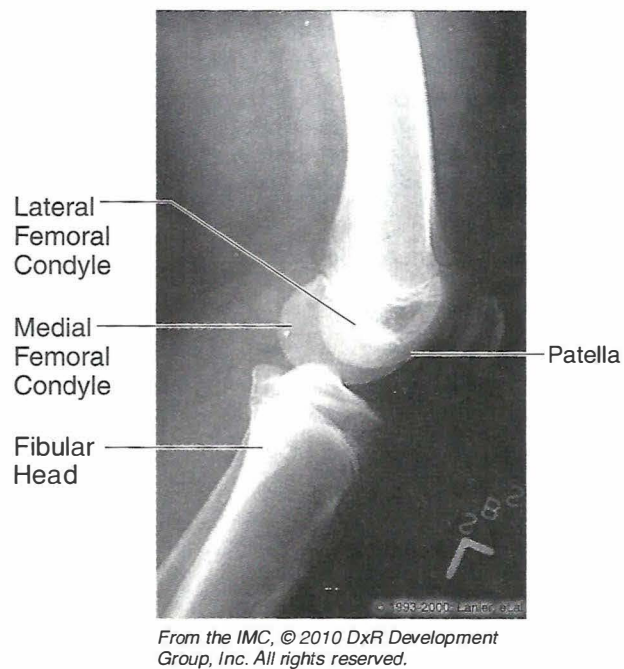

Figure III-5-9. Lower Extremities: Lateral Knee

Chapter Summary

- The lumbosacral plexus is formed by the ventral rami of spinal nerves L1–S4, which provide the major motor and sensory innervation for the lower limb. The primary named nerves are the femoral, obturator, tibial, and common fibular (superior and deep) nerves. The nerves supply the major muscular compartments of the lower limb (Table III-5-1).
- The major nerve lesions of the lower limb include Trendelenburg gait (superficial gluteal nerve), difficulty standing or climbing (inferior gluteal nerve), loss of knee extension (femoral nerve), loss of hip adduction (obturator nerve), loss of knee flexion and plantar flexion (tibial nerve), foot drop (common or deep fibular nerves), loss of eversion (common or superficial fibular nerves), and loss of inversion (deep fibular and tibial nerves).
- The sensory supply from most of the dorsal surface of the foot is provided by the superficial fibular nerve, except between the great and second toes, which is supplied by the deep fibular nerve.
- On the sole of the foot, sensory supply is provided by the medial plantar nerve from the medial toes and the lateral plantar nerve from the lateral toes.
- Blood supply to the lower limb is mostly derived from the femoral artery, a continuation of the external iliac artery. The named arterial branches to the limb include the obturator, femoral, popliteal, anterior and posterior tibial arteries, and the plantar arterial arch. Their branches and distributions are given in Figure III-5-3.
- The articulation of the knee joint is formed by the condyles of the femur and tibia. This joint is strengthened by the medial and lateral collateral ligaments, the anterior and posterior cruciate ligaments, and the medial and lateral menisci.

NECK

Thoracic Outlet

The thoracic outlet is the space bounded by the manubrium, the first rib, and T1 vertebra. The interval between the anterior and middle scalene muscles and the first rib (**scalene triangle**) transmits the structures coursing between the thorax, upper limb and lower neck.

- The triangle contains the **trunks of the brachial plexus** and the **subclavian artery** (Figure III-6-1).
- Note that the subclavian vein and the phrenic nerve (C 3, 4, and 5) are on the anterior surface of the anterior scalene muscle and are not in the scalene triangle.

Thoracic Outlet Syndrome

Thoracic outlet syndrome results from the compression of the **trunks of the brachial plexus and the subclavian artery** within the scalene triangle. Compression of these structures can result from tumors of the neck (Pancoast on apex of lung), a cervical rib or hypertrophy of the scalene muscles. The lower trunk of the brachial plexus (C8, T1) is usually the first to be affected. Clinical symptoms include the following:

- Numbness and pain on the medial aspect of the forearm and hand
- Weakness of the muscles supplied by the ulnar nerve in the hand (claw hand)
- Decreased blood flow into the upper limb, indicated by a weakened radial pulse
- Compression can also affect the cervical sympathetic trunk (Horner's syndrome) and the recurrent laryngeal nerves (hoarseness).

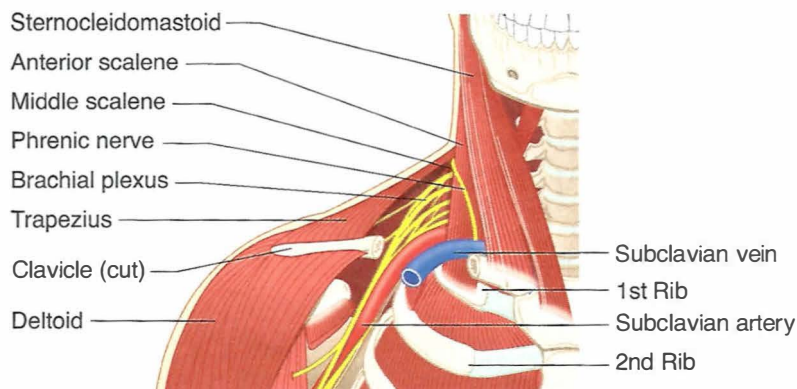

Figure III-6-1. Scalene Triangle of the Neck

CAROTID AND SUBCLAVIAN ARTERIES

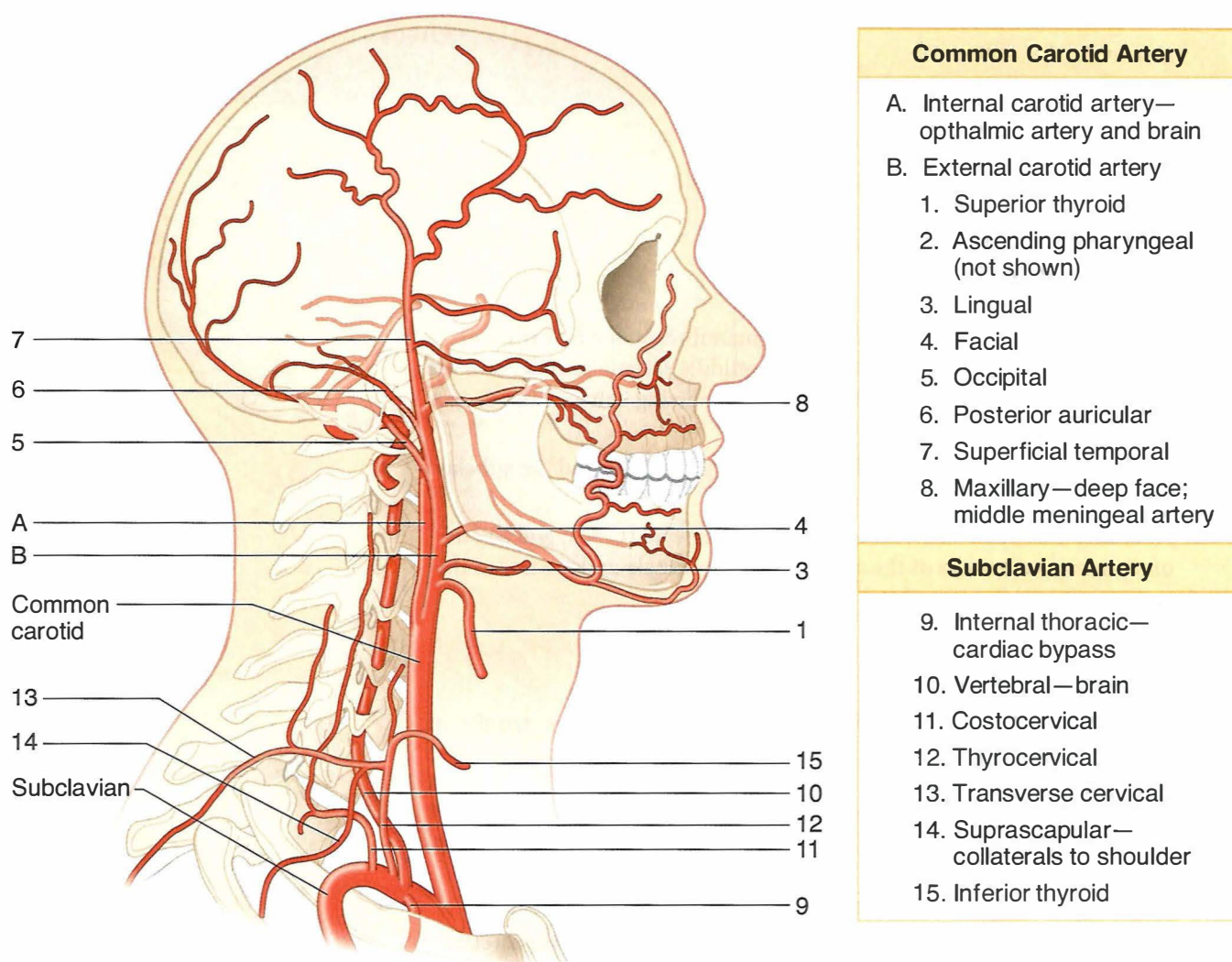

Figure III-6-2. Arteries to the Head and Neck

Clinical Correlate

The most significant artery of the external carotid system is the middle meningeal artery. It arises from the maxillary artery in the infratemporal fossa and enters the skull through the foramen spinosum to supply skull and dura. Lacerations of this vessel result in an epidural hematoma.

EMBRYOLOGY OF THE HEAD AND NECK

Pharyngeal Apparatus

The pharyngeal apparatus consists of the following:

- **Pharyngeal arches** (1, 2, 3, 4, and 6) composed of **mesoderm** and **neural crest**
- **Pharyngeal pouches** (1, 2, 3, 4) lined with **endoderm**
- **Pharyngeal grooves or clefts** (1, 2, 3, and 4) lined with **ectoderm**

The anatomic associations relating to these structures in the fetus and adult are summarized in Figures III-6-3 and III-6-4.

Table III-6-1 summarizes the relationships among the nerves, arteries, muscles, and skeletal elements derived from the pharyngeal arches.

Table III-6-2 shows which adult structures are derived from the pharyngeal pouches.

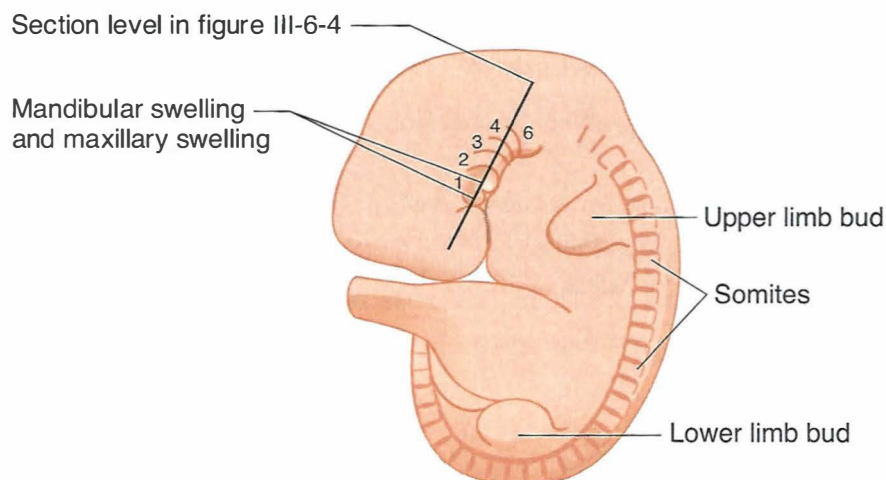

Figure III-6-3. The Fetal Pharyngeal Apparatus

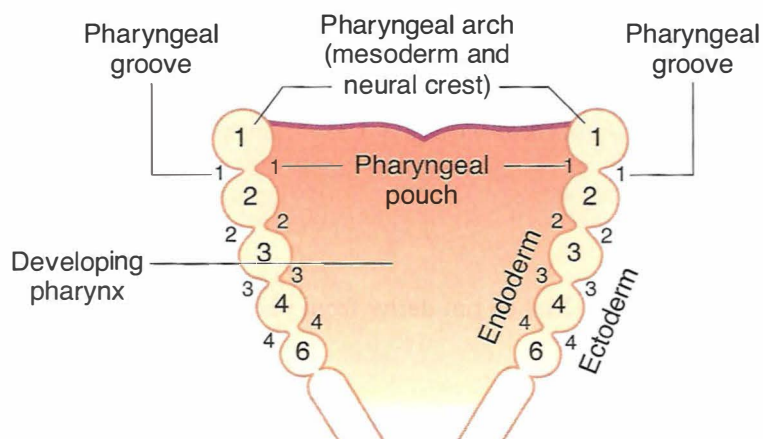

Figure III-6-4. Section through the Developing Pharynx

Pharyngeal arches

The components of the pharyngeal arches are summarized in Table III-6-1.

Table III-6-1. Components of the Pharyngeal Arches

Arch	Nerve* (Neural Ectoderm)	Artery (Aortic Arch Mesoderm)	Muscle (Mesoderm)	Skeletal/Cartilage (Neural Crest)
1	Trigeminal: mandibular nerve		Four muscles of mastication: <ul style="list-style-type: none"> • Masseter • Temporalis • Lateral pterygoid • Medial pterygoid Plus: <ul style="list-style-type: none"> • Digastric (anterior belly) • Mylohyoid • Tensor tympani • Tensor veli palatini 	Maxilla Mandible Incus Malleus
2	VII		Muscles of facial expression: Plus: <ul style="list-style-type: none"> • Digastric (posterior belly) • Stylohyoid • Stapedius 	Stapes Styloid process Lesser horn and upper body of hyoid bone
3	IX	Right and left common carotid arteries Right and left internal carotid arteries	Stylopharyngeus muscle	Greater horn and lower body of hyoid bone
4	X – Superior laryngeal nerve – Pharyngeal branches	Right subclavian artery (right arch) Arch of aorta (left arch)	Cricothyroid muscle Soft palate Pharynx (5 muscles)	Thyroid cartilage
6	X Recurrent laryngeal nerve	Right and left pulmonary arteries Ductus arteriosus (left arch)	Intrinsic muscles of larynx (except cricothyroid muscle)	All other laryngeal cartilages

*Nerves are not derived from pharyngeal arch; they grow into the arch.

Note: The **ocular muscles** (III, IV, VI) and the **tongue muscles** (XII) do not derive from pharyngeal arch mesoderm but from mesoderm of the occipital somites (somitomeres).

Pharyngeal pouches

The anatomic structures relating to the pharyngeal pouches are summarized in Figure III-6-5 and Table III-6-2.



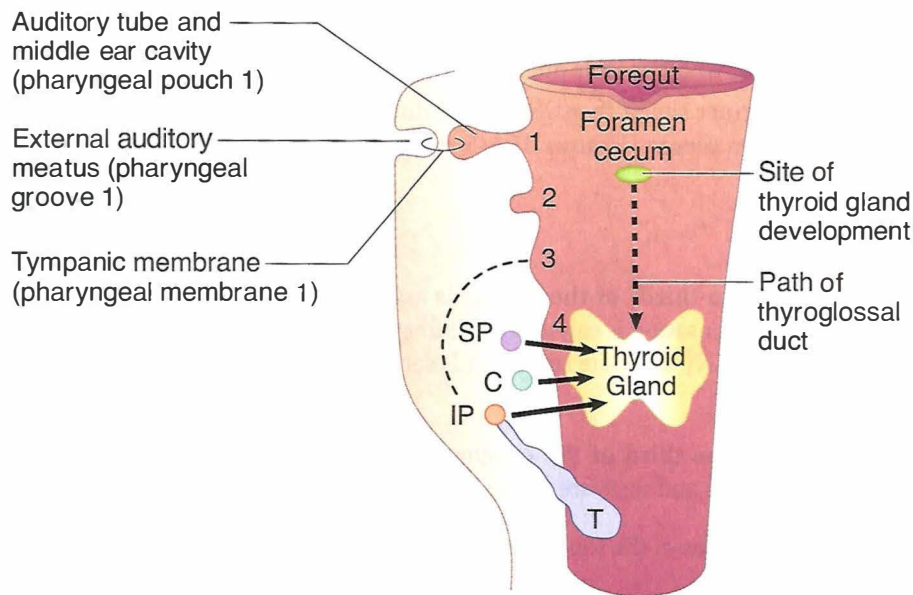

IP: Inferior parathyroid gland
SP: Superior parathyroid gland
T: Thymus
C: C-cells of thyroid

Figure III-6-5. Fetal Pharyngeal Pouches

The adult structures derived from the fetal pharyngeal pouches are summarized in Table III-6-2.

Table III-6-2. Adult Structures Derived From the Fetal Pharyngeal Pouches

Pouch	Adult Derivatives
1	Epithelial lining of auditory tube and middle ear cavity
2	Epithelial lining of crypts of palatine tonsil
3	Inferior parathyroid (IP) gland Thymus (T)
4	Superior parathyroid (SP) gland C-cells of thyroid

*Neural crest cells migrate to form parafollicular C-cells of the thyroid.

Pharyngeal grooves (clefts)

Pharyngeal groove 1 gives rise to the epithelial lining of **external auditory meatus**.

All other grooves are obliterated.

Clinical Correlate

Normally, the second, third, and fourth pharyngeal grooves are obliterated by overgrowth of the second pharyngeal arch. Failure of a cleft to be completely obliterated results in a branchial cyst or **lateral cervical cyst**.

Clinical Correlate

The **DiGeorge sequence** presents with immunologic problems and hypocalcemia, and may be combined with cardiovascular defects (persistent truncus arteriosus), abnormal ears, and micrognathia.

Thyroid Gland

The thyroid gland does not develop from a pharyngeal pouch. It develops from the **thyroid diverticulum**, which forms from the midline endoderm in the floor of the pharynx.

- The thyroid diverticulum migrates caudally to its adult anatomic position in the neck but remains connected to the foregut via the **thyroglossal duct**, which is later obliterated.
- The former site of the thyroglossal duct is indicated in the adult by the **foramen cecum** (Figures III-6-5 and III-6-6).

Tongue

The **anterior two-thirds of the tongue** is associated with **pharyngeal arches 1 and 2**. General sensation is carried by the lingual branch of the mandibular nerve (cranial nerve [CN] V). Taste sensation is carried by **chorda tympani** of CN VII (Figure III-6-7).

The **posterior one third of the tongue** is associated with **pharyngeal arch 3**. General sensation and taste are carried by CN IX.

Most of the muscles of the tongue are innervated by CN XII.

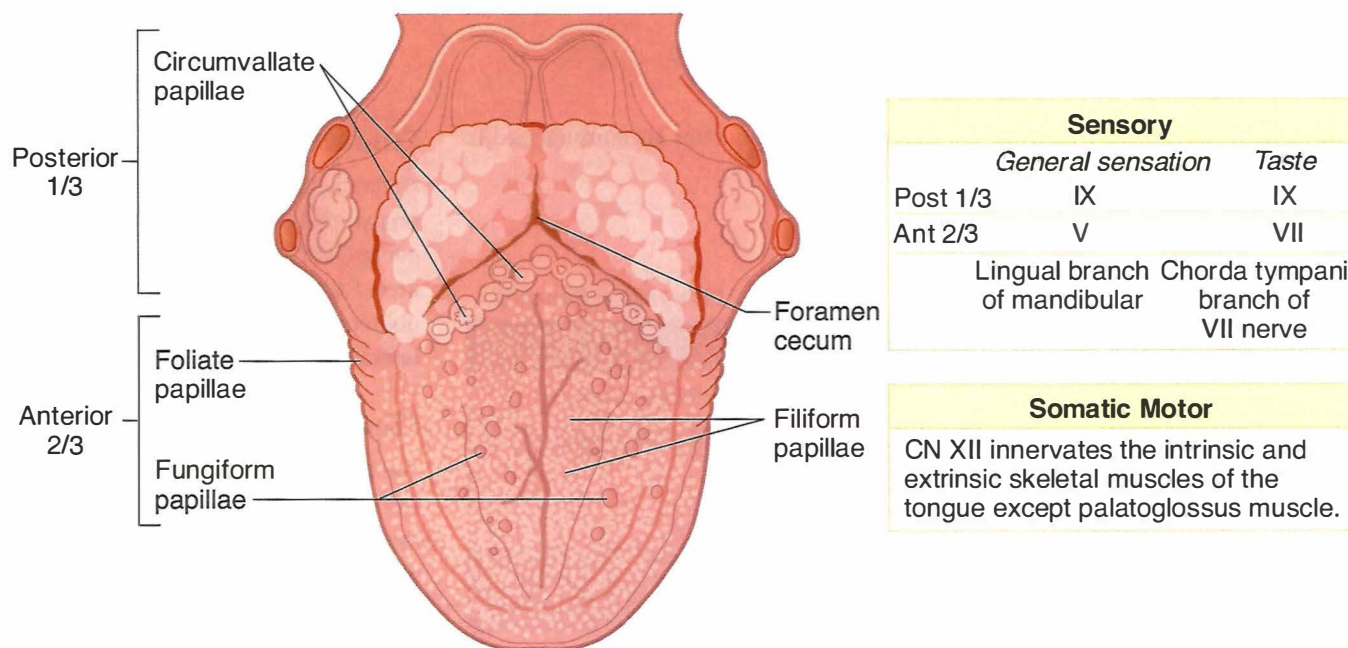

Figure III-6-6. Tongue

Development of the Face and Palate

The **face** develops from 5 primordia of mesoderm (neural crest) of the first pharyngeal arch: a single frontonasal prominence, the pair of maxillary prominences, and the pair of mandibular prominences.

- The **intermaxillary segment** forms when the 2 medial nasal prominences of the frontonasal prominences fuse together at the midline and form the **philtrum of the lip** and the **primary palate**.
- The **secondary palate** forms from palatine shelves (maxillary prominence), which fuse in the midline, posterior to the incisive foramen.
- The primary and secondary palates fuse at the **incisive foramen** to form the definitive hard palate.

Clinical Correlate

Cleft lip occurs when the maxillary prominence fails to fuse with the medial nasal prominence.

Cleft palate occurs when the palatine shelves fail to fuse with each other or the primary palate.

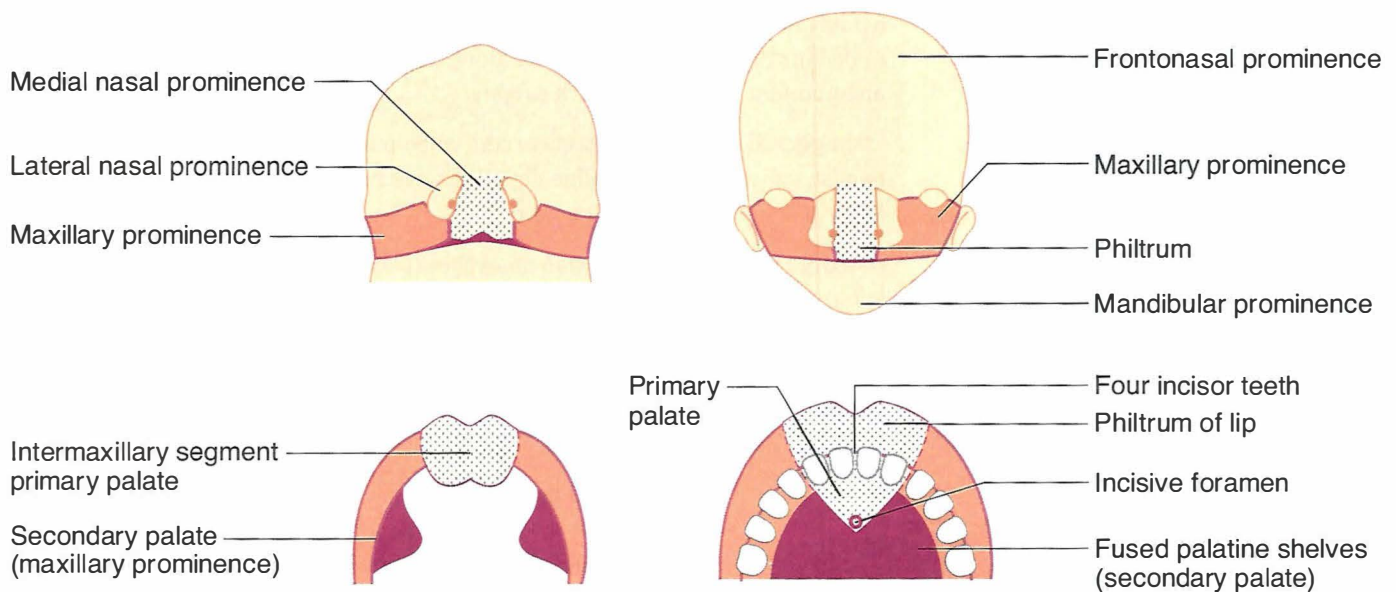

Figure III-6-7. Face and Palate Development

Clinical Correlate

Robin sequence presents with a triad of poor mandibular growth, cleft palate, and a posteriorly placed tongue.

Treacher Collins syndrome also presents with mandibular hypoplasia, zygomatic hypoplasia, down-slanted palpebral fissures, colobomas, and malformed ears.

Clinical Correlate

Cribriform plate fractures may result in dysosmia and rhinorrhea (CSF).

Clinical Correlate

First arch syndrome results from abnormal formation of pharyngeal arch 1 because of faulty migration of neural crest cells, causing facial anomalies. Two well-described syndromes are Treacher Collins syndrome and Pierre Robin sequence. Both defects involve neural crest cells.

Pharyngeal fistula occurs when pouch 2 and groove 2 persist, thereby forming a fistula generally found along the anterior border of the sternocleidomastoid muscle.

Pharyngeal cyst occurs when pharyngeal grooves that are normally obliterated persist, forming a cyst usually located at the angle of the mandible.

Ectopic thyroid, parathyroid, or thymus results from abnormal migration of these glands from their embryonic position to their adult anatomic position. Ectopic thyroid tissue is found along the midline of the neck. Ectopic parathyroid or thymus tissue is generally found along the lateral aspect of the neck. May be an important issue during neck surgery.

Thyroglossal duct cyst or fistula occurs when parts of the thyroglossal duct persist, generally in the midline near the hyoid bone. The cyst may also be found at the base of the tongue (lingual cyst).

DiGeorge sequence occurs when pharyngeal pouches 3 and 4 fail to differentiate into the parathyroid glands and thymus. Neural crest cells are involved.

CRANIUM

Cranial Fossae

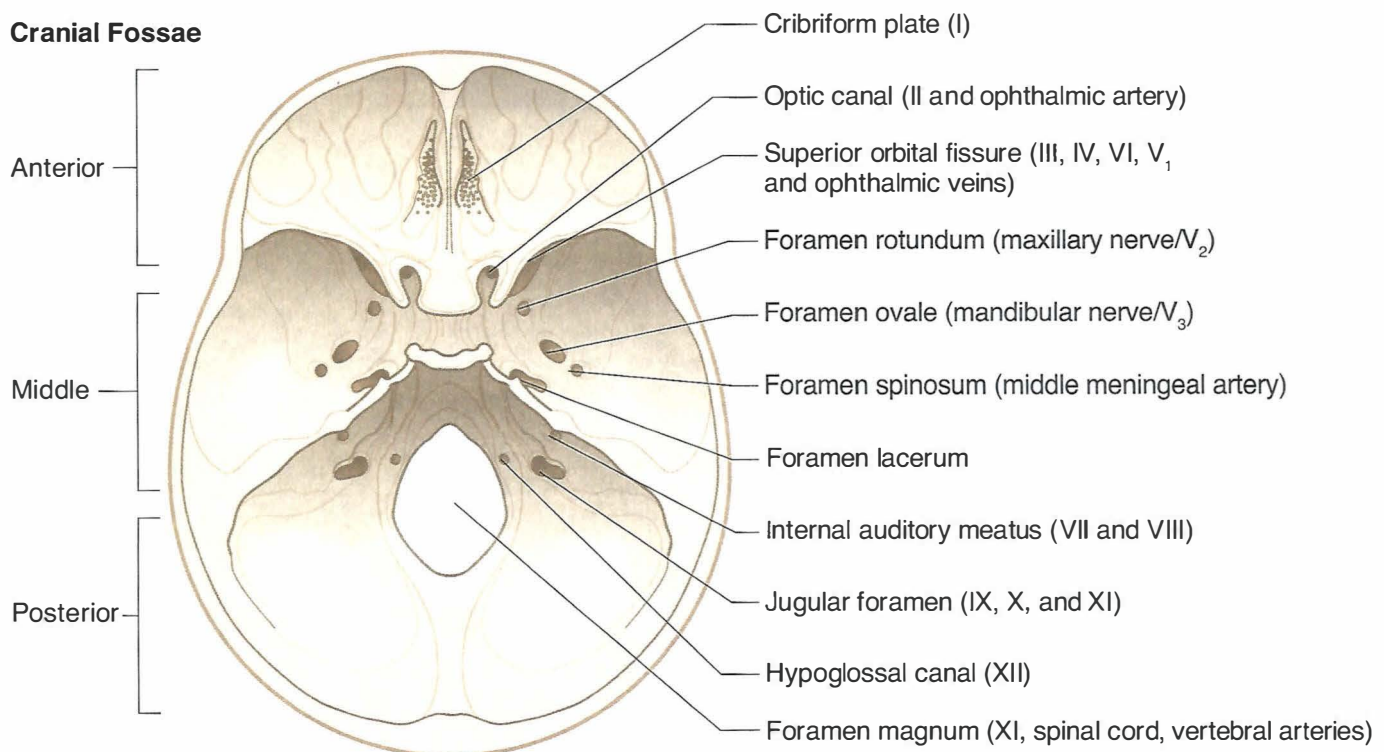

Figure III-6-8. Foramina: Cranial Fossae

Clinical Correlate

Jugular foramen syndrome may be caused by a tumor pressing on CN IX, X, and XI. Patients present with hoarseness, dysphagia (CN IX and X), loss of sensation over the oropharynx and posterior third of the tongue (CN IX), and trapezius and sternocleidomastoid weakness (CN XI). The nearby CN XII may be involved producing tongue deviation to the lesioned side.

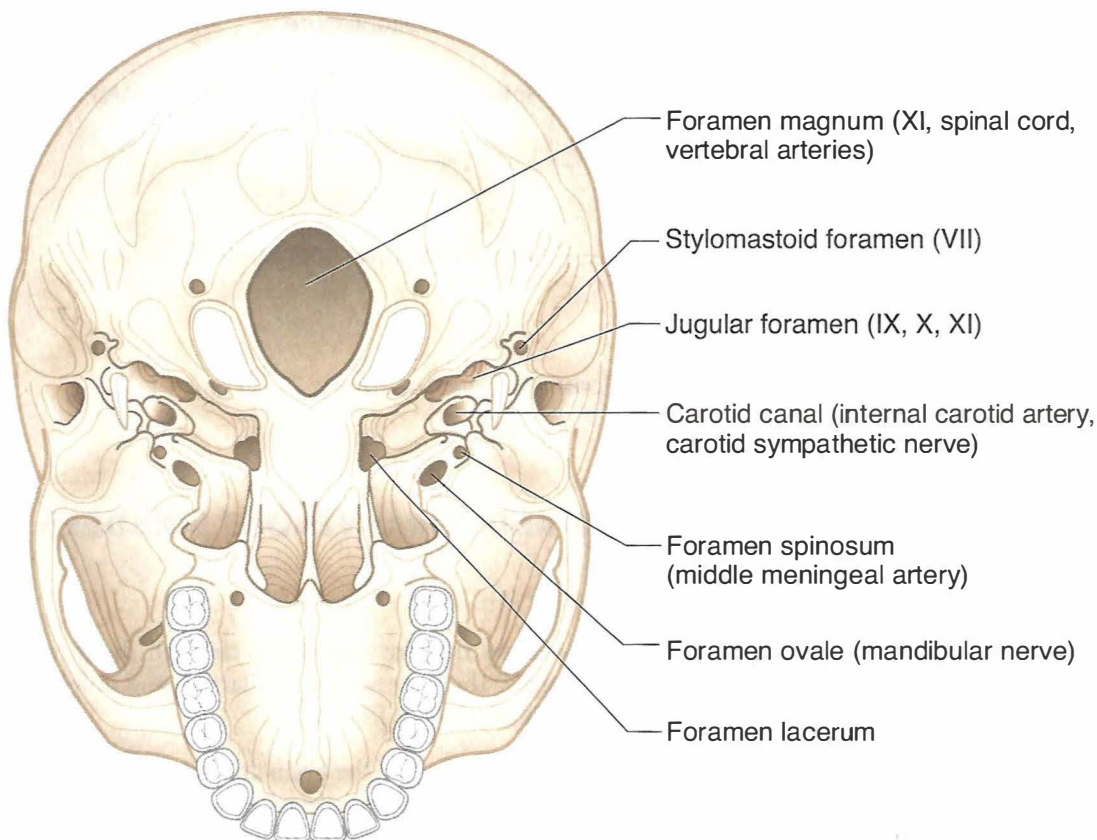

Figure III-6-9. Foramina: Base of Skull

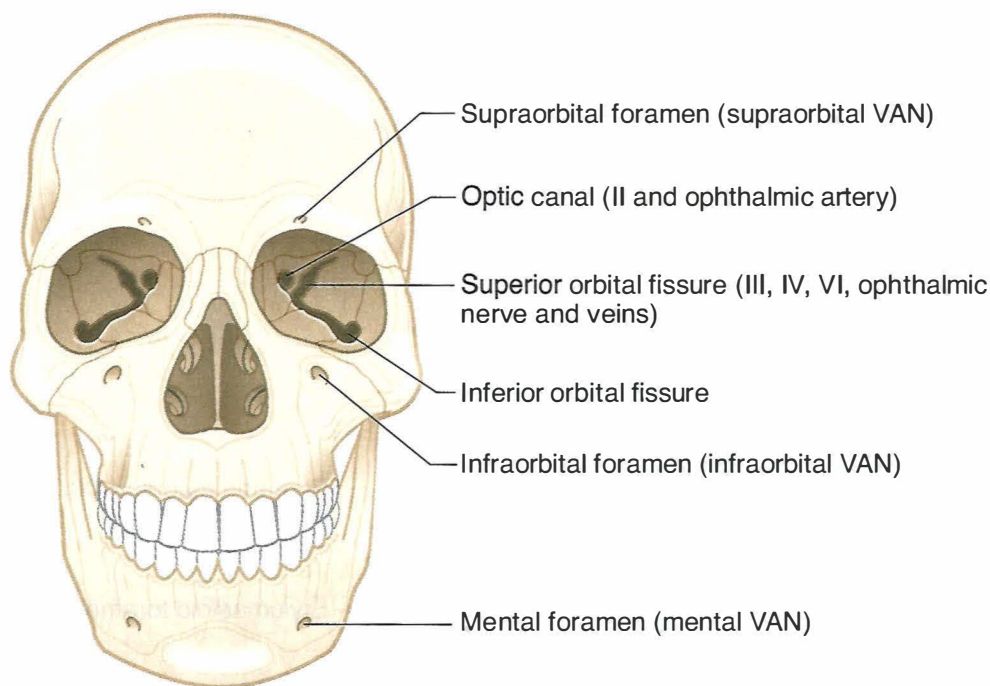

Figure III-6-10. Foramina: Front of Skull

CRANIAL MENINGES AND DURAL VENOUS SINUSES

Cranial Meninges

The brain is covered by 3 meninges that are continuous through the foramen magnum with the spinal meninges. There are several similarities and differences between spinal and cranial meninges (Figure III-6-11).

- **Pia mater** tightly invests the surfaces of the brain and cannot be dissected away, having the same relationship with the brain as spinal pia mater.
- **Dura mater** is the thickest of the 3 meninges and, unlike the spinal dura, consists of 2 layers (**periosteal and meningeal**) that are fused together during most of their course in the cranial cavity.
 - **Periosteal layer:** This outer layer lines the inner surfaces of the flat bones and serves as their periosteum. The periosteal layer can easily be peeled away from the bones.
 - **Meningeal (true dura) layer:** This is the innermost layer that is mostly fused with the periosteal dura mater throughout the cranial cavity. At certain points in the cranium, the meningeal layer separates from the periosteal layer and forms the dural venous sinuses and connective tissue foldings or duplications: **falx cerebri, diaphragma sellae and tentorium cerebelli**. These duplications separate and support different parts of the CNS.
- **Arachnoid** is the thin, delicate membrane which lines and follows the inner surface of the meningeal dura.
 - Projections of arachnoid called **arachnoid granulations** penetrate through the dura mater and extend into the superior sagittal dural venous sinus. Arachnoid granulations are where CSF returns to the systemic venous circulation.

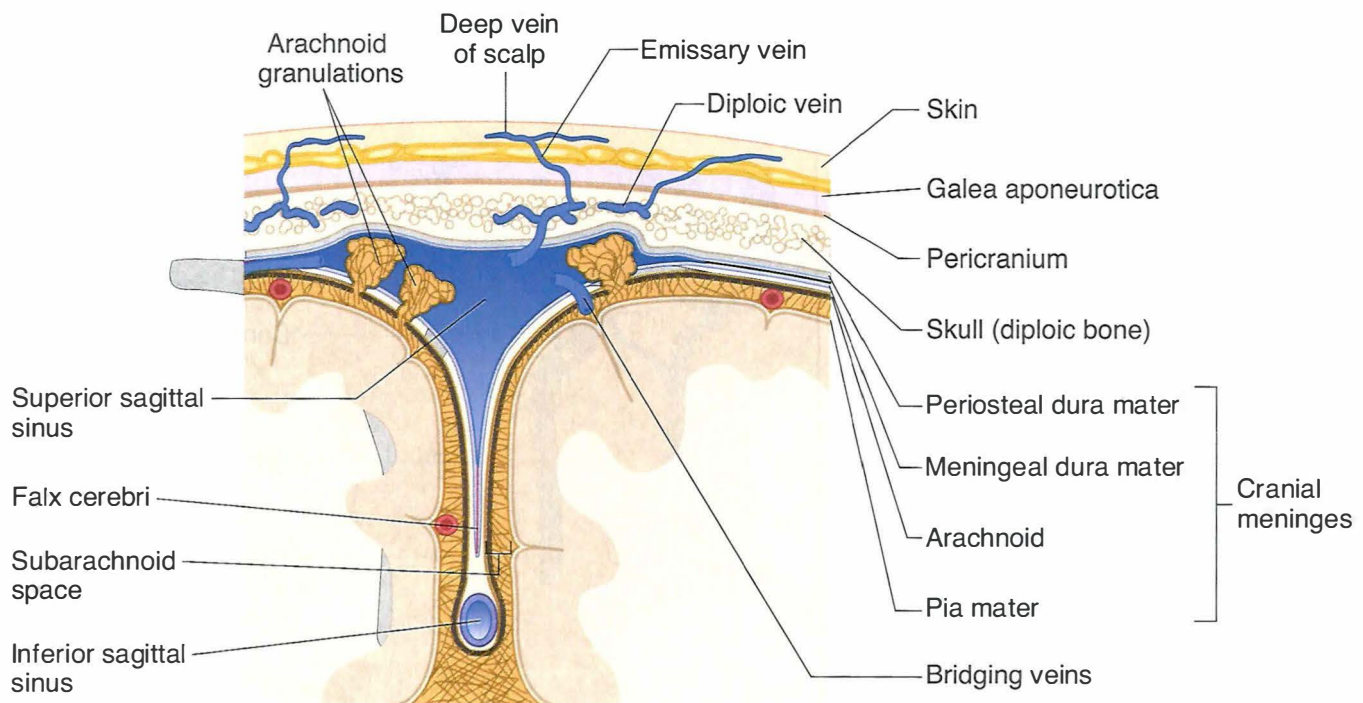

Figure III-6-11. Coronal Section of the Dural Sinuses

Spaces related to the cranial meninges

- **Epidural space** is a potential space between the periosteal dura and the bones of the skull: site of epidural hematomas (described later).
- **Subdural space** is the potential space between the meningeal dura and the arachnoid membrane: site of subdural hematomas (described later).
- **Subarachnoid space** lies between the arachnoid and pia mater containing CSF: site of subarachnoid hemorrhage (described later).

Dural Venous Sinuses

Dural venous sinuses are formed at different points in the cranial cavity where the **periosteal** and **meningeal** dural layers separate to form endothelial lined venous channels called dural venous sinuses (Figures III-6-11 and III-6-12). The sinuses provide the major venous drainage from most structures within the cranial cavity. They drain mostly into the internal jugular vein, which exits the cranial floor at the jugular foramen. Most of the dural venous sinuses are located in the 2 largest duplications of meningeal dura mater (**falx cerebri** and the **tentorium cerebelli**).

The primary tributaries that flow into the sinuses are the following:

- **Cerebral** and **cerebelli veins** that form **bridging veins** which pass across the subdural space to drain into the sinuses
- **Emissary veins** are valveless channels that course through the bones of the skull and allow dural sinuses to communicate with extracranial veins.
- **Diploic veins** drain the spongy (diploe) core of the flat bones.
- **Arachnoid granulations** are where CSF returns to the venous circulation.
- **Meningeal veins** drain the meninges.

Names of the Major Dural Sinuses

1. Superior sagittal*
2. Inferior sagittal
3. Straight*
4. Transverse* (2)
5. Sigmoid (2)
6. Cavernous (2)
7. Superior petrosal (2)

* Drain into the confluence of sinuses located at the inion.

Folds (Duplications) of Dura Mater

- A. Falx Cerebri
- B. Tentorium Cerebelli

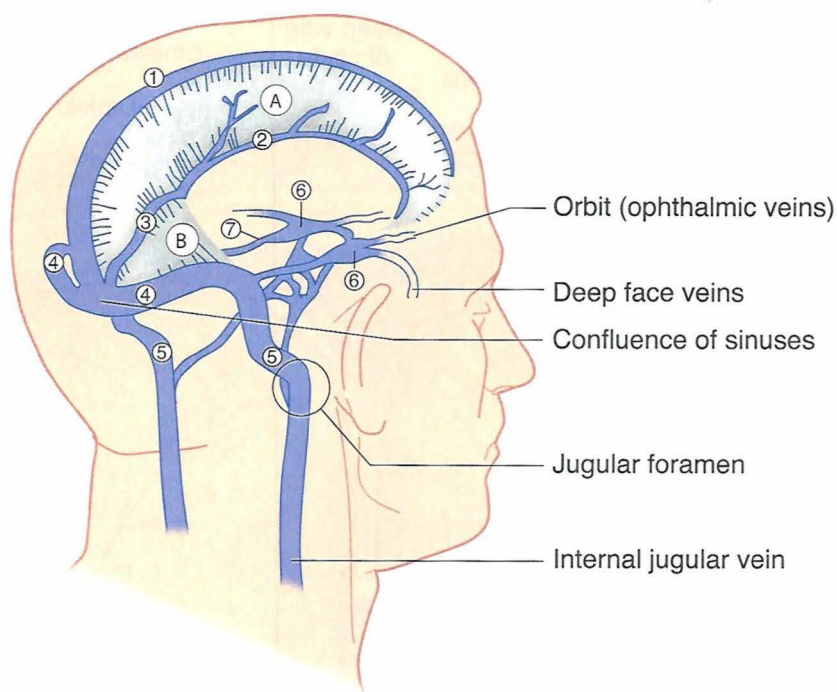

Figure III-6-12. Dural Venous Sinuses

Major dural venous sinuses

The major dural venous sinuses are the following (Figure III-6-12):

- The **superior sagittal sinus** is located in the midsagittal plane along the superior aspect of the falx cerebri. It drains primarily into the confluence of the sinuses.
- The **inferior sagittal sinus** is located in the midsagittal plane near the inferior margin of the falx cerebri. It terminates by joining with the great cerebral vein (of Galen) to form the straight sinus at the junction of the falx cerebri and tentorium cerebelli.
- The **straight sinus** is formed by the union of the inferior sagittal sinus and the great cerebral vein. It usually terminates by draining into the confluens of sinuses (or into the transverse sinus).
- The **occipital sinus** is a small sinus found in the posterior border of the tentorium cerebelli. It drains into the confluens of sinuses.
- The **confluens of sinuses** is formed by the union of the superior sagittal, straight, and occipital sinuses posteriorly at the occipital bone. It drains laterally into the 2 transverse sinuses.
- The **transverse sinuses** are paired sinuses in the tentorium cerebelli and attached to the occipital bone that drain venous blood from the confluens of sinuses into the sigmoid sinuses.
- The **sigmoid sinuses** are paired and form a S-shaped channel in the floor of the posterior cranial fossa. The sigmoid sinus drains into the **internal jugular vein** at the **jugular foramen**.
- The paired **cavernous sinuses** are located on either side of the body of the sphenoid bone (Figure III-6-13).

- Each sinus receives blood primarily from the **orbit (ophthalmic veins)** and via emissary veins from the **deep face** (pterygoid venous plexus). Superficial veins of the maxillary face drain into the medial angle of the eye, enter the ophthalmic veins, and drain into the cavernous sinus.
- Each cavernous sinus drains via the superior and inferior petrosal sinuses into the sigmoid sinus and internal jugular vein, respectively.
- The cavernous sinuses are the **most clinically significant** dural sinuses because of their relationship to a number of cranial nerves. CN III and IV and the **ophthalmic and maxillary** divisions of the trigeminal nerve are located in lateral wall of the sinus. CN VI and **internal carotid artery** are located centrally in the sinus.

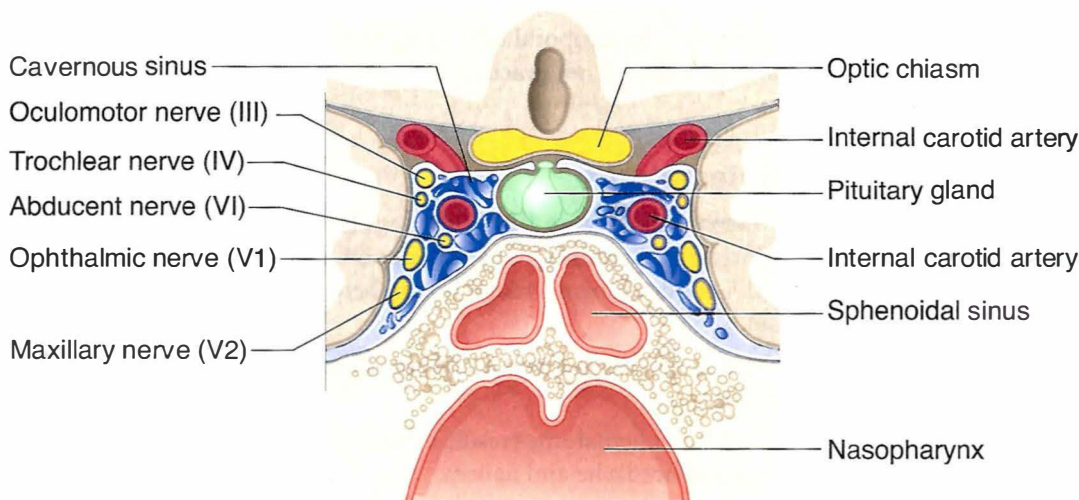

Figure III-6-13. Coronal Section Through Pituitary Gland and Cavernous Sinuses

Clinical Correlate

Cavernous Sinus Thrombosis

Infection can spread from the superficial and deep face into the cavernous sinus, producing a thrombosis that may result in swelling of sinus and damage the cranial nerves that are related to the cavernous sinus.

CN III and IV and the ophthalmic and maxillary divisions of CN V will be compressed in the lateral wall of the sinus.

CN VI and the internal carotid artery with its periarterial plexus of postganglionic sympathetic fibers will be compressed in the central part of the cavernous sinus. CN VI is typically affected first in a cavernous sinus thrombosis with the other nerves being affected later. Initially, patients have an internal strabismus (medially deviated eyeball) (CN VI lesion). Later, all eye movements are affected, along with altered sensation in the skin of the upper face and scalp.

INTRACRANIAL HEMORRHAGE

Epidural Hematoma

An **epidural hematoma** (Figure III-6-14A) results from trauma to the lateral aspect of the skull which lacerates the middle meningeal artery. Arterial hemorrhage occurs rapidly in the epidural space between the periosteal dura and the skull.

- Epidural hemorrhage forms a **lens-shaped** (biconvex) hematoma at the lateral hemisphere.
- Epidural hematoma is associated with a momentary loss of consciousness followed by a lucid (asymptomatic) period of up to 48 hours.
- Patients then develop symptoms of elevated intracranial pressure such as headache, nausea, and vomiting, combined with neurological signs such as hemiparesis.
- Herniation of the temporal lobe, coma, and death may occur rapidly if the arterial blood is not evacuated.

Subdural Hematoma

A **subdural hematoma** (Figure III-6-14B) results from head trauma that tears superficial (“bridging”) cerebral veins at the point where they enter the superior sagittal sinus. A subdural hemorrhage occurs between the meningeal dura and the arachnoid.

- Subdural hemorrhage forms a **crescent-shaped** hematoma at the lateral hemisphere.
- Large subdural hematomas result in signs of elevated intracranial pressure such as headache and nausea.
- Small or chronic hematomas are often seen in elderly or chronic alcoholic patients.
- Over time, herniation of the temporal lobe, coma, and death may result if the venous blood is not evacuated.

Note: The Human Brain.
 Copyright Mosby, an imprint of Elsevier, Inc. Used with permission.



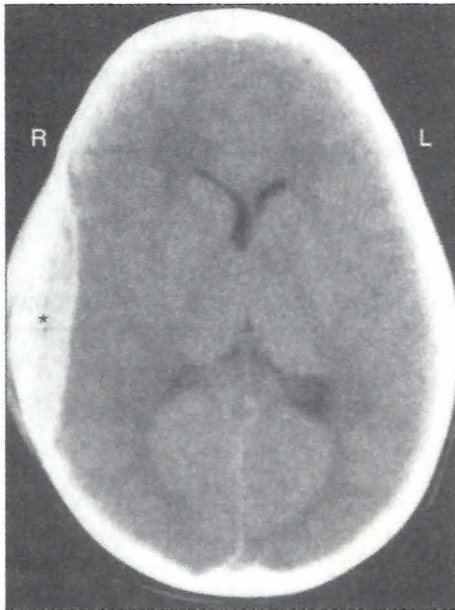

A. Epidural Hematoma*



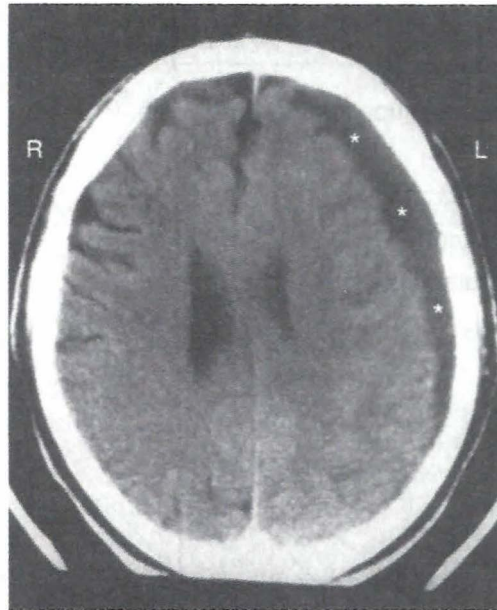

B. Subdural Hematoma*

Figure III-6-14. Intracranial Hemorrhage

Subarachnoid Hemorrhage

A **subarachnoid hemorrhage** results from a rupture of a berry aneurysm in the circle of Willis. The most common site is in the anterior part of the circle of Willis at the branch point of the anterior cerebral and anterior communicating arteries. Other common sites are in the proximal part of the middle cerebral artery or at the junction of the internal carotid and posterior communicating arteries.

- Typical presentation associated with a subarachnoid hemorrhage is the onset of a severe headache.

ORBITAL MUSCLES AND THEIR INNERVATION

In the orbit, there are 6 extraocular muscles that move the eyeball (Figure III-6-16). A seventh muscle, the levator palpebrae superioris, elevates the upper eyelid.

- Four of the 6 extraocular muscles (the superior, inferior, and medial rectus, and the inferior oblique, plus the levator palpebrae superioris) are innervated by the oculomotor nerve (CN III).
- The superior oblique muscle is the only muscle innervated by the trochlear nerve (CN IV).
- The lateral rectus is the only muscle innervated by the abducens nerve (CN VI).
- The levator palpebrae superioris is composed of skeletal muscle innervated by the oculomotor nerve (CN III) and smooth muscle (the superior tarsal muscle) innervated by sympathetic fibers.
- Sympathetic fibers reach the orbit from a plexus on the internal carotid artery of postganglionic axons that originate from cell bodies in the superior cervical ganglion.
- The orbital muscles and their actions are illustrated in Figure III-6-15.

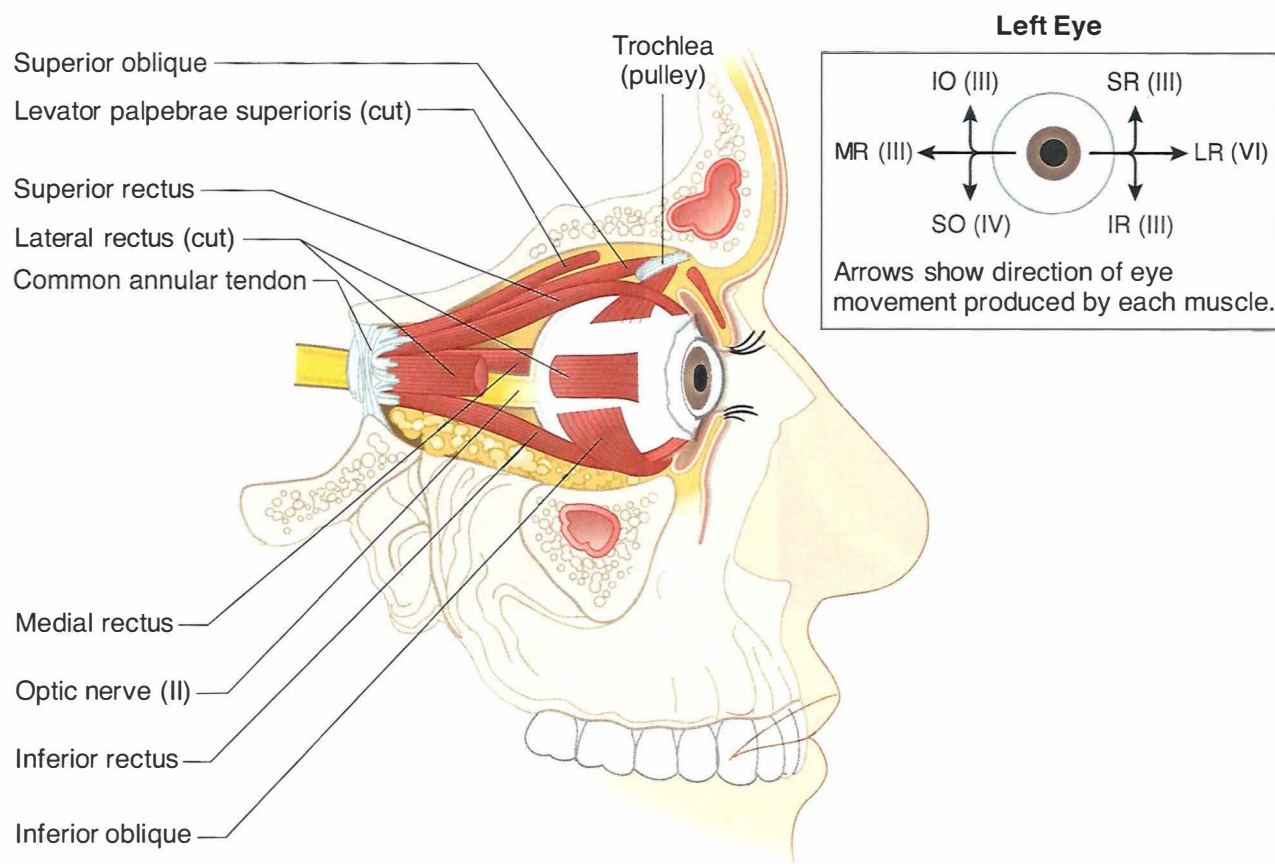

Figure III-6-15. Muscles of the Eye

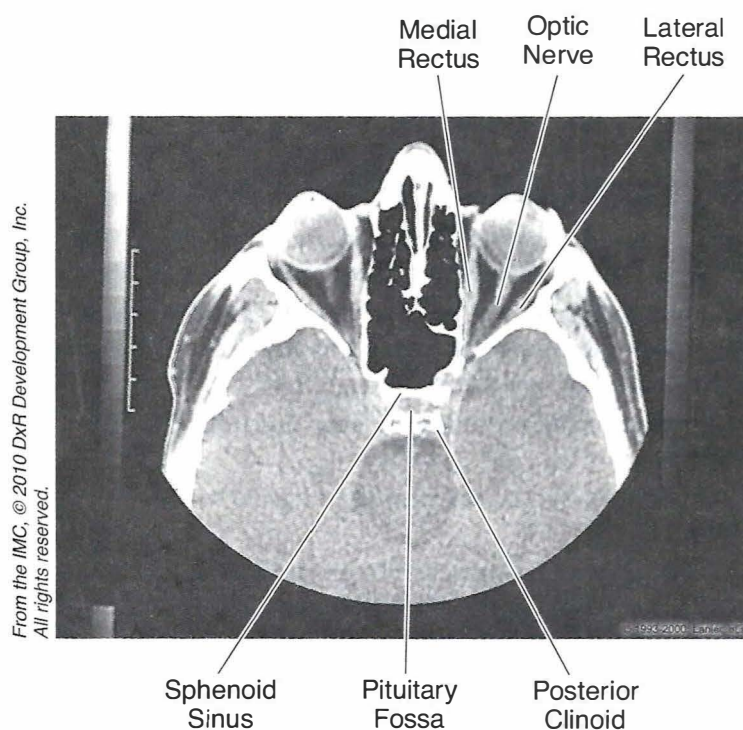

Figure III-6-16. Head and Neck: CT, Orbit

Chapter Summary

- The neck is divided by the sternocleidomastoid muscle into an anterior and posterior triangle. The **anterior triangle** contains vascular structures (carotid artery and internal jugular vein), cranial nerve (CN) X, and the respiratory (trachea and larynx) and digestive (pharynx and esophagus) visceral structures. The **posterior triangle** contains the muscles associated with the cervical vertebrae, CN XI, cervical plexus, and the origins of the brachial plexus.
- Many structures of the head and neck develop from the branchial (pharyngeal) apparatus. The apparatus consists of pharyngeal arches, pouches, and grooves. The grooves are composed of ectoderm, the pouches are composed of endoderm, and the arches are composed of mesoderm and neural crest cells. The adult derivatives of the arches and pouches are given in Tables III-6-1 and III-6-2, respectively.
- The anterior 2/3 of the tongue develops from the first pharyngeal arch, and the posterior 1/3 develops from the third pharyngeal arch.
- The muscles of the tongue derive from myoblasts that migrate into the head from the occipital somites and are innervated by CN XII.
- The face develops from 5 structures derived from the first pharyngeal arch: frontonasal prominence, a pair of maxillary prominences, and a pair of mandibular prominences. The mandibular prominences form the lower jaw, the frontonasal prominence forms the forehead, and the maxillary prominences form the cheek, lateral upper lip, and the secondary palate. The midline of the upper lip, the nasal septum, and the primary palate are formed by the medial nasal prominence. The primary and secondary palate fuse to form the definite palate.
- The floor of the cranial cavity is divided into the anterior, middle, and posterior cranial fossae. The openings in the skull provide for passage of the cranial nerves and blood vessels. These are listed in Figures III-6-8 and III-6-9.
- Venous return from the brain and other structures of the cranial vault is provided by the dural venous sinuses, which ultimately drain into the internal jugular vein at the jugular foramen. Most of these sinuses are located in the folds of the dura mater (falx cerebri and tentorium cerebelli). The major ones are the superior and inferior sagittal and the transverse, sigmoid, and cavernous sinuses.
- The cavernous sinus is significant because CN III and IV and the ophthalmic and maxillary divisions of CN V course in the lateral wall of the cavernous sinus, and the internal carotid artery and CN VI are found in the lumen.
- The orbit contains the ocular muscles, eyeball, and transmits the optic nerve and ophthalmic artery. CN VI innervates the lateral rectus muscle, CN IV innervates the superior oblique muscle, and the remaining muscles are innervated by CN III.

SECTION

IV

Neuroscience

The peripheral nervous system (PNS) contains cranial and spinal nerves that consist of neurons that give rise to axons, which grow out of the **neural tube**, and neurons derived from **neural crest cells**. Skeletal motor neurons and axons of preganglionic autonomic neurons are derived from the neural tube (Figures IV-1-1, -2, -3, -4, -5, and -6).

Neural crest cells form sensory neurons and postganglionic autonomic neurons. The neuronal cell bodies of these neurons are found in ganglia. Therefore, all ganglia found in the PNS contain either sensory or postganglionic autonomic neurons and are derived from neural crest cells.

Chromaffin cells are neural crest cells, which migrate into the adrenal medulla to form postganglionic sympathetic neurons.

Schwann cells are glial cells that make myelin for PNS axons. Unlike oligodendrocytes, which make CNS myelin, individual Schwann cells myelinate only a small part of a single axon. At the junction between 2 Schwann cells, there are discontinuities in the myelin called nodes of Ranvier. Here, action potentials skip from node to node in saltatory conduction.

DISORDERS OF MYELINATION

Demyelinating diseases are acquired conditions involving selective damage to myelin. Other diseases (e.g., infectious, metabolic, inherited) can also affect myelin and are generally called leukodystrophies.

Clinical Correlate

Schwannomas typically affect VIII nerve fibers seen in neurofibromatosis type 2.

Table IV-1-1

Disease	Symptoms	Notes
Multiple sclerosis (MS)	<p>Symptoms separated in space and time</p> <p>Vision loss (optic neuritis)</p> <p>Internuclear ophthalmoplegia (MLF)</p> <p>Motor and sensory deficits</p> <p>Vertigo</p> <p>Neuropsychiatric</p>	<p>Occurs twice as often in women</p> <p>Onset often in third or fourth decade</p> <p>Higher prevalence in temperate zones</p> <p>Relapsing–remitting course is most common</p> <p>Well-circumscribed demyelinated plaques often in periventricular areas</p> <p>Chronic inflammation; axons initially preserved</p> <p>Increased IgG (oligoclonal bands) in CSF</p> <p>Treatment: high-dose steroids, interferon-beta, glatiramer (Copaxone®)</p>
Metachromatic leukodystrophy (MLD)	Four types; motor and cognitive issues with seizures	Arylsulfatase A deficiency in lysosomes affects both CNS and PNS myelin
Progressive multifocal leukoencephalopathy (PML)	Cortical myelin commonly affected; causes limb weakness, speech problems	<p>Caused by CJD virus</p> <p>Affects immunocompromised, especially AIDS</p> <p>Demyelination, astrogliosis, lymphohistiocytosis</p>
Central pontine myelinolysis (CPM)	<p>Pseudobulbar palsy</p> <p>Spastic quadriparesis</p> <p>Mental changes</p> <p>May produce the “locked-in” syndrome</p> <p>Often fatal</p>	<p>Focal demyelination of central area of basis pontis (affects corticospinal, corticobulbar tracts)</p> <p>Seen in severely malnourished, alcoholics, liver disease</p> <p>Probably caused by overly aggressive correction of hyponatremia</p>
Guillain-Barré syndrome	<p>Acute symmetric ascending inflammatory neuropathy of PNS myelin</p> <p>Weakness begins in lower limbs and ascends; respiratory failure can occur in severe cases</p> <p>Autonomic dysfunction may be prominent</p> <p>Cranial nerve involvement is common</p> <p>Sensory loss, pain, and paresthesias rarely occur</p> <p>Reflexes invariably decreased or absent</p>	<p>Two-thirds of patients have history of respiratory or GI illness 1–3 weeks prior to onset</p> <p>Elevated CSF protein with normal cell count (albuminocytologic dissociation)</p>

Abbreviations: CJD, Jacob-Creutzfeldt; MLF, medial longitudinal fasciculus

Development of the Nervous System

Neurulation

- **Neurulation** begins in the third week; both CNS and PNS derived from neuroectoderm.
- The **notochord** induces the overlying ectoderm to form the **neural plate (neuroectoderm)**.
- By end of the third week, **neural folds** grow over midline and fuse to form **neural tube**.
- During closure, **neural crest** cells also form from neuroectoderm.
- **Neural tube** 3 primary vesicles → 5 primary vesicles → brain and spinal cord
- Brain stem and spinal cord have an **alar plate (sensory)** and a **basal plate (motor)**; plates are separated by the **sulcus limitans**.
- **Neural crest** → sensory and postganglionic autonomic neurons, and other non-neuronal cell types.
- **Peripheral NS (PNS)**: cranial nerves (12 pairs) and spinal nerves (31 pairs)

Note

Alpha-fetoprotein (AFP) levels may also be elevated in gastroschisis and omphalocele. AFP levels are low in pregnancy of down syndrome fetus.

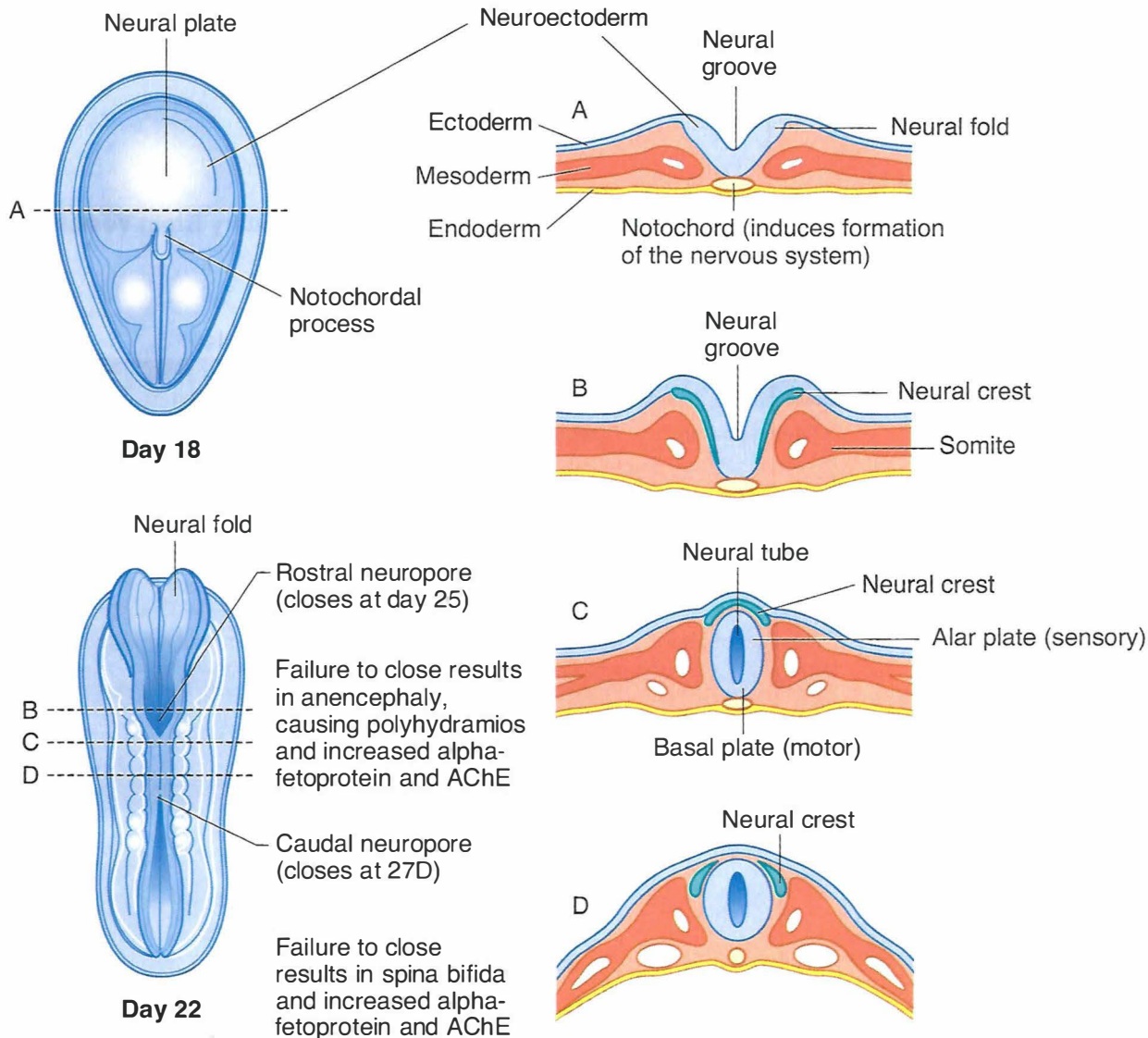

Figure IV-1-1. Development of Nervous System

Clinical Correlate

Axonal polyneuropathies produce distal “glove-and-stocking” weakness or sensory deficits, and are related to axonal transport failure. Diabetes mellitus patients present with sensory neuropathies.

Central Nervous System

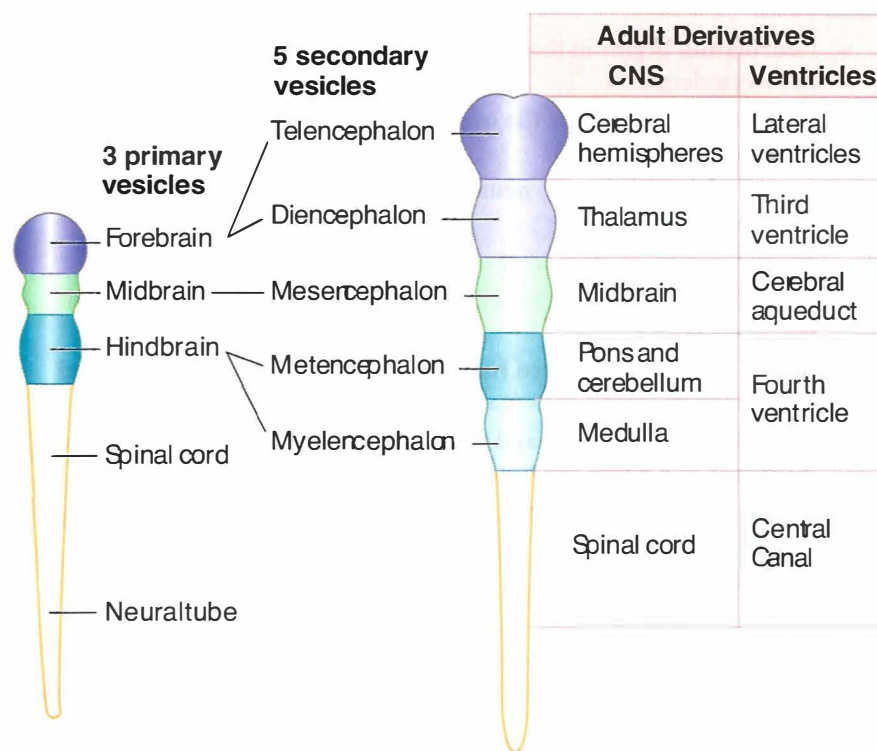

Figure IV-1-2. Adult Derivatives of Secondary Brain Vesicles

Table IV-1-2. Adult Derivatives of Secondary Brain Vesicles

Structures		Neural Canal Remnant
Telencephalon	Cerebral hemispheres, most of basal ganglia	Lateral ventricles
Diencephalon	Thalamus, hypothalamus, subthalamus, epithalamus (pineal gland), retina and optic nerve	Third ventricle
Mesencephalon	Midbrain	Cerebral aqueduct
Metencephalon	Pons, cerebellum	Fourth ventricle
Myelencephalon	Medulla	
	Spinal cord	Central canal

Table IV-1-3. Congenital Malformations of the Nervous System

Condition	Types	Description
Anencephaly	—	<p>Failure of anterior neuropore to close</p> <p>Brain does not develop</p> <p>Incompatible with life</p> <p>Increased AFP during pregnancy and AChE</p>
Spina bifida	<p>Spina bifida occulta (Figure A)</p> <p>Spina bifida with meningocele (Figure B)</p> <p>Spina bifida with meningomyelocele (Figure C)</p> <p>Spina bifida with myeloschisis (Figure D)</p>	<p>Failure of posterior neuropore to close, or to induce bone growth around it.</p> <p>Mildest form</p> <p>Vertebrae fail to form around spinal cord</p> <p>No increase in AFP</p> <p>Asymptomatic; tuft of hair over defect.</p> <p>Meninges protrude through vertebral defect</p> <p>Increase in AFP</p> <p>Meninges and spinal cord protrude through vertebral defect; seen with Arnold-Chiari Type II</p> <p>Increase in AFP</p> <p>Most severe</p> <p>Spinal cord can be seen externally</p> <p>Increase in AFP and AChE</p>



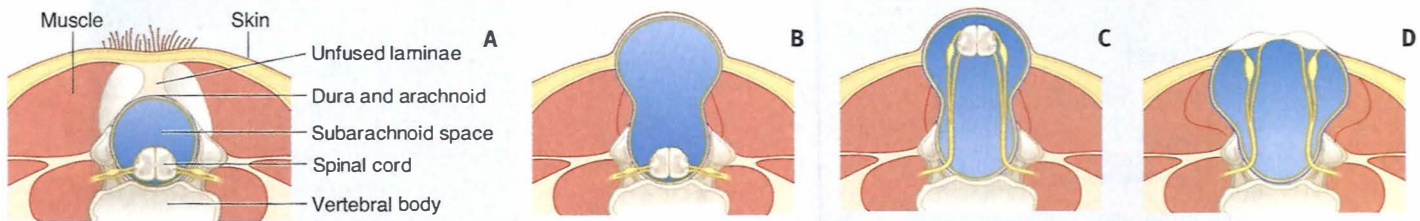

Arnold-Chiari malformation	Type I	<p>Most common</p> <p>Mostly asymptomatic in children</p> <p>Downward displacement of cerebellar tonsils through foramen magnum</p> <p>Frequent association with syringomyelia</p>
	Type II	<p>More often symptomatic</p> <p>Downward displacement of cerebellar vermis and medulla through foramen magnum</p> <p>Compression of IV ventricle → obstructive hydrocephaly</p> <p>Frequent lumbar meningomyelocele</p>
Dandy-Walker malformation		<p>Failure of foramina of Luschka and Magendie to open → dilation of IV ventricle</p> <p>Agenesis of cerebellar vermis and splenium of the corpus callosum</p>
Hydrocephalus		<p>Most often caused by stenosis of cerebral aqueduct</p> <p>CSF accumulates in ventricles and subarachnoid space</p> <p>Increased head circumference</p>
Holoprosencephaly		<p>Incomplete separation of cerebral hemispheres</p> <p>One ventricle in telencephalon</p> <p>Seen in trisomy 13 (Patau)</p>

Abbreviation: AFP, α -fetoprotein

Table IV-1-4. Germ Layer Derivatives

Ectoderm	Mesoderm	Endoderm
Surface ectoderm Epidermis Hair Nails Inner ear, external ear Enamel of teeth Lens of eye Anterior pituitary (Rathke's pouch) Parotid gland	Muscle Smooth Cardiac Skeletal Connective tissue All serous membranes Bone and cartilage Blood, lymph, cardiovascular organs Adrenal cortex Gonads and internal reproductive organs Spleen Kidney and ureter Dura mater	Forms epithelial parts of: Tonsils Thymus Pharynx Larynx Trachea Bronchi Lungs Urinary bladder Urethra Tympanic cavity Auditory tube GI tract Forms parenchyma of: Liver Pancreas Tonsils Thyroid gland Parathyroid glands Glands of the GI tract Submandibular gland Sublingual gland
Neuroectoderm Neural tube Central nervous system Retina and optic nerve Pineal gland Neurohypophysis Astrocytes Oligodendrocytes (CNS myelin)		
Neural crest Adrenal medulla Ganglia Sensory (unipolar) Autonomic (postganglionic) Pigment cells (melanocytes) Schwann cells (PNS myelin) Meninges Pia and arachnoid mater Pharyngeal arch cartilage (First Arch Syndromes) Odontoblasts Parafoallicular (C) cells Aorticopulmonary septum (Tetrology of Fallot) Endocardial cushions (Down Syndrome)		

Yolk sac derivatives:

- Primordial germ cells
- Early blood and blood vessels

AUTONOMIC NERVOUS SYSTEM: GENERAL ORGANIZATION

The autonomic nervous system (ANS) is responsible for the motor innervation of smooth muscle, cardiac muscle, and glands of the body. The ANS is composed of 2 divisions: (1) sympathetic and (2) parasympathetic.

In both divisions there are 2 neurons in the peripheral distribution of the motor innervation.

1. Preganglionic neuron with cell body in CNS
2. Postganglionic neuron with cell body in a ganglion in the PNS

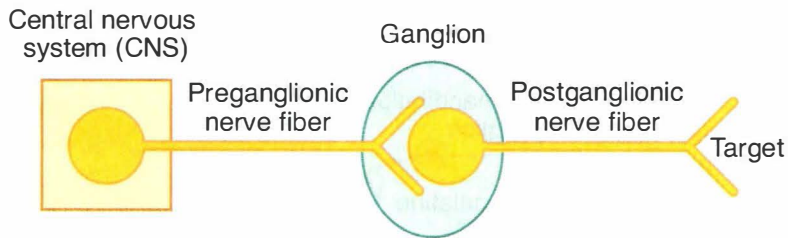

Figure IV-1-3. Autonomic Nervous System

Note

N_N , neuronal nicotinic receptor; N_M , muscle nicotinic receptor; NE, norepinephrine; M, muscarinic receptor; ACh, acetylcholine.

Peripheral Nervous System

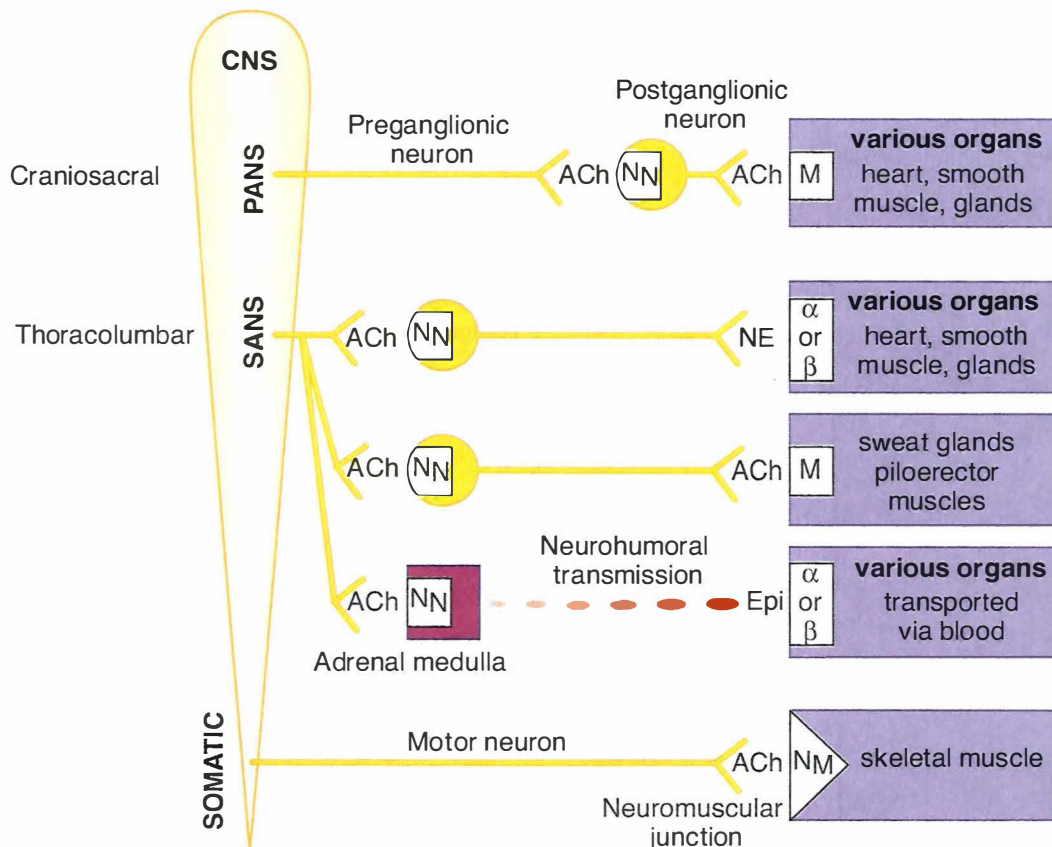

Figure IV-1-4. Autonomic and Somatic Nervous System Neurotransmitters/Receptors

- **Somatic nervous system:** 1 neuron (from CNS → effector organ)
- **ANS:** 2 neurons (from CNS → effector organ)
 - **Preganglionic** neuron: cell body in CNS
 - **Postganglionic** neuron: cell body in ganglia in PNS
 - **Parasympathetic:** long preganglionic, short postganglionic
 - **Sympathetic:** short preganglionic, long postganglionic (except adrenal medulla)

Parasympathetic Nervous System



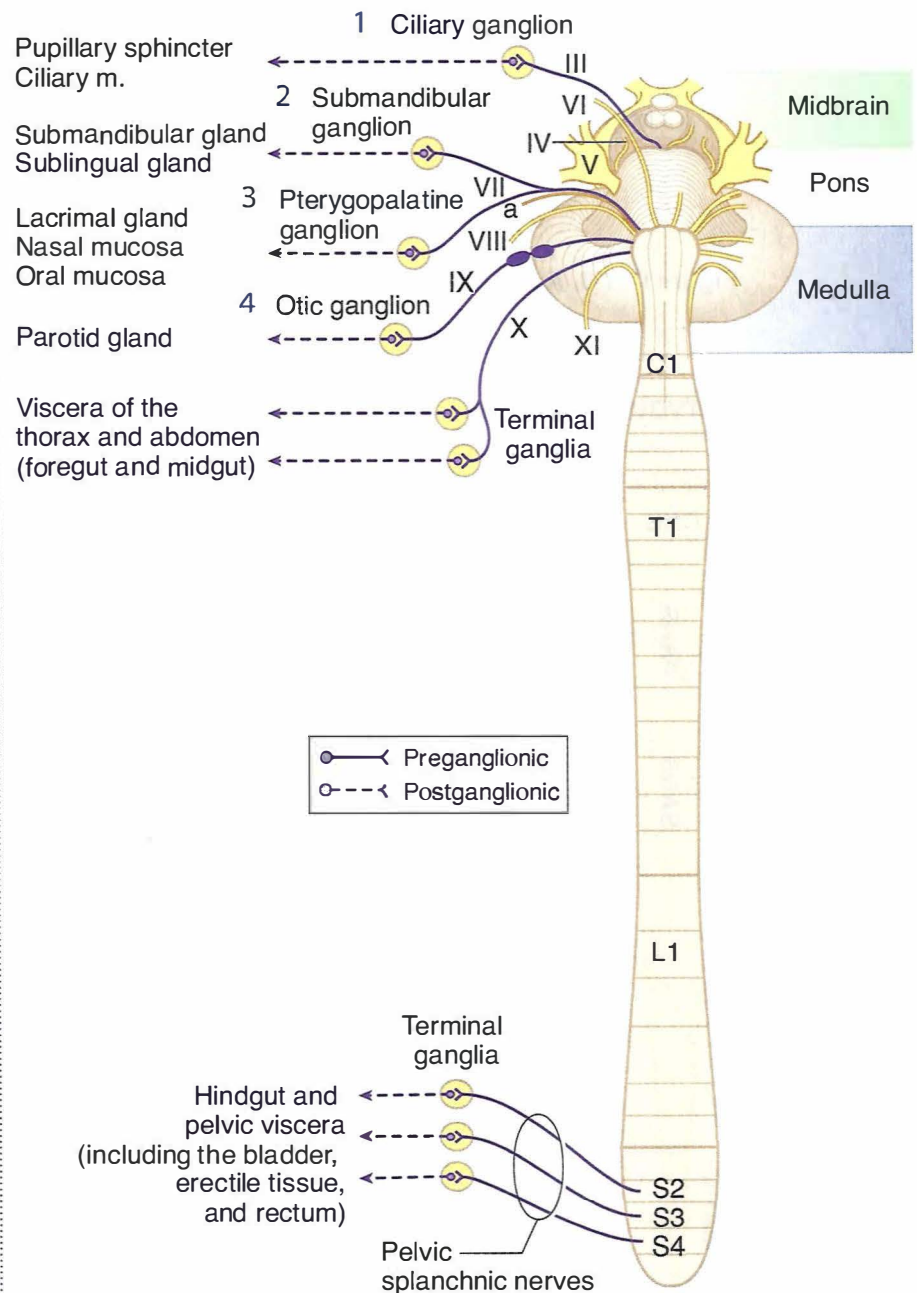

Clinical Correlate

Hirschsprung's disease results from missing terminal ganglia in wall of rectum. Infant cannot pass meconium.

Figure IV-1-5. Overview of Parasympathetic Outflow

Table IV-1-5. Parasympathetic = Craniosacral Outflow

Origin	Site of Synapse	Innervation
Cranial nerves III, VII, IX	Four cranial ganglia	Glands and smooth muscle of the head
Cranial nerve X	Terminal ganglia (in or near the walls of viscera)	Viscera of the neck, thorax, foregut, and midgut
Pelvic splanchnic nerves (S2, S3, S4)	Terminal ganglia (in or near the walls of viscera)	Hindgut and pelvic viscera (including bladder and erectile tissue)

Sympathetic Nervous System



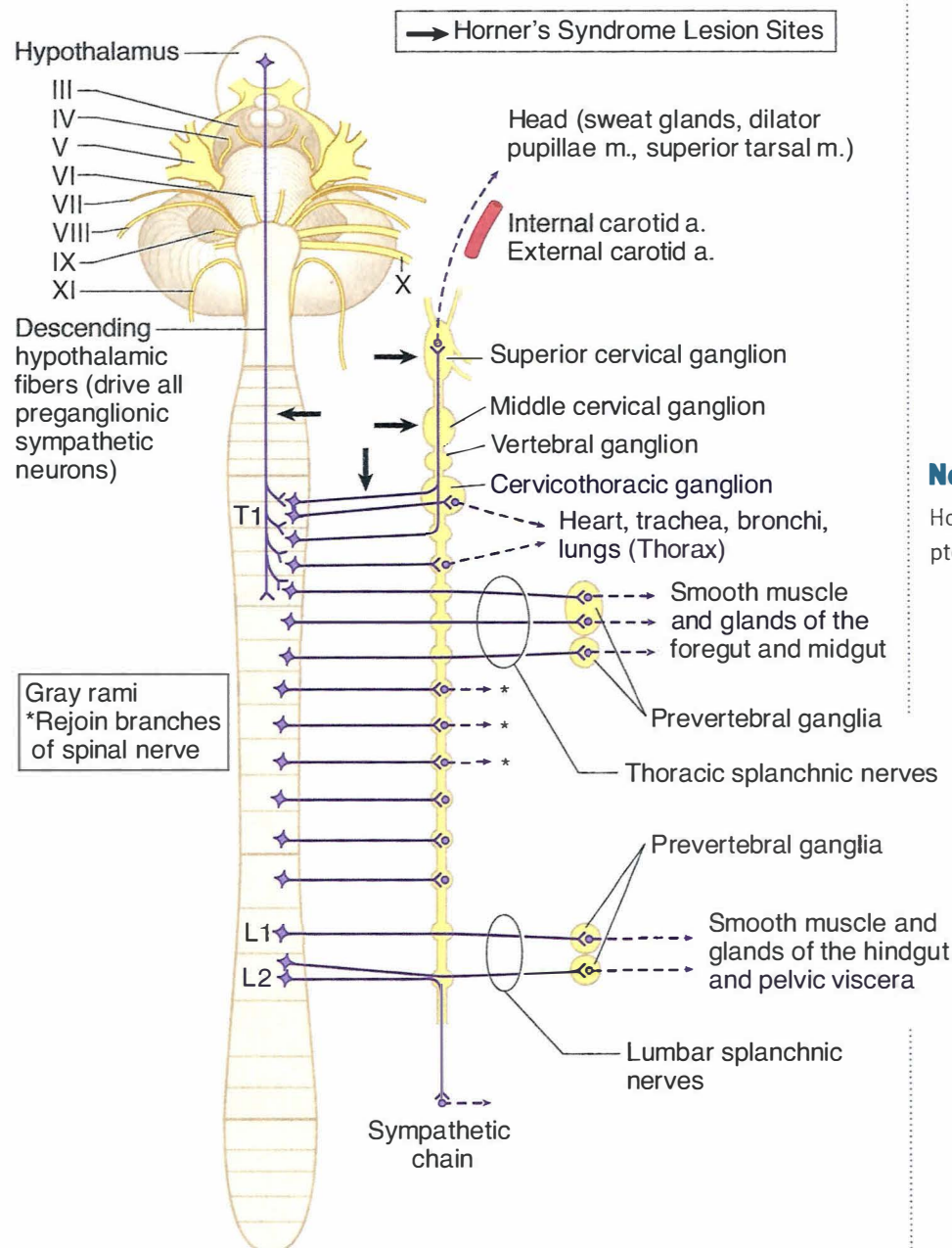

Note

Horner's syndrome results in *ipsilateral* ptosis, miosis, anhidrosis

Figure IV-1-6. Overview of Sympathetic Outflow

Note

Gray rami are postganglionics that rejoin spinal nerves to go to the body wall.

Table IV-1-6. Sympathetic = Thoracolumbar Outflow

Origin	Site of Synapse	Innervation
Spinal cord levels T1–L2	Sympathetic chain ganglia (paravertebral ganglia)	Smooth muscle and glands of body wall and limbs; head and thoracic viscera
Thoracic splanchnic nerves T5–T12	Prevertebral ganglia (collateral; e.g., celiac, aorticorenal superior mesenteric ganglia)	Smooth muscle and glands of the foregut and midgut
Lumbar splanchnic nerves L1, L2	Prevertebral ganglia (collateral; e.g., inferior mesenteric and pelvic ganglia)	Smooth muscle and glands of the pelvic viscera and hindgut

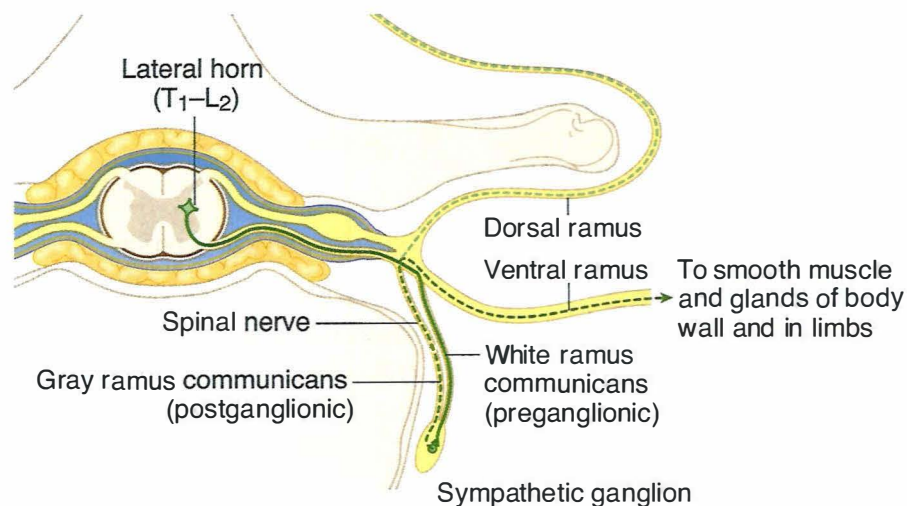

**Figure IV-1-7.** Cross Section of Spinal Cord Showing Sympathetic Outflow

Chapter Summary

- The peripheral nervous system (PNS) consists of 12 pairs of cranial nerves, 31 pairs of spinal nerves with their related sensory and motor ganglia, and the peripheral part of the autonomic nervous system. The afferent and efferent neurons in the PNS convey somatic and visceral (autonomic) functions to and from the central nervous system (CNS).

Cells of Nervous System

- The basic functional cell for conducting motor and sensory functions within the nervous system is the neuron. Neurons in the CNS are myelinated by oligodendrocytes, and in the PNS neurons are myelinated by Schwann cells. Oligodendrocytes myelinate multiple axons but Schwann cells myelinate only a segment of one axon.
- The skeletal motor neurons and preganglionic motor neurons in the CNS develop from the neural tube, whereas the sensory neurons and postganglionic neurons located in sensory or autonomic ganglia, respectively, in the PNS derive from neural crest cells.
- Neurulation and the development of the nervous system begin in the third week of development. As the primitive streak regresses caudally, the notochord develops in the midaxis of the embryo between the buccopharyngeal membrane and the cloacal membrane. The appearance of the notochord then induces the ectoderm overlying the notochord to form the neural plate composed of neuroectoderm. The neural plate is wide at the cranial end and tapers caudally. By the end of the third week, the lateral margins of the neural plate thicken and become elevated to form the neural folds with the neural groove located centrally between the 2 folds. The neural folds then grow over the midline and begin to fuse to form the neural tube. Closure of the neural tube begins in the cervical region and continues cranially and caudally. The cephalic (cranial neuropore) and the caudal (caudal neuropore) ends of the neural tube close last. Failure of closure of the cranial and caudal neuropores results in anencephaly and spina bifida. Alpha-fetoprotein levels are increased with the neural tube defects. During closure of the neural tube, neural crest cells are formed from neuroectoderm at the margins of the neural folds. The neural crest cells migrate throughout the embryo and form a number of cell types.

Central Nervous System

2

NEUROHISTOLOGY

Table IV-2-1. Cell Types of the Nervous System

Neuron	Glia (non-neuronal cells of the nervous system)
<p>Composed of:</p> <ul style="list-style-type: none"> • Dendrites: receive info and transmit to the cell body • Cell body: contains organelles • Axon: transmits electrical impulse down to the nerve terminals • Nerve terminals: contain synaptic vesicles and release neurotransmitter into the synapse 	<ul style="list-style-type: none"> • Oligodendrocytes: form myelin in the CNS (one cell myelinates many axons) • Astrocytes: control microenvironment of neurons and help maintain the blood/brain barrier with foot processes • Schwann cells: form myelin in the PNS (one cell myelinates one internode) • Ependymal cells: ciliated neurons that line the ventricles and central canal of the spinal cord • Microglia: are phagocytic and are part of the mononuclear phagocyte system

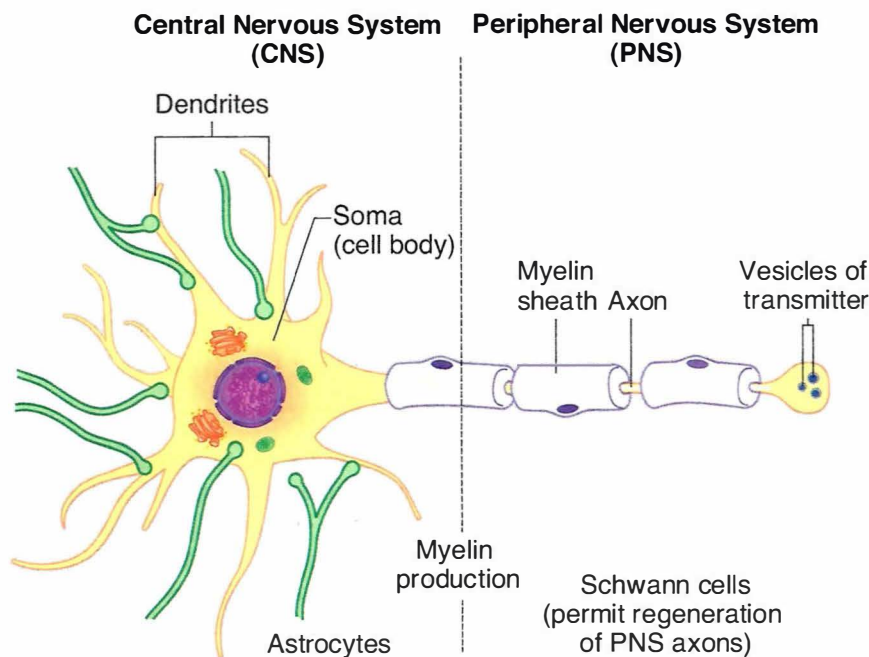

Figure IV-2-1. The Neuron

Clinical Correlate

Axons utilize anterograde and retrograde axonal transport to move subcellular elements toward or away from the axon terminal.

- **Anterograde** transport utilizes microtubules, is mediated by *kinesin*, and moves vesicles and protein to the axon terminal.
- **Retrograde** axonal transport also uses microtubules, is mediated by *dynein*, and transports lysosomes and recycled membrane. Exogenous substances such as herpesvirus, polio virus, rabies, and tetanus toxin affect neuron cell bodies as a result of retrograde axonal transport.

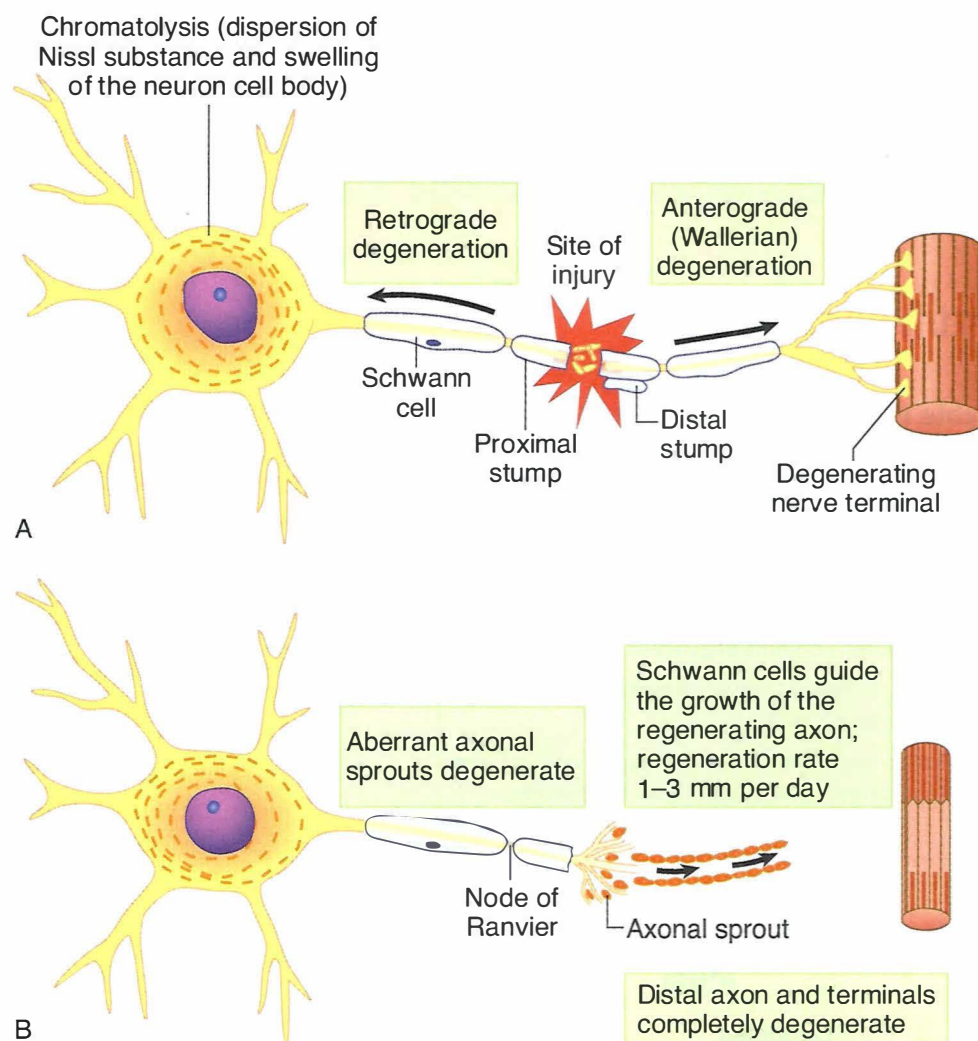

Figure IV-2-2. Neuron Undergoing Axotomy, Chromatolysis, and Regeneration in the PNS

Response of Axons to Destructive Lesions (Severing an Axon or Axotomy) or Irritative Lesions (Compression of an Axon)

Anterograde or Wallerian degeneration distal to the cut occurs when an axon is severed in either the CNS or PNS. The closer the destructive lesion is to the neuronal cell body, the more likely the neuron is to die. In the PNS, anterograde degeneration of axons is rapid and complete after several weeks. In the PNS, the endoneurial Schwann cell sheath that envelops a degenerating axon does not degenerate and provides a scaffold for regeneration and remyelination of the axon.

Neurons with severed axons in the PNS are capable of complete axonal regeneration. Successful sprouts from the cut axon grow into and through endoneurial sheaths and are guided by Schwann cells back to their targets. Regeneration proceeds at the rate of 1–2 mm/day, which corresponds to the rate of slow anterograde transport.

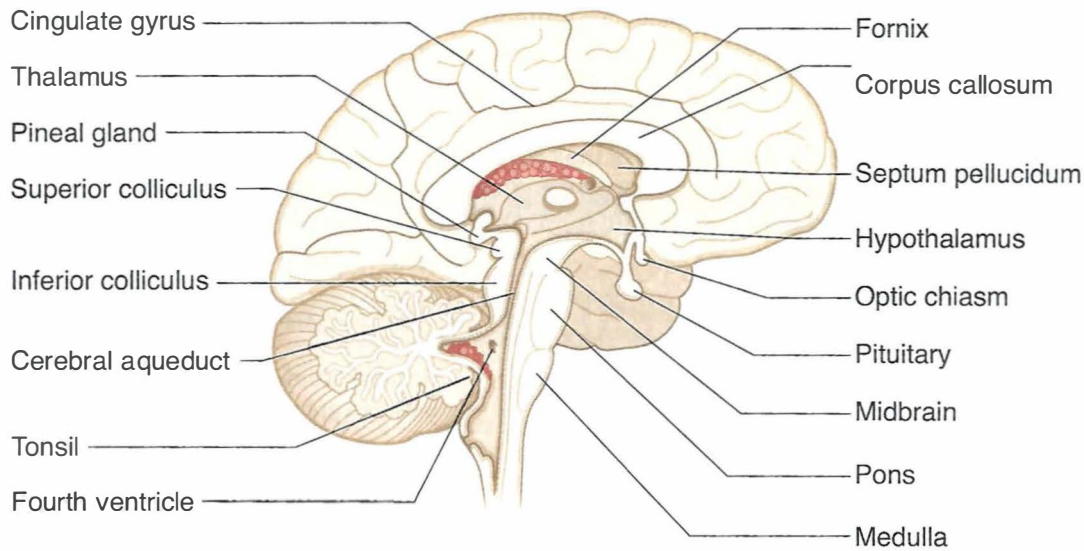

Figure IV-2-3. Brain: Mid-Sagittal Section

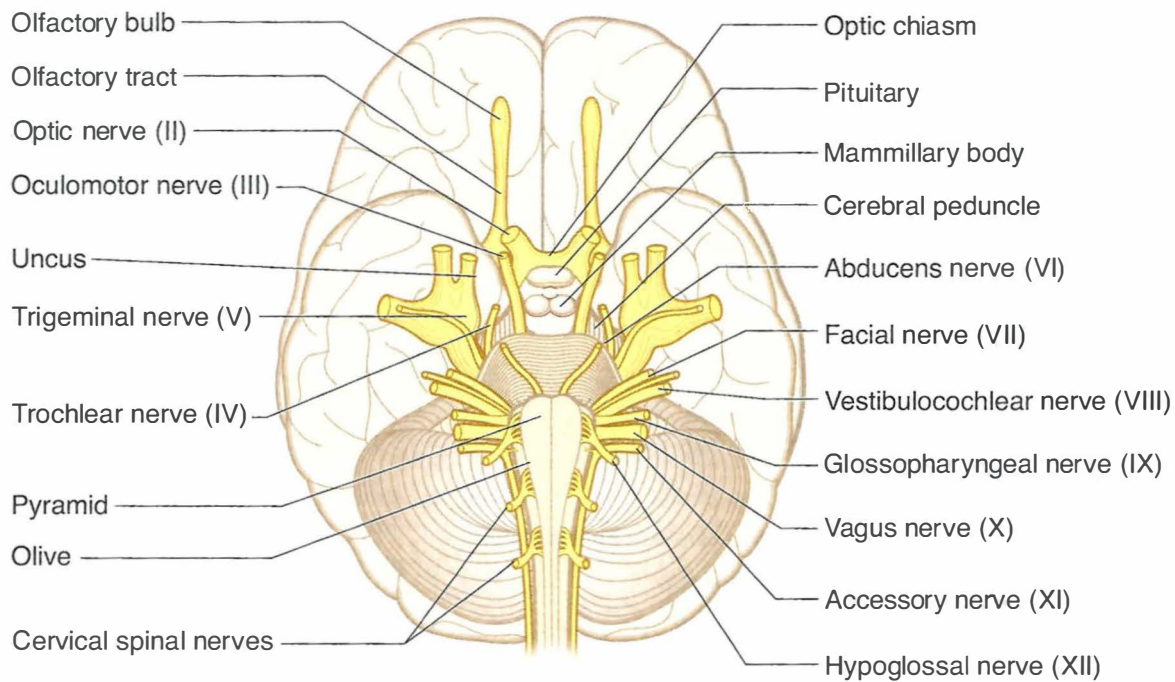

Figure IV-2-4. Brain: Inferior View

Half of brain and spinal cord tumors are metastatic. Some differences between primary and metastatic tumors are listed in Table IV-2-2:

Table IV-2-2. Tumors of the CNS and PNS

Primary	Metastatic
Poorly circumscribed	Well circumscribed
Usually single	Often multiple
Location varies by specific type	Usually located at the junction between gray and white matter

Abbreviations: CNS, central nervous system; PNS, peripheral nervous system

Table IV-2-3. Primary Tumors

Tumor	Features	Pathology
Glioblastoma multiforme (grade IV astrocytoma)	<ul style="list-style-type: none"> • Most common primary brain tumor • Highly malignant • Usually lethal in 8–12 months 	<ul style="list-style-type: none"> • Can cross the midline via the corpus callosum (“butterfly glioma”) • Areas of necrosis surrounded by rows of neoplastic cells (pseudopalisading necrosis)
Astrocytoma (pilocytic)	<ul style="list-style-type: none"> • Benign tumor of children and young adults • Usually in posterior fossa in children 	<ul style="list-style-type: none"> • Rosenthal fibers • Immunostaining with GFAP
Oligodendroglioma	<ul style="list-style-type: none"> • Slow growing • Long survival (average 5–10 years) 	<ul style="list-style-type: none"> • “Fried-egg” appearance—perinuclear halo
Ependymoma	<ul style="list-style-type: none"> • Ependymal origin • Can arise in IV ventricle and lead to hydrocephalus 	Rosettes and pseudorosettes
Medulloblastoma	<ul style="list-style-type: none"> • Highly malignant cerebellar tumor • A type of primitive neuroectodermal tumor (PNET) 	Blue, small, round cells with pseudorosettes
Meningioma	<ul style="list-style-type: none"> • Second most common primary brain tumor • Dural convexities; parasagittal region 	<ul style="list-style-type: none"> • Attaches to the dura, compresses underlying brain without invasion • Microscopic—psammoma bodies
Schwannoma	<ul style="list-style-type: none"> • Third most common primary brain tumor • Most frequent location: CN VIII at cerebellopontine angle • Hearing loss, tinnitus, CN V + VII signs • Good prognosis after surgical resection 	<ul style="list-style-type: none"> • Antoni A (hypercellular) and B (hypocellular) areas • Bilateral acoustic schwannomas—pathognomonic for neurofibromatosis type 2
Retinoblastoma	<ul style="list-style-type: none"> • Sporadic—unilateral • Familial—bilateral; associated with osteosarcoma 	Small, round, blue cells; may have rosettes
Craniopharyngioma	<ul style="list-style-type: none"> • Derived from oral epithelium (remnants of Rathke pouch) • Usually children and young adults • Often calcified • Symptoms due to encroachment on pituitary stalk or optic chiasm • Benign but may recur 	Histology resembles adamantinoma (most common tumor of tooth)

Abbreviation: GFAP, glial fibrillary acidic protein

Chapter Summary

- The neural tube forms 3 primary vesicles at its cranial end:
 - Forebrain (prosencephalon)
 - Midbrain
 - Hindbrain (rhombencephalon)
- These primary vesicles then develop into 5 secondary vesicles that form the adult derivatives of the CNS.
 - The telencephalon forms the cerebral hemispheres
 - The diencephalon forms 4 thalamic derivatives
 - The mesencephalon forms the midbrain
 - The metencephalon forms the pons and cerebellum
 - The myelencephalon forms the medulla
- The remainder of the neural tube forms the spinal cord. The lumen of the neural tube will develop into the ventricular system.
- The typical neuron is the multipolar neuron. It consists of a cell body (soma), multiple dendrites, and a single axon. Axons utilize anterograde and retrograde axonal transport to move subcellular elements to and from the soma. Skeletal motor neurons, preganglionic autonomic neurons, and glial cells develop from the neural tube. Glial cells include astrocytes, oligodendrocytes, microglia, and ependymal cells.

Ventricular System

3

The brain and spinal cord float within a protective bath of cerebrospinal fluid (CSF), which is produced continuously by the choroid plexus within the ventricles of the brain.

Each part of the CNS contains a component of the ventricular system. There are 4 interconnected ventricles in the brain: 2 lateral ventricles, a third ventricle, and a fourth ventricle. A lateral ventricle is located deep within each cerebral hemisphere. Each lateral ventricle communicates with the third ventricle via an interventricular foramen (foramen of Monro). The third ventricle is found in the midline within the diencephalon and communicates with the fourth ventricle via the cerebral aqueduct (of Sylvius), which passes through the midbrain. The fourth ventricle is located between the dorsal surfaces of the pons and upper medulla and the ventral surface of the cerebellum. The fourth ventricle is continuous with the central canal of the lower medulla and spinal cord (Figure IV-3-1).

In A Nutshell

Choroid plexus secretes CSF into all ventricles. Arachnoid granulations are sites of CSF resorption.

VENTRICULAR SYSTEM AND VENOUS DRAINAGE

The brain and spinal cord float within a protective bath of cerebrospinal fluid (CSF), which is produced by the lining of the ventricles, the choroid plexus. CSF circulation begins in the ventricles and then enters the subarachnoid space to surround the brain and spinal cord.

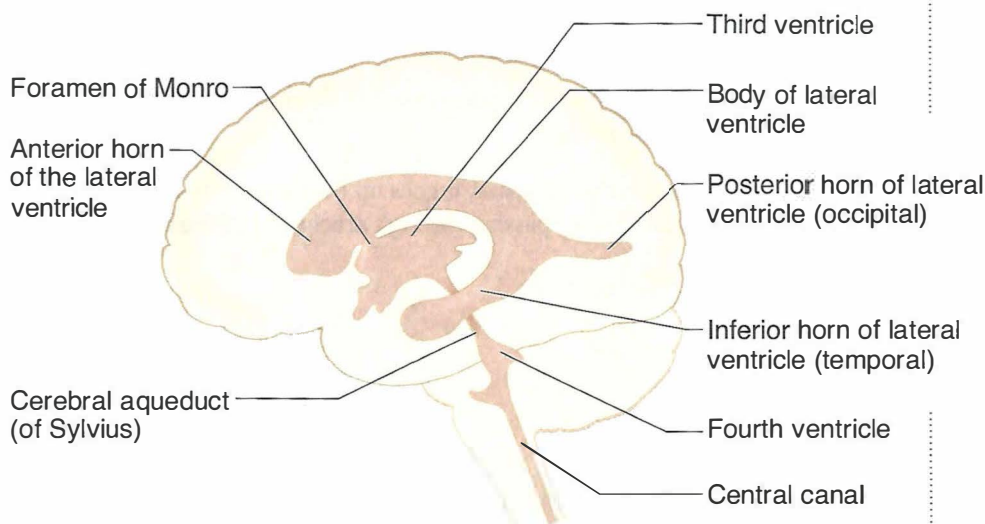

Figure IV-3-1. Ventricles and CSF Circulation

Note

A total of 400–500 cc of CSF is produced per day; ventricles and subarachnoid space contain 90–150 cc, so all of CSF is turned over 2–3 times per day.

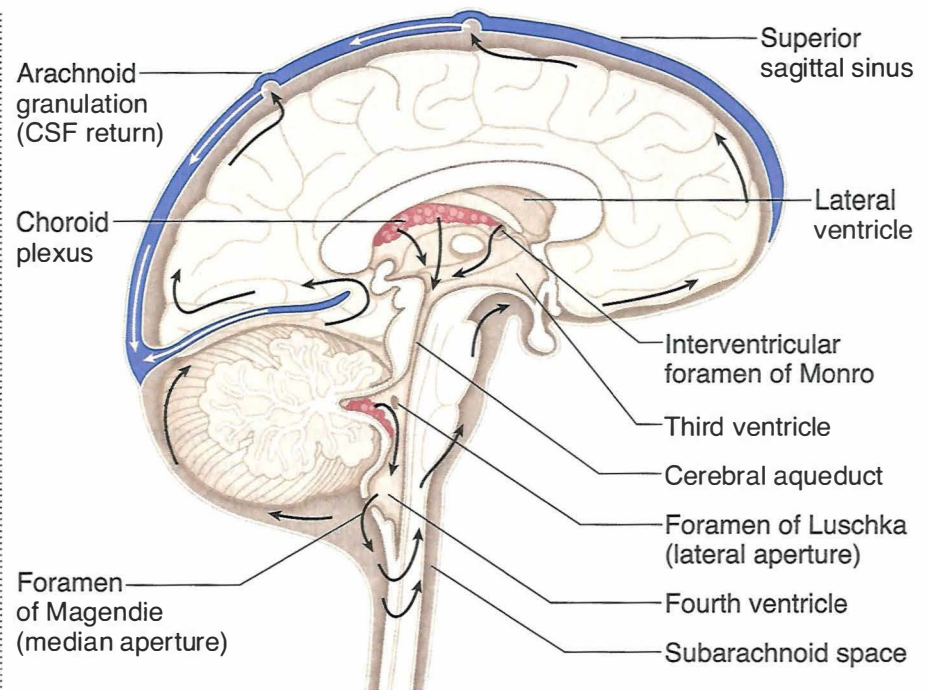

Figure IV-3-2. Sagittal Section of the Brain

interventricular foramen of Monro cerebral aqueduct

Lateral ventricles → third ventricle → fourth ventricle → subarachnoid space
(via foramina of Luschka and foramen of Magendie)

CSF Production and Barriers

Choroid plexus—contains **choroid epithelial cells** and is in the lateral, third, and fourth ventricles. **Secretes CSF**. Tight junctions form **blood-CSF barrier**.

Blood-brain barrier—formed by capillary endothelium with tight junctions; astrocyte foot processes contribute.

Once CSF is in the subarachnoid space, it goes up over convexity of the brain and enters the venous circulation by passing through **arachnoid granulations** into **dural venous sinuses**.

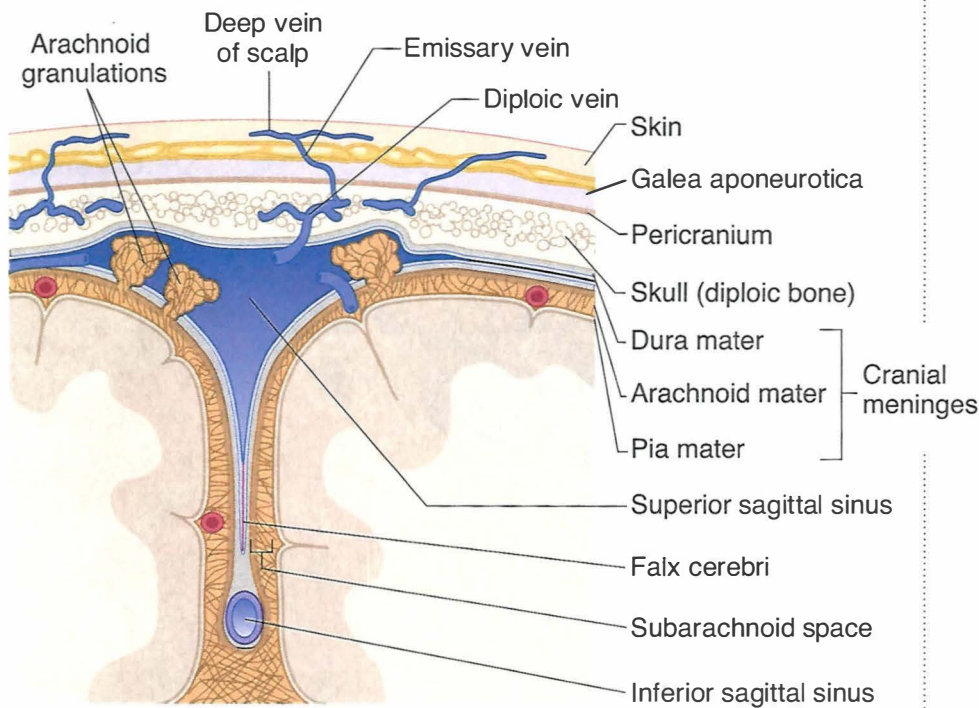

Figure IV-3-3. Coronal Section of the Dural Sinuses

Sinuses

Superior sagittal sinus (in superior margin of falx cerebri)—drains into 2 **transverse sinuses**. Each of these drains blood from the **confluence of sinuses** into **sigmoid sinuses**. Each sigmoid sinus exits the skull (via **jugular foramen**) as the **internal jugular veins**.

Inferior sagittal sinus (in inferior margin of falx cerebri)— terminates by joining with the great cerebral vein of Galen to form the **straight sinus** at the falx cerebri and tentorium cerebelli junction. This drains into the confluence of sinuses.

Cavernous sinus—a plexus of veins on either side of the **sella turcica**. Surrounds internal carotid artery and cranial nerves III, IV, V, and VI. It drains into the transverse sinus (via the **superior petrosal sinus**) and the internal jugular vein (via the **inferior petrosal sinus**).

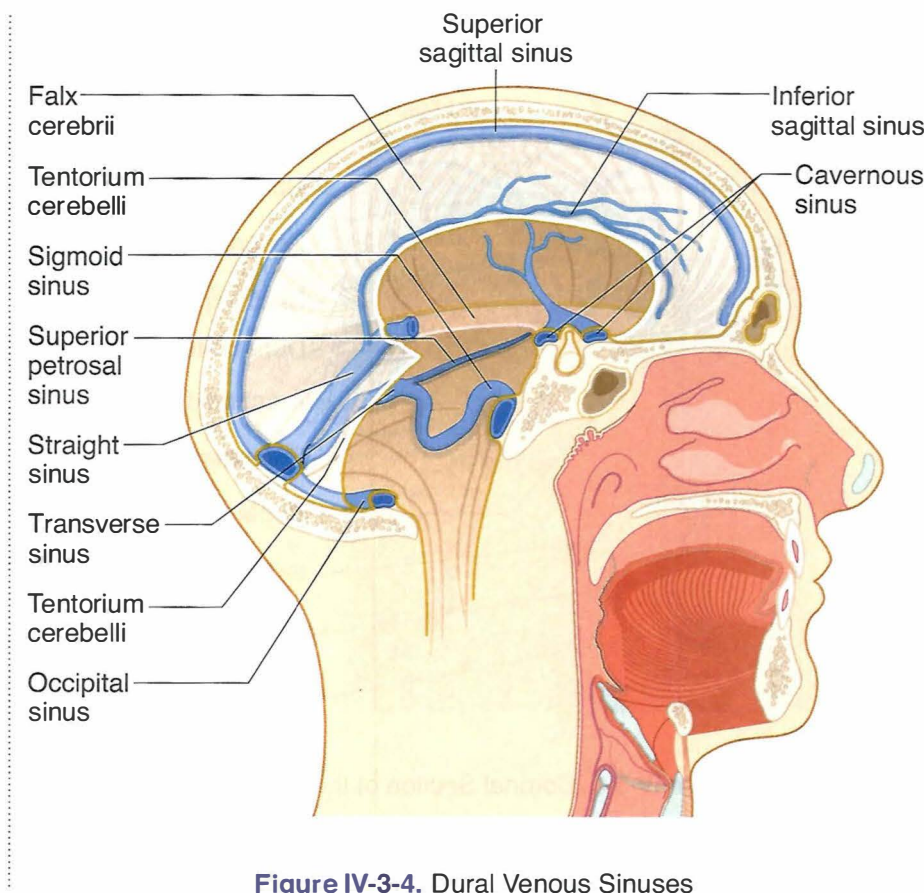

Figure IV-3-4. Dural Venous Sinuses

Hydrocephalus

Excess volume or pressure of CSF, leading to dilated ventricles

Table IV-3-1

Type of Hydrocephalus	Description
Noncommunicating	Obstruction of flow within ventricles; most commonly occurs at narrow points, e.g., foramen of Monro, cerebral aqueduct openings of fourth ventricle
Communicating	Impaired CSF reabsorption in arachnoid granulations or obstruction of flow in subarachnoid space
Normal pressure (chronic)	CSF is not absorbed by arachnoid villi (a form of communicating hydrocephalus). CSF pressure is usually normal. Ventricles chronically dilated. Produces triad of dementia, apraxic (magnetic) gait, and urinary incontinence. Peritoneal shunt.
Ex vacuo	Descriptive term referring to excess CSF in regions where brain tissue is lost due to atrophy, stroke, surgery, trauma, etc. Results in dilated ventricles but normal CSF pressure.

CSF DISTRIBUTION, SECRETION, AND CIRCULATION

CSF fills the subarachnoid space and the ventricles of the brain. The average adult has 90 to 150 mL of total CSF, although 400 to 500 mL is produced daily. Only 25 mL of CSF is found in the ventricles themselves.

Approximately 70% of the CSF is secreted by the choroid plexus, which consists of glomerular tufts of capillaries covered by ependymal cells that project into the ventricles (the remaining 30% represents metabolic water production). The choroid plexus is located in parts of each lateral ventricle, the third ventricle, and the fourth ventricle.

CSF from the lateral ventricles passes through the interventricular foramina of Monro into the third ventricle. From there, CSF flows through the aqueduct of Sylvius into the fourth ventricle. The only sites where CSF can leave the ventricles and enter the subarachnoid space outside the CNS are through 3 openings in the fourth ventricle, 2 lateral foramina of Luschka and the median foramen of Magendie.

Within the subarachnoid space, CSF also flows up over the convexity of the brain and around the spinal cord. Almost all CSF returns to the venous system by draining through arachnoid granulations into the superior sagittal dural venous sinus.

Normal CSF is a **clear** fluid, isotonic with serum (290–295 mOsm/L).

The pH of CSF is 7.33 (arterial blood pH, 7.40; venous blood pH, 7.36).

Sodium ion (Na^+) concentration is equal in serum and CSF (≈ 138 mEq/L).

CSF has a higher concentration of chloride (Cl^-) and magnesium (Mg^{2+}) ions than does serum.

CSF has a lower concentration of potassium (K^+), calcium (Ca^{2+}), and bicarbonate (HCO_3^-) ions, as well as glucose, than does serum.

The Blood–Brain Barrier and the Blood–CSF Barrier

The chemical integrity of the brain is protected in a different way by 2 separate systems.

Blood–brain barrier

The blood–brain barrier is formed by capillary endothelium connected by tight junctions. Astrocytes participate in the maintenance of the blood–brain barrier. They have numerous long processes with expanded vascular end-feet, or pedicels, which attach to the walls of capillaries.

Water diffuses across the blood–brain barrier readily, but glucose, the primary energy source of the brain, requires carrier-mediated transport. Active transport systems are capable of pumping weak organic acids, halides, and extracellular K^+ out of the brain against their respective concentration gradients.

Blood–CSF barrier

Tight junctions located along the epithelial cells of the choroid plexus form the blood–CSF barrier. Transport mechanisms are similar to those described for the blood–brain barrier, although the ability of a substance to enter the CSF does not guarantee it will gain access to the brain.

Clinical Correlate

The concentration of protein (including all immunoglobulins) is much lower in the CSF as compared with serum.

Normal CSF contains 0 to 4 lymphocytes or mononuclear cells per cubic millimeter. Although the presence of a few monocytes or lymphocytes is normal, the presence of polymorphonuclear leukocytes is always abnormal, as in bacterial meningitis.

Red blood cells (RBCs) are not normally found in the CSF but may be present after traumatic spinal tap or subarachnoid hemorrhage.

Increased protein levels may indicate a CNS tumor.

Tumor cells may be present in the CSF in cases with meningeal involvement.

Chapter Summary

- The ventricular system is continuous throughout each part of the central nervous system (CNS) and contains cerebrospinal fluid (CSF), which provides a protective bath for the brain and spinal cord. The system consists of 2 lateral ventricles in the cerebral hemispheres, a third ventricle in the midbrain, and a fourth ventricle in the pons and medulla. CSF is produced in the choroid plexuses of the lateral, third, and fourth ventricles. CSF leaves the fourth ventricle through the foramen of Magendie and the foramina of Luschka to enter the subarachnoid space. From the subarachnoid space, CSF returns to the venous system by passing through arachnoid granulations into the superior sagittal dural venous sinus.
- Hydrocephalus results from excess volume and pressure of CSF, producing ventricular dilatation. Noncommunicating hydrocephalus is caused by obstruction to CSF flow inside the ventricular system, and communicating hydrocephalus is caused by oversecretion or reduced absorption of CSF.

GENERAL FEATURES

The spinal cord is housed in the vertebral canal. It is continuous with the medulla below the pyramidal decussation and terminates as the conus medullaris at the second lumbar vertebra of the adult. The roots of 31 pairs of spinal nerves arise segmentally from the spinal cord.

There are **8 cervical pairs** of spinal nerves (C1 through C8). The cervical enlargement (C5 through T1) gives rise to the rootlets that form the brachial plexus, which innervates the upper limbs.

There are **12 thoracic pairs** of spinal nerves (T1 through T12). Spinal nerves emanating from thoracic levels innervate most of the trunk.

There are **5 lumbar pairs** of spinal nerves (L1 through L5). The lumbar enlargement (L1 through S2) gives rise to rootlets that form the lumbar and sacral plexuses, which innervate the lower limbs.

There are **5 sacral pairs** of spinal nerves (S1 through S5). Spinal nerves at the sacral level innervate part of the lower limbs and the pelvis.

There is **one coccygeal pair** of spinal nerves. The cauda equina consists of the dorsal and ventral roots of the lumbar, sacral, and coccygeal spinal nerves.

Inside the spinal cord, gray matter is centrally located and shaped like a butterfly. It contains neuronal cell bodies, their dendrites, and the proximal parts of axons. White matter surrounds the gray matter on all sides. White matter contains bundles of functionally similar axons called tracts or fasciculi, which ascend or descend in the spinal cord (Figures IV-4-1 and IV-4-2).

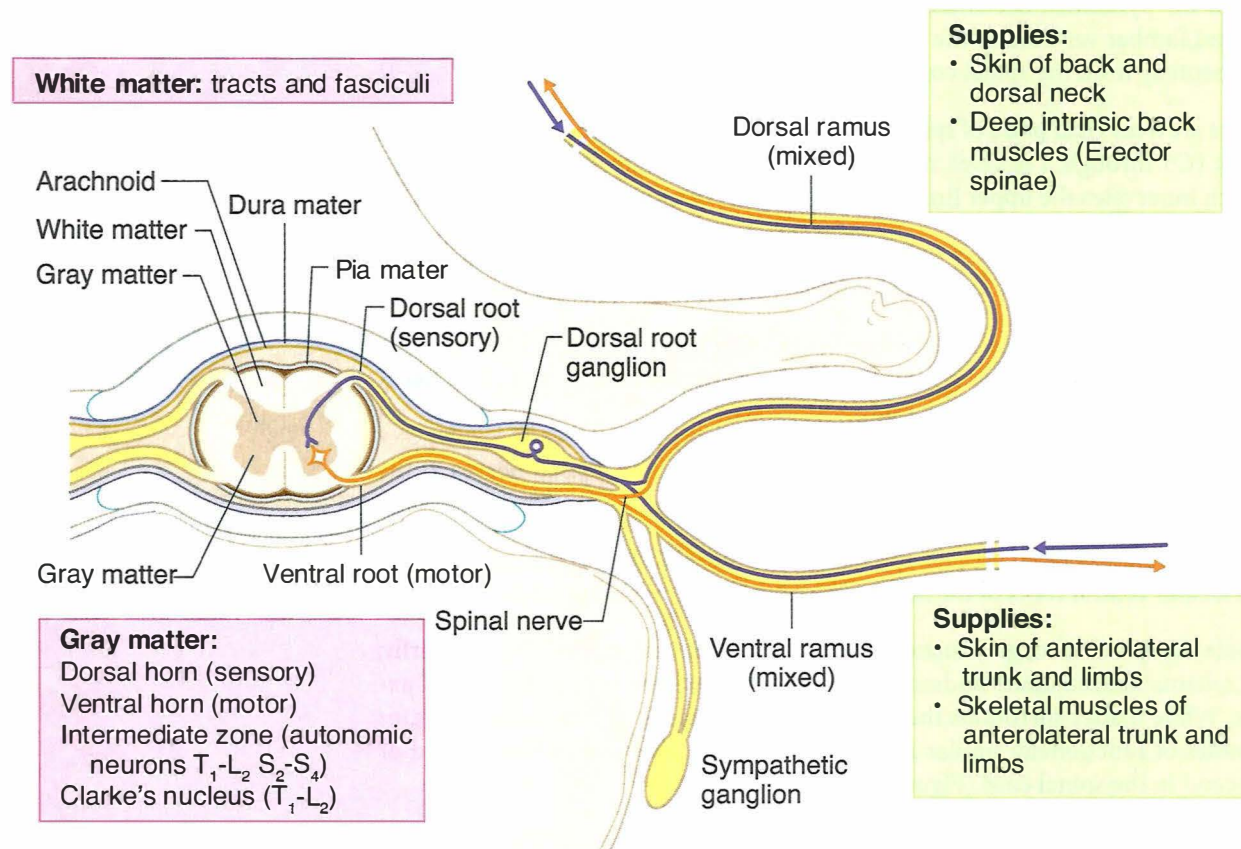

Figure IV-4-1. Cross Section of Spinal Cord and Parts of Spinal Nerve

Table IV-4-1. General Spinal Cord Features

Conus medullaris	Caudal end of the spinal cord (S3–S5). In adult, ends at the L2 vertebra
Cauda equina	Nerve roots of the lumbar, sacral, and coccygeal spinal nerves
Filum terminale	Slender pial extension that tethers the spinal cord to the bottom of the vertebral column
Dorsal root ganglia	Cell bodies of primary sensory neurons
Dorsal and ventral roots	Each segment has a pair
Dorsal horn	Sensory neurons
Ventral horn	Motor neurons
Spinal nerve	Formed from dorsal and ventral roots (mixed nerve)
Cervical enlargement	(C5–T1) → brachial plexus → upper limbs
Lumbar enlargement	(L2–S3) → lumbar and sacral plexuses → lower limbs

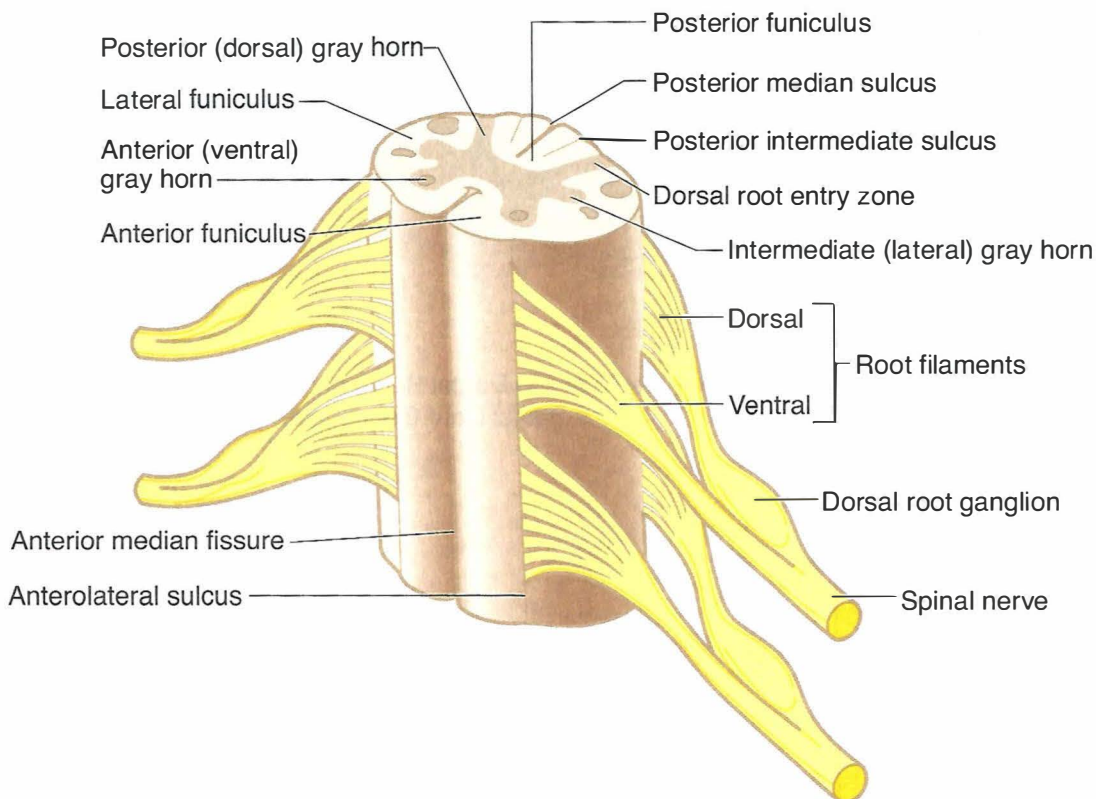

**Figure IV-4-2. General Spinal Cord Features**

Dorsal Horn

The dorsal horn is dominated by neurons that respond to sensory stimulation. All incoming sensory fibers in spinal nerves enter the dorsolateral part of the cord adjacent to the dorsal root in a dorsal root. Neurons in the dorsal horn project to higher levels of the CNS to carry sensations to the brain stem, cerebral cortex, or cerebellum. Other dorsal horn neurons participate in reflexes.



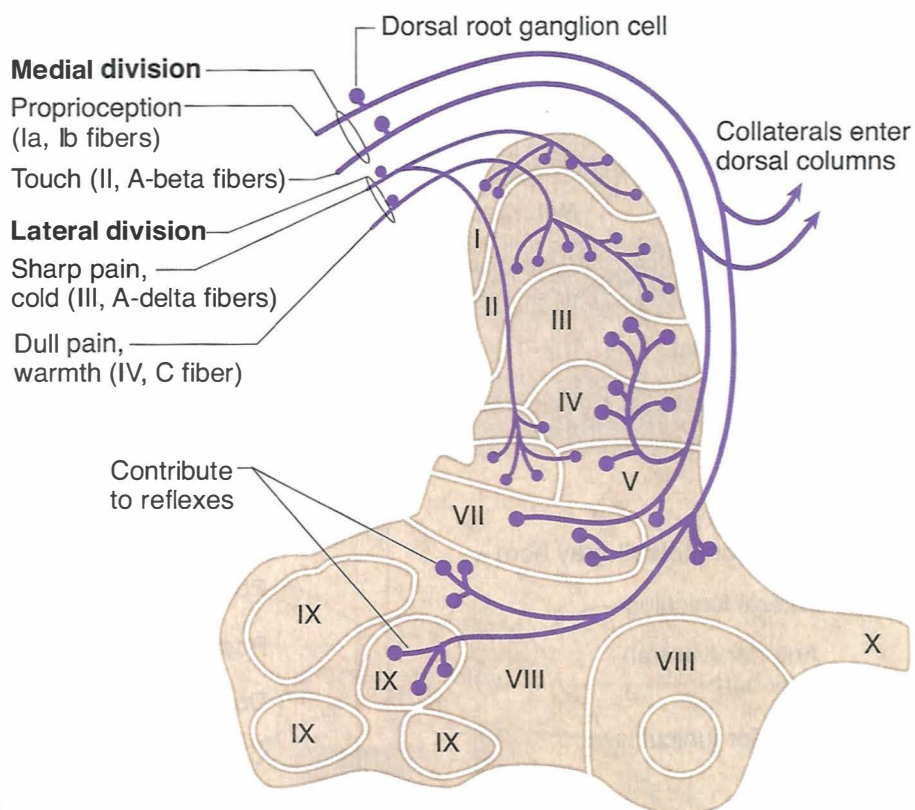

Note

Dorsal horn:
Rexed laminae I–VI

Ventral horn:
Rexed laminae VIII–IX

Intermediate zone: lamina VII

Figure IV-4-3. Fiber Types in Dorsal Roots and Sites of Termination in the Spinal Cord Gray Matter

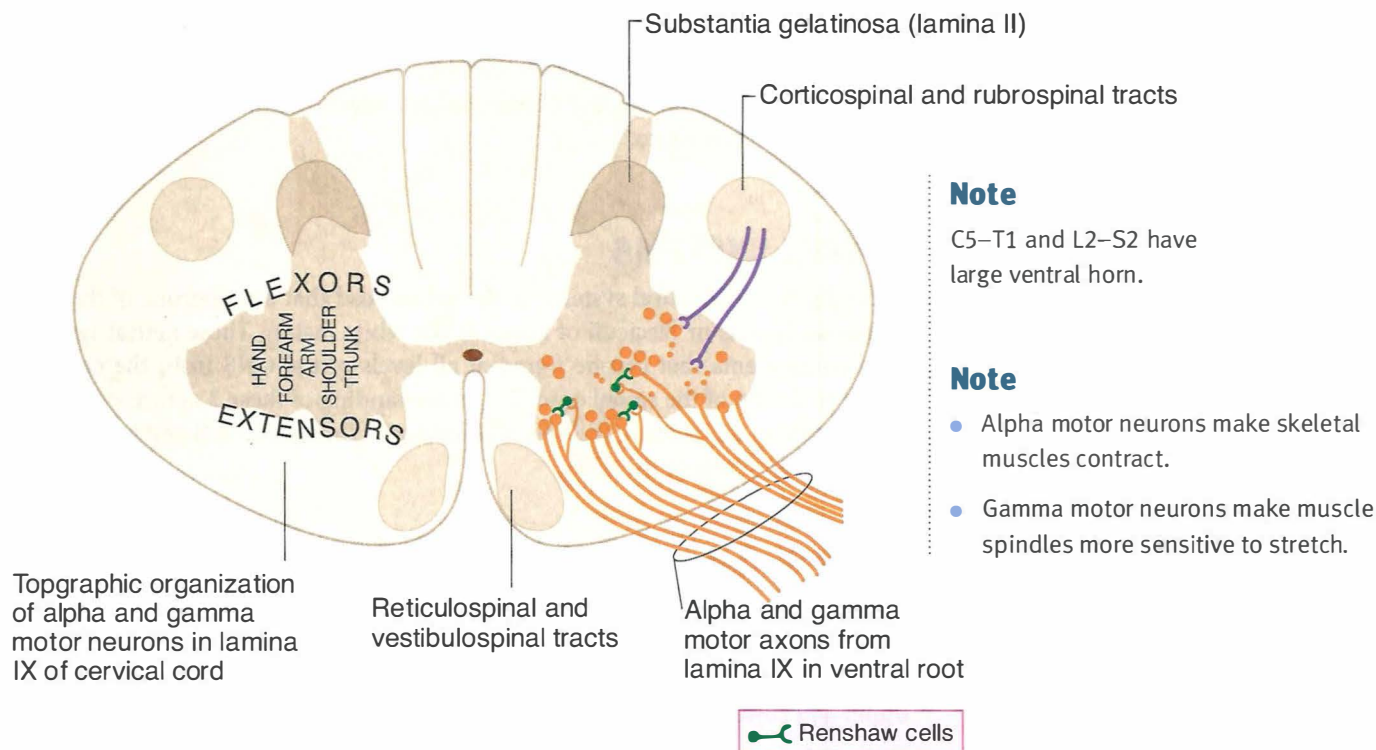

Figure IV-4-4. Topographic Organization of Alpha and Gamma Motor Neurons (LMNs) in Lamina IX

Ventral Horn

The ventral horn contains **alpha and gamma motoneurons**. The alpha motoneurons innervate skeletal muscle (extrafusal fibers) by way of a specialized synapse at a neuromuscular junction, and the gamma motoneurons innervate the contractile intrafusal muscle fibers of the muscle spindle. Within the ventral horn, alpha and gamma motoneurons that innervate flexors are dorsal to those that innervate extensors. Alpha and gamma motoneurons that innervate the proximal musculature are medial to those that innervate the distal musculature. Axons of alpha and gamma motoneurons and axons of preganglionic autonomic neurons leave the cord by way of a ventral root.

In A Nutshell

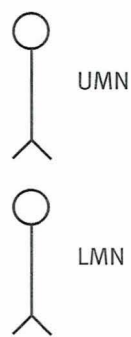

Motor end plate of skeletal muscles

UMN, upper motoneuron; LMN, lower motoneuron

Intermediate Zone

The intermediate zone of the spinal cord from T1 to L2 contains preganglionic sympathetic neuron cell bodies and Clarke nucleus, which sends unconscious proprioception to the cerebellum.

NEURAL SYSTEMS

There are 3 major neural systems in the spinal cord that use neurons in the gray matter and tracts or fasciculi of axons in the white matter. These neural systems have components that can be found at all levels of the CNS from the cerebral cortex to the tip of the spinal cord. An understanding of these 3 neural systems is essential to understanding the effects of lesions in the spinal cord and brain stem, and at higher levels of the CNS.

Motor System***Voluntary innervation of skeletal muscle*****Upper and Lower Motoneurons**

Two motoneurons, an upper motoneuron and a lower motoneuron, together form the basic neural circuit involved in the voluntary contraction of skeletal muscle everywhere in the body. **The lower motoneurons are found in the ventral horn of the spinal cord and in cranial nerve nuclei in the brain stem.** Axons of lower motoneurons of spinal nerves exit in a ventral root, then join the spinal nerve to course in one of its branches to reach and synapse directly at a neuromuscular junction in skeletal muscle. Axons of lower motoneurons in the brain stem exit in a cranial nerve.

To initiate a voluntary contraction of skeletal muscle, a lower motoneuron must be innervated by an upper motoneuron (Figure IV-4-3). The **cell bodies of upper motoneurons are found in the brain stem and cerebral cortex**, and their axons descend into the spinal cord in a tract to reach and synapse on lower motoneurons, or on interneurons, which then synapse on lower motoneurons. At a minimum, therefore, to initiate a voluntary contraction of skeletal muscle, 2 motoneurons, an upper and a lower, must be involved. The upper motoneuron innervates the lower motoneuron, and the lower motoneuron innervates the skeletal muscle.

The cell bodies of upper motoneurons are found in the red nucleus, reticular formation, and lateral vestibular nuclei of the brain stem, but the **most important location of upper motoneurons is in the cerebral cortex**. Axons of these cortical neurons course in the *corticospinal tract*.

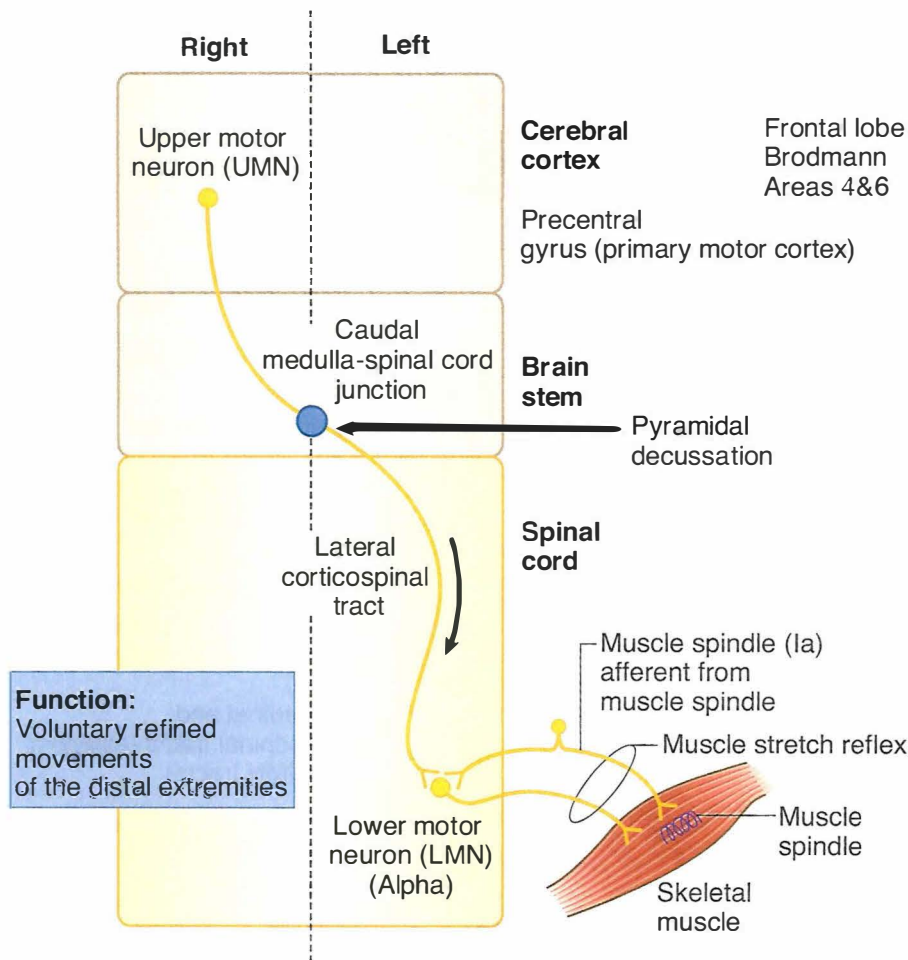

Figure IV-4-5. Voluntary Contraction of Skeletal Muscle: UMN and LMNs

Corticospinal Tract

The primary motor cortex, located in the precentral gyrus of the frontal lobe, and the premotor area, located immediately anterior to the primary motor cortex, give rise to about 60% of the fibers of the corticospinal tract (Figure IV-4-4). Primary and secondary somatosensory cortical areas located in the parietal lobe give rise to about 40% of the fibers of the corticospinal tract.

Fibers in the corticospinal tract leave the cerebral cortex in the internal capsule, which carries all axons in and out of the cortex. Corticospinal fibers then descend through the length of the brain stem in the ventral portion of the midbrain, pons, and medulla.

In the lower medulla, 80 to 90% of corticospinal fibers cross at the decussation of the pyramids and continue in the contralateral spinal cord as the lateral corticospinal tract. The lateral corticospinal tract descends the full length of the cord in the lateral part of the white matter. As it descends, axons leave the tract and enter the gray matter of the ventral horn to synapse on lower motoneurons.

Note

UMNs have net inhibitory effect on muscle stretch reflexes.

Note

Voluntary contraction:
UMN → LMN

Reflex contraction:
muscle sensory
neuron → LMN

Clinical Correlate

Lesions of the Corticospinal Tract

The crossing or decussation of axons of the corticospinal tract at the medulla/spinal cord junction has significant clinical implications. If lesions of the corticospinal tract occur above the pyramidal decussation, a weakness is seen in muscles on the contralateral side of the body; lesions below this level produce an ipsilateral muscle weakness. In contrast to upper motoneurons, the cell bodies of lower motoneurons are ipsilateral to the skeletal muscles that their axons innervate. A lesion to any part of a lower motoneuron will result in an ipsilateral muscle weakness at the level of the lesion.

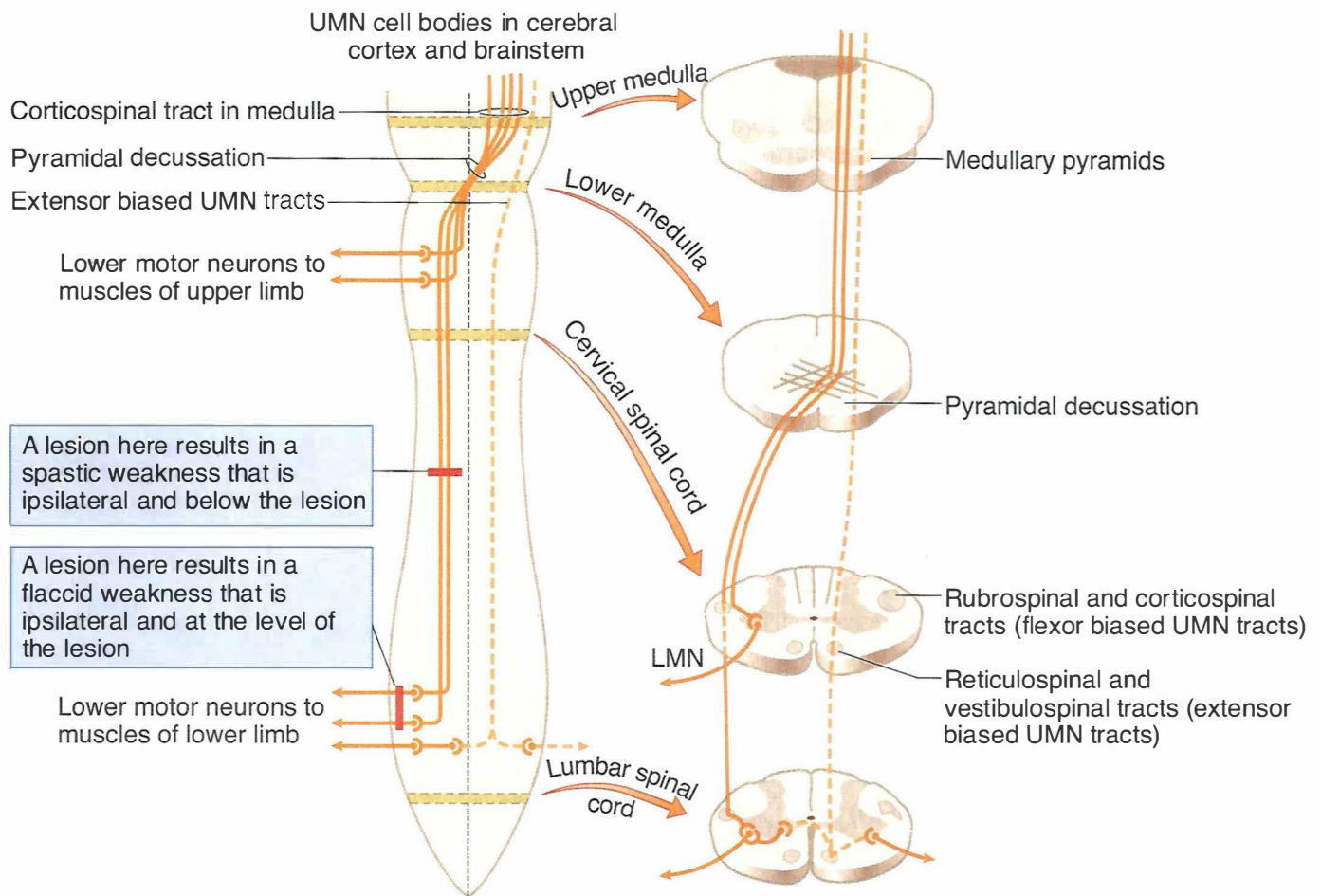

Figure IV-4-6. Course of Axons of Upper Motor Neurons in the Medulla and Spinal Cord with Representative Cross-Sections

Reflex innervation of skeletal muscle

A reflex is initiated by a stimulus of a sensory neuron, which in turn innervates a motoneuron and produces a motor response. In reflexes involving skeletal muscles, the sensory stimulus arises from receptors in the muscle, and the motor response is a contraction or relaxation of one or more skeletal muscles. In the spinal cord, lower motoneurons form the specific motor component of skeletal muscle reflexes.

Upper motoneurons provide descending control over the reflexes.

Both alpha and gamma motoneurons are lower motoneurons that participate in reflexes.

- Alpha motoneurons are large cells in the ventral horn that innervate extrafusal muscle fibers. A single alpha motoneuron innervates a group of muscle fibers, which constitutes a motor unit, the basic unit for voluntary, postural, and reflex activity.
- Gamma motoneurons supply intrafusal muscle fibers, which are modified skeletal muscle fibers. The intrafusal muscle fibers form the muscle spindle, which acts as a sensory receptor in skeletal muscle stretch reflexes.

Both ends of the muscle spindle are connected in parallel with the extrafusal fibers, so these receptors monitor the length and rate of change in length of extrafusal fibers. Muscles involved with fine movements contain a greater density of spindles than those used in coarse movements.

Commonly tested muscle stretch reflexes

The **deep tendon (stretch, myotatic) reflex** is monosynaptic and ipsilateral. The **afferent limb** consists of a **muscle spindle**, **Ia sensory neuron**, and **efferent limb (lower motor neuron)**. These reflexes are useful in the clinical exam.

Reflex	Cord Segment Involved	Muscle Tested
Knee (patellar)	L2–L4 (femoral n.)	Quadriceps
Ankle	S1 (tibial n.)	Gastrocnemius
Elbow	C5–C6 (musculocutaneous n.)	Biceps
Elbow	C7–C8 (radial n.)	Triceps
Forearm	C5–C6 (radial n.)	Brachioradialis

Muscle stretch (myotatic) reflex

The muscle stretch (myotatic) reflex is the stereotyped contraction of a muscle in response to stretch of that muscle. **The stretch reflex is a basic reflex that occurs in all muscles and is the primary mechanism for regulating muscle tone.** Muscle tone is the tension present in all resting muscle. Tension is controlled by the stretch reflexes.

The best example of a muscle stretch or deep tendon reflex is the knee-jerk reflex. Tapping the patellar ligament stretches the quadriceps muscle and its muscle spindles. Stretch of the spindles activates sensory endings (Ia afferents), and afferent impulses are transmitted to the cord. Some impulses from stretch receptors carried by Ia fibers monosynaptically stimulate the alpha motoneurons that supply the quadriceps. This causes contraction of the muscle and a sudden extension of the leg at the knee. Afferent impulses simultaneously inhibit antagonist muscles through interneurons (in this case, hamstrings).

Inverse muscle stretch reflex

The inverse muscle stretch reflex monitors muscle tension. This reflex uses Golgi tendon organs (GTOs). These are encapsulated groups of nerve endings that terminate between collagenous tendon fibers at the junction of muscle and tendon. GTOs are oriented in series with the extrafusal fibers and respond to increases in force or tension generated in that muscle. Increases in force in a muscle increase the firing rate of Ib afferent neurons that innervate the GTOs, which, in turn, polysynaptically facilitate antagonists and inhibit agonist muscles.

Muscle tone and reflex activity can be influenced by **gamma motoneurons** and by upper motoneurons. Gamma motoneurons directly innervate the muscle spindles and regulate their sensitivity to stretch. Upper motoneurons innervate gamma motoneurons and also influence the sensitivity of muscle spindles to stretch. Stimulation of gamma motoneurons causes intrafusal muscle fibers located at the pole of each muscle spindle to contract, which activates alpha motoneurons, causing an increase in muscle tone.

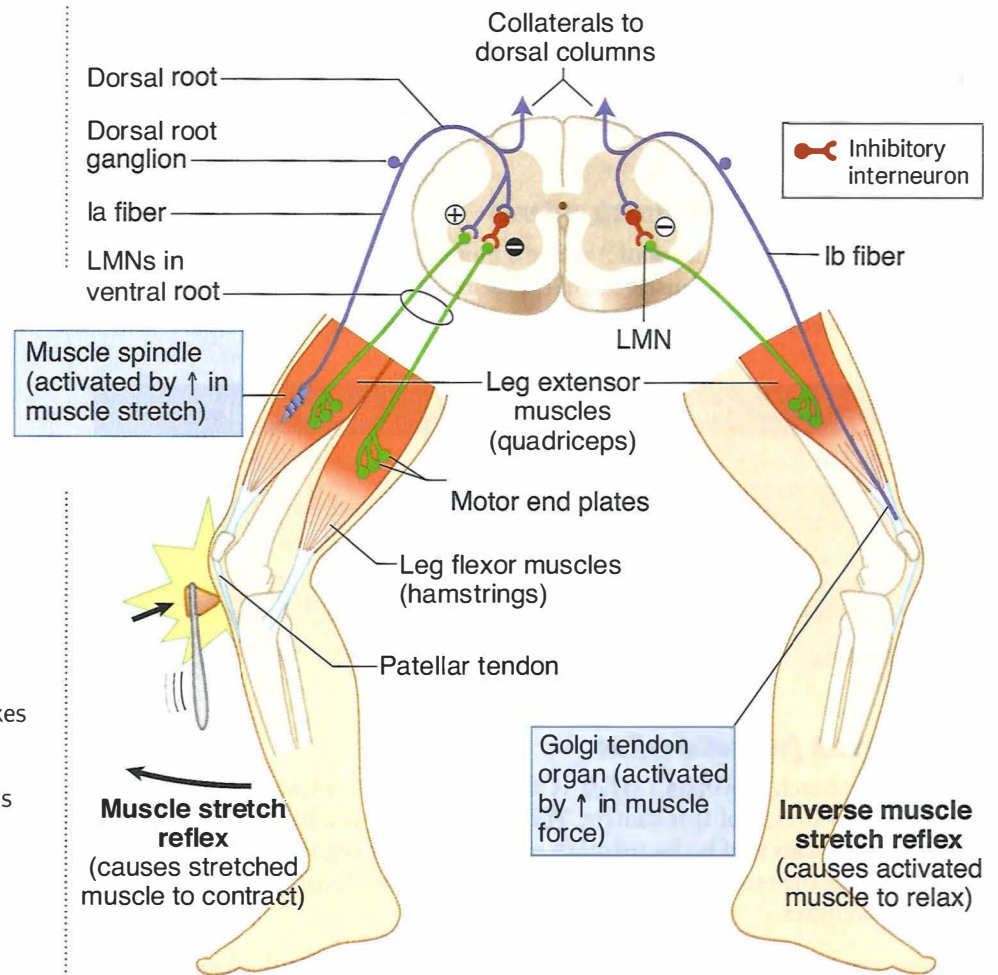

Figure IV-4-7. Muscle Stretch and Golgi Tendon Reflex Components

Flexor withdrawal reflex

The flexion withdrawal reflex is a protective reflex in which a stimulus (usually painful) causes withdrawal of the stimulated limb. This reflex may be accompanied by a crossed extension reflex in which the contralateral limb is extended to help support the body.

Clinical Correlate

Upper Motoneuron Versus Lower Motoneuron Muscle Lesions

A fundamental requirement of interpreting the cause of motor weakness in neuroscience cases is the ability to distinguish between a lesion of an upper versus a lower motoneuron. Because a lesion to either an upper or a lower motoneuron produces a weakness in the ability to voluntarily contract skeletal muscles, the key to distinguishing an upper from a lower motoneuron lesion will be the condition of reflexes of the affected muscles (Figure IV-4-5).

A lesion of any part of a lower motoneuron will result in hypoactive muscle stretch reflexes and a reduction in muscle tone (hypotonicity) because lower motoneurons form the motor component of the reflex. Therefore, lower motoneuron lesions result in a paresis combined with suppressed or absent muscle stretch reflexes. An early sign of a lower motoneuron lesion is muscle fasciculations, which are twitches or contractions of groups of muscle fibers, that may produce a twitch visible on the skin. Later, lower motoneuron lesions produce fibrillations, which are invisible 1- to 5-ms potentials, detected with electromyography. Muscles denervated by a lower motoneuron lesion undergo pronounced wasting or atrophy. The constellation of lower motoneuron lesion signs combining paresis with suppressed or absent reflexes, fasciculations, and atrophy is known as a **flaccid paralysis**. With few exceptions, lower motoneuron lesions produce a flaccid paralysis ipsilateral and at the level of the lesion.

Neurologically, upper motoneurons including the corticospinal tract have a net overall inhibitory effect on muscle stretch reflexes. As a result, upper motoneuron lesions combine paresis of skeletal muscles with muscle stretch or deep tendon reflexes that are hyperactive or hypertonic. The hypertonia may be seen as decorticate rigidity (i.e., postural flexion of the arm and extension of the leg) or decerebrate rigidity (i.e., postural extension of the arm and leg) depending on the location of the lesion. Lesions above the midbrain produce decorticate rigidity; lesions below the midbrain produce decerebrate rigidity. Upper motoneuron lesions result in atrophy of weakened muscles only as a result of disuse, because these muscles can still be contracted by stimulating muscle stretch reflexes.

Upper motoneuron lesions are also accompanied by reversal of cutaneous reflexes, which normally yield a flexor motor response. The best known of the altered flexor reflexes is the **Babinski sign**. The test for the Babinski reflex is performed by stroking the lateral surface of the sole of the foot with a slightly painful stimulus. Normally, there is plantar flexion of the big toe. With a lesion of the corticospinal tract, the Babinski reflex is present, which is characterized by extension of the great toe and fanning of the other toes. Two other flexor reflexes, the abdominal and cremasteric, are also lost in upper motoneuron lesions. The constellation of upper motoneuron lesion signs combining paresis with increases or hyperactive reflexes, disuse atrophy of skeletal muscles, and altered cutaneous reflexes is known as a spastic paresis.

In contrast to lower motoneuron lesions, lesions of upper motoneurons result in a **spastic paresis** that is ipsilateral or contralateral and below the site of the lesion. Upper motoneuron lesions anywhere in the spinal cord will result in an ipsilateral spastic paresis below the level of the lesion. Upper motoneuron lesions between the cerebral cortex and the medulla above the decussation of the pyramids will result in a contralateral spastic paresis below the level of the lesion.

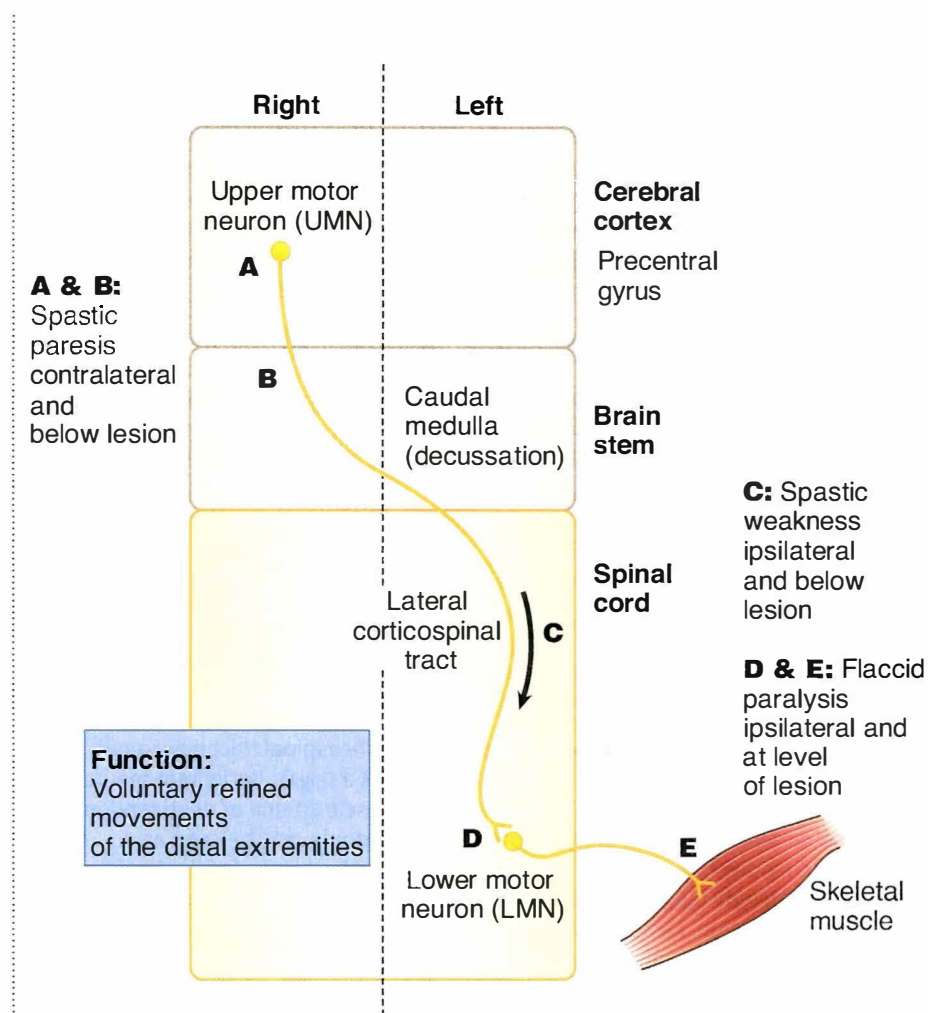

Figure IV-4-8. Upper Versus Lower Motor Neuron Lesions

Table IV-4-2. Upper Versus Lower Motoneuron Lesions

Upper Motor Neuron Lesion*	Lower Motor Neuron Lesion†
Spastic paresis	Flaccid paralysis
Hyperreflexia	Areflexia
Babinski sign present	No Babinski
Increased muscle tone	Fasciculations
Clasp knife reflex	Decreased muscle tone or atonia
Disuse atrophy of muscles	Atrophy of muscle(s)
Decreased speed of voluntary movements	Loss of voluntary movements
Large area of the body involved	Small area of the body affected

*Deficits contralateral or ipsilateral and below the lesion

†Deficits ipsilateral and at the level of lesion

Sensory Systems

Two sensory systems, the dorsal column–medial lemniscal system and the anterolateral (spinothalamic) system, use 3 neurons to convey sensory information from peripheral sensory receptors to conscious levels of cerebral cortex. In both systems, the first sensory neuron that innervates a sensory receptor has a cell body in the dorsal root ganglion and carries the information into the spinal cord in the dorsal root of a spinal nerve. The first neuron synapses with a second neuron in the brain stem or the spinal cord, and the axon of the second neuron crosses the midline and is carried in a tract in the CNS. The axon of the second neuron then synapses on a third neuron that is in the thalamus. The axon of the third neuron projects to primary somatosensory cortex (Figure IV-4-9).

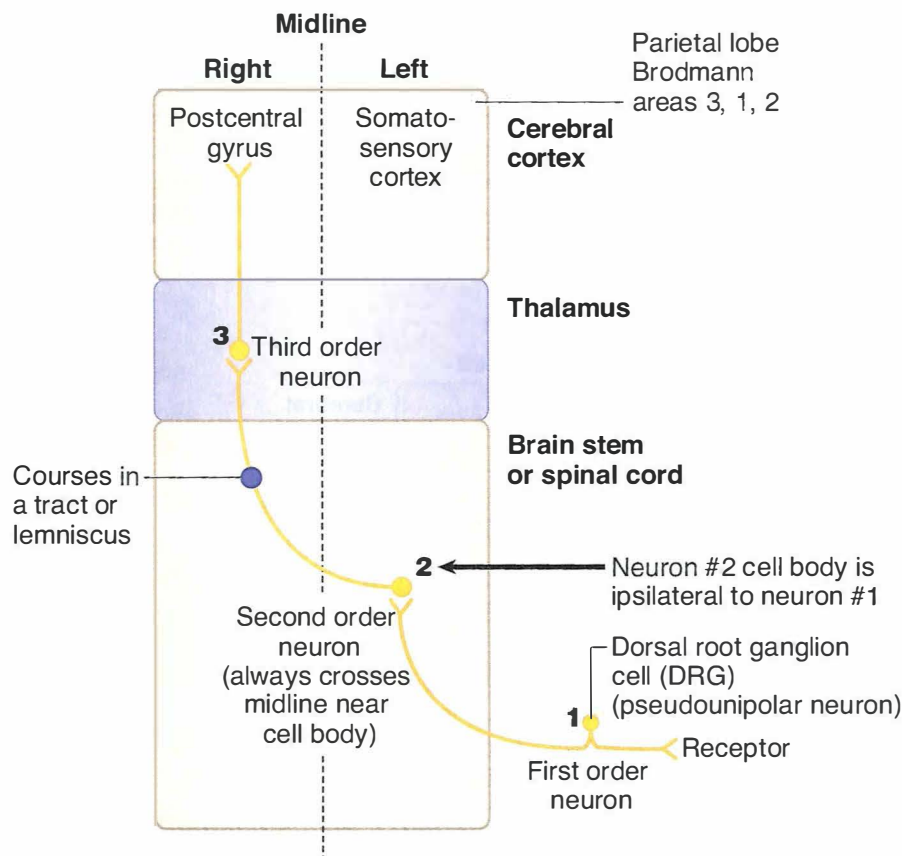

Figure IV-4-9. General Sensory Pathways

Note

Legend to Figure

- 1 = first-order neuron in sensory ganglion
- 2 = second-order neuron in CNS (axon always crosses midline)
- 3 = third-order neuron in thalamus

Ascending Pathways

The 2 most important ascending pathways use a 3-neuron system to convey sensory information to the cortex. Key general features are listed below.

Pathway	Function	Overview
Dorsal column–medial lemniscal system	Discriminative touch, conscious proprioception, vibration, pressure	3-neuron system: 1° neuron: cell body in DRG 2° neuron: decussates 3° neuron: thalamus (VPL) → cortex
Anterolateral system (spinothalamic)	Pain and temperature	

Abbreviations: DRG, dorsal root ganglia; VPL, ventral posterolateral nucleus.

Dorsal column–medial lemniscal system

The dorsal column–medial lemniscal system carries sensory information for discriminative touch, joint position (kinesthetic or conscious proprioceptive) sense, vibratory, and pressure sensations from the trunk and limbs (Figures IV-4-10 and IV-4-11). The primary afferent neurons in this system have their cell bodies in the dorsal root ganglia, enter the cord via class II or A-beta dorsal root fibers, and then coalesce in the fasciculus gracilis or fasciculus cuneatus in the dorsal funiculus of the spinal cord. The fasciculus gracilis, found at all spinal cord levels, is situated closest to the midline and carries input from the lower extremities and lower trunk. The fasciculus cuneatus, found only at upper thoracic and cervical spinal cord levels, is lateral to the fasciculus gracilis and carries input from the upper extremities and upper trunk. These 2 fasciculi form the dorsal columns of the spinal cord that carry the central processes of dorsal root ganglion cells and ascend the length of the spinal cord to reach their second neurons in the lower part of the medulla.

In the lower part of the medulla, fibers in the fasciculus gracilis and fasciculus cuneatus synapse with the second neurons found in the nucleus gracilis and nucleus cuneatus, respectively. Cells in these medullary nuclei give rise to fibers that cross the midline as internal arcuate fibers and ascend through the brain stem in the medial lemniscus. Fibers of the medial lemniscus terminate on cells of the ventral posterolateral (VPL) nucleus of the thalamus. From the VPL nucleus, thalamocortical fibers project to the primary somesthetic (somatosensory) area of the post-central gyrus, located in the most anterior portion of the parietal lobe.

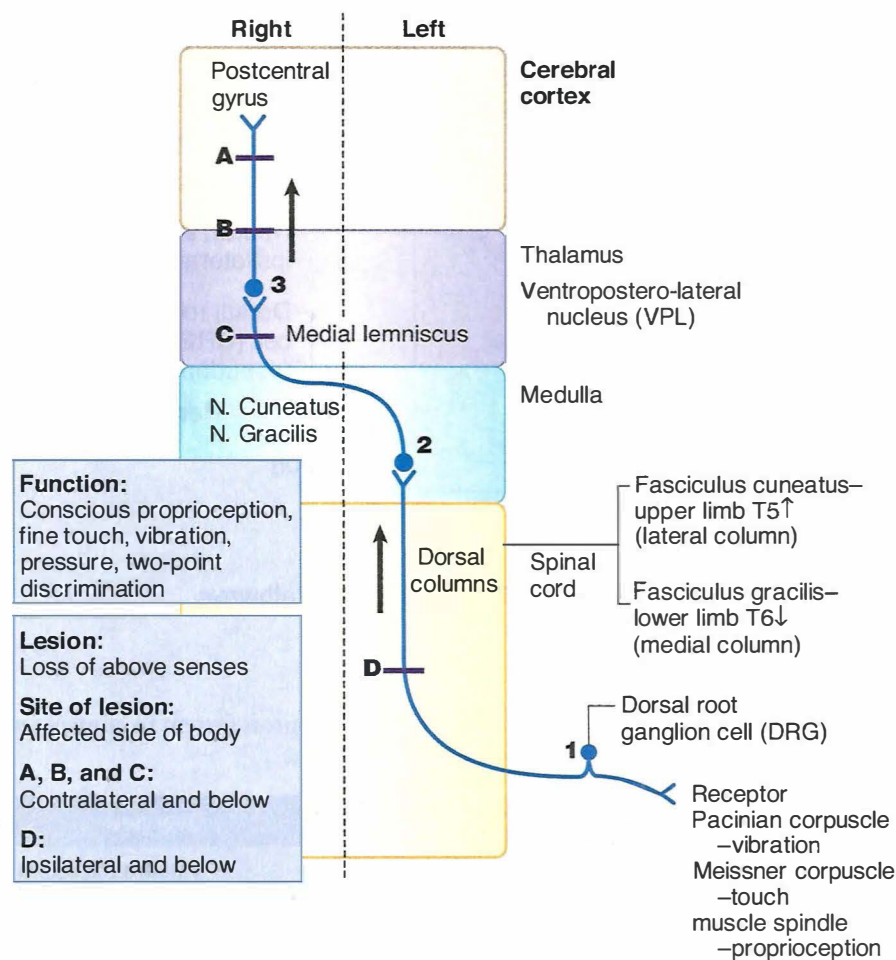

Figure IV-4-10. Dorsal Column Pathway–Medial Lemniscal System

Clinical Correlate

Lesions of the dorsal columns result in a loss of joint position sensation, vibratory and pressure sensations, and 2-point discrimination. There is loss of the ability to identify the characteristics of an object, called astereognosis (e.g., size, consistency, form, shape), using only the sense of touch. Typically, dorsal column–medial lemniscal lesions are evaluated by testing vibratory sense using a 128-Hz tuning fork. Romberg sign is also used to distinguish between lesions of the dorsal columns and the midline (vermal area) of the cerebellum.

Romberg sign is tested by asking the patients to place their feet together. If there is a marked deterioration of posture (if the patient sways) with the eyes closed, this is a positive Romberg sign, suggesting that the lesion is in the dorsal columns (or dorsal roots of spinal nerves). With the eyes open, interruption of proprioceptive input carried by the dorsal columns can be compensated for by visual input to the cerebellum. Therefore, if the patient has balance problems and tends to sway with the eyes open, this is indicative of cerebellar damage.

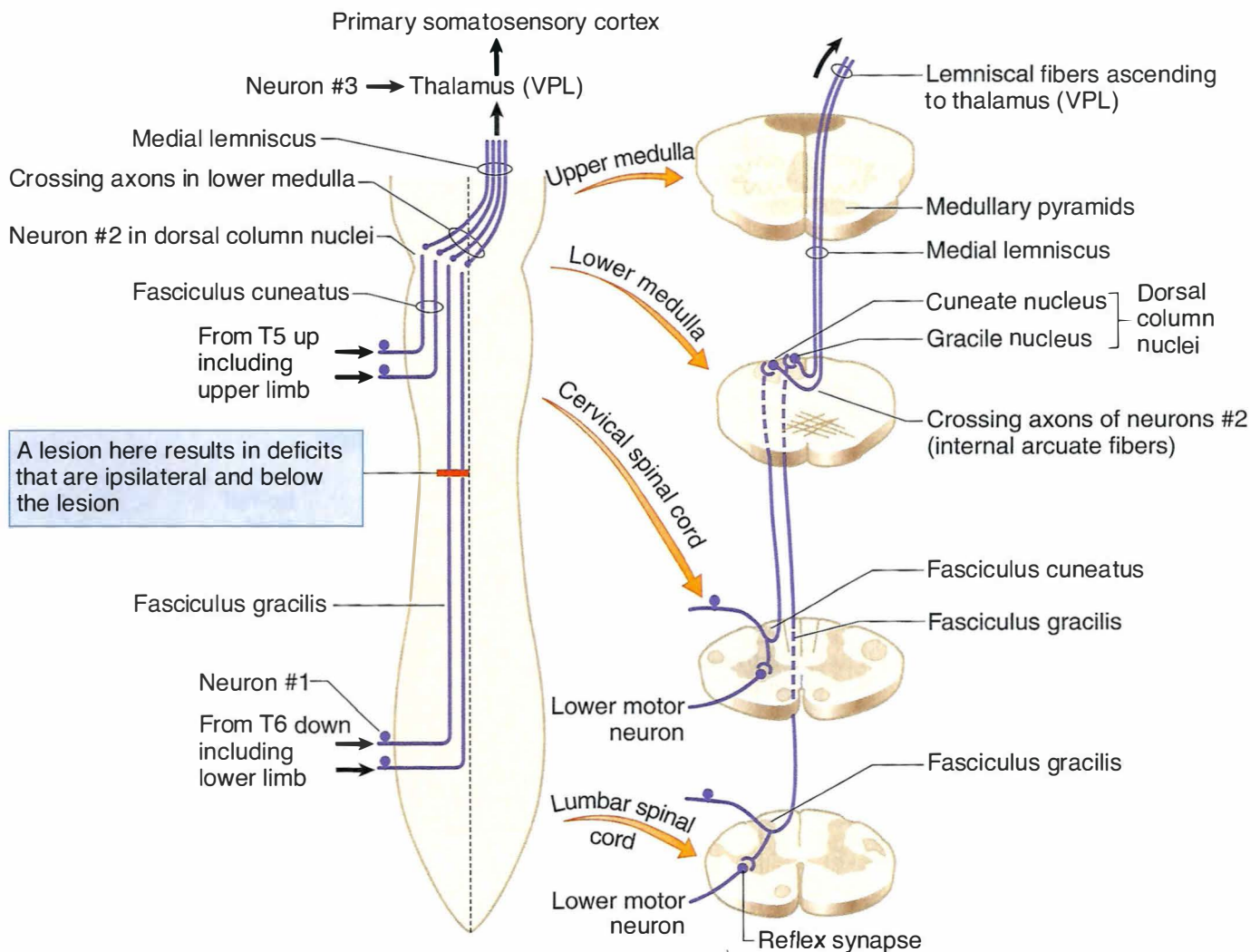

Figure IV-4-11. Dorsal Column/Medial Lemniscal System in the Spinal Cord and Medulla

Clinical Correlate

Because the pain and temperature information crosses almost as soon as it enters the spinal cord, any unilateral **lesion of the spinothalamic tract** in the spinal cord or brain stem will result in a contralateral loss of pain and temperature. This is an extremely useful clinical sign because it means that if a patient presents with analgesia on one side of the trunk or limbs, the location of the lesion must be on the contralateral side of the spinal cord or brain stem. The analgesia begins 1 to 2 segments below the lesion and includes everything below that level.

Anterolateral (spinothalamic tract) system

The anterolateral system carries pain, temperature, and crude touch sensations from the extremities and trunk.

Pain and temperature fibers have cell bodies in the dorsal root ganglia and enter the spinal cord via A-delta and C or class III and class IV dorsal root fibers (Figure IV-4-12). Their fibers ascend or descend a couple of segments in the dorsolateral tract of Lissauer before entering and synapsing in the dorsal horn. The second neuron cell bodies are located in the dorsal horn gray matter. Axons from these cells cross in the ventral white commissure just below the central canal of the spinal cord and coalesce to form the spinothalamic tract in the ventral part of the lateral funiculus. The spinothalamic tract courses through the entire length of the spinal cord and the brain stem to terminate in the VPL nucleus of the thalamus. Cells in the VPL nucleus send pain and temperature information to the primary somatosensory cortex in the postcentral gyrus.

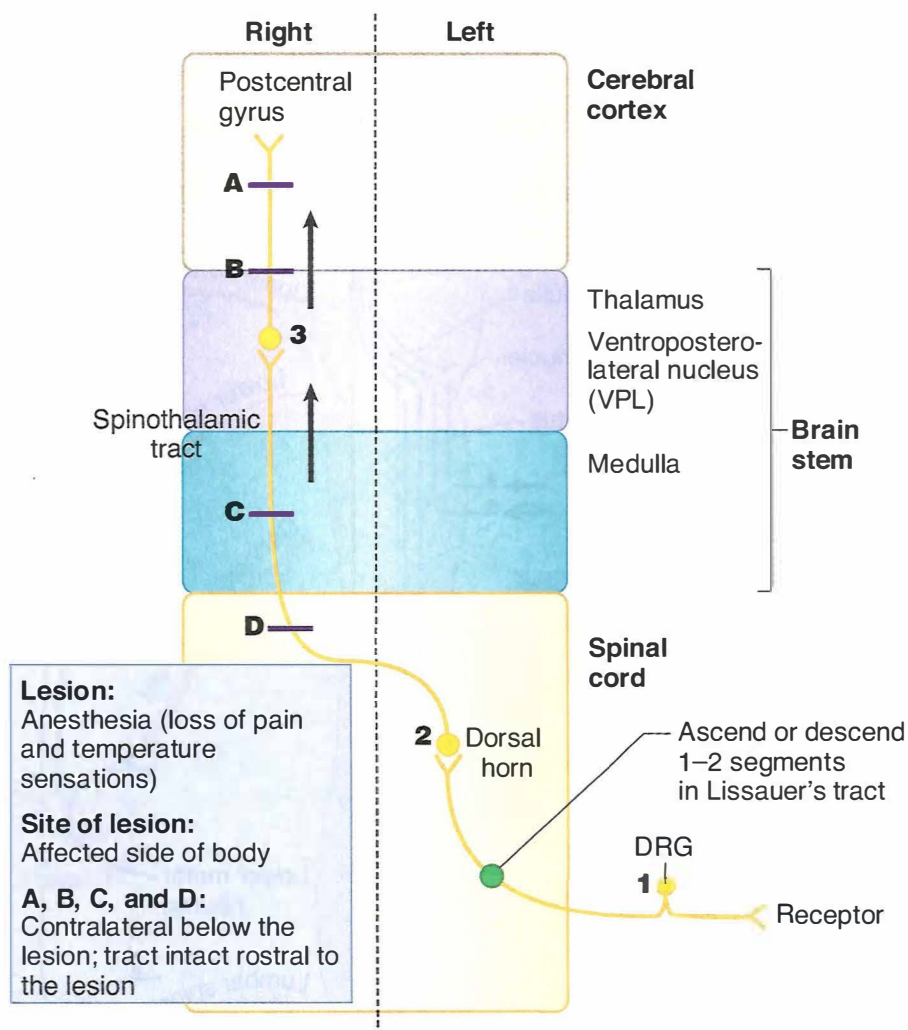

Figure IV-4-12. Spinothalamic Tract (Anterolateral System)

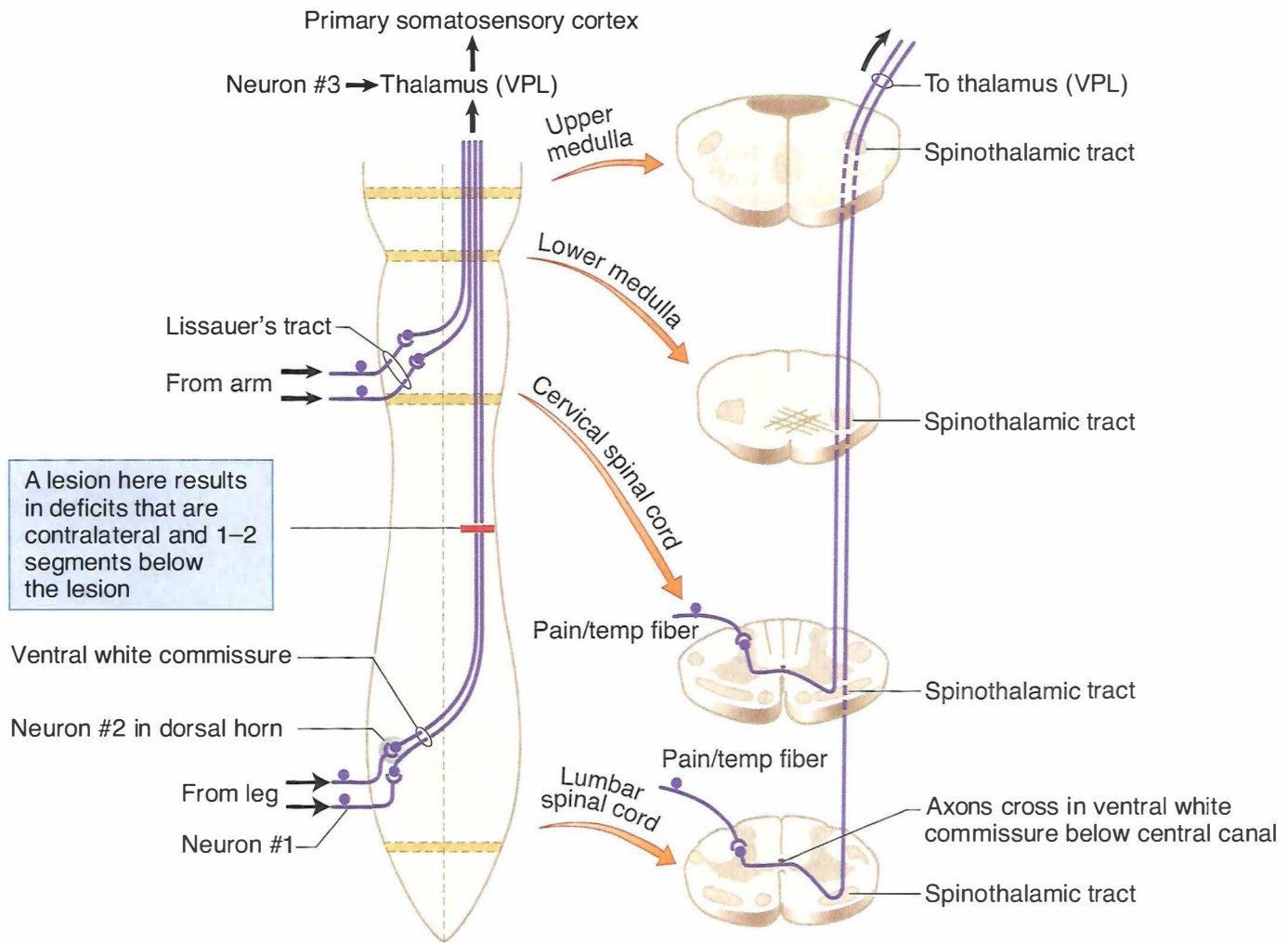

Figure IV-4-13. Anterolateral System in the Spinal Cord and Medulla

Spinocerebellar pathways

The spinocerebellar tracts mainly carry unconscious proprioceptive input from muscle spindles and GTOs to the cerebellum, where this information is used to help monitor and modulate movements. There are 2 major spinocerebellar pathways:

- Dorsal spinocerebellar tract—carries input from the lower extremities and lower trunk.
- Cuneocerebellar tract—carries proprioceptive input to the cerebellum from the upper extremities and upper trunk.

The cell bodies of the dorsal spinocerebellar tract are found in Clarke's nucleus, which is situated in the spinal cord from T1 to L2. The cell bodies of the cuneocerebellar tract are found in the medulla in the external cuneate nucleus (Figure IV-4-11).

Clinical Correlate

Lesions that affect only the **spinocerebellar tracts** are uncommon, but there are a group of hereditary diseases in which degeneration of spinocerebellar pathways is a prominent feature. The most common of these is Friedreich ataxia, which is usually inherited as an autosomal recessive trait. The spinocerebellar tracts, dorsal columns, corticospinal tracts, and cerebellum may be involved. Ataxia of gait is the most common initial symptom of this disease.

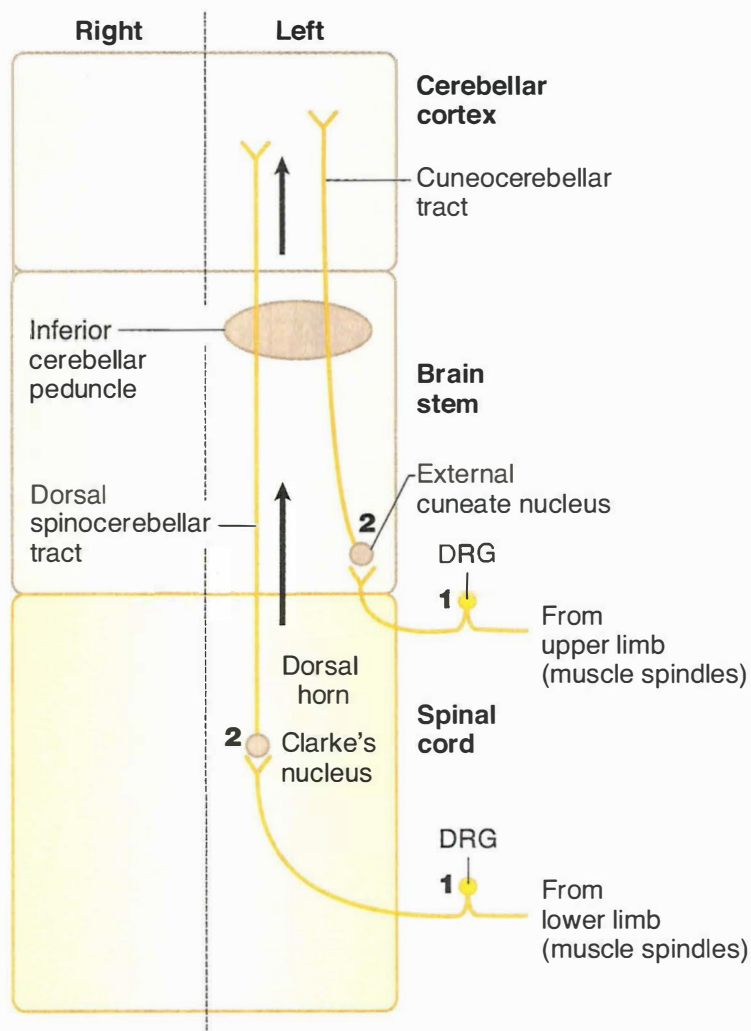

Figure IV-4-14. Spinocerebellar Tracts

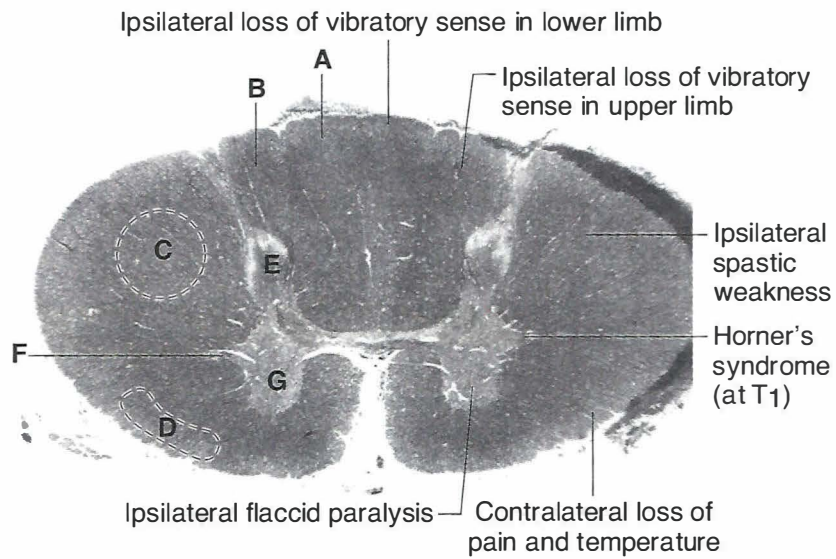

Figure IV-4-15. Major spinal cord neural components and clinical anatomy depicted in myelin-stained section of upper thoracic cord.

A Fasciculus Gracilis, B Fasciculus Cuneatus, C Corticospinal tract, D Anterolateral system, E Dorsal Horn, F Lateral horn (preganglionic sympathetic neurons), G Ventral horn (lower motor neurons)

Features to look for to identify a cord section:

- Is there a large ventral horn?



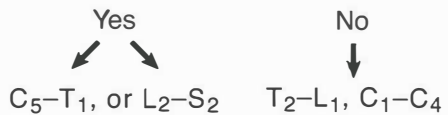

- Are both dorsal columns present?



- Is there a lateral horn present?



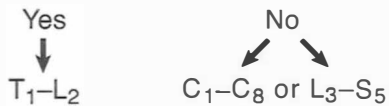

Note

In Argyll Robertson pupil, the pupil reacts to accommodation but not to light.

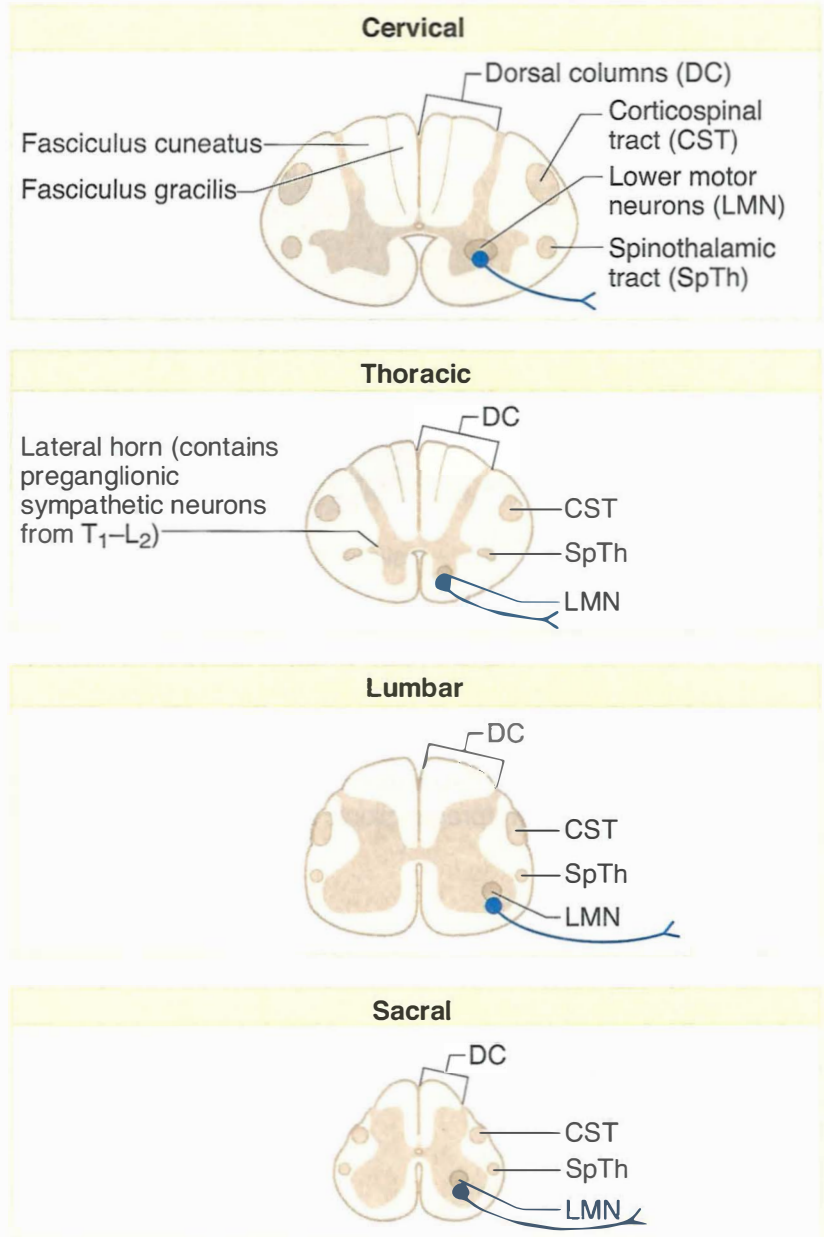

Figure IV-4-16. Spinal Cord: Levels

Spinal Cord Lesions

Figure IV-4-17 provides an overview of the spinal cord tracts, and Figures IV-4-18 and IV-4-19 show lesions at different sites, which are discussed below.

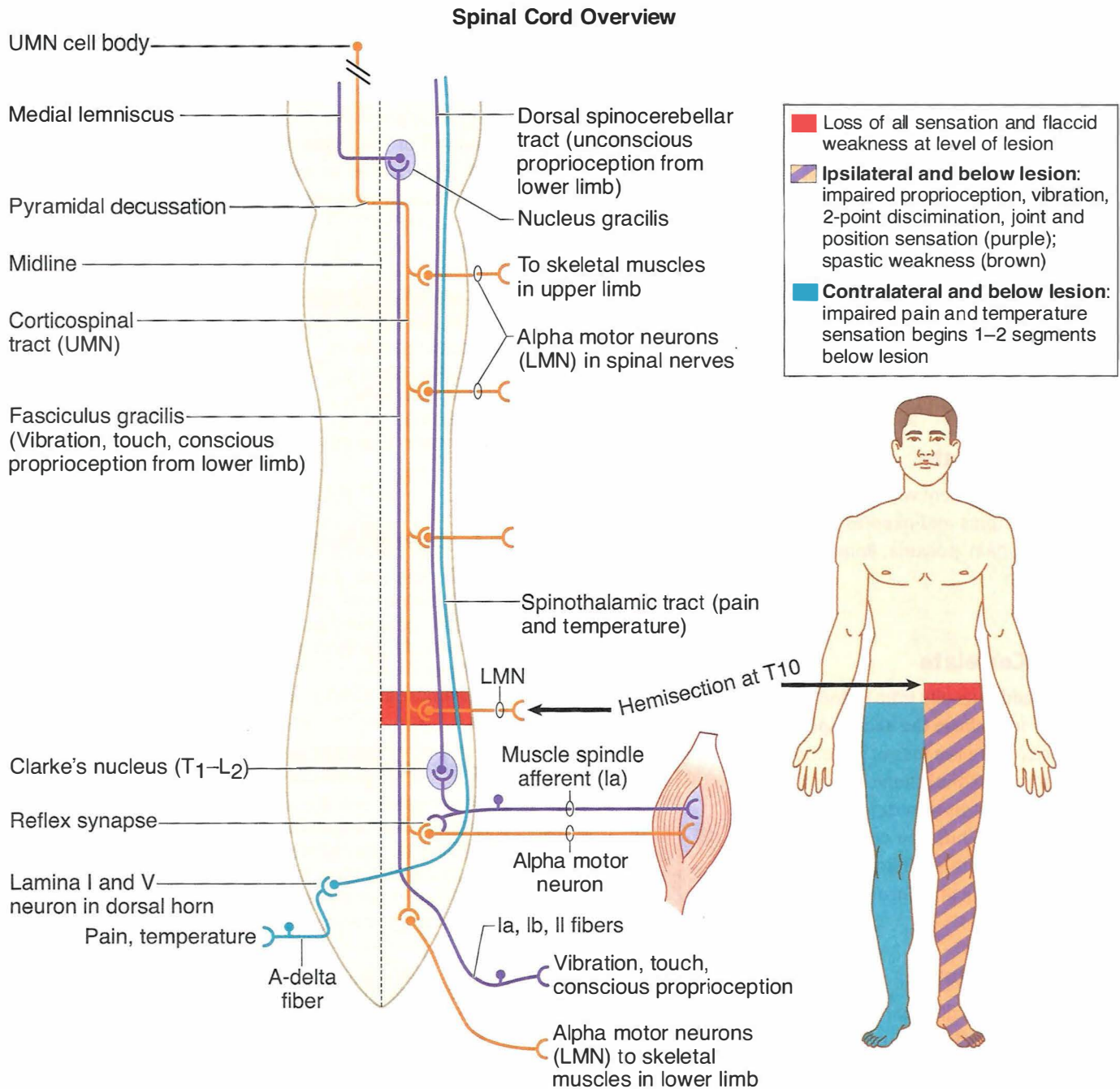

Figure IV-4-17. Spinal Cord Overview and Brown-Séquard Syndrome with Lesion at Left Tenth Thoracic Segment

Brown-Séquard syndrome

Hemisection of the cord results in a lesion of each of the 3 main neural systems: the principal upper motoneuron pathway of the corticospinal tract, one or both dorsal columns, and the spinothalamic tract. The hallmark of a lesion to these 3 long tracts is that the patient presents with 2 ipsilateral signs and one contralateral sign. Lesion of the corticospinal tract results in an ipsilateral spastic paresis below the level of the injury. Lesion to the fasciculus gracilis or cuneatus results in an ipsilateral loss of joint position sense, tactile discrimination, and vibratory sensations below the lesion. Lesion of the spinothalamic tract results in a contralateral loss of pain and temperature sensation starting one or 2 segments below the level of the lesion. At the level of the lesion, there will be an ipsilateral loss of all sensation, including touch modalities as well as pain and temperature, and an ipsilateral flaccid paralysis in muscles supplied by the injured spinal cord segments (Figure IV-4-15).

Clinical Correlate

Tabes patients present with paresthesias (pins-and-needles sensations), pain, polyuria, Romberg sign.

Clinical Correlate

Spastic bladder results from lesions of the spinal cord **above the sacral spinal cord levels**. There is a loss of inhibition of the parasympathetic nerve fibers that innervate the detrusor muscle during the filling stage. Thus, the detrusor muscle responds to a minimum amount of stretch, causing urge incontinence.

Clinical Correlate

Atonic bladder results from lesions **to the sacral spinal cord segments** or the sacral spinal nerve roots. Loss of pelvic splanchnic motor innervation with loss of contraction of the detrusor muscle results in a full bladder with a continuous dribble of urine from the bladder.

Polio

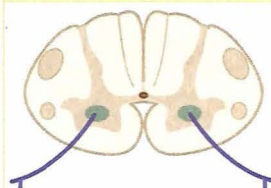

- a. Flaccid paralysis
- b. Muscle atrophy
- c. Fasciculations
- d. Areflexia
- e. Common at lumbar levels

Tabes Dorsalis

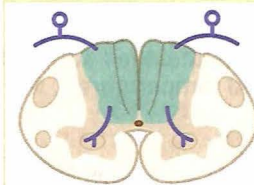

- a. "Paresthesias, pain, polyuria"
- b. Associated with late-stage syphilis, sensory ataxia, positive Romberg sign: sways with eyes closed, Argyll Robertson pupils, suppressed reflexes
- c. Common at lumbar cord levels

Amyotrophic Lateral Sclerosis (ALS)

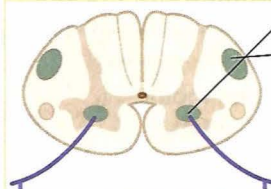

- a. Progressive spinal muscular atrophy (ventral horn)
- b. Primary lateral sclerosis (corticospinal tract)
 - Spastic paralysis in lower limbs
 - Increased tone and reflexes
 - Flaccid paralysis in upper limbs
- c. Common in cervical enlargement

Anterior Spinal Artery (ASA) Occlusion

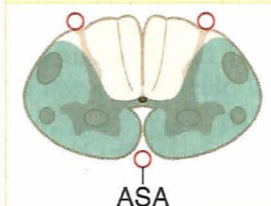

- a. DC spared
- b. All else bilateral signs
- c. Common at mid thoracic levels
- d. Spastic bladder

Figure IV-4-18. Lesions of the Spinal Cord I

Subacute Combined Degeneration

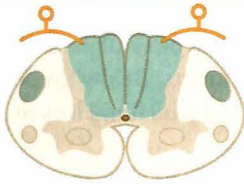

- a. Vitamin B12, pernicious anemia
- b. Demyelination of the:
 - Dorsal columns (central and peripheral myelin)
 - Spinocerebellar tracts
 - Corticospinal tracts (CST)
- c. Upper thoracic or lower cervical cord

Clinical Correlate

Subacute combined degeneration patients present paresthesias, bilateral spastic weakness, Babinski signs, and antibodies to intrinsic factor.

Syringomyelia

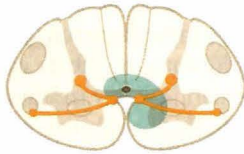

- a. Cavitation of the cord (usually cervical)
- b. Bilateral loss of pain and temperature at the level of the lesion
- c. As the disease progresses, there is muscle weakness; eventually flaccid paralysis and atrophy of the upper limb muscles due to destruction of ventral horn cells

Clinical Correlate

Syringomyelia may present with hydrocephalus and Arnold-Chiari II malformation.

Hemisection: Brown-Séquard Syndrome (cervical)

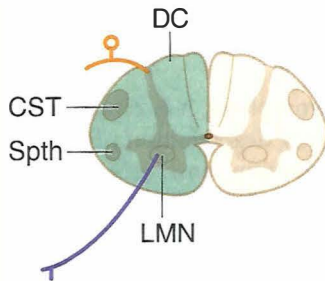

- a. DC: Ipsilateral loss of position and vibratory senses at and below level of the lesion
- b. Spinothalamic tract: Contralateral loss of pain and temp 1–2 segments below lesion and ipsilateral loss at the level of the lesion
- c. CST: Ipsilateral paresis below the level of the lesion
- d. LMN: Flaccid paralysis at the level of the lesion
- e. Descending hypothalamics: Ipsilateral Horner syndrome (if cord lesion is above T1)
 - Facial hemianhydrosis
 - Ptosis (slight)
 - Miosis

Note

Syringomyelia results in a “belt-like” or “cape-like” loss of pain and temperature.

Figure IV-4-19. Lesions of the Spinal Cord II

Poliomyelitis

Poliomyelitis results from a relatively selective destruction of lower motoneurons in the ventral horn by the poliovirus. The disease causes a flaccid paralysis of muscles with the accompanying hyporeflexia and hypotonicity. Some patients may recover most function, whereas others progress to muscle atrophy and permanent disability (Figure IV-4-18).

Amyotrophic lateral sclerosis

Amyotrophic lateral sclerosis (ALS, Lou Gehrig disease) is a relatively pure motor system disease that affects both upper and lower motoneurons. The disease typically begins at cervical levels of the cord and progresses either up or down the cord. Patients present with bilateral flaccid weakness of the upper limbs and bilateral spastic weakness of the lower limbs. Lower motoneurons in the brain-stem nuclei may be involved later (Figure IV-4-18).

Occlusion of the anterior spinal artery

This artery lies in the anterior median sulcus of the spinal cord. Occlusion of the anterior spinal artery interrupts blood supply to the ventrolateral parts of the cord, including the corticospinal tracts and spinothalamic tracts. Below the level of the lesion, the patient exhibits a bilateral spastic paresis and a bilateral loss of pain and temperature (Figure IV-4-18).

Syringomyelia

Syringomyelia is a disease characterized by progressive cavitation of the central canal, usually in the cervical spinal cord but may involve other cord regions or the medulla. Early in the disease, there is a bilateral loss of pain and temperature sensation in the hands and forearms as a result of the destruction of spinothalamic fibers crossing in the anterior white commissure. When the cavitation expands, lower motoneurons in the ventral horns are compressed, resulting in bilateral flaccid paralysis of upper limb muscles. A late manifestation of cavitation is **Horner syndrome**, which occurs as a result of involvement of descending hypothalamic fibers innervating preganglionic sympathetic neurons in the T1 through T4 cord segments. Horner syndrome consists of miosis (pupillary constriction), ptosis (drooping eyelids), and anhidrosis (lack of sweating) in the face (Figure IV-4-19).

Tabes dorsalis

Tabes dorsalis is one possible manifestation of neurosyphilis. It is caused by bilateral degeneration of the dorsal roots and secondary degeneration of the dorsal columns. There may be impaired vibration and position sense, astereognosis, paroxysmal pains, and ataxia, as well as diminished stretch reflexes or incontinence. Owing to the loss of proprioceptive pathways, individuals with tabes dorsalis are unsure of where the ground is and walk with a characteristic and almost diagnostic “high-step stride” (Figure IV-4-18). Tabetic patients may also present with abnormal pupillary responses (Argyll Robertson pupils).

Subacute combined degeneration

Subacute combined degeneration is seen most commonly in cases of vitamin B12 deficiency, sometimes related to pernicious anemia. The disease is characterized by patchy losses of myelin in the dorsal columns and lateral corticospinal tracts, resulting in a bilateral spastic paresis and a bilateral alteration of touch, vibration, and pressure sensations below the lesion sites (Figure IV-4-19). Myelin in both CNS and PNS is affected.

Chapter Summary

- The spinal cord is internally divided into 31 segments that give rise to 31 pairs of spinal nerves: 8 cervical, 12 thoracic, 5 lumbar, 5 sacral, and 1 coccygeal. Each segment is divided into an inner gray matter containing neuron cell bodies. The ventral horn of gray contains alpha and gamma motoneurons, the intermediate horn contains preganglionic neurons and Clarke nucleus, and the dorsal horn contains sensory neurons. The outer part of the spinal cord is the white matter containing ascending and descending axons that form tracts located within funiculi.

Motor Pathways

- The corticospinal tract is involved in the voluntary contraction of skeletal muscle, especially in the distal extremities. This pathway consists of 2 neurons, an upper motor neuron, and a lower motor neuron. Most of the upper motor neurons have their cell bodies in the primary motor cortex and premotor cortex of the frontal lobe. These axons leave the cerebral hemispheres through the posterior limb of the internal capsule and descend medially through the midbrain, pons, and medulla. In the medulla, 80–90% of these fibers decussate at the pyramids and then descend in the spinal cord as the lateral corticospinal tract in the lateral funiculus of the white matter. These enter the ventral horn of gray at each cord segment and synapse upon the lower motor neurons. Axons of the lower neurons (final common pathway) leave via the ventral root of the spinal nerves and innervate the skeletal muscles. Lesions above the decussation (in the brain stem or cortex) produce contralateral deficits, and lesions below the decussation (in the spinal cord) produce ipsilateral findings. Patients with upper motor neuron lesions present with spastic paralysis, hyperreflexia, a clasp-knife reflex, and a positive Babinski. Lower motor neuron lesions present with flaccid paralysis, areflexia, atonia, muscle atrophy, and fasciculations.

Sensory Pathways

- Most sensory systems use 3 neurons to project sensory modalities to the cerebral cortex. The first neuron (primary afferent neuron) has its cell body in the dorsal root ganglion of the spinal nerve. This axon enters the spinal cord and either synapses in the spinal cord or the brain stem. The second neuron will decussate and project to the thalamus. The third neuron then projects from the thalamus to the somatosensory cortex of the parietal lobe.

(Continued)

Chapter Summary (*Cont'd*)

Dorsal Column–Medial Lemniscal System

- This pathway conducts sensory information for touch, proprioception, vibration, and pressure. The primary afferent neurons of this pathway have their cell bodies in the dorsal root ganglia. Their axons enter the spinal cord and ascend in the dorsal columns of the white matter as the fasciculus gracilis (from lower limb) or the fasciculus cuneatus (from upper limb). They synapse with the second neuron in the same named nuclei in the lower medulla. Axons of the second neuron decussate (internal arcuate fibers) and ascend the midline of the brain stem in the medial lemniscus to reach the ventral posterolateral (VPL) nucleus of the thalamus. The third neuron then projects through the posterior limb of the internal capsule to the somatosensory cortex. Lesions above the decussation (in the brain stem or cortex) produce contralateral loss of joint position, vibration, and touch, whereas lesions below decussations (in the spinal cord) produce ipsilateral deficits below the level of the lesion. A positive Romberg test indicates lesions of the sensory input to the cerebellum.

Anterolateral System

- The anterolateral pathway carries pain and temperature sensations. The first neuron fibers enter the spinal cord and synapse in the dorsal horn with the second neurons. The first neuron often ascends or descends one or 2 segments before they synapse. The second neuron axons then decussate (ventral white commissure) and ascend the spinal cord and form the spinothalamic tract in the lateral funiculus of the white matter. The spinothalamic tract ascends the lateral aspect of the brain stem and synapses in the VPL nucleus of the thalamus where the third neuron projects to the cortex. All lesions of the spinothalamic tract in the spinal cord, brain stem, or cortex produce contralateral loss of pain and temperature below the lesion. Note that a central cord lesion at the spinal canal (syringomyelia) produces bilateral loss of pain and temperature at the level of the lesion.
- Lesions of the spinal cord that involve the above-mentioned tracts include poliomyelitis, tabes dorsalis, amyotrophic lateral sclerosis, anterior spinal artery occlusion, subacute combined degeneration, syringomyelia, and Brown-Sequard syndrome.

The brain stem is divisible into 3 continuous parts: the midbrain, the pons, and the medulla. The midbrain is most rostral and begins just below the diencephalon. The pons is in the middle and is overlain by the cerebellum.

The medulla is caudal to the pons and is continuous with the spinal cord.

The brain stem is the home of the origins or sites of termination of fibers in 9 of the 12 cranial nerves (CNs).

CRANIAL NERVES

Two cranial nerves, the oculomotor and trochlear (CN III and IV), arise from the midbrain (Figure IV-5-1).

Four cranial nerves—the trigeminal, abducens, facial, and vestibulocochlear nerves (CN V, VI, VII, and VIII)—enter or exit from the pons.

Three cranial nerves—the glossopharyngeal, vagus, and hypoglossal nerves (CN IX, X, and XII)—enter or exit from the medulla. Fibers of the accessory nerve arise from the cervical spinal cord.

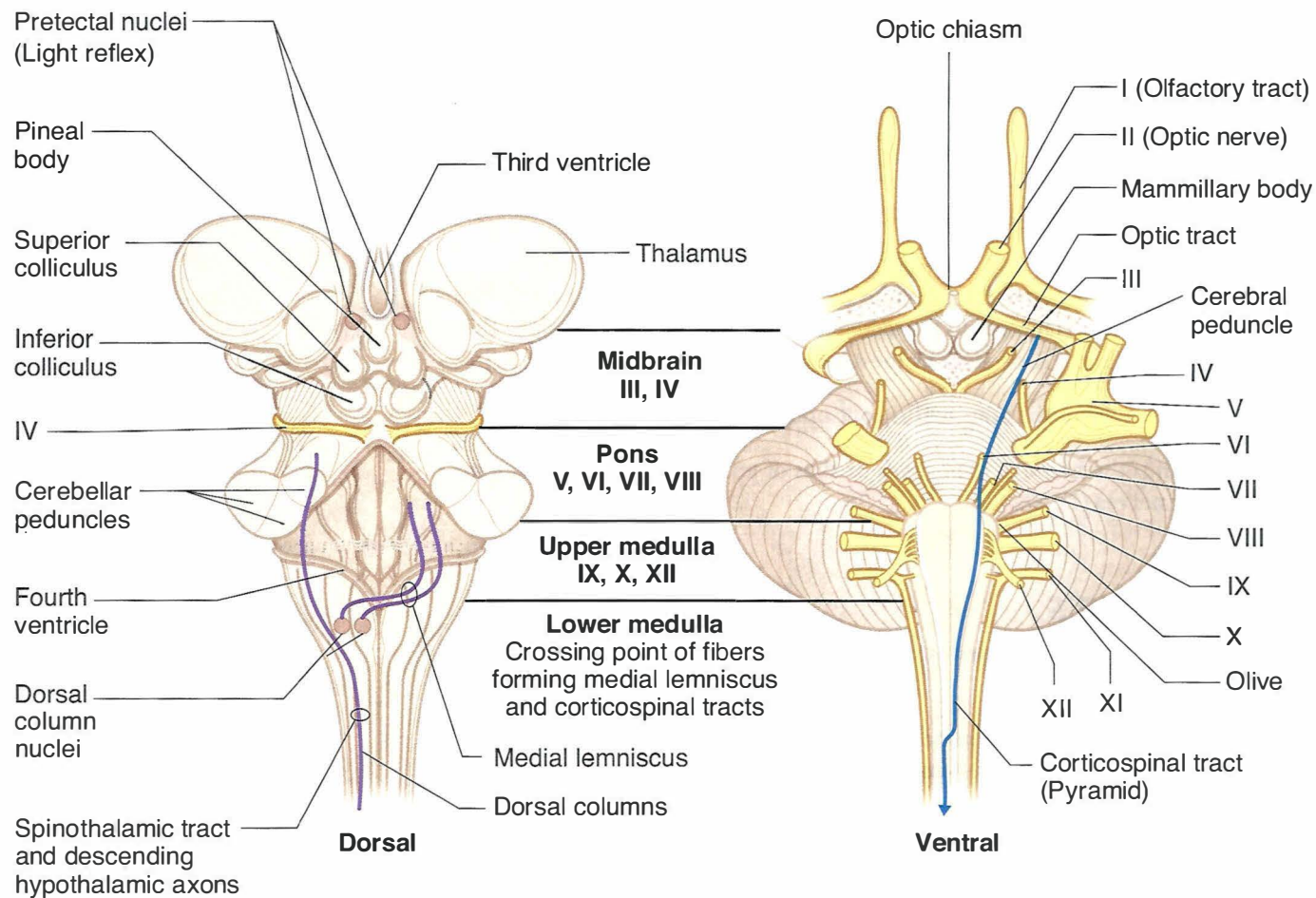

Figure IV-5-1. Brain Stem and Cranial Nerve: Surface Anatomy

Afferent fibers of cranial nerves enter the central nervous system (CNS) and terminate in relation to aggregates of neurons in sensory nuclei. Motor or efferent components of cranial nerves arise from motor nuclei. All motor and sensory nuclei that contribute fibers to cranial nerves are organized in a series of discontinuous columns according to the functional component that they contain. Motor nuclei are situated medially, closest to the midline, and sensory nuclei are situated lateral to the motor nuclei. A cranial nerve nucleus or nerve will be found at virtually every transverse sectional level of the brain stem (Figure IV-5-2).

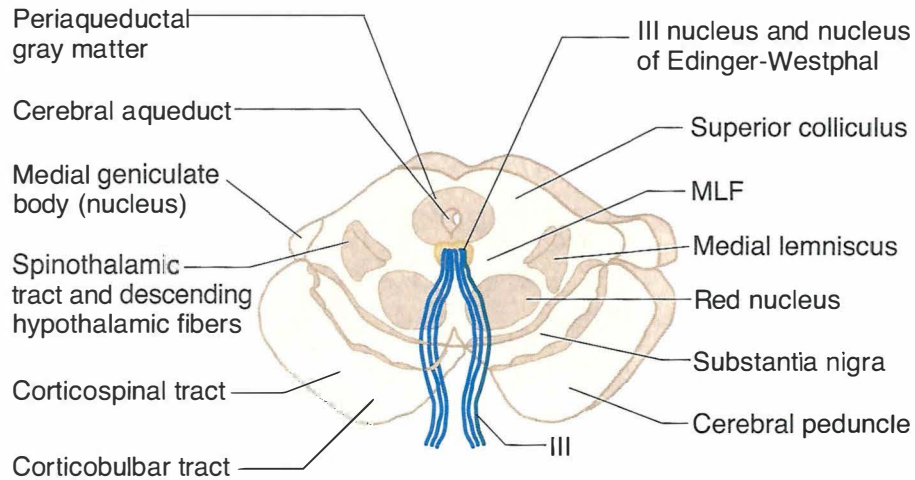

Figure IV-5-2A. Upper Midbrain; Level of Nerve III

Note

The descending hypothalamic fibers course with the spinothalamic tract.

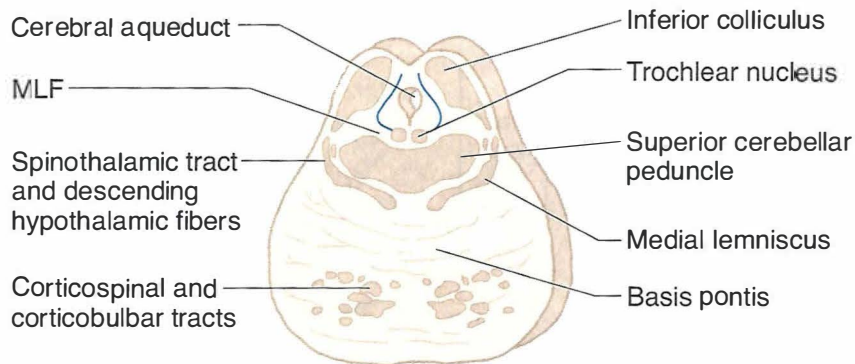

Figure IV-5-2B. Lower Midbrain; Level of Nucleus CN IV

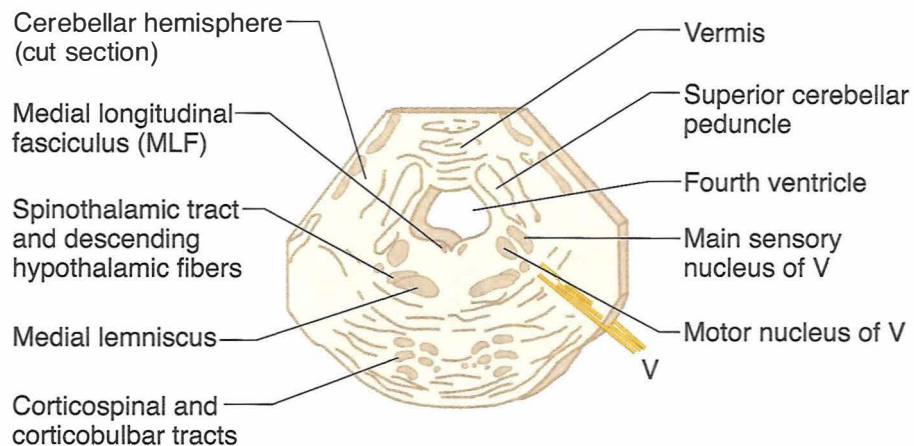

Figure IV-5-2C. Middle Pons; Level of Nerve V

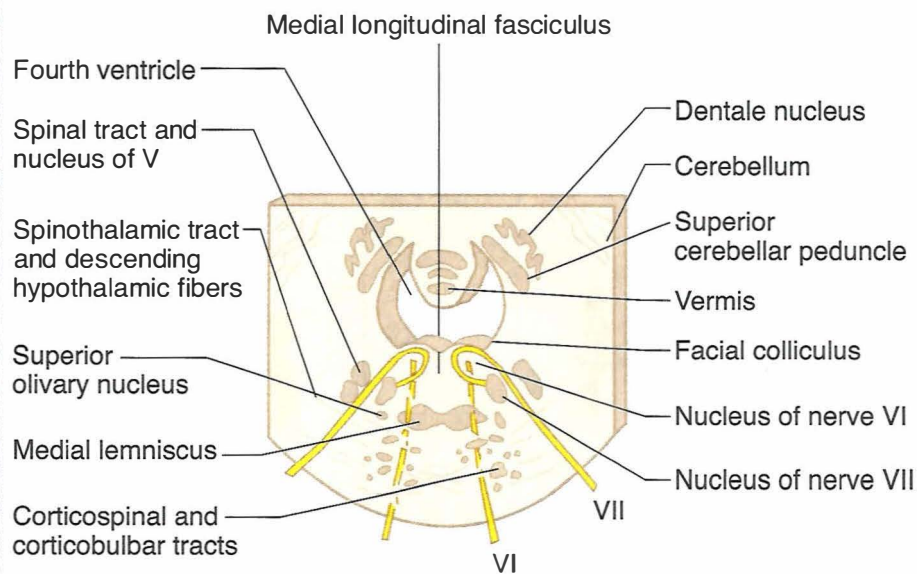

Figure IV-5-2D. Lower Pons; Level of Nerves VI and VII

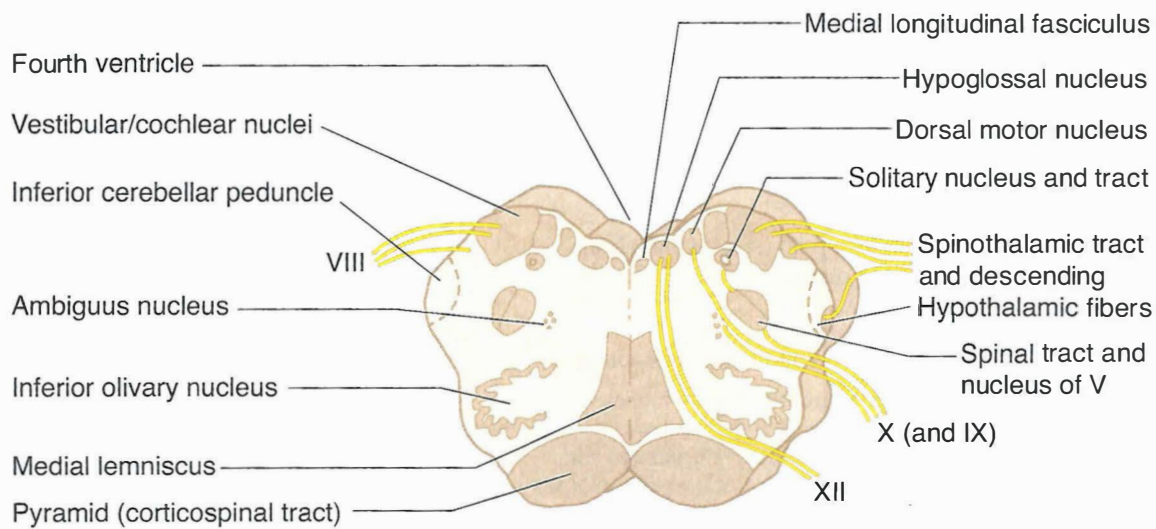

Figure IV-5-2E. Open Medulla

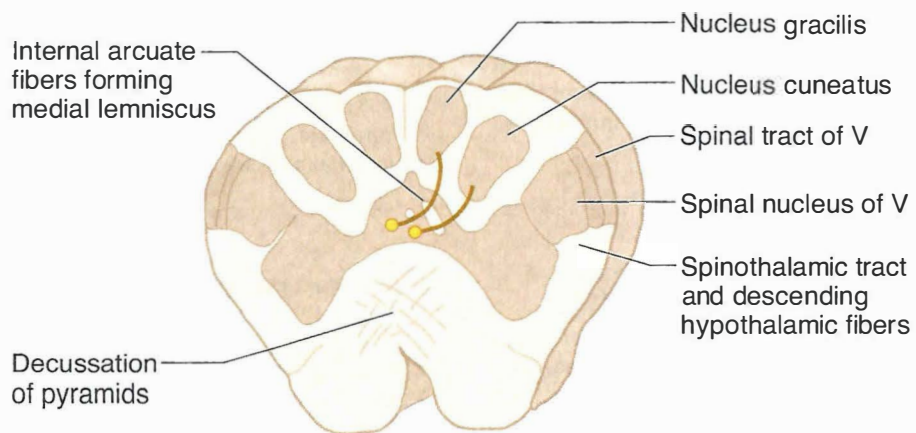

Figure IV-5-2F. Closed Medulla

Table IV-5-1. Cranial Nerves: Functional Features

CN	Name	Type	Function	Results of Lesions
I	Olfactory	Sensory	Smells	Anosmia
II	Optic	Sensory	Sees	Visual field deficits (anopsia) Loss of light reflex with III Only nerve to be affected by MS
III	Oculomotor	Motor	Innervates SR, IR, MR, IO extraocular muscles: adduction (MR) most important action Raises eyelid (levator palpebrae superioris) Constricts pupil (sphincter pupillae) Accommodates (ciliary muscle)	Diplopia, external strabismus Loss of parallel gaze Ptosis Dilated pupil, loss of light reflex with II Loss of near response
IV	Trochlear	Motor	Superior oblique—depresses and abducts eyeball (makes eyeball look down and out) Intorts	Weakness looking down with adducted eye Trouble going down stairs Head tilts away from lesioned side
V	Trigeminal	Mixed	General sensation (touch, pain, temperature) of forehead/scalp/cornea	V1—loss of general sensation in skin of forehead/scalp Loss of blink reflex with VII
	Ophthalmic (V1)			
	Maxillary (V2)		General sensation of palate, nasal cavity, maxillary face, maxillary teeth	V2—loss of general sensation in skin over maxilla, maxillary teeth
	Mandibular (V3)		General sensation of anterior two-thirds of tongue, mandibular face, mandibular teeth	V3—loss of general sensation in skin over mandible, mandibular teeth, tongue, weakness in chewing
			Motor to muscles of mastication (temporalis, masseter, medial and lateral pterygoids) and anterior belly of digastric, mylohyoid, tensor tympani, tensor palati	Jaw deviation toward weak side Trigeminal neuralgia—intractable pain in V2 or V3 territory

Abbreviations: CN, cranial nerve; IO, inferior oblique; IR, inferior rectus; MR, medial rectus; MS, multiple sclerosis; SR, superior rectus

(Continued)

Table IV-5-1. Cranial Nerves: Functional Features (Cont'd.)

CN	Name	Type	Function	Results of Lesions
VI	Abducens	Motor	Lateral rectus—abducts eyeball	Diplopia, internal strabismus Loss of parallel gaze, “pseudoptosis”
VII	Facial	Mixed	To muscles of facial expression, posterior belly of digastric, stylohyoid, stapedius Salivation (submandibular, sublingual glands) Skin behind ear Taste in anterior $\frac{2}{3}$ of tongue/palate Tears (lacrimal gland)	Corner of mouth droops, cannot close eye, cannot wrinkle forehead, loss of blink reflex, hyperacusis; Bell palsy—lesion of nerve in facial canal Pain behind ear Alteration or loss of taste (ageusia) Eye dry and red
VIII	Vestibulocochlear	Sensory	Hearing Angular acceleration (head turning) Linear acceleration (gravity)	Sensorineural hearing loss Loss of balance, nystagmus
IX	Glossopharyngeal	Mixed	Oropharynx sensation, carotid sinus/body Salivation (parotid gland) All sensation of posterior one-third of tongue Motor to one muscle—stylopharyngeus	Loss of gag reflex with X
X	Vagus	Mixed	To muscles of palate and pharynx for swallowing except tensor palati (V) and stylopharyngeus (IX) To all muscles of larynx (phonates) Sensory of larynx and laryngopharynx Sensory of GI tract To GI tract smooth muscle and glands in foregut and midgut	Nasal speech, nasal regurgitation Dysphagia, palate droop Uvula pointing away from affected side Hoarseness/fixed vocal cord Loss of gag reflex with IX Loss of cough reflex
XI	Accessory	Motor	Head rotation to opposite side (sternocleidomastoid) Elevates and rotates scapula (trapezius)	Weakness turning chin to opposite side Shoulder droop
XII	Hypoglossal	Motor	Tongue movement (styloglossus, hyoglossus, genioglossus, and intrinsic tongue muscles—palatoglossus is by X)	Tongue pointing toward same (affected) side on protrusion

SENSORY AND MOTOR NEURAL SYSTEMS

Each of the following 5 ascending or descending neural tracts, fibers, or fasciculi courses through the brain stem and will be found at every transverse sectional level.

Medial Lemniscus

The medial lemniscus (ML) contains the axons from cell bodies found in the dorsal column nuclei (gracilis and cuneatus) in the caudal medulla and represents the second neuron in the pathway to the thalamus and cortex for discriminative touch, vibration, pressure, and conscious proprioception. The axons in the ML cross the midline of the medulla immediately after emerging from the dorsal column nuclei. Lesions in the ML, in any part of the brain stem, result in a loss of discriminative touch, vibration, pressure, and conscious proprioception from the **contralateral** side of the body.

Spinothalamic Tract (Part of Anterolateral System)

The spinothalamic tract has its cells of origin in the spinal cord and represents the crossed axons of the second neuron in the pathway conveying pain and temperature to the thalamus and cortex. Lesions of the spinothalamic tract, in any part of the brain stem, results in a loss of pain and temperature sensations from the **contralateral** side of the body.

Corticospinal Tract

The corticospinal tract controls the activity of lower motoneurons, and interneuron pools for lower motoneurons course through the brain stem on their way to the spinal cord. Lesions of this tract produce a spastic paresis in skeletal muscles of the body **contralateral** to the lesion site in the brain stem.

Descending Hypothalamic Fibers

The descending hypothalamic fibers arise in the hypothalamus and course without crossing through the brain stem to terminate on preganglionic sympathetic neurons in the spinal cord. Lesions of this pathway produce an ipsilateral **Horner syndrome**. Horner syndrome consists of miosis (pupillary constriction), ptosis (drooping eyelid), and anhidrosis (lack of sweating) in the face ipsilateral to the side of the lesion.

Descending hypothalamic fibers course with the spinothalamic fibers in the lateral part of the brain stem. Therefore, brain stem lesions producing Horner syndrome may also result in a contralateral loss of pain and temperature sensations from the limbs and body.

Medial Longitudinal Fasciculus

The medial longitudinal fasciculus is a fiber bundle interconnecting centers for horizontal gaze, the vestibular nuclei, and the nerve nuclei of CN III, IV, and VI, which innervate skeletal muscles that move the eyeball. This fiber bundle courses close to the dorsal midline of the brain stem and also contains vestibulospinal fibers, which course through the medulla to the spinal cord. Lesions of the fasciculus produce **internuclear ophthalmoplegia** and disrupt the vestibulo-ocular reflex.

MEDULLA

In the caudal medulla, 2 of the neural systems—the corticospinal and dorsal column–medial lemniscal pathways—send axons across the midline. The nucleus gracilis and nucleus cuneatus give rise to axons that decussate in the caudal medulla (the crossing axons are the internal arcuate fibers), which then form and ascend in the medial lemniscus.

The corticospinal (pyramidal) tracts, which are contained in the pyramids, course ventromedially through the medulla. Most of these fibers decussate in the caudal medulla just below the crossing of axons from the dorsal column nuclei, and then travel down the spinal cord as the (lateral) corticospinal tract.

The olives are located lateral to the pyramids in the rostral two-thirds of the medulla. The olives contain the convoluted inferior olivary nuclei. The olivary nuclei send climbing (olivocerebellar) fibers into the cerebellum through the inferior cerebellar peduncle. The olives are a key distinguishing feature of the medulla.

The spinothalamic tract and the descending hypothalamic fibers course together in the lateral part of the medulla below the inferior cerebellar peduncle and near the spinal nucleus and tract of CN V.

Cranial Nerve Nuclei

Spinal nucleus of V

The spinal nucleus of the trigeminal nerve (CN V) is located in a position analogous to the dorsal horn of the spinal cord. The spinal tract of the trigeminal nerve lies just lateral to this nucleus and extends from the upper cervical cord (C2) to the point of entry of the fifth cranial nerve in the pons. Central processes from cells in the trigeminal ganglion conveying pain and temperature sensations from the face enter the brain stem in the rostral pons but descend in the spinal tract of CN V and synapse on cells in the spinal nucleus (Figure IV-5-3).

Solitary nucleus

The solitary nucleus receives the axons of all general and special visceral afferent fibers carried into the CNS by CN VII, IX, and X. These include taste, cardiorespiratory, and gastrointestinal sensations carried by these cranial nerves. Taste and visceral sensory neurons all have their cell bodies in ganglia associated with CN VII, IX, and X outside the CNS.

Nucleus ambiguus

The nucleus ambiguus is a column of large motoneurons situated dorsal to the inferior olive. Axons arising from cells in this nucleus course in the ninth and tenth cranial nerves. The component to the ninth nerve is insignificant. In the tenth nerve, these fibers supply muscles of the soft palate, larynx, pharynx, and upper esophagus. A unilateral lesion will produce ipsilateral paralysis of the soft palate causing the uvula to deviate away from the lesioned nerve and nasal regurgitation of liquids, weakness of laryngeal muscles causing hoarseness, and pharyngeal weakness resulting in difficulty in swallowing.

Dorsal motor nucleus of CN X

These visceral motoneurons of CN X are located lateral to the hypoglossal nucleus in the floor of the fourth ventricle. This is a major parasympathetic nucleus of the brain stem, and it supplies preganglionic fibers innervating terminal ganglia in the thorax and the foregut and midgut parts of the gastrointestinal tract.

Hypoglossal nucleus

The hypoglossal nucleus is situated near the midline just beneath the central canal and fourth ventricle. This nucleus sends axons into the hypoglossal nerve to innervate all of the tongue muscles except the palatoglossus.

The accessory nucleus

The accessory nucleus is found in the cervical spinal cord. The axons of the spinal accessory nerve arise from the accessory nucleus, pass through the foramen magnum to enter the cranial cavity, and join the fibers of the vagus to exit the cranial cavity through the jugular foramen. As a result, intramedullary lesions do not affect fibers of the spinal accessory nerve. The spinal accessory nerve supplies the sternocleidomastoid and trapezius muscles.

The rootlets of the glossopharyngeal (CN IX) and vagus (CN X) nerves exit between the olive and the fibers of the inferior cerebellar peduncle. The hypoglossal nerve (CN XII) exits more medially between the olive and the medullary pyramid.

pons

The pons is located between the medulla (caudally) and the midbrain (rostrally). The cerebellum overlies the pons. It is connected to the brain stem by 3 pairs of cerebellar peduncles. The fourth ventricle is found between the dorsal surface of the pons and the cerebellum. The ventral surface of the pons is dominated by fibers, which form a large ventral enlargement that carries fibers from pontine nuclei to the cerebellum in the middle cerebellar peduncle. This ventral enlargement is the key distinguishing feature of the pons.

The corticospinal tracts are more diffuse in the pons than in the medulla and are embedded in the transversely coursing fibers that enter the cerebellum in the middle cerebellar peduncle.

The medial lemniscus is still situated near the midline but is now separated from the corticospinal tracts by the fibers forming the middle cerebellar peduncle. The medial lemniscus has changed from a dorsoventral orientation in the medulla to a more horizontal orientation in the pons.

The spinothalamic tract and the descending hypothalamic fibers continue to course together in the lateral pons.

The lateral lemniscus, an ascending auditory pathway, is lateral and just dorsal to the medial lemniscus. The lateral lemniscus carries the bulk of ascending auditory fibers from both cochlear nuclei to the inferior colliculus of the midbrain.

The medial longitudinal fasciculus (MLF) is located near the midline just beneath the fourth ventricle.

Cranial Nerve Nuclei

Abducens nucleus

The abducens nucleus is found near the midline in the floor of the fourth ventricle just lateral to the MLE.

Facial motor nucleus

The facial motor nucleus is located ventrolateral to the abducens nucleus. Fibers from the facial nucleus curve around the posterior side of the abducens nucleus (the curve forms the internal genu of the facial nerve), then pass ventrolaterally to exit the brain stem at the pontomedullary junction.

Superior olivary nucleus

The superior olivary nucleus lies immediately ventral to the nucleus of CN VII and receives auditory impulses from both ears by way of the cochlear nuclei. The cochlear nuclei are found at the pontomedullary junction just lateral to the inferior cerebellar peduncle.

Vestibular nuclei

The vestibular nuclei are located near the posterior surface of the pons lateral to the abducens nucleus, and extend into the medulla.

Cochlear nuclei

The dorsal and ventral cochlear nuclei are found at the pontomedullary junction. All of the fibers of the cochlear part of CN VIII terminate here.

Trigeminal nuclei

Motor Nucleus—Pons

The motor nucleus of CN V is located in the pons just medial to the main sensory nucleus of the trigeminal and adjacent to the point of exit or entry of the trigeminal nerve fibers. These motor fibers supply the muscles of mastication (masseter, temporalis, and medial and lateral pterygoid (Figure IV-5-3).

Main Sensory Nucleus—Pons

The main sensory nucleus is located just lateral to the motor nucleus.

The main sensory nucleus receives tactile and pressure sensations from the face, scalp, oral cavity, nasal cavity, and dura.

Spinal Trigeminal Nucleus—Spinal cord to pons

The spinal trigeminal nucleus is a caudal continuation of the main sensory nucleus, extending from the mid pons through the medulla to the cervical cord. Central processes from cells in the trigeminal ganglion conveying pain and temperature sensations from the face descend in the spinal tract of V and synapse on cells in the spinal nucleus.

Mesencephalic Nucleus—Midbrain

The mesencephalic nucleus of CN V is located at the point of entry of the fifth nerve and extends into the midbrain. It receives proprioceptive input from joints, muscles of mastication, extraocular muscles, teeth, and the periodontium. Some of these fibers synapse monosynaptically on the motoneurons, forming the sensory limb of the jaw jerk reflex.

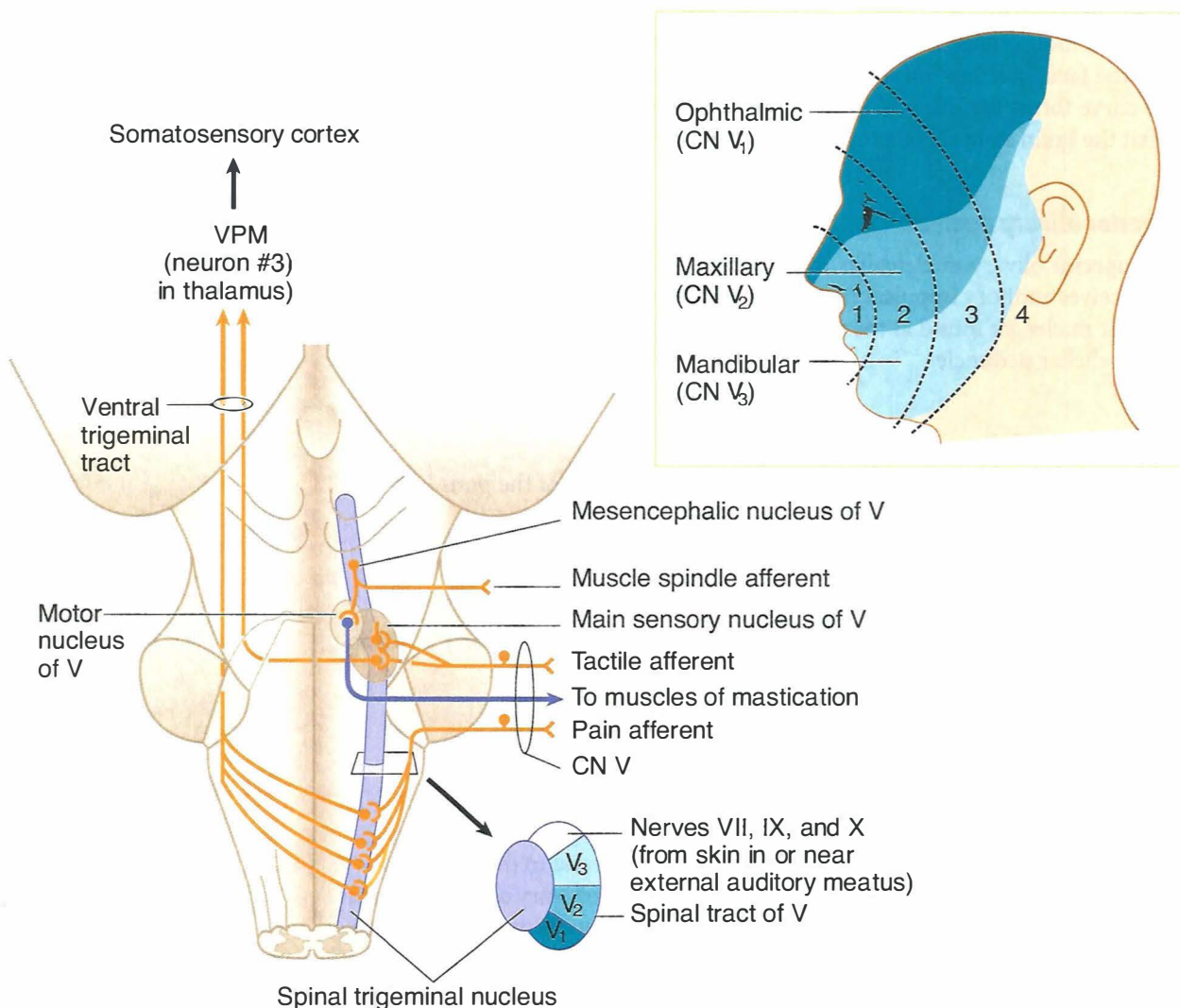

Figure IV-5-3. Shaded areas indicate regions of face and scalp innervated by branches of the 3 divisions of CN V. Dotted lines indicate concentric numbered "onion-skin" regions emanating posteriorly from nose and mouth that have a rostral to caudal representation in the spinal nucleus of V in the brain stem.

Note

VPM relays touch, pain, temperature (CN V) and taste (CN VII, IX) sensations to cortex.

Cranial Nerves V, VI, VII, and VIII

Four cranial nerves emerge from the pons. Cranial nerves VI, VII, and VIII emerge from the pontomedullary junction. The facial nerve is located medial to the vestibulocochlear nerve. The abducens nerve (CN VI) emerges near the midline lateral to the corticospinal tract. The trigeminal nerve (CN V) emerges from the middle of the pons.

MIDBRAIN

The midbrain (mesencephalon) is located between the pons and diencephalon. The cerebral aqueduct, a narrow channel that connects the third and fourth ventricles, passes through the midbrain. The inferior colliculi and superior colliculi are found on the dorsal aspect of the midbrain above the cerebral aqueduct. The inferior colliculus processes auditory information received bilaterally from the cochlear nuclei by axon fibers of the lateral lemniscus. The superior colliculi help direct movements of both eyes in gaze. The pretectal region is located just beneath the superior colliculi and in front of the oculomotor complex. This area contains interneurons involved in the pupillary light reflex. The massive cerebral peduncles extend ventrally from the midbrain. The cerebral peduncles contain corticospinal and corticobulbar fibers. The interpeduncular fossa is the space between the cerebral peduncles.

The substantia nigra is the largest nucleus of the midbrain. It appears black to dark brown in the freshly cut brain because nigral cells contain melanin pigments. Neurons in the substantia nigra utilize Dopamine and GABA as neurotransmitters.

The medial lemniscus and spinothalamic tract and descending hypothalamic fibers course together ventrolateral to the periaqueductal gray.

The MLF continues to be located near the midline, just beneath the cerebral aqueduct.

The mesencephalic nuclei of the trigeminal nerve are located on either side of the central gray.

Cranial Nerve Nuclei

The trochlear nucleus is located just beneath the periaqueductal gray near the midline between the superior and inferior colliculi. The oculomotor nucleus and the nucleus of Edinger-Westphal are found just beneath the periaqueductal gray near the midline at the level of the superior colliculi.

Two cranial nerves emerge from the midbrain: the oculomotor (CN III) and the trochlear (CN IV) nerves.

The **oculomotor nerve** arises from the oculomotor nucleus and exits ventrally from the midbrain in the interpeduncular fossa. CN III also contains preganglionic parasympathetic axons that arise from the nucleus of Edinger-Westphal, which lies adjacent to the oculomotor nucleus.

Axons of the **trochlear nerve** decussate in the superior medullary velum and exit the brain stem near the posterior midline just inferior to the inferior colliculi.

Corticobulbar (Corticonuclear) Innervation of Cranial Nerve Nuclei

Corticobulbar fibers serve as the source of upper motoneuron innervation of lower motoneurons in cranial nerve nuclei (Figure IV-5-4). Corticobulbar fibers arise in the motor cortex and influence lower motoneurons in all brain stem nuclei that innervate skeletal muscles. This includes:

- Muscles of mastication (CN V)
- Muscles of facial expression (CN VII) – (partially bilateral)
- Palate, pharynx, and larynx (CN X)
- Tongue (CN XII)
- Sternocleidomastoid and trapezius muscles (CN XI)

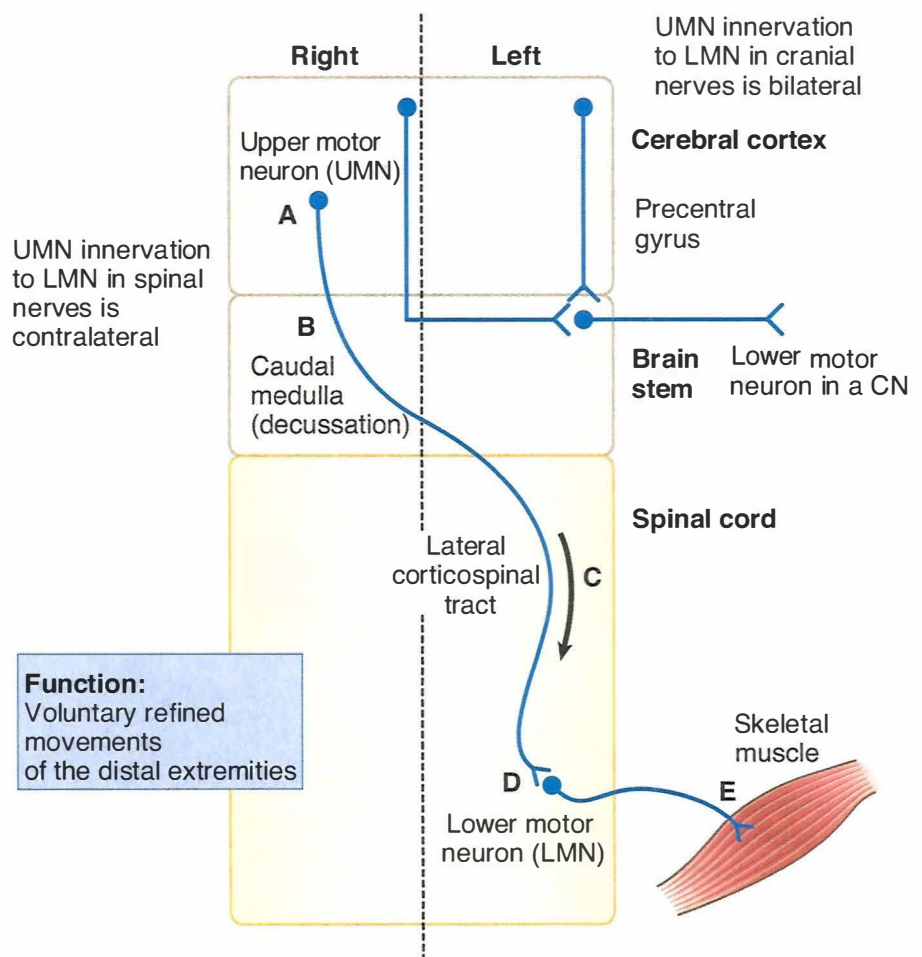

Figure IV-5-4. Upper Motor Neuron Innervation of Spinal Nerves and Cranial Nerves

The corticobulbar innervation of cranial nerve lower motoneurons is predominantly bilateral, in that each lower motoneuron in a cranial nerve nucleus receives input from corticobulbar axons arising from both the right and the left cerebral cortex. The major exception is that only some of the LMNs of the facial nerve (CN VII) receive a bilateral innervation.

Clinical Correlate

Facial Paralysis

The upper motoneuron innervation of lower motoneurons in the facial motor nucleus is different and clinically significant. Like most cranial nerve lower motoneurons, the corticobulbar innervation of facial motoneurons to muscles of the upper face (which wrinkle the forehead and shut the eyes) is bilateral. The corticobulbar innervation of facial motoneurons to muscles of the mouth, however, is contralateral only. Clinically, this means that one can differentiate between a lesion of the seventh nerve and a lesion of the corticobulbar fibers to the facial motor nucleus.

A facial nerve lesion (as in **Bell Palsy**) will result in a complete ipsilateral paralysis of muscles of facial expression, including an inability to wrinkle the forehead or shut the eyes and a drooping of the corner of the mouth. A corticobulbar lesion will result in only a drooping of the corner of the mouth on the contralateral side of the face and no other facial motor deficits. Generally, no other cranial deficits will be seen with corticobulbar lesions because virtually every other cranial nerve nucleus is bilaterally innervated. In some individuals, the hypoglossal nucleus may receive mainly contralateral corticobulbar innervation. If these corticobulbar fibers are lesioned, the tongue muscles undergo transient weakness without atrophy or fasciculations and may deviate away from the injured corticobulbar fibers. If, for example, the lesion is in corticobulbar fibers on the left, there is transient weakness of the right tongue muscles, causing a deviation of the tongue toward the right side upon protrusion.

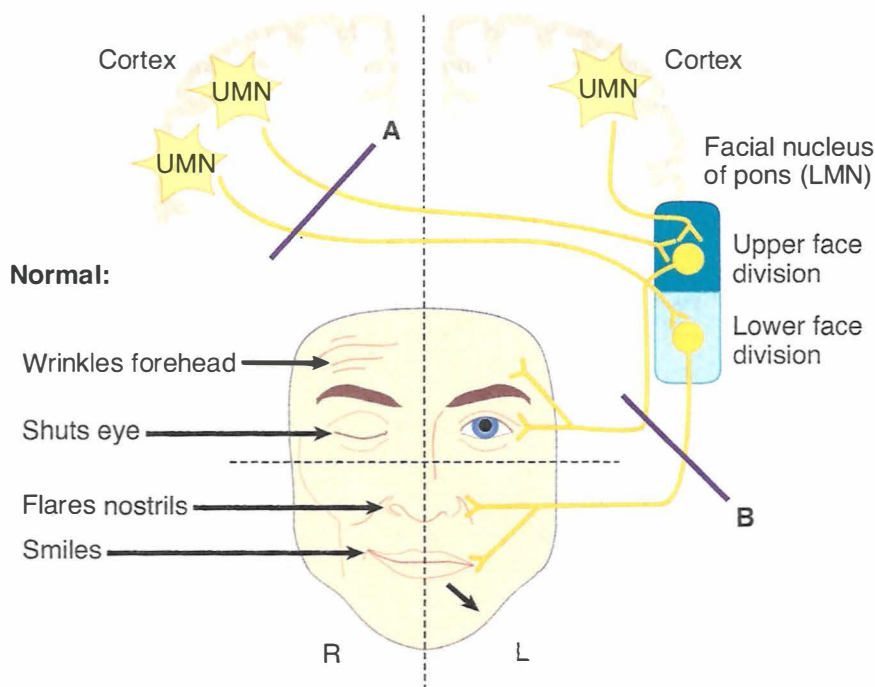

Figure IV-5-5. Corticobulbar Innervation of the Facial Motor Nucleus

Clinical Correlate

Lesion A: left lower face weakness

Lesion B: complete left face weakness

Abbreviations

UMN = upper motoneuron

LMN = lower motoneuron

COMPONENTS OF THE EAR, AUDITORY, AND VESTIBULAR SYSTEMS

Each ear consists of 3 components: 2 air-filled spaces, the external ear and the middle ear; and the fluid-filled spaces of the inner ear (Figures IV-5-6 and IV-5-7).

The external ear includes the pinna and the external auditory meatus, which extends to the tympanic membrane. Sound waves travel through the external auditory canal and cause the tympanic membrane (eardrum) to vibrate. Movement of the eardrum causes vibrations of the ossicles in the middle ear (i.e., the malleus, incus, and stapes). Vibrations of the ossicles are transferred through the oval window and into the inner ear.

The middle ear lies in the temporal bone, where the chain of 3 ossicles connect the tympanic membrane to the oval window. These auditory ossicles amplify the vibrations received by the tympanic membrane and transmit them to the fluid of the inner ear with minimal energy loss. The malleus is inserted in the tympanic membrane, and the stapes is inserted into the membrane of the oval window. Two small skeletal muscles, the tensor tympani and the stapedius, contract to prevent damage to the inner ear when the ear is exposed to loud sounds. The middle-ear cavity communicates with the nasopharynx via the eustachian tube, which allows air pressure to be equalized on both sides of the tympanic membrane.

The inner ear consists of a labyrinth (osseous and membranous) of interconnected sacs (utricle and saccule) and channels (semicircular ducts and the cochlear duct) that contain patches of receptor or hair cells that respond to airborne vibrations or movements of the head. Both the cochlear duct and the sacs and channels of the vestibular labyrinth are filled with endolymph, which bathes the hairs of the hair cells. Endolymph is unique because it has the inorganic ionic composition of an intracellular fluid but it lies in an extracellular space. The intracellular ionic composition of endolymph is important for the function of hair cells. Perilymph, ionically like a typical extracellular fluid, lies outside the endolymph-filled labyrinth (Figure IV-5-7).

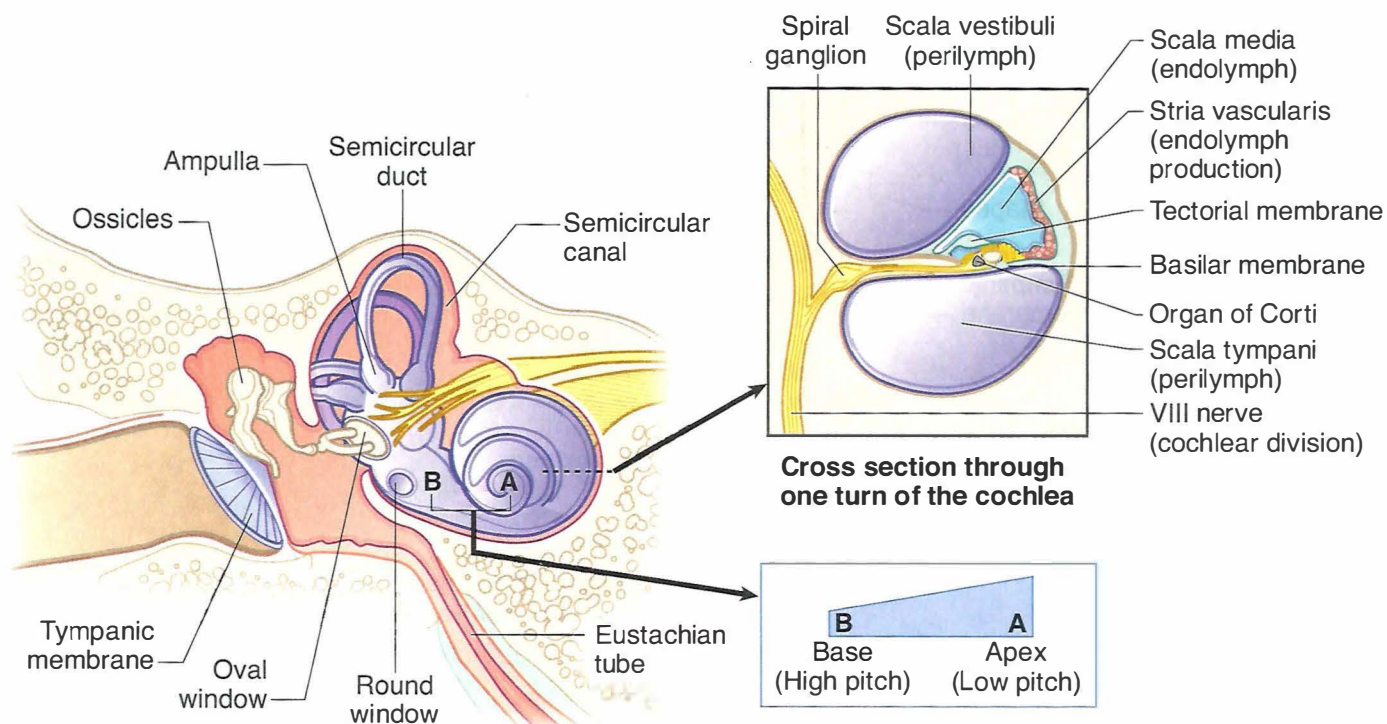

Figure IV-5-6. Structures of the Inner Ear

Clinical Correlate

Middle-ear diseases (otitis media, otosclerosis) result in a conductive hearing loss because of a reduction in amplification provided by the ossicles.

Lesions of the facial nerve in the brain stem or temporal bone (Bell palsy) may result in hyperacusis, an increased sensitivity to loud sounds.

Clinical Correlate

Presbycusis results from a loss of hair cells at the base of the cochlea.

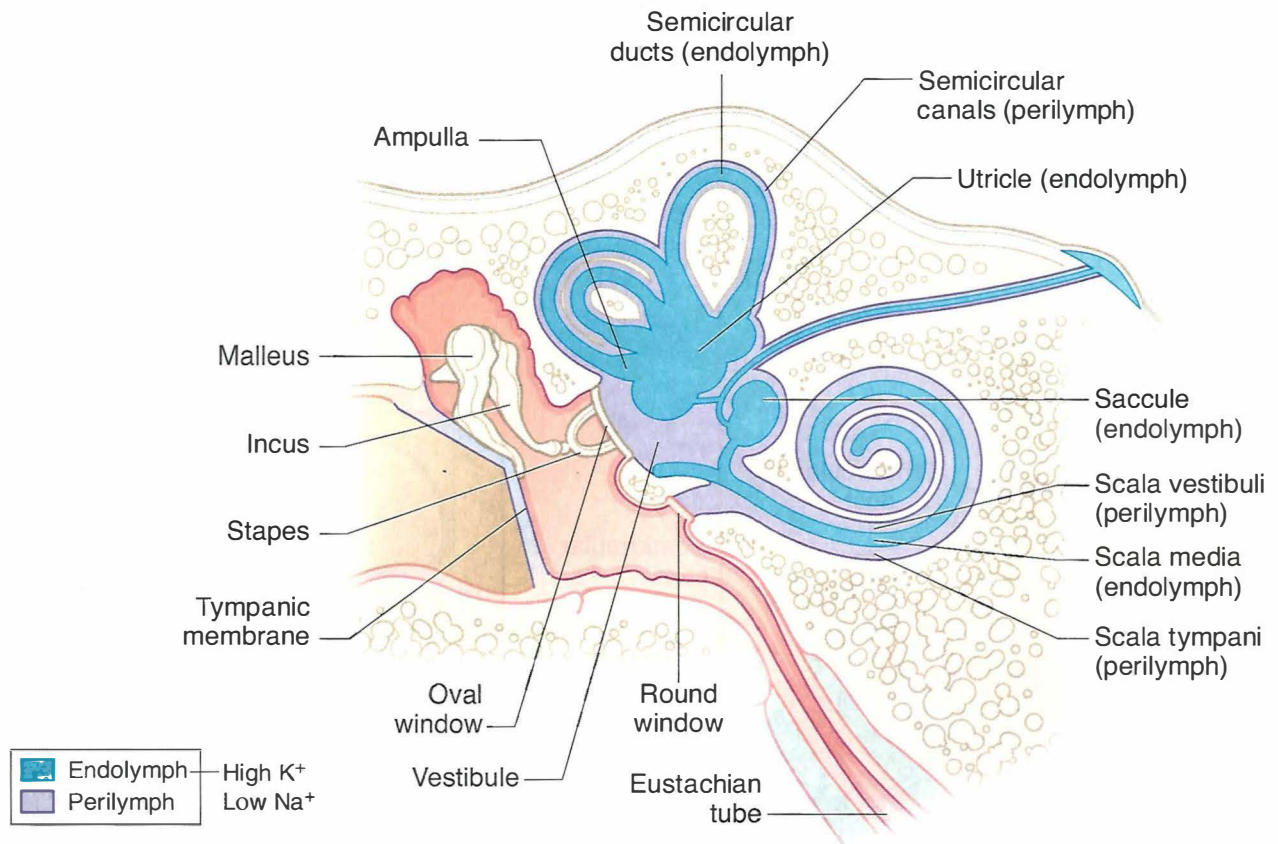

Figure IV-5-7. Distribution of Endolymph and Perilymph in Inner Ear

Clinical Correlate

Sensorineural hearing loss:
air conduction > bone conduction

Conductive hearing loss:
bone conduction > air conduction

Auditory System

Cochlear duct

The cochlear duct is the auditory receptor of the inner ear. It contains hair cells, which respond to airborne vibrations transmitted by the ossicles to the oval window. The cochlear duct coils 2 and a quarter turns within the bony cochlea and contains hair cells situated on an elongated, highly flexible, basilar membrane. High-frequency sound waves cause maximum displacement of the basilar membrane and stimulation of hair cells at the base of the cochlea, whereas low-frequency sounds maximally stimulate hair cells at the apex of the cochlea.

Spiral ganglion

The spiral ganglion contains cell bodies whose peripheral axons innervate auditory hair cells of the organ of Corti. The central axons from these bipolar cells form the cochlear part of the eighth cranial nerve. All of the axons in the cochlear part of the eighth nerve enter the pontomedullary junction and synapse in the ventral and dorsal cochlear nuclei. Axons of cells in the ventral cochlear nuclei bilaterally innervate the superior olivary nuclei in the pons. The superior olivary nuclei are the first auditory nuclei to receive binaural input and use the binaural input to localize sound sources. The lateral lemniscus carries auditory input from the cochlear nuclei and the superior olivary nuclei to the inferior colliculus in the midbrain. Each lateral lemniscus carries information derived from both ears; however, input from the contralateral ear predominates (Figure IV-5-7).

Inferior colliculus

The inferior colliculus sends auditory information to the medial geniculate body (MGB) of the thalamus. From the MGB, the auditory radiation projects to the primary auditory cortex located on the posterior portion of the transverse temporal gyrus (Heschl's gyrus; Brodmann areas 41 and 42). The adjacent auditory association area makes connections with other parts of the cortex, including Wernicke's area, the cortical area for the comprehension of language.

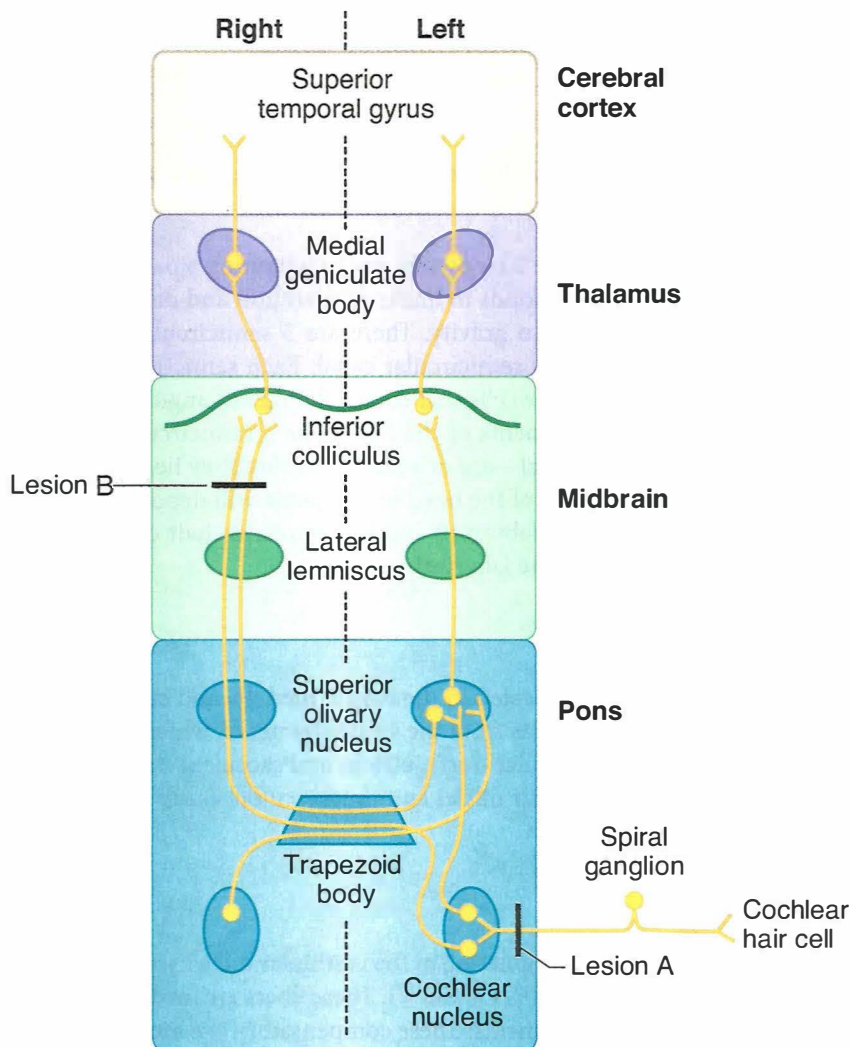

Figure IV-5-8. Auditory System

Clinical Correlate

Lesions Causing Hearing Loss

Lesions of the cochlear part of the eighth nerve or cochlear nuclei inside the brain stem at the pontomedullary junction result in a profound unilateral sensorineural hearing loss (A). All other lesions to auditory structures in the brain stem, thalamus, or cortex result in a bilateral suppression of hearing and a decreased ability to localize a sound source (B). If a patient presents with a significant hearing loss in one ear, the lesion is most likely in the middle ear, inner ear, eighth nerve, or cochlear nuclei, and not at higher levels of the auditory system.

Hearing Loss

Conductive: passage of sound waves through external or middle ear is interrupted.
Causes: obstruction, otosclerosis, otitis media

Sensorineural: damage to cochlea, CN VIII, or central auditory connections

Auditory Tests

Weber test: place tuning fork on vertex of skull. If **unilateral conductive loss** → vibration is louder in affected ear; if **unilateral sensorineural loss** → vibration is louder in normal ear.

Rinne test: place tuning fork on mastoid process (bone conduction) until vibration is not heard, then place fork in front of ear (air conduction). If **unilateral conductive loss** → no air conduction after bone conduction is gone; if **unilateral sensorineural loss** → air conduction present after bone conduction is gone.

Vestibular System

Sensory receptors

The vestibular system contains 2 kinds of sensory receptors, one kind in the utricle and the saccule and the other in the semicircular ducts.

The utricle and the saccule are 2 large sacs, each containing a patch of hair cells in a macula. Each macula responds to linear acceleration and detects positional changes in the head relative to gravity. There are 3 semicircular ducts in the inner ear, each lying in a bony semicircular canal. Each semicircular duct contains an ampullary crest of hair cells that detect changes in angular acceleration resulting from circular movements of the head. The 3 semicircular ducts—anterior, posterior, and horizontal—are oriented such that they lie in the 3 planes of space. Circular movements of the head in any plane will depolarize hair cells in a semicircular duct in one labyrinth and hyperpolarize hair cells in the corresponding duct in the opposite labyrinth.

Vestibular nuclei

There are 4 vestibular nuclei located in the rostral medulla and caudal pons. The vestibular nuclei receive afferents from the vestibular nerve, which innervates receptors located in the semicircular ducts, utricle, and saccule. Primary vestibular fibers terminate in the vestibular nuclei and the flocculonodular lobe of the cerebellum.

Vestibular fibers

Secondary vestibular fibers, originating in the vestibular nuclei, join the MLF and supply the motor nuclei of CN III, IV, and VI. These fibers are involved in the production of conjugate eye movements. These compensatory eye movements represent the efferent limb of the vestibulo-ocular reflex, which enables the eye to remain focused on a stationary target during movement of the head or neck. Most of our understanding of the vestibulo-ocular reflex is based on horizontal head turning and a corresponding horizontal movement of the eyes in the direction opposite to that of head turning. For example, when the head turns horizontally to the right, both eyes will move to the left using the following vestibulo-ocular structures. Head turning to the right stimulates hair cells in the right semicircular ducts. The right eighth nerve increases its firing rate to the right vestibular nuclei. These nuclei then send axons by way of the MLF to the right oculomotor nucleus and to the left abducens nucleus. The right oculomotor nerve to the right medial rectus adducts the right eye, and the left abducens nerve to the left lateral rectus abducts the left eye. The net effect of stimulating these nuclei is that both eyes will look to the left.

Vestibular System (VIII)

Three semicircular ducts respond to **angular acceleration and deceleration** of the head. The **utricle** and **sacculus** respond to **linear acceleration** and the pull of **gravity**. There are **4 vestibular nuclei** in the medulla and pons, which receive information from CN VIII. Fibers from the vestibular nuclei join the MLF and supply the motor nuclei of CNs III, IV, and VI, thereby regulating conjugate eye movements. Vestibular nuclei also receive and send information to the **flocculonodular lobe** of the cerebellum.

Vestibulo-Ocular Reflex

In A Nutshell

Vestibular Functions:

Equilibrium

Posture

VOR

Clinical Correlate

A lesion of the vestibular nuclei or nerve (in this example, on the left) produces a vestibular nystagmus with a slow deviation of the eyes toward the lesion and a fast correction back to the right.

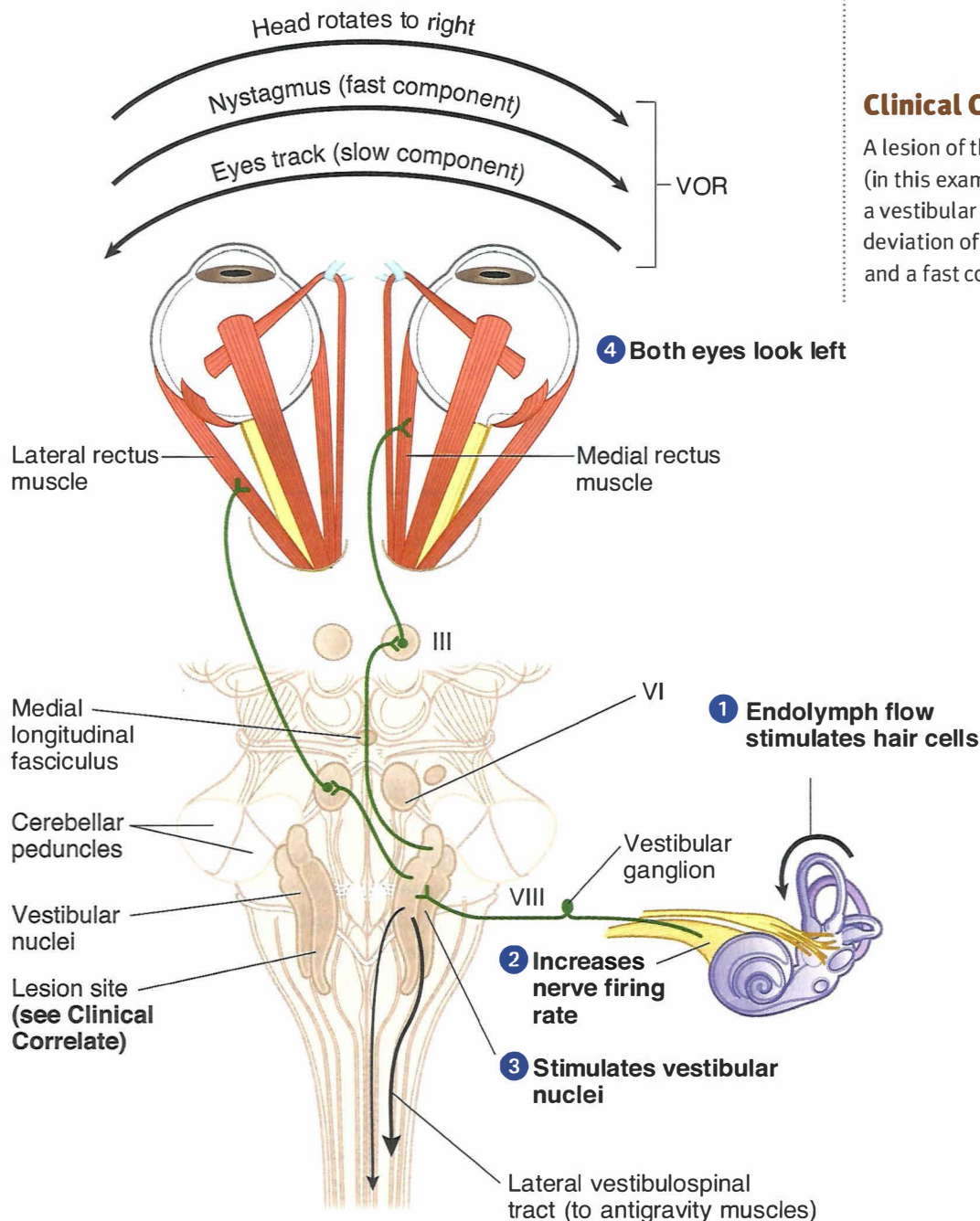

Figure IV-5-9. Vestibulo-Ocular Reflex (VOR)

Clinical Correlate

Vertigo: the perception of rotation. Usually severe in peripheral disease and mild in brain-stem disease. Chronic vertigo suggests a central lesion.

Ménière disease: characterized by abrupt, recurrent attacks of vertigo lasting minutes to hours; accompanied by deafness or tinnitus and is usually in one ear. Nausea and vomiting may occur. Due to distention of fluid spaces in the cochlear and vestibular parts of the labyrinth.

Caloric Test

This stimulates the horizontal semicircular ducts; can be used as a test of brain-stem function in unconscious patients.

Normal results:

- **Cold water** irrigation of ear → nystagmus to opposite side
- **Warm water** irrigation of ear → nystagmus to same side
- **COWS:** cold opposite, warm same

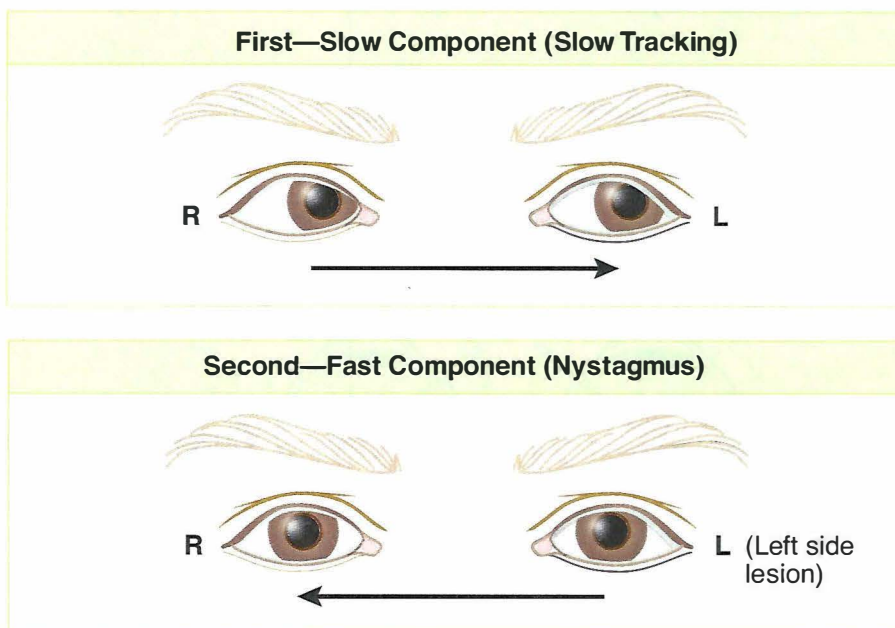

Figure IV-5-10. Vestibular System

Clinical Correlate

Vestibular dysfunction may result from either peripheral or central lesions.

Vertigo may result from a lesion of either the peripheral (end organ, nerve) or central (nuclear, brain-stem pathways) vestibular structures. Vertigo refers to the perception of rotation, which may involve either the subject or the external space. The vertigo is usually severe in peripheral disease and mild in brain-stem disease. Chronic vertigo (i.e., persisting longer than 2–3 weeks) strongly suggests a central lesion. Vertigo may also be caused by a variety of drugs, including anticonvulsants, aspirin, alcohol, and certain sedatives and antibiotics.

Ménière disease is characterized by abrupt, recurrent attacks of vertigo lasting minutes to hours accompanied by tinnitus or deafness and usually involving only one ear. Nausea and vomiting and a sensation of fullness or pressure in the ear also are common during the acute episode. The attacks are often severe, and the patient may be unable to stand. The disease usually occurs in middle age and results from distention of the fluid spaces in the cochlear and vestibular parts of the labyrinth.

Eye Movement Control Systems

For the eyes to move together (**conjugate gaze**), the oculomotor nuclei and abducens nuclei are interconnected by the **medial longitudinal fasciculus (MLF)**.

Horizontal gaze is controlled by 2 gaze centers:

1. **Frontal eye field** (contralateral gaze)
2. **PPRF** (paramedian pontine reticular formation, ipsilateral gaze)

Nystagmus

Nystagmus refers to rhythmic oscillations of the eyes slowly to one side followed by a rapid reflex movement in the opposite direction. Nystagmus is defined by the direction of the rapid reflex movement or the fast phase. It is usually horizontal, although rotatory or vertical nystagmus may also occur.

Unilateral vestibular nerve or vestibular nucleus lesions may result in a vestibular nystagmus. In a pathologic vestibular nystagmus, the initial slow phase is the response to the pathology, and the fast phase is the correction attempt made by the cortex in response to the pathology. Consider this example: if the left vestibular nerve or nuclei are lesioned, because of the loss of balance between the 2 sides, the right vestibular nuclei are unopposed and act as if they have been stimulated, causing both eyes to look slowly to the left. This is the slow phase of a pathologic vestibular nystagmus. Because the head did not move, the cortex responds by moving both eyes quickly back to the right, the direction of the fast phase of the nystagmus.

Tests for Nystagmus

The integrity of the vestibulo-ocular reflex can be an indicator of brain-stem integrity in comatose patients. To test this reflex, a vestibular nystagmus is induced by performing a **caloric test** in which an examiner introduces warm or cool water into an external auditory meatus. Warm water introduced into the external ear stimulates the horizontal semicircular duct and causes the eyes to move slowly in the opposite direction. Because the head did not turn, the eyes are moved quickly back by the cortex (if intact) toward the same ear where the warm water was introduced, producing a fast phase of nystagmus to the same side. Introduction of cool water into the external ear mimics a lesion; the horizontal duct activity is inhibited on the cool water side, and the opposite vestibular complex moves the eyes slowly toward the cool-water ear. The corrective or fast phase of the nystagmus moves the eyes quickly away from the ear where the cool water was introduced. A mnemonic which summarizes the direction of the fast phase of vestibular nystagmus in a caloric test toward the warm-water side and away from the cool-water side is COWS; cool, opposite; warm, same.

HORIZONTAL CONJUGATE GAZE

The eyeballs move together in conjugate gaze. The ocular muscles function to move and position both eyes as a unit so that an image falls on a corresponding spot on the retina of each eye. The slightest weakness in the movements of one eye causes diplopia, the presence of a double image, indicating that the image has been shifted to a different position on the retina of the affected side. Although gaze in all planes is possible, the muscles and cranial nerves involved in horizontal conjugate gaze, or abduction and adduction of both eyes together, are the most important eye movements (Figure IV-5-11).

Abduction of each eyeball is performed largely by the lateral rectus muscle, which is innervated by the abducens nerve (CN VI). Adduction of the eyeball is performed by the medial rectus muscle, which is innervated by the oculomotor nerve (CN III). Therefore, for both eyes to look to the right in horizontal gaze, the right abducens nerve and the right lateral rectus muscle must be active to abduct the right eye, and the left oculomotor nerve and the left medial rectus muscle must be active to adduct the left eye. The net effect is that both eyes will look to the right.

In the brain stem, the abducens nucleus (CN VI) and the oculomotor nucleus (CN III) are situated close to the midline just beneath the fourth ventricle or the cerebral aqueduct, in the pons and midbrain. These nuclei are interconnected by the fibers in the MLF. It is the fibers in the MLF that permit conjugate gaze, either when the target moves or when the head moves, through their interconnections to gaze centers and the vestibular system.

Control of Horizontal Gaze

Horizontal gaze is controlled by 2 interconnected gaze centers. One control center is in the frontal lobe, the frontal eye field (Brodmann area 8). This area acts as a center for **contralateral** horizontal gaze. In the pons is a second gaze center, known as the pontine gaze center or the PPRF, the paramedian pontine reticular formation. This is a center for **ipsilateral** horizontal gaze. When activated by neurons in the frontal eye field, the pontine gaze center neurons send axons to synapse with cell bodies in the abducens nucleus, which is actually contained within the pontine gaze center. The pontine gaze center also sends axons that cross immediately and course in the contralateral MLF to reach the contralateral oculomotor nucleus. The net effect of stimulation of the left frontal eye field, therefore, is activation of the pontine gaze center on the right and a saccadic horizontal eye movement of both eyes to the right. Horizontal gaze to the right results from activation of the right abducens nucleus and the left oculomotor nucleus by fibers in the MLF.

Lesions in the MLF result in an internuclear ophthalmoplegia in which there is an inability to adduct one eye on attempted gaze to the opposite side. For example, a lesion in the right MLF results in an inability to adduct the right eye on an attempted gaze to the left. The left eye abducts normally but exhibits a nystagmus. If the MLF is lesioned bilaterally (as might be the case in multiple sclerosis), neither eye adducts on attempted gaze (Figures IV-5-11 and IV-5-12), and the abducting eye exhibits a nystagmus.



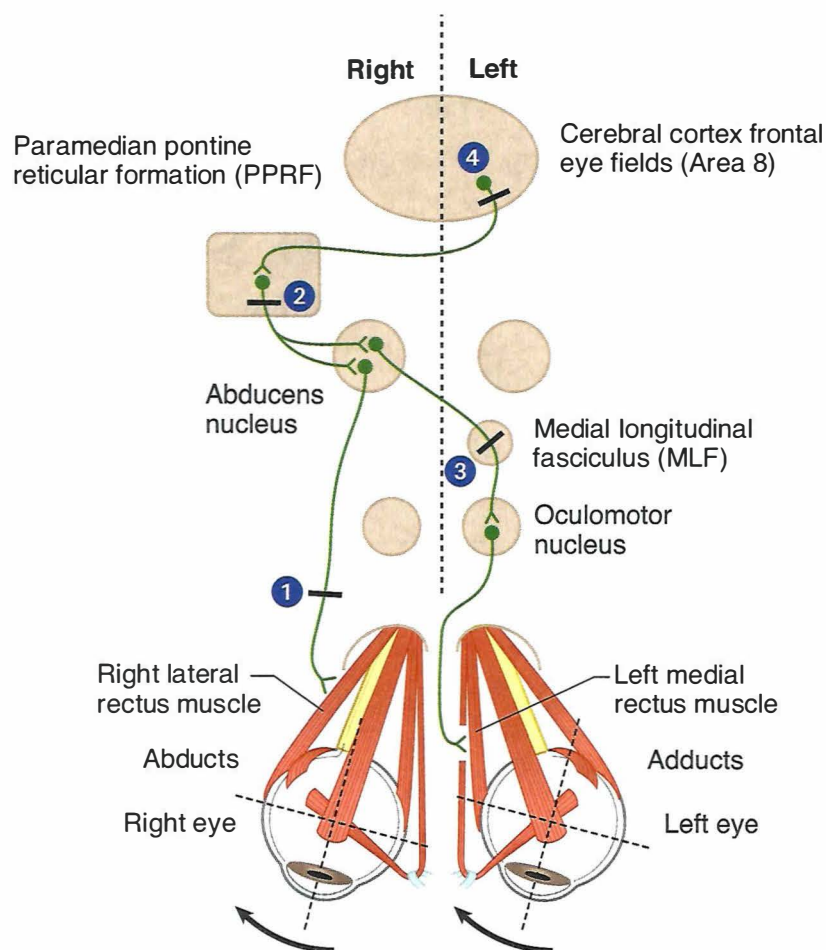

Lesion sites are indicated by 1–4.

Figure IV-5-11. Voluntary Horizontal Conjugate Gaze

Table IV-5-2. Clinical Correlate

Lesion Examples	Symptoms
1. Right CN VI	Right eye cannot look right
2. Right PPRF	Neither eye can look right
3. Left MLF	Internuclear ophthalmoplegia (INO) Left eye cannot look right; convergence is intact (this is how to distinguish an INO from an oculomotor lesion); right eye has nystagmus; seen in multiple sclerosis
4. Left frontal eye field	Neither eye can look right; but slow drift to left

Abbreviations: MLF, medial longitudinal fasciculus; PPRF, paramedian pontine reticular formation

Clinical Correlate

The abducens nucleus is coexistent with the PPRF, the center for ipsilateral horizontal gaze. Lesions result in an inability to look to the lesion side, and may include a complete ipsilateral facial paralysis because the VIIth nerve fibers loop over the CN VI nucleus.

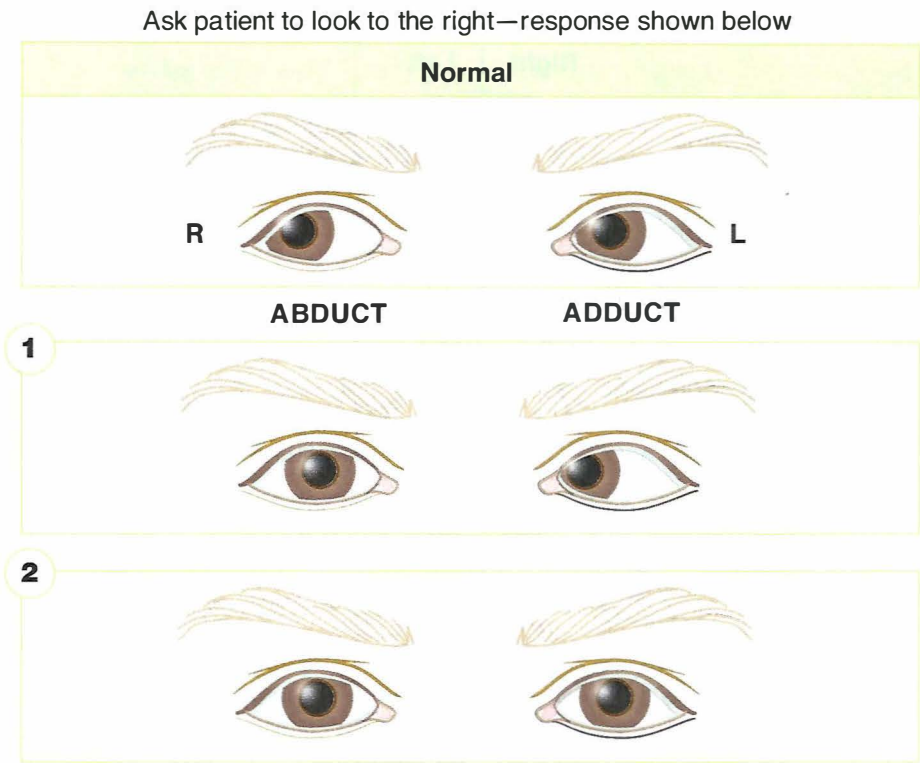

Figure IV-5-12. Normal and Abnormal Horizontal Gaze

Table IV-5-3. Normal/Abnormal Responses to Horizontal Conjugate Gaze: Part 1

Lesion Location	Symptoms (Results)
Right Abducens nerve, #1	Right eye cannot look right (abduct)
Right Abducens nucleus, #2	Neither eye can look right (lateral gaze paralysis)—may be slow drift left and complete right facial paralysis

Ask patient to look to the right—response shown below

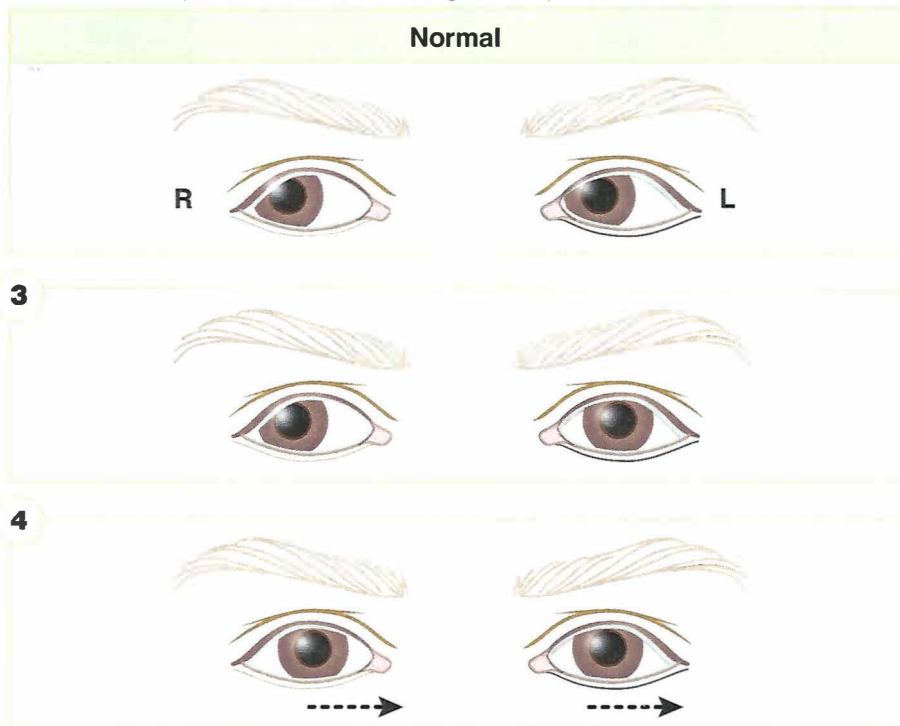

Figure IV-5-13. Normal and Abnormal Horizontal Gaze

Table IV-5-4. Normal/Abnormal Responses to Horizontal Gaze: Part 2

Lesion Location	Symptoms (Results)
Left MLF, #3 Internuclear ophthalmoplegia	Left eye cannot look right; convergence intact; right eye exhibits nystagmus
Left cerebral cortex, #4	Neither eye can look right: but slow drift to left; may be seen with right lower face weakness and right upper limb weakness

Abbreviation: MLF, medial longitudinal fasciculus

BLOOD SUPPLY TO THE BRAIN STEM

Vertebral Artery

This artery is a branch of the subclavian that ascends through the foramina of the transverse processes of the upper 6 cervical vertebrae. It enters the posterior fossa by passing through the foramen magnum. The vertebral arteries continue up the ventral surface of the medulla and, at the caudal border of the pons, join to form the basilar artery (Figure IV-5-14).

AICA: anterior inferior cerebellar artery

PICA: posterior inferior cerebellar artery



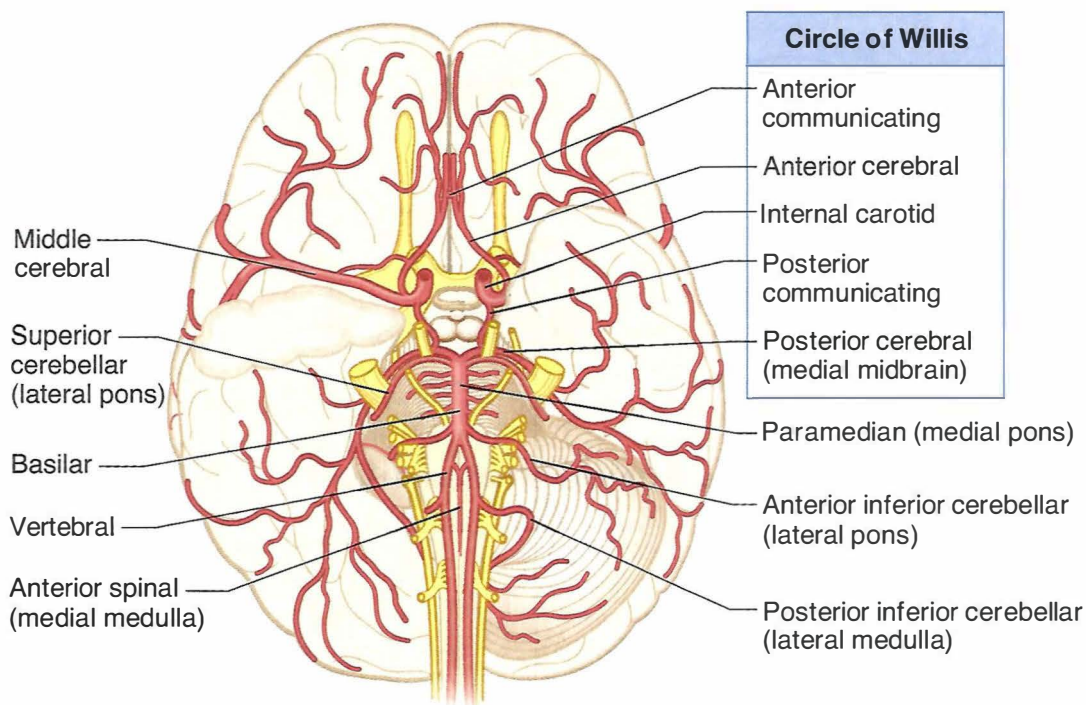

In A Nutshell Brain stem:

Vertebral Artery:

1. ASA
2. PICA

Basilar:

1. AICA
2. Paramedian
3. Superior cerebellar
4. Posterior cerebral

Figure IV-5-14. Arterial Supply of the Brain

Branches of the vertebral artery include: the anterior spinal artery, which supplies the ventrolateral two-thirds of the cervical spinal cord and the ventromedial part of the medulla; and the posterior inferior cerebellar artery (PICA), which supplies the cerebellum and the dorsolateral part of the medulla.

Basilar Artery

The basilar artery is formed by the joining of the 2 vertebral arteries at the ponto-medullary junction. It ascends along the ventral midline of the pons and terminates near the rostral border of the pons by dividing into the 2 posterior cerebral arteries. Branches include the anterior inferior cerebellar arteries (AICA) and the paramedian arteries.

Branches of the basilar artery include: the labyrinthine artery, which follows the course of the eighth cranial nerve and supplies the inner ear; the anterior inferior cerebellar artery, which supplies part of the pons and the anterior and inferior regions of the cerebellum; the superior cerebellar artery, which supplies part of the rostral pons and the superior region of the cerebellum; and pontine branches, which supply much of the pons via paramedian and circumferential vessels.

At the rostral end of the midbrain, the basilar artery divides into a pair of posterior cerebral arteries. Paramedian and circumferential branches of the posterior cerebral artery supply the midbrain.

BRAIN-STEM LESIONS

There are 2 keys to localizing brain-stem lesions. First, it is uncommon to injure parts of the brain stem without involving one or more cranial nerves. The cranial nerve signs will localize the lesion to the midbrain (CN III or IV), upper pons (CN V), lower pons (CN VI, VII, or VIII), or upper medulla (CN IX, X, or XII). Second, if the lesion is in the brain stem, the cranial nerve deficits will be seen with a lesion to one or more of the descending or ascending long tracts (corticospinal, medial lemniscus, spinothalamic, descending hypothalamic fibers). Lesions in the brain stem to any of the long tracts except for the descending hypothalamic fibers will result in a contralateral deficit. A unilateral lesion to the descending hypothalamic fibers that results in Horner syndrome is always seen ipsilateral to the side of the lesion.

Medial Medullary Syndrome

Medial medullary syndrome is most frequently the result of occlusion of the vertebral artery or the anterior spinal artery (Figure IV-5-15). Medial medullary syndrome presents with a lesion of the hypoglossal nerve as the cranial nerve sign and lesions to both the medial lemniscus and the corticospinal tract. Corticospinal tract lesions produce contralateral spastic hemiparesis of both limbs.

Medial lemniscus lesions produce a contralateral deficit of proprioception and touch, pressure, and vibratory sensations in the limbs and body.

Lesions of the hypoglossal nerve in the medulla produce an ipsilateral paralysis of half the tongue with atrophy. Upon protrusion, the tongue deviates toward the side of the lesion.

Medulla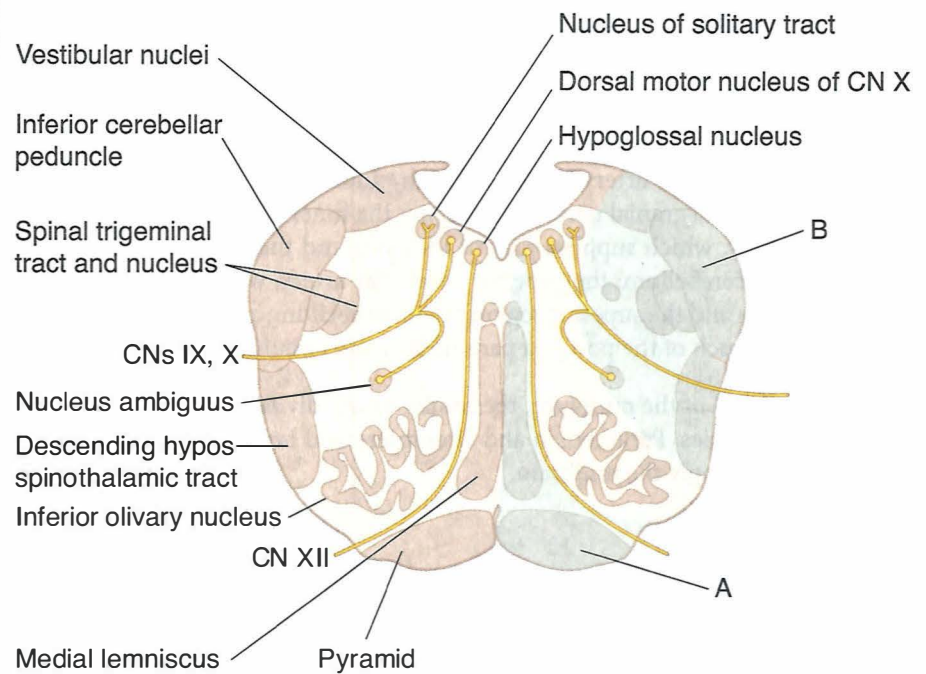 **Figure IV-5-15. Medulla Lesions****Medial Medullary Syndrome A**

Anterior Spinal Artery

- **Pyramid:** contralateral spastic paresis
- **Medial lemniscus:** contralateral loss of tactile, vibration, conscious proprioception
- **XII nucleus/fibers:** ipsilateral flaccid paralysis of tongue with tongue deviation on protrusion to lesion side.

Lateral Medullary Syndrome B

PICA, Wallenberg Syndrome

- **Inferior cerebellar peduncle:** ipsilateral limb ataxia
- **Vestibular nuclei:** vertigo, nausea/vomiting, nystagmus (away from lesion)
- **Nucleus ambiguus (CN IX, X):** ipsilateral paralysis of larynx, pharynx, palate → dysarthria, dysphagia, loss of gag reflex
- **Spinal V:** ipsilateral pain/temperature loss (face)
- **Spinothalamic tract:** Contralateral pain/temperature loss (body)
- **Descending hypothalamics:** ipsilateral Horner syndrome

Lateral Medullary (Wallenberg) Syndrome

Lateral medullary syndrome results from occlusion of the PICA (Figure IV-5-15).

The cranial nerves or nuclei involved in the lesion are the vestibular or the cochlear parts of CN VIII, the glossopharyngeal and the vagus nerves, and the spinal nucleus or tract of V. The long tracts involved are the spinothalamic tract and the descending hypothalamic fibers.

Spinothalamic tract lesions produce a pain and temperature sensation deficit in the contralateral limbs and body.

Lesions of descending hypothalamic fibers produce an ipsilateral Horner syndrome (i.e., miosis, ptosis, and anhidrosis).

Lesions of the vestibular nuclei and pathways may produce nystagmus, vertigo, nausea, and vomiting. If there is a vestibular nystagmus, the fast component will be away from the side of the lesion.

Lesions of the vagus nerves exiting the medulla may produce dysphagia (difficulty in swallowing) or hoarseness. The palate will droop on the affected side, and the uvula will deviate away from the side of the lesion.

Lesions of the glossopharyngeal nerve result in a diminished or absent gag reflex.

Lesions of the spinal tract and nucleus of the trigeminal nerve produce a loss of just pain and temperature sensations on the ipsilateral side of half the face. Touch sensations from the face and the corneal blink reflex will be intact. In lateral medullary syndrome, the pain and temperature losses are alternating; these sensations are lost from the face and scalp ipsilateral to the lesion but are lost from the contralateral limbs and trunk.

Taste sensations may be altered if the solitary nucleus is involved.

Medial Pontine Syndrome

Medial pontine syndrome results from occlusion of paramedian branches of the basilar artery (Figure IV-5-16).

At a minimum, this lesion affects the exiting fibers of the abducens nerve and the corticospinal tract. The medial lemniscus may be affected if the lesion is deeper into the pons, and the facial nerve may be affected if the lesion extends laterally.

The long tract signs will be the same as in medial medullary syndrome, involving the corticospinal and medial lemniscus, but the abducens nerve and the facial nerve lesions localize the lesion to the caudal pons.

Corticospinal tract lesions produce contralateral spastic hemiparesis of both limbs.

Medial lemniscus lesions produce a contralateral deficit of proprioception and touch, pressure, and vibratory sensations in the limbs and body.

Lesions of the abducens nerve exiting the caudal pons produce an internal strabismus of the ipsilateral eye (from paralysis of the lateral rectus). This results in diplopia on attempted lateral gaze to the affected side.

Lesions of the facial nerve exiting the caudal pons produce complete weakness of the muscles of facial expression on the side of the lesion.

Lesions of the facial nerve may also include an alteration of taste from the anterior two-thirds of the tongue, loss of lacrimation (eye dry and red), and loss of the motor limb of the corneal blink reflex.

If a lesion extends dorsally to include the abducens nucleus (which includes the horizontal gaze center in the PPRF), there may be a lateral gaze paralysis in which both eyes are forcefully directed to the side contralateral to the lesion.

Lateral Pontine Syndrome

Lesions of the dorsolateral pons usually result from occlusion of the anterior inferior cerebellar artery (caudal pons) or superior cerebellar artery (rostral pons). The long tracts involved will be the same as in lateral medullary syndrome, the spinothalamic tract and the descending hypothalamic fibers. The cranial nerves involved will be the facial and vestibulocochlear in the caudal pons, the trigeminal nerve in the rostral pons, and the spinal nucleus and tract of V in both lesions (Figure IV-5-17).

Spinothalamic tract lesions produce a pain and temperature sensation deficit in the contralateral limbs and body.

Lesions of descending hypothalamic fibers produce an ipsilateral Horner syndrome (i.e., miosis, ptosis, and anhidrosis).

Lesions of the vestibular nuclei and pathways (caudal pons) produce nystagmus, vertigo, nausea, and vomiting. Again, the fast phase of the nystagmus will be away from the side of the lesion. Lesions of the cochlear nucleus or auditory nerve produce an ipsilateral sensorineural hearing loss.

Lesions of the spinal tract and nucleus of the trigeminal nerve result only in a loss of pain and temperature sensations on the ipsilateral side of half the face.

Lesions of the facial nerve and associated structures produce ipsilateral facial paralysis, loss of taste from the anterior two-thirds of the tongue, loss of lacrimation and salivation, and loss of the corneal reflex.

Lesions of the trigeminal nerve (rostral pons) result in complete anesthesia of the face on the side of the lesion, weakness of muscles of mastication, and deviation of the jaw toward the lesioned side.

Pons

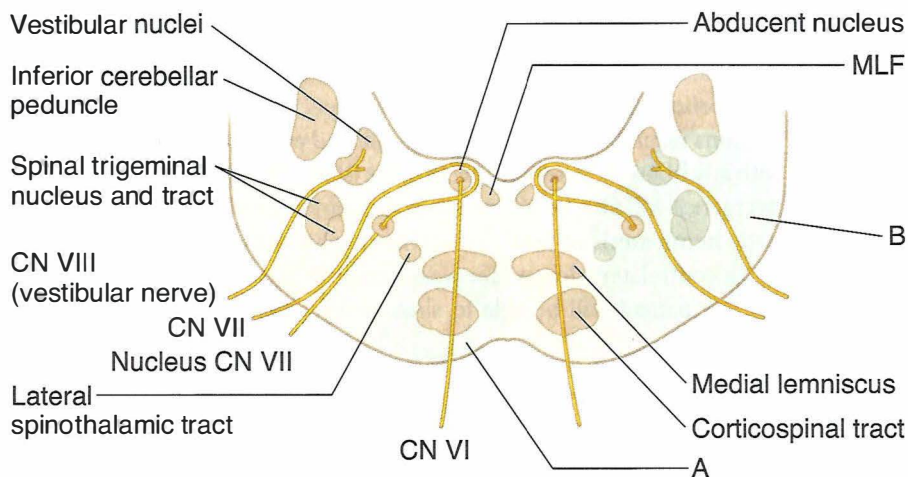

Figure IV-5-16

Medial Pontine Syndrome (A)

Paramedian Branches of Basilar Artery

- **Corticospinal tract:** contralateral spastic hemiparesis
- **Medial lemniscus:** contralateral loss of tactile/position/vibration sensation
- **Fibers of VI:** medial strabismus

Lateral Pontine Syndrome (B)

AICA

- **Middle cerebellar peduncle:** ipsilateral ataxia
- **Vestibular nuclei:** vertigo, nausea and vomiting, nystagmus
- **Facial nucleus and fibers:** ipsilateral facial paralysis; ipsilateral loss of taste (anterior two-thirds of tongue), lacrimation, salivation, and corneal reflex; hyperacusis
- **Spinal trigeminal nucleus/tract:** ipsilateral pain/temperature loss (face)
- **Spinothalamic tract:** contralateral pain/temperature loss (body)
- **Cochlear nucleus/VIII fibers:** ipsilateral hearing loss
- **Descending hypothalamias:** ipsilateral Horner syndrome

Pontocerebellar Angle Syndrome

Pontocerebellar angle syndrome is usually caused by an acoustic neuroma (schwannoma) of CN VIII. This is a slow-growing tumor, which originates from Schwann cells in the vestibular nerve (or less commonly the auditory nerve). As the tumor grows, it exerts pressure on the lateral part of the caudal pons where CN VII emerges and may expand anteriorly to compress the fifth nerve. The cranial nerve deficits seen together localize the lesion to the brain stem, but the absence of long tract signs indicates that the lesion must be outside of the brain stem.

Medial Midbrain (Weber) Syndrome

Medial midbrain (Weber) syndrome results from occlusion of branches of the posterior cerebral artery (Figures IV-5-17).

In medial midbrain syndrome, exiting fibers of CN III are affected, along with corticobulbar and corticospinal fibers in the medial aspect of the cerebral peduncle. Third-nerve lesions result in a ptosis, mydriasis (dilated pupil), and an external strabismus. As with any brain-stem lesion affecting the third cranial nerve, accommodation and convergence will also be affected. Corticospinal tract lesions produce contralateral spastic hemiparesis of both limbs. The involvement of the cortico-bulbar fibers results in a contralateral lower face weakness seen as a drooping of the corner of the mouth. The patient will be able to shut the eye (blink reflex is intact) and wrinkle the forehead.

Midbrain

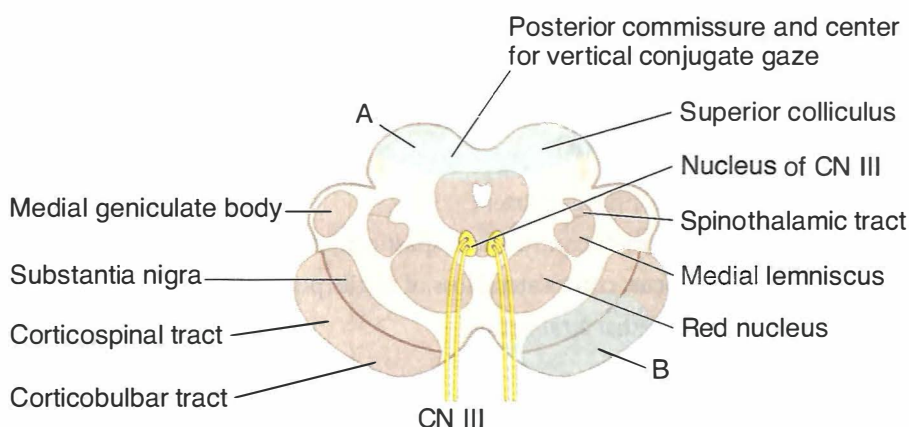

Figure IV-5-17. Midbrain

Dorsal Midbrain (Parinaud) Syndrome (A)

Tumor in Pineal Region

- **Superior colliculus/pretectal area:** paralysis of upward gaze, various pupillary abnormalities
- **Cerebral aqueduct:** noncommunicating hydrocephalus

Medial Midbrain (Weber) Syndrome (B)

Branches of PCA

- **Fibers of III:** ipsilateral oculomotor palsy (lateral strabismus, dilated pupil, ptosis)
- **Corticospinal tract:** contralateral spastic hemiparesis
- **Corticobulbar tract:** contralateral hemiparesis of lower face

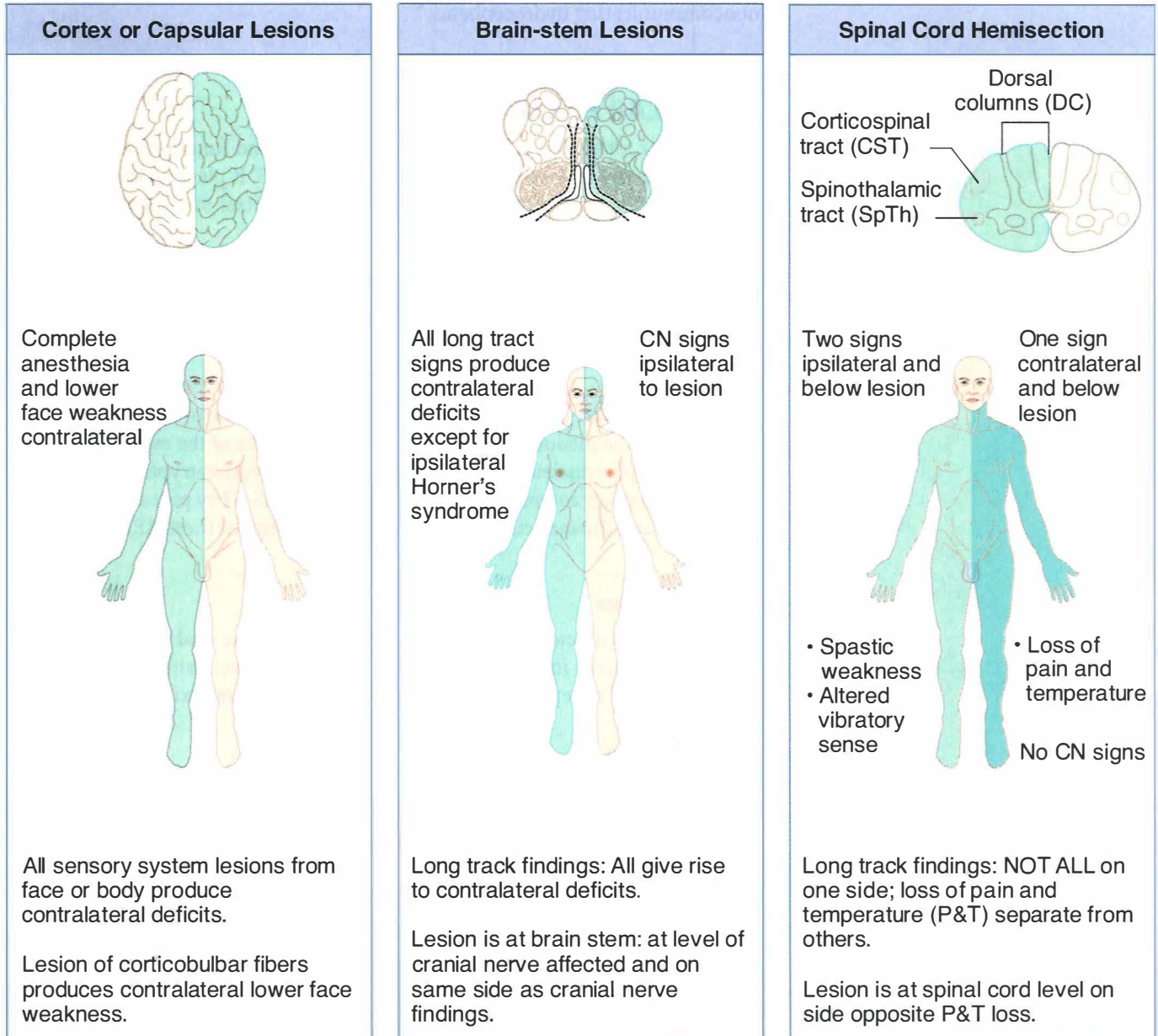

Figure IV-5-18. Strategy for the Study of Lesions

Clinical Correlate

Neurons in both the raphe and locus caeruleus degenerate in Alzheimer disease.

Parinaud Syndrome

Parinaud syndrome usually occurs as a result of a pineal tumor compressing the superior colliculi. The most common sign is paralysis of upward or vertical gaze, combined with bilateral pupillary abnormalities (e.g., slightly dilated pupils, which may show an impaired light or accommodation reaction) and signs of elevated intracranial pressure. Compression of the cerebral aqueduct can result in noncommunicating hydrocephalus.

RETICULAR FORMATION

The reticular formation is located in the brain stem and functions to coordinate and integrate the actions of different parts of the CNS. It plays an important role in the regulation of muscle and reflex activity and control of respiration, cardiovascular responses, behavioral arousal, and sleep.

Reticular Nuclei

Raphe nuclei

The raphe nuclei are a narrow column of cells in the midline of the brain stem, extending from the medulla to the midbrain. Cells in some of the raphe nuclei (e.g., the dorsal raphe nucleus) synthesize serotonin (5-hydroxytryptamine [5-HT]) from L-tryptophan and project to vast areas of the CNS. They play a role in mood, aggression, and the induction of non-rapid eye movement (non-REM) sleep.

Locus caeruleus

Cells in the locus caeruleus synthesize norepinephrine and send projections to most brain areas involved in the control of cortical activation (arousal). Decreased levels of norepinephrine are evident in REM (paradoxical) sleep.

Periaqueductal gray

The periaqueductal (central) gray is a collection of nuclei surrounding the cerebral aqueduct in the midbrain. Opioid receptors are present on many periaqueductal gray cells, the projections from which descend to modulate pain at the level of the dorsal horn of the spinal cord.

Chapter Summary

- The brain stem is divided into 3 major subdivisions—the medulla oblongata, pons, and midbrain. The brain stem contains many descending and ascending tracts, the reticular formation, and the sensory and motor cranial nuclei of CNs III–XII. Cranial nerve nuclei for CN III and IV are located in the midbrain; cranial nerve nuclei for CN V–VIII are located in the pons; and cranial nerve nuclei of IX–XII in the medulla. Most of the motor nuclei are located medially and the sensory nuclei are located more laterally in the brain stem. Normal functions of the cranial nerves and the clinical deficits resulting from lesions of the brain stem are listed in Table IV-5-1. Lesions affecting the 3 long tracts to and from the spinal cord will produce contralateral deficits, but lesions of the motor or sensory cranial nuclei result in ipsilateral findings.
- The motor nuclei of CNs III–VII and IX–XII are lower motor neurons that innervate most of the skeletal muscles of the head. These lower motor neurons are innervated by upper motor neurons (corticobulbar fibers). The cell bodies of the corticobulbar fibers are found primarily in the motor cortex of the frontal lobe. Corticobulbar innervation of lower motor neurons is primarily bilateral from both the right and left cerebral cortex, except for the innervation of the lower facial muscles around the mouth, which are derived only from the contralateral motor cortex. Generally, no cranial deficits will be seen with unilateral corticobulbar lesions, except for drooping of the corner of the mouth contralateral to the side of the lesion.
- CN VIII provides sensory pathways for auditory and vestibular systems. Auditory input depends on the stimulation of hair cells on the organ of Corti due to movement of endolymph within the membranous labyrinth of the inner ear. Axons from the organ of Corti enter the pons via CN VIII and synapse in the cochlear nuclei. From the cochlear nuclei, auditory projections bilaterally ascend the brain stem to the superior olivary nuclei, then via the lateral lemniscus to the inferior colliculus, and then to the medial geniculate body of the thalamus. Final auditory projections connect the thalamus with the primary auditory cortex of both temporal lobes. Thus, each auditory cortex receives input from both ears; however, input from the contralateral ear predominates. Lesions of the inner ear or of the cochlear nuclei in the pons will produce total deafness, whereas other lesions central to the cochlear nuclei will primarily affect the ability to localize sound direction.

(Continued)

Chapter Summary (*Continued*)

- Vestibular functions originate from endolymph movement that depolarizes hair cells in the macula of the utricle and saccule (linear acceleration and positional changes to gravity) and the ampulla of the semicircular ducts (angular acceleration). Input from these receptors project to the vestibular nuclei located in the rostral medulla and caudal pons. From these nuclei, neurons project (1) to the spinal cord via the lateral vestibulospinal tract to innervate the antigravity muscles, (2) to the flocculonodular lobe of the cerebellum, and (3) via the medial longitudinal fasciculus (MLF) to the ipsilateral oculomotor nucleus and the contralateral trochlear nucleus. This latter pathway to the ocular nuclei is the basis of the vestibuloocular reflex that allows horizontal movement of the head in one direction and the eyes moving in the direction opposite to that of head turning. Unilateral lesions of the vestibular nerve or vestibular nuclei may result in pathologic nystagmus. Nystagmus consists of 2 phases: first, a slow phase to the side of the lesion, and then a fast phase away from the side of the lesion. The direction of the fast phase is used to classify the direction of nystagmus. The caloric test is used to test the integrity of the vestibuloocular reflex.
- The eyes move together in horizontal conjugate gaze, which allows a focused image to fall on the same spot on the retina of each eye. Horizontal gaze requires the adduction (medial rectus muscle) and abduction (lateral rectus muscle) of both eyes together. There are 2 control centers for horizontal gaze. The frontal eye fields of the inferior frontal gyrus serves as a center for contralateral gaze, and the paramedian pontine reticular formation (PPRF) serves as a center for ipsilateral gaze. Neurons of the frontal eye fields cross the midline and synapse in the PPRF. This pontine center sends axons that synapse in the ipsilateral abducens nucleus. Other neurons cross the midline and course in the contralateral MLF to innervate the contralateral oculomotor nucleus. Thus, horizontal gaze to the right results from stimulation of the right abducens nucleus to abduct the right eye and the left oculomotor nucleus to adduct the left eye.
- Blood supply to the brain stem is provided by the anterior spinal and posterior inferior cerebellar (PICA) branches of the vertebral artery to the medulla, the paramedian and anterior inferior cerebellar branches of the basilar artery to the pons, and branches of the posterior cerebral artery to the midbrain.
- There are some key strategies for localizing brain-stem lesions. Lesions of cranial nerve nuclei produce ipsilateral findings; thus, looking at the cranial nerve deficits first will often identify the side and level of the brain-stem damage. Lesions of the long tracts from the spinal cord within the brain stem always produce contralateral findings. A unilateral lesion of the descending hypothalamic fibers results in ipsilateral Horner syndrome. Classic lesions of the brain stem include the medial medullary syndrome, lateral medullary (Wallenberg) syndrome, medial pontine syndrome, lateral pontine syndrome, and medial midbrain (Weber) syndrome.

GENERAL FEATURES

The cerebellum is derived from the metencephalon and is located dorsal to the pons and the medulla. The fourth ventricle is found between the cerebellum and the dorsal aspect of the pons. The cerebellum functions in the planning and fine-tuning of skeletal muscle contractions. It performs these tasks by comparing an intended with an actual performance.

The cerebellum consists of a midline vermis and 2 lateral cerebellar hemispheres. The cerebellar cortex consists of multiple parallel folds that are referred to as folia. The cerebellar cortex contains several maps of the skeletal muscles in the body (Figure IV-6-1).

The topographic arrangement of these maps indicates that the vermis controls the axial and proximal musculature of the limbs, the intermediate part of the hemisphere controls distal musculature, and the lateral part of the hemisphere is involved in motor planning.

The flocculonodular lobe is involved in control of balance and eye movements.

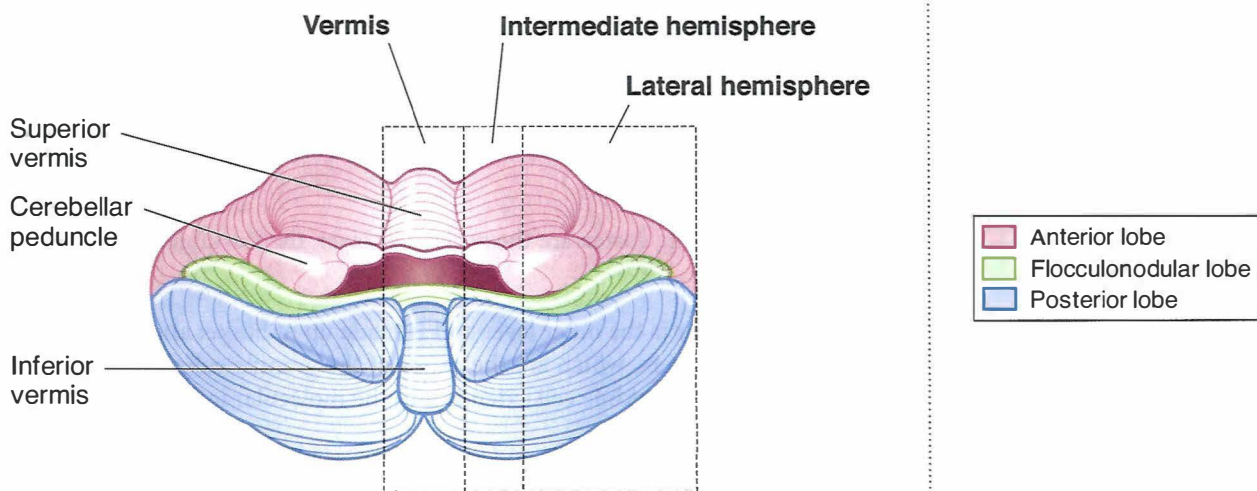

Figure IV-6-1. Cerebellum

Table IV-6-1. Cerebellum

Region	Function	Principle Input
Vermis and intermediate zones	Ongoing motor execution	Spinal cord
Hemisphere (lateral)	Planning/coordination	Cerebral cortex and inferior olivary nucleus
Flocculonodular lobe	Balance and eye movements	Vestibular nuclei (VIII)

Major input to the cerebellum travels in the inferior cerebellar peduncle (ICP) (restiform body) and middle cerebellar peduncle (MCP). Major outflow from the cerebellum travels in the superior cerebellar peduncle (SCP).

Table IV-6-2. Major Afferents to the Cerebellum

Name	Tract	Enter Cerebellum Via	Target and Function
Mossy fibers	Vestibulocerebellar	ICP	Excitatory terminals on granule cells (glutamate)
	Spinocerebellar	ICP and SCP	
	(Cortico) pontocerebellar	MCP (decussate)	
Climbing fibers	Olivocerebellar	ICP (decussate)	Excitatory terminals on Purkinje cells

Abbreviations: ICP, inferior cerebellar peduncle; MCP, middle cerebellar peduncle; SCP, superior cerebellar peduncle

CEREBELLAR CYTOARCHITECTURE

All afferent and efferent projections of the cerebellum traverse the ICP, MCP, or SCP. Most afferent input enters the cerebellum in the ICP and MCP; most efferent outflow leaves in the SCP (Figure IV-6-2 and Table IV-6-2).

Internally, the cerebellum consists of an outer cortex and an internal white matter (medullary substance).

The 3 cell layers of the cortex are the molecular layer, the Purkinje layer, and the granule cell layer.

The **molecular layer** is the outer layer and is made up of basket and stellate cells as well as parallel fibers, which are the axons of the granule cells. The extensive dendritic tree of the Purkinje cell extends into the molecular layer.

The **Purkinje layer** is the middle and most important layer of the cerebellar cortex. All of the inputs to the cerebellum are directed toward influencing the firing of Purkinje cells, and only axons of Purkinje cells leave the cerebellar cortex. A single axon exits from each Purkinje cell and projects to one of the deep cerebellar nuclei or to vestibular nuclei of the brain stem.

The **granule cell layer** is the innermost layer of cerebellar cortex and contains Golgi cells, granule cells, and glomeruli. Each glomerulus is surrounded by a glial capsule and contains a granule cell and axons of Golgi cells, which synapse with granule cells. The granule cell is the only excitatory neuron within the cerebellar cortex. All other neurons in the cerebellar cortex, including Purkinje, Golgi, basket, and stellate cells, are inhibitory.

Table IV-6-3. Cerebellum: Cell Types

Name	Target (Axon Termination)	Transmitter	Function
Purkinje cell	Deep cerebellar nuclei	GABA	Inhibitory*
Granule cell	Purkinje cell	Glutamate	Excitatory
Stellate cell	Purkinje cell	GABA	Inhibitory
Basket cell	Purkinje cell	GABA	Inhibitory
Golgi cell	Granule cell	GABA	Inhibitory

*Purkinje cells are the only outflow from the cerebellar cortex.

The internal white matter contains the deep cerebellar nuclei.

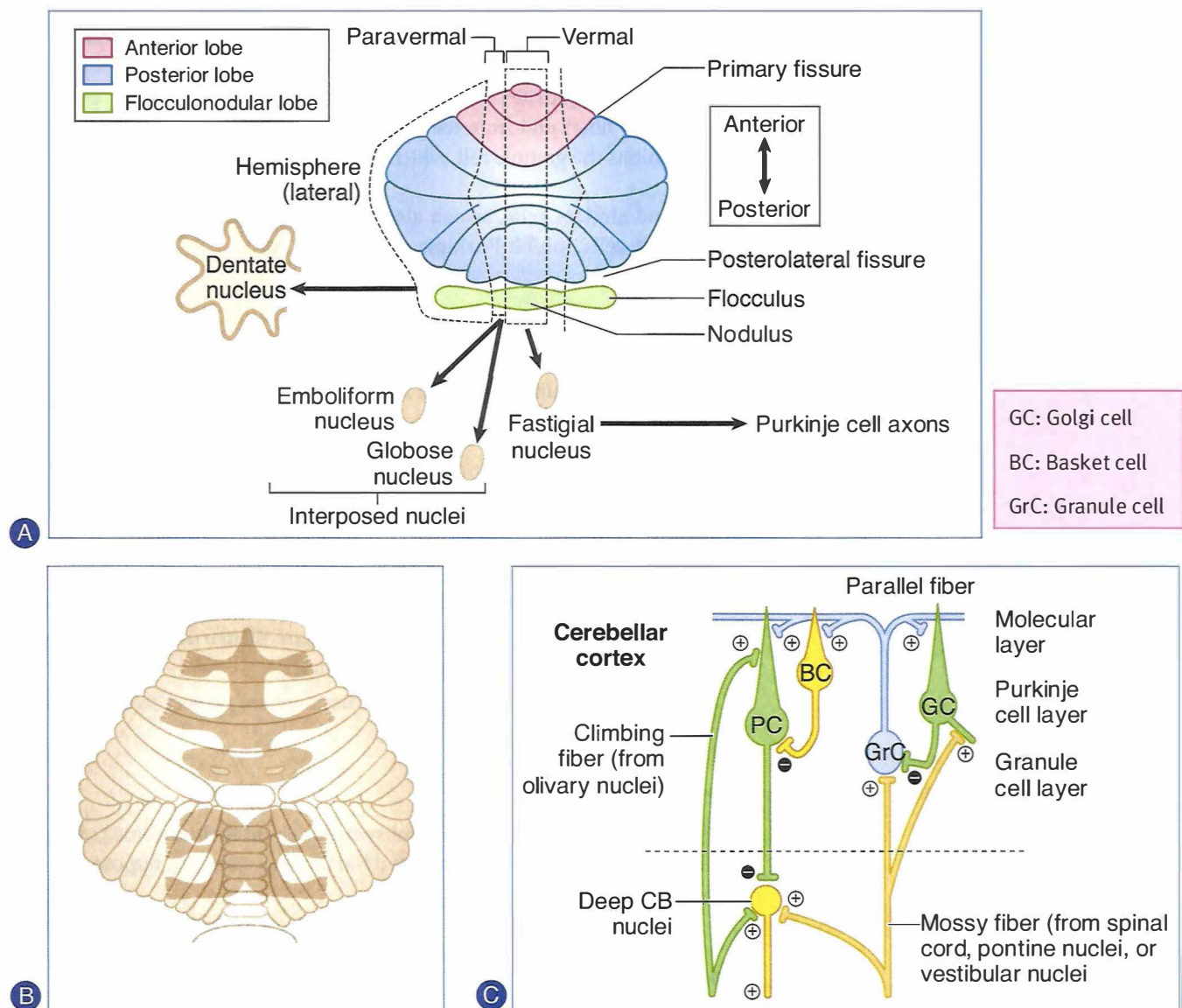

**Figure IV 6-2. Cerebellar Organization**

- (A) Parts of the cerebellar cortex and the deep cerebellar nuclei linked together by Purkinje cells
 (B) Topographic arrangement of skeletal muscles controlled by parts of the cerebellum
 (C) Cytology of the cerebellar cortex

From medial to lateral, the deep cerebellar nuclei in the internal white matter are the fastigial nucleus, interposed nuclei, and dentate nucleus.

Two kinds of excitatory input enter the cerebellum in the form of climbing fibers and mossy fibers. Both types influence the firing of deep cerebellar nuclei by axon collaterals.

Climbing fibers originate exclusively from the inferior olivary complex of nuclei on the contralateral side of the medulla. Climbing fibers provide a direct powerful monosynaptic excitatory input to Purkinje cells.

Mossy fibers represent the axons from all other sources of cerebellar input. Mossy fibers provide an indirect, more diffuse excitatory input to Purkinje cells.

All mossy fibers exert an excitatory effect on **granule cells**. Each granule cell sends its axon into the molecular layer, where it gives off collaterals at a 90-degree angle that run parallel to the cortical surface (i.e., parallel fibers). These granule cell axons stimulate the apical dendrites of the Purkinje cells. Golgi cells receive excitatory input from mossy fibers and from the parallel fibers of the granule cells. The Golgi cell in turn inhibits the granule cell, which activated it in the first place.

The **basket** and **stellate cells**, which also receive excitatory input from parallel fibers of granule cells, inhibit Purkinje cells.

CIRCUITRY

The basic cerebellar circuits begin with Purkinje cells that receive excitatory input directly from climbing fibers and from parallel fibers of granule cells.

Purkinje cell axons project to and inhibit the deep cerebellar nuclei or the vestibular nuclei in an orderly fashion (Figure IV-6-3).

- Purkinje cells in the flocculonodular lobe project to the lateral vestibular nucleus.
- Purkinje cells in the vermis project to the fastigial nuclei.
- Purkinje cells in the intermediate hemisphere primarily project to the interposed (globose and emboliform) nuclei.
- Purkinje cells in the lateral cerebellar hemisphere project to the dentate nucleus.

Dysfunction

- **Hemisphere lesions** → ipsilateral symptoms: **intention** tremor, dysmetria, dysdiadochokinesia, scanning dysarthria, nystagmus, hypotonia
- **Vermal lesions** → truncal ataxia

Major Pathway

Purkinje cells → deep cerebellar nucleus; dentate nucleus → contralateral VL → first-degree motor cortex → pontine nuclei → contralateral cerebellar cortex

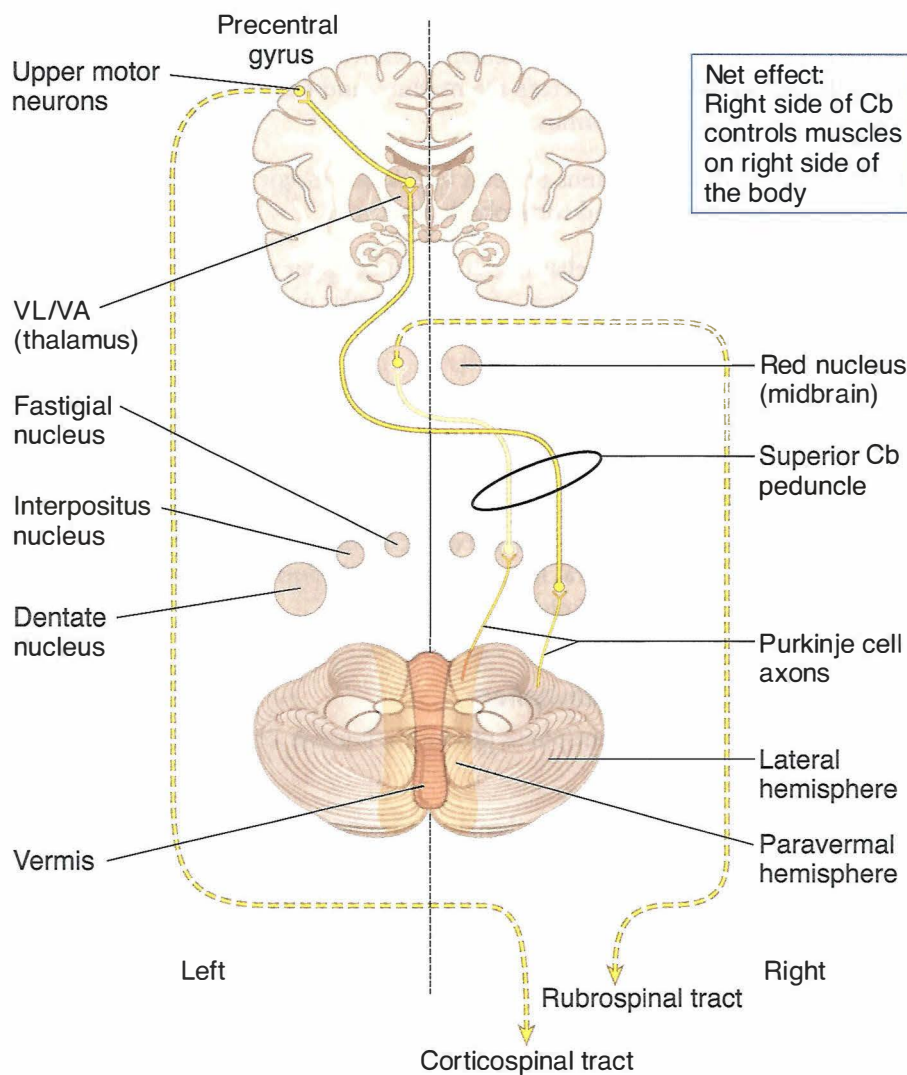

Figure IV-6-3. Cerebellar Efferents

Table IV-6-4. Major Efferents From the Cerebellum

Cerebellar Areas	Deep Cerebellar Nucleus	Efferents to:	Function
Vestibulocerebellum (flocculonodular lobe)	Fastigial nucleus	Vestibular nucleus	Elicit positional changes of eyes and trunk in response to movement of the head
Spinocerebellum (intermediate hemisphere)	Interpositus nucleus	Red nucleus Reticular formation	Influence LMNs via the reticulospinal and rubrospinal tracts to adjust posture and effect movement
Pontocerebellum (lateral hemispheres)	Dentate nucleus	Thalamus (VA, VL) then cortex	Influence on LMNs via the corticospinal tract, which effect voluntary movements, especially sequence and precision

Clinical Correlate

Anterior vermis lesions are usually the result of degeneration from alcohol abuse and are present with gait ataxia. Posterior vermis lesions result from medulloblastomas or ependymomas and present with truncal ataxia.

Efferents from the deep cerebellar nuclei leave mainly through the SCP and influence all upper motoneurons. In particular, axons from the dentate and interposed nuclei leave through the SCP, cross the midline, and terminate in the ventrolateral (VL) nucleus of the thalamus.

The VL nucleus of the thalamus projects to primary motor cortex and influences the firing of corticospinal and corticobulbar neurons.

Axons from other deep cerebellar nuclei influence upper motoneurons in the red nucleus and in the reticular formation and vestibular nuclei.

Cerebellar Lesions

The hallmark of cerebellar dysfunction is a tremor with intended movement without paralysis or paresis. Symptoms associated with cerebellar lesions are expressed ipsilaterally because the major outflow of the cerebellum projects to the contralateral motor cortex, and then the corticospinal fibers cross on their way to the spinal cord. Thus, unilateral lesions of the cerebellum will result in a patient falling toward the side of the lesion.

Lesions that include the hemisphere

Lesions that include the hemisphere produce a number of dysfunctions, mostly involving distal musculature.

An intention tremor is seen when voluntary movements are performed. For example, if a patient with a cerebellar lesion is asked to pick up a penny, a slight tremor of the fingers is evident and increases as the penny is approached. The tremor is barely noticeable or is absent at rest.

Dysmetria (past pointing) is the inability to stop a movement at the proper place. The patient has difficulty performing the finger-to-nose test.

Dysdiadochokinesia (adiadochokinesia) is the reduced ability to perform alternating movements, such as pronation and supination of the forearm, at a moderately quick pace.

Scanning dysarthria is caused by asynergy of the muscles responsible for speech. In scanning dysarthria, patients divide words into syllables, thereby disrupting the melody of speech.

Gaze dysfunction occurs when the eyes try to fix on a point: They may pass it or stop too soon and then oscillate a few times before they settle on the target. A nystagmus may be present, particularly with acute cerebellar damage. The nystagmus is often coarse, with the fast component usually directed toward the involved cerebellar hemisphere.

Hypotonia usually occurs with an acute cerebellar insult that includes the deep cerebellar nuclei. The muscles feel flabby on palpation, and deep tendon reflexes are usually diminished.

Lesions to the vermal region

Vermal lesions result in difficulty maintaining posture, gait, or balance (an ataxic gait). Patients with vermal damage may be differentiated from those with a lesion of the dorsal columns by the Romberg sign. In cerebellar lesions, patients will sway or lose their balance with their eyes open; in dorsal column lesions, patients sway with their eyes closed.

Chapter Summary

- The cerebellum controls posture, muscle tone, and learning of repeated motor functions, and coordinates voluntary motor activity. Diseases of the cerebellum result in disturbances of gait, balance, and coordinated motor actions, but there is no paralysis or inability to start or stop movement.
- The cerebellum is functionally divided into (1) the vermis and intermediate zone, (2) the hemisphere, and (3) the flocculonodular lobe. Each of these 3 areas receives afferent inputs mainly from the spinal cord, cortex and inferior olivary nucleus, and vestibular nuclei, respectively. These afferent fibers (mossy and climbing) reach the cerebellum via the inferior and middle cerebellar peduncles, which connect the cerebellum with the brain stem. The afferent fibers are excitatory and project directly or indirectly via granule cells to the Purkinje cells of the cerebellar cortex. The axons of the Purkinje cells are inhibitory and are the only outflow from the cerebellar cortex. They project to and inhibit the deep cerebellar nuclei (dentate, interposed, and fastigial nuclei) in the medulla. From the deep nuclei, efferents project mainly through the superior cerebellar peduncle and drive the upper motor neurons of the motor cortex. The efferents from the hemisphere project through the dentate nucleus, to the contralateral ventral lateral/ventral anterior nuclei of the thalamus, to reach the contralateral precentral gyrus. These influence contralateral lower motor neurons via the corticospinal tract.
- Symptoms associated with cerebellar lesions are expressed ipsilaterally. Unilateral lesions of the cerebellum will result in a patient falling toward the side of the lesion. Hallmarks of cerebellar dysfunction include ataxia, intention tremor, dysmetria, and dysdiadochokinesia.

GENERAL FEATURES

The basal ganglia initiate and provide gross control over skeletal muscle movements. The major components of the basal ganglia include:

- Striatum, which consists of the caudate nucleus and the putamen (telencephalon)
- External and internal segments of the globus pallidus (telencephalon)
- Substantia nigra (in midbrain)
- Subthalamic nucleus (in diencephalon)

Together with the cerebral cortex and the ventrolateral (VL) nucleus of the thalamus, these structures are interconnected to form 2 parallel but antagonistic circuits known as the direct and indirect basal ganglia pathways (Figures IV-7-1 and IV-7-2). Both pathways are driven by extensive inputs from large areas of cerebral cortex, and both project back to the motor cortex after a relay in the VL nucleus of the thalamus. Both pathways use a process known as “disinhibition” to mediate their effects, whereby one population of inhibitory neurons inhibits a second population of inhibitory neurons.

Direct Basal Ganglia Pathway

In the direct pathway, excitatory input from the cerebral cortex projects to striatal neurons in the caudate nucleus and putamen. Through disinhibition, activated inhibitory neurons in the striatum, which use γ -aminobutyric acid (GABA) as their neurotransmitter, project to and inhibit additional GABA neurons in the internal segment of the globus pallidus.

The GABA axons of the internal segment of the globus pallidus project to the thalamus (VL). Because their input to the thalamus is disinhibited, the thalamic input excites the motor cortex. The net effect of the disinhibition in the direct pathway results in an **increased** level of cortical excitation and the promotion of movement.

Indirect Basal Ganglia Pathway

In the indirect pathway, excitatory input from the cerebral cortex also projects to striatal neurons in the caudate nucleus and putamen. These inhibitory neurons in the striatum, which also use GABA as their neurotransmitter, project to and inhibit additional GABA neurons in the external segment of the globus pallidus.

The GABA axons of the external segment of the globus pallidus project to the subthalamic nucleus. Through disinhibition, the subthalamic nucleus excites inhibitory GABA neurons in the internal segment of the globus pallidus, which inhibits the thalamus. This decreases the level of cortical excitation, inhibiting movement. The net effect of the disinhibition in the indirect pathway results in a **decreased** level of cortical excitation, and a suppression of unwanted movement.

Note

VA/VL, ventral anterior/ventral lateral thalamic nuclei.

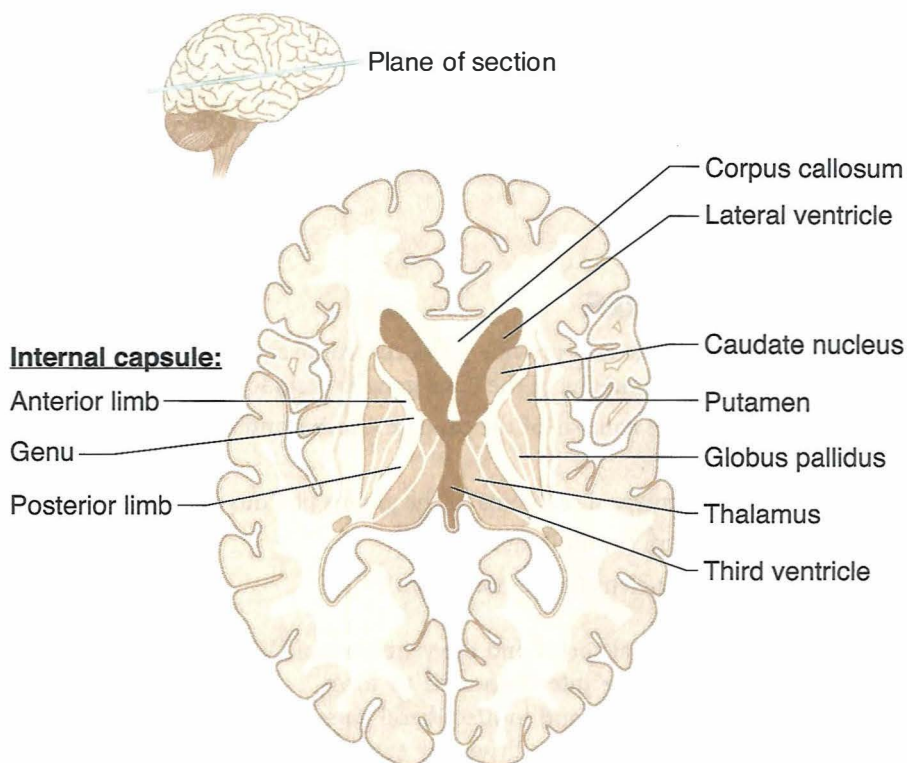

Figure IV-7-1

Note

Both basal ganglia pathways utilize 2 GABA neurons in series, and a “disinhibition.”

Note

Dopamine drives the direct pathway; acetylcholine (ACh) drives the indirect pathway.

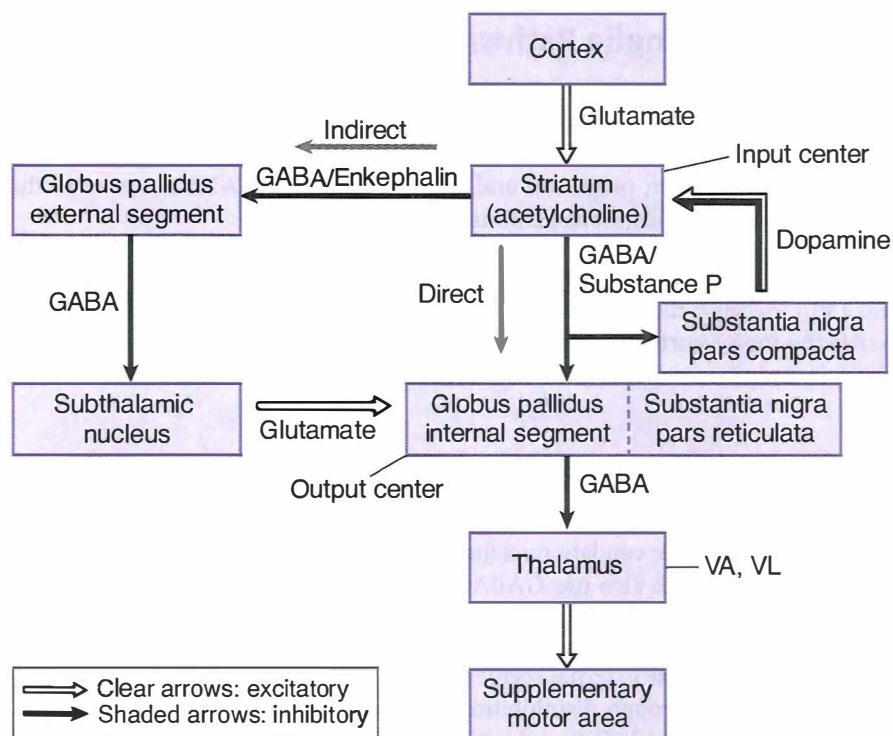

Figure IV-7-2

Dopamine and cholinergic effects

In addition to the GABA neurons, 2 other sources of chemically significant neurons enhance the effects of the direct or indirect pathways.

Dopaminergic neurons in the substantia nigra in the midbrain project to the striatum. The effect of dopamine excites or drives the direct pathway, increasing cortical excitation. Dopamine excites the direct pathway through D_1 receptors and inhibits the indirect pathway through D_2 receptors.

Cholinergic neurons found within the striatum have the opposite effect. Acetylcholine (ACh) drives the indirect pathway, decreasing cortical excitation.

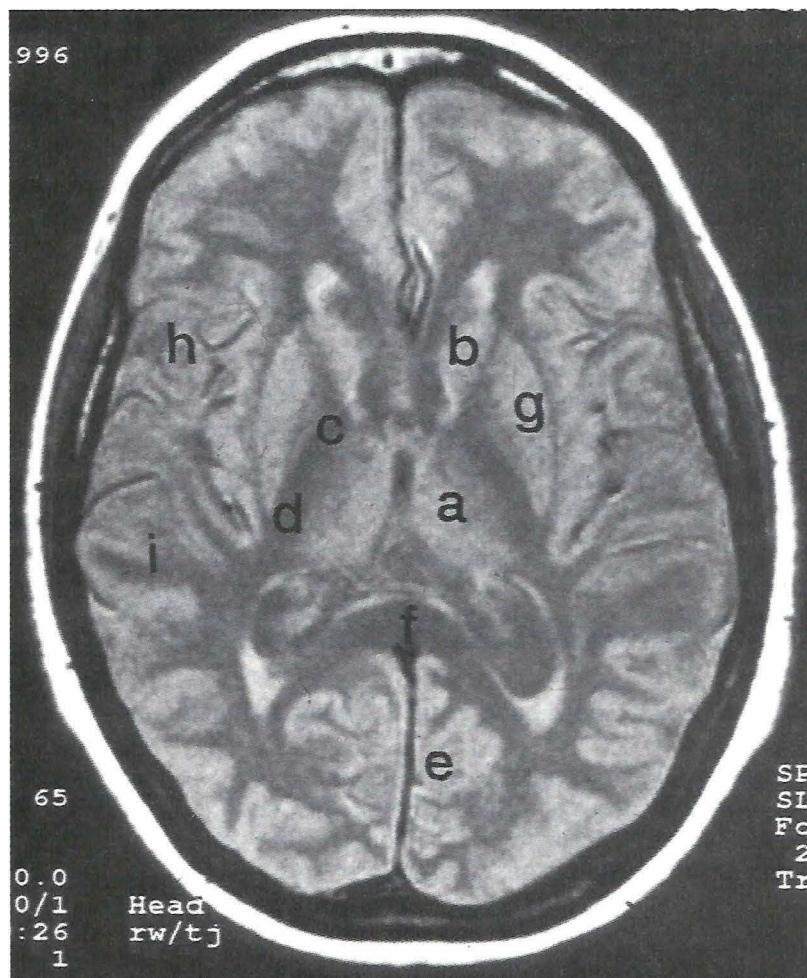

Figure IV-7-3. MRI of Horizontal Section through Diencephalon, Basal Ganglia, and Cortex.

- (a) Thalamus (b) Head of Caudate Nucleus (c) Genu of Internal Capsule Containing Corticobulbar Axons (d) Posterior Limb of Internal Capsule (e) Primary Visual Cortex (f) Splenium of Corpus Callosum (g) Putamen (h) Broca's Motor Speech Area (i) Wernicke's Oral Comprehension Area

Note

All basal ganglia connections are with ipsilateral cortex.



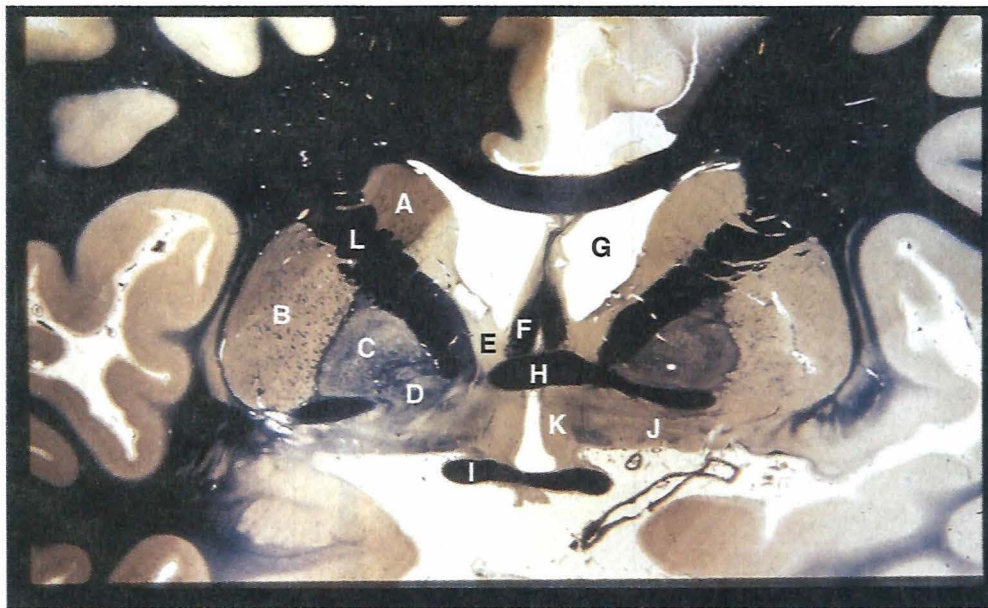

Figure IV-7-4. Coronal Section through Basal Ganglia and Other Subcortical Structures

(A) caudate nucleus (B) putamen (C) globus pallidus external segment
(D) globus pallidus internal segment (E) septal nuclei (F) fornix (G) lateral
ventricle (H) anterior commissure (I) optic chiasm (J) basal nucleus of
Meynert (K) preoptic hypothalamus (L) internal capsule, anterior limb

Table IV-7-1. Diseases of the Basal Ganglia

Disease	Clinical Manifestations	Notes
Parkinson disease	Bradykinesia, cogwheel rigidity, pill-rolling (resting) tremor, shuffling gait, stooped posture, masked face, depression, dementia	<p>Loss of pigmented dopaminergic neurons from substantia nigra</p> <p>Lewy bodies: intracytoplasmic eosinophilic inclusions, contain α-synuclein</p> <p>Known causes of parkinsonism: infections, vascular, and toxic insults (e.g., MPTP)</p>
Huntington disease	Chorea (multiple, rapid, random movements), athetosis (slow, writhing movements), personality changes, dementia Onset: 20–40 years	<p>Degeneration of GABAergic neurons in neostriatum, causing atrophy of head of caudate nucleus (and ventricular dilatation)</p> <p>Autosomal dominant</p> <p>Unstable nucleotide repeat on gene in chromosome 4, which codes for huntingtin protein</p> <p>Disease shows anticipation and genomic imprinting</p> <p>Treatment: antipsychotic agents, benzodiazepines, anticonvulsants</p>
Wilson disease (hepatolenticular degeneration)	Tremor, asterixis, parkinsonian symptoms, chorea, neuropsychiatric symptoms; fatty change, hepatitis, or cirrhosis of liver; tremor may be “wing beating”	<p>Autosomal recessive defect in copper transport</p> <p>Accumulation of copper in liver, brain, and eye (Descemet membrane, producing Kayser-Fleischer ring)</p> <p>Lesions in basal ganglia (especially putamen)</p> <p>Treatment: penicillamine (a chelator), zinc acetate (blocks absorption)</p>
Hemiballism	Wild, flinging movements of limbs	<p>Hemorrhagic destruction of contralateral subthalamic nucleus</p> <p>Hypertensive patients</p>
Tourette syndrome	Motor tics and vocal tics (e.g., snorting, sniffing, uncontrolled and often obscene vocalizations), commonly associated with OCD and ADHD	Treatment: Antipsychotic agents

Abbreviations: ADHD, attention deficit hyperactivity disorder; MPTP, 1-methyl-4-phenyl-1,2,3,6-tetrahydropyridine; OCD, obsessive-compulsive disorder

Clinical Correlate

Lesions or Diseases of the Basal Ganglia

Lesions or diseases of the basal ganglia generally present with movement disorders, known as dyskinesias, and an involuntary tremor, or tremor at rest.

Most basal ganglia disorders seem to preferentially affect either the direct or the indirect pathways, altering the balance between the two.

Lesions of the direct pathway

Lesions of the direct pathway result in an underactive cortex and hypokinetic disturbances in which there is a slowing or absence of spontaneous movements. The best-known disorder of the direct pathway is caused by the degeneration of dopaminergic neurons of the substantia nigra in Parkinson disease. Because the cortex is underactive, Parkinson patients have problems initiating movements, combined with a reduction in the velocity and amplitude of the movements. The tremor at rest is the classic pill-rolling tremor seen in the fingers. Skeletal muscles in the upper limbs exhibit a cogwheel rigidity because of increased muscle tone. Patients also present with a stooped posture, an expressionless face, and a festinating or accelerating gait during which individuals seem to chase their center of gravity. One strategy for Parkinson patients is to give them L-dopa, a dopamine precursor that crosses the blood–brain barrier. Another strategy is to give anticholinergic drugs to inhibit the effects of acetylcholine on the indirect pathway.

Lesions of the indirect pathway

Other common disorders of the basal ganglia (chorea, athetosis, dystonia, tics) result from lesions to parts of the indirect pathway, which result in an overactive motor cortex. An overactive cortex produces hyperkinetic disturbances, expressed in numerous spontaneous movements. The involuntary tremors seen in these diseases range from being dancelike in chorea to ballistic with lesions to the subthalamic nucleus.

Chorea produces involuntary movements that are purposeless, quick jerks that may be superimposed on voluntary movements. Huntington chorea exhibits autosomal dominant inheritance (chromosome 4) and is characterized by severe degeneration of GABA neurons in the striatum. In addition to chorea, these patients frequently suffer from athetoid movements, progressive dementia, and behavioral disorders. Sydenham chorea is a transient complication in some children with rheumatic fever.

Athetosis refers to slow, wormlike, involuntary movements that are most noticeable in the fingers and hands but may involve any muscle group. It is present in Huntington disease and may be observed in many diseases that involve the basal ganglia.

Dystonia refers to a slow, prolonged movement involving predominantly the truncal musculature. Dystonia often occurs with athetosis. Blepharospasm (contraction of the orbicularis oculi causing the eyelids to close), spasmodic torticollis (in which the head is pulled toward the shoulder), and writer's cramp (contraction of arm and hand muscles on attempting to write) are all examples of dystonic movements.

(Continued)

Clinical Correlate (*Continued*)

Hemiballismus results from a lesion of the subthalamic nucleus usually seen in hypertensive patients. Hemiballismus refers to a violent projectile movement of a limb and is typically observed in the upper limb contralateral to the involved subthalamic nucleus.

Tourette syndrome involves facial and vocal tics that progress to jerking movements of the limbs. It is frequently associated with explosive, vulgar speech.

Wilson disease results from an abnormality of copper metabolism, causing the accumulation of copper in the liver and basal ganglia. Personality changes, tremor, dystonia, and athetoid movements develop. Untreated patients usually succumb because of hepatic cirrhosis. A thin brown ring around the outer cornea, the Kayser-Fleischer ring, may be present and aid in the diagnosis.

Chapter Summary

- The basal ganglia play important motor functions in starting and stopping voluntary motor functions and inhibiting unwanted movements. The basal ganglia consists of 3 nuclei masses deep in the cerebrum (caudate nucleus, putamen, and globus pallidus), one nucleus in the midbrain (substantia nigra), and the subthalamic nucleus of the diencephalon. The striatum combines the caudate nucleus and the putamen while the corpus striatum consists of these 2 nuclei plus the globus pallidus.
- There are 2 parallel circuits (direct and indirect) through the basal ganglia. These circuits receive extensive input from the cerebral cortex that project back to the motor cortex after a relay in the ventrolateral (VL) nucleus of the thalamus. Both of these pathways demonstrate disinhibition. The direct pathway increases the level of cortical excitation and promotes movement. The indirect pathway decreases the level of cortical excitation and suppresses unwanted movement.
- The striatum is the major input center and the globus pallidus is the major output center for the pathways through the basal ganglia. Critical to proper function of the striatum is dopamine production by the substantia nigra. Dopamine excites the direct pathway and inhibits the indirect pathway.
- Lesions of the direct pathway result in an underactive cortex, which produces hypokinetic motor disturbances. The classic disorder caused by degeneration of dopaminergic neurons of the substantia nigra is Parkinson disease. These patients are characterized by tremor at rest (pill-rolling), increased muscle tone, mask face, and hypokinetic movement.
- Hyperkinetic disorders result from lesions of the indirect pathway and cause an overactive motor cortex. These movements occur spontaneously at rest and cannot be controlled by the patient. Examples of these disorders include chorea (multiple quick movements), athetosis (slow serpentine movements), and hemiballismus (violent flinging movements). Hemiballismus results from hemorrhagic destruction of the contralateral subthalamic nucleus.

Visual Pathways

8

EYEBALL AND OPTIC NERVE

Light must pass through the cornea, aqueous humor, pupil, lens, and vitreous humor before reaching the retina (Figure IV-8-1). It must then pass through the layers of the retina to reach the photoreceptive layer of rods and cones. The outer segments of rods and cones transduce light energy from photons into membrane potentials. Photopigments in rods and cones absorb photons, and this causes a conformational change in the molecular structure of these pigments. This molecular alteration causes sodium channels to close, a hyperpolarization of the membranes of the rods and cones, and a reduction in the amount of neurotransmitter released. Thus, rods and cones release less neurotransmitter in the light and more neurotransmitter in the dark.

Rods and cones have synaptic contacts on bipolar cells that project to ganglion cells (Figure IV-8-2). Axons from the ganglion cells converge at the optic disc to form the optic nerve, which enters the cranial cavity through the optic foramen. At the optic disc, these axons acquire a myelin sheath from the oligodendrocytes of the central nervous system (CNS).

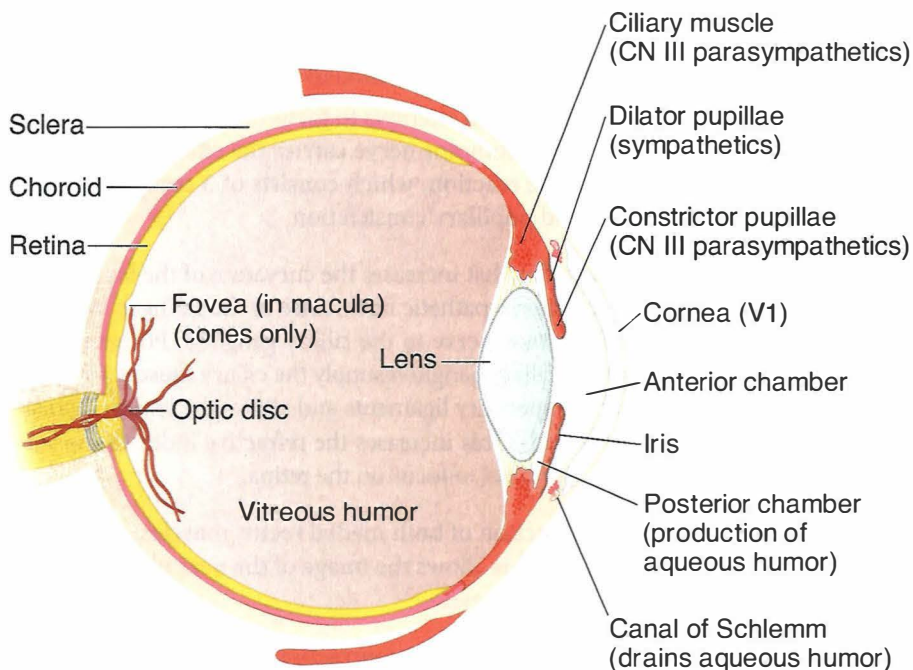

Figure IV-8-1. The Eyeball

Clinical Correlate

Vitamin A, necessary for retinal transduction, cannot be synthesized by humans. Dietary deficiency of vitamin A causes visual impairment resulting in night blindness.

Clinicate Correlate

Decreased drainage into the canal of Schlemm is the most common cause of open-angle glaucoma.

Open-Angle Glaucoma

A chronic condition (often with increased intraocular pressure [IOP]) due to decreased reabsorption of aqueous humor, leading to progressive (painless) visual loss and, if left untreated, blindness. IOP is a balance between fluid formation and its drainage from the globe.

Narrow-Angle Glaucoma

An acute (painful) or chronic (genetic) condition with increased IOP due to blockage of the canal of Schlemm. Emergency treatment prior to surgery often involves cholinomimetics, carbonic anhydrase inhibitors, and/or mannitol.

VISUAL REFLEXES

Pupillary Light Reflex

When light is directed into an eye, it stimulates retinal photoreceptors and results in impulses carried in the optic nerve to the pretectal area. Cells in the pretectal area send axons to the Edinger-Westphal nuclei on both sides.

The Edinger-Westphal nucleus is the parasympathetic nucleus of the oculomotor nerve and gives rise to preganglionic parasympathetic fibers that pass in the third cranial nerve to the ciliary ganglion. Because cells in the pretectal area supply both Edinger-Westphal nuclei, shining light into one eye results in constriction of both the ipsilateral pupil (direct light reflex) and contralateral pupil (consensual light reflex).

Accommodation-Convergence Reaction

This reaction occurs when an individual attempts to focus on a nearby object after looking at a distant object. The oculomotor nerve carries the efferent fibers from the accommodation-convergence reaction, which consists of 3 components: accommodation, convergence, and pupillary constriction.

Accommodation refers to the reflex that increases the curvature of the lens needed for near vision. Preganglionic parasympathetic fibers arise in the Edinger-Westphal nucleus and pass via the oculomotor nerve to the ciliary ganglion. Postganglionic parasympathetic fibers from the ciliary ganglion supply the ciliary muscle. Contraction of this muscle relaxes the suspensory ligaments and allows the lens to increase its convexity (become more round). This increases the refractive index of the lens, permitting the image of a nearby object to focus on the retina.

Convergence results from contraction of both medial rectus muscles, which pull the eyes to look toward the nose. This allows the image of the near object to focus on the same part of the retina in each eye.

Pupillary constriction (miosis) results from contraction of the constrictor muscle of the iris. A smaller aperture gives the optic apparatus a greater depth of field. With Argyll Robertson pupils, both direct and consensual light reflexes are lost, but the accommodation-convergence reaction remains intact. This type of pupil is often seen in cases of neurosyphilis; however, it is sometimes seen in patients with multiple sclerosis, pineal tumors, or tabes dorsalis. The lesion site is believed to occur near the pretectal nuclei just rostral to the superior colliculi.

Table IV-8-1. Pupillary Light Reflex Pathway

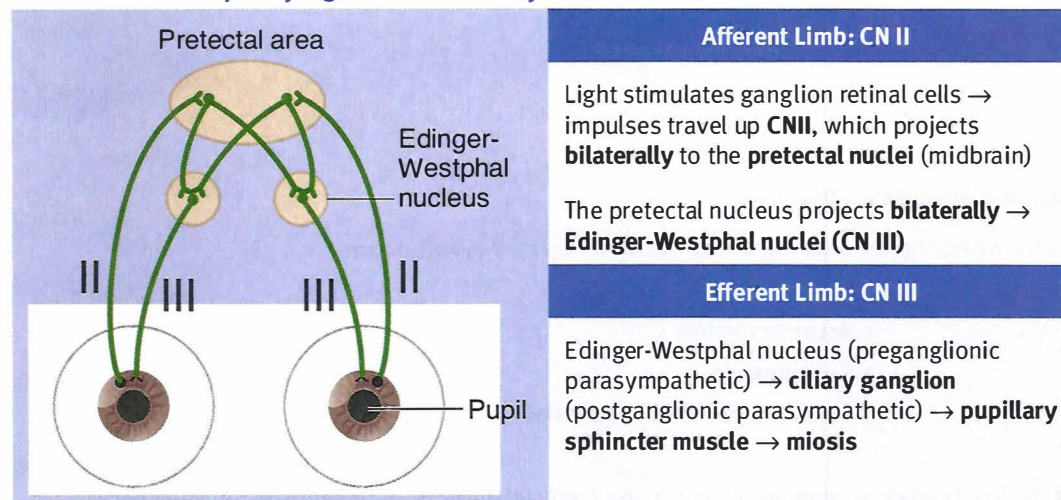

This is a simplified diagram; the ciliary ganglion is not shown.

Because cells in the pretectal area supply the Edinger-Westphal nuclei bilaterally, shining light in one eye → constriction in the ipsilateral pupil (direct light reflex) and the contralateral pupil (consensual light reflex).

Because this reflex does not involve the visual cortex, a person who is cortically blind can still have this reflex.

The eye is predominantly innervated by the parasympathetic nervous system. Therefore, application of muscarinic antagonists or ganglionic blockers has a large effect by blocking the parasympathetic nervous system.

Table IV-8-2. Pharmacology of the Eye

Structure	Predominant Receptor	Receptor Stimulation	Receptor Blockade
Pupillary sphincter ms. (iris)	M ₃ receptor (PANS)	Contraction → miosis	Relaxation → mydriasis
Radial dilator ms. (iris)	α receptor (SANS)	Contraction → mydriasis	Relaxation → miosis
Ciliary ms.	M ₃ receptor (PANS)	Contraction → accommodation for near vision	Relaxation → focus for far vision
Ciliary body epithelium	β receptor (SANS)	Secretion of aqueous humor	Decreased aqueous humor production

Abbreviations: ms., muscle; PANS, parasympathetic nervous system; SANS, sympathetic nervous system

Table IV-8-3. Accommodation–Convergence Reaction

When an individual focuses on a nearby object after looking at a distant object, 3 events occur:

1. **Accommodation**
2. **Convergence**
3. **Pupillary constriction (miosis)**

In general, stimuli from light → visual cortex → superior colliculus and pretectal nucleus → Edinger-Westphal nucleus (1, 3) and oculomotor nucleus (2).

Accommodation: Parasympathetic fibers contract the ciliary muscle, which relaxes suspensory ligaments, allowing the lens to increase its convexity (become more round). This increases the refractive index of the lens, thereby focusing a nearby object on the retina.

Convergence: Both medial rectus muscles contract, adducting both eyes.

Pupillary constriction: Parasympathetic fibers contract the pupillary sphincter muscle → miosis.

Table IV-8-4. Clinical Correlates

Pupillary Abnormalities	
Argyll Robertson pupil (pupillary light-near dissociation)	<ul style="list-style-type: none"> • No direct or consensual light reflex; accommodation–convergence intact • Seen in neurosyphilis, diabetes
Relative afferent (Marcus Gunn) pupil	<ul style="list-style-type: none"> • Lesion of afferent limb of pupillary light reflex; diagnosis made with swinging flashlight • Shine light in Marcus Gunn pupil → pupils do not constrict fully • Shine light in normal eye → pupils constrict fully • Shine light immediately again in affected eye → apparent dilation of both pupils because stimulus carried through that CN II is weaker; seen in multiple sclerosis
Horner syndrome	<ul style="list-style-type: none"> • Caused by a lesion of the oculosympathetic pathway; syndrome consists of miosis, ptosis, apparent enophthalmos, and hemianhidrosis
Adie pupil	<ul style="list-style-type: none"> • Dilated pupil that reacts sluggishly to light, but better to accommodation; often seen in women and often associated with loss of knee jerks. Ciliary ganglion lesion
Transtentorial (uncal) herniation	<ul style="list-style-type: none"> • Increased intracranial pressure → leads to uncal herniation → CN III compression → fixed and dilated pupil, “down-and-out” eye, ptosis

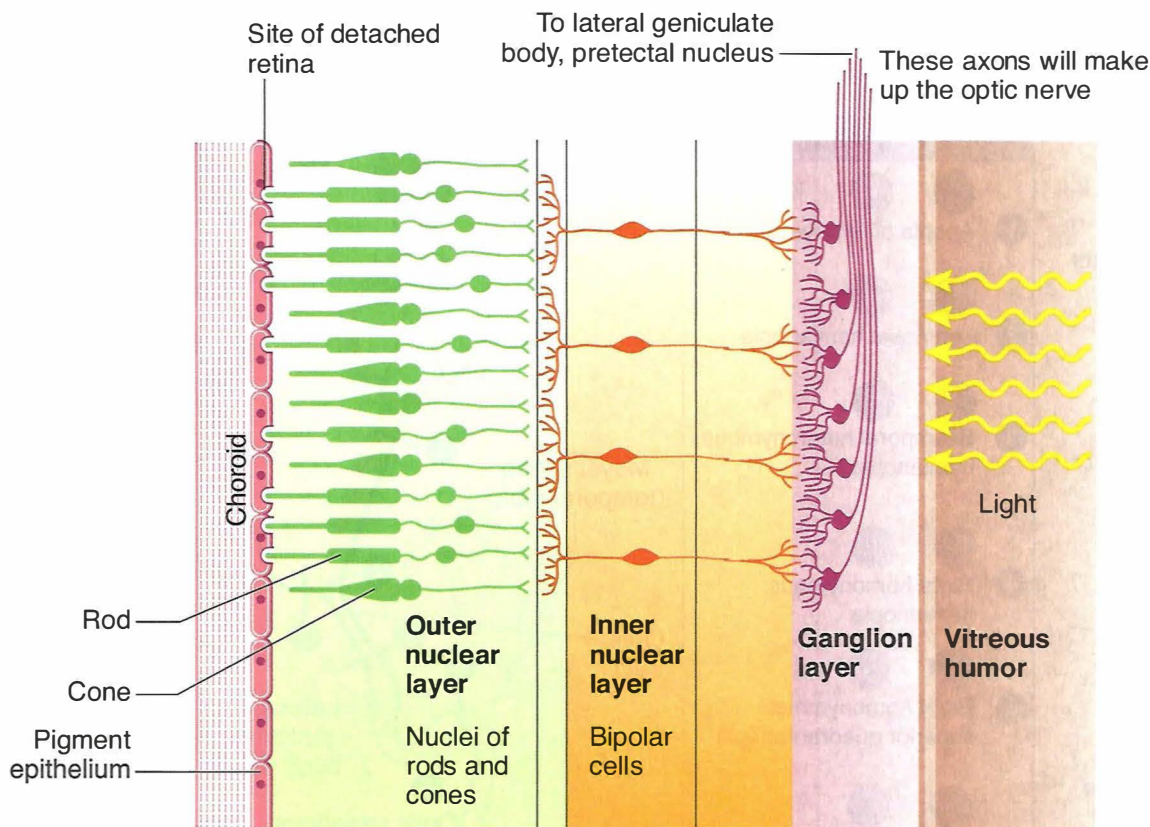

Figure IV-8-2. Retina

At the optic chiasm, 60% of the optic nerve fibers from the nasal half of each retina cross and project into the contralateral optic tract (Figure IV-8-3). Fibers from the temporal retina do not cross at the chiasm and instead pass into the ipsilateral optic tract. The optic tract contains remixed optic nerve fibers from the temporal part of the ipsilateral retina and fibers from the nasal part of the contralateral retina. Because the eye inverts images like a camera, in reality each nasal retina receives information from a temporal hemifield, and each temporal retina receives information from a nasal hemifield. Most fibers in the optic tract project to the lateral geniculate nucleus. Optic tract fibers also project to the superior colliculi for reflex gaze, to the pretectal area for the light reflex, and to the suprachiasmatic nucleus of the hypothalamus for circadian rhythms.

Note:**Photoreceptor Rods: one kind**

- Achromatic
- Low-light sensitive
- Night vision, motion

Cones: 3 kinds

- Red, green, blue
- Chromatic
- Bright light
- Sensitive
- Object recognition

Visual Field Defects

Note

Visual information from **lower** retina courses in **lateral** fibers forming **Meyer's loop**, which projects to the lingual gyrus.

Clinical Correlate

Unilateral optic nerve lesions are seen in multiple sclerosis where there is an immune-related inflammatory demyelination of the nerve. The lesion typically presents with a central scotoma due to involvement of the deep fibers in the nerve from the macula.

Note

Lesions to the visual radiations are more common than lesions to the optic tract.

Defects	
1	Anopia of left eye
2	Left nasal hemianopia
3	Bitemporal heteronymous hemianopia
4	Right homonymous hemianopia
5	Right homonymous superior quadrantanopia
6	Right homonymous inferior quadrantanopia
7	Right homonymous hemianopia with macular sparing

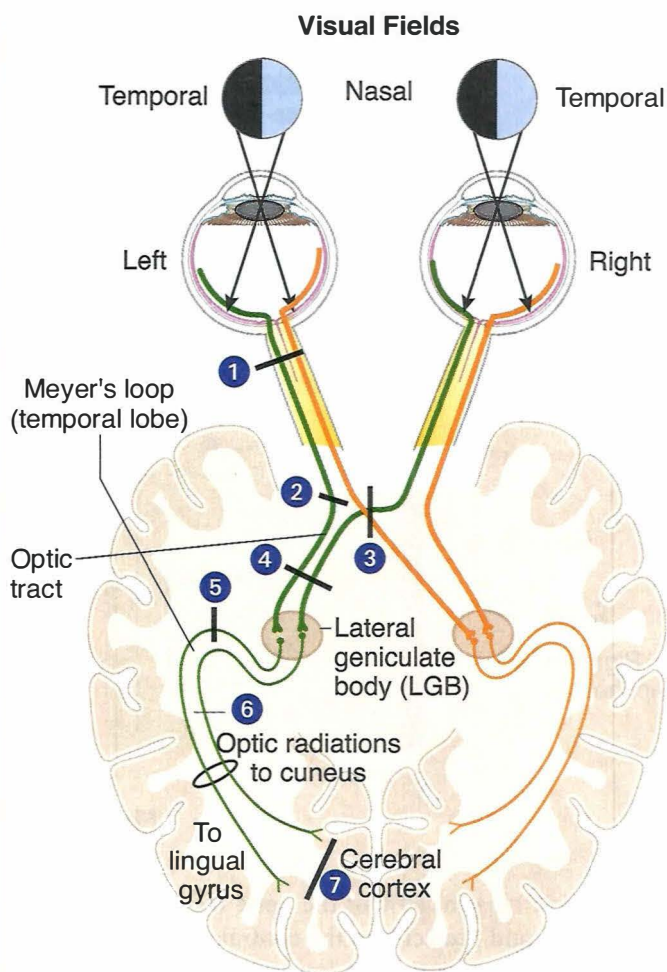

Figure IV-8-3. Visual Pathways

1, 2 Optic nerve, 3 Chiasm, 4 Tract

Notes

Like a camera, the lens inverts the image of the visual field, so the nasal retina receives information from the temporal visual field, and the temporal retina receives information from the nasal visual field.

At the **optic chiasm**, optic nerve fibers from the nasal half of each retina cross and project to the contralateral optic tract.

Clinical Correlate

Some Causes of Lesions

1. Optic neuritis, central retinal artery occlusion
2. Internal carotid artery aneurysm
3. Pituitary adenoma (begins as superior quadrantanopia)
Craniopharyngioma (begins as inferior quadrantanopia)
4. Vascular
5. Middle cerebral artery (MCA) occlusion
- 6, 7. Posterior cerebral artery occlusion
Macula is spared in 7 due to collateral blood supply from MCA.

Most fibers from the **optic tract** project to the **lateral geniculate body (LGB)**; some also project to the pretectal area (light reflex), the superior colliculi (reflex gaze), and the suprachiasmatic nuclei (circadian rhythm). The LGB projects to the **primary visual cortex** (striate cortex, Brodmann area 17) of the occipital lobe via the optic radiations.

- Visual information from the lower retina (upper contralateral visual field) → temporal lobe (**Meyer loop**) → **lingual gyrus**
- Visual information from the upper retina (lower contralateral visual field) → parietal lobe → **cuneus gyrus**

The lateral geniculate body (LGB) is a laminated structure that receives input from the optic tract and gives rise to axons that terminate on cells in the primary visual cortex (striate cortex, Brodmann area 17) of the occipital lobe. The LGB laminae maintain a segregation of inputs from the ipsilateral and contralateral retina.

The axons from the LGB that project to the striate cortex are known as optic radiations, visual radiations, or the geniculocalcarine tract. The calcarine sulcus divides the striate cortex (primary visual cortex or Brodmann area 17) into the cuneus and the lingual gyri. The cuneus gyrus, which lies on the superior bank of the calcarine cortex, receives the medial fibers of the visual radiations. The lingual gyrus, which lies on the inferior bank of the calcarine cortex, receives the lateral fibers of the visual radiation. The medial fibers coursing in the visual radiations, which carry input from the upper retina (i.e., the lower contralateral visual field), pass from the LGB directly through the parietal lobe to reach the cuneus gyrus. Significantly, the lateral fibers coursing in the visual radiations, which carry input from the lower retina (i.e., the upper contralateral visual field), take a circuitous route from the LGB through Meyer loop anteriorly into the temporal lobe. The fibers of Meyer loop then turn posteriorly and course through the parietal lobe to reach the lingual gyrus in the striate cortex.

LESIONS OF THE VISUAL PATHWAYS

Lesions of the retina that include destruction of the macula produce a central scotoma. The macula is quite sensitive to intense light, trauma, aging, and neurotoxins.

Lesions of an optic nerve produce blindness (anopia) in that eye and a loss of the sensory limb of the light reflex. The pupil of the affected eye constricts when light is shined into the opposite eye (consensual light reflex) but not when light is shined into the blinded eye (absence of direct light reflex).

Compression of the optic chiasm, often the result of a pituitary tumor or meningioma, results in a loss of peripheral vision in both temporal fields because the crossing fibers from each nasal retina are damaged. The resulting visual field defect is called a bitemporal heteronymous hemianopia.

All lesions past the chiasm produce contralateral defects. Lesions of the optic tract result in a loss of visual input from the contralateral visual field. For example, a lesion of the right optic tract results in a loss of input from the left visual field. This is called a homonymous hemianopia; in this example, a left homonymous hemianopia.

Lesions of the visual radiations are more common than lesions to the optic tract or lateral geniculate body and produce visual field defects (a contralateral homonymous hemianopia) similar to those of the optic tract if all fibers are involved.

Lesions restricted to the lateral fibers in Meyer loop, usually in the temporal lobe, result in a loss of visual input from the contralateral upper quarter of the visual field. For example, a lesion of the temporal fibers in the **right** visual radiation results in loss of visual input from the upper left quarter of the field (a **left** superior quadrantanopia).

Lesions restricted to the medial fibers in the visual radiation in the parietal lobe result in a loss of visual input from the contralateral lower quarter of the field (an inferior quadrantanopia).

Lesions inside the primary visual cortex are equivalent to those of the visual radiations, resulting in a contralateral homonymous hemianopsia, except that macular (central) vision is spared.

Lesions of the cuneus gyrus are equivalent to lesions restricted to the parietal fibers of the visual radiation, with macular sparing.

Lesions of the lingula are similar to lesions of the Meyer's loop fibers except for the presence of macular sparing. The pupillary light reflex is spared in lesions of the radiations or inside visual cortex because fibers of the pupillary light reflex leave the optic tracts to terminate in the pretectal area. The combination of blindness with intact pupillary reflexes is termed cortical blindness.

Chapter Summary

- The eyeball is formed by 3 layers: the sclera, choroid, and retina. The shape of the lens is modified for near and far vision by the ciliary muscle during the accommodation reflex. The sclera is the external layer and continues anteriorly as the cornea, which is transparent and allows light to enter the eye. The intermediate choroid layer is highly vascularized and pigmented. Anteriorly, the choroid layer forms the ciliary body and iris. The retina contains the photoreceptive layer of rods (for night vision and dim light) and cones (for color vision and high visual acuity).
- The axons of the ganglionic cells of the retina form the optic nerve at the optic disc.
- The visual pathway is a 3-neuron pathway with the first neuron (bipolar neurons) and the second neuron (ganglionic neurons) located in the retina. The ganglionic axons project from the retina through the optic nerve, optic chiasm, and optic tract to synapse with the third neuron located in the lateral geniculate body of the thalamus. These thalamic axons then project via the optic radiations (geniculocalcarine tract) in the parietal lobe to reach the primary visual (striate) cortex at the posterior pole of the occipital lobe. Because the lens inverts images like a camera, each nasal retina receives information from the temporal visual fields, and each temporal retina receives information from the nasal visual field. At the optic chiasm, the fibers from the nasal half of each retina decussate while the optic fibers from the temporal half of each retina pass through the chiasm without decussating. Thus, central to the chiasm ipsilateral visual fields project through the contralateral visual pathways. Lesions at the lateral aspect of the optic chiasm produce ipsilateral nasal hemianopsia, whereas midline lesions at the chiasm produce bitemporal heteronymous hemianopsia. Any lesion central to the chiasm results in contralateral homonymous hemianopsia.
- In addition, visual pathways carry optic fibers from the superior and inferior quadrants of the visual fields through the retina to the lateral geniculate body. The projections of the superior quadrants to the lower retina reach the lateral geniculate body laterally, synapse, and leave through the lateral course of Meyer loop in the temporal lobe before rejoining the optic radiation to reach the lower (lingual) gyrus of the striate cortex. Thus, lesions of the temporal lobe affecting Meyer loop result in contralateral homonymous superior quadrantanopia. Inferior quadrants of the visual fields project to the upper retina and then to the medial aspect of the lateral geniculate body. After synapsing in the geniculate body, the axons project completely through the optic radiations to reach the upper (cuneus) gyrus of the striate cortex. Lesions of these more medial fibers produce contralateral homonymous inferior quadrantanopia. Vascular lesions of the striate cortex due to occlusion of the posterior cerebral artery result in contralateral homonymous hemianopia with macular sparing.

Diencephalon

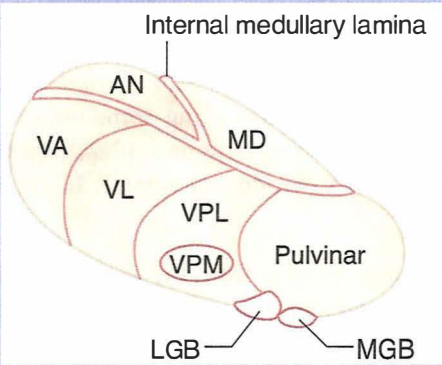
9

The diencephalon can be divided into 4 parts: the thalamus, the hypothalamus, the epithalamus, and the subthalamus.

Diencephalon

Table IV-9-1. Thalamus

Thalamus—serves as a major sensory relay for information that ultimately reaches the neocortex. Motor control areas (basal ganglia, cerebellum) also synapse in the thalamus before reaching the cortex. Other nuclei regulate states of consciousness.

	Thalamic Nuclei	Input	Output
	VPL	Sensory from body and limbs	Somatosensory cortex
	VPM	Sensory from face, taste	Somatosensory cortex
	VA/VL	Motor info from BG, cerebellum	Motor cortices
	LGB	Visual from optic tract	First-degree visual cortex
	MGB	Auditory from inferior colliculus	First-degree auditory cortex
	AN	Mamillary nucleus (via mamillothalamic tract)	Cingulate gyrus (part of Papez circuit)
	MD	(Dorsomedial nucleus). Involved in memory Damaged in Wernicke-Korsakoff syndrome	
	Pulvinar	Helps integrate somesthetic, visual, and auditory input	
	Midline/intralaminar	Involved in arousal	

Abbreviations: AN, anterior nuclear group; BG, basal ganglia; LGB, lateral geniculate body; MD, mediodorsal nucleus; MGB, medial geniculate body; VA, ventral anterior nucleus; VL, ventral lateral nucleus; VPL, ventroposterolateral nucleus; VPM, ventroposteromedial nucleus

THALAMUS

The thalamus serves as the major sensory relay for the ascending tactile, visual, auditory, and gustatory information that ultimately reaches the neocortex. Motor control areas such as the basal ganglia and cerebellum also synapse in thalamic nuclei before they reach their cortical destinations. Other nuclei participate in the regulation of states of consciousness.

Clinical Correlate

Thiamine deficiency in alcoholics results in degeneration of the dorsomedial nucleus of thalamus and the mammillary bodies, hippocampus, and vermis of the cerebellum (see Chapter IV-10).

Clinical Correlate

Thalamic pain syndrome affects the ventral nuclear group. Patients present with burning, aching pain in contralateral limbs or body. Involvement of the dorsal column-medial lemniscal part of VPL increases the sensitivity to pain and presents as contralateral loss of vibratory sense and gait ataxia. Thalamic pain syndrome is resistant to analgesic medications.

Major Thalamic Nuclei and Their Inputs and Outputs

Anterior nuclear group (part of the Papez circuit of limbic system)

Input is from the mammillary bodies via the mammillothalamic tract and from the cingulate gyrus; output is to the cingulate gyrus via the anterior limb of the internal capsule.

Medial nuclear group (part of limbic system)

Input is from the amygdala, prefrontal cortex, and temporal lobe; output is to the prefrontal cortex and cingulate gyrus. The most important nucleus is the dorso-medial nucleus.

Ventral nuclear group

Motor Nuclei

Ventral anterior nucleus (VA): Input to VA is from the globus pallidus, substantia nigra. Output is to the premotor and primary motor cortex.

Ventral lateral nucleus (VL): Input to VL is mainly from the globus pallidus and the dentate nucleus of the cerebellum. Output is to the primary motor cortex (Brodmann area 4).

Sensory Nuclei

Ventral posterolateral (VPL) nucleus: Input to VPL conveying somatosensory and nociceptive information ascends in the medial lemniscus and spinothalamic tract. Output is to primary somatosensory cortex (Brodmann areas 3, 1, and 2) of the parietal lobe.

Ventral posteromedial (VPM) nucleus: Input to VPM is from the ascending trigeminal and taste pathways. Output is to primary somatosensory cortex (Brodmann areas 3, 1, and 2) of the parietal lobe.

Medial geniculate body (nucleus): Input is from auditory information that ascends from the inferior colliculus. Output is to primary auditory cortex.

Lateral geniculate body (nucleus): Input is from the optic tract. Output is in the form of the geniculocalcarine or visual radiations that project to the primary visual (striate) cortex in the occipital lobe.

Midline and Intralaminar Nuclei

Midline and intralaminar nuclei receive input from the brain-stem reticular formation, and from the spinothalamic tract. Intralaminar nuclei send pain information to the cingulate gyrus.

These nuclei appear to be important in mediating desynchronization of the electroencephalogram (EEG) during behavioral arousal.

HYPOTHALAMUS

The hypothalamus is composed of numerous nuclei that have afferent and efferent connections with widespread regions of the nervous system, including the pituitary gland, the autonomic system, and the limbic system (Figure IV-9-1).

Table IV-9-2. Hypothalamus, Epithalamus, Subthalamus

Hypothalamus—helps maintain homeostasis; has roles in the autonomic, endocrine, and limbic systems

Hypothalamic Nuclei	Functions and Lesions
Lateral hypothalamic	Feeding center ; lesion → starvation
Ventromedial	Satiety center ; lesion → hyperphagia, obesity, savage behavior
Suprachiasmatic	Regulates circadian rhythms, receives direct retinal input
Supraoptic and paraventricular	Synthesizes ADH and oxytocin ; regulates water balance Lesion → diabetes insipidus , characterized by polydipsia and polyuria
Mamillary body	Input from hippocampus; damaged in Wernicke encephalopathy
Arcuate	Produces hypothalamic releasing and inhibiting factors and gives rise to tuberohypophyseal tract Has neurons that produce dopamine (prolactin-inhibiting factor)
Anterior region	Temperature regulation ; lesion → hyperthermia Stimulates the parasympathetic nervous system
Posterior region	Temperature regulation ; lesion → poikilothermia (inability to thermoregulate) Stimulates sympathetic nervous system
Preoptic area	Regulates release of gonotrophic hormones; contains sexually dimorphic nucleus Lesion before puberty → arrested sexual development; lesion after puberty → amenorrhea or impotence
Dorsomedial	Stimulation → savage behavior

Epithalamus—Consists of pineal body and habenular nuclei. The **pineal body** secretes melatonin with a **circadian rhythm**.

Subthalamus—The **subthalamic nucleus** is involved in **basal ganglia** circuitry. Lesion → **hemiballismus** (contralateral flinging movements of one or both extremities)

Abbreviation: ADH, antidiuretic hormone

Clinical Correlate

Dopaminergic projections from the arcuate nuclei inhibit prolactin secretion from the anterior pituitary. Lesions result in galactorrhea (milk discharge) and amenorrhea.

Clinical Correlate**Korsakoff Syndrome**

Lesions of the mammillary bodies occur in Korsakoff syndrome and are usually associated with thiamine deficiency associated with chronic alcoholism. Korsakoff syndrome results in both anterograde and retrograde amnesia with confabulations.

Major Hypothalamic Regions or Zones, and Their Nuclei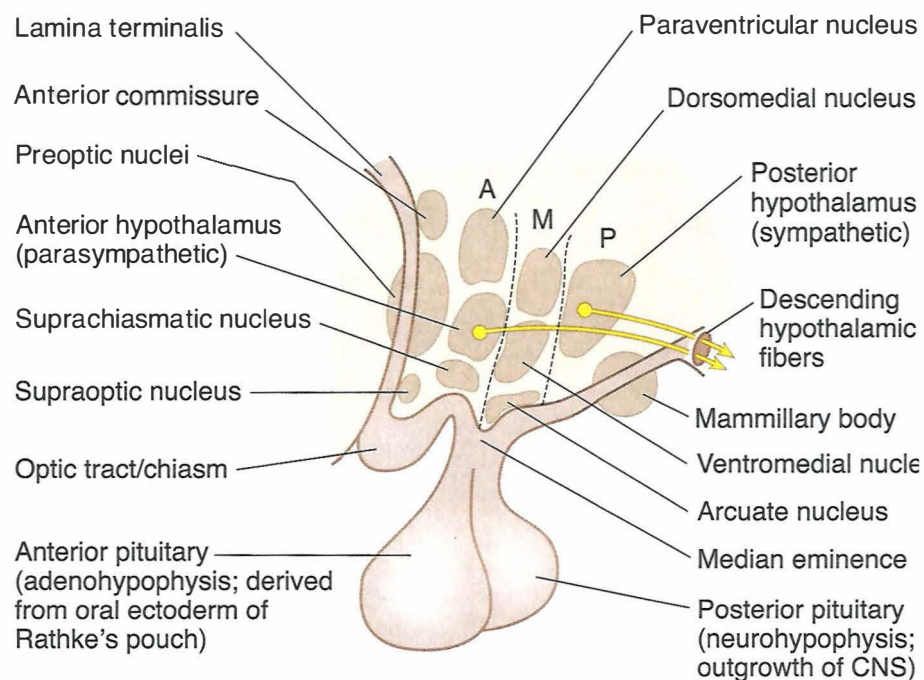 **A**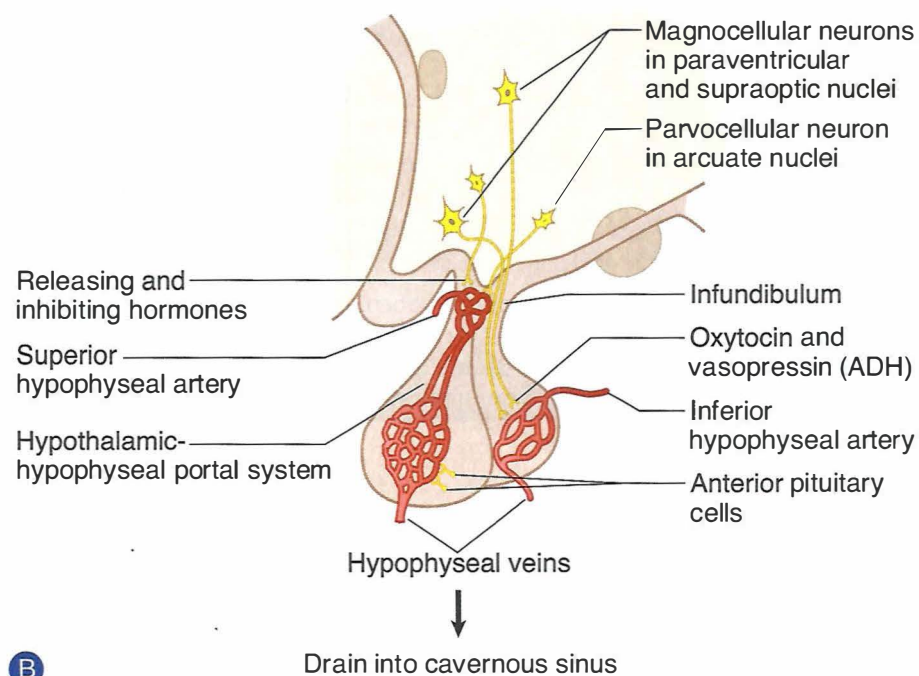 **B**

Figure IV-9-1. (A) Organization of the Hypothalamus (Sagittal Section)
(B) Secretory Mechanisms of the Adeno- and Neuro-Hypophysis

Anterior region

Paraventricular and Supraoptic Nuclei

These nuclei synthesize the neuropeptides antidiuretic hormone (ADH) and oxytocin. Axons arising from these nuclei leave the hypothalamus and course in the supraopticohypophysial tract, which carries neurosecretory granules to the posterior pituitary gland, where they are released into capillaries. Lesions of the supraoptic nuclei lead to diabetes insipidus, which is characterized by polydipsia (excess water consumption) and polyuria (excess urination).

Suprachiasmatic Nucleus

Visual input from the retina by way of the optic tract terminates in the suprachiasmatic nucleus. This information helps set certain body rhythms to the 24-hour light-dark cycle (circadian rhythms).

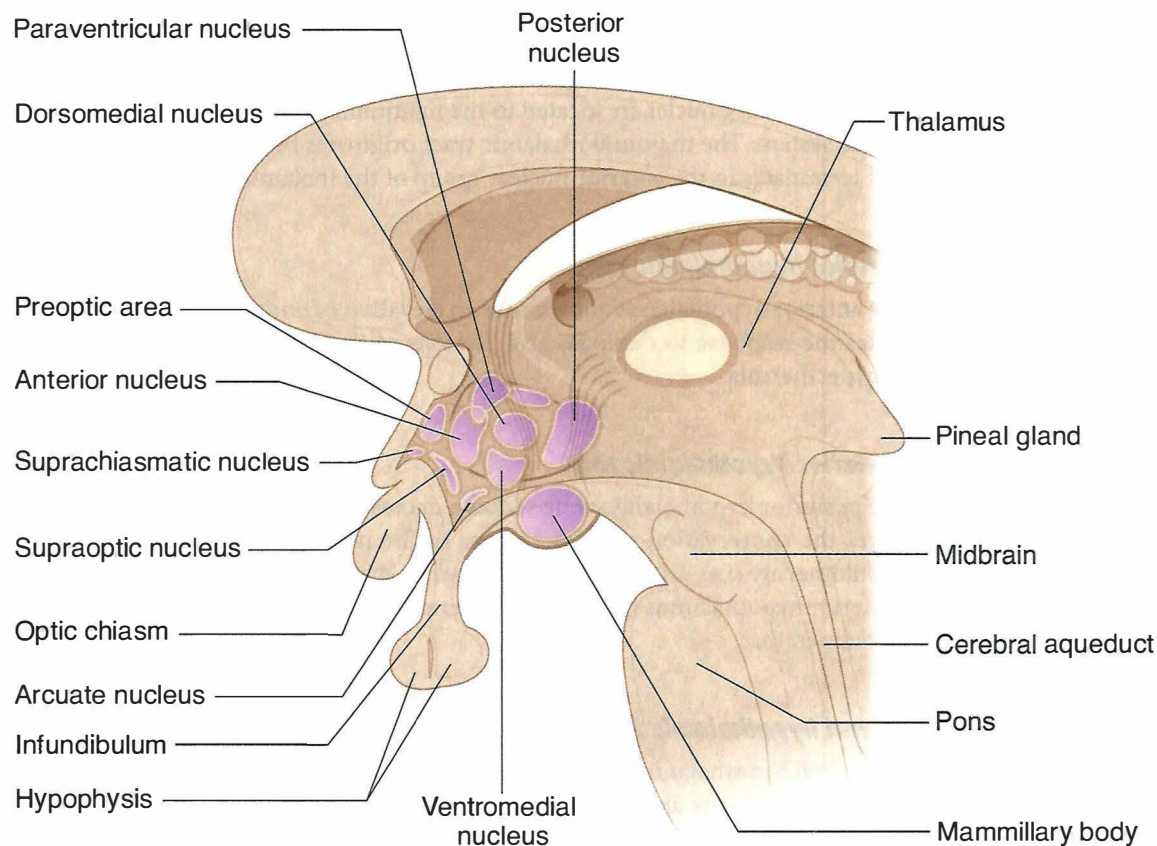

Figure IV-9-2. The Hypothalamic Nuclei

Tuberal region**Arcuate Nucleus**

Cells in the arcuate nucleus produce releasing hormones and inhibitory factors, which enter capillaries in the tuberoinfundibular tract and pass through the hypophyseal-portal veins to reach the secondary capillary plexus in the anterior pituitary gland. Releasing hormones and inhibitory factors influence the secretory activity of the acidophils and basophils in the anterior pituitary. (See Histology section.)

Ventromedial Nucleus

The ventromedial hypothalamus is a satiety center and regulates food intake. Lesions of the ventromedial hypothalamus result in obesity.

Posterior region**Mammillary Bodies**

The mammillary nuclei are located in the mammillary bodies and are part of the limbic system. The mamillothalamic tract originates in the mammillary nuclei and terminates in the anterior nuclear group of the thalamus.

Anterior hypothalamic zone

The anterior hypothalamic zone senses an elevation of body temperature and mediates the response to dissipate heat. Lesions of the anterior hypothalamus lead to hyperthermia.

Posterior hypothalamic zone

The posterior hypothalamic zone senses a decrease of body temperature and mediates the conservation of heat. Lesions of the posterior hypothalamus lead to poikilothermy (i.e., cold-blooded organisms). An individual with a lesion of the posterior hypothalamus has a body temperature that varies with the environmental temperature.

Lateral hypothalamic zone

The lateral hypothalamic zone is a feeding center; lesions of the lateral hypothalamus produce severe aphagia.

Preoptic area

The preoptic area is sensitive to androgens and estrogens, whereas other areas influence the production of sex hormones through their regulation of the anterior pituitary. Before puberty, hypothalamic lesions here may arrest sexual development.

After puberty, hypothalamic lesions in this area may result in amenorrhea or impotence.

EPITHALAMUS

The epithalamus is the part of the diencephalon located in the region of the posterior commissure that consists of the pineal body and the habenular nuclei.

The pineal body is a small, highly vascularized structure situated above the posterior commissure and attached by a stalk to the roof of the third ventricle.

The pineal body contains pinealocytes and glial cells but no neurons. Pinealocytes synthesize melatonin, serotonin, and cholecystokinin.

The pineal gland plays a role in growth, development, and the regulation of circadian rhythms.

Environmental light regulates the activity of the pineal gland through a retinal–suprachiasmatic–pineal pathway.

The subthalamus is reviewed with the basal ganglia.

Clinical Correlate

Precocious Puberty

In young males, pineal lesions may cause precocious puberty.

Pineal Tumors

Pineal tumors may cause obstruction of CSF flow and increased intracranial pressure. Compression of the upper midbrain and pretectal area by a pineal tumor results in Parinaud syndrome, in which there is impairment of conjugate vertical gaze and pupillary reflex abnormalities.

Chapter Summary

- The diencephalon is divided into 4 parts: thalamus, hypothalamus, epithalamus, and subthalamus.
- The thalamus is the major sensory relay for many sensory systems. The long tracts of spinal cord and the trigeminal system synapse in the ventral posterolateral (VPL) and ventral posteromedial (VPM) nuclei, respectively. Auditory input is to the medial geniculate body, and the visual input is to the lateral geniculate body. Motor projections from the basal ganglia and cerebellum synapse in the ventral anterior and ventral lateral nuclei.
- The hypothalamus contains nuclei that have fiber connections with many areas of the nervous system, including the pituitary gland in the anterior and tuberal regions of the hypothalamus. Other areas control eating, drinking, body temperature, and provide connections with the limbic system.
- The epithalamus consists mainly of the pineal gland, which plays a major role in the regulation of circadian rhythms.
- The subthalamic projections are important circuits related to the basal ganglia.

GENERAL FEATURES

The surface of the cerebral cortex is highly convoluted with the bulges or eminences, referred to as gyri; and the spaces separating the gyri, called sulci (Figures IV-10-1 and IV-10-2). Lobes of the cerebrum are divided according to prominent gyri and sulci that are fairly constant in humans. Two prominent sulci on the lateral surface are key to understanding the divisions of the hemispheres. The lateral fissure (of Sylvius) separates the frontal and temporal lobes rostrally; further posteriorly, it partially separates the parietal and the temporal lobes. The central sulcus (of Rolando) is situated roughly perpendicular to the lateral fissure. The central sulcus separates the frontal and the parietal lobes. The occipital lobe extends posteriorly from the temporal and parietal lobes, but its boundaries on the lateral aspect of the hemisphere are indistinct. On the medial aspect of the hemisphere, the frontal and parietal lobes are separated by a cingulate sulcus from the cingulate gyrus. The cingulate is part of an artificial limbic lobe. Posteriorly, the parieto-occipital sulcus separates the parietal lobe from the occipital lobe. The calcarine sulcus divides the occipital lobe horizontally into a superior cuneus and an inferior lingual gyrus.

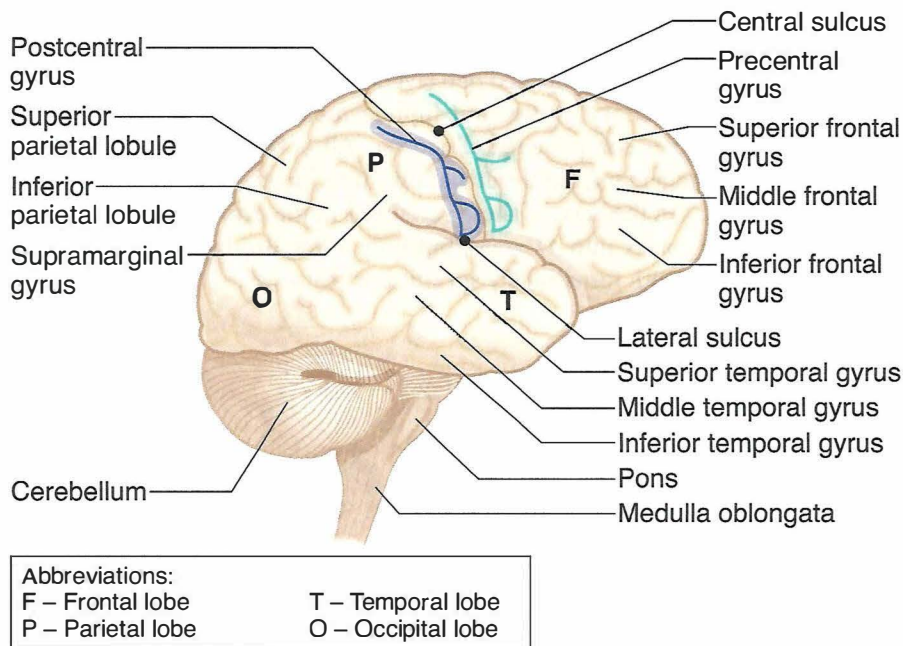

Figure IV-10-1. Lateral View of the Right Cerebral Hemisphere

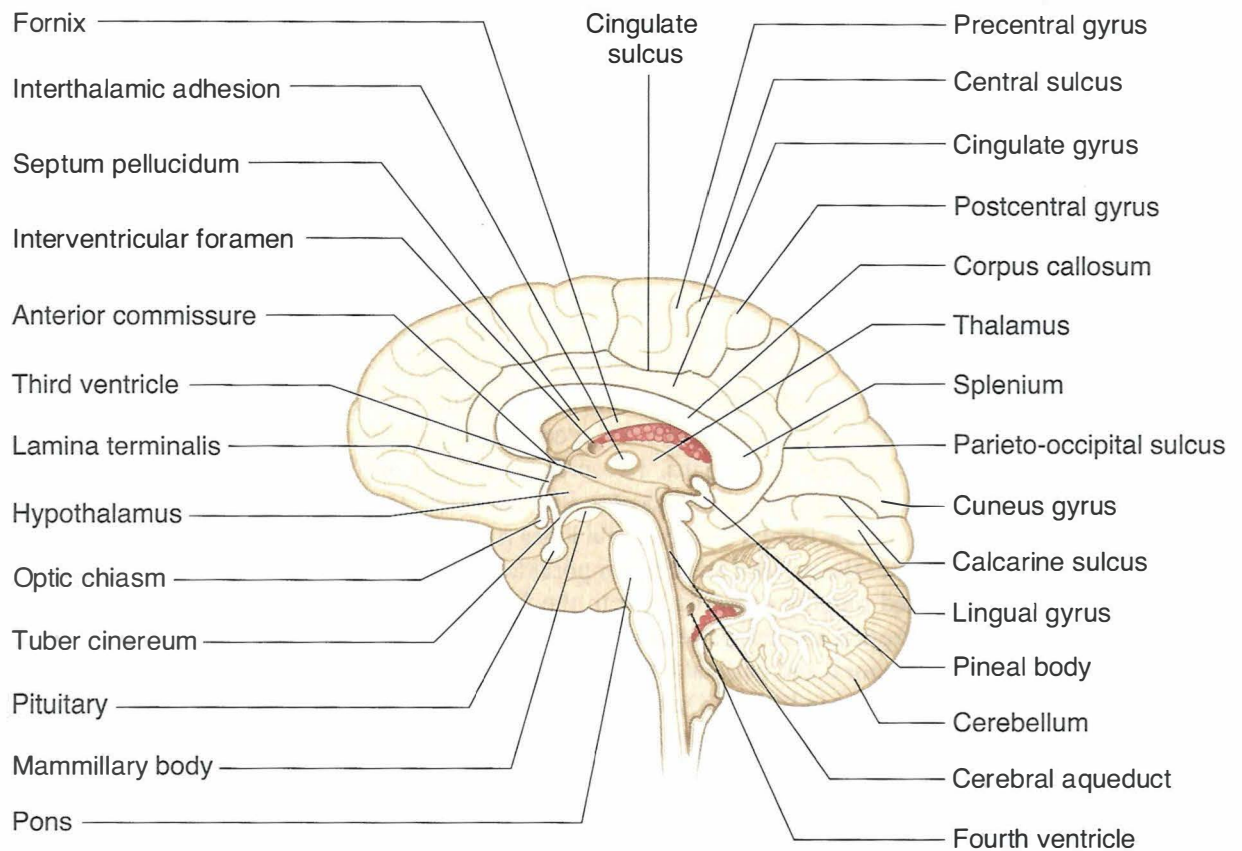

Figure IV-10-2. Medial View of the Right Cerebral Hemisphere

About 90% of the cortex is composed of 6 layers, which form the neocortex (Figure IV-10-5). The olfactory cortex and hippocampal formation are 3-layered structures and together comprise the allocortex. All of the neocortex contains a 6-layer cellular arrangement, but the actual structure varies considerably between different locations. On the basis of these variations in the cytoarchitecture, Brodmann divided the cortex into 47 areas, but only a few Brodmann numbers are used synonymously with functionally specific cortical areas.

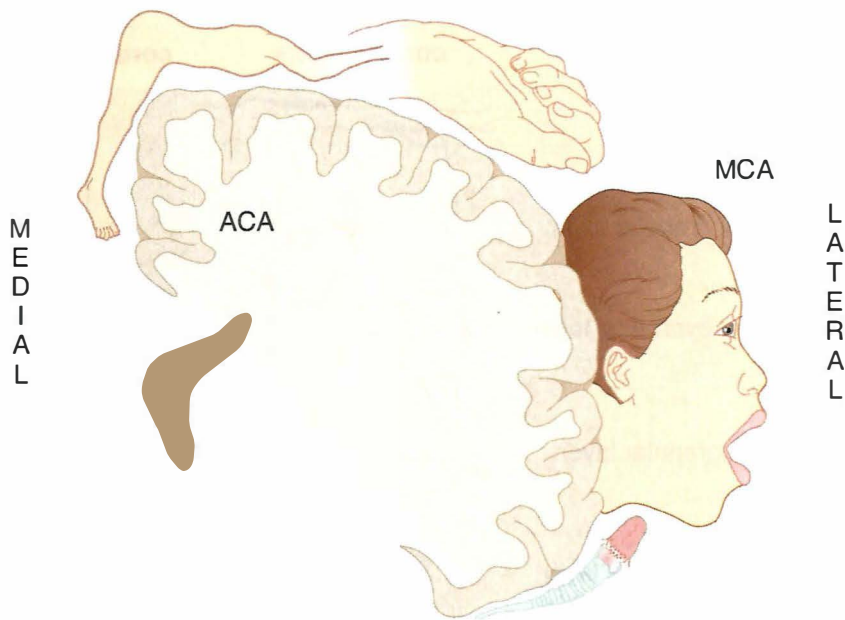

Figure IV-10-3. Motor Homunculus in Precentral Gyrus (Area 4) Frontal Lobe (Coronal Section)

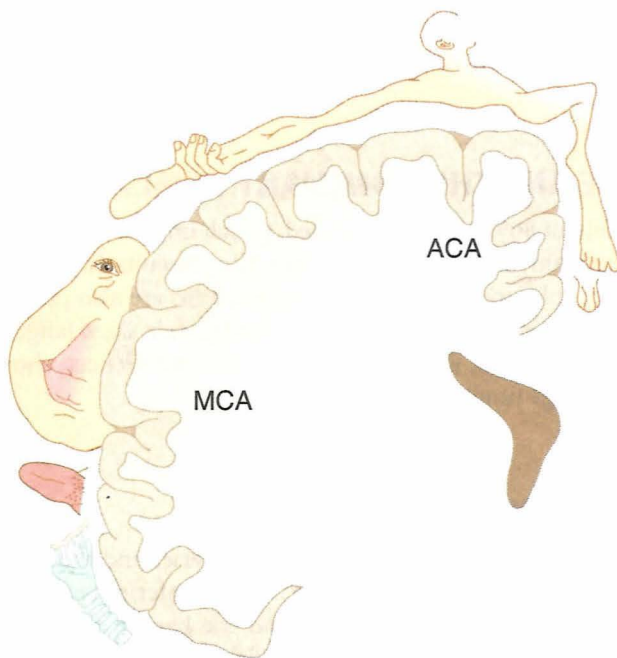

Figure IV-10-4. Sensory Homunculus in Postcentral Gyrus (Areas 3, 1, 2) Parietal Lobe (Coronal Section)

Note

The internal granular layer is the site of termination of the thalamocortical projections. In primary visual cortex, these fibers form a distinct Line of Gennari. The internal pyramidal layer gives rise to axons that form the corticospinal and corticobulbar tracts.

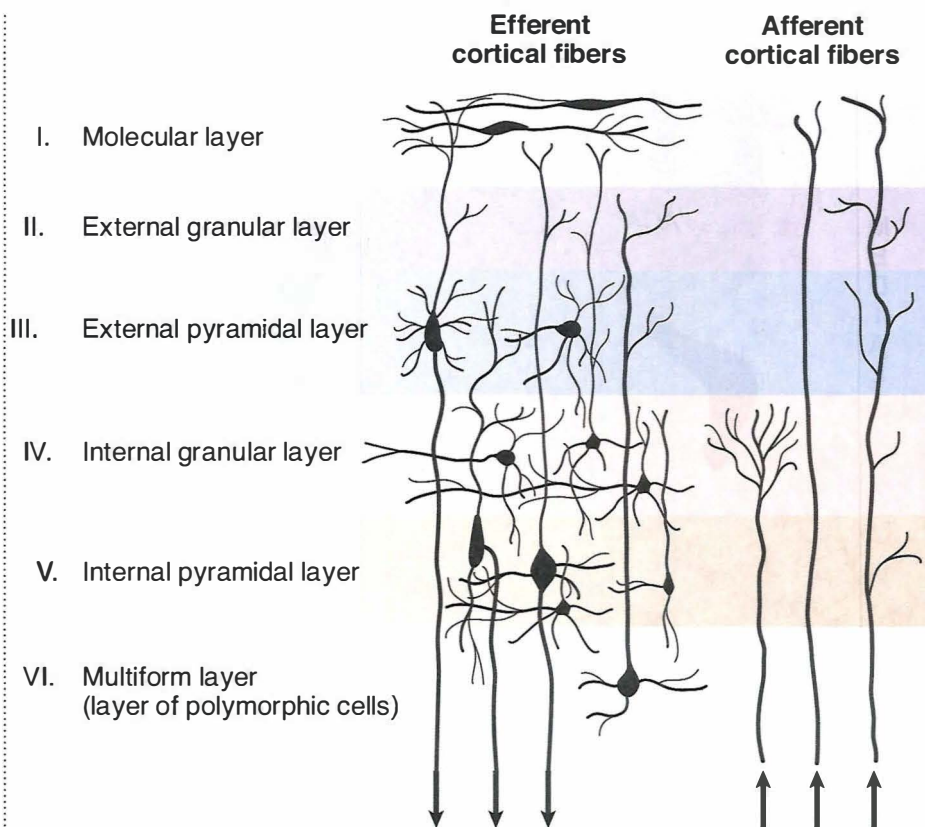

Figure IV-10-5. The Six-Layered Neocortex

LANGUAGE AND THE DOMINANT HEMISPHERE

Most people (about 80%) are right-handed, which implies that the left side of the brain has more highly developed hand-controlling circuits. In the vast majority of right-handed people, speech and language functions are also predominantly organized in the left hemisphere. Most left-handed people show language functions bilaterally, although a few, with strong left-handed preferences, show right-sided speech and language functions.

BLOOD SUPPLY

The cortex is supplied by the 2 internal carotid arteries and the 2 vertebral arteries (Figures IV-10-6 and IV-10-7). On the base (or inferior surface) of the brain, branches of the internal carotid arteries and the basilar artery anastomose to form the circle of Willis. The anterior part of the circle lies in front of the optic chiasm, whereas the posterior part is situated just below the mammillary bodies. The circle of Willis is formed by the terminal part of the internal carotid arteries; the proximal parts of the anterior and posterior cerebral arteries and the anterior and posterior communicating arteries. The middle, anterior, and posterior cerebral arteries, which arise from the circle of Willis, supply all of the cerebral cortex, basal ganglia, and diencephalon.

The internal carotid artery arises from the bifurcation of the common carotid and enters the skull through the carotid canal. It enters the subarachnoid space and terminates by dividing into the anterior and middle cerebral arteries.

Just before splitting into the middle and anterior cerebral arteries, the internal carotid artery gives rise to the ophthalmic artery. The ophthalmic artery enters the orbit through the optic canal and supplies the eye, including the retina and optic nerve.

The middle cerebral artery is the larger terminal branch of the internal carotid artery. It supplies the bulk of the lateral surface of the hemisphere. Exceptions are the superior inch of the frontal and parietal lobes, which are supplied by the anterior cerebral artery, and the inferior part of the temporal lobe and the occipital pole, which are supplied by the posterior cerebral artery. The middle cerebral artery also supplies the genu and posterior limb of the internal capsule and the basal ganglia.

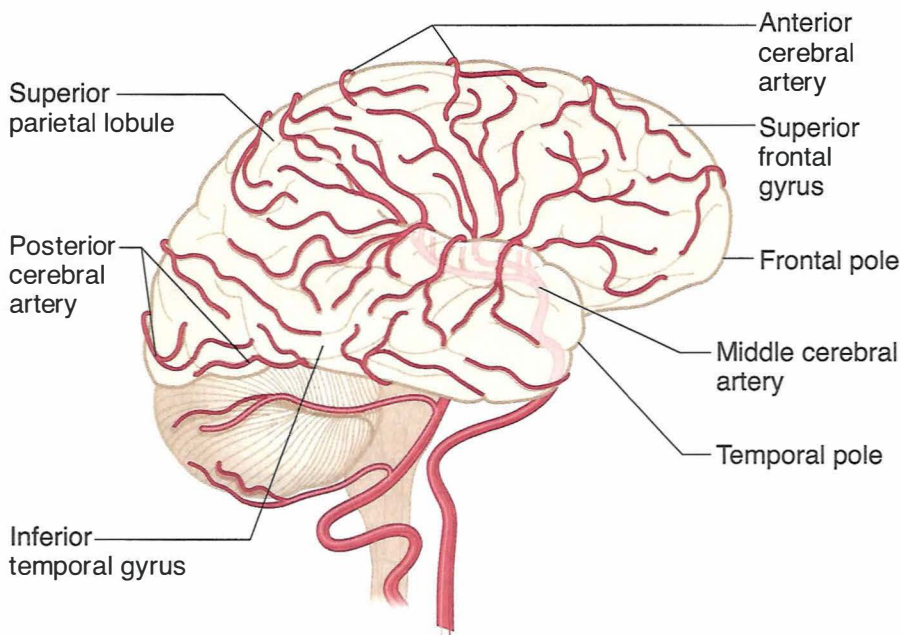

Figure IV-10-6. The Distributions of the Cerebral Arteries: Part 1

The anterior cerebral artery is the smaller terminal branch of the internal carotid artery. It is connected to the opposite anterior cerebral artery by the anterior communicating artery, completing the anterior part of the circle of Willis. The anterior cerebral artery supplies the medial surface of the frontal and parietal lobes, which include motor and sensory cortical areas for the pelvis and lower limbs. The anterior cerebral artery also supplies the anterior four-fifths of the corpus callosum and approximately 1 inch of the frontal and parietal cortex on the superior aspect of the lateral aspect of the hemisphere.

Occlusion of the anterior cerebral artery results in spastic paresis of the contralateral lower limb and anesthesia of the contralateral lower limb. Urinary incontinence may be present, but this usually occurs only with bilateral damage. A transcortical apraxia of the left limbs may result from involvement of the anterior portion of the corpus callosum. A transcortical apraxia occurs because the left hemisphere (language dominant) has been disconnected from the motor cortex of the right hemisphere. The anterior cerebral artery also supplies the anterior limb of the internal capsule.

Clinical Correlate

Occlusion of the middle cerebral artery results in spastic paresis of the contralateral lower face and upper limb and anesthesia of the contralateral face and upper limb.

An aphasia (e.g., Broca, Wernicke, or conduction) may result when branches of the left middle cerebral artery are affected, and left-sided neglect may be seen with a blockage of branches of the right middle cerebral artery to the right parietal lobe.

The middle cerebral artery also supplies the proximal parts of the visual radiations as they emerge from the lateral geniculate nucleus of the thalamus and course in Meyer's loop. These fibers course into the temporal lobe before looping posteriorly to rejoin the rest of the visual radiation fibers.

Occlusion of the branches that supply Meyer's loop fibers in the temporal lobe results in a contralateral superior quadrantanopsia.

Note

The middle cerebral artery (MCA) supplies:

- the lateral surface of the frontal, parietal, and upper temporal lobes
- the posterior limb and genu of the internal capsule
- most of the basal ganglia

Note**The anterior cerebral artery (ACA) Supplies:**

1. Medial surface of frontal and parietal lobes
2. Anterior four-fifths of corpus callosum*
3. Anterior limb of internal capsule

The posterior cerebral artery (PCA) Supplies:

1. Occipital lobe
2. Lower temporal lobe
3. Splenium
4. Midbrain

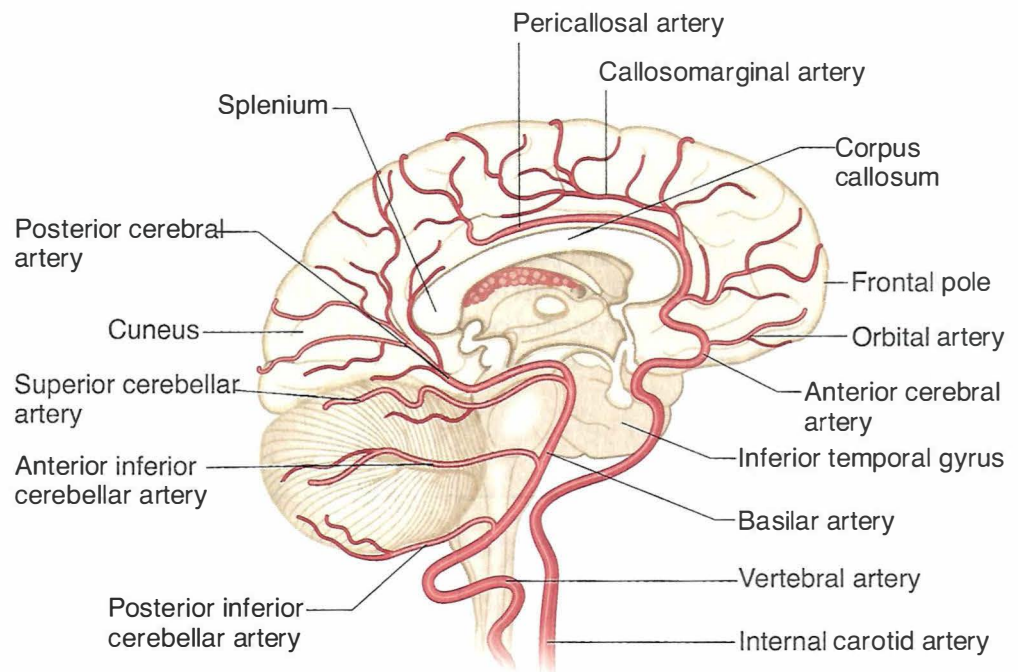

**Figure IV-10-7.** The Distributions of the Cerebral Arteries: Part 2**Clinical Correlate**

The most common aneurysm site in the circle of Willis is where the anterior communicating artery joins an anterior cerebral artery.

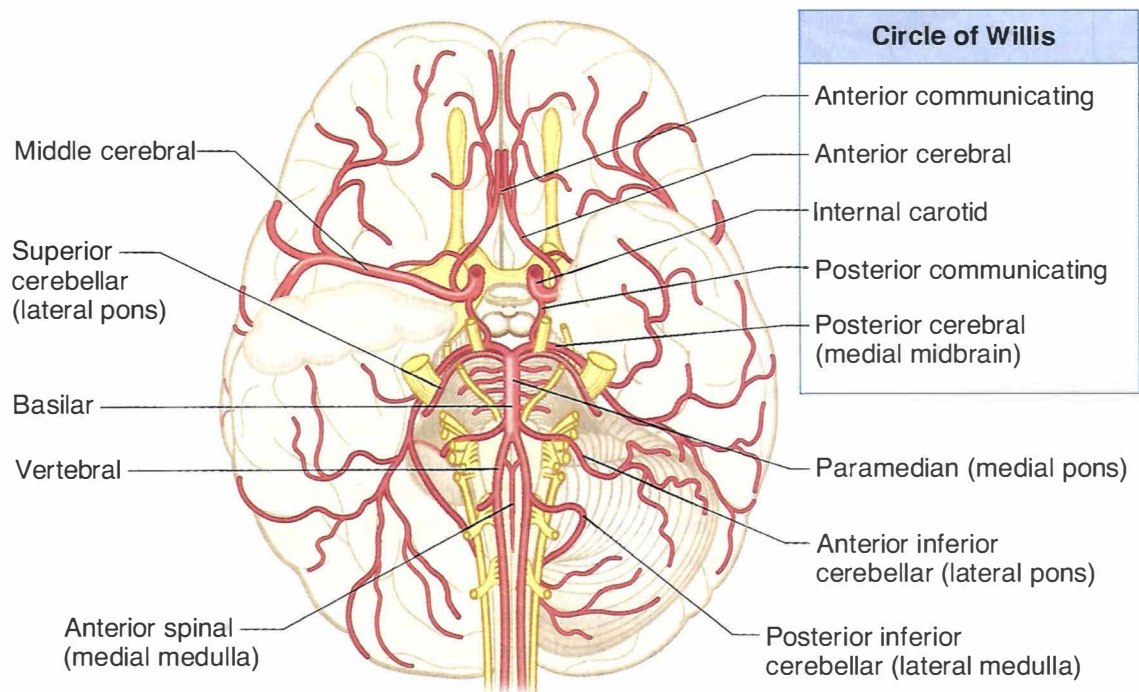

**Figure IV-10-8.** Arterial Supply of the Brain

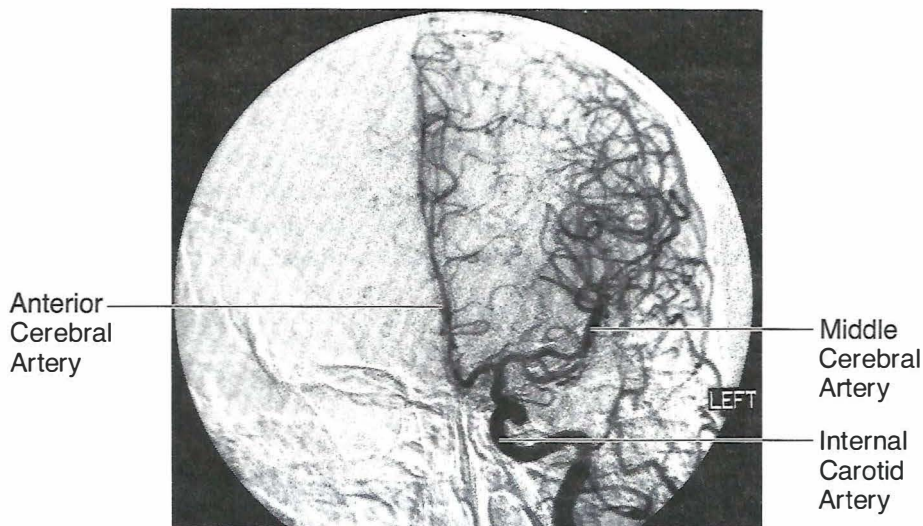

Figure IV-10-9. Anteroposterior View of Left Internal Carotid

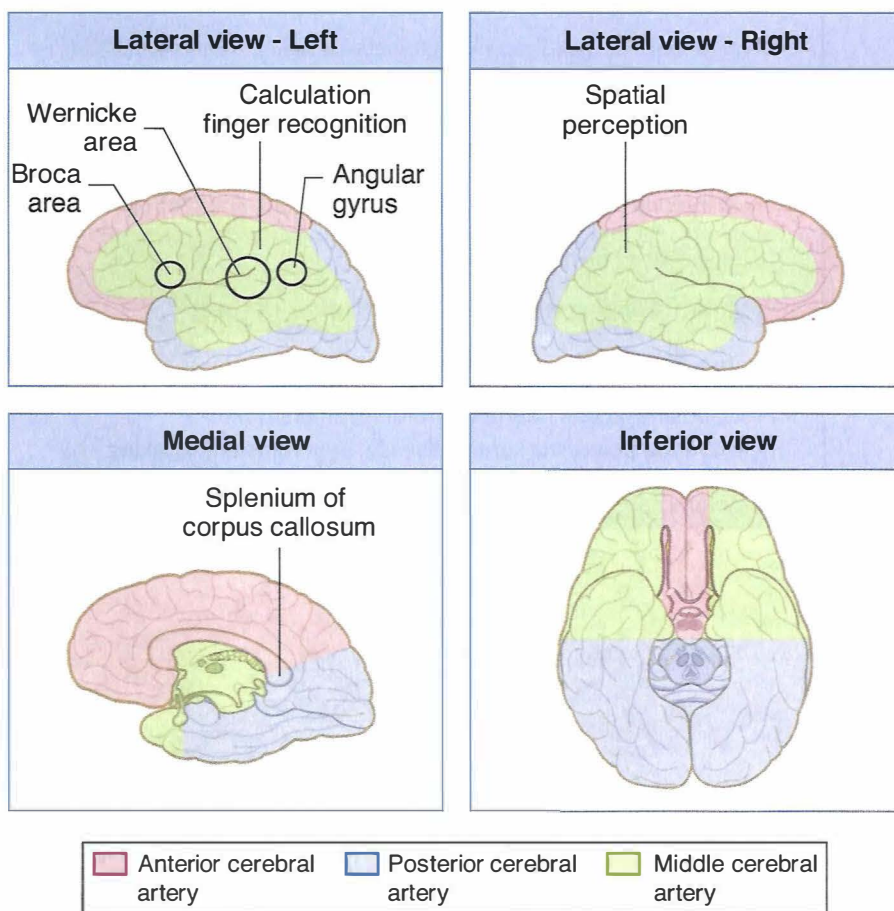

Figure IV-10-10. Territories Supplied by the Cerebral Arteries

The posterior cerebral artery is formed by the terminal bifurcation of the basilar artery. The posterior communicating artery arises near the termination of the internal carotid artery and passes posteriorly to join the posterior cerebral artery. The posterior communicating arteries complete the circle of Willis by joining the vertebralbasilar and carotid circulations. The posterior cerebral artery supplies the occipital and temporal cortex on the inferior and lateral surfaces of the hemisphere, the occipital lobe and posterior 2/3 of the temporal lobe on the medial surface of the hemisphere, and the thalamus and subthalamic nucleus.

Occlusion of the posterior cerebral artery results in a homonymous hemianopia of the contralateral visual field with macular sparing.

Table IV-10-1. Cerebrovascular Disorders

Disorder	Types	Key Concepts
Cerebral infarcts	Thrombotic	Anemic/pale infarct; usually atherosclerotic complication
	Embolic	Hemorrhagic/red infarct; from heart or atherosclerotic plaques; middle cerebral artery most vulnerable to emboli
	Hypotension	“Watershed” areas and deep cortical layers most affected
	Hypertension	Lacunar infarcts; basal ganglia , internal capsule, and pons most affected
Hemorrhages	Epidural hematoma	Almost always traumatic Rupture of middle meningeal artery after skull fracture Lucid interval before loss of consciousness (“talk and die” syndrome)
	Subdural hematoma	Usually caused by trauma Rupture of bridging veins (drain brain to dural sinuses)
	Subarachnoid hemorrhage	Ruptured berry aneurysm is most frequent cause Predisposing factors: Marfan syndrome, Ehlers-Danlos type 4, adult polycystic kidney disease, hypertension, smoking
	Intracerebral hemorrhage	Common causes: hypertension, trauma, infarction

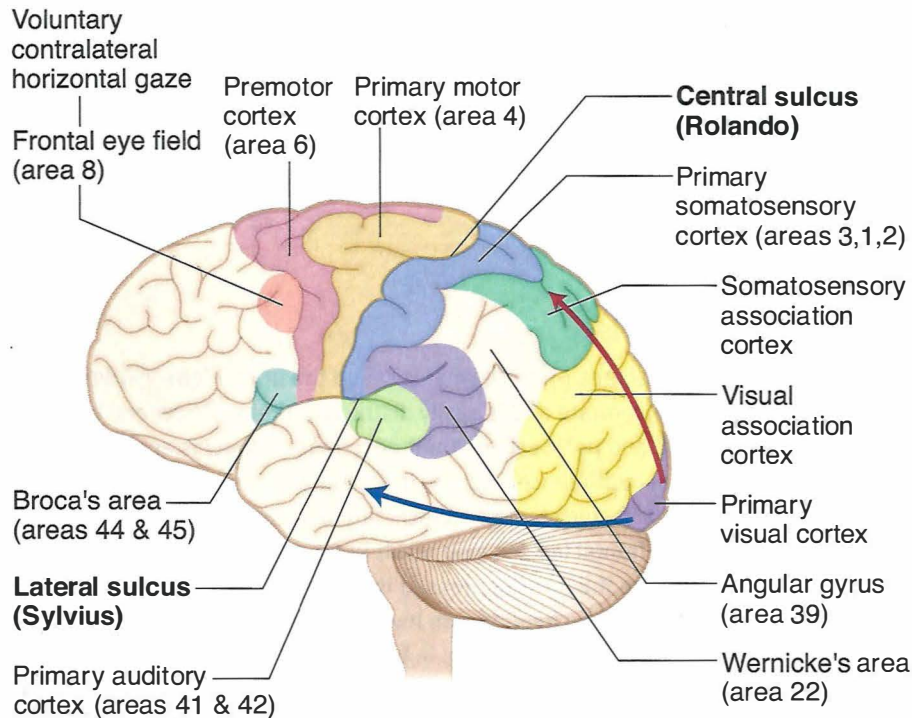

Figure IV-10-11. Cerebral Cortex: Functional Areas of Left (Dominant) Hemisphere

Frontal Lobe

A large part of the frontal cortex rostral to the central sulcus is related to the control of movements, primarily on the opposite side of the body. These areas include primary motor cortex (Brodmann area 4), premotor cortex (area 6), the frontal eye field (area 8), and the motor speech areas of Broca (area 44 and 45). Traditionally, area 4 is considered the primary motor cortex. It is in the precentral gyrus, immediately anterior to the central sulcus, and contains an orderly skeletal motor map of the contralateral side of the body (Figure IV-10-11).

The muscles of the head are represented most ventrally closest to the lateral fissure; then, proceeding dorsally, are the regions for the neck, upper limb, and trunk on the lateral aspect of the hemisphere. On the medial aspect of the hemisphere is the motor representation for the pelvis and lower limb.

Premotor cortex

Just anterior to area 4 is the premotor cortex (area 6). Neurons here are particularly active prior to the activation of area 4 neurons, so it is thought that the premotor cortex is involved in the planning of motor activities. Damage here results in an apraxia, a disruption of the patterning and execution of learned motor movements. Individual movements are intact, and there is no weakness, but the patient is unable to perform movements in the correct sequence.

Clinical Correlate

Lesion of the Frontal Eye Field

The frontal eye field lies in front of the motor cortex in Brodmann area 8. This cortical area is the center for contralateral horizontal gaze. A lesion here results in an inability to make voluntary eye movements toward the contralateral side. Because the activity of the intact frontal eye field in the opposite cortex would also be unopposed after such a lesion, the result is conjugate slow deviation of the eyes toward the side of the lesion.

If motor cortex is involved in the lesion, the patient may have a contralateral spastic paresis. The intact frontal eye field in the opposite hemisphere deviates the eyes **away** from the paralyzed limbs.

Prefrontal cortex

The prefrontal cortex is located in front of the premotor area and represents about a quarter of the entire cerebral cortex in the human brain. This area is involved in organizing and planning the intellectual and emotional aspects of behavior, much as the adjacent premotor cortex is involved in planning its motor aspects.

Clinical Correlate

Lesions in the Prefrontal Area

Lesions in the prefrontal area produce what is called the frontal lobe syndrome. The patient cannot concentrate and is easily distracted; there is a general lack of initiative, foresight, and perspective. Another common aspect is apathy (i.e., severe emotional indifference). Apathy is usually associated with abulia, a slowing of intellectual faculties, slow speech, and decreased participation in social interactions. Prefrontal lesions also result in the emergence of infantile suckling or grasp reflexes that are suppressed in adults. In the suckling reflex, touching the cheek causes the head to turn toward the side of the stimulus as the mouth searches for a nipple to suckle. In the grasp reflex, touching the palm of the hand results in a reflex closing of the fingers, which allows an infant to grasp anything that touches the hand.

Clinical Correlate

Expressive Aphasia

Broca area is just anterior to the motor cortex region that provides upper motoneuron innervation of cranial nerve motor nuclei. This area in the left or dominant hemisphere is the center for motor speech and corresponds to Brodmann areas 44 and 45. Damage to Broca area produces a motor, nonfluent, or expressive aphasia that reflects a difficulty in piecing together words to produce expressive speech. Patients with this lesion can understand written and spoken language but normally say almost nothing. When pressed on a question such as “What did you do today?” they might reply “Went town.” The ability to write is usually also affected in a similar way (agraphia) in all aphasias, although the hand used for writing can be used normally in all other tasks. Patients are keenly aware of and frustrated by an expressive aphasia, because of their lack of the ability to verbalize their thoughts orally or in writing.

Broca area damage often extends posteriorly into the primary motor cortex and might be combined with a contralateral paralysis of the muscles of the lower face, resulting in a drooping of the corner of the mouth. If the lesion is larger, the patient might have a spastic hemiparesis of the contralateral upper limb.

Parietal Lobe

Primary somatosensory cortex

The parietal lobe begins just posterior to the central sulcus with the postcentral gyrus. The postcentral gyrus corresponds to Brodmann areas 3, 1, and 2 and contains primary somatosensory cortex. Like primary motor cortex, there is a similar somatotopic representation of the body here, with head, neck, upper limb, and trunk represented on the lateral aspect of the hemisphere, and pelvis and lower limb represented medially. These areas are concerned with discriminative touch, vibration, position sense, pain, and temperature. Lesions in somatosensory cortex result in impairment of all somatic sensations on the opposite side of the body, including the face and scalp.

Posterior parietal association cortex

Just posterior and ventral to the somatosensory areas is the posterior parietal association cortex, including Brodmann areas 5 and 7.

Clinical Correlate

Lesions, usually in the dominant hemisphere and which include areas 5 and 7 of the posterior parietal association areas, often result in apraxia (also seen with lesions to the premotor cortex). Apraxia is a disruption of the patterning and execution of learned motor movements. This deficit seems to reflect a lack of understanding how to organize the performance of a pattern of movements (i.e., what should be done first, then next, etc.). The patient may be unable, for example, to draw a simple diagram (constructional apraxia) or describe how to get from his home to his work.

Another deficit, with lesions of areas 5 and 7 is astereognosia (inability to recognize objects by touch). There is no loss of tactile or proprioceptive sensation; rather, it is the integration of visual and somatosensory information that is impaired. Both apraxia and astereognosia are more common after left hemisphere damage than in right hemisphere damage. The astereognosia is usually confined to the contralateral side of the body; in contrast, apraxia is usually bilateral. Apraxia is probably a result of the loss of input to the premotor cortex (area 6), which is involved in the actual organization of motor movements into a goal-directed pattern.

Wernicke area

The inferior part of the parietal lobe and adjacent part of the temporal lobe in the dominant (left) hemisphere, known as Wernicke area, are cortical regions that function in language comprehension. At a minimum, Wernicke area consists of area 22 in the temporal lobe but may also include areas 39 and 40 in the parietal lobe. Areas 39 (the angular gyrus) and 40 (the supramarginal gyrus) are regions of convergence of visual, auditory, and somatosensory information.

Note

Any blockage of the left middle cerebral artery that results in an aphasia (Broca Wernicke, conduction) or Gerstmann syndrome will also result in **agraphia**.

Clinical Correlate

Receptive Aphasia

Lesions in area 22 in the temporal lobe and area 39 or 40 in the parietal lobe produce a fluent, receptive, or Wernicke aphasia. The patient with Wernicke aphasia cannot comprehend spoken language and may or may not be able to read (alexia) depending on the extent of the lesion. The deficit is characterized by fluent verbalization but lacks meaning. Patients are paraphasic, often misusing words as if speaking using a “word salad.”

Patients with Wernicke aphasia are generally unaware of their deficit and show no distress as a result of their condition.

Gerstmann Syndrome

If the lesion is confined to just the angular gyrus (area 39), the result is a loss of ability to comprehend written language (alexia) and to write it (agraphia), but spoken language may be understood. Alexia with agraphia in pure angular gyrus lesions is often seen with 3 other unique symptoms: acalculia (loss of the ability to perform simple arithmetic problems), finger agnosia (inability to recognize one's fingers), and right-left disorientation. This constellation of deficits constitutes Gerstmann syndrome and underscores the role of this cortical area in the integration of how children begin to count, add, and subtract using their fingers.

Conduction Aphasia

There is a large fiber bundle connecting areas 22, 39, and 40 with Broca area in the frontal lobe, known as the superior longitudinal fasciculus (or the arcuate fasciculus). A lesion affecting this fiber bundle results in a conduction aphasia. In this patient, verbal output is fluent, but there are many paraphrases and word-finding pauses. Both verbal and visual language comprehension are also normal, but if asked to, the patient cannot repeat words or execute verbal commands by an examiner (such as “Count backwards beginning at 100”) and also demonstrates poor object naming. This is an example of a disconnect syndrome in which the deficit represents an inability to send information from one cortical area to another. As with an expressive aphasia, these patients are aware of the deficit and are frustrated by their inability to execute a verbal command that they fully understand.

Transcortical Apraxia

Lesions to the corpus callosum caused by an infarct of the anterior cerebral artery may result in another type of disconnect syndrome known as a transcortical apraxia. As in other cases of apraxia, there is no motor weakness, but the patient cannot execute a command to move the left arm. They understand the command, which is perceived in the Wernicke area of the left hemisphere, but the callosal lesion disconnects the Wernicke area from the right primary motor cortex so that the command cannot be executed. The patient is still able to execute a command to move the right arm because Wernicke area in the left hemisphere is able to communicate with the left primary motor cortex without using the corpus callosum.

(Continued)

Clinical Correlate (*Continued*)

Asomatognosia

The integration of visual and somatosensory information is important for the formation of the “body image” and awareness of the body and its position in space. Widespread lesions in areas 7, 39, and 40 in the nondominant right parietal lobe may result in unawareness or neglect of the contralateral half of the body, known as asomatognosia. Although somatic sensation is intact, the patients ignore half of their body and may fail to dress, undress, or wash the affected (left) side. Patients will have no visual field deficits, so they can see, but deny the existence of things in the left visual field. Asking them to bisect a horizontal line produces a point well to the right of true center. If asked to draw a clock face from memory, they will draw only the numbers on the right side, ignoring those on the left. Patients may deny that the left arm or leg belongs to them when the affected limb is passively brought into their field of vision. Patients may also deny their deficit, an anosognosia.

Occipital Lobe

The occipital lobe is essential for the reception and recognition of visual stimuli and contains primary visual and visual association cortex.

Visual cortex

The visual cortex is divided into striate (area 17) and extrastriate (areas 18 and 19). Area 17, also referred to as the primary visual cortex, lies on the medial portion of the occipital lobe on either side of the calcarine sulcus. Its major thalamic input is from the lateral geniculate nucleus. Some input fibers are gathered in a thick bundle that can be visible on the cut surface of the gross brain, called the line of Gennari. The retinal surface (and therefore the visual field) is represented in an orderly manner on the surface of area 17, such that damage to a discrete part of area 17 will produce a scotoma (i.e., a blind spot) in the corresponding portion of the visual field. A unilateral lesion inside area 17 results in a contralateral homonymous hemianopsia with macular sparing, usually caused by an infarct of a branch of the posterior cerebral artery. The area of the macula of the retina containing the fovea is spared because of a dual blood supply from both the posterior and middle cerebral arteries. The actual cortical area serving the macula is represented in the most posterior part of the occipital lobe. Blows to the back of the head or a blockage in occipital branches of the middle cerebral artery that supply this area may produce loss of macular representation of the visual fields. Bilateral visual cortex lesions result in cortical blindness; the patient cannot see, but pupillary reflexes are intact.

Visual association cortex

Anterior to the primary visual or striate cortex are extensive areas of visual association cortex. Visual association cortex is distributed throughout the entire occipital lobe and in the posterior parts of the parietal and temporal lobes. These regions receive fibers from the striate cortex and integrate complex visual input from both hemispheres. From the retina to the visual association cortex, information about form and color, versus motion, depth and spatial information are processed separately. Form and color information is processed by the parvocellular-blob system. This “cone stream” originates mainly in the central part of the retina, relays through separate layers of the lateral geniculate, and projects to blob zones

of primary visual cortex. Blob zones project to the inferior part of the temporal lobe in areas 20 and 21. Unilateral lesions here result in achromatopsia, a complete loss of color vision in the contralateral hemifields. Patients see everything in shades of gray. Additionally, these patients may also present with prosopagnosia, an inability to recognize faces.

Motion and depth are processed by the magnocellular system. This “rod stream” originates in the peripheral part of the retina, relays through separate layers of the lateral geniculate, and projects to thick stripe zones of primary visual cortex. Striped areas project through the middle temporal lobe to the parietal lobe in areas 18 and 19. Lesions here result in a deficit in perceiving visual motion; visual fields, color vision, and reading are unaffected.

Clinical Correlate

Visual Agnosia

Damage to parts of the temporal lobes involving the cone stream produces a visual agnosia. Visual agnosia is the inability to recognize visual patterns (including objects) in the absence of a visual field deficit. For example, you might show a patient with an object agnosia a pair of glasses, and the patient would describe them as 2 circles and a bar. Lesions in areas 20 and 21 of the temporal lobe that also include some destruction of adjacent occipital lobe in either hemisphere result in prosopagnosia, a specific inability to recognize faces. The patient can usually read and name objects. The deficiency is an inability to form associations between faces and identities. On hearing the voice of the same person, the patient can immediately identify the person.

Alexia Without Agraphia

A principal “higher-order” deficit associated with occipital lobe damage is alexia without agraphia (or pure word blindness). The patients are unable to read at all and, curiously, often have a color anomia (inability to name colors). However, they are able to write. This is another example of a disconnect syndrome in which information from the occipital lobe is not available to the parietal or frontal lobes to either understand or express what has been seen.

(Recall that alexia *with* agraphia—inability to read or write—occurs with lesions encompassing the angular gyrus in the dominant parietal lobe. The cause of the syndrome is usually an infarction of the left posterior cerebral artery that affects not only the anterior part of the occipital lobe but the splenium of the corpus callosum. Involvement of the left occipital cortex results in a right homonymous hemianopsia with macular sparing. Involvement of the splenium of the corpus callosum prevents visual information from the intact right occipital cortex from reaching language comprehension centers in the left hemisphere. Patients can see words in the left visual field but do not understand what the words mean.

Temporal Lobe

Primary auditory cortex

On its superior and lateral aspect, the temporal lobe contains the primary auditory cortex. Auditory cortex (areas 41 and 42) is located on the 2 transverse gyri of Heschl, which cross the superior temporal lobe deep within the lateral sulcus. Much of the remaining superior temporal gyrus is occupied by area 22 (auditory association cortex), which receives a considerable projection from both areas 41 and 42 and projects widely to both parietal and occipital cortices.

Patients with unilateral damage to the primary auditory cortex show little loss of auditory sensitivity but have some difficulty in localizing sounds in the contralateral sound field. Area 22 is a component of Wernicke area in the dominant hemisphere, and lesions here produce a Wernicke aphasia.

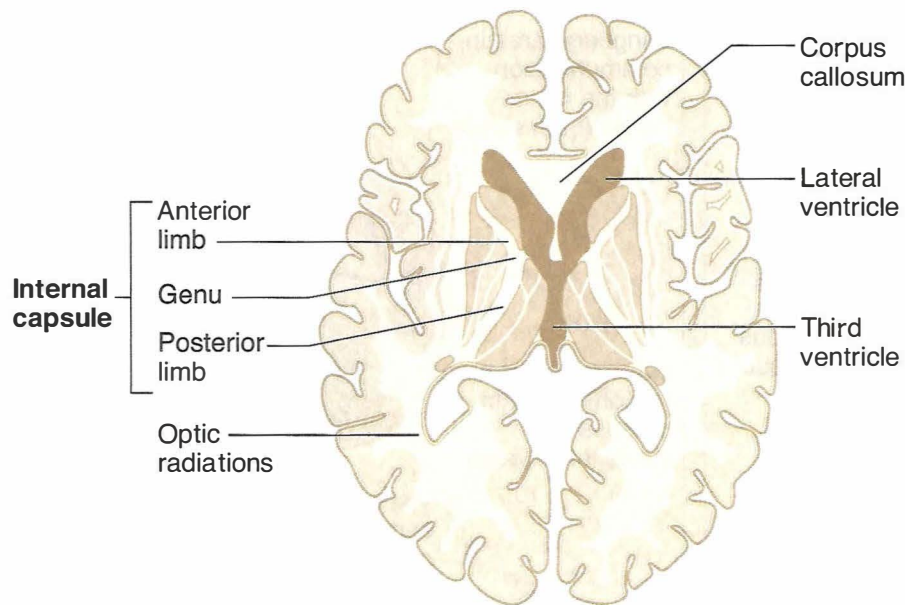

Figure IV-10-12. Internal Capsule: Arterial Supply

Figure IV-10-2. Internal Capsule: Arterial Supply

Internal Capsule	Arterial Supply	Tracts
Anterior limb	Medial striate br. of ACA	Thalamocortical
Genu	Lenticulostriate br. of MCA	Corticobulbar
Posterior limb	Lenticulostriate br. of MCA	Corticospinal, all somatosensory thalamocortical projections

Note: The posterior cerebral artery also supplies the optic radiations.

Abbreviations: ACA, anterior cerebral artery; MCA, middle cerebral artery

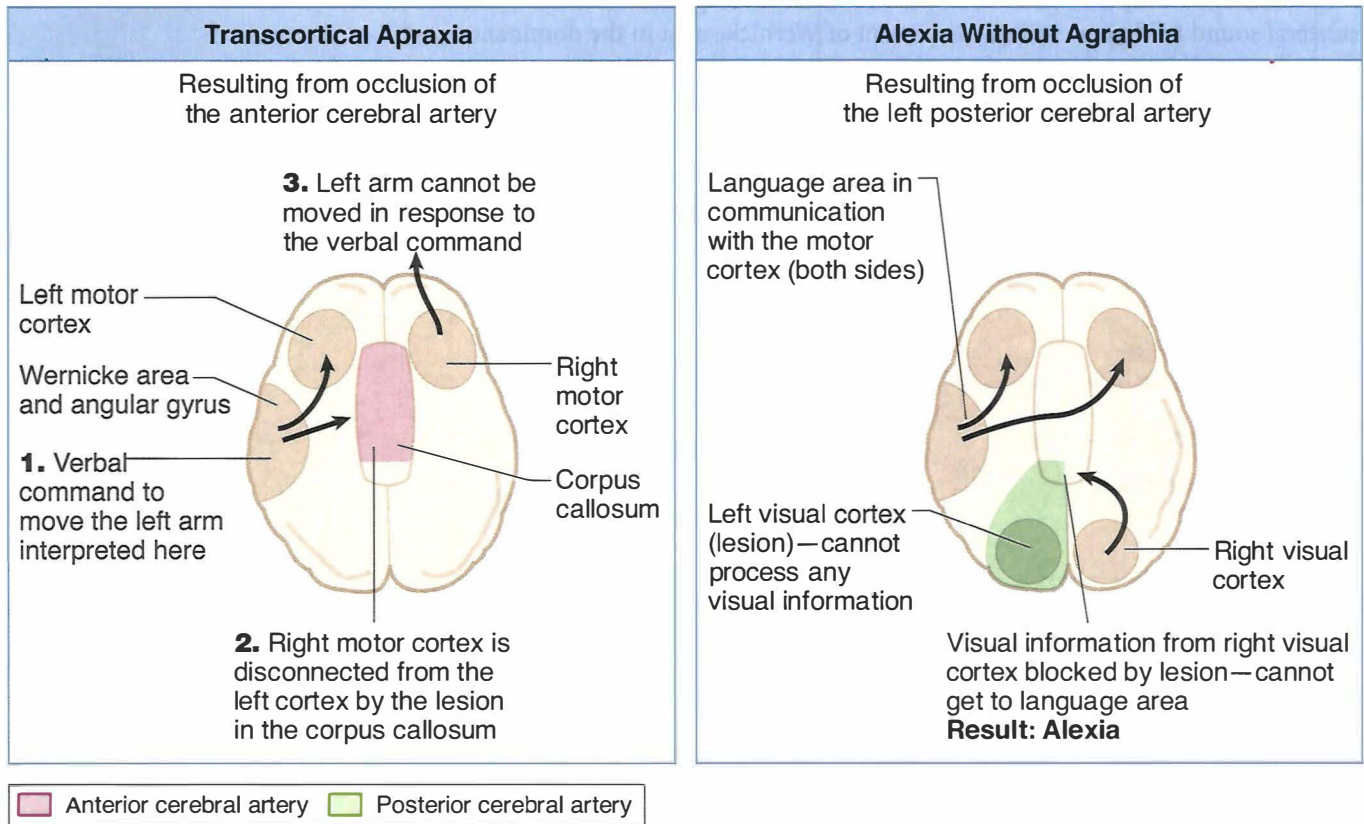

Figure IV-10-13. Disconnect Syndromes

Table IV-10-3. CNS Blood Supply and Stroke-related Deficits

System	Primary Arteries	Branches	Supplies	Deficits after Stroke
Vertebrobasilar (posterior circulation)	Vertebral arteries	Anterior spinal artery	Anterior two-thirds of spinal cord	Dorsal columns spared; all else bilateral
		Posterior cerebellar (PICA)	Dorsolateral medulla	See Brain-Stem Lesions in Chapter IV-5.
		Pontine arteries	Base of pons	
		Anterior inferior cerebellar artery (AICA)	Inferior cerebellum, cerebellar nuclei	
		Superior cerebellar artery	Dorsal cerebellar hemispheres; superior cerebellar peduncle	
	Basilar artery	Labyrinthine artery (sometimes arises from AICA)	Inner ear	
		Posterior cerebral arteries	—	Contralateral hemianopia with macular sparing Alexia without agraphia*
Internal carotid (anterior circulation)	Ophthalmic artery	Central artery of retina	Retina	Blindness
	Posterior communicating artery	—	—	Second most common aneurysm site (often with CN III palsy)
	Anterior cerebral artery	—	Primary motor and sensory cortex (leg/ foot)	Contralateral spastic paralysis and anesthesia of lower limb Frontal lobe abnormalities
	Anterior communicating artery	—	—	Most common site of aneurysm
	Middle cerebral artery	Outer cortical	Lateral convexity of hemispheres	Contralateral spastic paralysis and anesthesia of upper limb/ face
		Lenticulostriate	Internal capsule, caudate, putamen, globus pallidus	Gaze palsy Aphasia * Gerstmann syndrome* Hemi inattention and neglect of contralateral body†

*If dominant hemisphere is affected (usually the left)

†Right parietal lobe lesion

Table IV-10-4. Key Features of Lobes

Lobes	Important Regions	Deficit After Lesion
Frontal	Primary motor and premotor cortex	Contralateral spastic paresis (region depends on area of homunculus affected), premotor: apraxia
	Frontal eye fields	Eyes deviate to ipsilateral side
	Broca speech area* (Areas 44, 45)	Broca aphasia (expressive, nonfluent aphasia): patient can understand written and spoken language, but speech and writing are slow and effortful; patients are aware of their problem; often associated with right arm weakness and right lower face weakness.
	Prefrontal cortex	Frontal lobe syndrome: symptoms can include poor judgment, difficulty concentrating and problem solving, apathy, inappropriate social behavior
Parietal	Primary somatosensory cortex	Contralateral hemihypesthesia (region depends on area of homunculus affected)
	Superior parietal lobule	Contralateral astereognosis/apraxia
	Inferior parietal lobule (Angular gyrus; Area 39)	Gerstmann syndrome (if dominant hemisphere): right/left confusion, alexia, dyscalculia and dysgraphia, finger agnosia, contralateral hemianopia or lower quadrantanopia; unilateral neglect (nondominant)
Temporal	Primary auditory cortex	Bilateral damage → deafness Unilateral leads to slight hearing loss
	Wernicke area* (Area 22)	Wernicke aphasia (receptive, fluent aphasia): patient cannot understand any form of language; speech is fast and fluent, but not comprehensible
	Hippocampus	Bilateral lesions lead to inability to consolidate short-term to long-term memory
	Amygdala	Klüver-Bucy syndrome: hyperphagia, hypersexuality, visual agnosia
	Olfactory bulb, tract, primary cortex	Ipsilateral anosmia
	Meyer loop (visual radiations)	Contralateral upper quadrantanopia (“pie in the sky”)
Occipital	Primary visual cortex	Cortical blindness if bilateral; macular sparing hemianopia

*In the dominant hemisphere. Eighty percent of people are left-hemisphere dominant.

Chapter Summary

- The external layer of the gray matter covering the surface of the cortex is characterized by numerous convolutions called gyri, separated by grooves called sulci. The cortex is divided into the frontal, parietal, occipital, and temporal lobes by several prominent sulci. Different areas of the cortex are concerned with sensory and motor functions. The frontal lobe contains the primary motor and premotor cortex, frontal eye field, and Broca speech area. The primary somatosensory and association cortex is found in the parietal lobe. The temporal lobe contains the primary auditory cortex and Wernicke area. The primary visual cortex is at the posterior pole of the occipital lobe.
- The blood supply of the cortex is supplied by branches of the 2 internal carotid arteries and 2 vertebral arteries. On the ventral surface of the brain, the anterior cerebral and middle cerebral branches of the internal carotid arteries connect with the posterior cerebral artery, derived from the basilar artery form the circle of Willis. This circle of vessels is completed by the anterior and posterior communicating arteries. The middle carotid artery mainly supplies the lateral surface of the frontal, parietal, and upper aspect of the temporal lobe. Deep branches also supply part of the basal ganglia and internal capsule. The anterior cerebral artery supplies the medial aspect of the frontal and parietal lobes. The entire occipital lobe, lower aspect of temporal lobe, and the midbrain are supplied by the posterior cerebral artery.
- The homunculus of the motor and sensory cortex indicates that the upper limb and head are demonstrated on the lateral surface of the cortex. The pelvis and the lower limb are represented on the medial surface of the hemispheres. Therefore, the motor and sensory functions of the lower limb are supplied by the anterior cerebral artery while the motor and sensory functions of the upper limb and head are supplied by the middle cerebral artery.
- The primary language centers (Broca and Wernicke areas) are functionally located only in the dominant hemisphere, usually the left hemisphere. Both of these are supplied by the middle cerebral artery. Lesions of the Broca area result in motor or expressive aphasia (intact comprehension). Lesions of the Wernicke area produce receptive aphasia (lack of comprehension). Conduction aphasia results from a lesion of the arcuate fasciculus that connects the Broca and Wernicke areas.
- The internal capsule is a large mass of white matter that conducts almost all tracts to and from the cerebral cortex. It is divided into an anterior limb, genu, and posterior limb. The anterior limb is supplied by the anterior cerebral artery, and the genu and posterior limb are supplied by the middle cerebral artery. The primary motor and sensory systems course through the posterior limb and genu.

GENERAL FEATURES

The limbic system is involved in emotion, memory, attention, feeding, and mating behaviors. It consists of a core of cortical and diencephalic structures found on the medial aspect of the hemisphere. A prominent structure in the limbic system is the hippocampal formation on the medial aspect of the temporal lobe. The hippocampal formation extends along the floor of the inferior horn of the lateral ventricle in the temporal lobe and includes the hippocampus, the dentate gyrus, the subiculum, and adjacent entorhinal cortex. The hippocampus is characterized by a 3-layered cerebral cortex. Other limbic-related structures include the amygdala, which is located deep in the medial part of the anterior temporal lobe rostral to the hippocampus, and the septal nuclei, located medially between the anterior horns of the lateral ventricle. The limbic system is interconnected with thalamic and hypothalamic structures, including the anterior and dorsomedial nuclei of the thalamus and the mammillary bodies of the hypothalamus. The cingulate gyrus is the main limbic cortical area. The cingulate gyrus is located on the medial surface of each hemisphere above the corpus callosum. Limbic-related structures also project to wide areas of the prefrontal cortex.

OLFACTORY SYSTEM

Central projections of olfactory structures reach parts of the temporal lobe without a thalamic relay and the amygdala. The olfactory nerve consists of numerous fascicles of the central processes of bipolar neurons, which reach the anterior cranial fossa from the nasal cavity through openings in the cribriform plate of the ethmoid bone. These primary olfactory neurons differ from other primary sensory neurons in 2 ways. First, the cell bodies of these neurons, which lie scattered in the olfactory mucosa, are not collected together in a sensory ganglion, and second, primary olfactory neurons are continuously replaced. The life span of these cells ranges from 30 to 120 days in mammals.

Within the mucosa of the nasal cavity, the peripheral process of the primary olfactory neuron ramifies to reach the surface of the mucous membrane. The central processes of primary olfactory neurons terminate by synapsing with neurons found in the olfactory bulb. The bulb is a 6-layered outgrowth of the brain that rests on the cribriform plate. Olfactory information entering the olfactory bulb undergoes a great deal of convergence before the olfactory tract carries axons from the bulb to parts of the temporal lobe and amygdala.

In A Nutshell

Functions of the Limbic System

- Visceral—smell
- Sex drive
- Memory/Learning
- Behavior and emotions

Clinical Correlate

Alzheimer disease results from neurons, beginning in the hippocampus, that exhibit neurofibrillary tangles and amyloid plaques. Other nuclei affected are the cholinergic neurons in the nucleus basalis of Meynert, noradrenergic neurons in the locus coeruleus, and serotonergic neurons in the raphe nuclei. Patients with Down syndrome commonly present with Alzheimer in middle age because chromosome 21 is one site of a defective gene.

Clinical Correlate

Olfactory deficits may be incomplete (hyposmia), distorted (dysosmia), or complete (anosmia). Olfactory deficits are caused by transport problems or by damage to the primary olfactory neurons or to neurons in the olfactory pathway to the central nervous system (CNS). Head injuries that fracture the cribriform plate can tear the central processes of olfactory nerve fibers as they pass through the plate to terminate in the olfactory bulb, or they may injure the bulb itself. Because the olfactory bulb is an outgrowth of the CNS covered by meninges, separation of the bulb from the plate may tear the meninges, resulting in cerebrospinal fluid (CSF) leaking through the cribriform plate into the nasal cavity.

LIMBIC SYSTEM

The limbic system is involved in emotion, memory, attention, feeding, and mating behaviors. It consists of a core of cortical and diencephalic structures found on the medial aspect of the hemisphere. The limbic system modulates feelings, such as fear, anxiety, sadness, happiness, sexual pleasure, and familiarity.

The Papez Circuit

A summary of the simplified connections of the limbic system is expressed by the Papez circuit (Figure IV-11-1). The Papez circuit oversimplifies the role of the limbic system in modulating feelings, such as fear, anxiety, sadness, happiness, sexual pleasure, and familiarity; yet, it provides a useful starting point for understanding the system. Arbitrarily, the Papez circuit begins and ends in the hippocampus. Axons of hippocampal pyramidal cells converge to form the fimbria and, finally, the fornix. The fornix projects mainly to the mammillary bodies in the hypothalamus. The mammillary bodies, in turn, project to the anterior nucleus of the thalamus by way of the mammillothalamic tract. The anterior nuclei project to the cingulate gyrus through the anterior limb of the internal capsule, and the cingulate gyrus communicates with the hippocampus through the cingulum and entorhinal cortex.

The amygdala functions to attach an emotional significance to a stimulus and helps imprint the emotional response in memory.

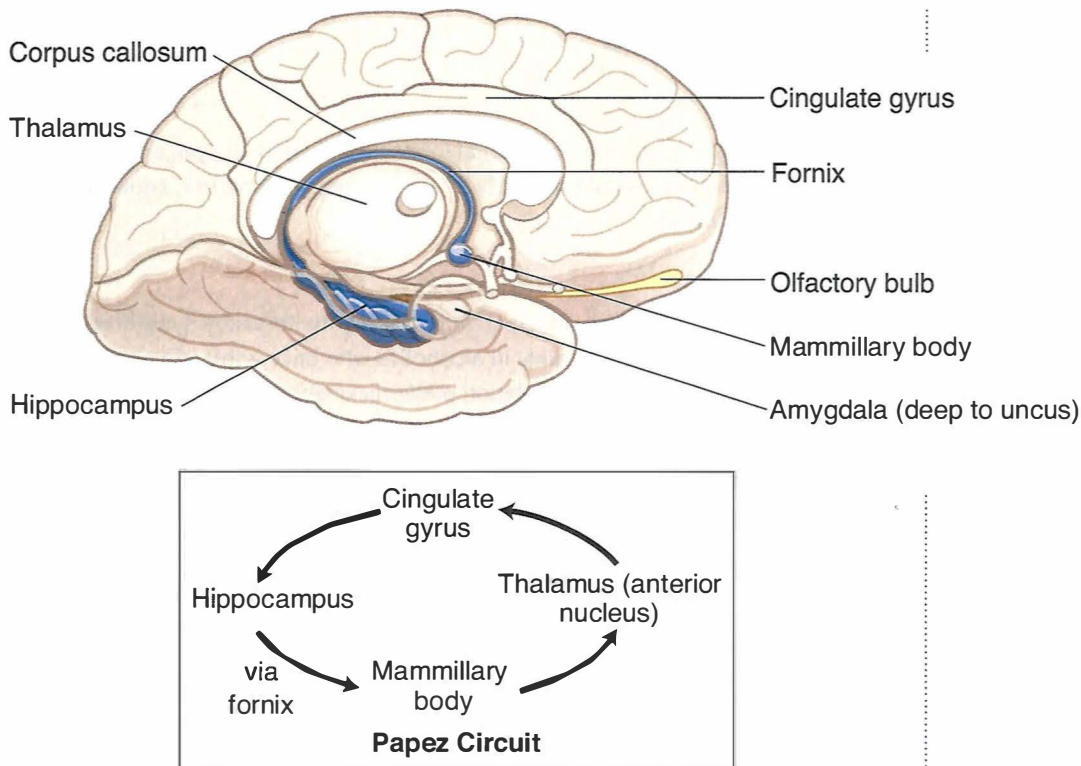

Figure IV-11-1. The Limbic System and Papez Circuit

Limbic Structures and Function

- Hippocampal formation (hippocampus, dentate gyrus, the subiculum, and entorhinal cortex)
- Amygdala
- Septal nuclei
- The hippocampus is important in learning and memory. The amygdala attaches an emotional significance to a stimulus and helps imprint the emotional response in memory.

Limbic Connections

- The limbic system is interconnected with anterior and dorsomedial nuclei of the thalamus and the mammillary bodies.
- The cingulate gyrus is the main limbic cortical area.
- Limbic-related structures also project to wide areas of the prefrontal cortex.
- Central projections of olfactory structures reach parts of the temporal lobe and the amygdala.

Papez Circuit

Axons of hippocampal pyramidal cells converge to form the fimbria and, finally, the fornix. The fornix projects mainly to the mammillary bodies in the hypothalamus. The mammillary bodies project to the anterior nucleus of the thalamus (mammillo-thalamic tract). The anterior nuclei project to the cingulate gyrus, and the cingulate gyrus projects to the entorhinal cortex (via the cingulum). The entorhinal cortex projects to the hippocampus (via the perforant pathway).

Clinical Correlate

Anterograde Amnesia

Bilateral damage to the medial temporal lobes including the hippocampus results in a profound loss of the ability to acquire new information, known as anterograde amnesia.

Korsakoff Syndrome

Anterograde amnesia is also observed in patients with Korsakoff syndrome. Korsakoff syndrome is seen mainly in alcoholics who have a thiamine deficiency and often follows an acute presentation of Wernicke encephalopathy. Wernicke encephalopathy presents with ocular palsies, confusion, and gait ataxia and is also related to a thiamine deficiency. In Wernicke-Korsakoff syndrome, lesions are always found in the mammillary bodies and the dorsomedial nuclei of the thalamus.

In addition to exhibiting an anterograde amnesia, Korsakoff patients also present with retrograde amnesia. These patients confabulate, making up stories to replace past memories they can no longer retrieve.

Klüver-Bucy Syndrome

Klüver-Bucy syndrome results from bilateral lesions of the amygdala and hippocampus. These lesions result in:

- Placidity—there is marked decrease in aggressive behavior; the subjects become passive, exhibiting little emotional reaction to external stimuli.
- Psychic blindness—objects in the visual field are treated inappropriately. For example, monkeys may approach a snake or a human with inappropriate docility.
- Hypermetamorphosis—visual stimuli (even old ones) are repeatedly approached as though they were completely new.
- Increased oral exploratory behavior—monkeys put everything in their mouths, eating only appropriate objects.
- Hypersexuality and loss of sexual preference
- Anterograde amnesia

Alzheimer Disease

- Alzheimer disease accounts for 60% of all cases of dementia. The incidence increases with age.
- **Clinical:** insidious onset, progressive memory impairment, mood alterations, disorientation, aphasia, apraxia, and progression to a bedridden state with eventual death
- Five to 10% of Alzheimer cases are hereditary, early onset, and transmitted as an autosomal dominant trait.

Table IV-11-1. Genetics of Alzheimer Disease (AD)

Gene	Location	Notes
Amyloid precursor protein (<i>APP</i>) gene	Chromosome 21	Virtually all Down syndrome patients are destined to develop AD in their forties. Down patients have triple copies of the <i>APP</i> gene.
Presenilin-1 gene	Chromosome 14	Majority of hereditary AD cases—early onset
Presenilin-2 gene	Chromosome 1	Early onset
Apolipoprotein E gene	Chromosome 19	Three allelic forms of this gene: epsilon 2, epsilon 3, and epsilon 4 The allele epsilon 4 of apolipoprotein E (<i>ApoE</i>) increases the risk for AD, epsilon 2 confers relative protection

Lesions involve the neocortex, hippocampus, and subcortical nuclei, including forebrain cholinergic nuclei (i.e., basal nucleus of Meynert). These areas show atrophy, as well as characteristic microscopic changes. The earliest and most severely affected areas are the hippocampus and temporal lobe, which are involved in learning and memory.

Table IV-11-2. Pathology of Alzheimer Disease

Intra- and extracellular accumulation of abnormal proteins	Aβ amyloid: 42-residue peptide from a normal transmembrane protein, the amyloid precursor protein (APP) Abnormal tau (a microtubule-associated protein)
Senile plaques	Core of A β amyloid surrounded by dystrophic neuritic processes associated with microglia and astrocytes
Neurofibrillary tangles (NFT)	Intraneuronal aggregates of insoluble cytoskeletal elements, mainly composed of abnormally phosphorylated tau forming paired helical filaments (PHF)
Cerebral amyloid angiopathy (CAA)	Accumulation of A β amyloid within the media of small and medium-sized intracortical and leptomeningeal arteries; associated with intracerebral hemorrhage
Granulovacuolar degeneration (GVD) and Hirano bodies (HBs)	GVD and HBs develop in the hippocampus and are less significant diagnostically

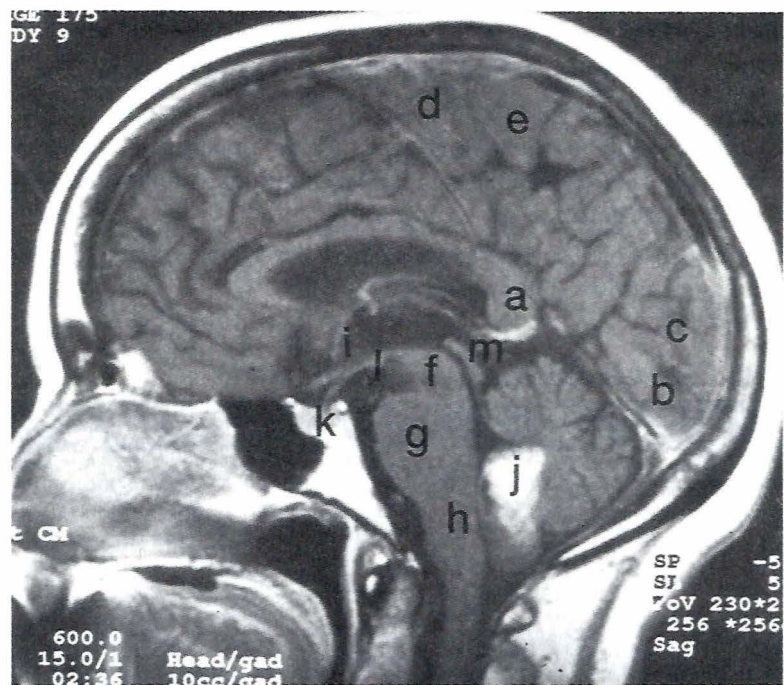

Figure IV-11-2. MRI of Medial View of the Central Nervous System

(a) Corpus callosum (splenium) (b) Lingual gyrus (c) Cuneus gyrus (d) Primary motor cortex (e) Primary somatosensory cortex (f) Midbrain (g) Pons (h) Medulla (i) Hypothalamus in wall of third ventricle (j) Posterior vermis of cerebellum with intracerebral hemorrhage (k) Pituitary (l) Mammillary body (m) Pineal

Chapter Summary

- The limbic system is involved in emotion, attention, feeding, and mating behaviors. The major limbic system structures include the hippocampus, amygdala, mammillary body, cingulate gyrus, and the anterior nucleus of the thalamus. The Papez circuit represents possible connections of the limbic system between the diencephalon, temporal lobe, thalamus, and cortical areas.
- Clinical presentations of lesions related to the limbic system are Alzheimer disease, anterograde and retrograde amnesia, Korsakoff syndrome, and Klüver-Bucy syndrome.

Index

A

- A band, skeletal muscle, 48f, 49
- Abdomen
 - anterior wall. *See* Anterior abdominal wall
 - posterior wall. *See* Posterior abdominal wall
 - radiological images of, 278f–282f
 - regions and planes of, 232f, 233f
 - surface anatomy of, 232
- Abdominal aorta, 255, 255f
 - branches of, 255–258, 258f–259f
- Abdominal viscera. *See also individual organs*
 - arterial supply to, 255–258, 255f
 - development of, 247–249
 - and relationship to peritoneum, 245
 - venous drainage of, 259, 260f
- Abdominopelvic fascia, 234, 235f
- Abducens nerve (CN VI), 387f, 393
 - horizontal conjugate gaze and, 406, 408
 - nucleus of, 393
- Absorption, in colon, 102
- Accessory duct of Santorini, 108
- Accessory glands, male reproductive system, 132–135
- Accessory nucleus, 392
- Accommodation-convergence reaction, 438, 440
- Acinar cells, 107
- Acinus/acini
 - hepatic, 109
 - pancreatic, 106
- Actin thin filaments, 49, 50
- Adie pupil, 440
- Adipocytes, 28
- Aganglionosis, colonic, 250
- Agnosia, visual, 468
- Agraphia, 463
 - alexia without, 468, 470f
- Air-blood barrier. *See* Blood-air barrier
- Albinism, 150
- Alexia without agraphia, 468, 470f
- Alpha-feto protein (AFP) levels, 335
- Alveolar ducts, 83, 83f
- Alveolar sacs, 83, 83f
- Alveolar wall, 84
- Alveoli, 83, 83f, 84f
 - surfactant and, 84
- Alzheimer disease, 475, 479
 - genetics of, 479
 - intermediate filaments and, 14
 - neuron decay in, 418
 - pathology of, 479
- Amino acid chains, in collagen synthesis, 30f, 31
- Amnesia, anterograde, 478
- Ampulla of Vater, pancreas and, 108
- Amyotrophic lateral sclerosis (ALS), 378, 378f
- Anal canal, 254
- Anal triangle, 272
- Anastomoses
 - lower limb, 305–306, 306f
 - portacaval, 262, 262f
 - upper limb, 293, 294f, 295
- Anchoring junctions, 16
- Anencephaly, 337
- Angiotensin I/II, 77
- Ankle joint, 310, 310f
- Annular pancreas, 247, 249
- Anterior abdominal wall, 232–235
 - blood vessels of, 235
 - fascia of, 234, 235f
 - inguinal region and canal of, 235
 - innervation of, 235
 - lymphatics of, 235
 - superficial structures of, 234, 235f
 - surface anatomy of, 232
- Anterior cerebral artery (ACA), 459, 460f
 - occlusion of, 459
- Anterior cruciate ligament (ACL), 309, 309f
- Anterior mediastinum, 206f, 207
- Anterior spinal artery (ASA) occlusion, 378, 378f
- Anterograde amnesia, 478
- Anterograde axonal degeneration, 63, 346, 346f
- Anterograde axonal transport, 59, 345
- Anterolateral (spinothalamic) system, 372, 373f, 390
- Antigen-presenting cells, 66–67
- Aorta
 - coarctation of, 210, 210f
 - thoracic, 207
- Aortic arch, 209
- Aorticopulmonary septum formation, 203, 203f
- Aphasia
 - conduction, 466
 - expressive, 464
 - receptive, 466
- Apocrine sweat glands, 151
- Appetite, physiology of, 104
- Appositional growth, of cartilage, 35, 37
- Apraxia, transcortical, 466, 470f
- APUD cells
 - gastric. *See* Enteroendocrine cells
 - pulmonary. *See* Pulmonary neuroendocrine (PNE) cells
- Arachnoid, spinal meninges and, 177, 176f
- Argyll Robertson pupil, 440
- Arnold-Chiari malformation, 337
- Asomatognosia, 467
- Astereognosis, 371
- Astrocytes, 59
- Astrocytoma, 348
- Athetosis, 433

- Atonic bladder, 268
- Atresia
 - duodenal, 249
 - extrahepatic biliary, 249
- Atria, cardiac, 212–213, 212f
 - septation of, 199–200, 201f
- Atrial septal defect (ASD), 201–202, 201f
- Atrioventricular valves, 211, 217f
- Auditory system, 400–401, 400f
- Auscultation
 - of heart valve sounds, 217, 217f, 218f
 - of heart valves, 217, 217f
- Autonomic nervous system (ANS), 180, 180f, 339, 339f
 - parasympathetic outflow, 182, 183f, 339, 340f
 - sympathetic outflow, 180, 181f–182f, 341, 341f
- Axillary nerve lesion, 291, 292
- Axon(s), 58, 61f
 - compressed, 63, 346f, 355
 - myelinated, 58f
 - response to destructive lesions, 346, 346f
 - severe, 63
 - severed, 346, 346f
- Axon hillock, 58
- Axonal polyneuropathies, 336
- Axonal transport, 59
- Axoneme, of cilium, 19f
- Azygos system of veins, 207

- B**
- B lymphocytes, 67
- Babinski sign, 367
- Bartholin glands, 273
- Basal cells
 - bronchial, 80
 - tracheal epithelial, 79
- Basal ganglia, 429, 430f, 431, 431f, 432f
 - diseases/lesions of, 433
 - MR image of, 431f
- Basal lamina, 15
 - collagen type IV in, 31, 32f
- Basement membrane, 15
- Basilar artery, 410f, 411
- Basophil, immune system and, 66
- Bell palsy, 395
- Benign prostatic hyperplasia, 134
- Bicarbonate (HCO_3^-), pancreatic, 107
- Bilaminar embryo, formation of, 163–164, 163f
- Bile ducts, 251, 251f
- Bile formation, 109
- Biliary system, 111
- Bilirubin, 109
- Bladder. *See* Urinary bladder
- Blood-air barrier, 77
 - alveolus and, 83f
- Blood-brain barrier, 63, 352, 355
- Blood-CSF barrier, 352, 355
- Blood-testis barrier, 126, 129
- Blood-thymus barrier, 74, 74f
- Bone
 - cell composition of, 37–38
 - forms of, 37, 39
 - growth sequence, 41–42
- Bone formation
 - endochondral, 39–40, 40f
 - hyaline cartilage in, 35, 36f
 - intramembranous, 39, 39f
 - mechanism of, 39–40
- Bone remodeling, 41–42
- Bowel ischemia, 258
- Bowman's capsule, 117, 118, 118f
- Brachial plexus, 285, 285f
 - collateral nerves of, 287
 - lesions in, 289–292
- Brachiocephalic veins, 209
- Brain
 - arterial supply to, 460f
 - mid-sagittal section and inferior view of, 347f
 - primary tumors of, 348
- Brain stem
 - blood supply to, 410, 410f
 - cranial nerves in. *See* Cranial nerve(s); *individually named cranial nerves*
 - divisions of, 383
 - lesions of, 411–415, 417f
 - lesions study strategy for, 417f
 - surface anatomy of, 384f
- Breast, 185, 186f
- Breast cancer, 148
- Breath sounds, 193
- Broad ligament, in female reproductive tract, 272, 272f
- Bronchi
 - cell types in, 80
 - foreign body aspiration and, 193
 - histologic features of, 78
 - structure of, 80
- Bronchiolar secretory cells, 81–82
- Bronchioles
 - cell types in, 81–82, 82f
 - histologic features of, 78
 - structure of, 80
 - terminal, 82
- Brown-Sequard syndrome, 377f, 379, 379f
- Brush cells. *See* Pulmonary neuroendocrine (PNE) cells
- Bulbourethral glands, 273
- Bullous pemphigoid, 16, 150

- C**
- Cadherin, 15
- Caloric test, for nystagmus, 404, 404f
- Canal of Schlemm, glaucoma and, 438
- Canaliculi, osteocytes in, 37
- Cancellous bone, 37, 39, 41
- Cancer
 - breast (female), 148
 - lung, 77
 - pancreatic, 252
 - penile, metastasis of, 236
 - prostatic, 134
 - scrotal, 236
- Cardiac conduction system, 52
- Cardiac muscle, 49, 51–53
- Cardiac tamponade, 211
- Carotid artery, 314f
- Carpal tunnel, 295, 295f

- Carpal tunnel syndrome, 295, 298
- Cartilage, 35–36, 36f
- Cavernous sinuses, 325f, 353, 354f
- Cecum, 254
- Celiac artery, 255–256, 257f
- Cell adhesion, 15
 - molecules of, 14–15
- Cell junctions, 15–17, 17f, 18f
- Cell surface specializations, 15–19
- Central nervous system (CNS), 336, 339f–341f
 - blood supply to, stroke-related deficits and, 471
 - cytoplasmic inclusions and, 57
 - disorders of, microglia and, 60–61
 - glial and supporting cells in, 59–60
 - MR image of, 480f
 - neurohistology, 345–348
 - structures of, 336
 - tumors of, 348
 - ventricular system in, 351–354. *See also* Cerebrospinal fluid (CSF)
- Central pontine myelinolysis (CPM), 334
- Cerebellum, 421, 423f
 - circuitry of, 424–425, 425f
 - cytoarchitecture of, 422–424, 423f
 - lesions of, 426
- Cerebral arteries, 459, 459f, 460f
 - territories supplied by, 461f
- Cerebral cortex, 455, 455f–457f
 - blood supply to, 458
 - circulation in, stroke-related deficits and, 471
 - frontal lobe of, 463–464, 472
 - functional areas of dominant hemisphere, 463f
 - language and, 458
 - lesion study strategy for, 417f
 - occipital lobe of, 467, 472
 - parietal lobe of, 465, 472
 - temporal lobe of, 469, 469f, 472
- Cerebrospinal fluid (CSF)
 - constituents of, 355
 - distribution, secretion, and circulation of, 355
 - production of, 352
 - ventricular system and, 351, 351f
- Cerebrovascular disorders, 462
- Chest wall, 185, 186f
 - radiological images of, 224f–227f
- Chief cells, gastric, 92f
 - secretion from, 91, 92
- Cholecystokinin (CCK), 94
 - pancreatic secretion and, 108
- Chondroblasts, 28, 35
- Chondrocytes, 28, 35
- Chondroid precursor cells, 35
- Chordoma, 166
- Chorea, 433
- Choroid plexus, CSF production and, 352
- Chromaffin cells, 333
- Chromatin complex, 4
- Chromatolysis, of neuron, 346f
- Chronic obstructive pulmonary disease (COPD), 82
- Cilium/cilia, 14, 18, 18f
 - axoneme of, 19f
- Circle of Willis
 - arterial supply to brain and, 460f
 - brain stem and, 410f
- cis* (forming) face, in Golgi apparatus, 8, 9f
- Clara cells, 81–82
- Cleft lip, 319
- Cleft palate, 319
- Coarctation of aorta, 210–211, 210f
- Cochlear duct, 400
- Cochlear nuclei, 389
- Colchicine, microtubules and, 14
- Collagen, 29
 - banding pattern in, 31f
 - in cartilage formation, 35
 - synthesis of, 30f
 - types of, 31–33, 32f
- Collateral ligaments, tibial and fibular, 308–309
- Collecting ducts, 121
- Colon, 253–254
 - absorption in, 102
 - motility in, 101
- Columnar cells
 - bronchial, 80
 - tracheal epithelial, 79, 80
- Columnar epithelium
 - pseudostratified, 21, 21f
 - simple, 20, 20f
- Common hepatic artery, 256, 257f
- Communications (gap) junctions, 16–17, 17f
- Compartment syndromes, 306
- Complete androgen insensitivity (CAIS), 277
- Conduction aphasia, 466
- Conduction system, cardiac, 52
- Cones, 441, 441f
- Congenital diaphragmatic hernia, 223
- Congenital heart abnormalities
 - cyanotic, 203, 204–205, 204f–205f
 - non-cyanotic, 200f–202f, 202
- Connective tissue
 - collagen fibers in, 32
 - extracellular matrix and, 29, 30f–32f, 31–33
 - guest cells in, 28–29, 28f
 - skeletal muscle, 45, 45f
 - support cells in, 27–28
 - transient cells in, 29
 - types of, 27
- Connexon, 17, 17f
- Contractions, skeletal muscle, 46, 50
- Cooper ligaments, 185, 186f
- Cords of Billroth, 71
- Corpus luteum, 7f, 143
- Cortical bone, 39
 - constituents of, 41
- Corticobulbar innervation, 393–394, 396f
- Corticospinal tract, 363, 390
 - lesions of, 363
- Cowper's glands, 273
- Cranial fossae, 320f
- Cranial meninges, 322–323, 323f
- Cranial nerve(s), 383, 385f, 386f–387f. *See also* individually named
 - cranial nerves*
 - functional features of, 390
 - medullary nuclei of, 391
 - midbrain nuclei of, 393–394, 394f, 396f
 - pontine nuclei of, 383
 - vestibular nuclei of, 389, 402

Craniopharyngioma, 348
 Craniosacral (parasympathetic) outflow, 182, 183f, 340, 341f
 Cremasteric reflex, 236
 Crossbridge cycle, in skeletal muscle, 47f
 Cryptorchidism, 236, 277
 Cuboidal epithelium, 22, 23f
 Cyst
 branchial, 317
 lateral cervical, 317
 pharyngeal, 320
 thyroglossal duct, 320
 Cystic fibrosis, 81
 Cytoplasm, 4–13, 5f
 inclusions in neurons, 57
 Cytoskeleton, 14, 57–59, 58f

D

Dandy-Walker malformation, 337
 Defecation, 102
 Demyelinating diseases, 334
 Dendrites, 58
 immune system and, 66, 67
 Dense connective tissue, 27, 27f
 collagen fibers in, 32
 Dermis, 150
 Dermis-epidermoid junction, 150
 Descending hypothalamic fibers, 390
 Desmin intermediate filaments, 49
 Desmosomes, 16, 18f
 Diaphragm(s)
 pelvic and urogenital, 268, 269f
 thoracic, 222–223, 223f
 Diencephalon, 447. *See also* Hypothalamus; Thalamus
 DiGeorge sequence, 317, 320
 Disconnect syndromes, 469
 Dislocations
 humeral head, 298
 lunate, 298
 Distal convoluted tubule (DCT), 121
 Distal spongy urethra, 268
 Diuretics, 121
 DNA, in chromatin complex, 4
 DNES (diffuse neuroendocrine system) cells. *See* Pulmonary
 neuroendocrine (PNE) cells
 Dorsal column-medial lemniscal system, 371, 371f
 Dorsal horn, 359, 359f
 Dorsal midbrain (Parinaud) syndrome, 416, 418
 Double ureter, 266
 Drug addiction, blood-brain barrier and, 63
 Duct of Wirsung, 108
 Ductal cells, 107
 Ductus arteriosus
 patent, 203, 203f
 persistent, 205, 205f
 Ductus (vas) deferens, 131, 132f
 Duodenum, 253
 atresia of, 249
 histologic characteristics of, 98, 98f
 Dura mater, spinal meninges and, 176, 176f
 Dural venous sinuses, 323–325, 324f, 325f, 353
 cranial meninges and, 323f
 Dust cells, 85
 Dynein deficiency, 79

Dysdiadochokinesia, 426
 Dysmetria, 426
 Dystonia, 433

E

Ear, 398, 399f
 Eccrine sweat glands, 151
 Ectopic pregnancy, 144, 162
 Ectopic thyroid/parathyroid/thymus, 320
 Efferent ductules, 130, 130f
 Ehlers-Danlos syndrome, 30f
 Ejaculation, 136, 274
 Elastic cartilage, 36, 36f
 Elastin fibers, 32
 Elbow, radiological image of, 297f
 Embryo
 week 1 development, 161–162, 161f
 week 2 development, 163–164, 163f
 weeks 3–8 development, 165, 165f
 Emission, in male reproductive physiology, 275
 Endochondral bone formation, 39–40, 40f
 Endoderm, 186
 Endolymph distribution, in inner ear, 398, 400f
 Endometrium, 144
 Endomysium, skeletal muscle, 45, 49
 Endoplasmic reticulum, 6–7
 Enterocytes, 99
 Enteroendocrine cells, 93
 small intestinal, 99
 Enzymes, pancreatic, 107
 Eosin staining, in epithelial cells, 19–20, 19f
 Eosinophil, immune system and, 66
 Ependymal cells, 61
 Ependymoma, 348
 Epidermis, 149, 150f
 cells of, 149
 layers of, 149
 Epididymis, 131, 131f
 Epidural hematoma, 326, 327f
 Epidural space, 177
 lumbar puncture and, 179, 179f
 Epimysium, skeletal muscle, 45, 49
 Epiphyseal growth plate, 40
 bone growth sequence in, 41–42, 42f
 Epiploic foramen (of Winslow), 246, 246f
 Epispadias, 277
 Epithalamus, 449, 453
 Epithelium/epithelia
 gastrointestinal, 87
 glands and, 23, 23f
 staining of, 19–20, 19f
 thymic, 73
 types of, 20–23, 20f–23f
 Erb-Duchenne palsy, 289
 Erythropoietin, cells producing, 121
 Esophageal hiatal hernia, 223
 Esophagus, 89, 90, 90f, 208, 209
 Euchromatin, 4
 Exocrine pancreas. *See* Pancreas
 Expressive aphasia, 464
 External genitalia
 in female, 276
 in male, 274

Extracellular matrix, 29, 30f–32f, 31–33
 in bone. *See* Bone; Osteoid
 Extrahepatic biliary atresia, 249
 Eye
 muscles of. *See* Eye muscles
 pharmacology of, 439
 Eye movements, 405–409, 408f–409f
 lesions affecting, 407
 Eye muscles
 innervation of, 327, 328f
 radiological image of, 328f
 Eyeball, 437–438, 437f

F

Face
 development of, 319, 319f
 paralysis of, 394
 Facial nerve (CN VII), 386f, 393
 corticobulbar innervation of, 393–394, 397f
 motor nucleus of, 389
 F-actin, 50
 Fallopian tube (oviduct), 143–144, 144f
 Fascia, of anterior abdominal wall
 abdominopelvic, 234, 235f
 superficial, 233
 Feces, 102
 Female reproductive system
 broad ligament in, 272, 272f
 external genitalia in, 276
 mammary glands in, 147
 ovary in, 139–145
 oviducts in, 143–144
 uterus in, 145
 vagina in, 145
 Femoral hernia, 240, 240f
 Femoral nerve injury, 304
 Femoral triangle, 306f, 307
 Fertilization, of ovum, 161, 161f
 Fetal circulatory system, 197, 198f
 adult vestiges derived from, 197
 postnatal circulation and, 197
 shunts in, 197, 198f
 Fetal heart
 postnatal circulation and, 199
 venous systems associated with, 197
 Fetus, postnatal circulation in, 199
 Fibroblasts, 27
 Fibrocartilage, 36
 Fibronectin, 32
 Fibular nerve injury, 304–305
 First arch syndrome, 320
 Fissures, of lung, 193, 193f
 Fistula
 pharyngeal, 320
 thyroglossal duct, 320
 tracheoesophageal, 187
 vitelline, 249
 5 α -reductase 2 deficiency, 277
 Flaccid paralysis, 367
 Flagella, 14
 Flexor withdrawal reflex, 366
 Follicles, lymph node, 68
 Folliculogenesis, 140f–142f

Foot, sensory innervation of, 305
 Foramina
 base of skull, 321f
 cranial fossae, 320f
 front of skull, 323f
 Forearm, sensory innervation of, 287, 288f
 Foregut development and rotation, 243, 243f
 Foreign body aspiration, 193
 Fractures
 cribriform plate, 321
 femoral neck, 304
 hook of the hamate, 298
 humeral, 297
 scaphoid, 298
 tibial shaft, 306
 Frontal eye field lesion, 464
 Frontal lobe, cerebral cortex, 464

G

G cells, 91
 Gait abnormalities, 304–305
 Gallbladder, 112, 251, 251f
 Gap junctions, 16–17, 17f
 osteocytes and, 37
 Gastric inhibitory peptide (GIP), 94
 Gastric pits, 91, 92f
 Gastrin, 91, 94
 Gastrocolic reflex, 102
 Gastroileal reflex, 98
 Gastrointestinal system
 embryology of, 240, 243f
 glands of, 103–111
 hormones of, 94
 immune functions of, 88
 innervation of, 88
 regional histology of, 89
 structure of, 87–88
 Gastroschisis, 249
 Gastrulation, 165, 165f
 Gaze, horizontal conjugate. *See* Horizontal conjugate gaze
 Gaze dysfunction, 426
 Genital ducts, 130–132, 130f–131f
 Genitalia, external
 in female, 276
 in male, 274
 Germ cells, primordial, 155
 Germ layer derivatives
 in embryonic period, 167
 in nervous system, 338
 Germinal centers, lymph node, 68, 70f
 Gerstmann syndrome, 466
 Glands
 accessory, of male reproductive system, 132–135
 epithelium and, 23, 23f
 gallbladder, 112, 112f
 liver, 109–110, 109f
 mammary, 147, 149f
 pancreas, 106–108, 108f
 salivary, 103–105, 104, 106f
 sebaceous, 151
 sweat, 151
 Glial cells, in CNS and PNS, 59–60
 Glial fibrillary acidic protein (GFAP), 59

Glioblastoma, 348
 Gluteal nerve injury, 304
 Glycoproteins, 33
 Goblet cells
 small intestinal, 99
 tracheal epithelial, 79
 Golgi apparatus, 8–9, 9f
 RER synthesis of proteins and, 6, 6f
 Golgi apparatus and, 9
 Golgi tendon organs (GTOs)
 in motor system, 365, 366f
 in spinocerebellar tracts, 373
 Gonad
 development of, 155
 indifferent, 155
 Gonadal arteries, 259
 Great vessels, transposition of, 204, 205f
 Greater vestibular glands, 273
 Guest cells, 28–29, 28f
 Guillain-Barré syndrome, 61, 334
 Gut associated lymphatic tissue (GALT), 69–70, 101
 histologic characteristics of, 89, 99
 malfunction of, 101
 Gut tube
 congenital abnormalities of, 248–250
 primitive, 240

H

Hair, 151
 Hand, sensory innervation of, 287, 288f
 Hassall's corpuscles, 74, 74f
 Haversian canals, 37, 41, 42f
 HCl secretion, gastric, 91, 92
 Head
 arteries of, 314f
 embryology of, 315–322
 Hearing loss
 lesions causing, 400
 types of, 400
 Heart
 arterial supply to, 220–221, 220f
 borders of, 212, 212f
 chambers of, 212–214, 215f, 216f
 conducting system of, 221, 222f
 embryology of, 195. *See also* Fetal circulatory system; Heart tube in fetus, 197
 innervation of, 221
 surface projections of, 212, 212f
 surfaces of, 212, 213f
 valves of, 217, 218f
 venous drainage of, 220, 220f
 wall layers of, 51–52
 Heart failure cells, 85
 Heart murmurs, 218, 218f
 Heart tube
 atrial septation in, 199–200, 200f, 201f
 dilations of, adult structures derived from, 195–196
 formation of, 195–196, 196f
 patent ductus arteriosus and, 203, 203f
 truncus arteriosus septation and, 203–205, 203f–204f
 ventricular septation in, 202, 202f

Helicobacter pylori infection, 92
 Hematoma
 epidural, 326
 radiological images of, 327f
 subdural, 326
 Hematopoiesis, 164
 Hematoxylin staining, epithelial cells, 19–20, 19f
 Hemiballism, 433
 Hemidesmosomes, 16
 Hemorrhage
 intracranial, 326–327
 subarachnoid, 327
 Hepatic portal system, 260, 261f
 Hepatocytes, 109
 in acinus, 109
 metabolic activity of, 109
 Hepatolenticular degeneration, 433
 Herniation
 congenital diaphragmatic, 223
 femoral, 240, 240f
 hiatal. *See* Hiatal hernia
 inguinal, 238, 240f
 of nucleus pulposus, 174
 of rectum, 272
 transtentorial (uncal), 440
 of urinary bladder, 272
 vertebral disk, 175, 175f
 Hesselbach's triangle, 238
 Heterochromatin, 4
 Hiatal hernia
 esophageal, 223
 sliding, of stomach cardia, 253
 High endothelial cells (HEVs), 69
 Hip, 307–308, 307f
 Hirschsprung's disease, 88, 250, 340
 Holoprosencephaly, 337
 Homunculus, motor and sensory, 457f
 Horizontal conjugate gaze, 407, 407f
 control of, 407
 normal and abnormal responses to, 409, 409f
 Hormones, gastrointestinal, 94
 Horner syndrome, 182, 341, 390, 440
 Horseshoe kidney, 266
 Human chorionic gonadotropin (hCG), 164
 Huntington disease, 433
 Hyaline cartilage, 35, 36f
 in endochondral bone formation, 40, 40f
 Hyaline membrane disease, 189
 Hydatidiform mole, 166
 Hydrocele, 238, 277
 Hydrocephalus, 337, 354
 Hydroxyapatite, 37
 Hydroxylysine, 30f
 Hydroxyproline, 30f
 Hyperacusis, 399
 Hyperproinsulinemia, 9
 Hypertrophic prostate gland, 270
 Hypertrophic pyloric stenosis, 248
 Hypodermis, 151
 Hypoglossal nerve (CN XII), 392
 Hypospadias, 277

Hypothalamus, 450
 appetite and, 104
 descending fibers of, 390
 regions and their nuclei of, 450–452, 451f
 Hypotonia, 426

I

I band, skeletal muscle, 48f, 49
 during contraction, 49
 I-cell disease, 10
 Ileal (Meckel) diverticulum, 249
 Ileum, 253
 Immotile cilia syndrome. *See* Kartagener's syndrome
 Immune cells, 66
 Incontinence, rectal and urinary, 268
 Indifferent gonad, 155
 Inferior colliculus, 389–401, 401f
 Inferior mesenteric artery (SMA), 258, 259f
 Inferior vena cava (IVC), 259–260, 260f
 Inguinal canal, 234
 boundaries of, 236
 in female, 236
 in male, 236
 Inguinal hernias, 238, 240f
 Inner ear, 399, 399f
 Integrins, 15
 Integument, 149, 150f
 Intention tremor, 426
 Intercalated discs, cardiac muscle, 52, 52f–53f
 Intercostal spaces, 188, 188f
 Interlaminar space, lumbar puncture via, 179, 179f
 Intermediate filaments, 14
 Intermediate zone, spinal cord, 362
 Internal capsule
 arterial supply to, 469
 lesions of, study strategy for, 417f
 Internal carotid artery (ICA), 460, 460f
 anteroposterior view of, 461f
 Internal (interstitial) growth, of cartilage, 35
 Internuclear ophthalmoplegia (INO), 407
 Intervertebral disks, 173, 175f
 herniation of, 175, 175f
 Intervertebral foramen, 175, 175f
 Intracranial hemorrhage, 326–327
 Intramembranous bone formation, 39, 39f
 Intraperitoneal organs, 245
 Inverse muscle stretch reflex, 365, 366f
 Islets of Langerhans, 107, 108f
 Ito (stellate) cells, 109

J

Jaundice, 252
 Jejunum, 89, 98, 253
 Jugular foramen syndrome, 321
 Juxtaglomerular complex, 122, 122f

K

K (Kulchitsky) cells. *See* Pulmonary neuroendocrine (PNE) cells
 Kartagener's syndrome, 18, 79, 144
 Kidney, 266. *See also* Renal *entries*
 congenital abnormalities of, 266
 embryology of, 263–264, 263f

nephron in, 117, 119f, 122f
 organization of, 115f
 posterior abdominal wall and, 266

Kinesin, 59
 Klumpke's paralysis, 289
 Klüver-Bucy syndrome, 478
 Knee joint, 308, 308f
 common injuries to, 310
 ligaments of, 308–309, 309f
 menisci of, 309
 radiological images of, 311f
 Kohn, pores of, 84
 Korsakoff syndrome, 450, 478
 Kupffer cells, 28, 109

L

Lactiferous ducts, 147
 Lamellar bone, 39
 constituents of, 41
 Lamina IX, motor neurons in, 361f
 Lamina propria
 gastrointestinal, 87
 small intestinal, 100
 Language, dominant hemisphere and, 458
 Large intestine, 101–102, 103f
 histologic characteristics of, 89
 motility in, 102
 Laryngeal nerve, left recurrent, 209, 210f
 Lateral medullary (Wallenberg) syndrome, 413
 Lateral pontine syndrome, 415
 Left gastric artery, 256, 257f
 Left renal vein compression, 259
 Lewy bodies, 57
 Ligaments
 of knee joint, 308–310, 309f
 of vertebral column, 174
 Limbic system, 475
 connections with, 477
 functions of, 475
 Papez circuit in, 477, 477f
 structures and function of, 477
 Lipids, Golgi apparatus and, 9
 Lithiasis, 109
 Liver, 109–110, 109f, 250. *See also* Hepatic and Hepato- *entries*
 development of, 243f, 247
 visceral surface of, 251f
 Liver lobule, 109, 109f
 Lobes, of lung, 193, 193f
 lymphatic drainage and, 193
 Lobule(s)
 hepatic, 109, 109f
 portal, 109, 109f
 Locus caeruleus, 418
 Long bone, 42
 Long thoracic nerve lesion, 291
 Loop of Henle, 121
 Loose connective tissue, 27, 27f
 collagen fibers in, 32
 Lower leg, sensory innervation of, 305
 Lower limb(s)
 ankle joint and, 310, 310f
 arterial supply to, 305–306, 306f
 collateral nerves of, 303

- femoral triangle and, 306f, 308
- hip and, 307, 307f
- knee joint and, 308–310, 308f
- lumbosacral plexus in, 301, 301f
- muscle innervation of, 303
- nerve injuries in, 304–305
- radiological images of, 311f
- sensory innervation of, 305
- Lower motoneurons (LMNs), 361f, 362, 364f
 - lesions of, 367, 368f
 - in ventral horn, 359, 361f
- Lower respiratory system, embryology of, 186, 187f
- Lumbar puncture, 179, 179f
- Lumbosacral plexus, 301, 301f
 - terminal nerves of, 302
- Lung(s), 77
 - cancers of, 77
 - lobes and fissures of, 193, 193f
 - lymphatic drainage of, 194–195, 194f, 195f
 - pulmonary defense mechanisms and, 79
 - surfaces and regions of, 192, 192f
- Lymph
 - circulation of, 69
 - described, 65
 - transport of, 65
- Lymph nodes, 68–69, 68f
 - cortex of, 70f
 - medulla of, 70f
- Lymphatic drainage, 65
 - of breast, 185, 186f
 - of lungs, 194–195, 194f, 195f
- Lymphatic system
 - general, 195f
 - right lymphatic duct, 194, 195f
 - thoracic duct, 194, 195f
- Lymphocyte, 67
- Lysosomes, 10, 11f

M

- M cells, ileal, 69
- M line, skeletal muscle, 49
 - during contraction, 49
- Macrophages, 28, 28f
 - alveolar, 85
 - immune system and, 66, 67
 - tissue-specific, 28
- Macula adherens, 16, 18f
- Male reproductive system, 125f
 - accessory glands in, 132–133
 - external genitalia in, 274
 - genital ducts in, 130–132
 - penis in, 135–136
 - physiology of, 136, 274
 - testis in, 125
- Mannose, phosphorylation of, 10
- Marcus Gunn pupil, 440
- Marfan syndrome, 32
- Mast cells
 - Ig-sensitized, degranulation of, 29
 - immune system and, 66
- Mastectomy, radical, 185
- Medial lemniscus (ML), 390
- Medial longitudinal fasciculus, 390
- Medial medullary syndrome, 411, 412f
- Medial midbrain (Weber) syndrome, 416
- Medial pontine syndrome, 415
- Median nerve lesion, 290
 - carpal tunnel syndrome and, 295
 - effects of, 292
- Mediastinum
 - anterior, 206f, 208
 - coarctation of aorta in, 210–211, 210f
 - features and divisions of, 206, 206f
 - middle, 206f, 208, 210–211
 - posterior, 206f, 207
 - structure of, 208f
 - superior, 206f, 208
- Medulla, in brain stem, 380f, 391
 - lesions of, 412f
- Medulloblastoma, 348
- Meiosis, in testes and ovary, 157, 158f
- Membranous ventricular septal defect (VSD), 202
- Ménière disease, 404
- Meninges, spinal, 176, 176f
- Meningioma, 348
- Menisci, knee joint, 309
- Menkes disease, 30f
- Mesangial cells, 121
- Mesenteric artery
 - inferior, 258, 259f
 - superior, 257, 258f
- Mesoderm, 186
- Mesonephros, 263, 263f
- Metachromatic leukodystrophy (MLD), 334
- Metanephros, 263–264, 263f, 264f
- Metastatic tumors
 - of brain, 348
 - bronchial, 81
- Microfilaments, 14, 57
- Microglia, 28, 59
 - and CNS disorders, 60–61
- Microtubules, 14
 - and neuronal degenerative disease, 57, 58
- Microvilli, 17, 18f
- Midbrain, 385f, 393
 - cranial nerve nuclei in, 393–394, 394f, 397f
 - lesions of, 416
- Middle cerebral artery, 459, 459f
 - occlusion of, 459
- Middle ear, 399, 399f
 - diseases of, 399
- Middle mediastinum, 206f, 207, 210–211
- Middle meningeal artery, 314f
- Middle suprarenal arteries, 259
- Midgut
 - development and rotation of, 244
 - malrotation of, 249
- Mitochondria
 - matrix of, 13
 - membranes of, 12, 13f
- Mitochondrial diseases, 12
- Molar pregnancies, 166
- Monocyte, 66
- Motilin, 94
- Motility, small intestinal, 97

Motoneurons, 361f, 362, 364f
 lesions of, upper vs. lower, 367, 368f, 396
 in midbrain, innervation of, 393
 muscle tone/reflex activity and, 365
 in ventral horn, 359, 361f

Motor homunculus, 457f

Motor system, 362, 390

Mucosa, gastrointestinal, 87–88, 87f

Mucosa-associated lymphoid tissue of the gut. *See* Gut associated lymphatic tissue (GALT)

Mucous cells, bronchial, 81

Mucous secreting cells, gastric, 91

Mucus
 gastric secretion of, 91
 ineffective clearance of, 79

Multicellular glands, 23, 23f

Multiple sclerosis (MS), 61, 334

Muscle(s)
 of anterior abdominal wall, 233, 235f
 cardiac, 51–52, 52f–53f
 characteristics of, 49
 lower limb, innervation of, 303
 orbital, innervation of, 327, 328f
 posterior abdominal wall, 267
 skeletal, 45–51
 smooth, 53–54, 53f
 upper limb, innervation of, 286–288

Muscle stretch (myotatic) reflex, 365, 366f

Muscle-nerve lesions
 brachial plexus, 289–292
 upper limb, 288–292

Muscularis externa, gastrointestinal, 87f, 88

Muscularis mucosa, gastrointestinal, 88

Musculocutaneous nerve damage, effects of, 291

Musculocutaneous nerve lesion, 291
 effects of, 292

Myelination, disorders of, 334

Myofibroblasts, 28

Myometrium, 144, 145f

Myosin thick filaments, 49, 50

N

Nails, 151

Narrow-angle glaucoma, 438

Natural killer (NK) cells, 67

Nebulin, 50

Neck, 313, 313f
 arteries of, 314f
 embryology of, 315–322

Negri bodies, 57

Neocortical layers, 458, 458f

Neonate, postnatal circulation in, 197

Nephrin, 120

Nephron, 117, 119f, 122f

Nervous system. *See also* Autonomic nervous system (ANS); Central nervous system (CNS); Peripheral nervous system (PNS)
 cell types of, 33f, 345
 congenital malformations of, 337
 development of, 335, 335f

Neural crest cells, 333

Neural systems, 362. *See also* Motor system; Sensory systems

Neurocrines, gastrointestinal, 94

Neurofibrillary tangles, 58

Neurofilaments, 57

Neuronal degenerative disease, 58

Neurons, 55, 345
 chromatolysis of, 346f
 cytoskeleton of, 57–59, 58f
 with severed axon, 63
 spinal cord, 357, 359f, 360
 structure of, 56f–57f

Neuropathies, axonal transport and, 59

Neurotransmitters, autonomic and somatic, 339, 339f

Neutrophil, 66

Node of Ranvier, 56f, 60

Nuclear envelope, 3

Nuclear lamina, 3

Nucleolus, zones of, 4

Nucleus ambiguus, of cranial nerves, 391

Nucleus/nuclei, 3–4, 3f
 cranial nerve, 393

Nystagmus, 404, 405, 426
 tests for, 405

O

Obturator nerve injury, 304

Occipital lobe, cerebral cortex, 467

Oculomotor nerve (CN III), 385f, 393

Olfactory system, 475
 deficits in, 476

Oligodendrocytes, 60

Oligodendroglia, 348

Omphalocele, 249

Oogenesis, 159

Open pneumothorax, 190

Open-angle glaucoma, 438

Optic chiasm, 441, 441f

Optic nerve, 437–438

Oral cavity, 90

Orbital muscles
 innervation of, 327, 328f
 radiological image of, 328f

Ossification centers, 40

Osteoblasts, 28, 37, 37f

Osteoclastogenesis, 38

Osteoclasts, 28, 38, 38f

Osteocytes, 38f
 in canaliculi, 37

Osteogenesis imperfecta, 30f

Osteoid, 37

Osteons, 41, 42f

Osteoporosis, 38

Osteoprogenitor cells, 37, 37f

Ovarian follicles, 142, 142f
 atresia of, 142
 folliculogenesis and, 140f–142f

Ovary, 139
 development of, 156, 156f
 meiosis in, 157, 158f

Oviducts, 143–144, 144f

Ovulation, 142f, 143
 corpus luteum and, 143

Ovum
 fertilization of, 161, 161f
 implantation of, 162

Oxyntic cells, gastric, 93f
 secretion from, 91, 92

P

- Pain referral, 222–223, 223f
- Palate, development of, 319, 319f
- Pancoast tumor, 192
- Pancreas, 106–108, 252, 252f
 - development of, 243f, 247, 248f
 - secretions from, 107
- Paneth cells, 99
- Papez circuit, 477, 477f
- Paracrines, 94
- Parathyroid, ectopic, 320
- Parietal cells, gastric, 93f
 - secretion from, 91, 92
- Parietal lobe, cerebral cortex, 465
- Parinaud syndrome, 416, 418
- Parkinson disease, 433
- Parotid glands, 106
- Patent ductus arteriosus, 203, 203f
- Patent urachus, 266
- Pectinate line, features above and below, 255
- Pelvic diaphragm, 268, 269f
- Pelvic kidney, 266
- Pelvic viscera
 - in female, 271f
 - in male, 270, 270f
- Pelvis
 - innervation of, 276
 - radiological images of, 278f–282f
- Pemphigus, 149
- Pemphigus vulgaris, 16
- Penile erection, 135, 274
- Penis, 135, 135f
 - abnormalities of, 277
 - physiology of, 136
- Pepsinogen, 91
- Peptic cells, secretion from, 92
- Periaqueductal gray, 418
- Periarterial lymphoid sheath (PALS), 72, 72f
- Pericardial cavity, 211, 212f
- Pericardiocentesis, 210
- Pericardium, 210–211, 211f
- Perichondrium, 35
- Perilymph distribution, in inner ear, 399, 400f
- Perimysium, skeletal muscle, 45, 49
- Perineum, 272–276
 - in female, 273f
 - innervation of, 276
 - in male, 274f
 - pouches of, 273, 274f
- Peripheral nervous system (PNS), 333
 - axonal responses in, 346, 346f
 - glial and supporting cells in, 59–60
 - neurotransmitters/receptors in, 339, 339f
 - spinal nerves and, 177, 178f
 - tumors of, 348
- Peristalsis
 - large intestinal, 102
 - small intestinal, 98
- Peritoneal cavity, 245
- Peritoneal sacs, 247f
- Peritoneum, 234
 - abdominal organs and, 245
 - layers of, 244, 244f
 - membranes of, 246f
- Permanent guest cells, 28–29, 28f
- Peroxisomes, 11, 12f
- Persistent ductus arteriosus, 205, 205f
- Peyer's patches, 69, 101, 101f
- Pharyngeal apparatus, development of, 315, 315f
 - arches, 316
 - grooves (clefts), 317
 - pouches, 317, 317f
- Pharyngeal cyst, 320
- Pharyngeal fistula, 320
- Phosphorylation
 - of mannose, 10
 - of nuclear lamina, 3
- Photoreceptor rods, 441, 441f
- Phrenic nerves, 209
- Pia mater, spinal meninges and, 176, 176f
- Pineal body, 453
- Pineal tumors, 453
- Piriformis syndrome, 304
- Pituitary gland, cavernous sinuses and, 325f
- Plasma cell, 67
- Pleura, 189
 - innervation of, 190
 - parietal, 189, 190f
 - parietal layer, 191
 - visceral layer, 189, 191
- Pleural cavity, 190, 191f
- Pleural recesses, 191, 191f
- Pleural reflections, 191, 191f
- Pleurisy, 189, 191
- Pleuroperitoneal membranes, 223
- Pneumocytes, 83, 83f, 84f
- Pneumothorax, 190
- Podocytes, 119–120, 119f
- Poliomyelitis, 378f, 379
- Polyhydramnios, 248
- Polysomes, 5
- Pons, 386f, 392
 - lesions of, 415f
- Pontocerebellar angle syndrome, 415
- Pores of Kohn, 84
- Portal hypertension, 109
- Portal lobule, 109, 109f
- Portal system, 260, 261f
- Portal-caval (systemic) anastomoses, 262, 262f
- Posterior abdominal wall, 263–268
 - bony landmarks of, 267f
 - muscles of, 267f
- Posterior cerebral artery (PCA), 459f
 - occlusion of, 459
- Posterior cruciate ligament (PCL), 309f, 319f
- Posterior mediastinum, 207, 208f
- Posterior parietal association cortex, 465
 - lesions of, 465
- Postnatal circulation, 199
 - shunts, 201
- Precocious puberty, 453
- Prefrontal cortical lesions, 464
- Pregnancy
 - corpus luteum in, 7f
 - ectopic, 144, 162
 - molar, 166
- Premotor cortex, 463

Presbycusis, 399
 Primary auditory cortex, 469
 Primary somatosensory cortex, 465
 Progressive multifocal leukoencephalopathy (PML), 334
 Prolapse, uterine, 272
 Proliferating zone, in bone formation, 40, 40f, 41
 Pronephros, 263, 263f
 Prostate gland, 133, 133f
 diseases of, 134
 hypertrophic, 270
 Prostatic carcinoma, 134
 Prostatitis, 134
 Proteins
 in chromatin complex, 4
 fibrillar, 29. *See also* Collagen
 Golgi apparatus and, 9
 Proteoglycans, 32–33
 Proximal convoluted tubule (PCT), 121
 Pseudointersexuality
 female, 276
 male, 277
 Pseudostratified columnar epithelium, 21, 21f
 Psoriasis, 149
 Pudendal nerve block, 272
 Pulmonary defense mechanisms, 79
 Pulmonary hypoplasia, causes of, 187f
 Pulmonary neuroendocrine (PNE) cells
 bronchial, 79
 tracheal epithelial, 79
 Pupillary abnormalities, 440
 Pupillary light reflex, 438, 439
 Pylorus, 89

R

Radial glia, 59
 Radial mastectomy, 185
 Radial nerve lesion, 290
 effects of, 292
 Raphe nuclei, 418
 Receptive aphasia, 466
 Receptors, autonomic and somatic, 339, 339f
 Rectal incontinence, 268
 Red pulp, splenic, 70, 71, 71f
 Reflexes
 commonly tested, 365
 visual, 438–440
 Regeneration
 organ, 33
 skeletal muscle, 50
 Relative afferent pupil, 440
 Remodeling, bone, 41–42
 Renal agenesis, 266
 Renal arteries, 259
 Renal calculi, blockage by, 267
 Renal corpuscle, 119–120, 119f
 and juxtaglomerular complex, 122, 122f
 Reproductive system
 congenital anomalies of, 276–277
 embryology of, 276–277
 female, 139
 male, 125
 Reserve zone, in bone growth, 40, 40f
 Respiratory distress syndrome, 189

Respiratory pathway, 78, 78f
 Respiratory system
 alveolus in, 83–85, 83f, 84f
 bronchi in, 81, 81f
 bronchioles in, 81–82, 82f
 defense mechanisms in, 77
 histologic features of, 78
 lower, embryology of, 186, 187f
 lung in, 78
 pathway in, 78f
 trachea in, 77–79, 79f
 Reticular fibers, 32
 Reticular formation, 418
 Reticular lamina, 15
 Retina, 441, 441f
 Retinoblastoma, 348
 Retrograde axonal transport, 59, 345
 Retroperitoneal organs, 245
 Rheumatoid arthritis, 35
 Ribosomes, 4–5
 Rickets, 40
 Rinne test, 402
 Robin sequence, 320
 Romberg sign, 371
 Rotator cuff, 296, 296f
 Rough endoplasmic reticulum (RER), 6, 6f
 hepatocyte function and, 109

S

Sacrococcygeal teratoma, 166
 Sagittal sinuses, 353, 353f
 Saliva, physiology of, 104
 Salivary glands, 103–105, 106f
 Santorini, accessory duct of, 108
 Sarcomere structure, 46, 46f
 Sarcoplasmic reticulum, 51, 51f
 Scalene triangle, of neck, 313, 313f
 Scanning dysarthria, 426
 Schwann cells, 60, 60f, 61f, 333
 Schwannoma, 334, 348
 Sciatic nerve injury, 304
 Scrotum, cancer of, 236
 Scurvy, 30f
 Sebaceous glands, 151
 Secondary brain vesicles, adult derivatives of, 336, 336f
 Secretin, 94
 Secretory cells, bronchiolar, 81–82
 Selectin, 15
 Semilunar valves, 216f, 217
 Seminal vessels, 132, 133f
 Seminiferous tubule, 125, 126f
 Sensory homunculus, 457f
 Sensory innervation
 of lower limb, 305
 of upper limb, 287, 288f
 Sensory systems, 391
 ascending pathways in, 369. *See also* Anterolateral
 (spinothalamic) system; Dorsal column-medial
 lemniscal system
 general pathways in, 369, 369f
 Serosa
 gastrointestinal, 87f, 88
 small intestinal, 100
 thoracic, 189

- Sertoli cells, 126, 129
- Shoulder, radiological view of, 297f
- Shunts
 - in cyanotic congenital heart abnormalities, 204–205
 - in fetal circulation, 197, 198f
 - in non-cyanotic congenital heart abnormalities, 201f, 202
 - postnatal, 201
- Sinusoids, hepatic, 109
- Skeletal muscle, 45–50
 - characteristics of, 49
 - connective tissue in, 45, 45f
 - contractions of, 46, 50
 - crossbridge cycle in, 47f
 - innervation of, 362, 363, 363f
 - red vs. white fibers in, 48, 48f
 - regenerative ability of, 50
 - sarcomere structure in, 46, 46f, 48f
 - sarcoplasmic reticulum in, 51, 51f
 - T-tubule system in, 51, 51f
- Skin, 149–152, 150f
- Skull, foramina of, 321f–322f
- Small intestine, 97, 97f
 - cells in, 99–100
 - histologic characteristics of, 89
 - motility in, 97
- Smooth endoplasmic reticulum (SER), 6–7, 6f
 - hepatocyte function and, 109
- Smooth muscle, 49, 53–54, 53f
- Solitary nucleus, of cranial nerves, 391
- Solitary olivary nucleus, 388
- Space(s)
 - cranial meninges and, 323
 - of Disse, 109
 - perineal pouches, 273, 274f
 - subarachnoid. *See* Subarachnoid space
- Spastic bladder, 268
- Spastic paresis, 367
- Spermatic cord, fascial layers of, 236
- Spermatogenesis, 159
- Spermatozoan, 127, 128f
- Sphincter of Oddi, 108
- Spina bifida, 337
- Spinal cord, 357, 359f
 - cross section, 458f
 - lesions of, 377–379, 377f
 - levels of, 376f
 - neural components/systems in, 362, 375f. *See also* Motor system; Sensory systems
 - neurons in, 359, 359f, 360, 364f. *See also* Motoneurons
- Spinal cord hemisection, 417f
- Spinal meninges, 176, 176f
- Spinal nerves, 178, 178f
- Spine
 - autonomic nervous system divisions, 180, 180f, 336, 339f
 - meninges, 176, 176f
 - nerves of, 178, 178f
 - vertebral canal in, 176, 176f
 - vertebral column, 171, 172f
- Spinocerebellar tracts, 373, 374f
 - lesions of, 374
- Spinothalamic tract. *See* Anterolateral (spinothalamic) system
- Spiral ganglion, 399f, 400
- Spleen, 70–72, 71f, 253
 - development of, 243f, 248
- Splenic artery, 256, 257f
- Splenic flexure, 259
- Spongy bone, 37, 39
- Squamous epithelium
 - simple, 20, 21f
 - stratified, 22, 22f
- Stem cells
 - in bone growth, 40, 40f, 41
 - in gastrointestinal system, 94
 - small intestinal, 99
- Stensen's ducts, 106
- Stomach, 253
 - cell types in, 90–93
 - histologic characteristics of, 89
 - secretions of, 91
 - structure of, 90–91
- Stone formation, in gallbladder or bile ducts, 112
- Stratified epithelium
 - cuboidal, 22, 23f
 - squamous, 22, 22f
- Subacute combined degeneration, 379, 379f, 380
- Subarachnoid hemorrhage, 327f
- Subarachnoid space, 177
 - lumbar puncture and, 179, 179f
- Subclavian artery, 314f
- Subdural hematoma, 326, 327f
- Sublingual glands, 106
- Submandibular glands, 106, 106f
- Submucosa, gastrointestinal, 87f, 88, 90f
- Subthalamus, 449
- Superficial fascia, of anterior abdominal wall, 234
- Superior mediastinum, 208, 208f
- Superior mesenteric artery (SMA), 257, 258f
- Supporting cells
 - in central and peripheral nervous systems, 59–60
 - in connective tissue, 27–28
- Suprascapular nerve lesion, 291
- Supraspinatus muscle injury, 297
- Surfactant, 83, 84f
- Sweat glands, 155
- Sympathetic nervous system, 180, 181f–182f, 342, 342f
- Synovial joints, 35, 36f
- Syringomyelia, 379, 379f, 380

T

- T lymphocytes, 67
- Tabes dorsalis, 378, 378f, 380
- Tanycytes, 61
- Tau protein, 58
- Temporal lobe, cerebral cortex, 469, 469f
- Tension pneumothorax, 190
- Teratoma, sacrococcygeal, 166
- Terminal bronchiole, 82
- Testicular feminization syndrome, 277
- Testis(es), 125–129, 126f, 128f
 - abnormalities of, 277
 - descent of, 237, 238f
 - development of, 156, 156f
 - interstitial tissues of, 129, 130f
 - meiosis in, 157, 158f

Sertoli cells and, 126, 129
 spermatogenesis and, 127, 128f
 spermiogenesis and, 127, 128f
 undescended, 277
 Tetralogy of Fallot, 204, 204f
 Thalamic pain syndrome, 448
 Thalamus, 447
 nuclei of, 448
 Thiamine deficiency, 447
 Thoracic aorta, 207
 Thoracic cavity, 188, 188f
 serous membranes of, 189
 Thoracic duct, 207, 209
 Thoracic outlet, 313
 Thoracic outlet syndrome, 192, 313
 Thoracolumbar (sympathetic) outflow, 180, 181f–182f, 342, 342f
 Thorax
 cavity. *See* Thoracic cavity
 chest wall, 185, 186f
 diaphragm in, 222–223, 223f
 heart embryology, 195. *See also* Fetal circulatory system; Heart tube
 heart in. *See* Heart
 lower respiratory system embryology, 186, 187f
 lungs. *See* Lung(s)
 mediastinum, 206–212
 pleura and pleural cavity, 190–192, 191f
 Thrombosis, cavernous sinus, 325
 Thymus, 73, 74f, 209
 ectopic, 320
 Thyroglossal duct cyst/fistula, 320
 Thyroid gland
 development of, 318
 ectopic, 320
 Tight junctions, 16, 18f
 freeze-fracture of, 17f
 Tongue development, 317, 318f
 Tourette syndrome, 433
 Trabecular bone, 37, 39
 Trachea, 78, 209
 epithelial cell types in, 79, 79f
 structure and composition of, 77–78, 78f
 Tracheoesophageal fistula, 187f, 188f
trans (maturing) face, in Golgi apparatus, 8, 9f
 Transcortical apraxia, 466, 470f
 Transient cells, 29
 Transitional epithelium, 21, 22f
 Transposition of the great vessels, 204, 205f
 Transtentorial herniation, 440
 Treacher Collins syndrome, 320
 Trigeminal nerve (CN V), 386f, 393
 nuclei of, 388
 regions innervated by, 394f
 Trochlear nerve (CN IV), 385f, 393
 Tropomyosin, 50
 Troponins, 50
 Truncus arteriosus septation, 203–205, 203f–204f
 T-tubule system, 51, 51f

U

Ulnar nerve lesion, 291
 effects of, 292
 Uncal herniation, 440
 Undescended testis, 277
 Unicellular glands, 23
 Upper limb(s). *See also* Brachial plexus
 arterial supply to, 293, 294f
 carpal tunnel and, 295, 295f
 collateral circulation of, 295
 muscle innervation of, 286–287
 nerve injuries in, 288
 radiological images of, 297f–298f
 rotator cuff and, 296, 296f
 sensory innervation of, 287, 288f
 terminal nerves of, 286
 Upper motoneurons (UMNs), 362, 363f, 364f
 lesions of, 367, 368f
 Ureter, 266
 double, 266
 embryology of, 263, 264f
 in female pelvis, 272
 posterior abdominal wall and, 266
 Urethra, 268
 distal spongy, 268
 embryology of, 265, 265f
 Urinary bladder, 267–268
 embryology of, 265, 265f
 Urinary incontinence, 268
 Urinary system
 blood circulation in, 117
 components of, 115
 development of, 263–264, 264f
 functions of, 116–117
 kidney in, 115, 115f
 nephron in, 117
 organization of, 117
 Uriniferous tubule, 116f
 Urogenital diaphragm, 269, 270f
 Urogenital triangle, 273
 Uterus, 144–145, 145f, 272, 272f

V

Vagina, 145, 146f
 Vagus nerve (CN X), 209
 dorsal motor nucleus of, 389
 Valsalva maneuver, defecation and, 102
 Varicocele, 236
 Vas deferens, 131, 132f
 Veins, azygos system of, 207
 Ventral horn, 359
 Ventricles, of heart, 216, 216f
 Ventricular septal defect (VSD), 202
 Ventricular septation, 202, 202f
 Ventricular system, 351–354. *See also* Cerebrospinal fluid (CSF)
 Vermal region lesions, 426
 Vertebrae, 171, 173, 173f
 and spinal nerve relationship, 179
 Vertebral artery, brain stem and, 410, 410f
 Vertebral canal, 176, 176f
 spinal cord in. *See* Spinal cord
 Vertebral column, 171, 173f
 important levels in, 177, 177f
 ligaments of, 174
 Vertebral venous plexus, 177
 Vertigo, 404
 Vestibular fibers, 402

Vestibular system, 403
Vestibulocochlear nerve (CN VIII), 393
 lesion of, 403
 nuclei of, 389, 402
Vestibulo-ocular reflex (VOR), 403f
Visual agnosia, 468
Visual association cortex, 467–468
Visual cortex, 467
Visual field defects, 442–443, 442f
 causes, 444
Visual pathways
 eyeball and optic nerve, 437–438, 437f
 lesions of, 444
 optic chiasm in, 441, 442f
 reflexes in, 438–440
 visual field defects in, 442–443, 442f
Visual reflexes, 438–440
Vitamin A deficiency, vision effects of, 437
Vitelline fistula, 249
Vitiligo, 150
Volkmann's canals, 42

W

Waiter's tip syndrome, 289
Wallenberg syndrome, 413
Wallerian degeneration, 63, 346
Water loss, large intestinal, 103
Weber syndrome, 416
Weber test, 402
Wernicke area, 465
Wharton's ducts, 106
White pulp, splenic, 70, 71f, 72, 72f
White rami, 182
Wilson disease, 433
Wound healing, 31
Wrist, radiological view of, 298f

Z

Z line, skeletal muscle, 49
 during contraction, 46
Zollinger-Ellison syndrome, 94
Zone of hypertrophy, in bone growth, 40, 40f, 41
Zone of proliferation, in bone formation, 40, 40f, 41
Zonula adherens, 16, 18f
Zonula occludens. *See* Tight junctions
Zymogen granules, 106



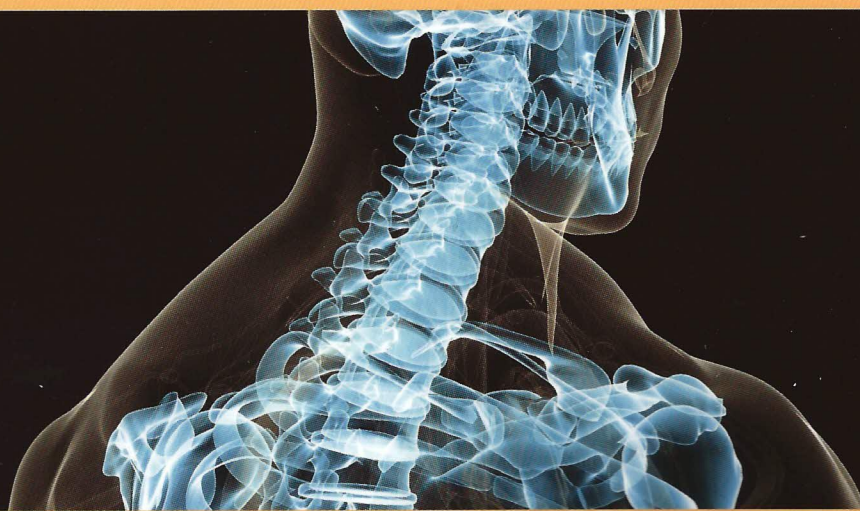

KAPLAN

MEDICAL

kaplanmedical.com



BK4028J

Printed in USA